

PATOLOGIA APARATULUI GENITAL FEMININ

I. PATOLOGIA UTERULUI

II. PATOLOGIA OVARELOR

III. PATOLOGIA GLANDEI MAMARE

I. PATOLOGIA UTERULUI

I.A. PATOLOGIA COLULUI UTERIN

I.B. PATOLOGIA CORPULUI UTERIN

MALFORMAȚII



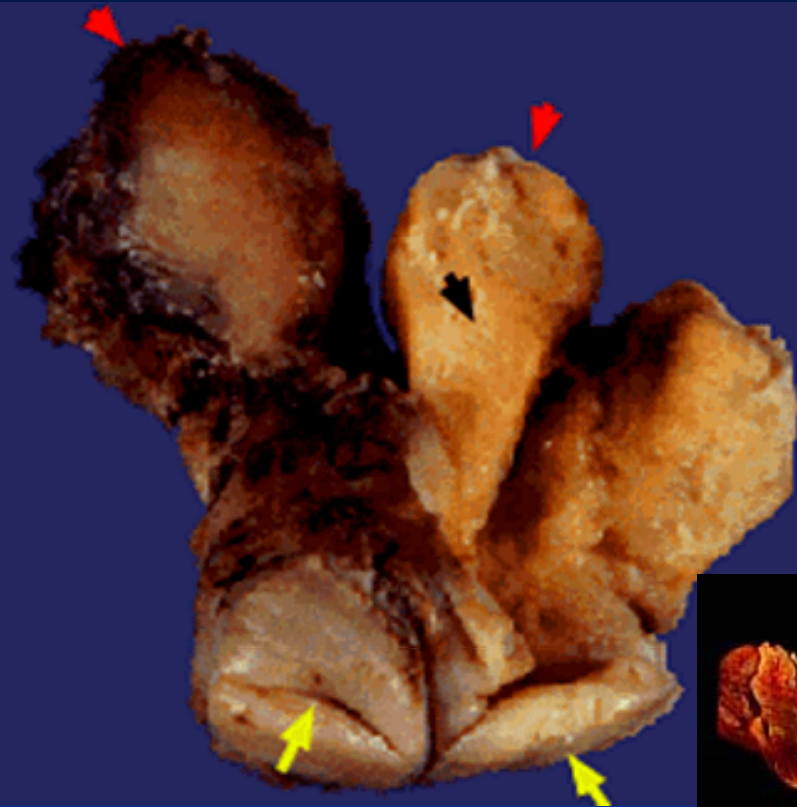

UTER BICORN

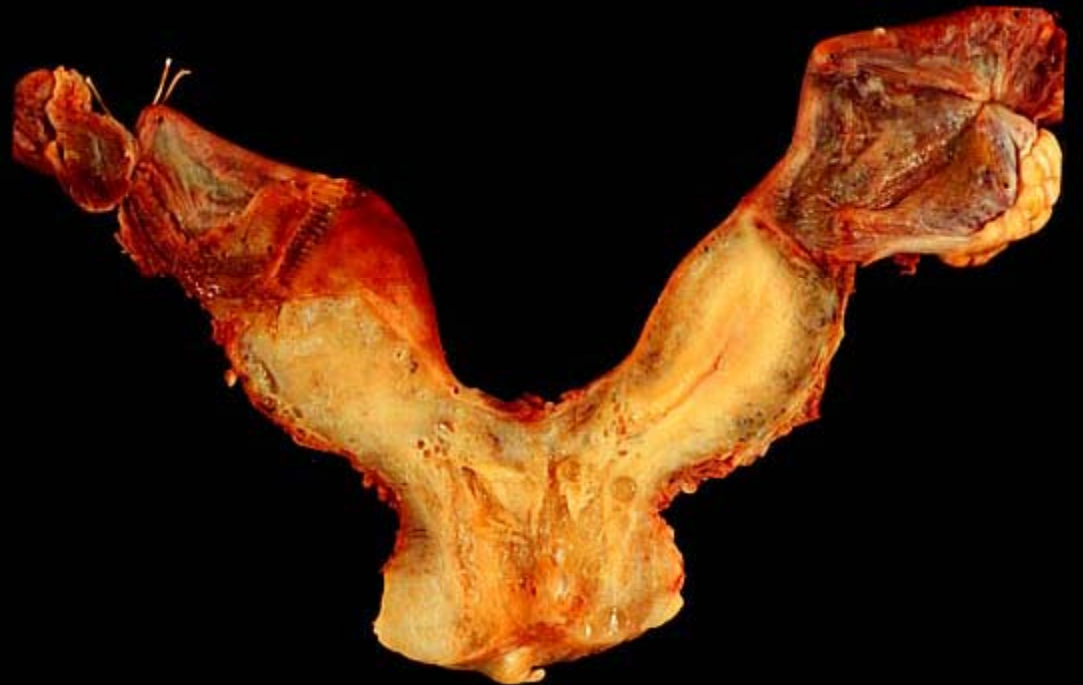

I.A. PATOLOGIA COLULUI UTERIN

CERVICITELE CRONICE



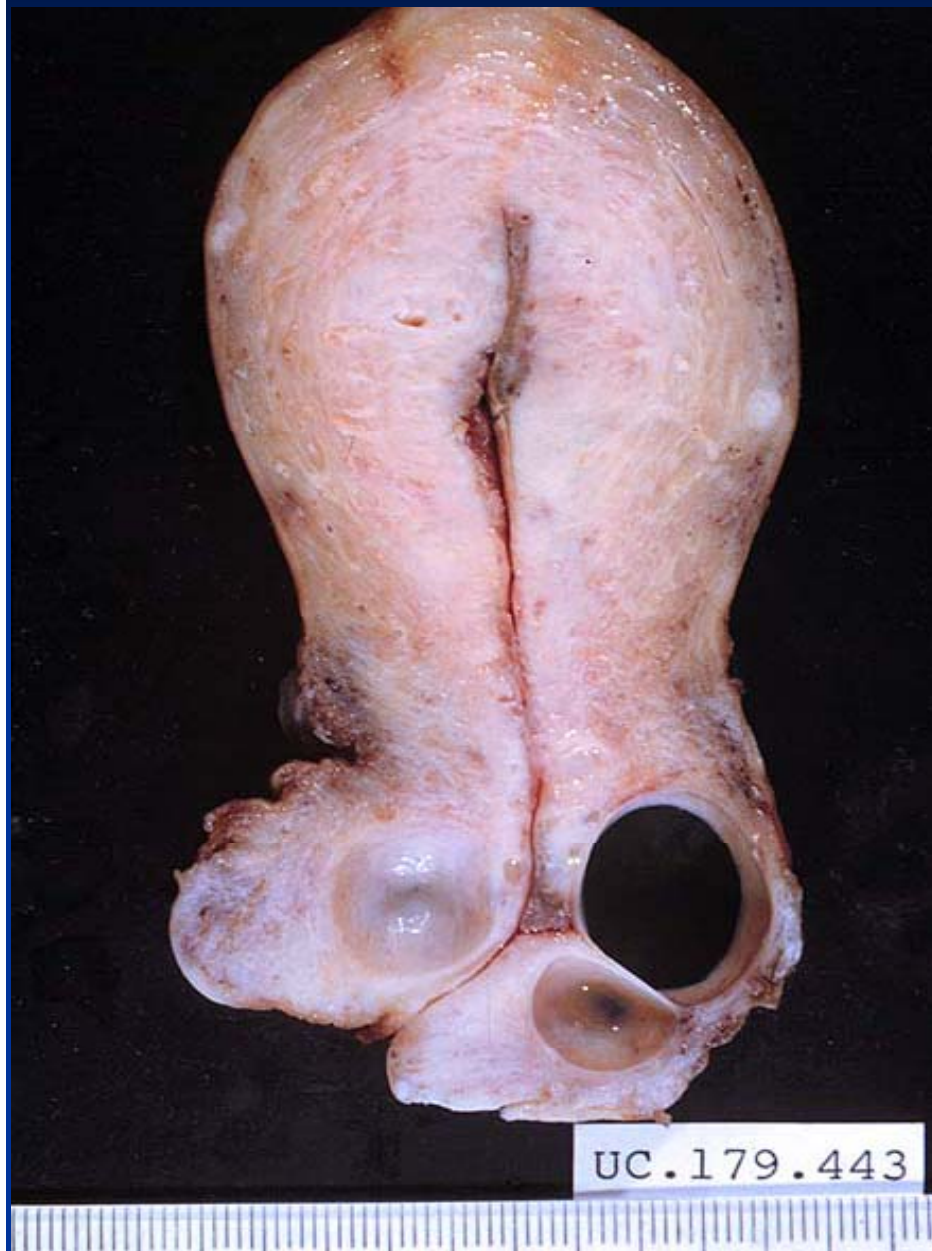

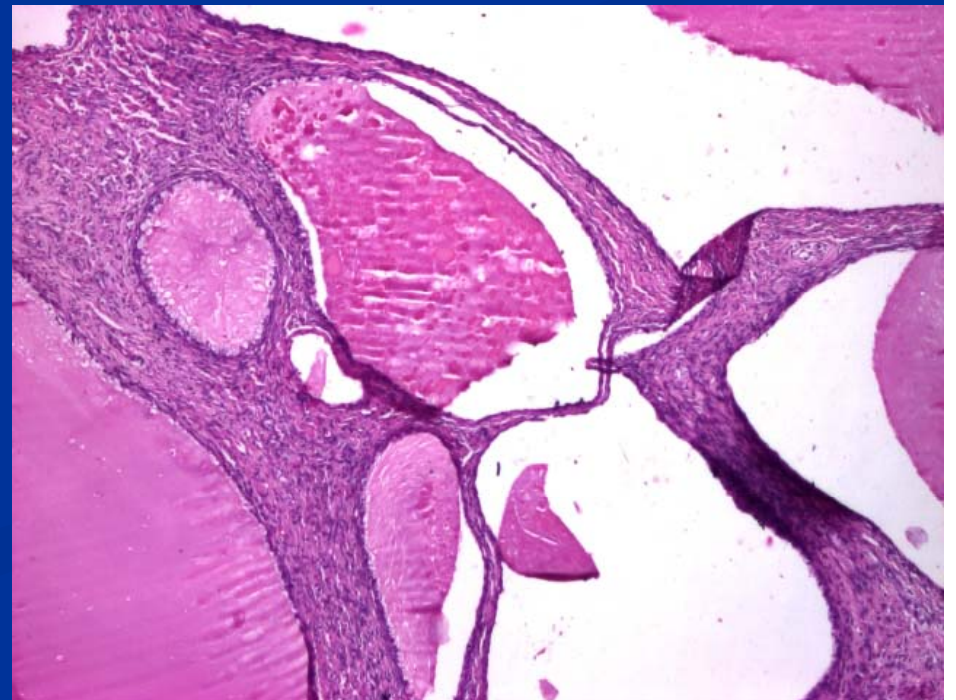

TUMORI BENIGNE: CONDILOMUL



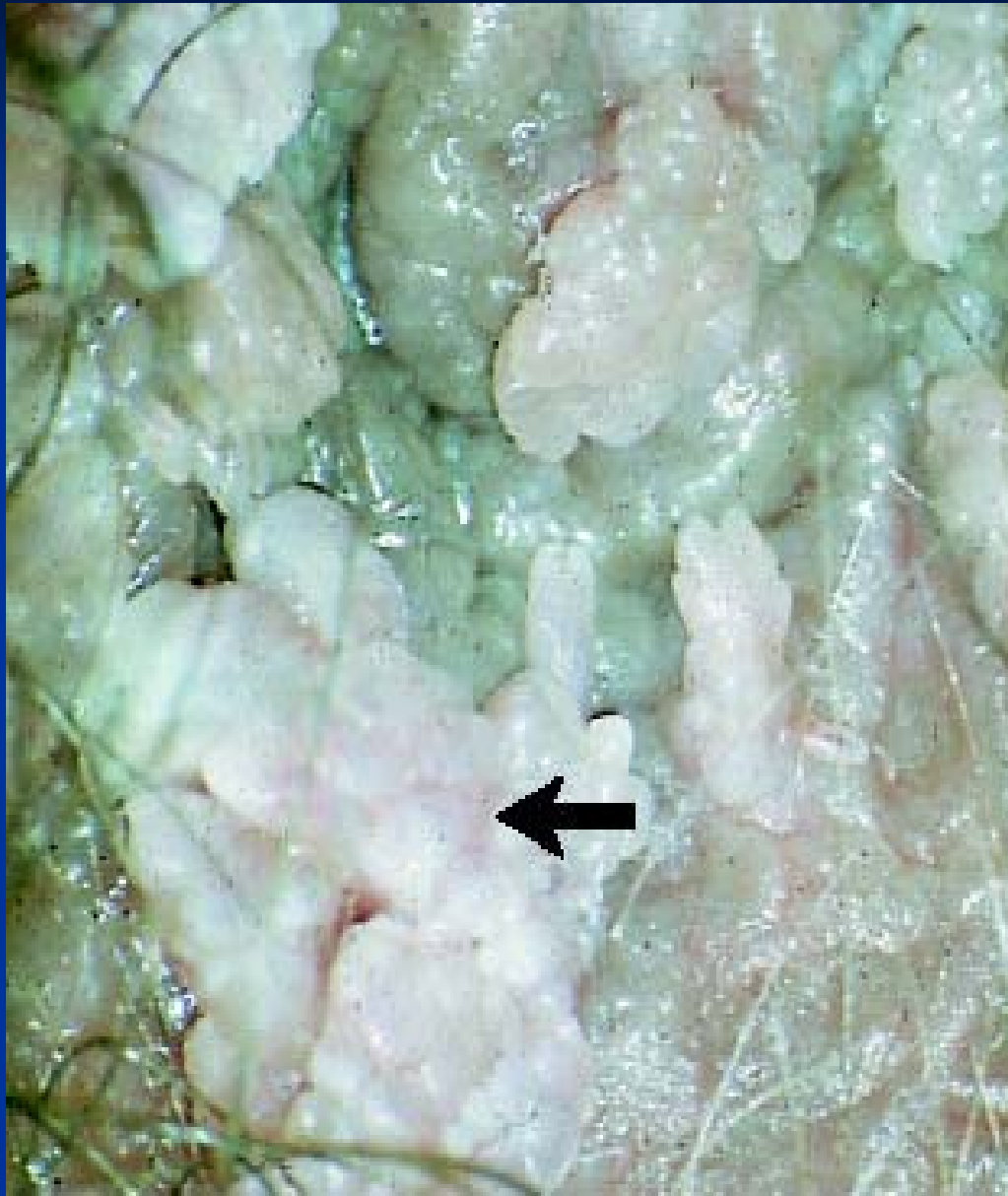

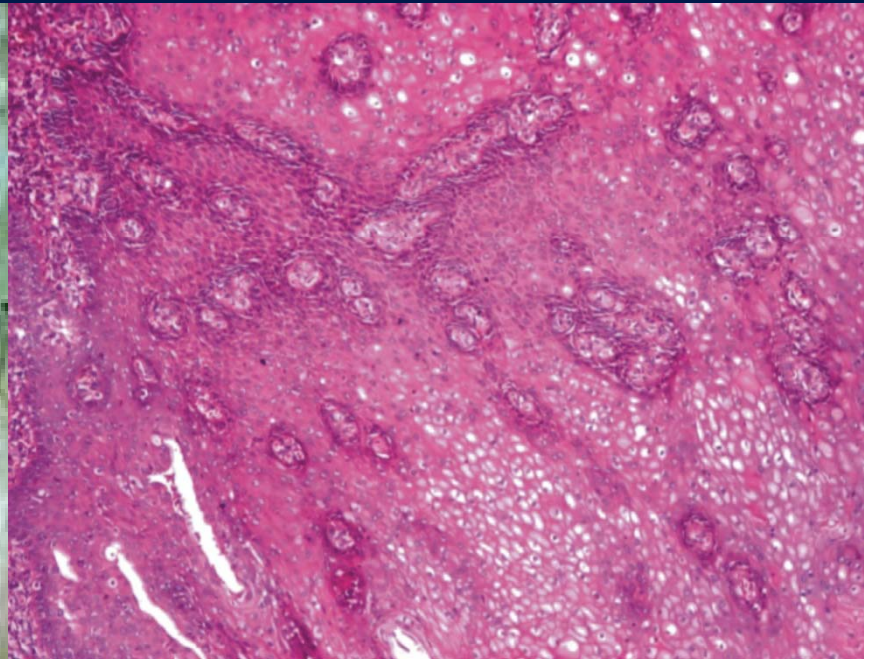

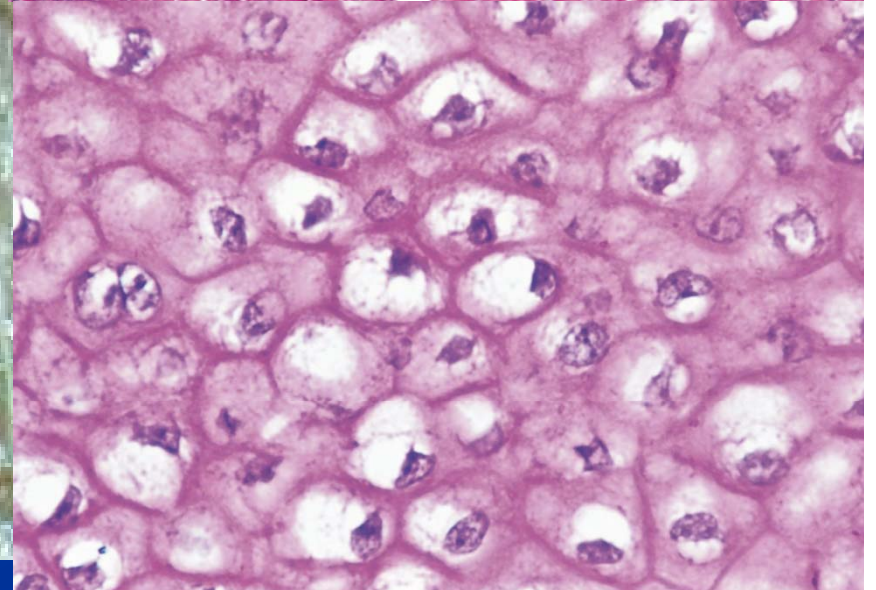

NEOPLAZIA CERVICALA INTRAEPITELIALA

Non-Dysplastic Epithelium	LSIL	HSIL			Micro-Invasion
	CIN 1	CIN 2	CIN 3		
	Mild Dysplasia	Moderate Dysplasia	Severe Dysplasia	Carcinoma in Situ	
					

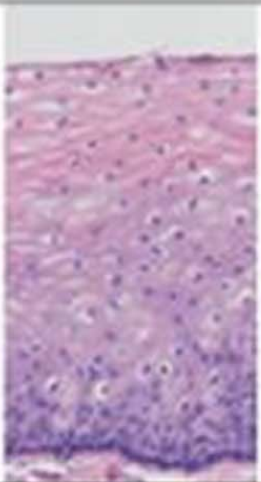

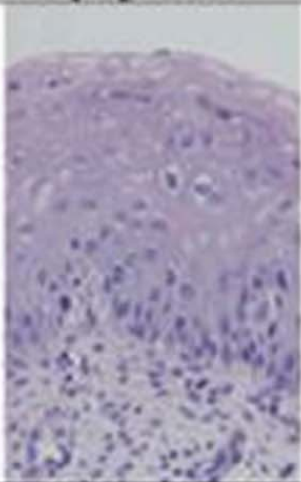

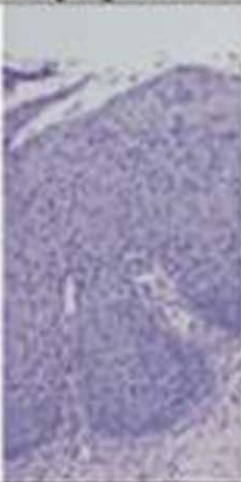

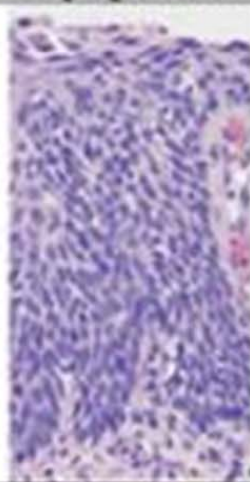

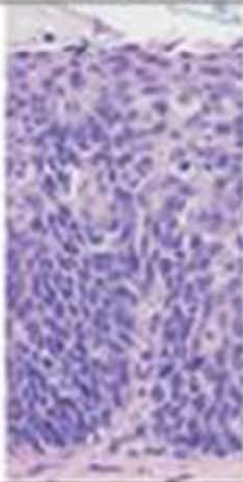

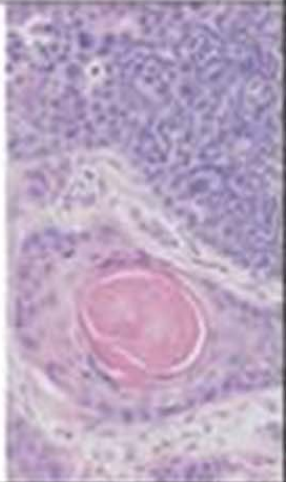

Images courtesy of Chisa Aoyama, MD, David Geffen School of Medicine at UCLA.



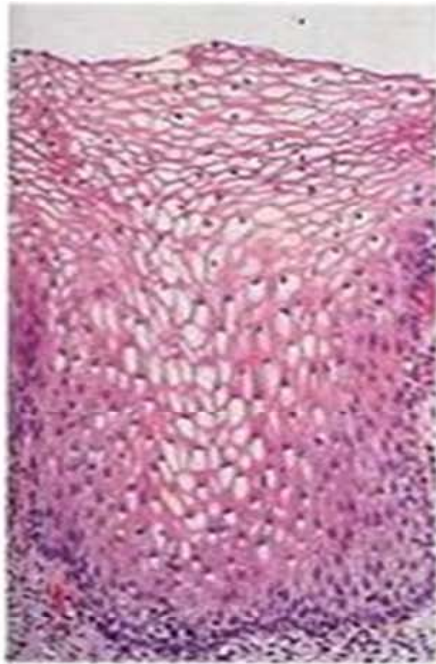

Normal



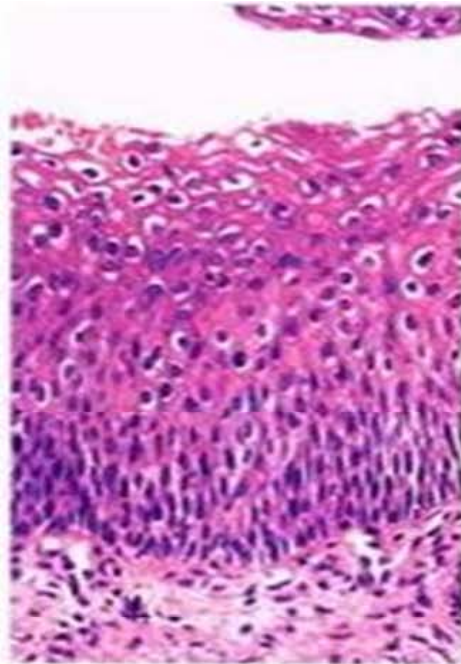

CIN I



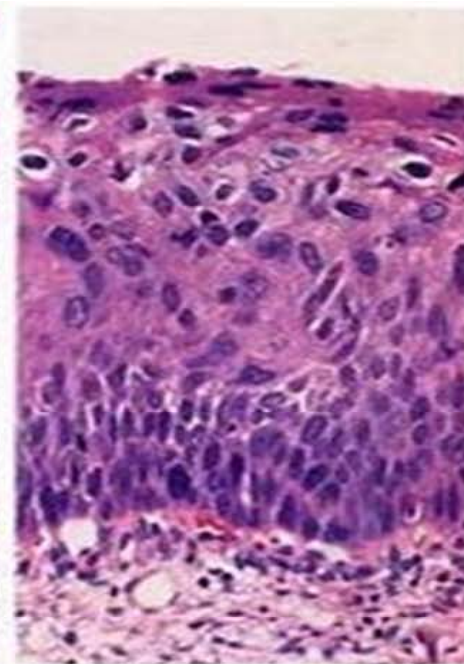

CIN II



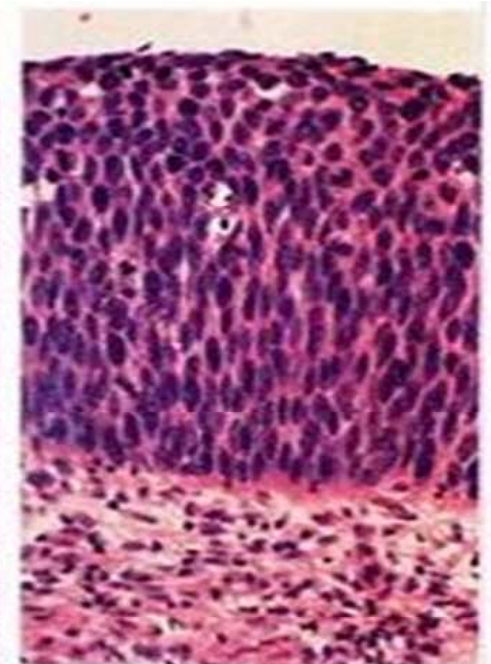

CIN III

LSIL

CIN1

Frequent
cytological
follow-up

HSIL

CIN2

CIN3



Cone
biopsy

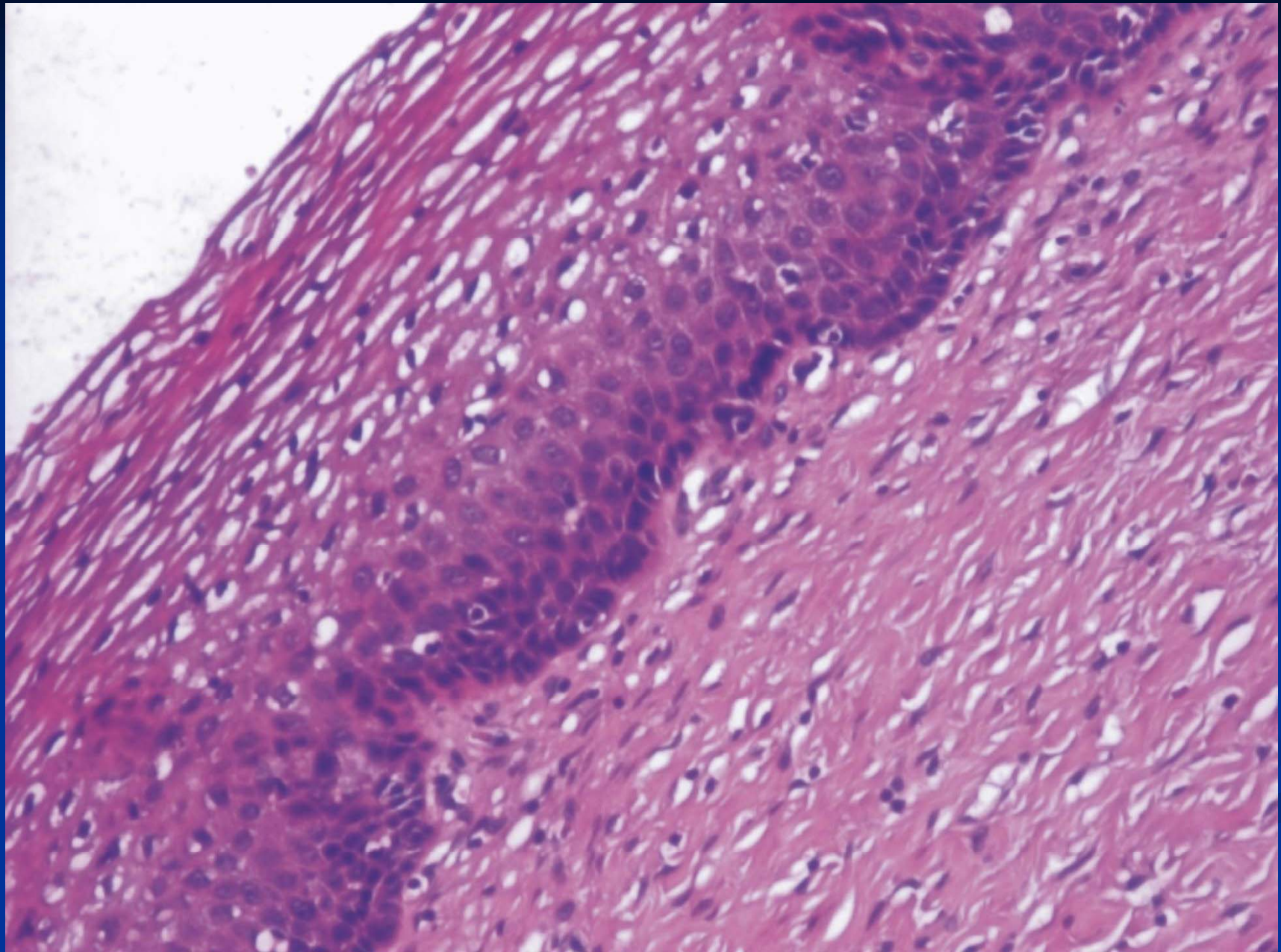

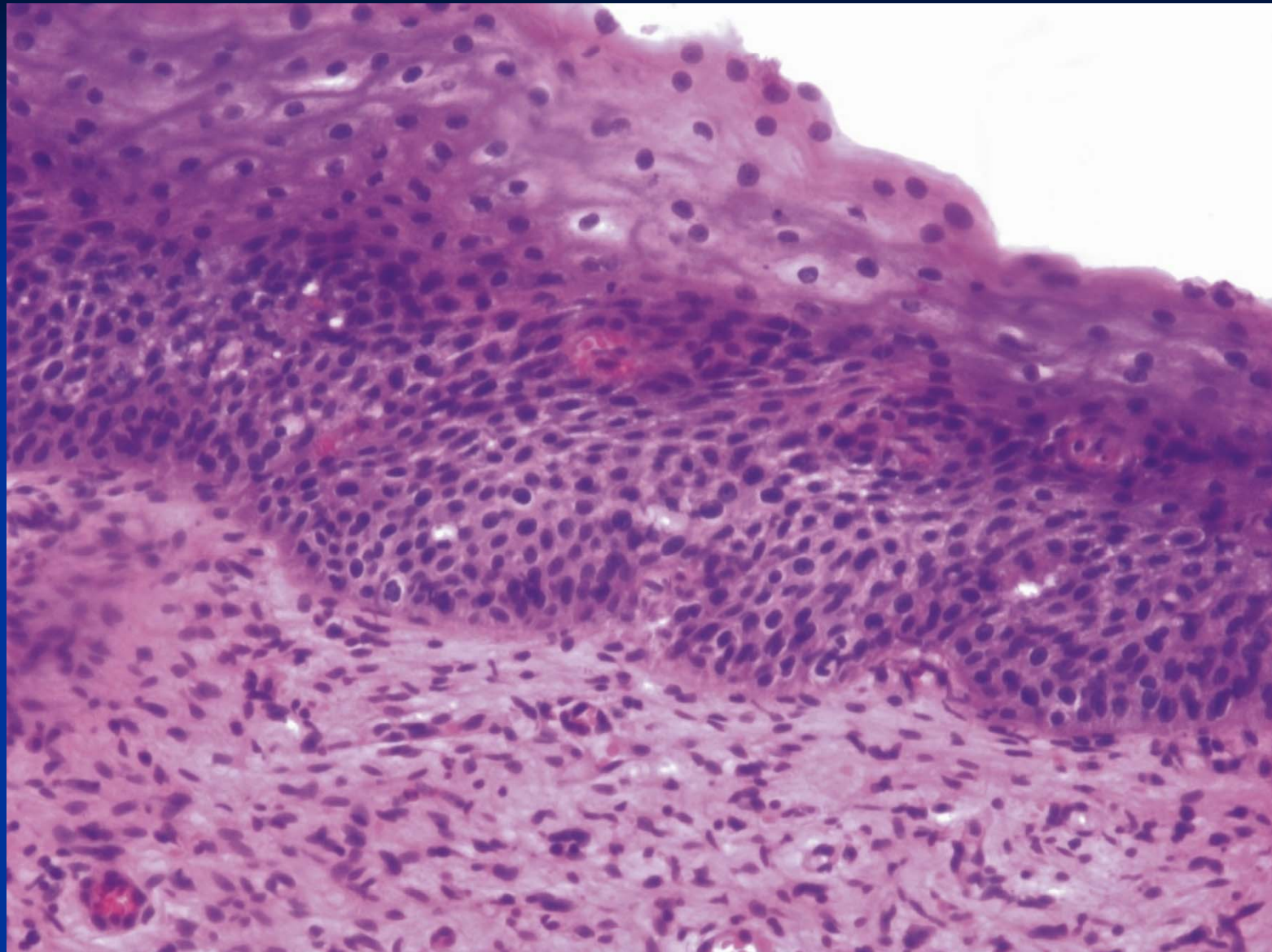

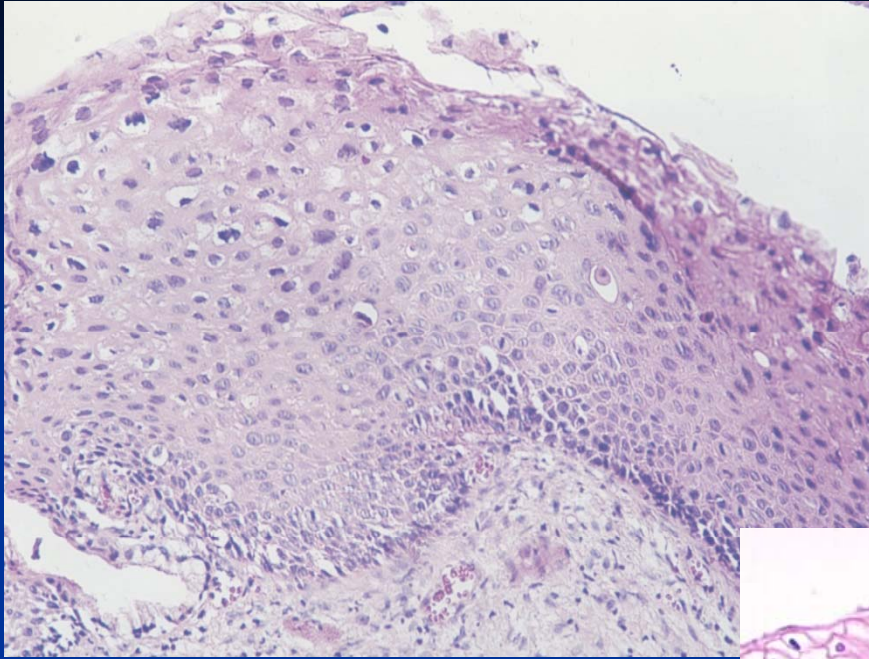

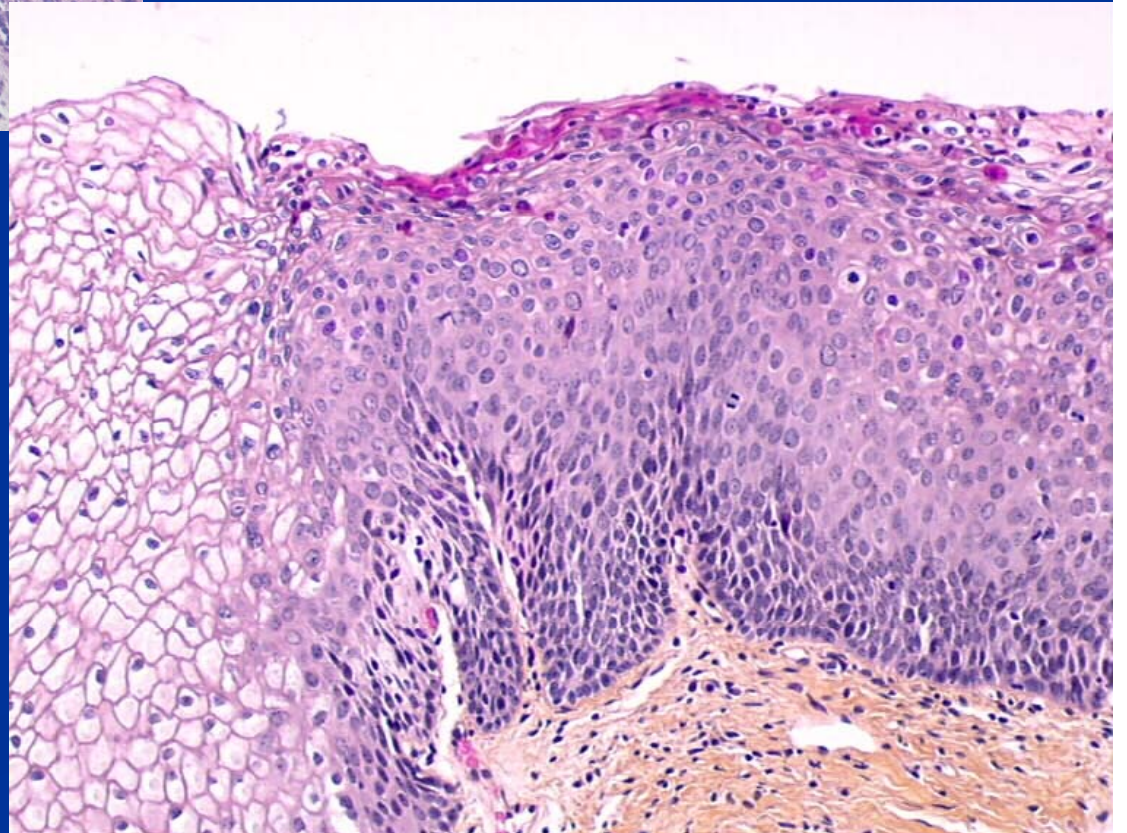

TUMORILE MALIGNNE: CARCINOMUL SCUAMOS







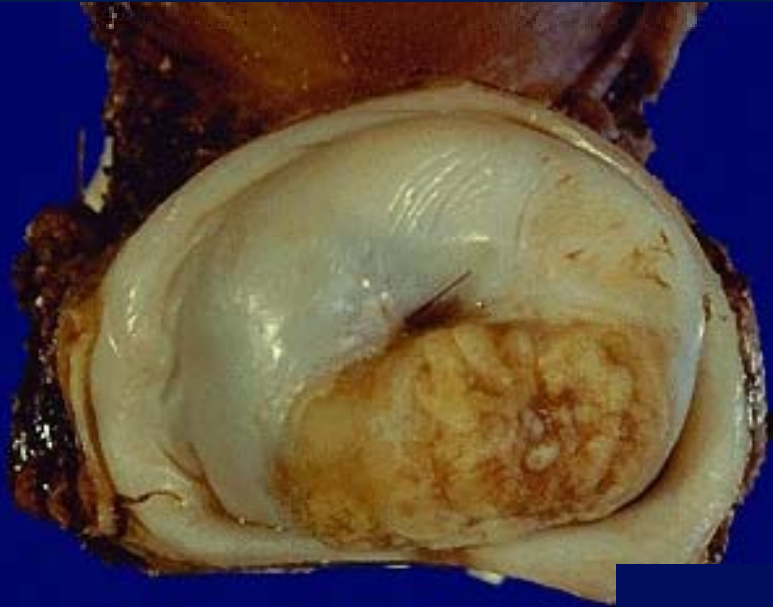

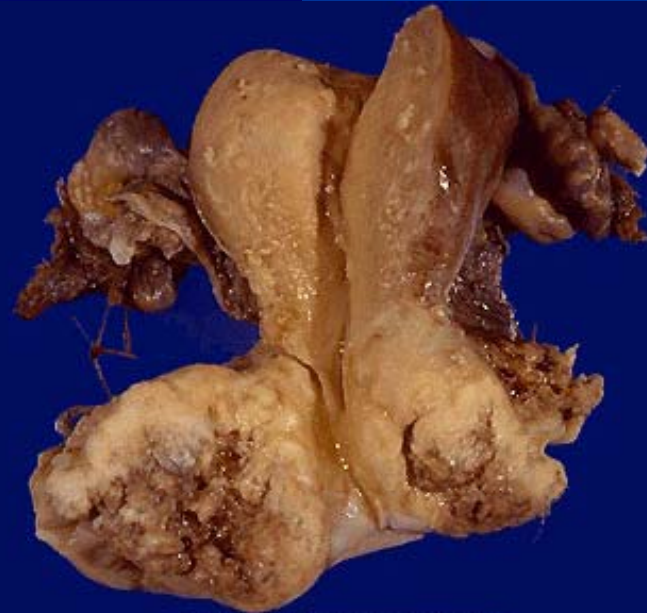

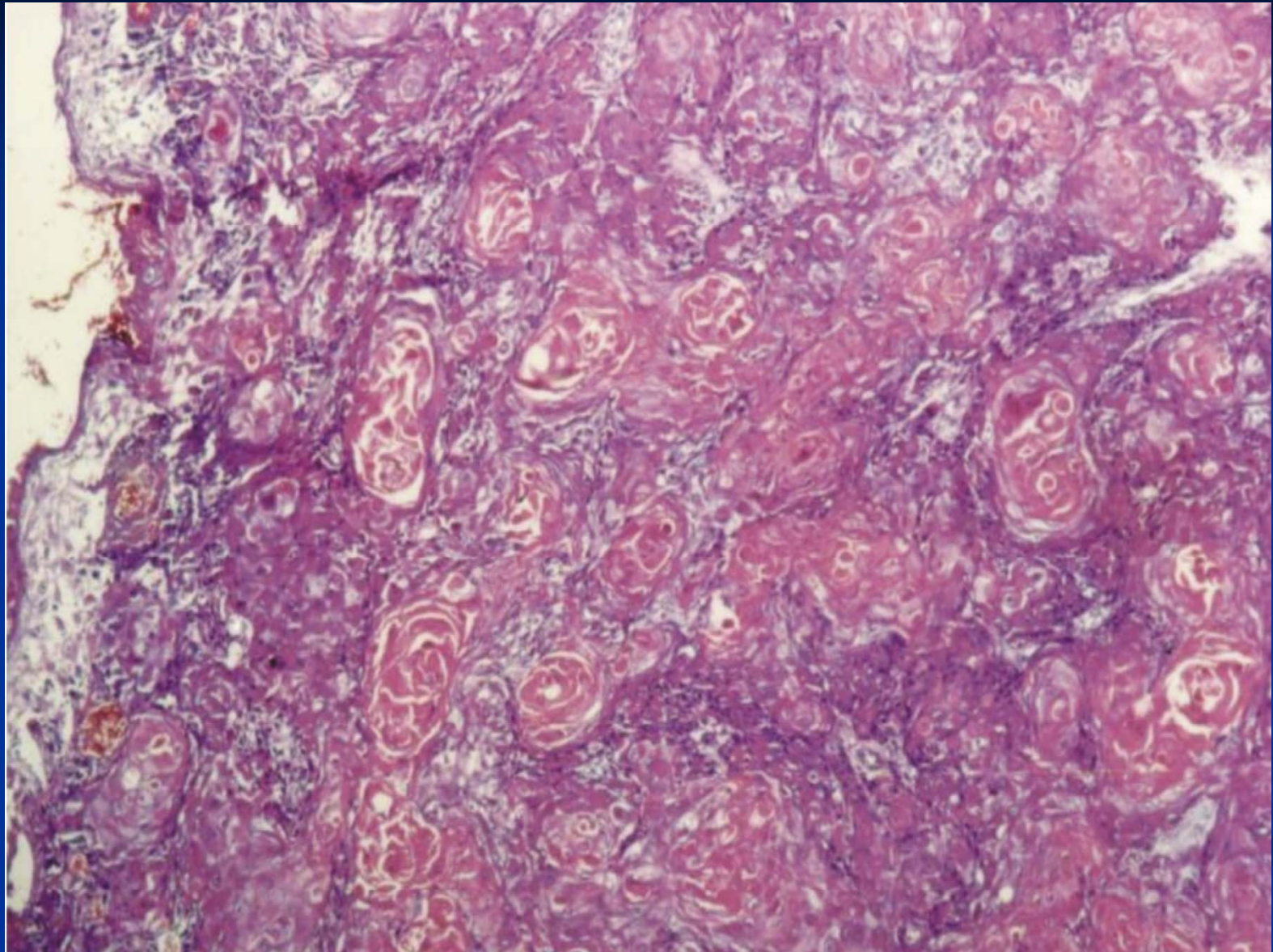

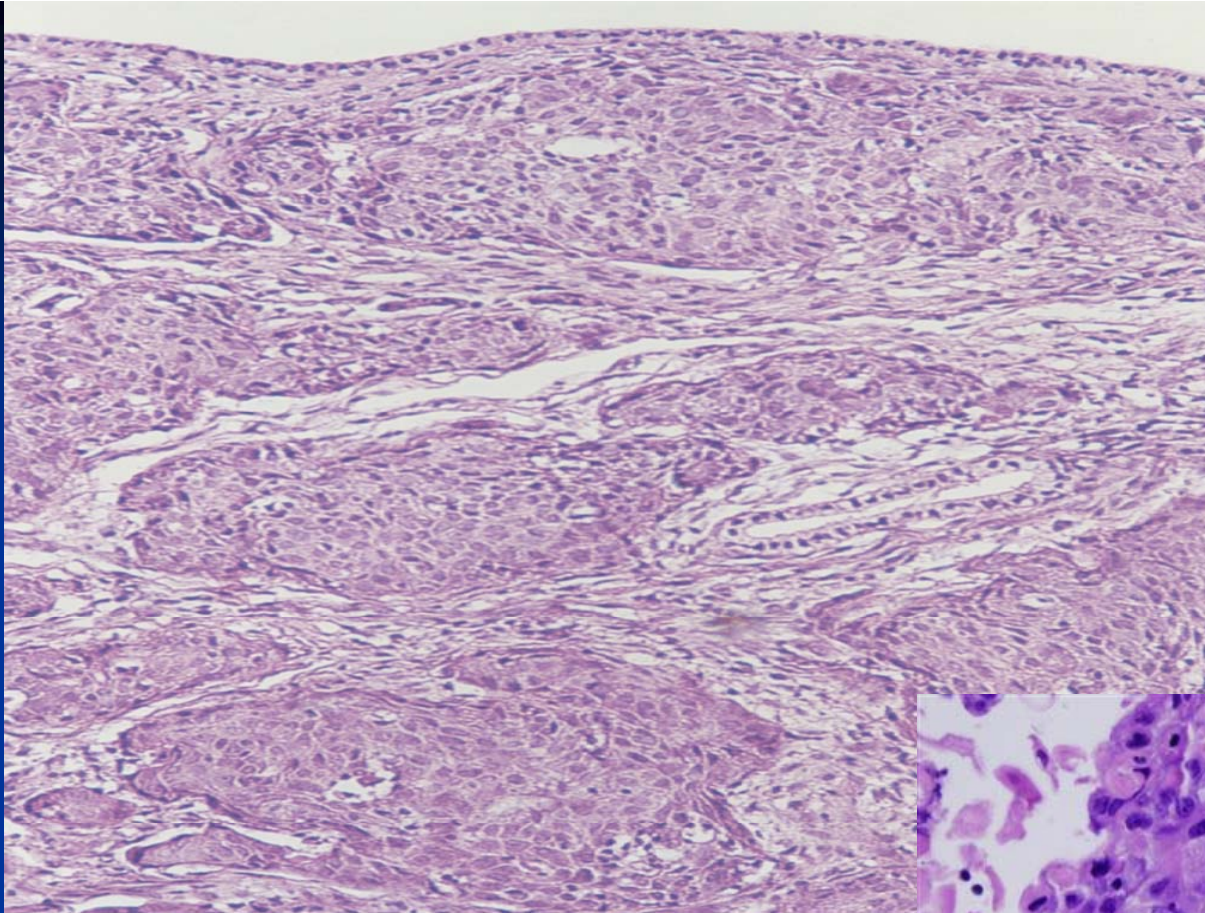

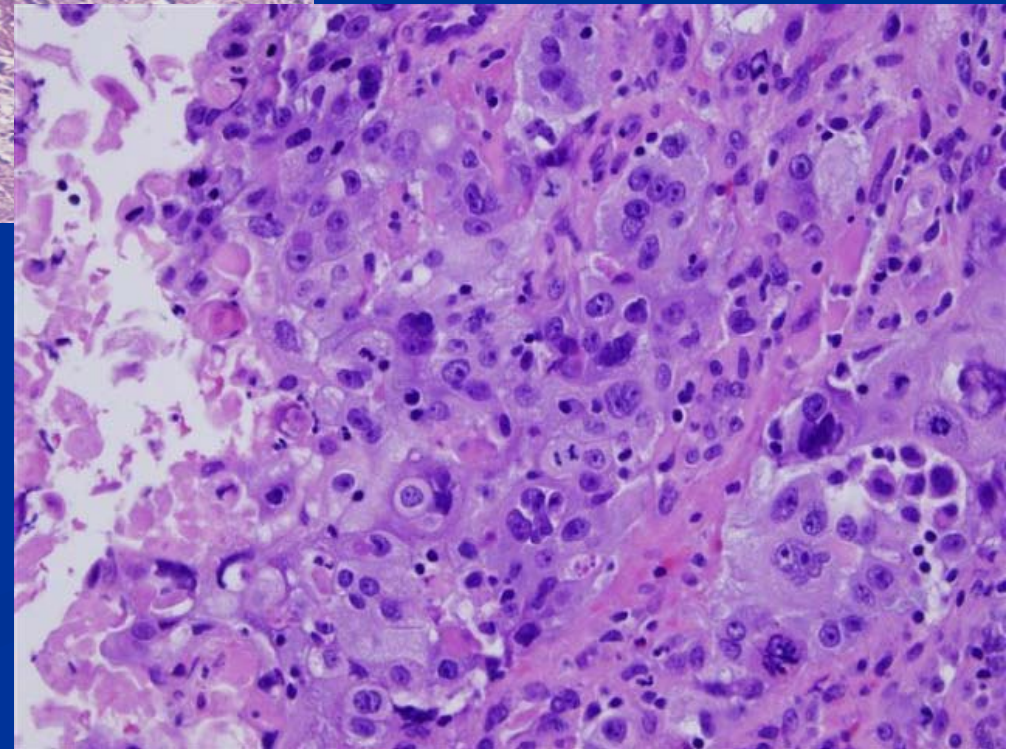

PATOLOGIA APARATULUI GENITAL FEMININ

I. PATOLOGIA UTERULUI

II. PATOLOGIA OVARELOR

III. PATOLOGIA GLANDEI MAMARE

I.B. PATOLOGIA CORPULUI UTERIN

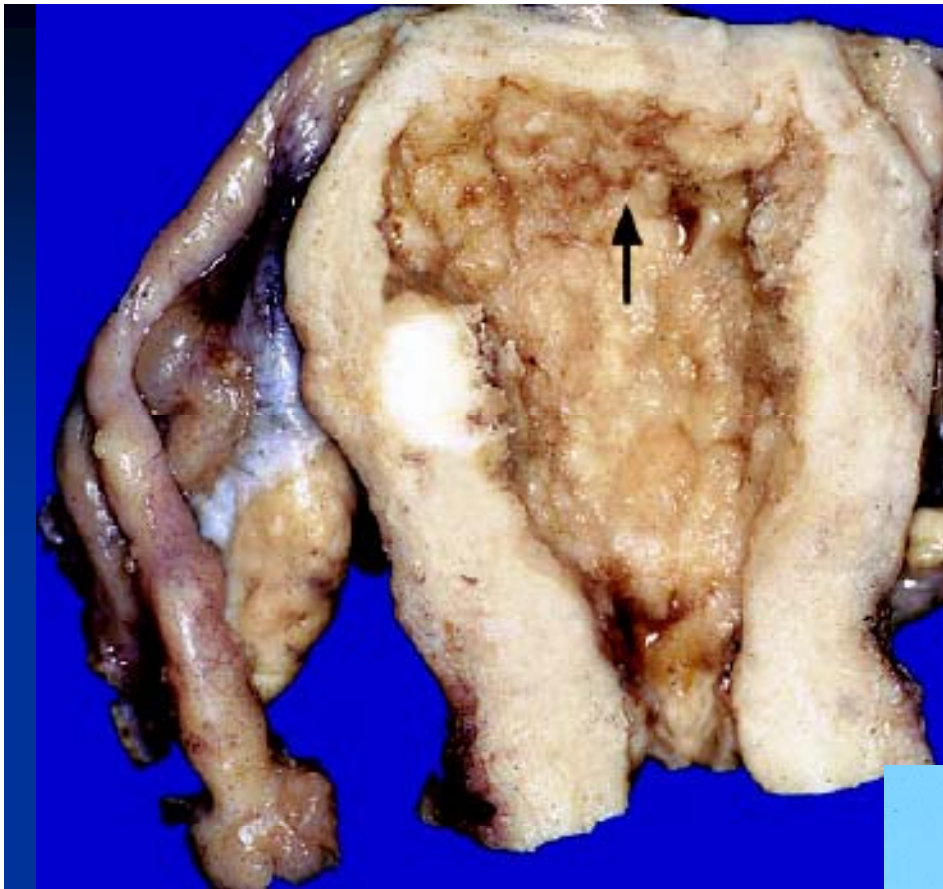

HIPERPLAZIE ENDOMETRIALA

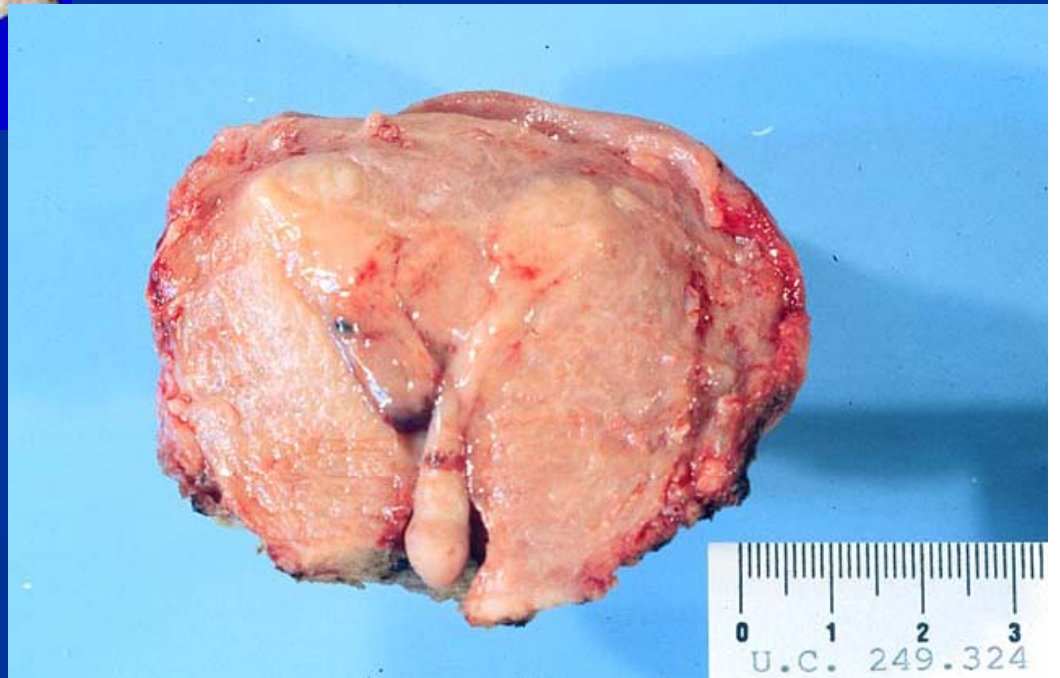

HIPERPLAZIE ENDOMETRIALA FARA ATIPII

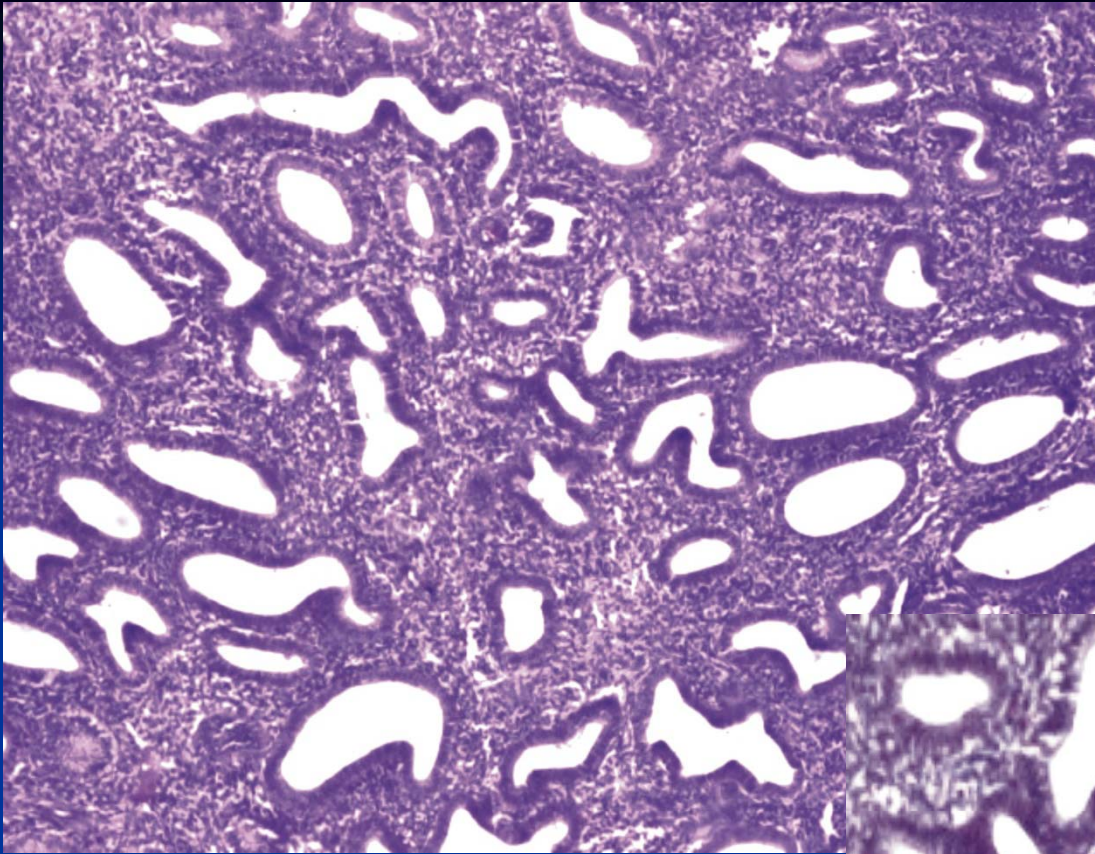

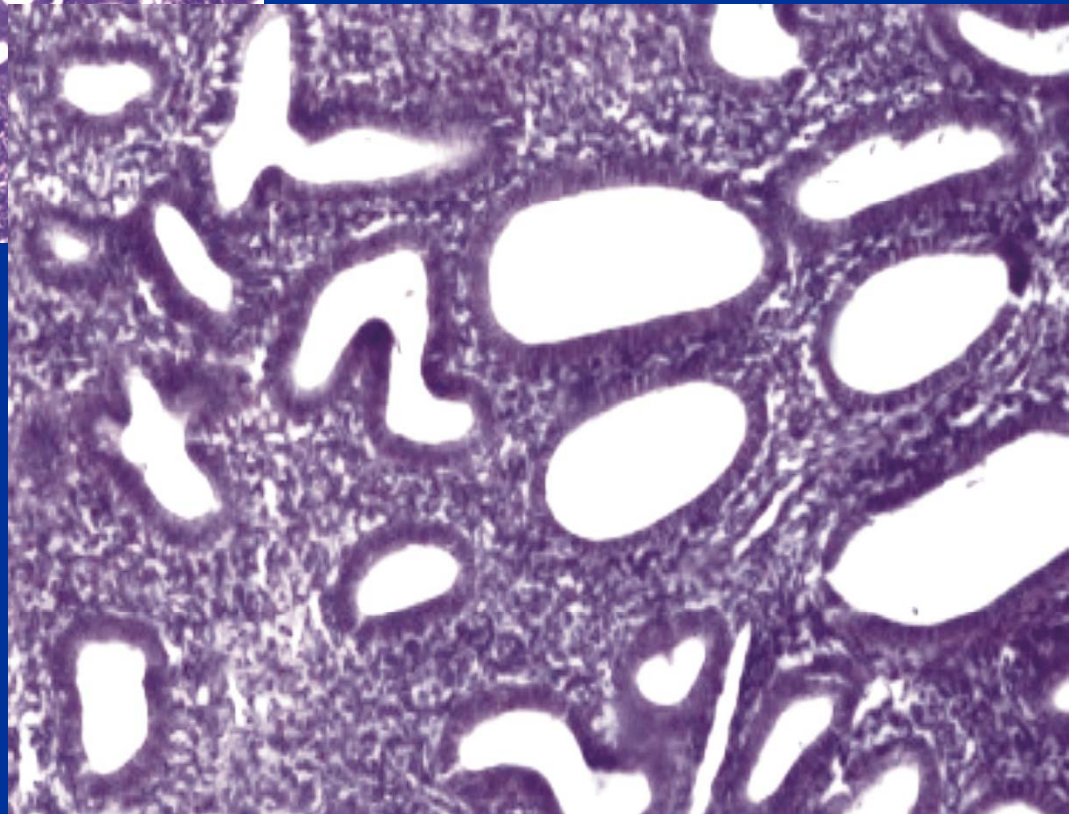

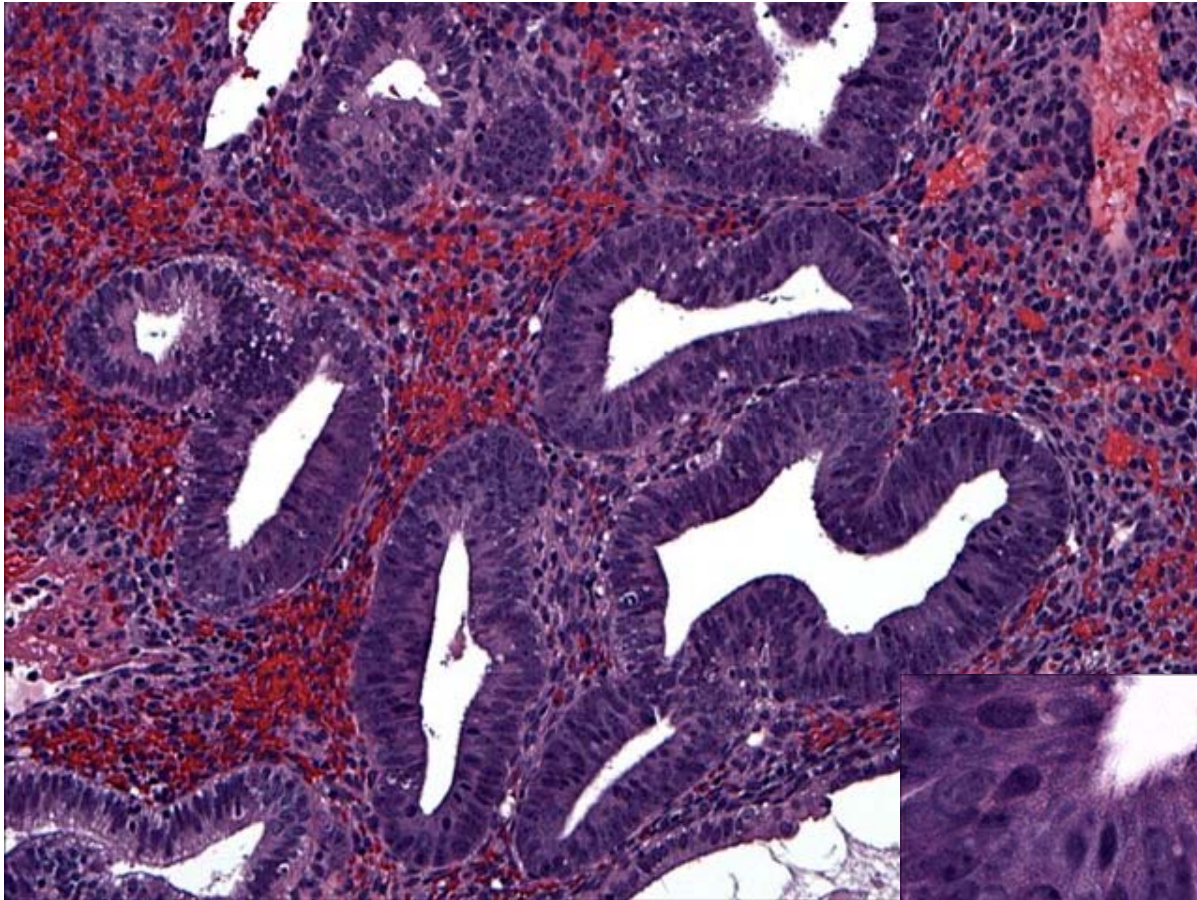

HIPERPLAZIE ENDOMETRIALA CU ATIPII

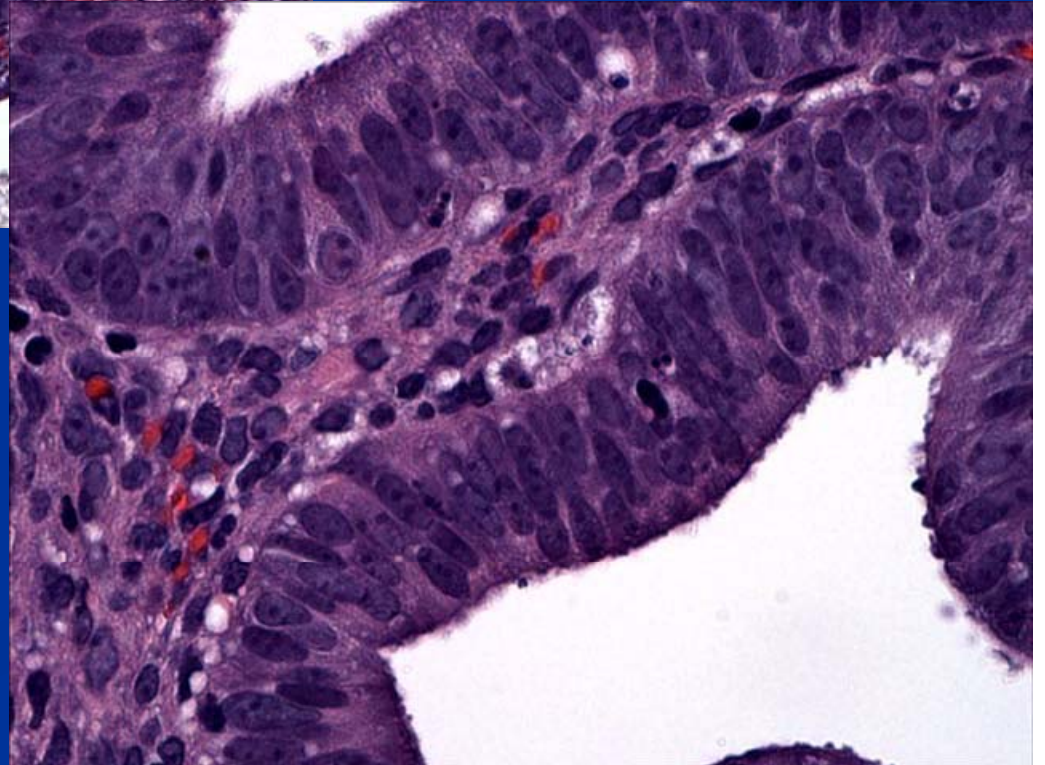

TUMORILE BENIGNE: POLIPII



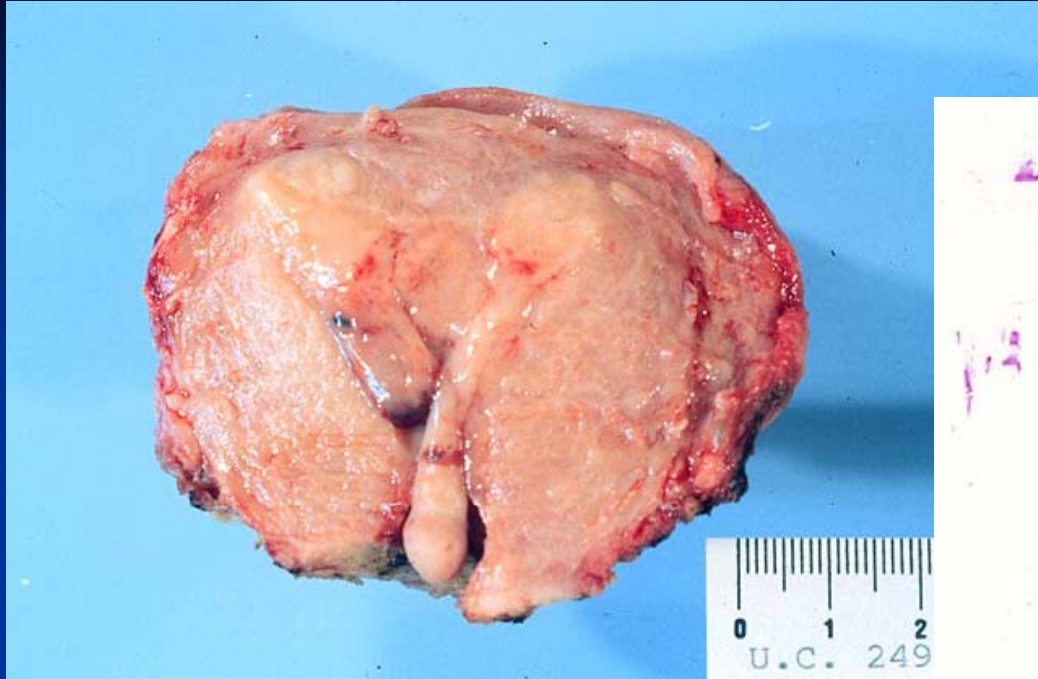

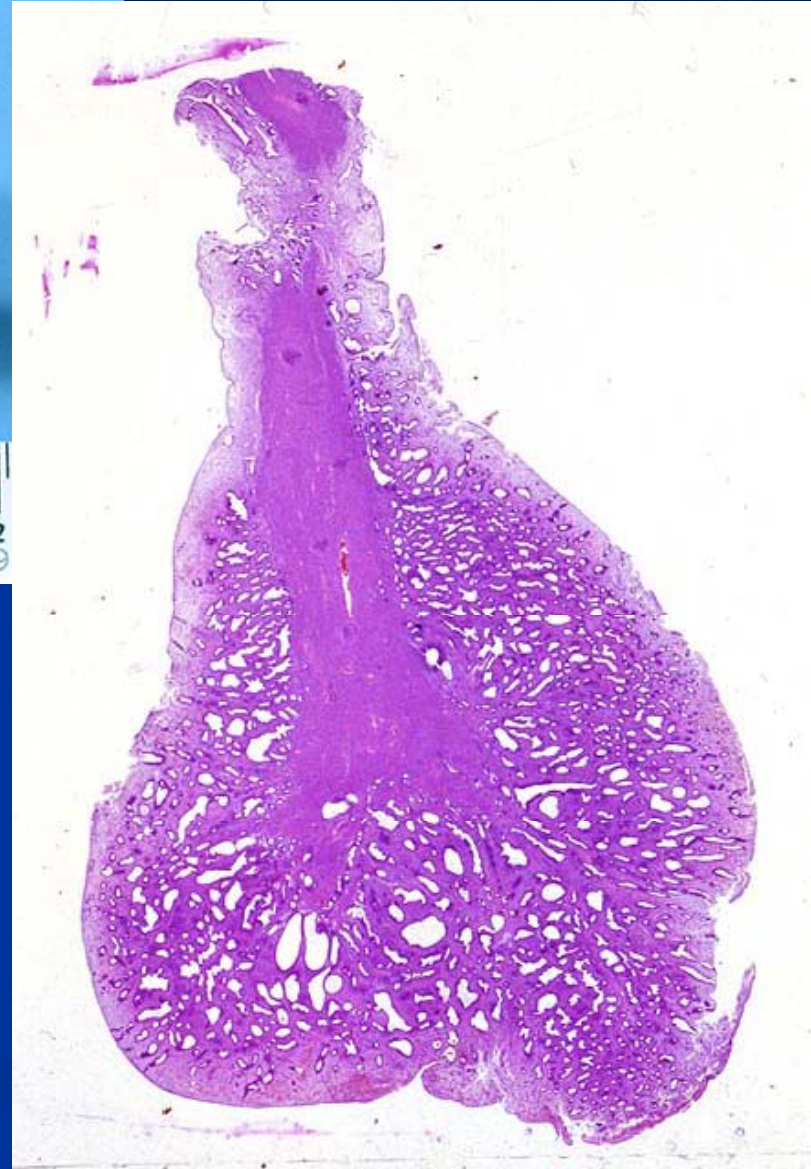

TUMORILE BENIGNE: LEIOMIOMUL





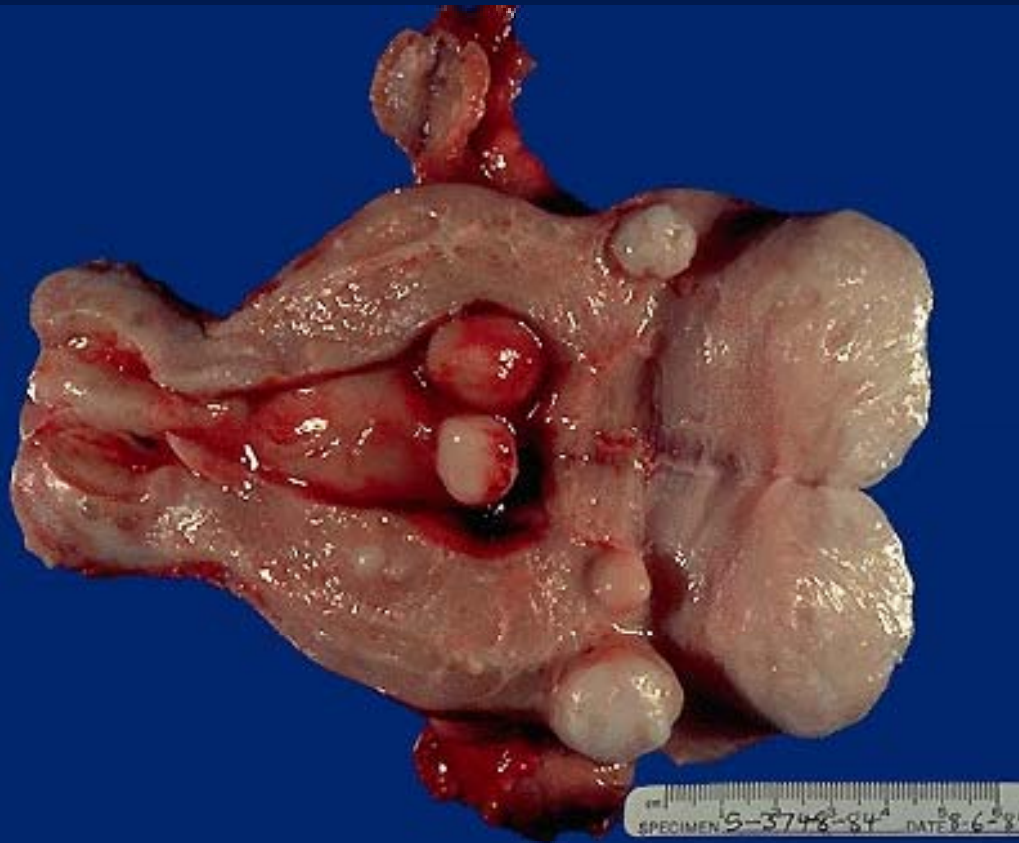

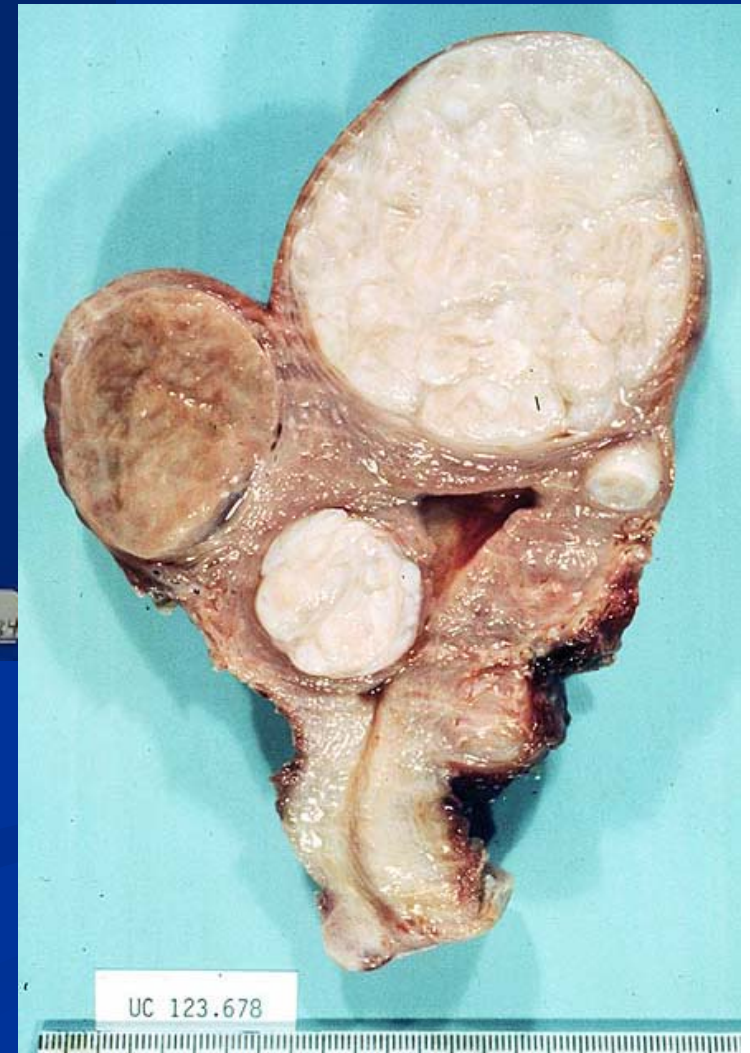

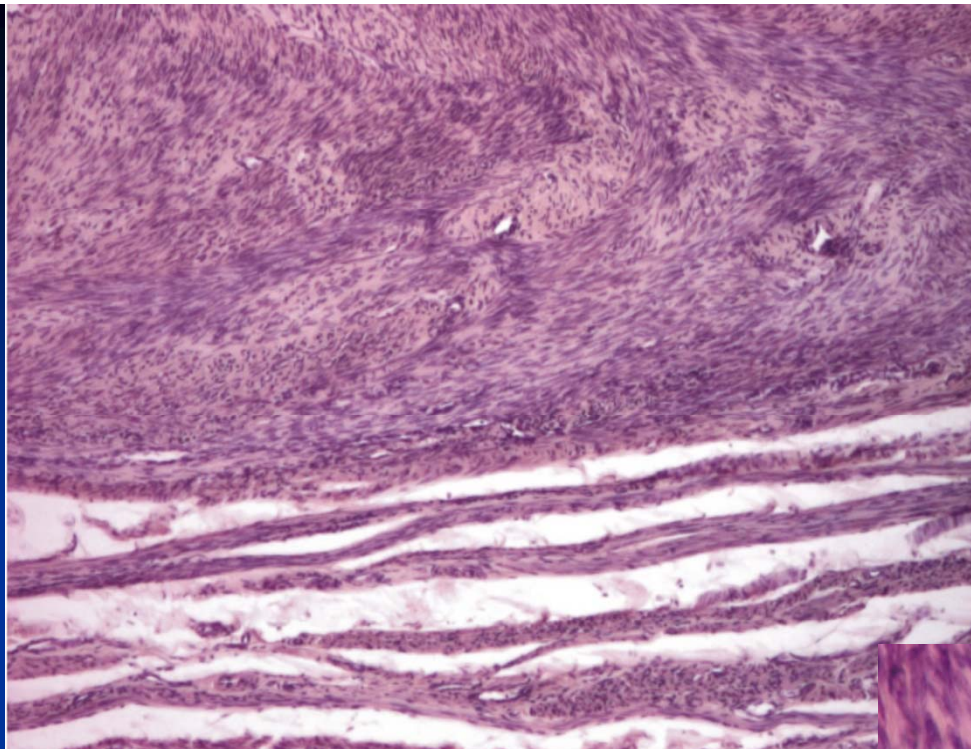

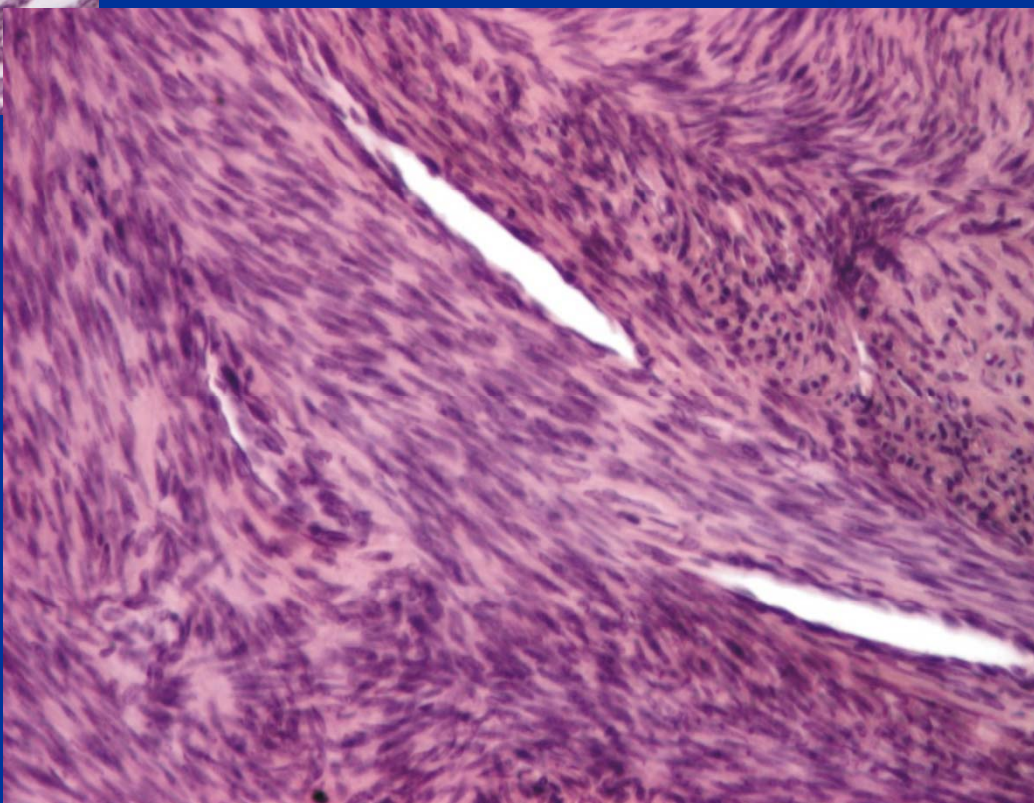

TUMORILE MALIGNNE: CARCINOMUL ENDOMETROID





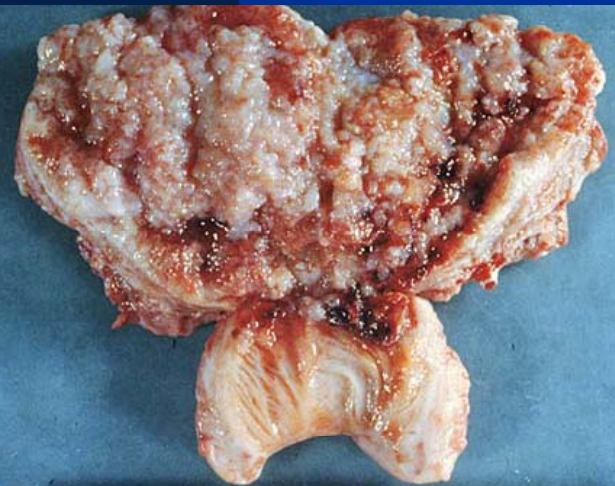

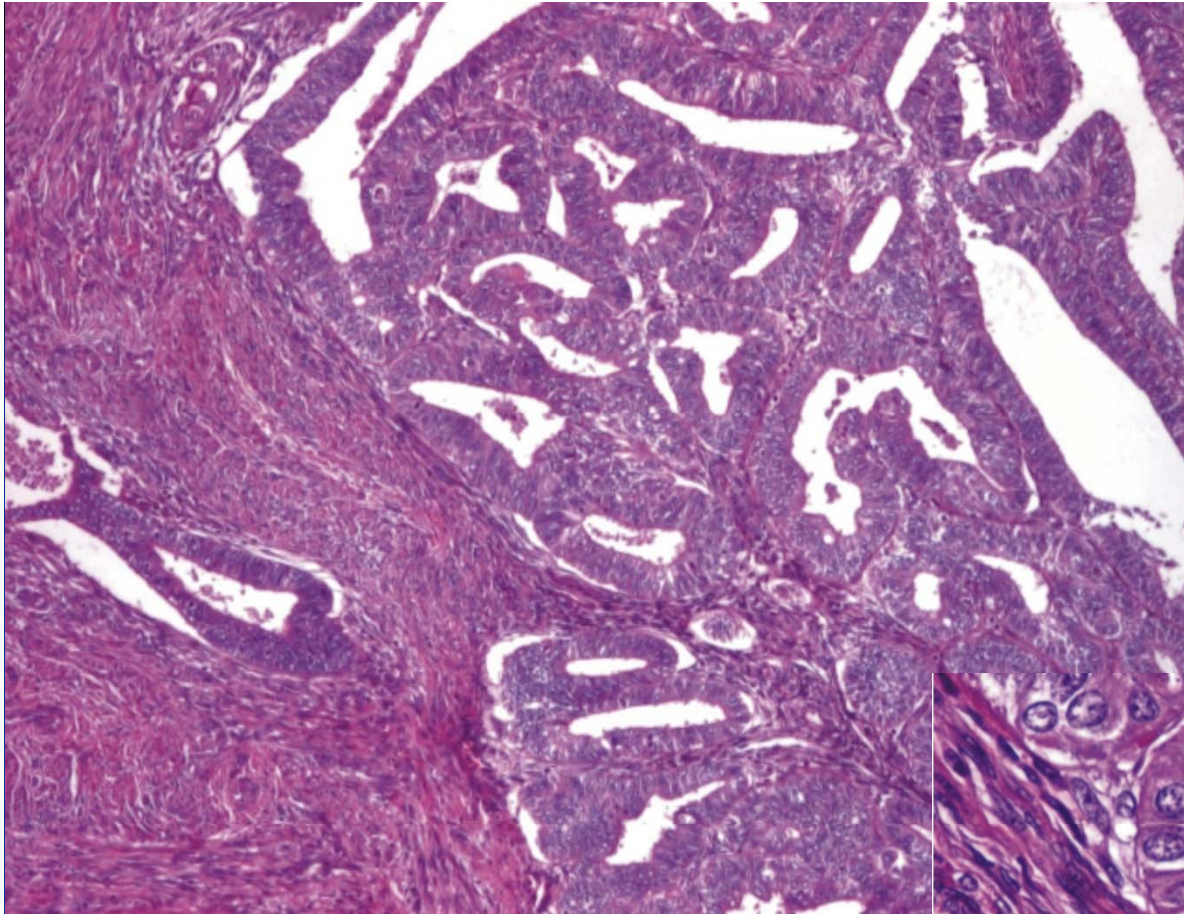

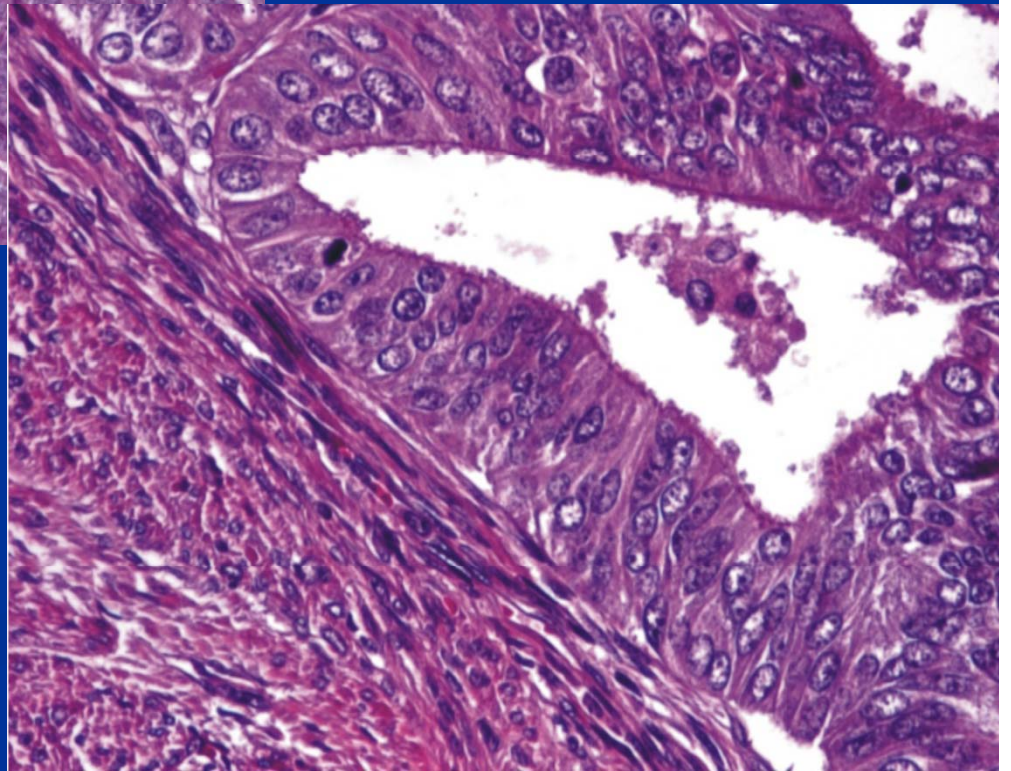

PATOLOGIA SALPINGELUI

SALPINGITE



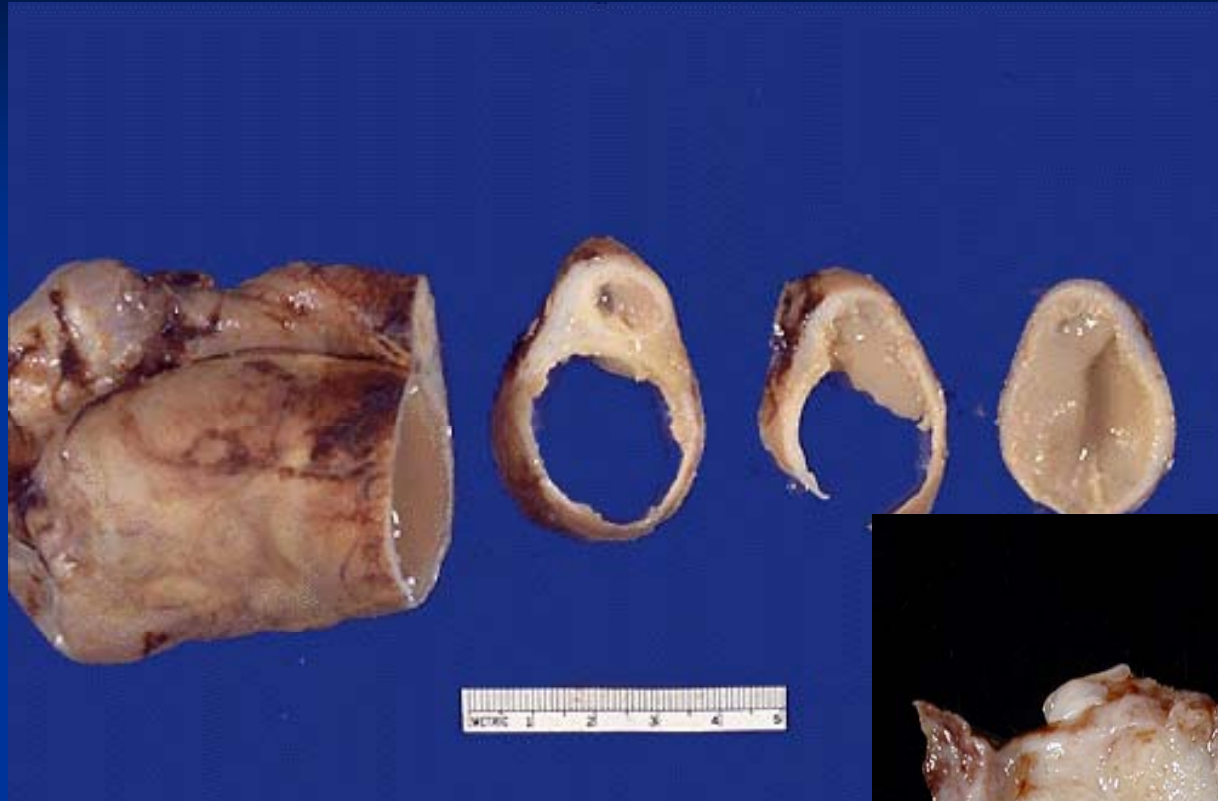

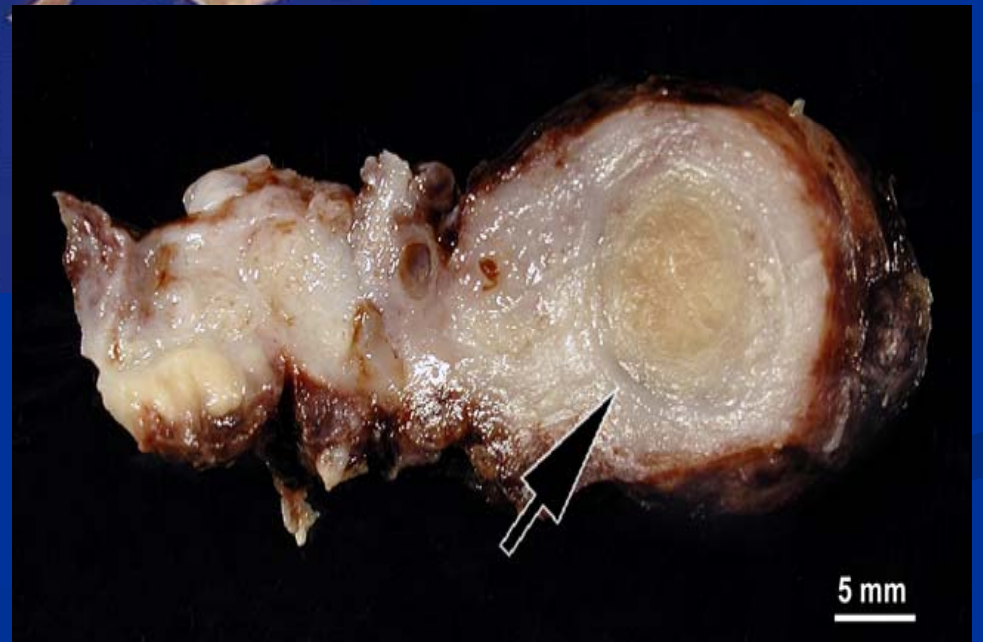

ADENOCARCINOM SALPINGIAN

