



PATOLOGIA APARATULUI GENITAL MASCULIN

PATOLOGIA TESTICULULUI SI EPIDIDIMULUI

LEZIUNI INFLAMATORII

▶ ORHIEPIDIDIMITELE ACUTE

- ▶ GONOCOCICĂ
- ▶ URLIANĂ

▶ ORHIEPIDIDIMITELE CRONICE

- ▶ NESPECIFICE
- ▶ SPECIFICE: TBC



ORHIEPIDIDIMITELE ACUTE



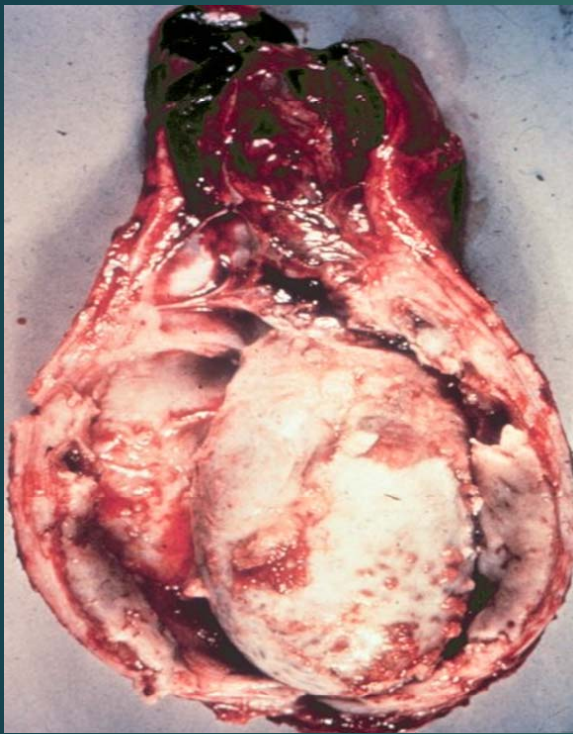

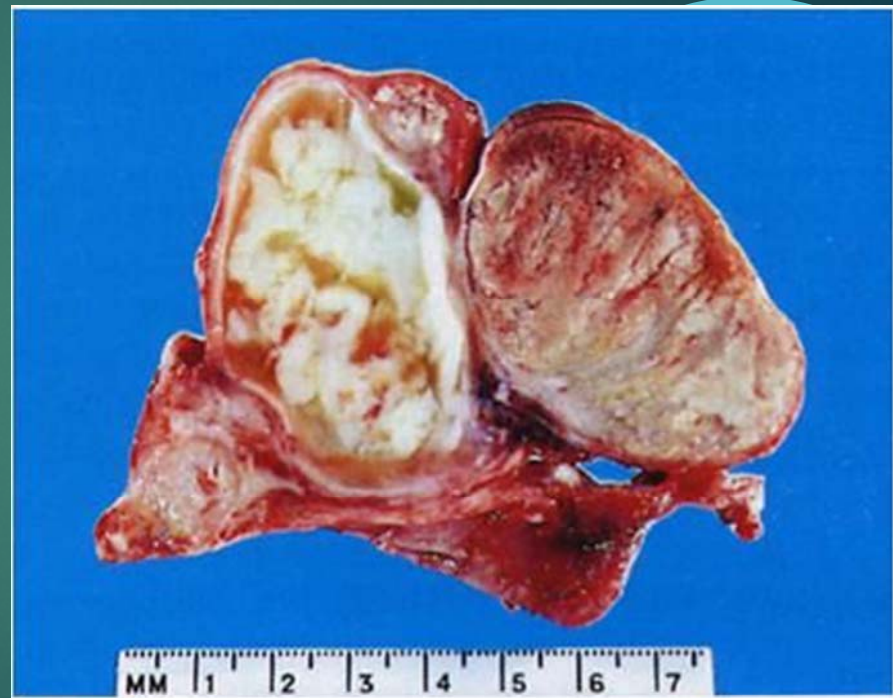

Qiao's Pathology



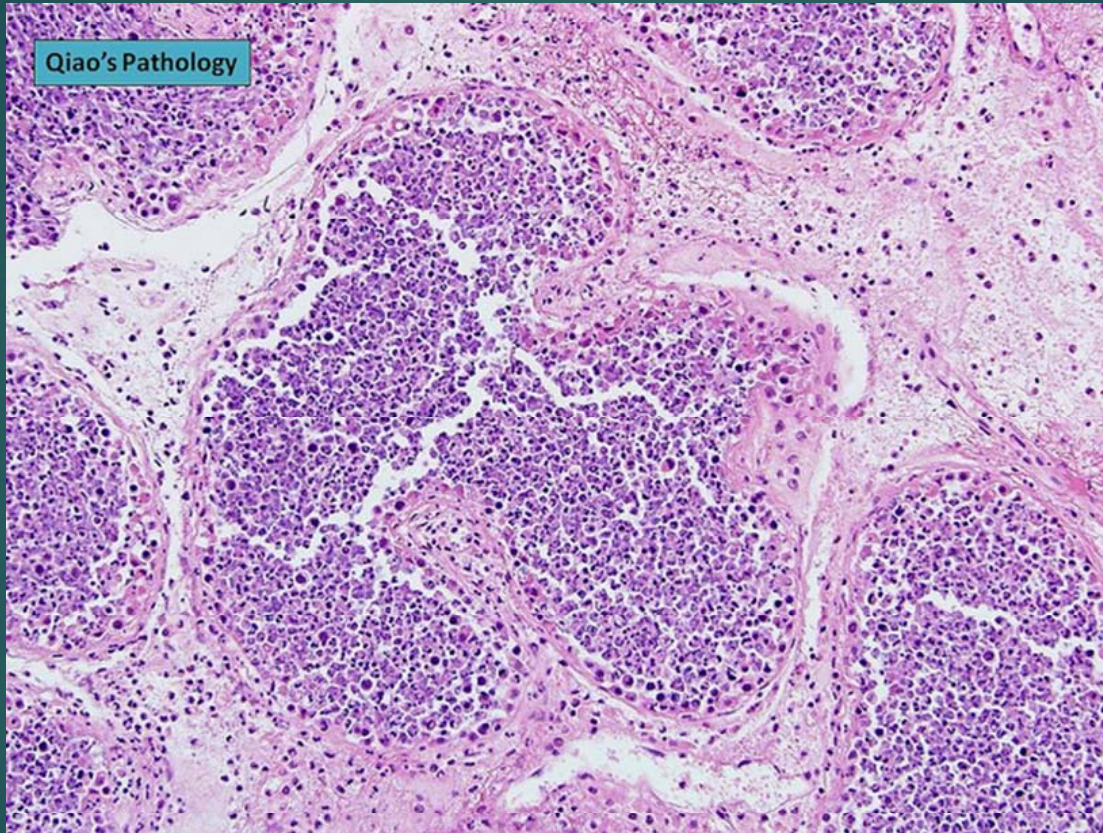

ORHIEPIDIDIMITELE CRONICE NESPECIFICE



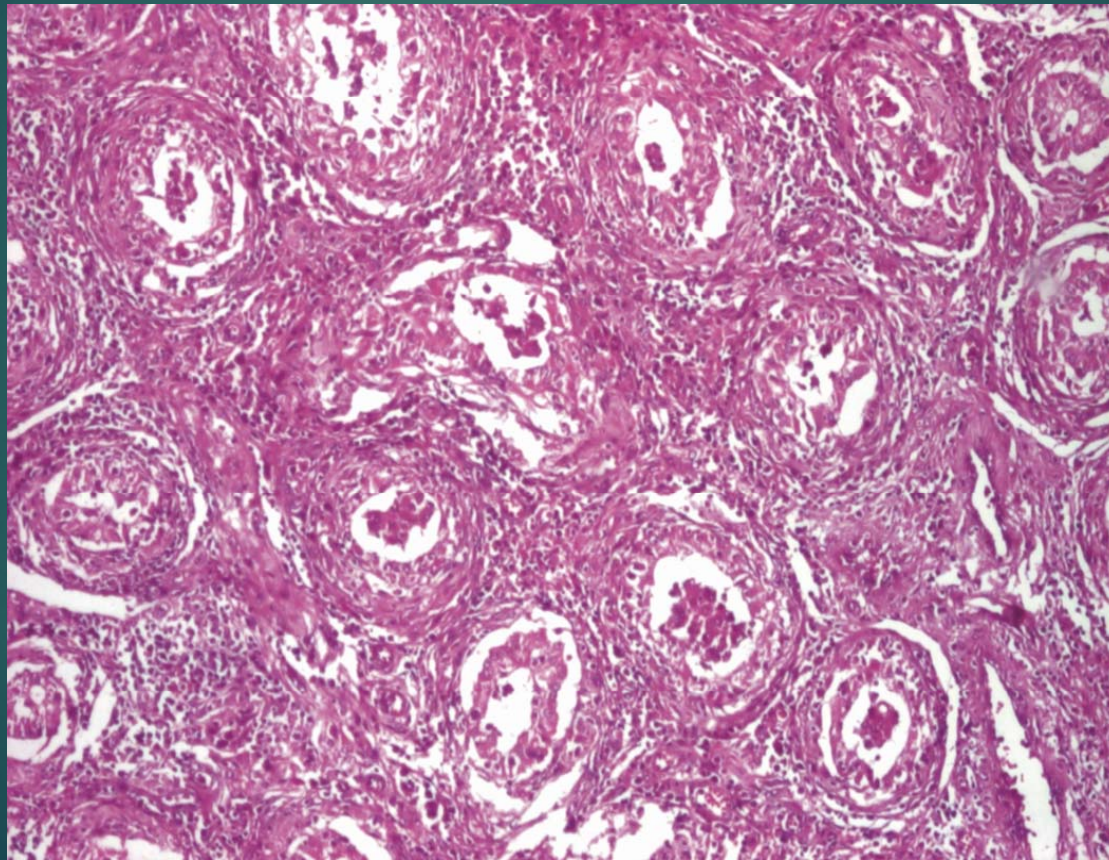

LEZIUNILE TUMORALE

- ▶ TUMORI GERMINALE
 - ▶ SEMINOM
 - ▶ CARCINOM EMBRIONAR
 - ▶ CORIOCARCINOM
 - ▶ TUMORA DE SAC YOLK
 - ▶ TERATOAME
- ▶ TUMORI ALE CORDOANELOR SEXUALE SI STROMALE
 - ▶ TUMORI CU CELULE LEYDING
 - ▶ TUMORI CU CELULE SERTOLI
 - ▶ TUMORI CU CELULE DE GRANULOASĂ ȘI TECAL
- ▶ LIMFOAME
- ▶ TUMORI METASTATICE

▶ TUMORI GERMINALE

- ▶ SEMINOM
 - ▶ CARCINOM EMBRIONAR
 - ▶ CORIOCARCINOM
 - ▶ TUMORA DE SAC YOLK
 - ▶ TERATOAME
- 

SEMINOM



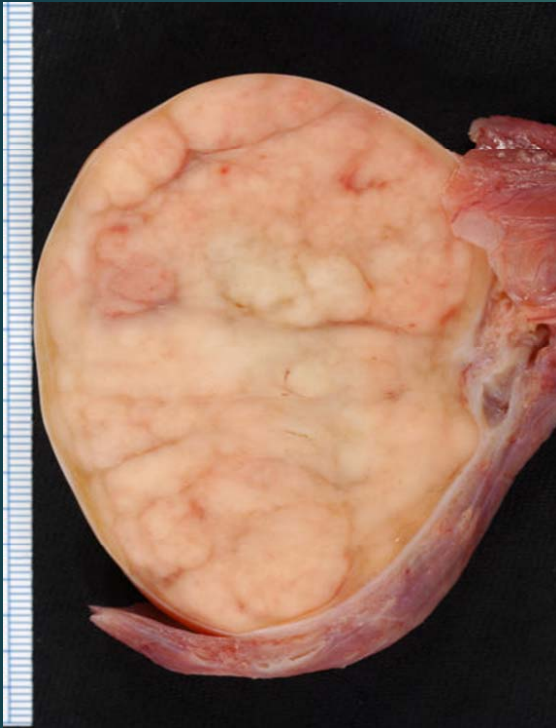

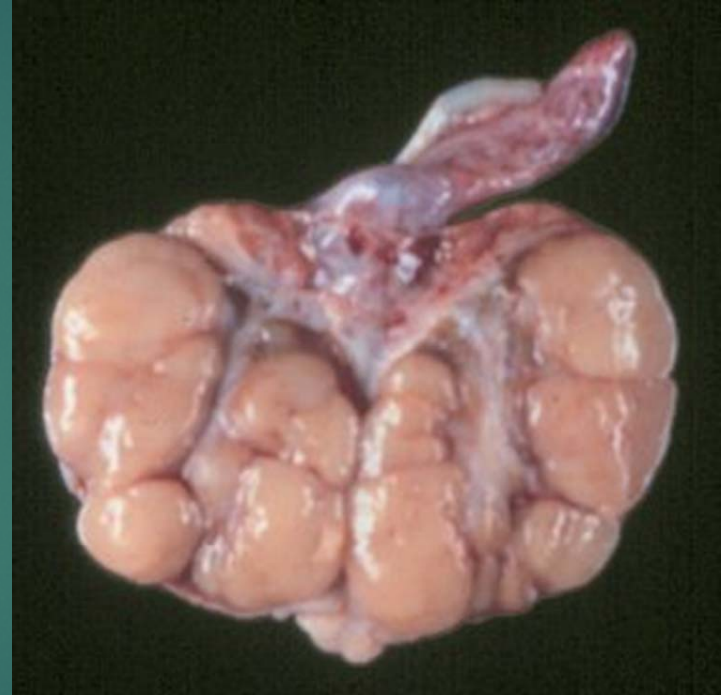

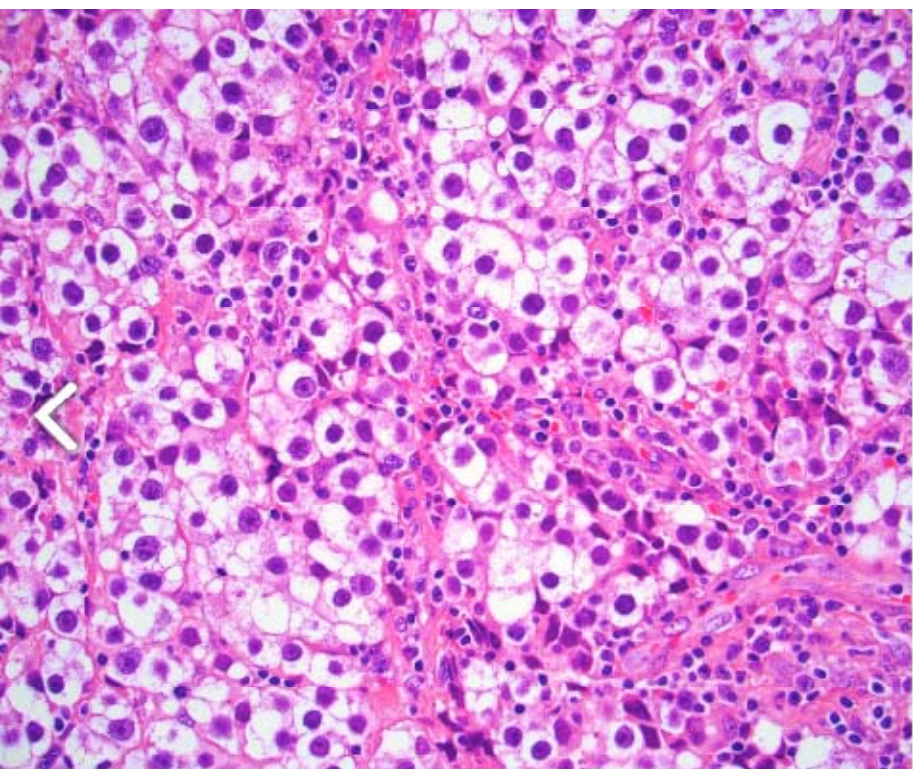

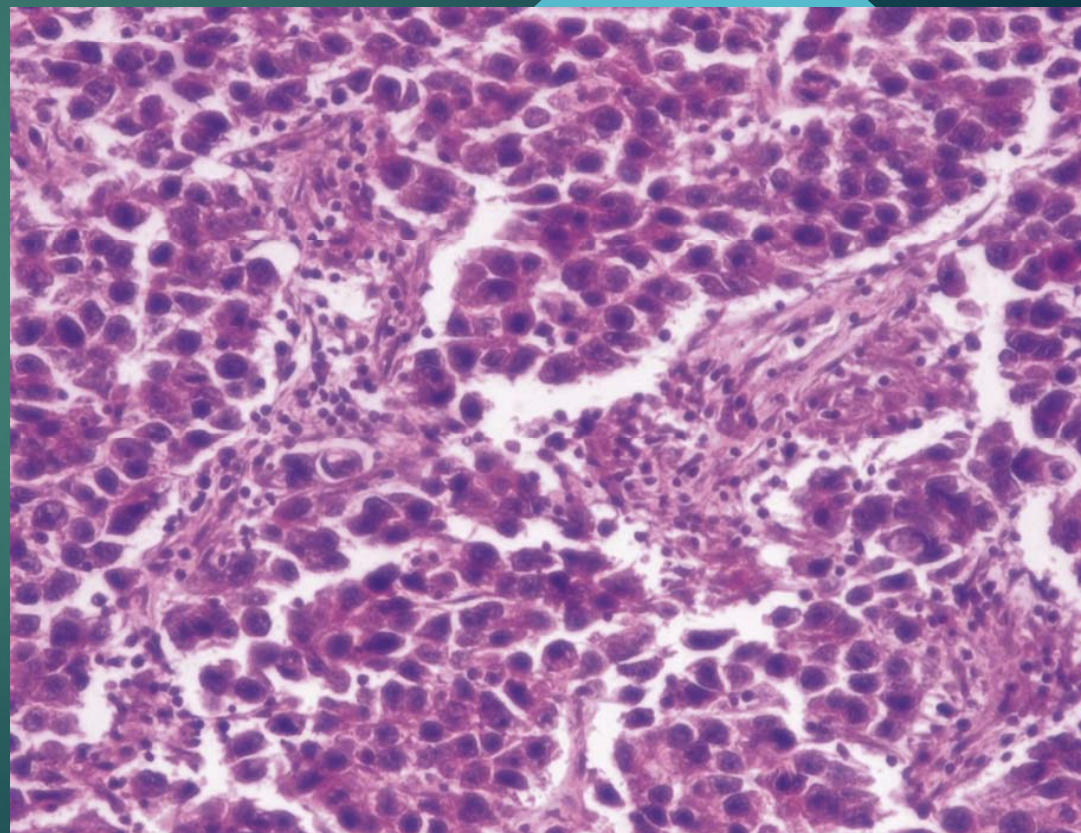

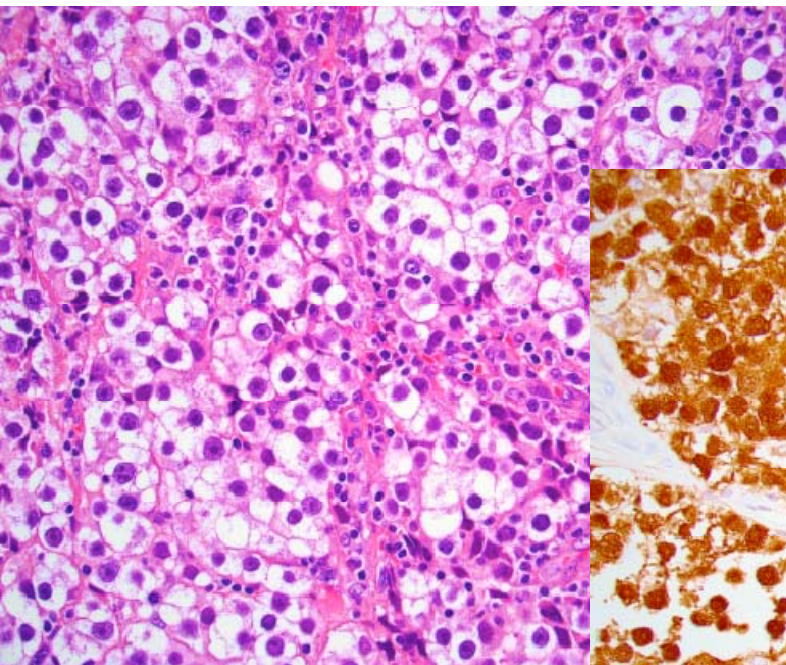

OCT3/4



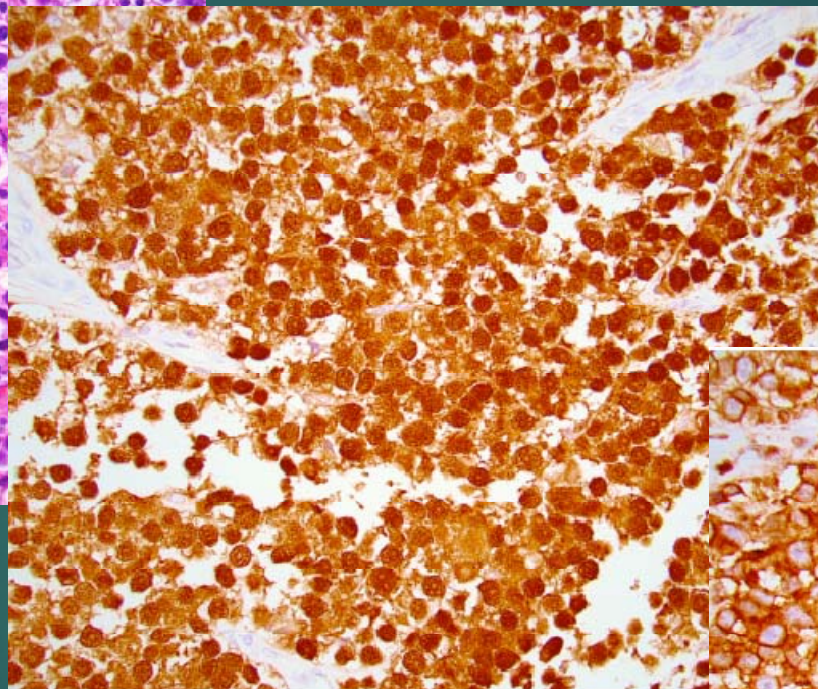

D2-40

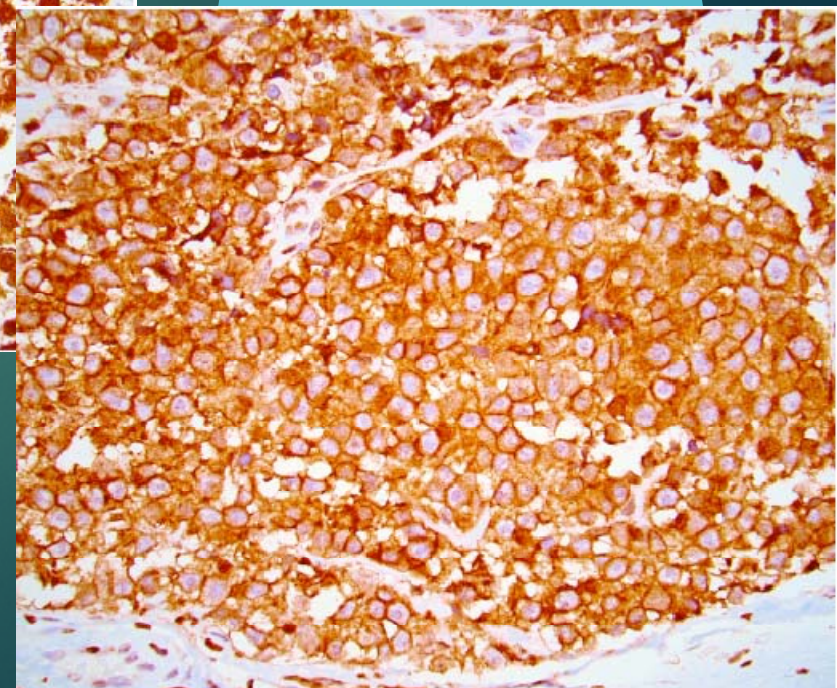

CARCINOM EMBRIONAR



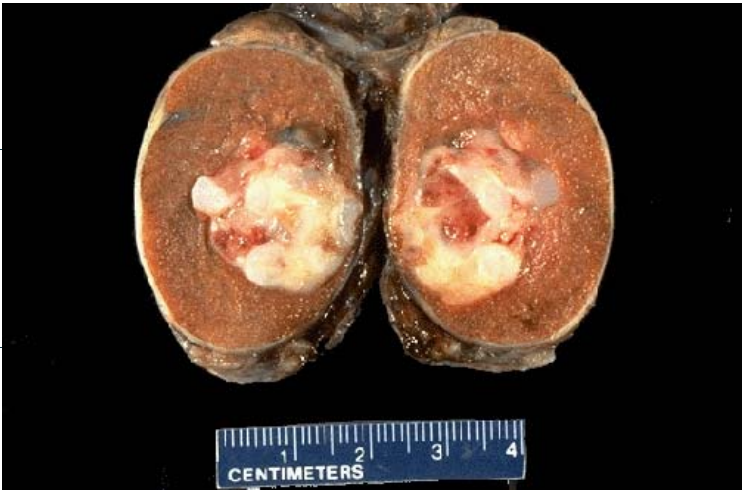

CARCINOM EMBRIONAR ȘI TERATOM



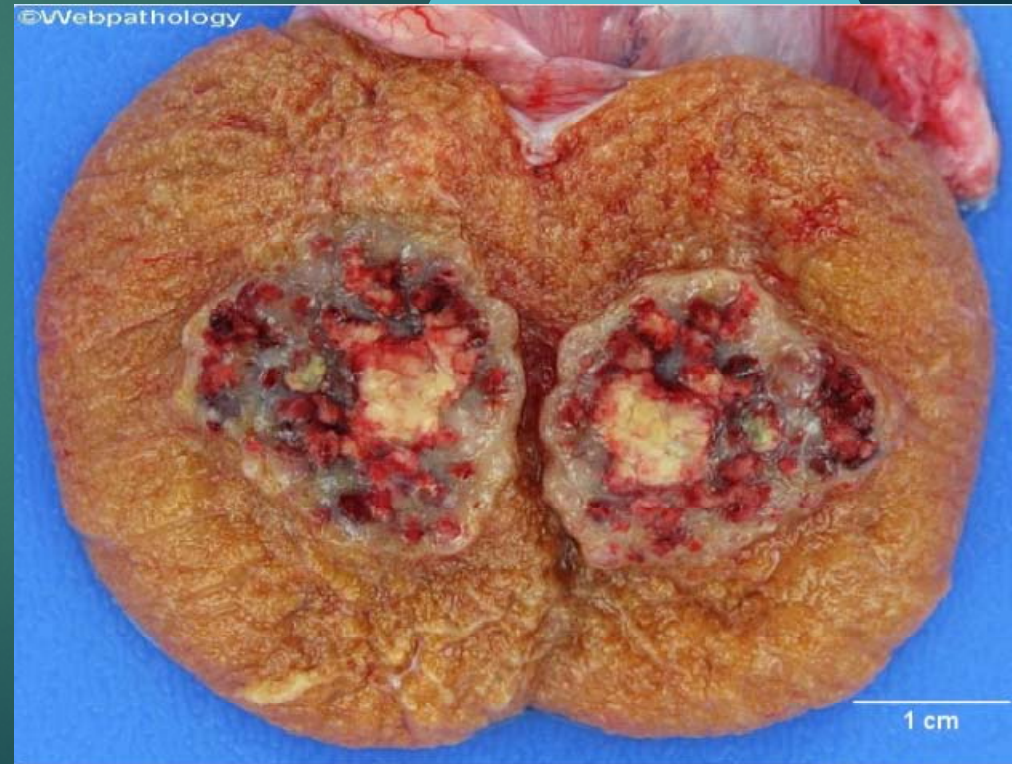

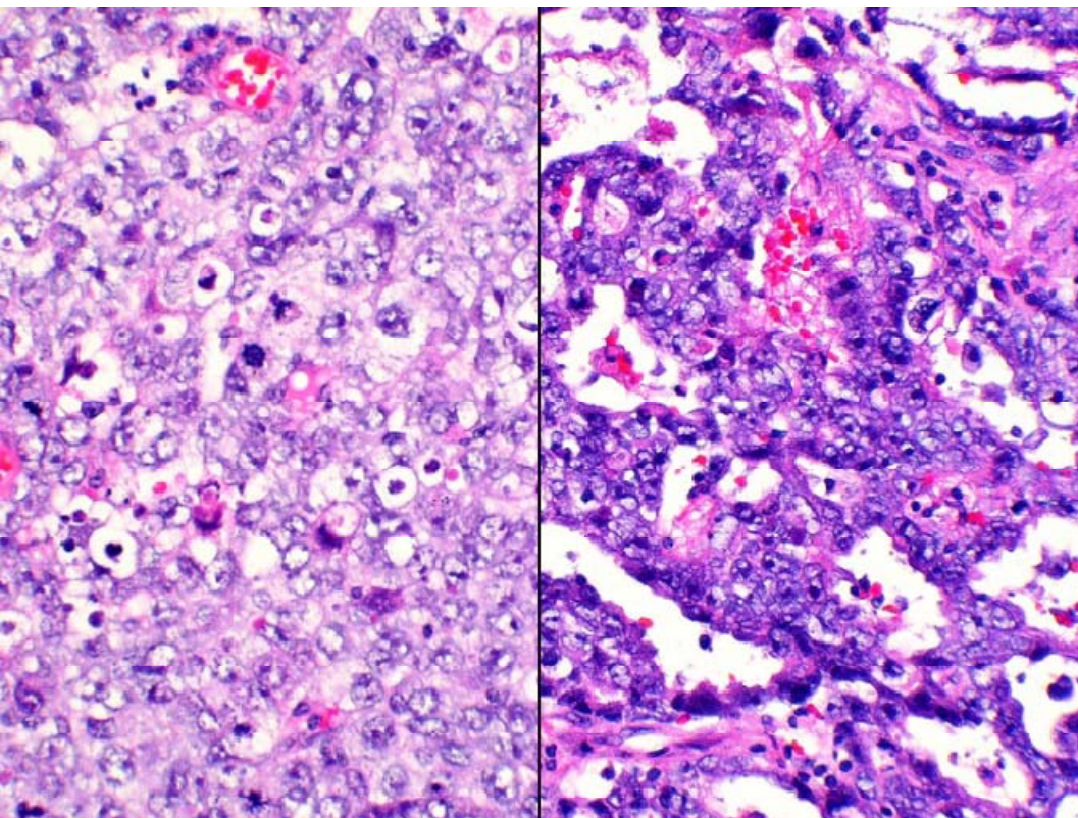

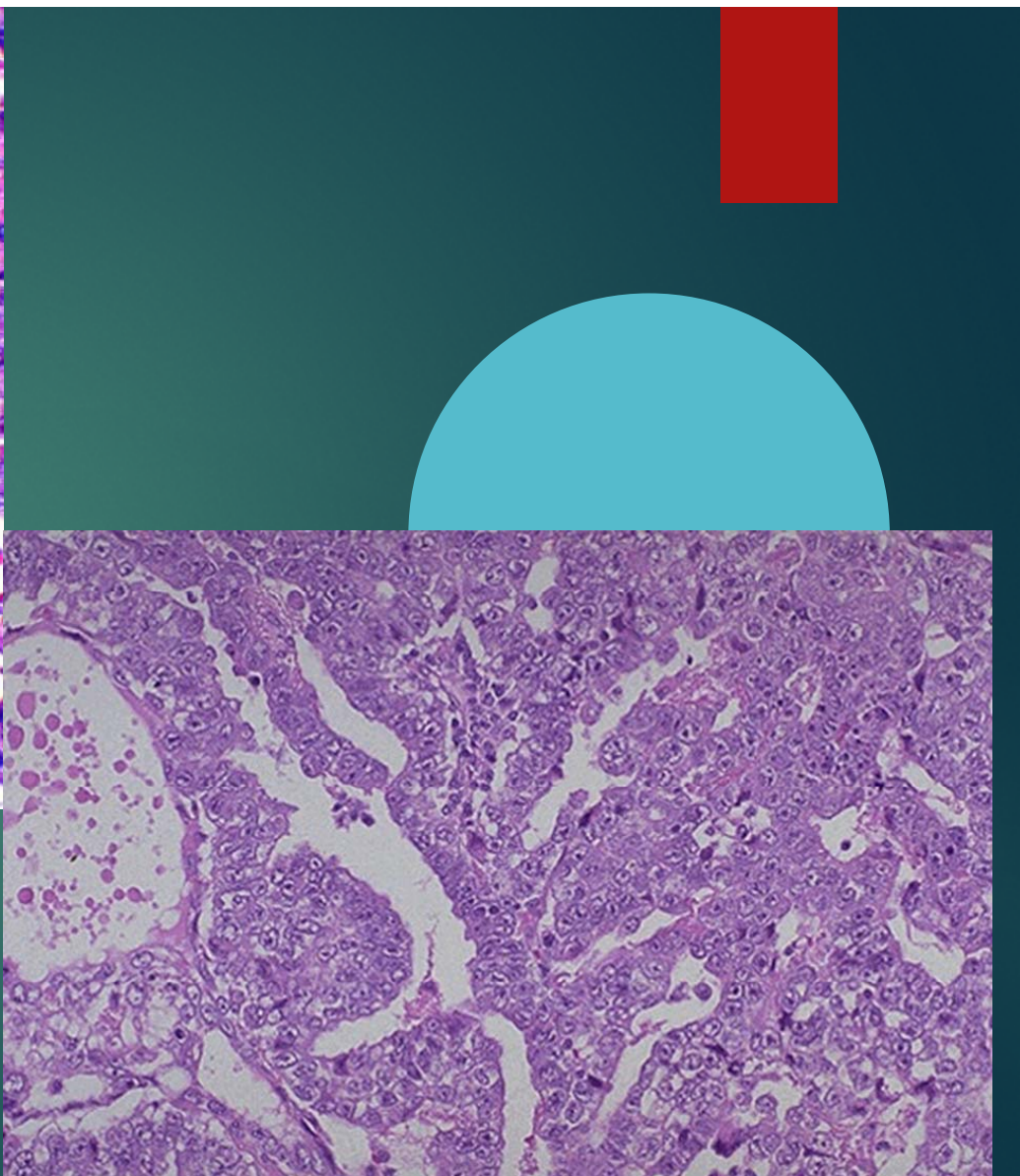

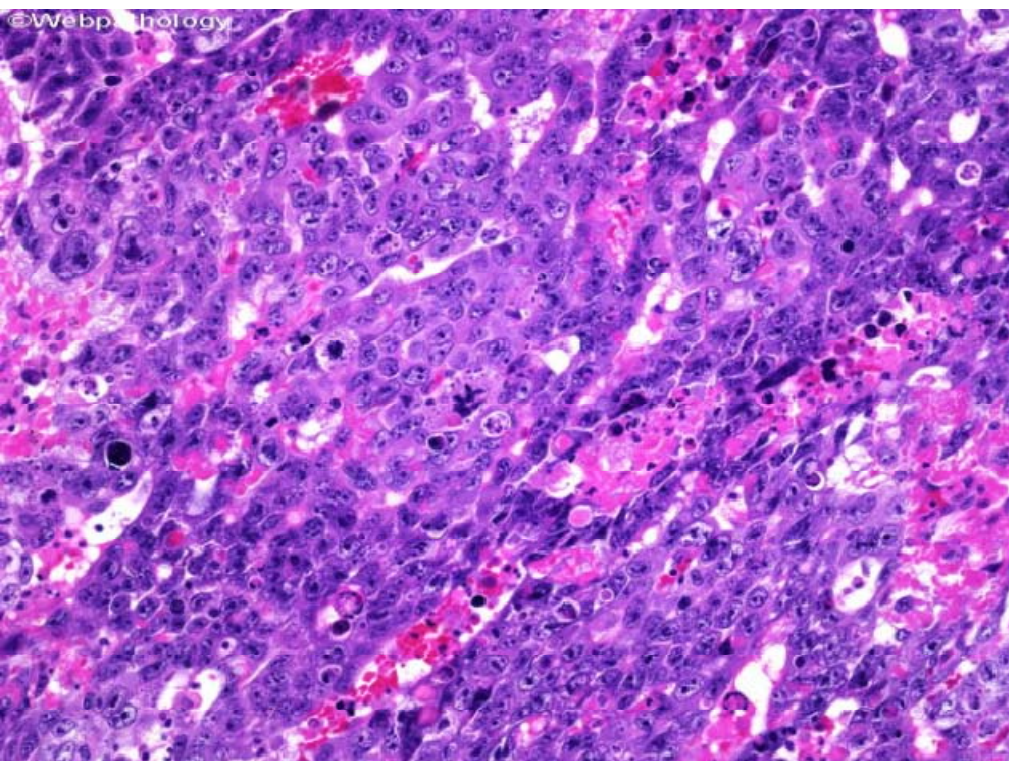

CD30



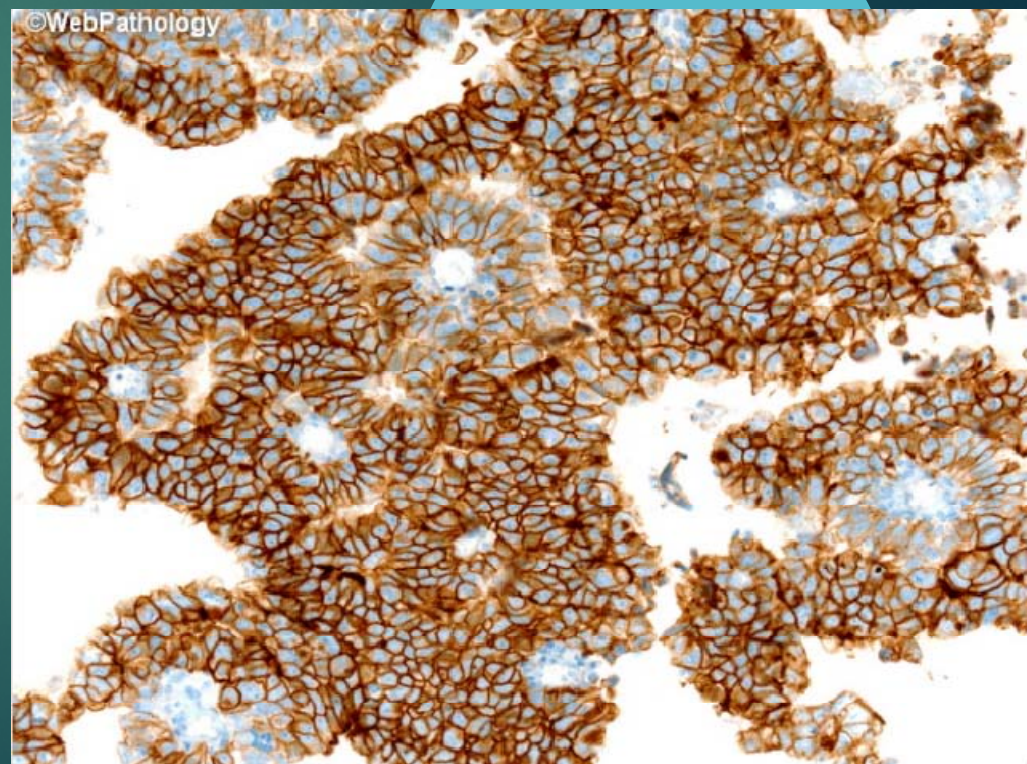

CORIOCARCINOM

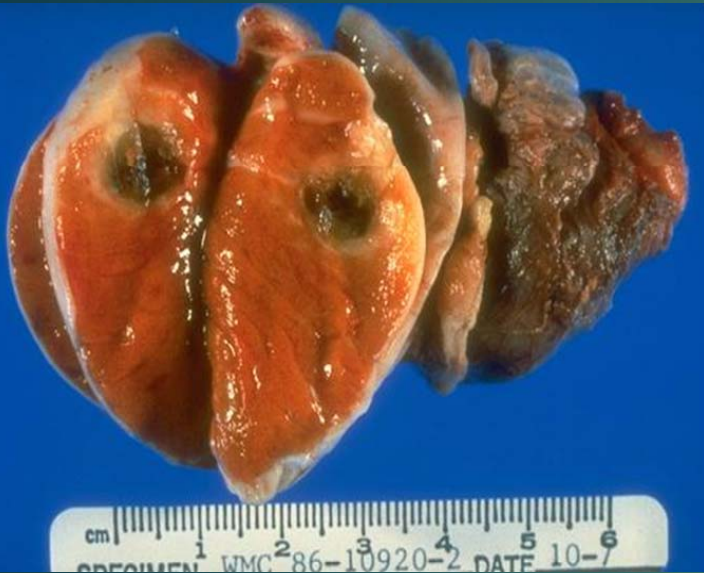

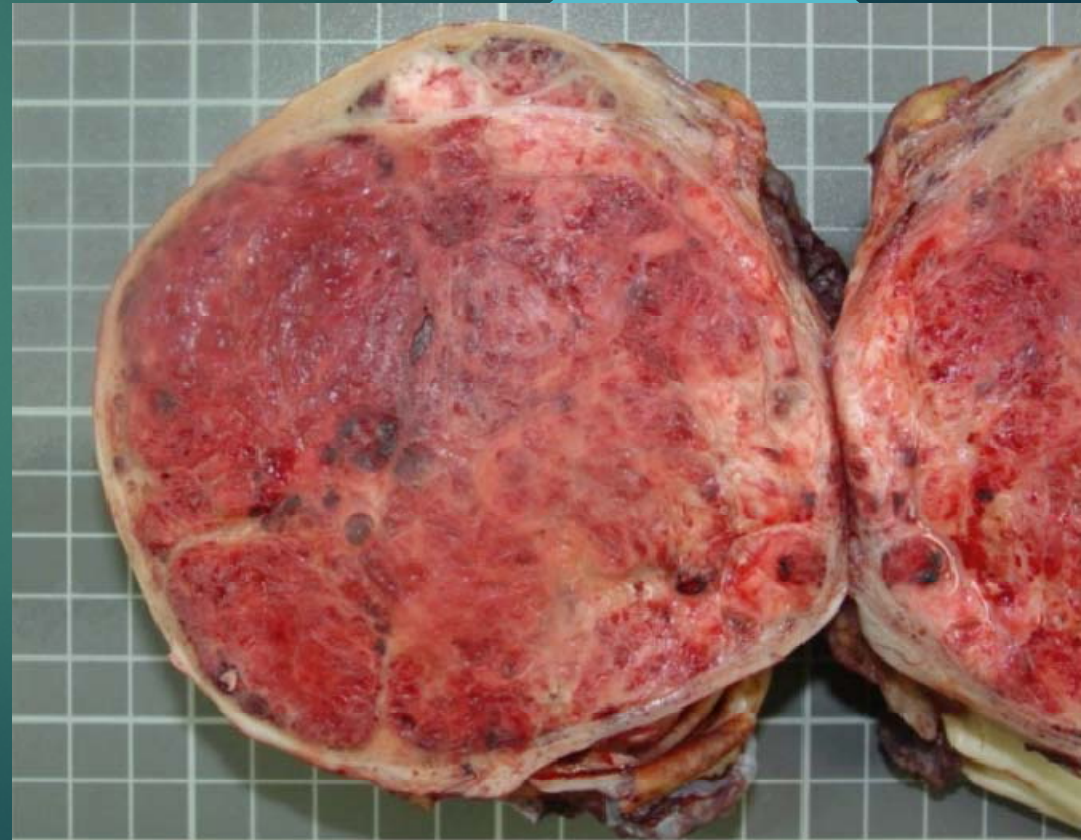

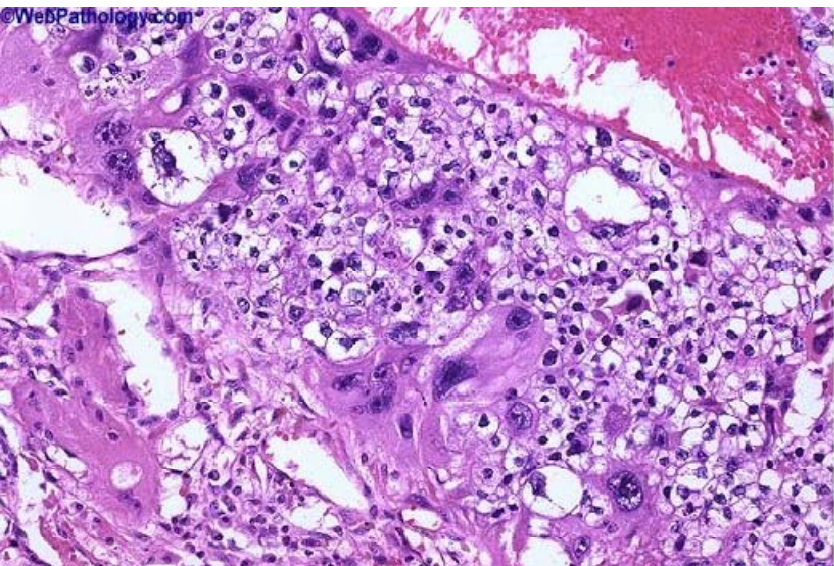

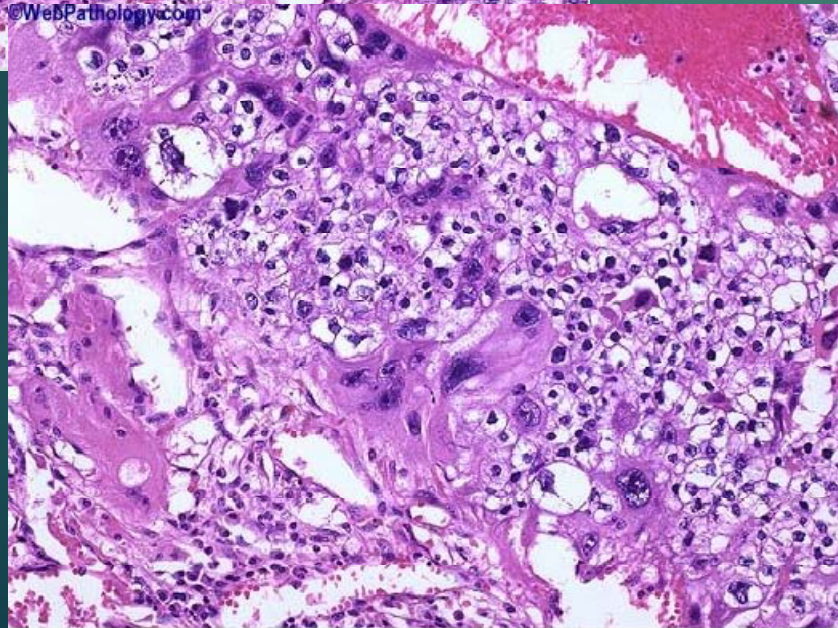

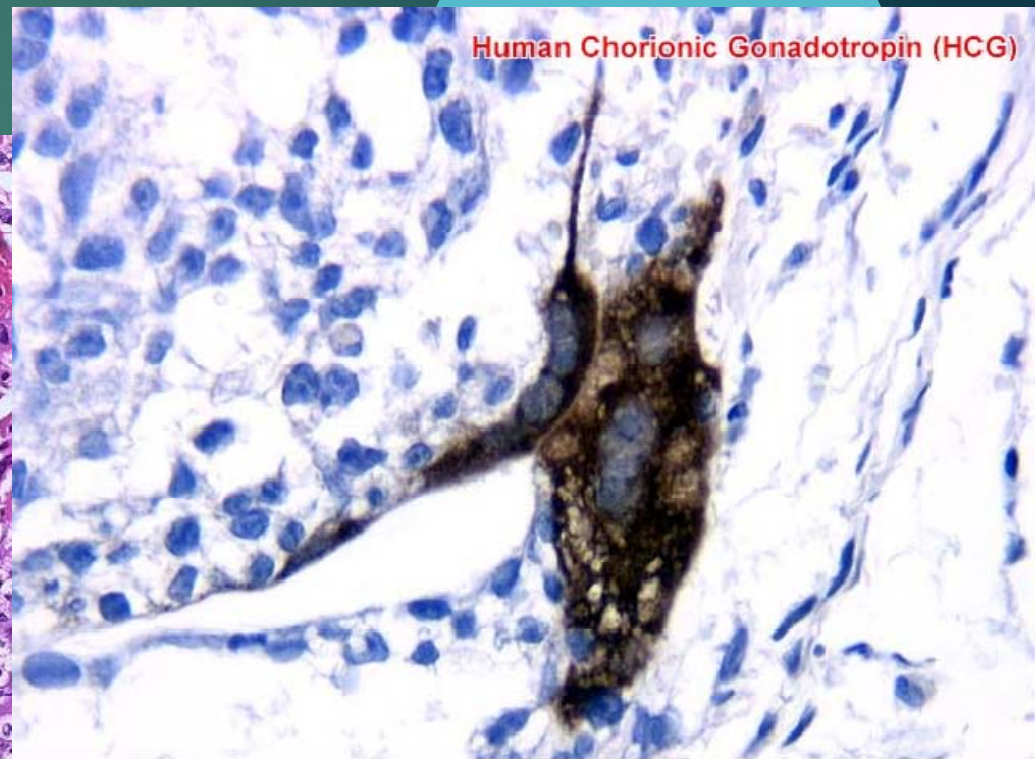

Human Chorionic Gonadotropin (HCG)

TERATOAME





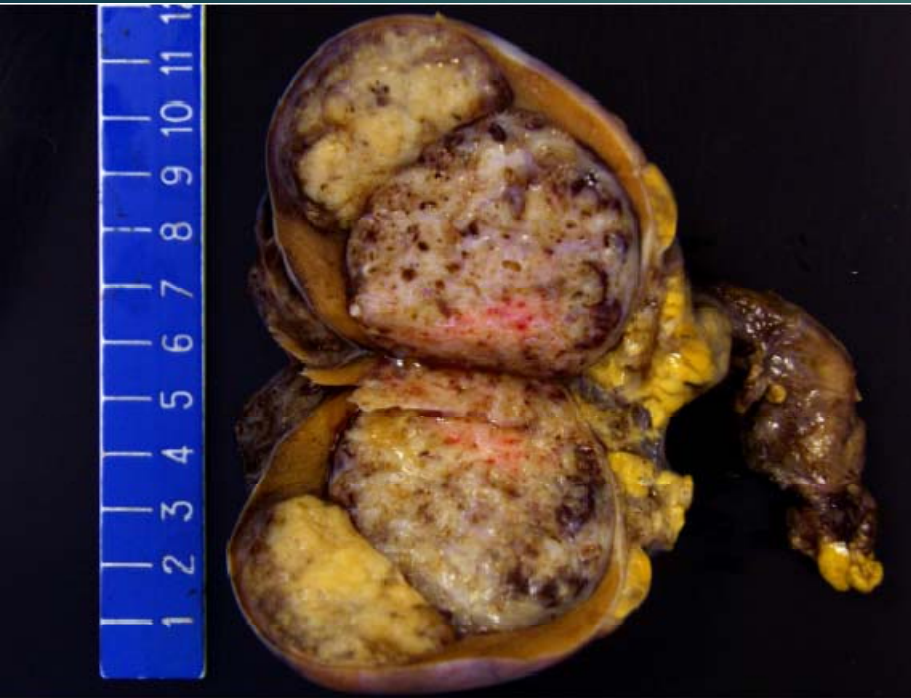

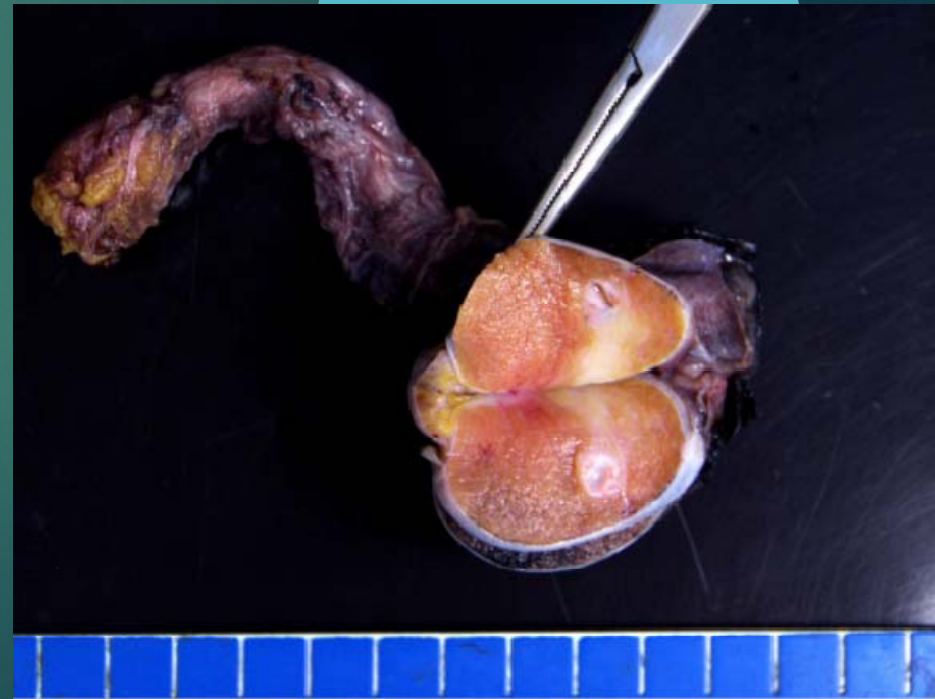

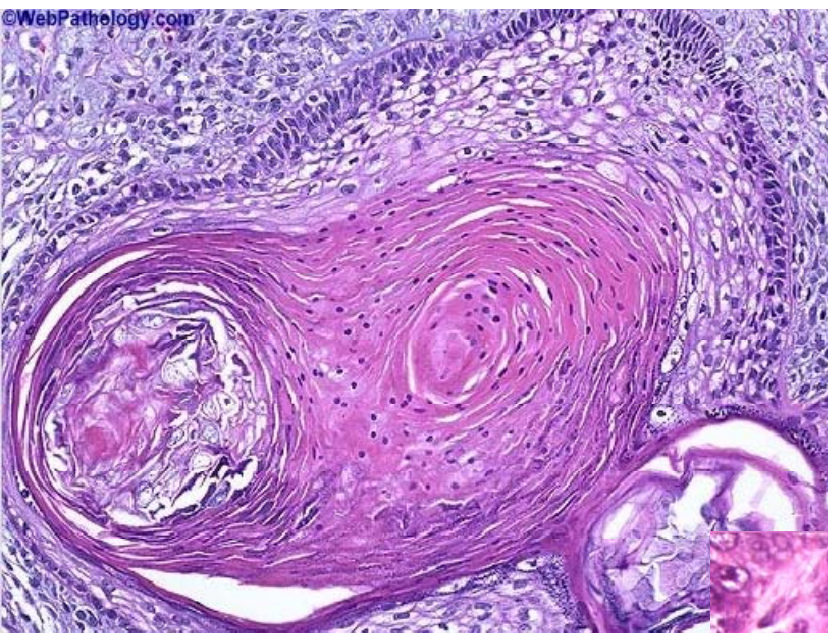

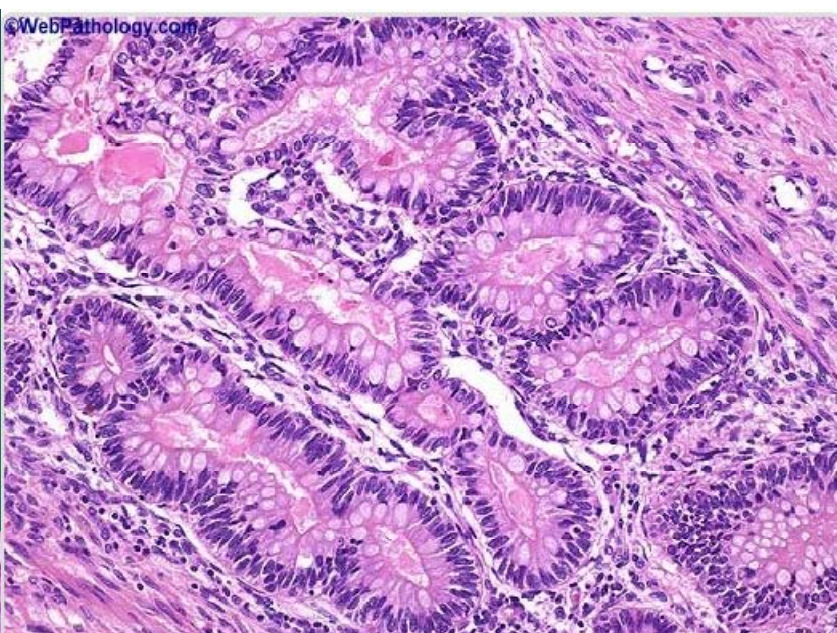

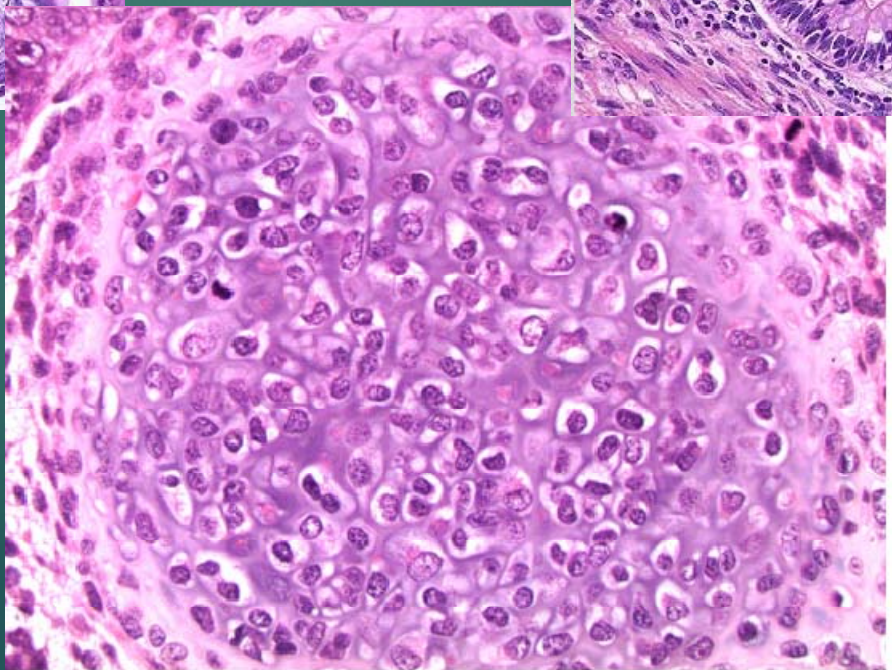

▶ **TUMORI ALE CORDOANELOR SEXUALE SI STROMALE**

▶ TUMORI CU CELULE LEYDING

▶ TUMORI CU CELULE SERTOLI

▶ TUMORI CU CELULE DE GRANULOASĂ ȘI TECAL



TUMORI CU CELULE LEYDING



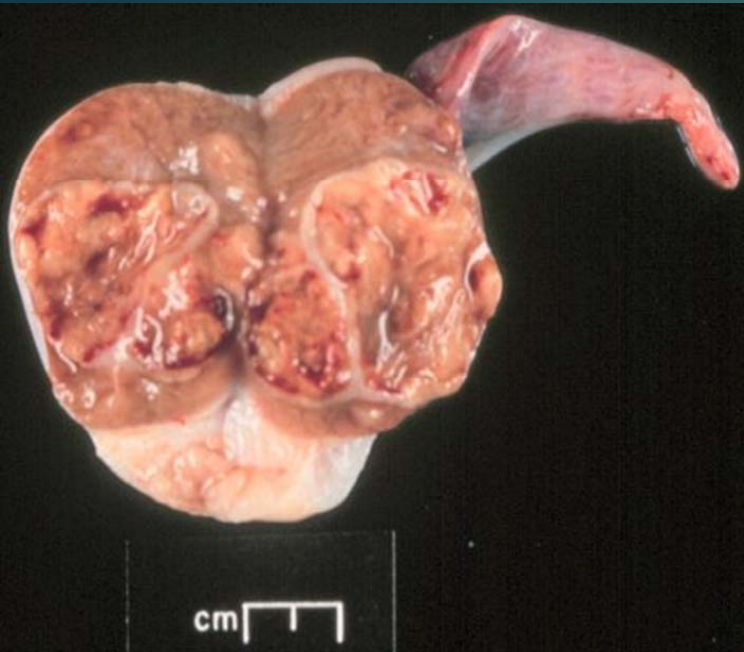

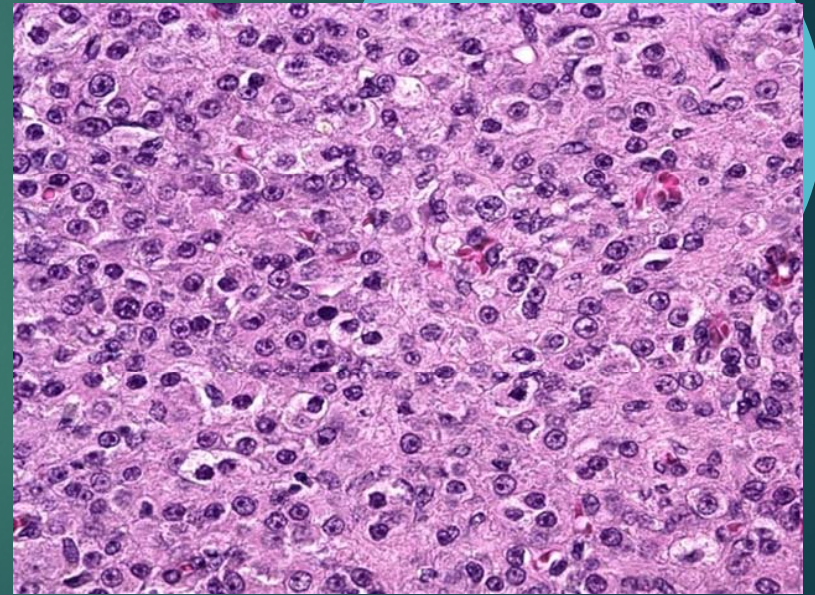

TUMORI CU CELULE SERTOLI

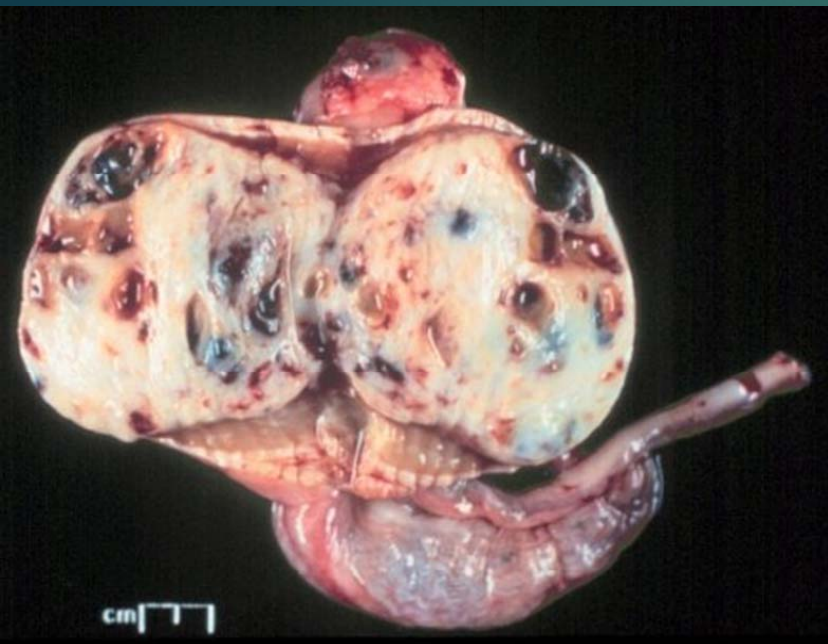

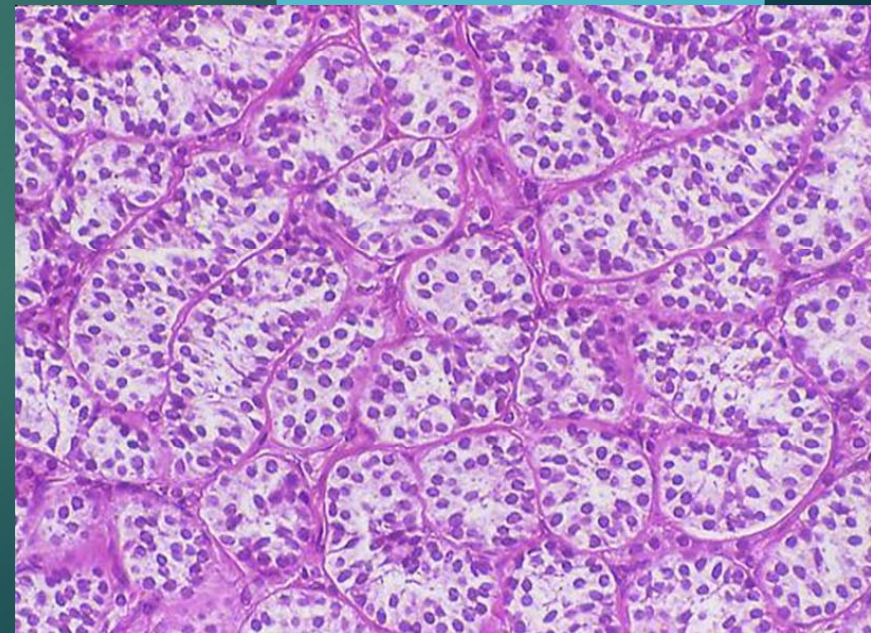

PATOLOGIA PROSTATEI

- ▶ LEZIUNI INFLAMATORII: PROSTATITE
 - ▶ ACUTE
 - ▶ CRONICE
- ▶ LEZIUNI TUMORALE
 - ▶ TUMORI EPITELIALE
 - ▶ NEOPLAZIA INTRAEPITELIALĂ A PROSTATEI
 - ▶ CARCINOAME
 - ▶ TUMORI NEUROENDOCRINE
 - ▶ TUMORI HEMATO-LIMFOAME
 - ▶ TUMORI SECUNDARE



HIPERPLAZIA BENIGNĂ A PROSTATEI



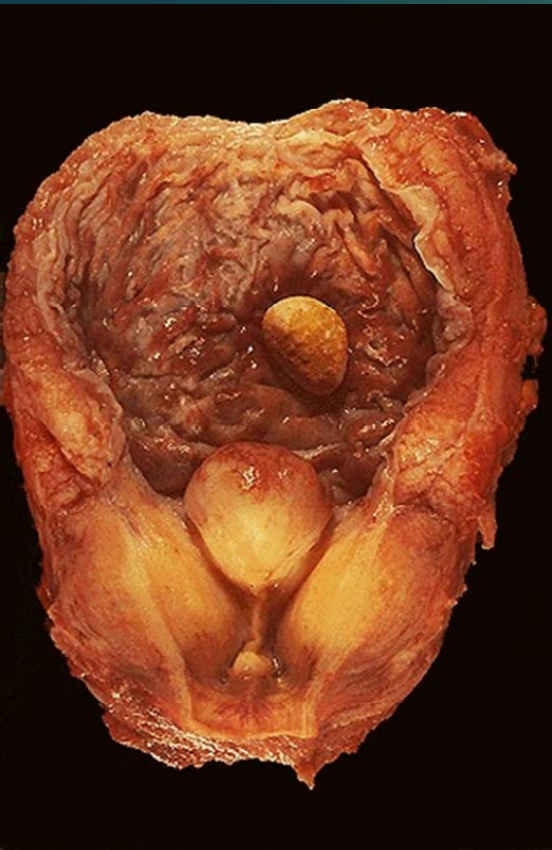

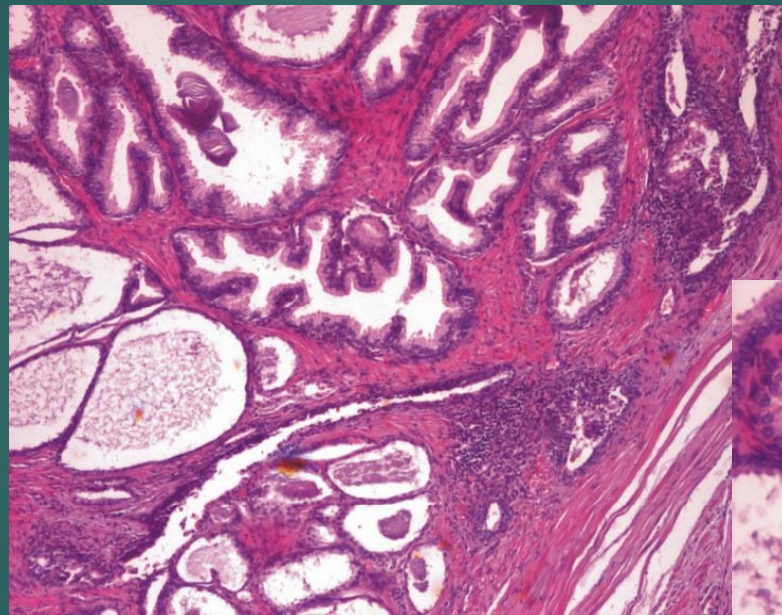

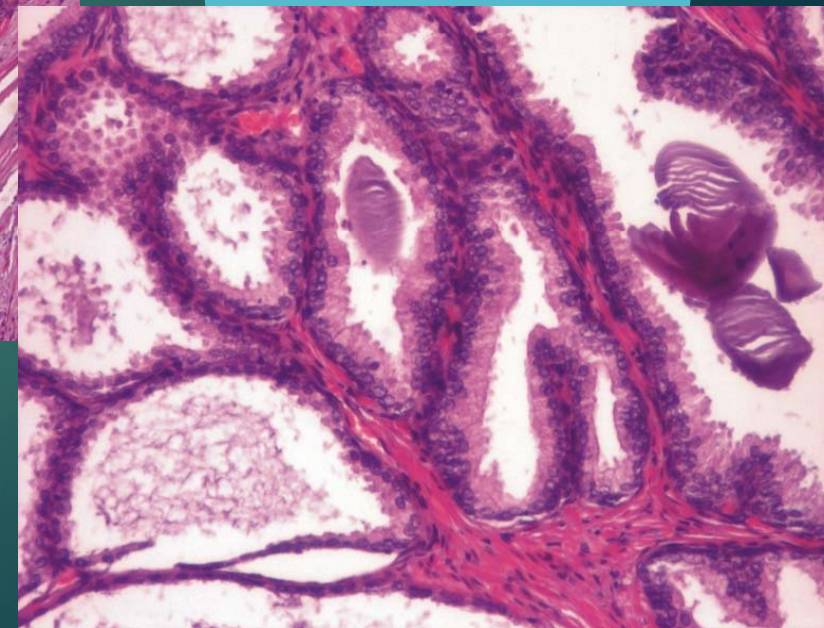

CARCINOM PROSTATIC

