Capturi de imagini virtuale-

*Inercati sa recunoasteti structura si leziunea
Patologie renala

1A



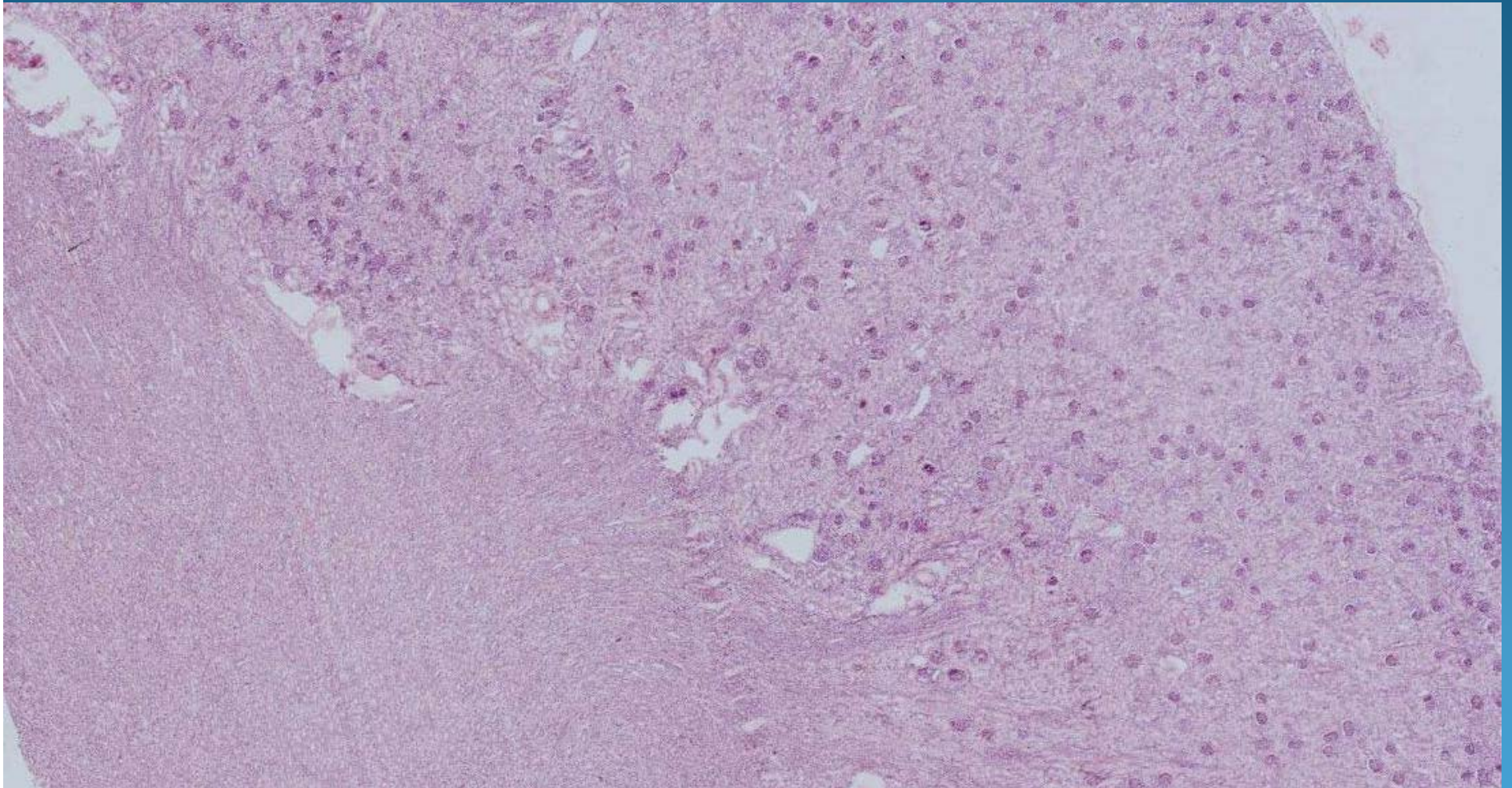

1B



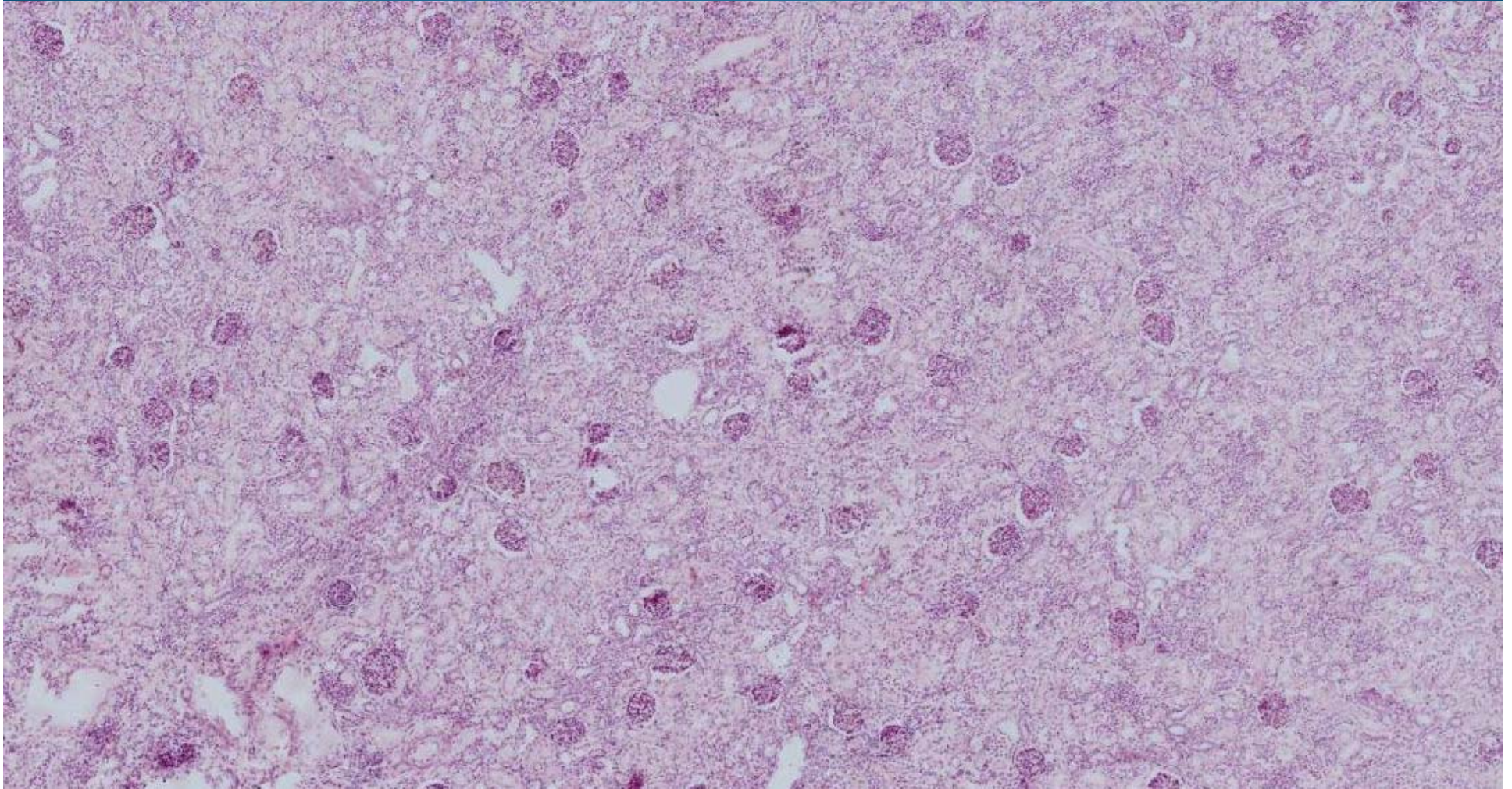

1C



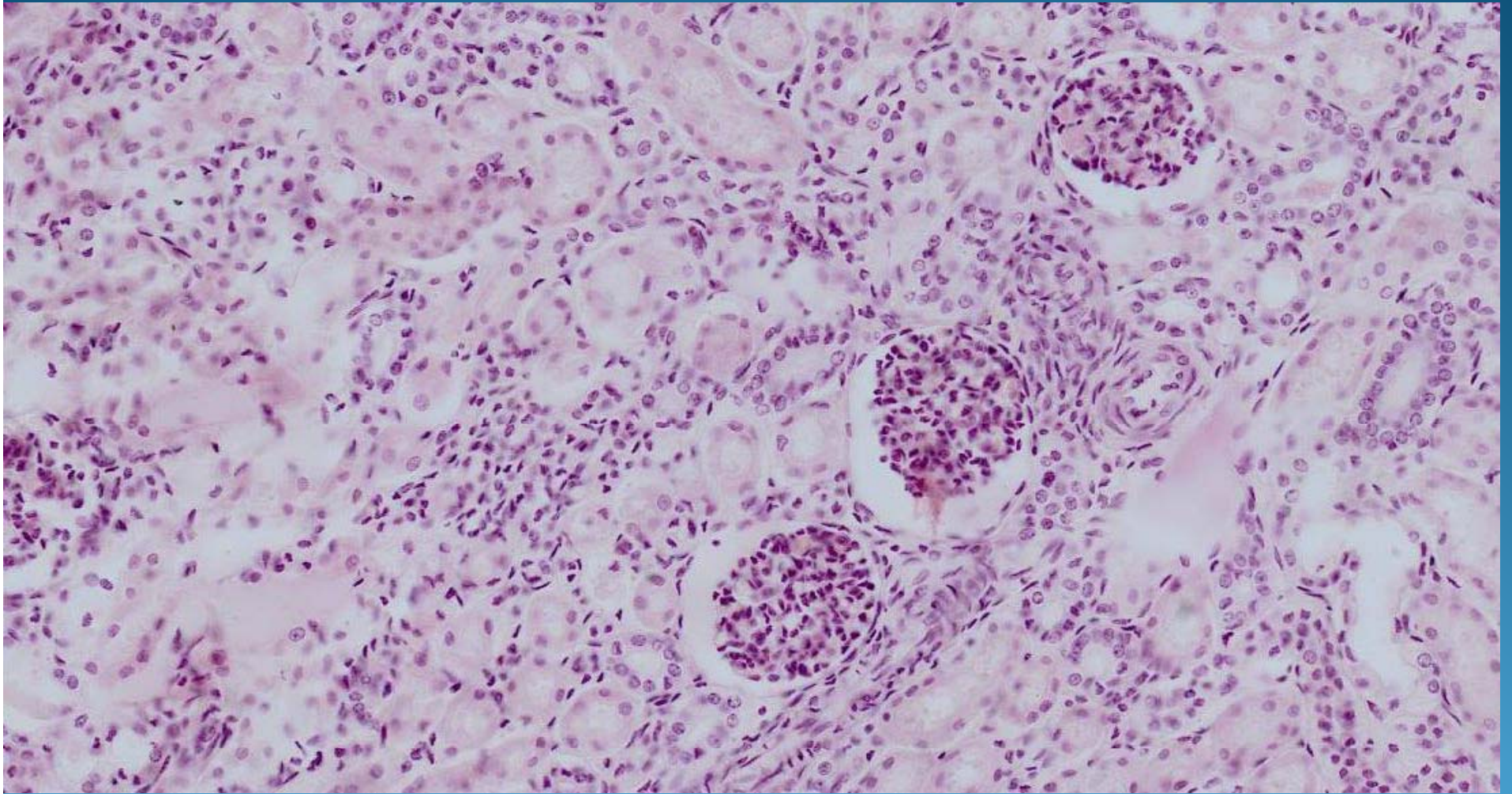

2A



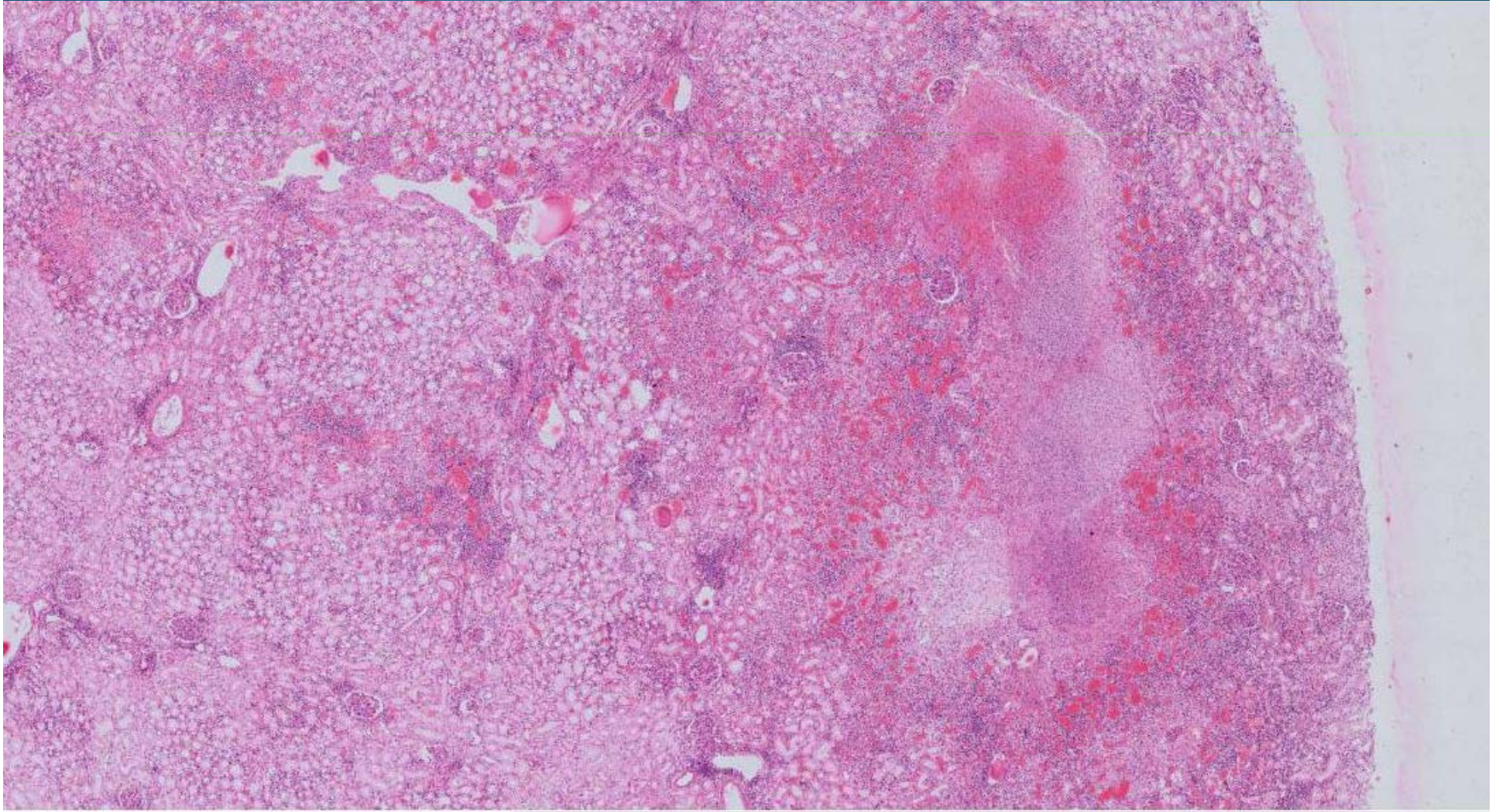

2B



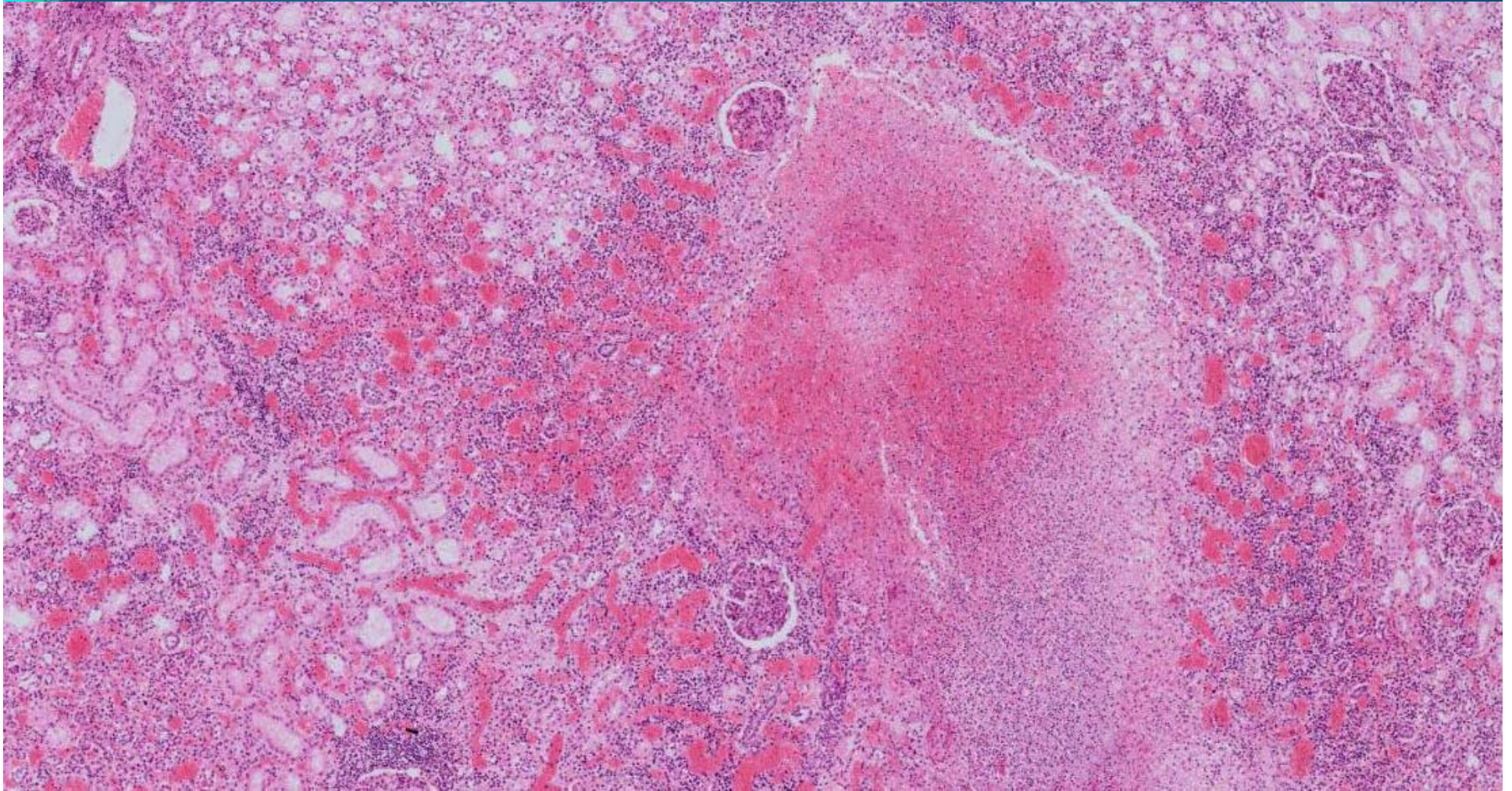

2C



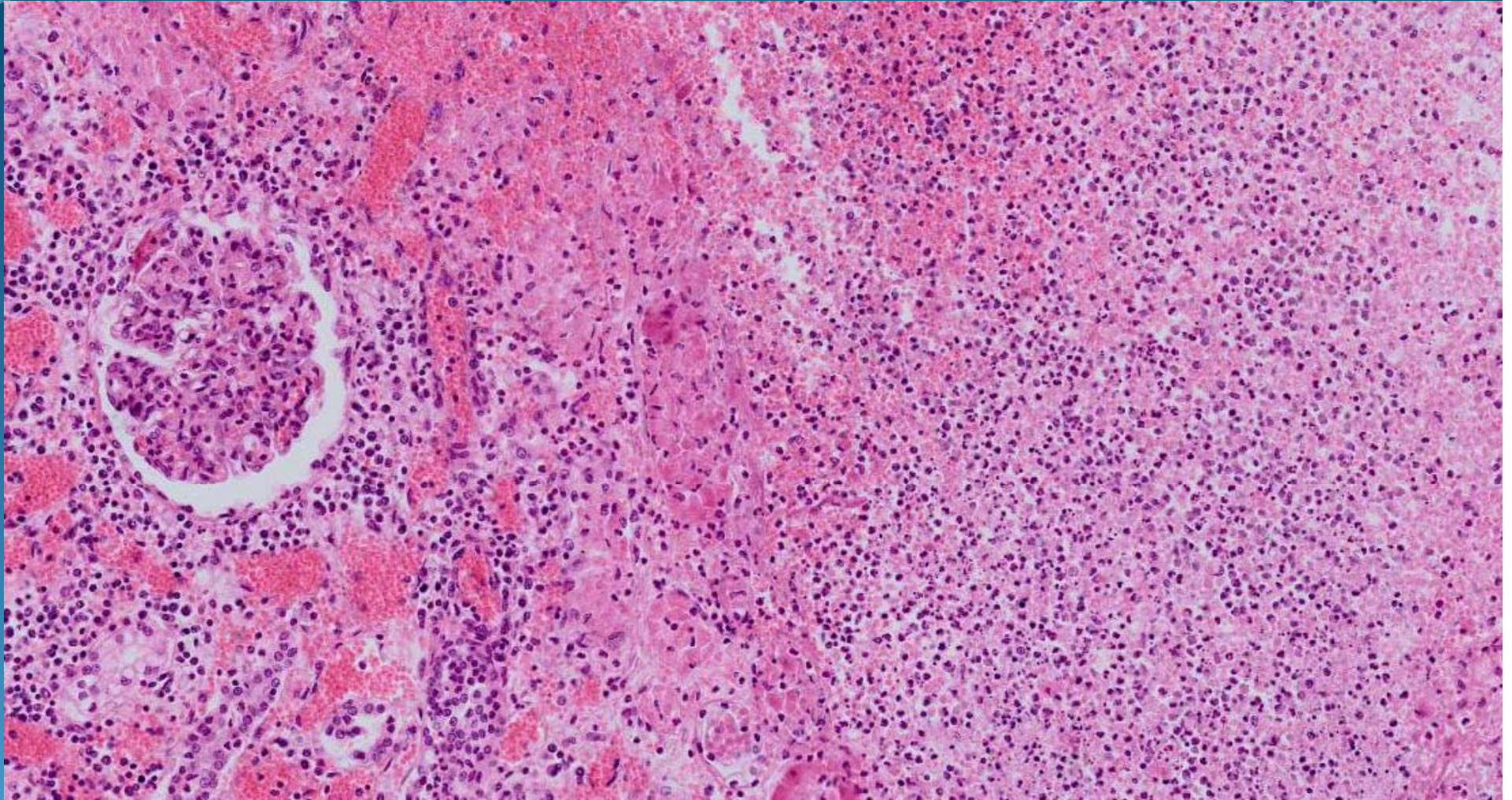

3A



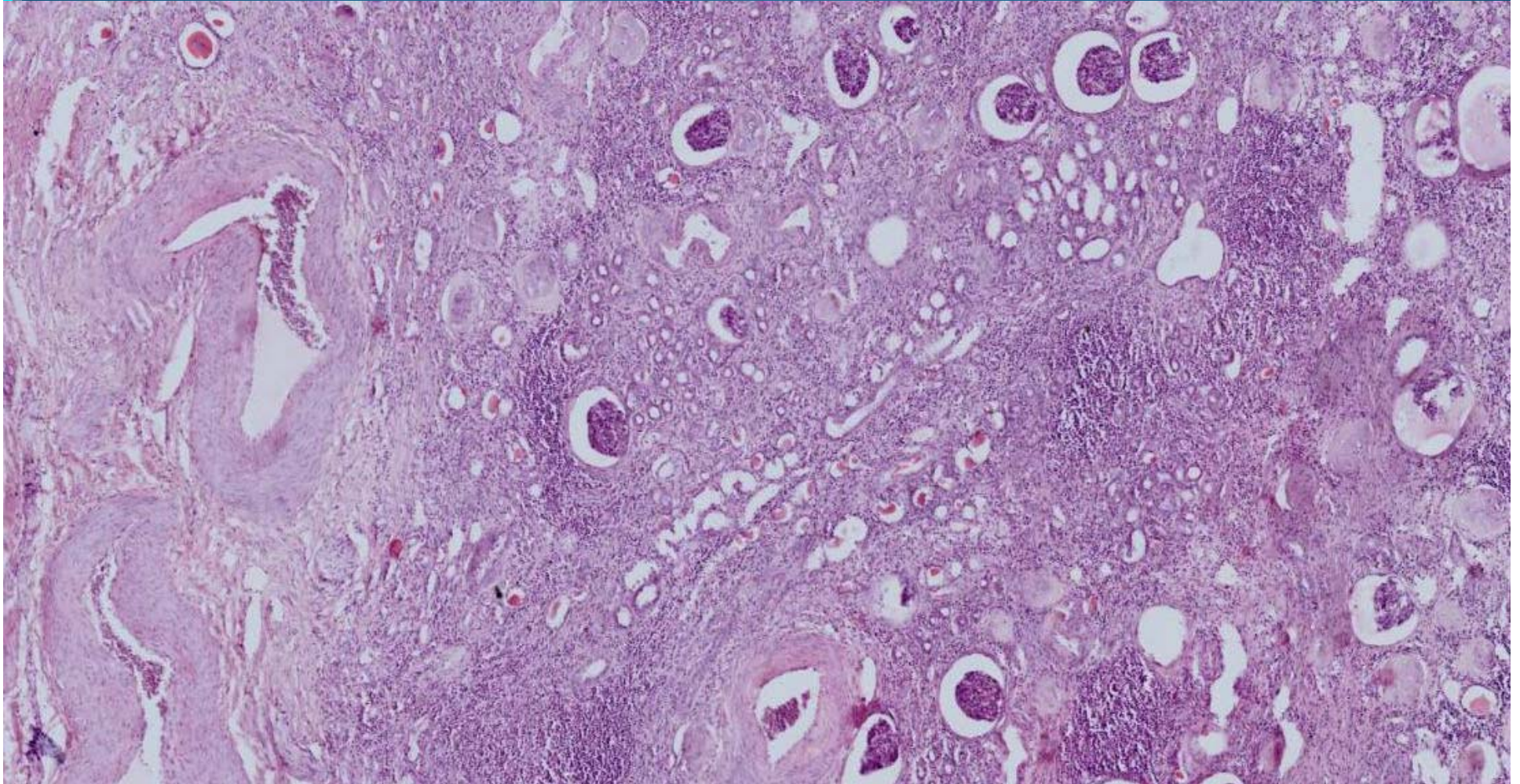

3B



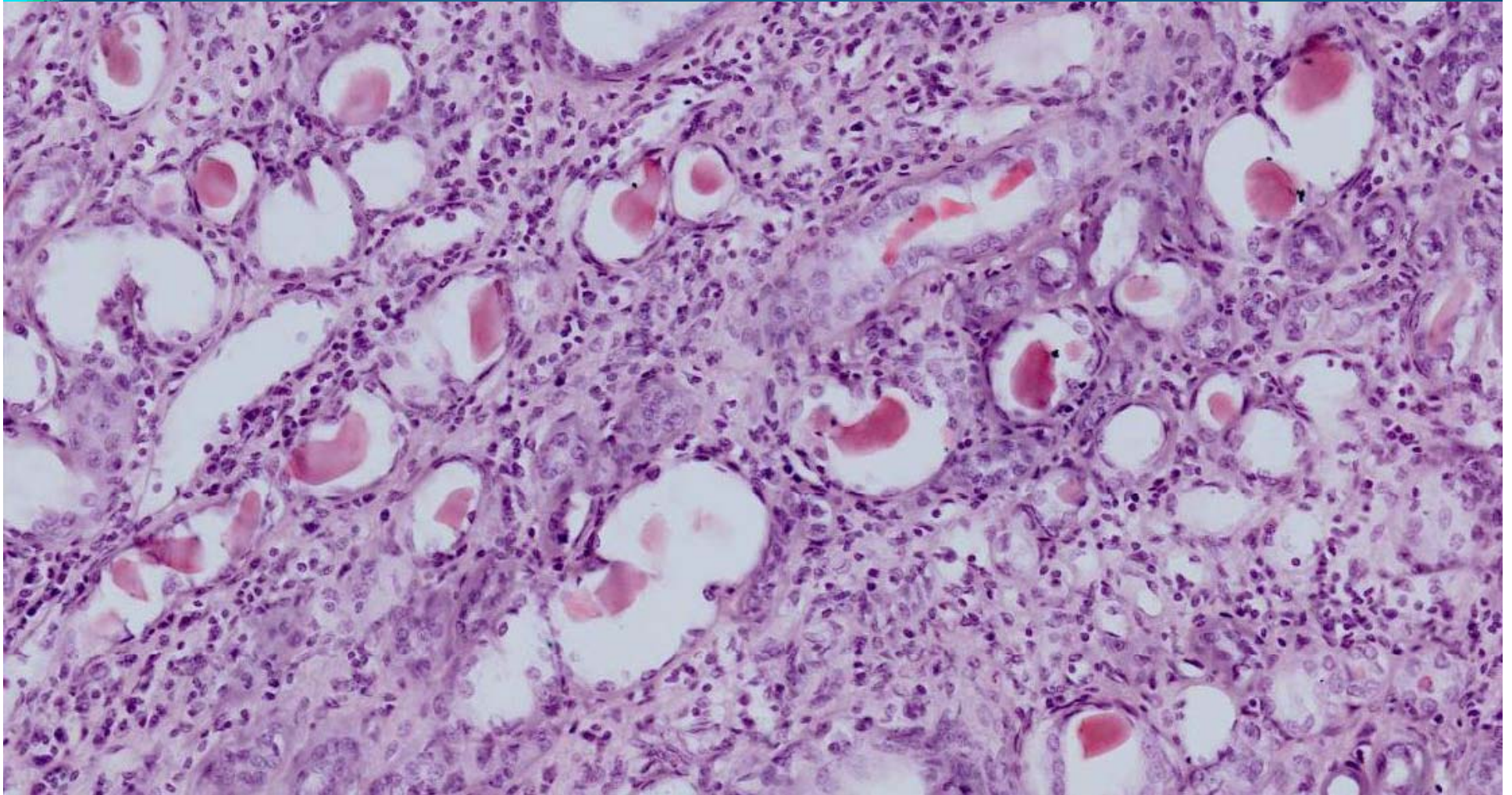

3C



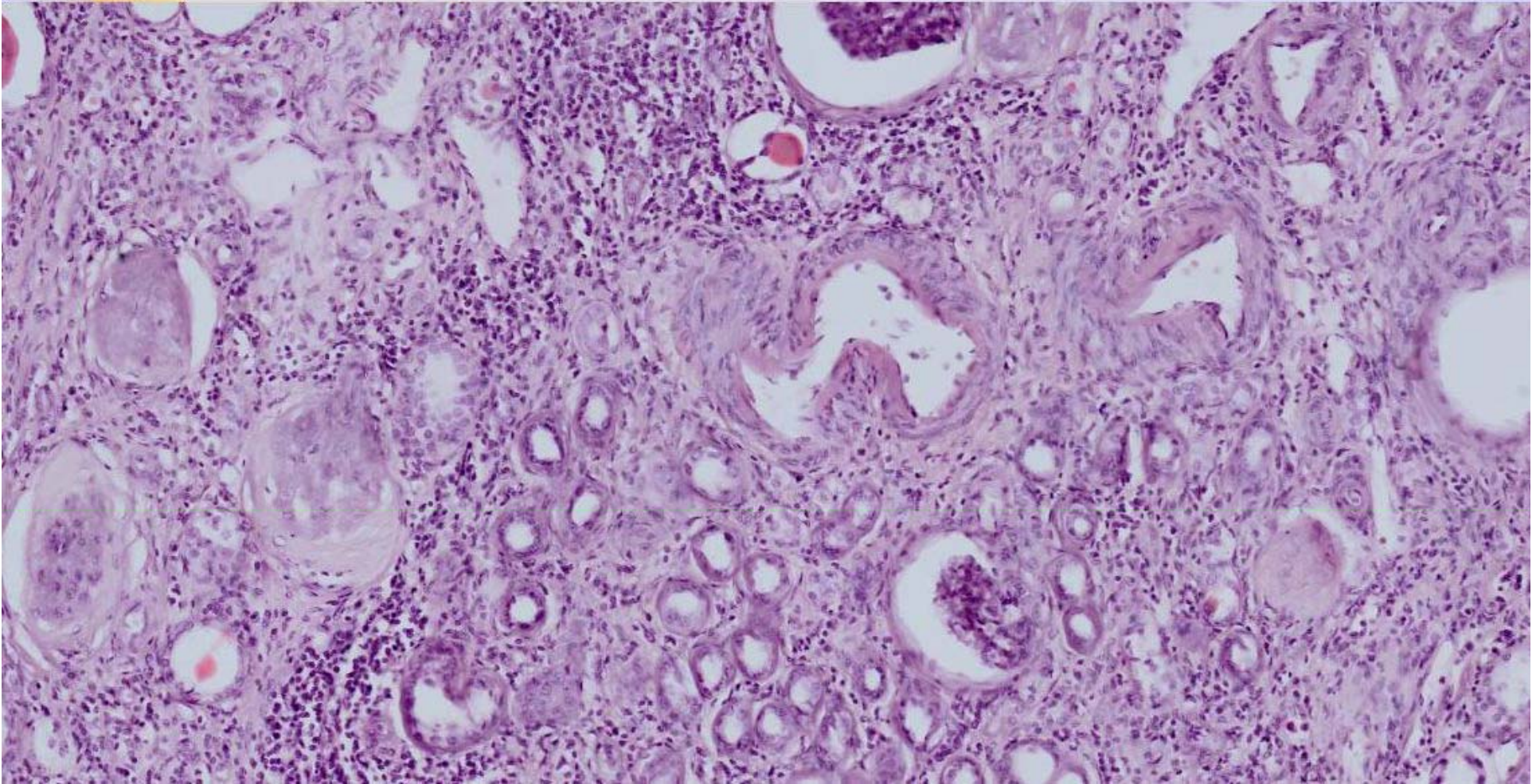

4A



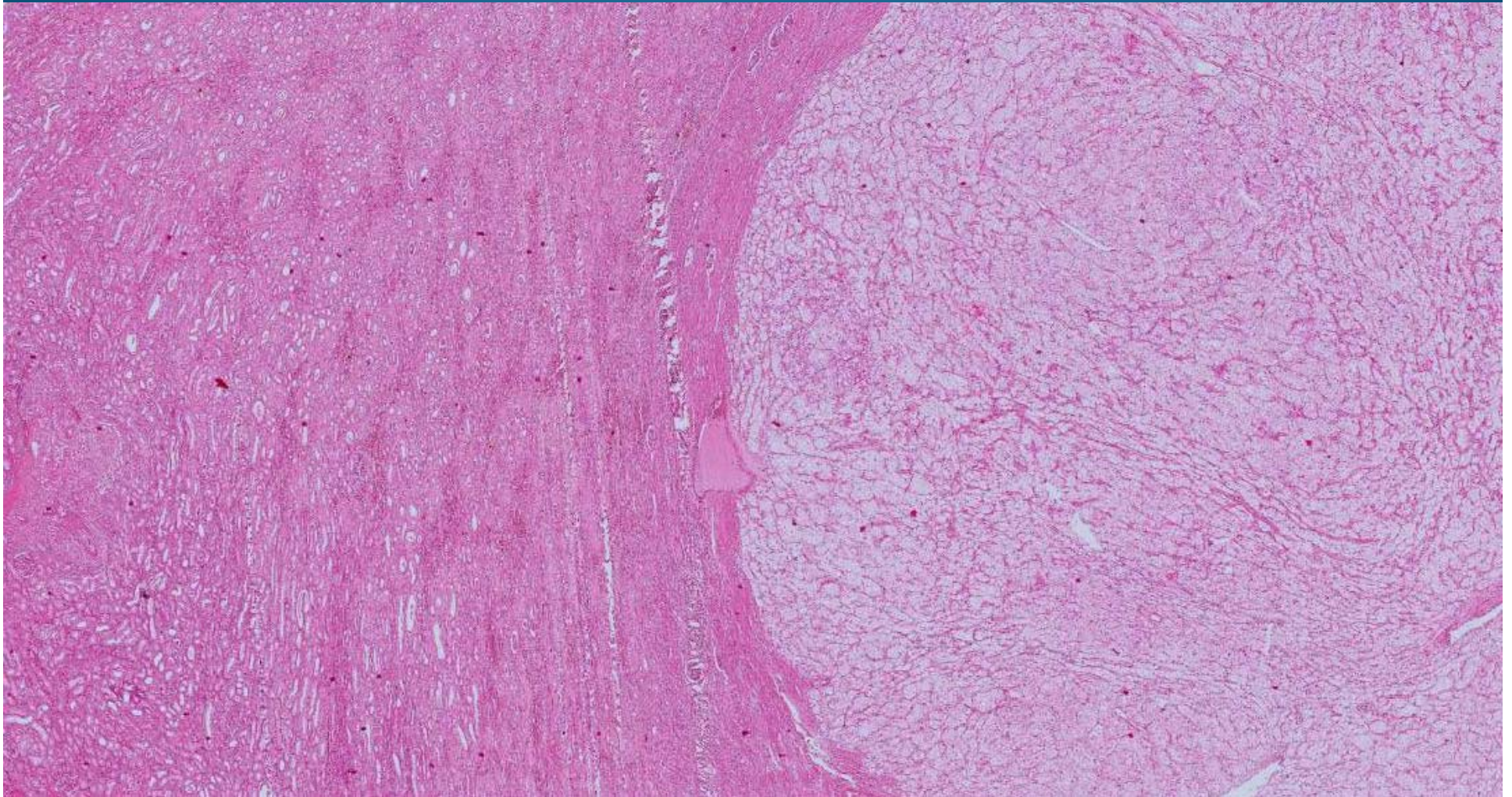

4B

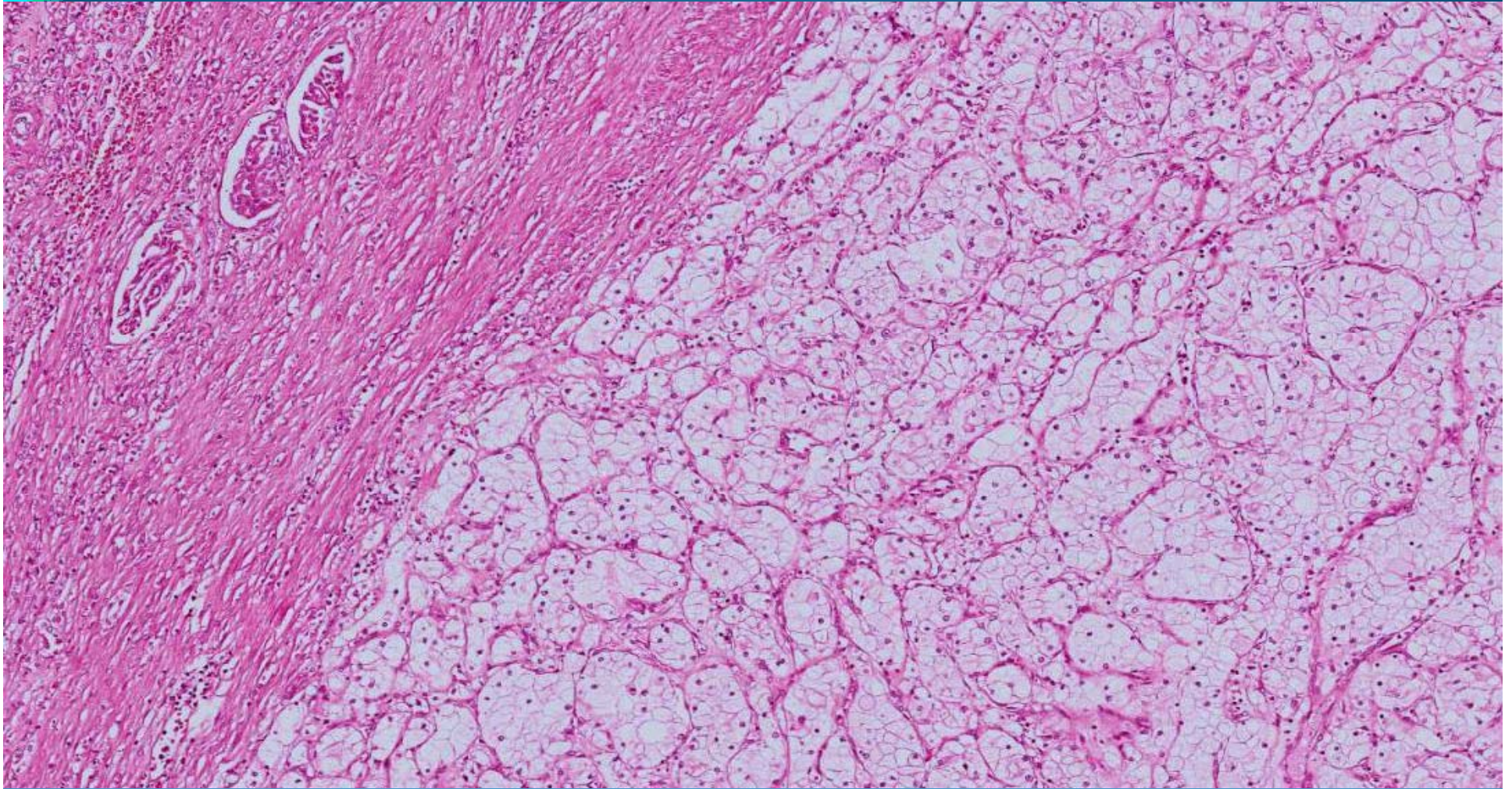

4C

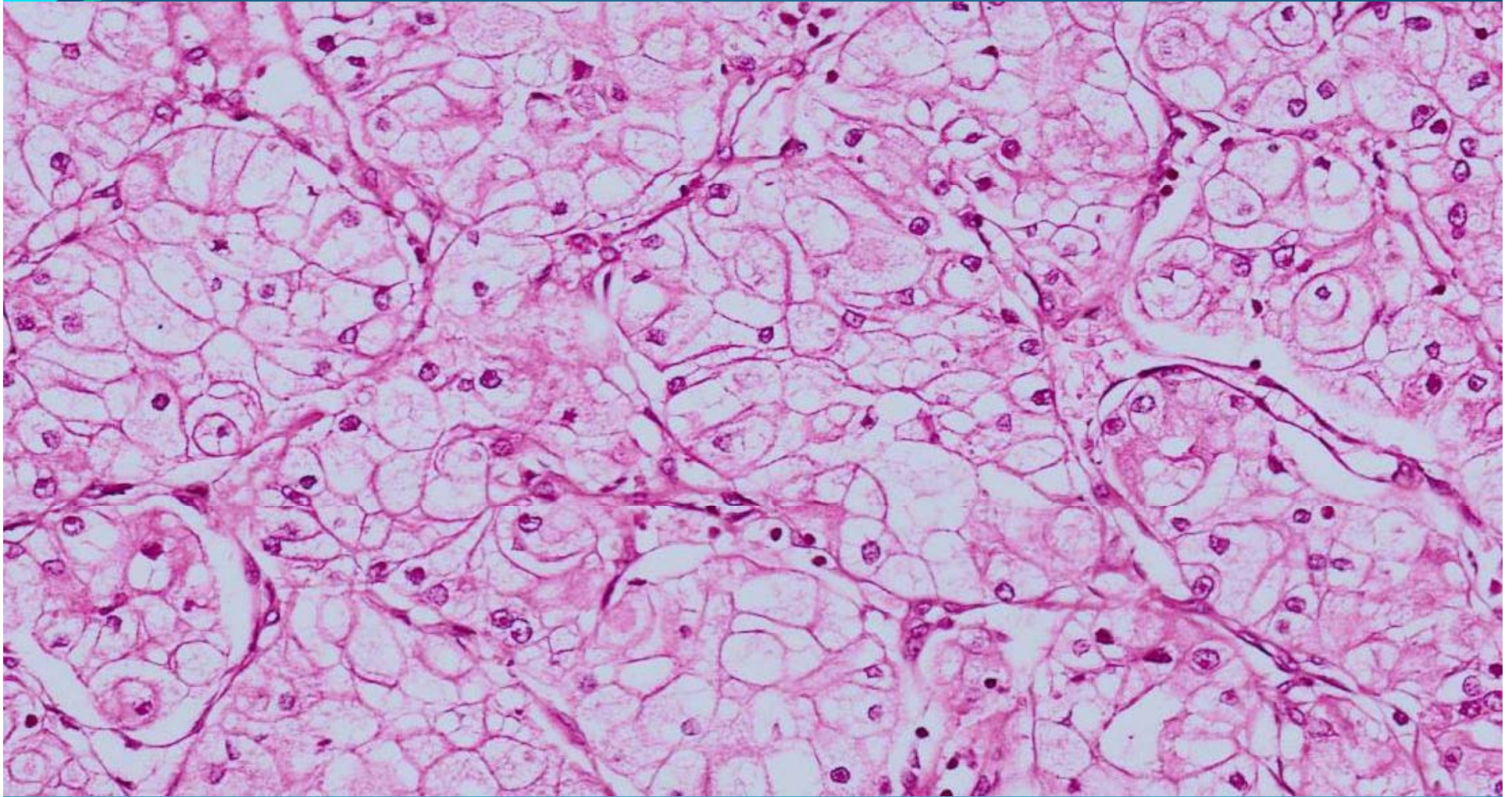

5A

Patologie genitala feminina



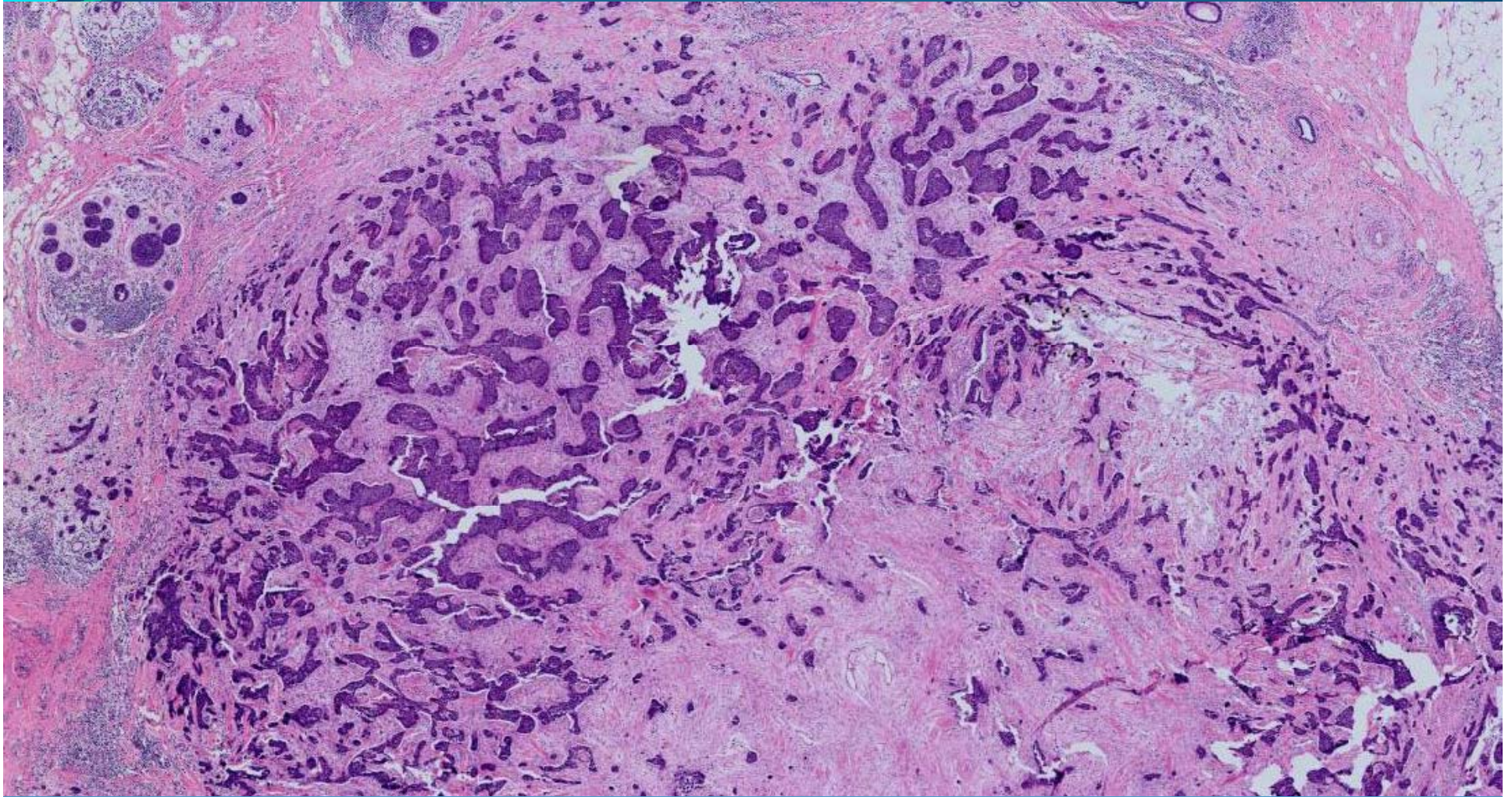

5B



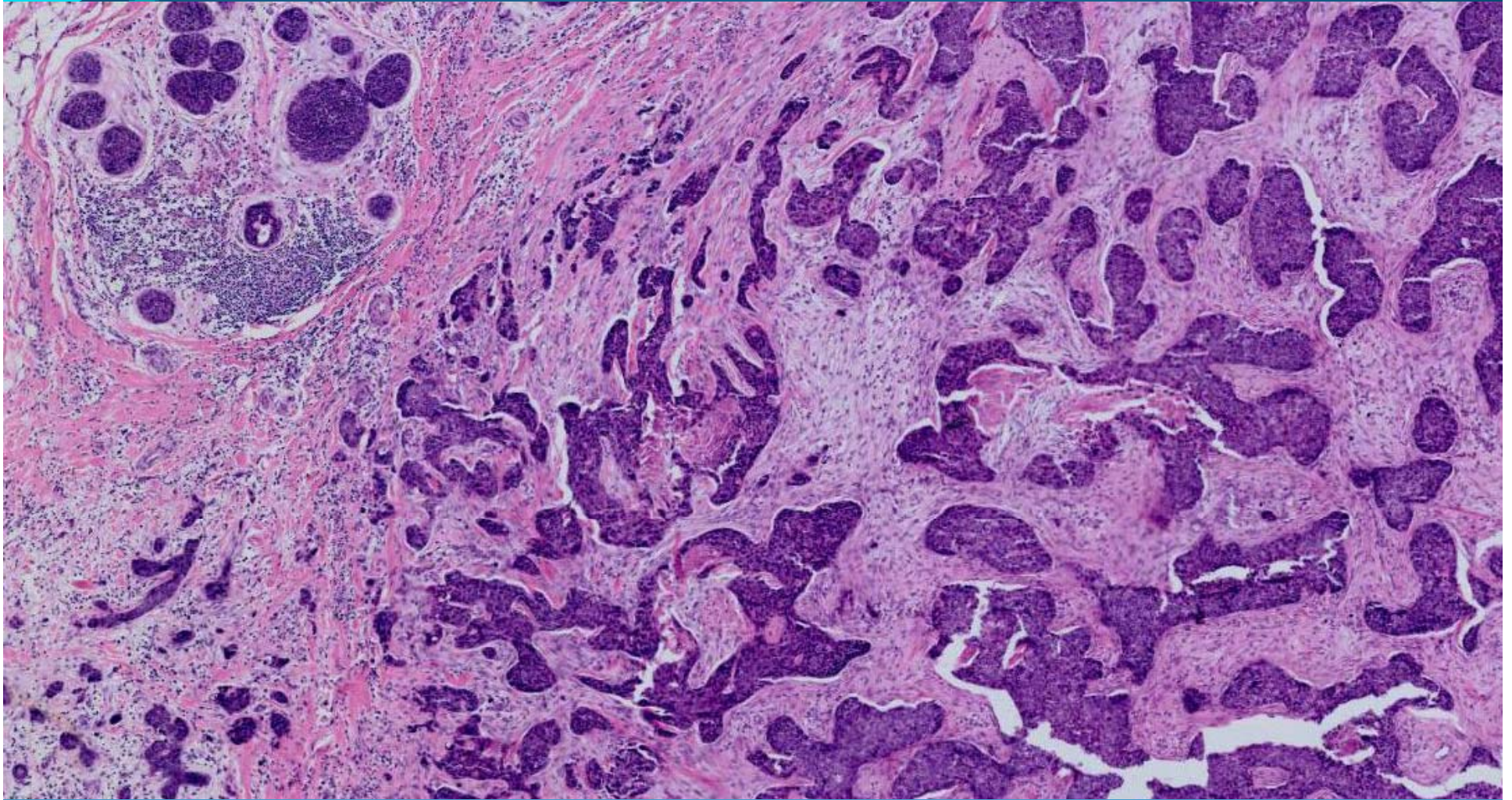

5C



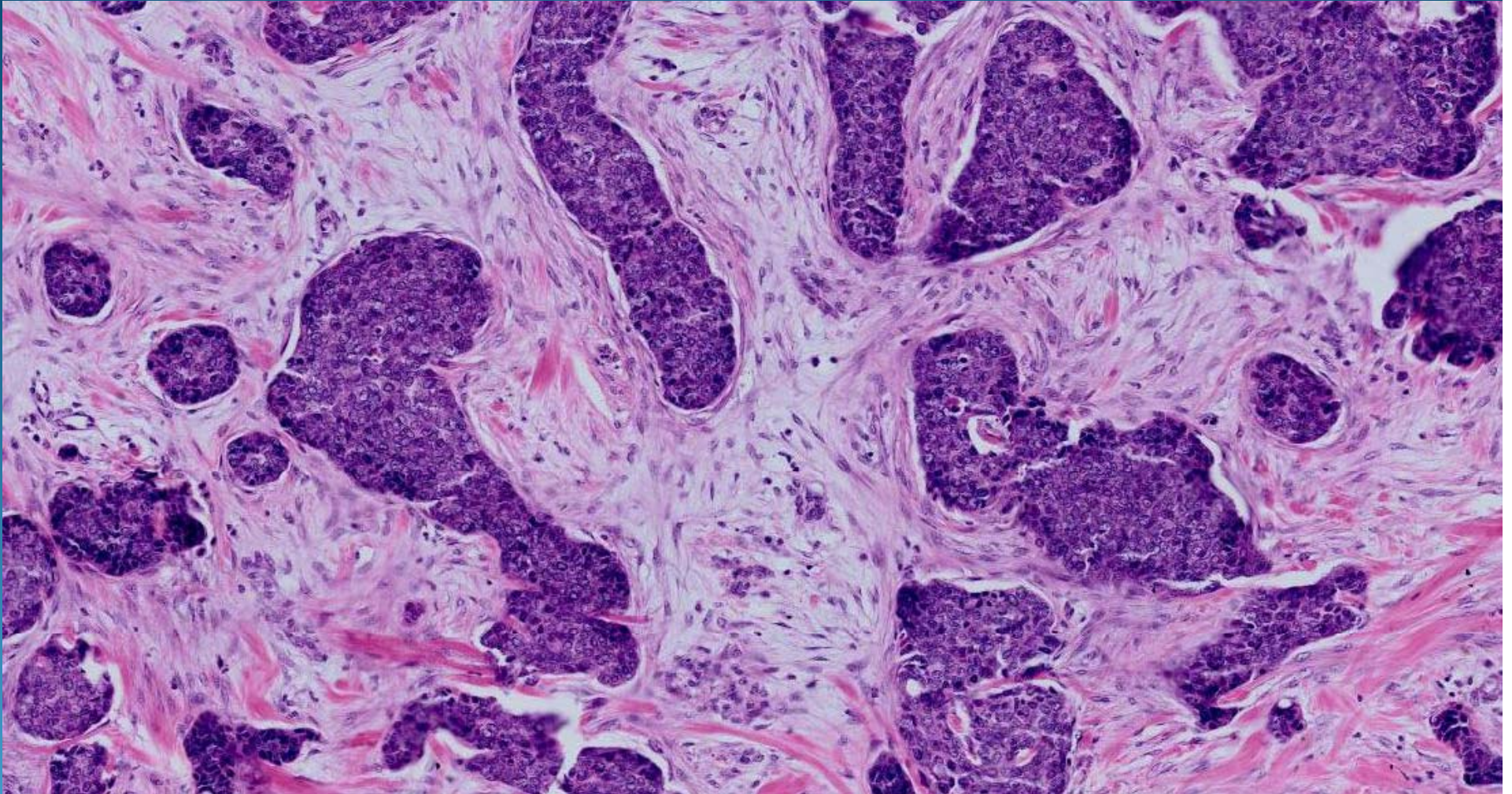

6A



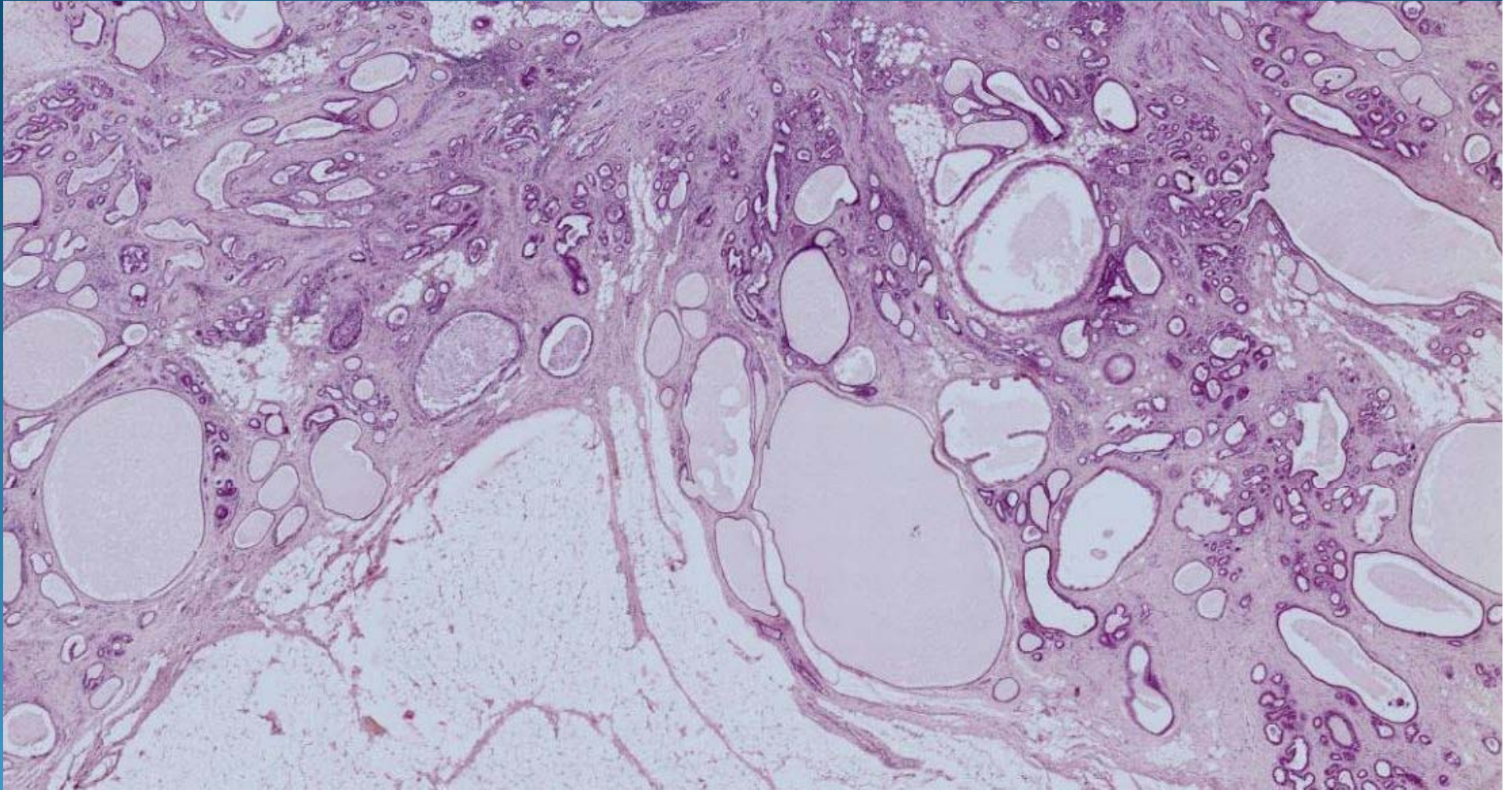

6B



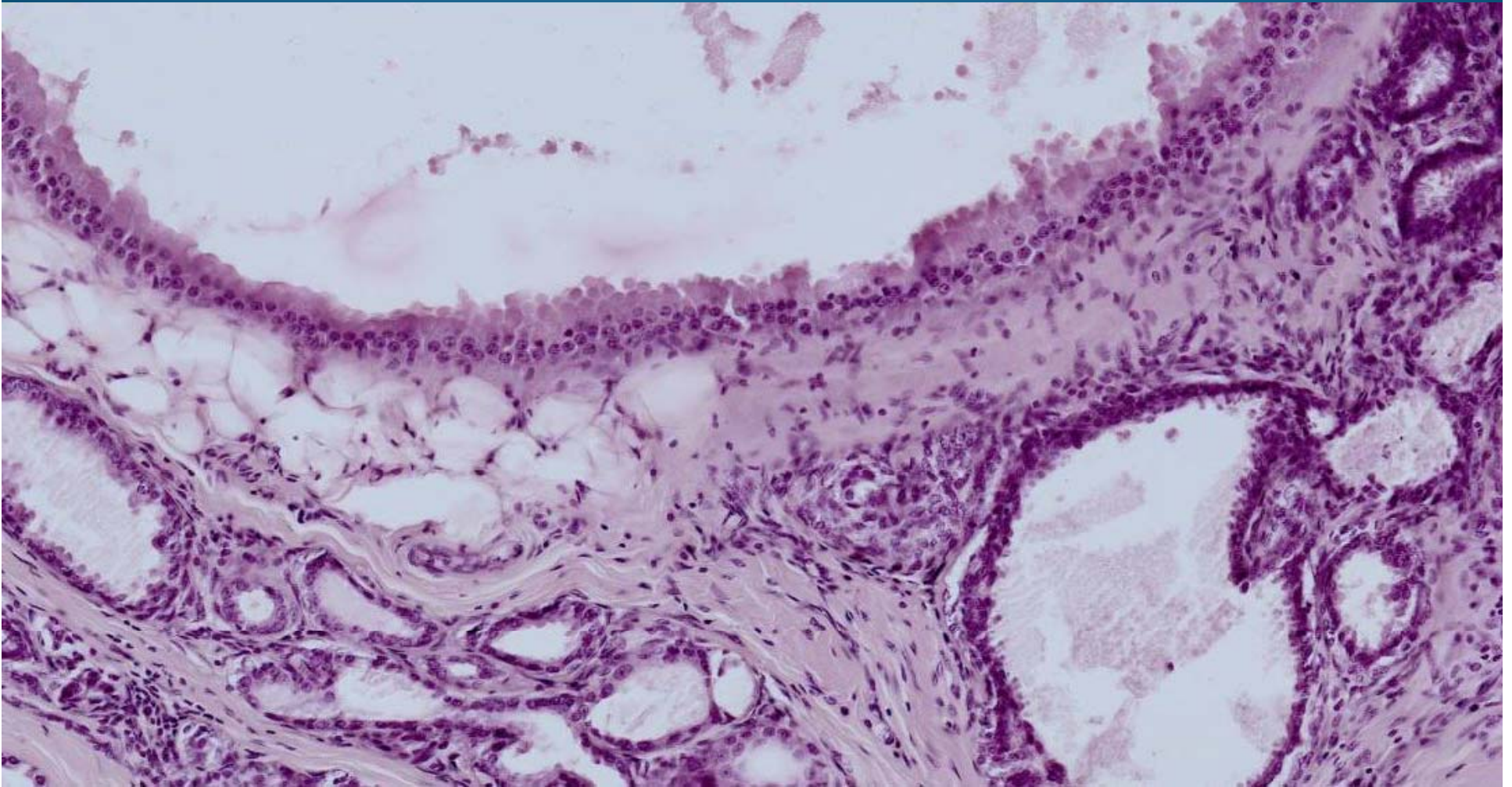

6C

