APARATUL CARDIOVASCULAR

MALFORMATII



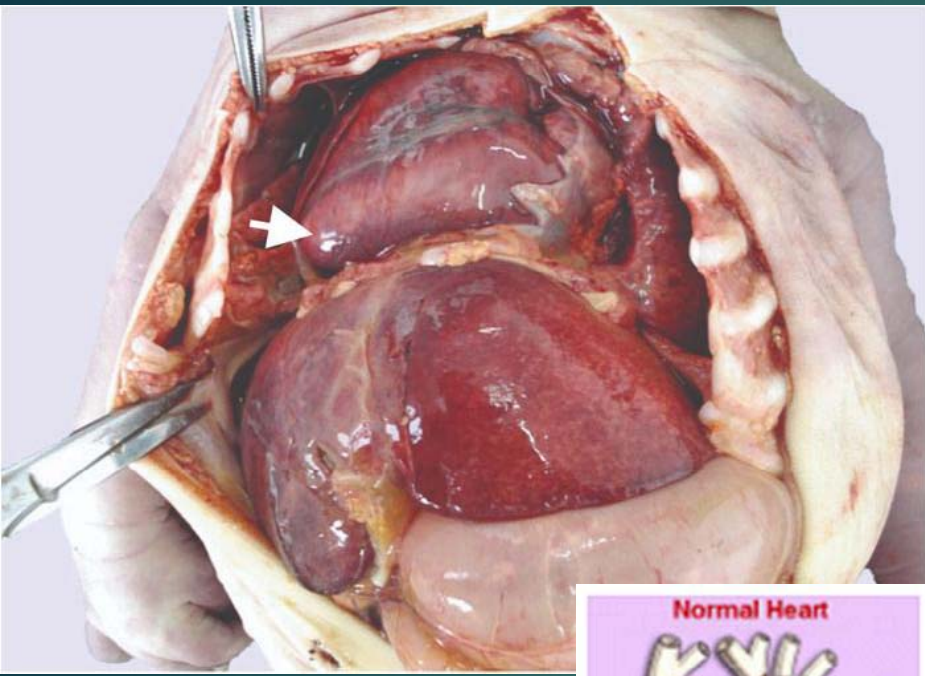

DEXTROCARDIA

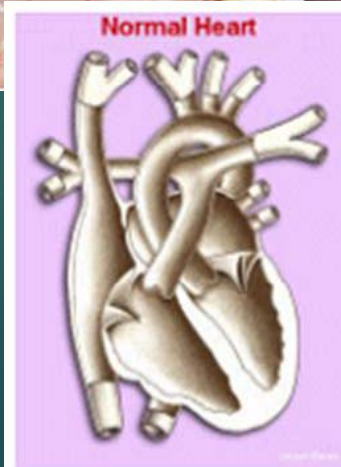

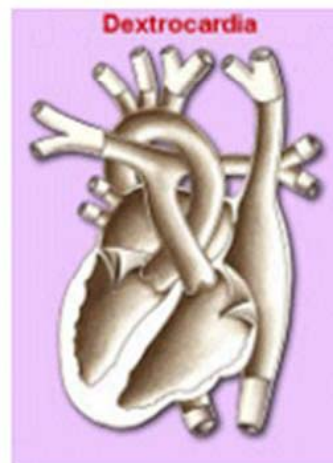

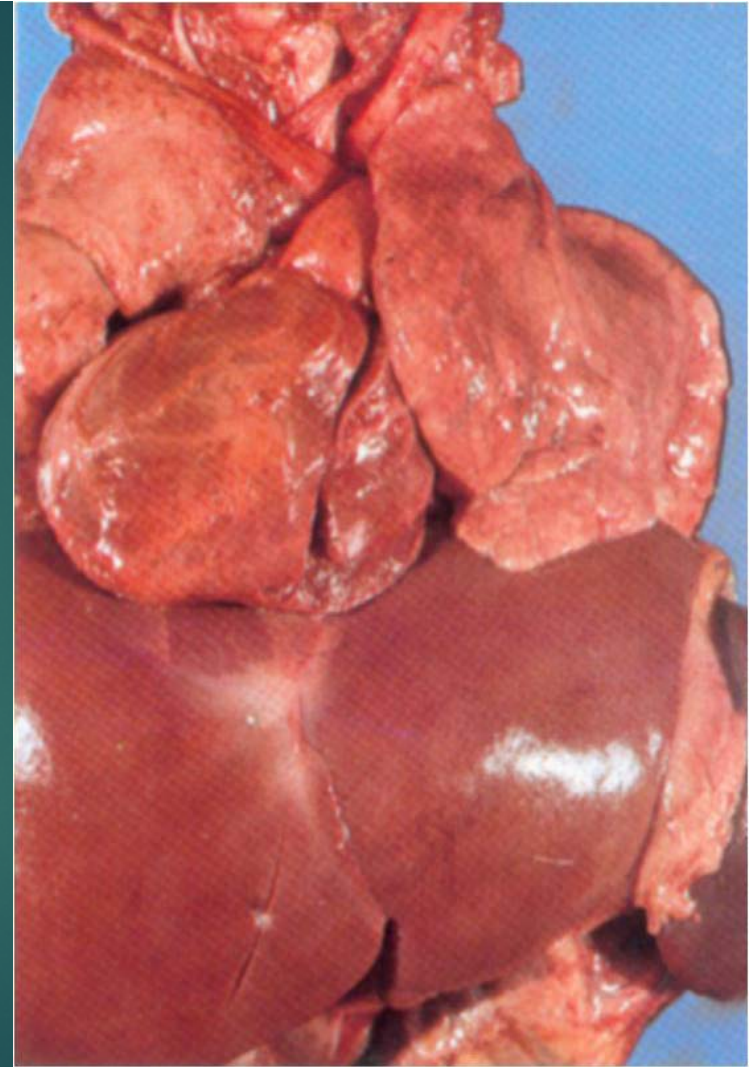

STENOZA CONGENITALA A VALVEI PULMONARE

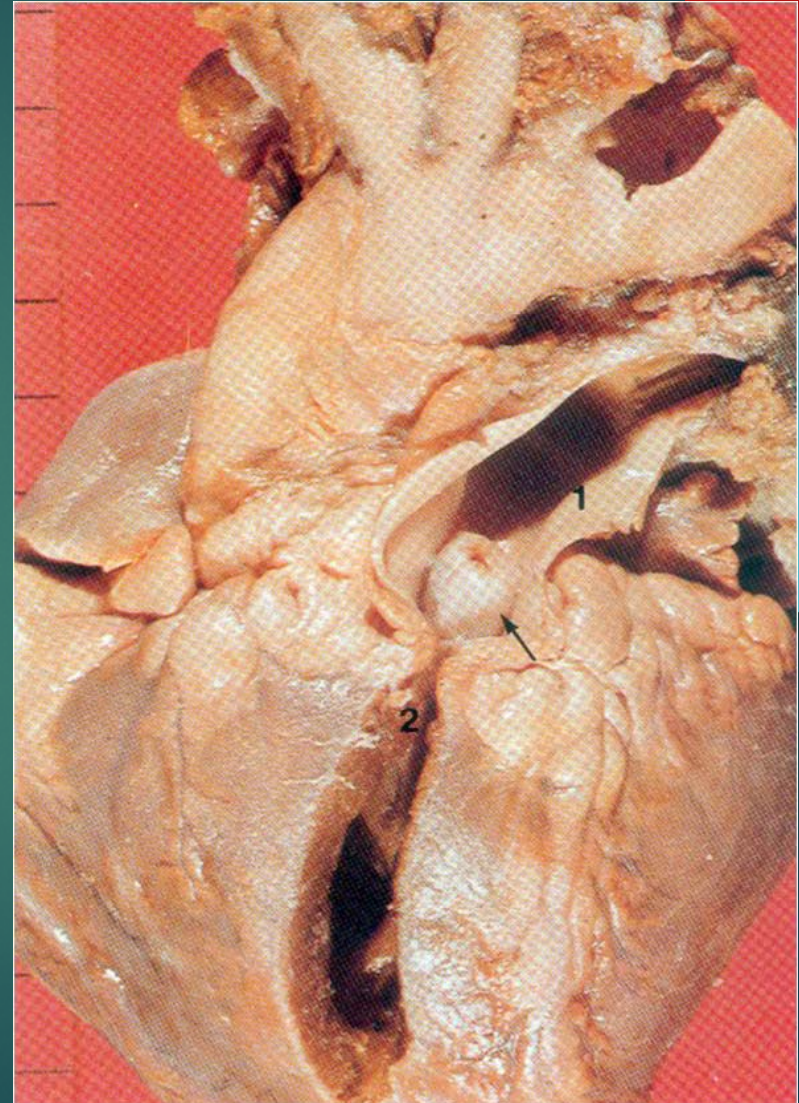

STENOZA ISTMULUI AORTIC (COARCTATIA DE AORTA)

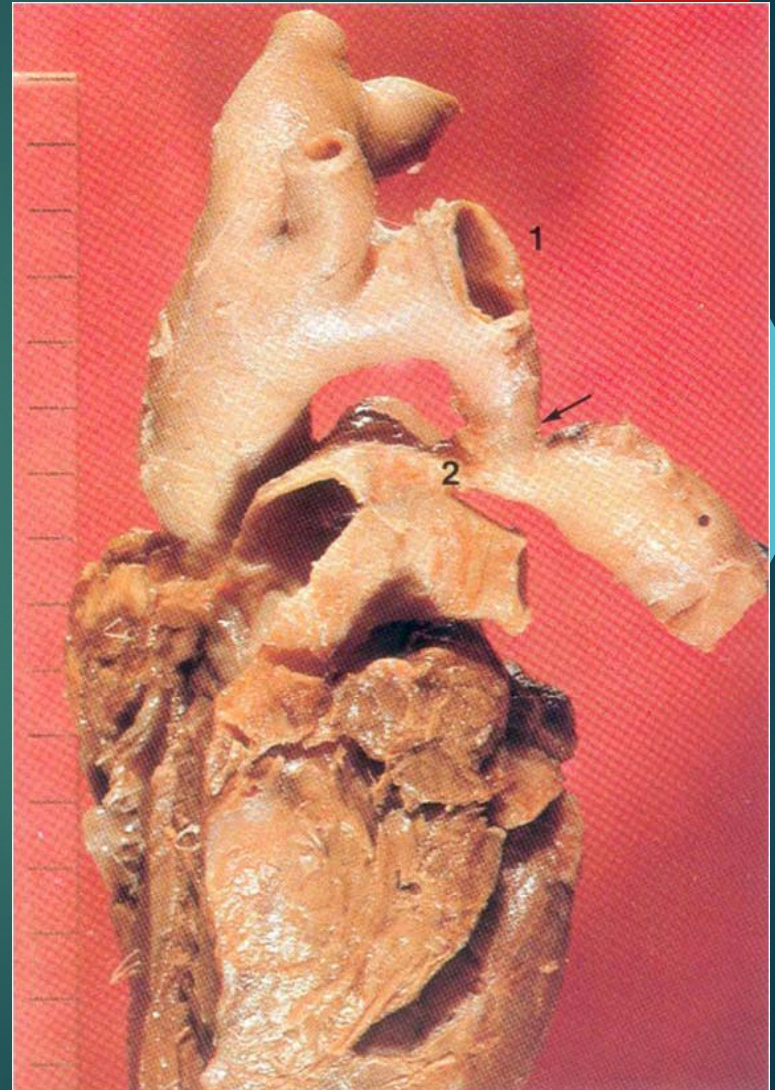

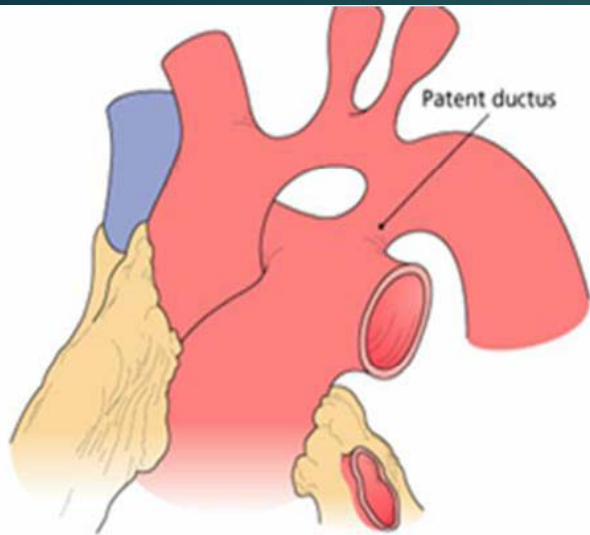

TIPUL INFANTIL



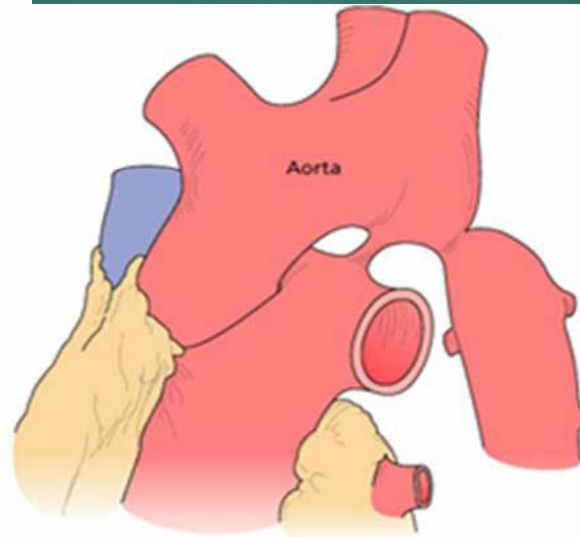

TIPUL ADULT



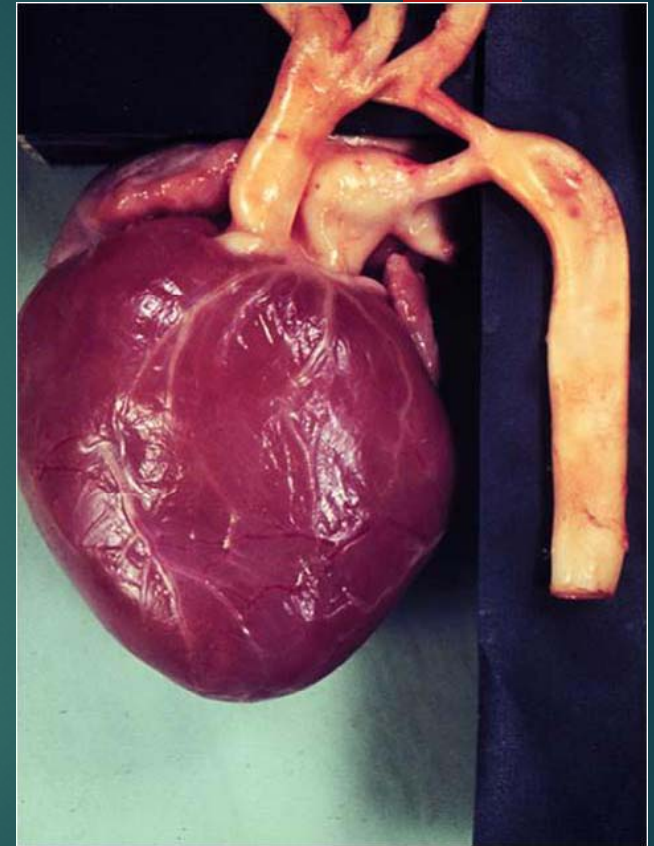

TIPUL INFANTIL



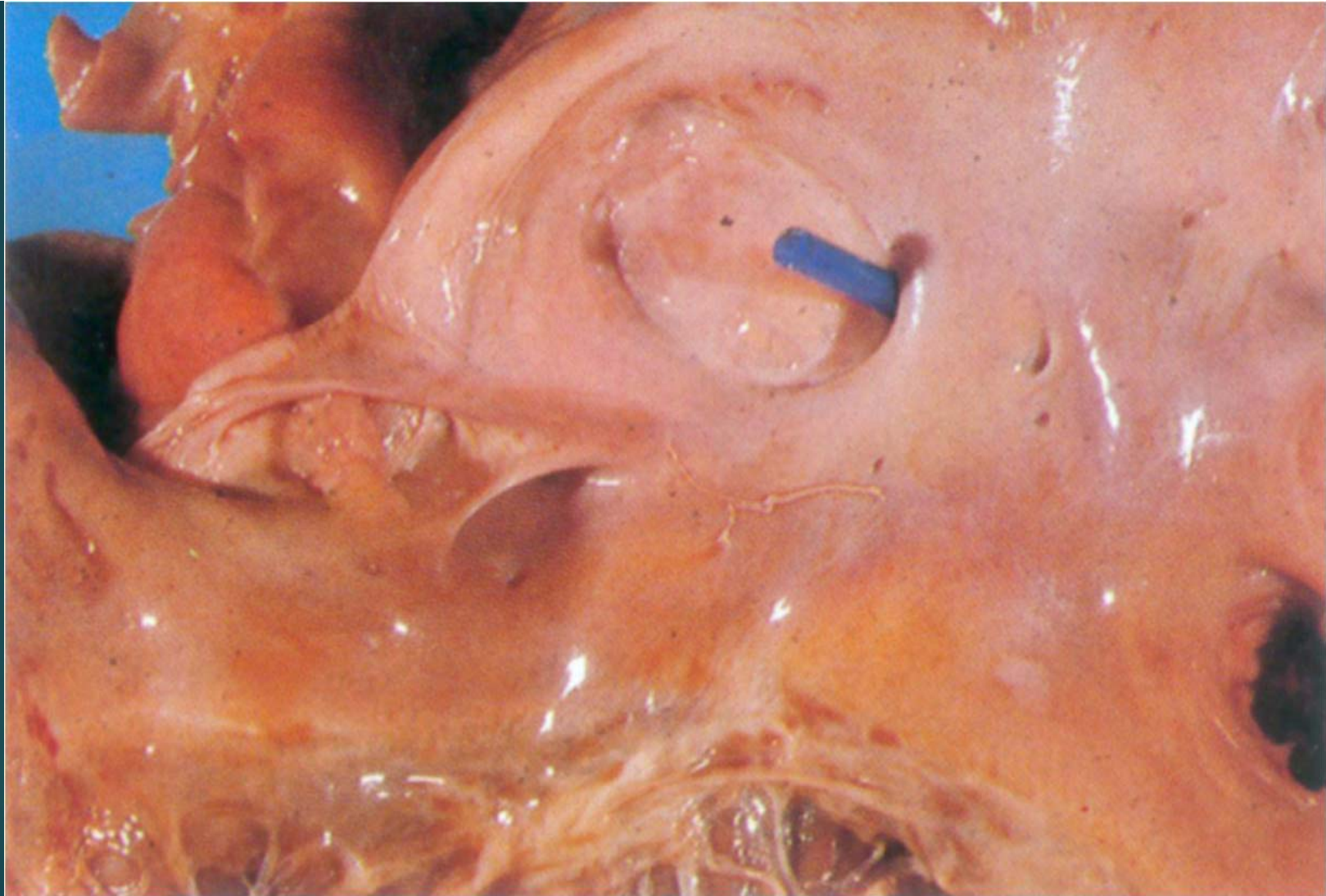

PERSISTENTA FORAMEN OVALE

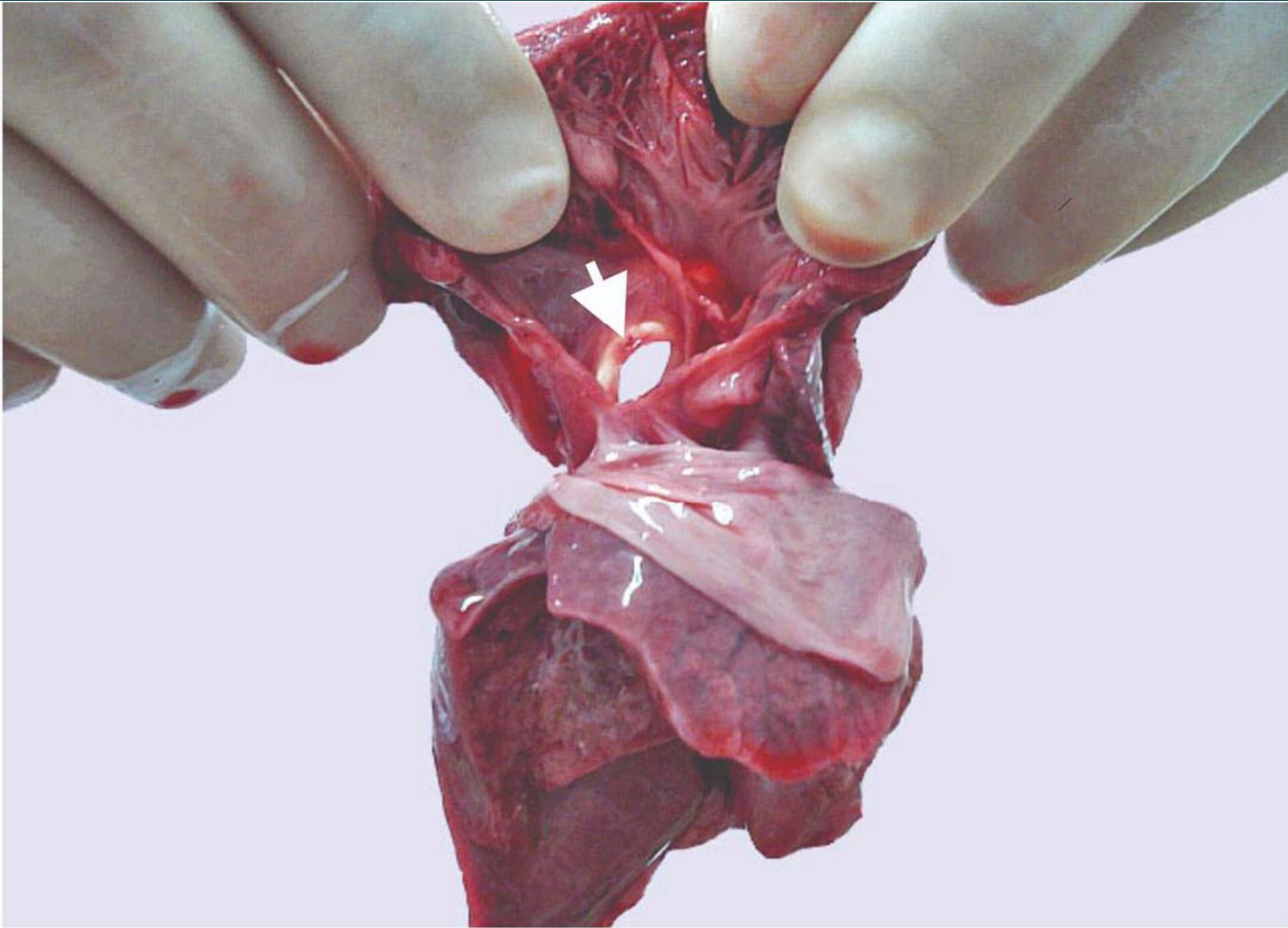

DEFECT DE SEPT INTERVENTICULAR SITUAT JOS



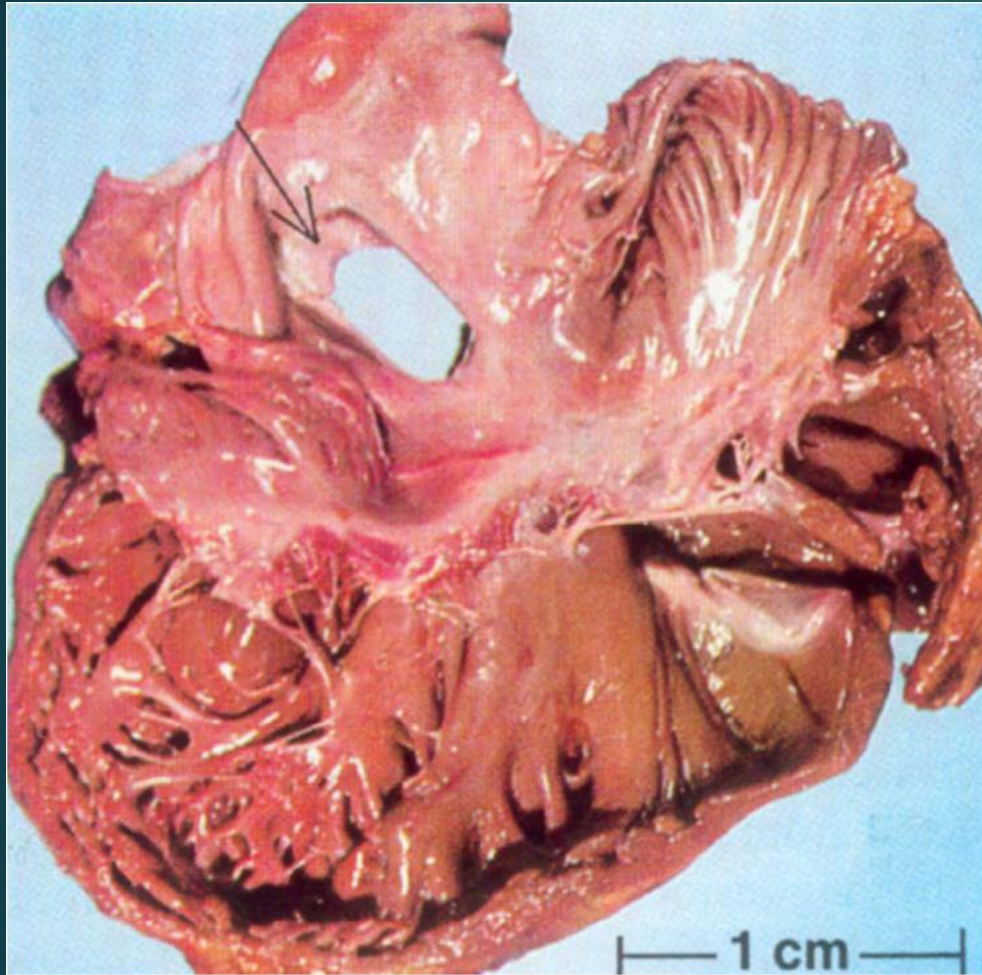

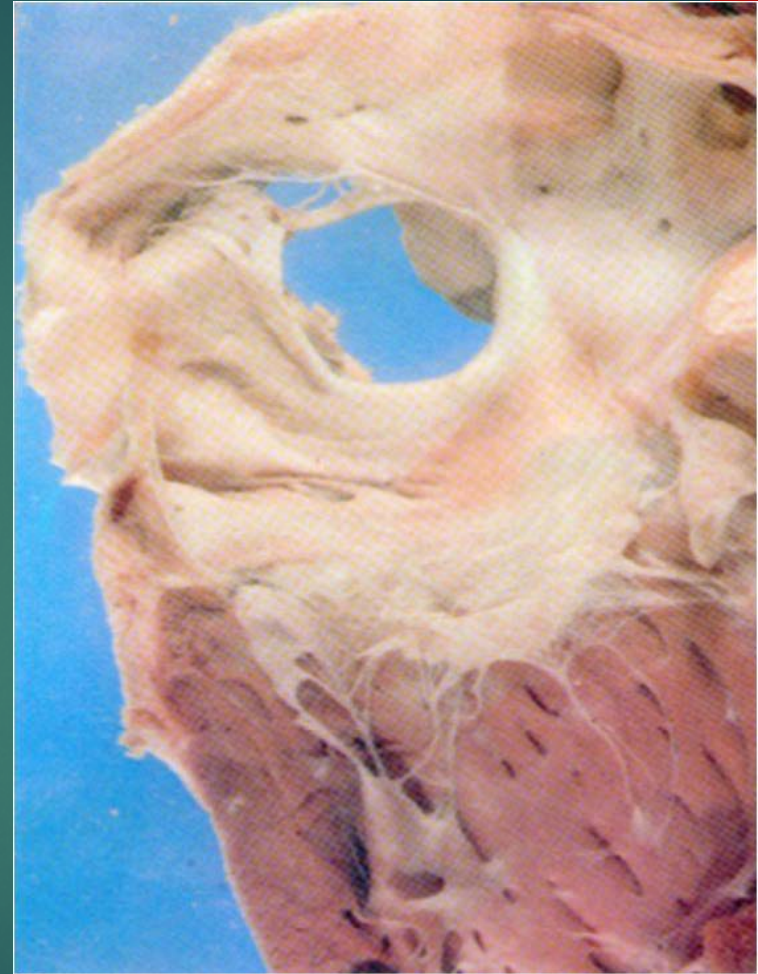

DEFECT DE SEPT INTERATRIAL SIUAT INALT

ATRIUL COMUN

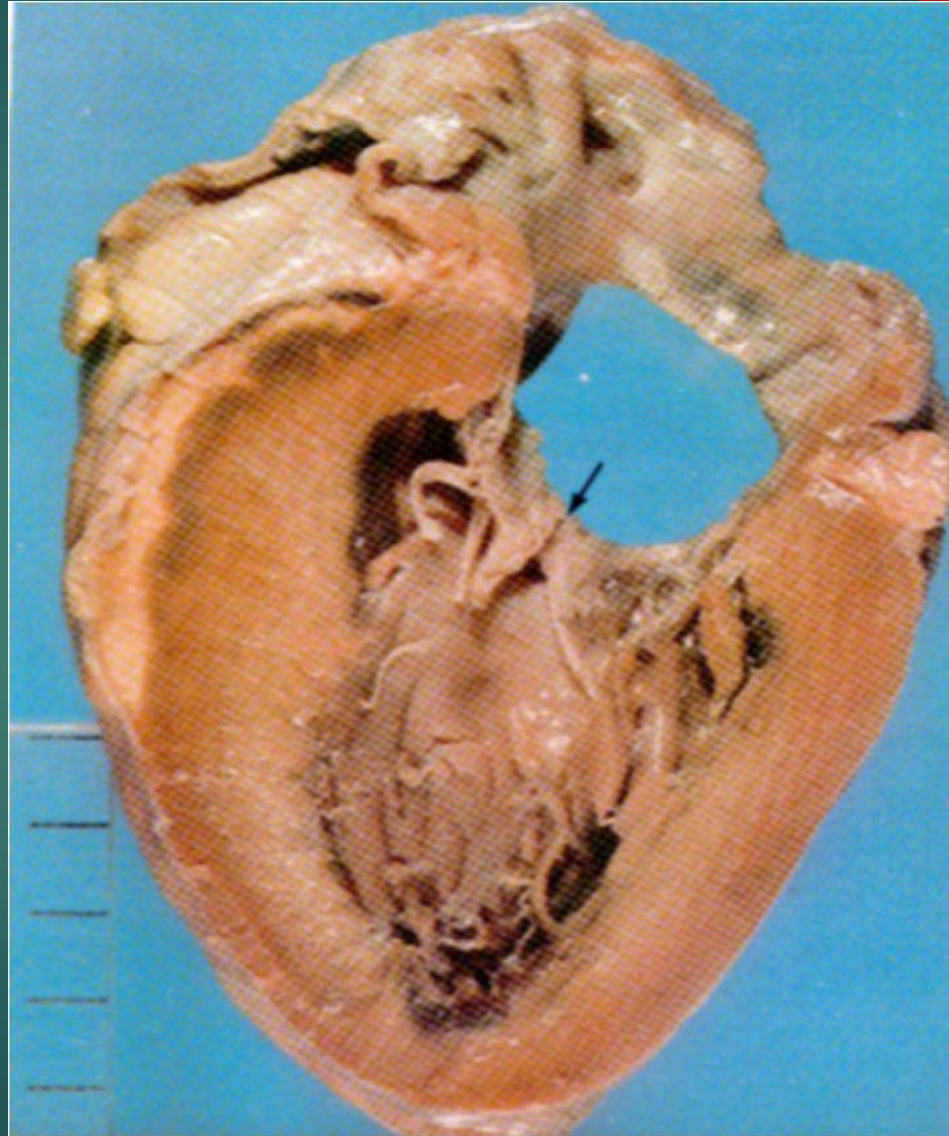

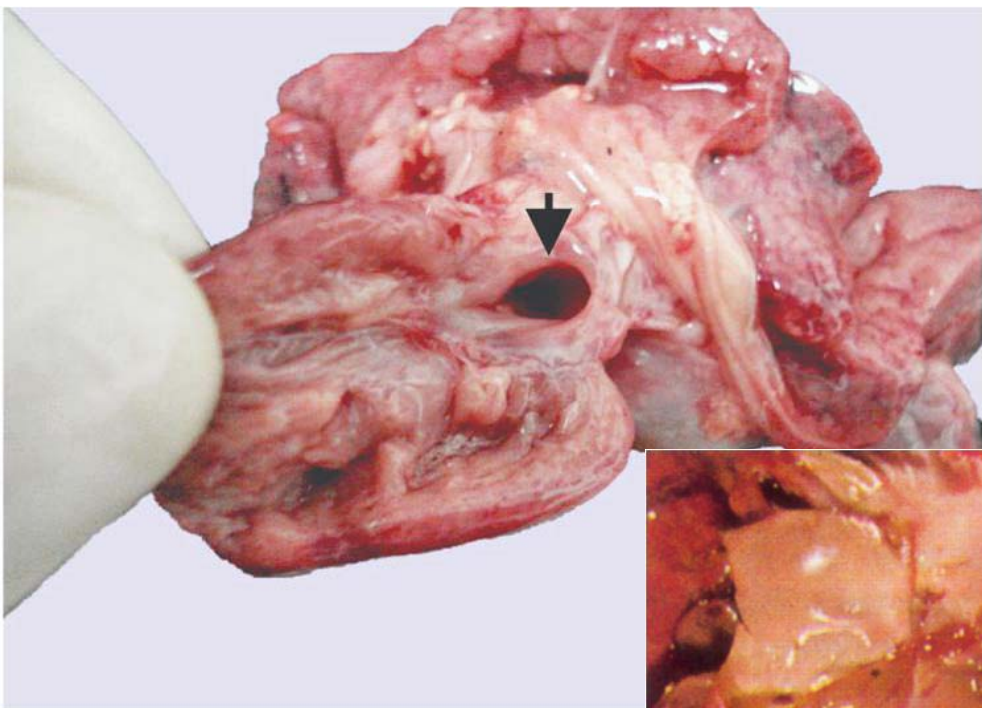

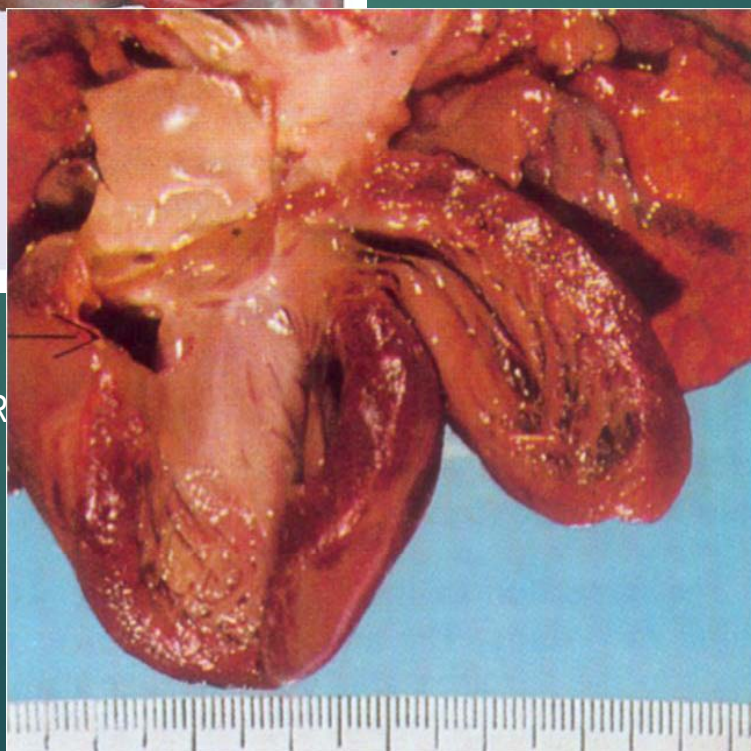

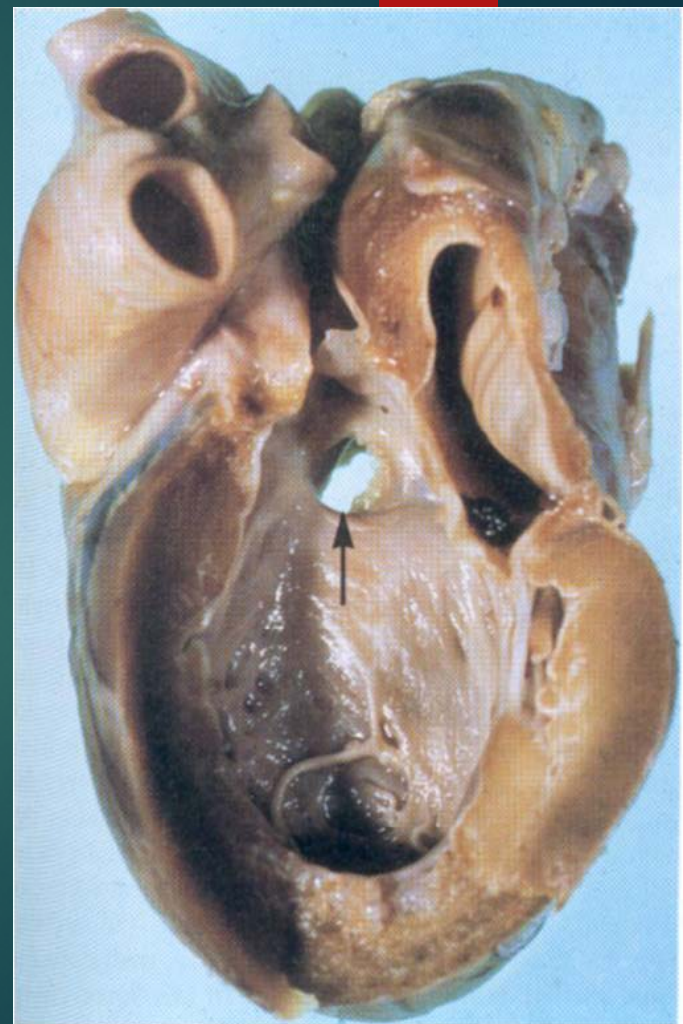

DEFECT DE SEPT INTERVENTICULAR
SITUAT INALT (PORTIUNEA
MEMBRANOASA A SEPTULUI)

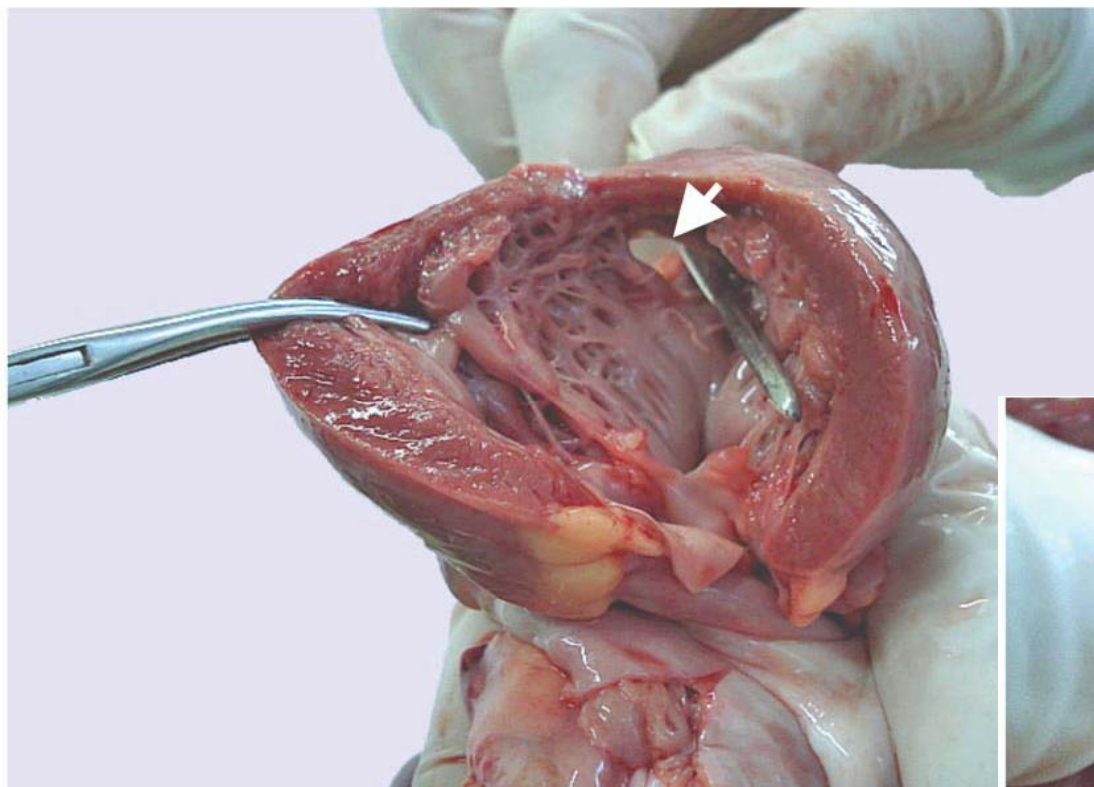

DEFECT DE SEPT INTERVENTICULAR SITUAT
JOS (PORTIUNEA MUSCULARA A SEPTULUI)



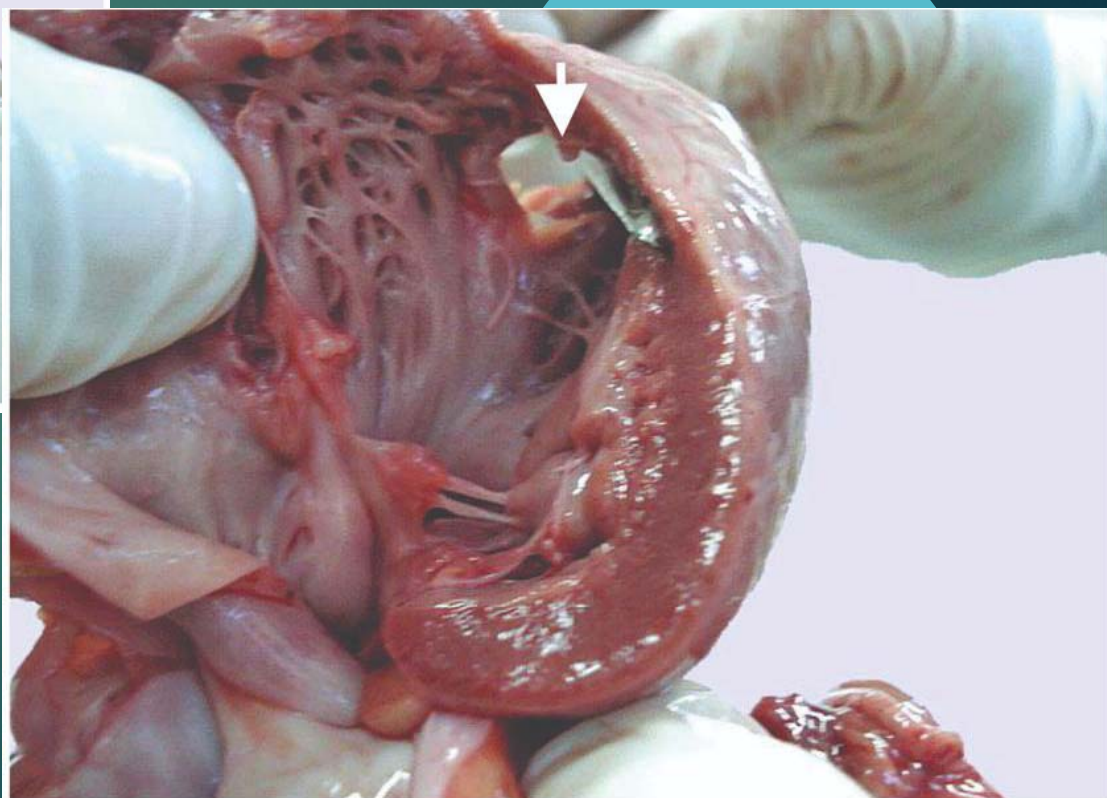

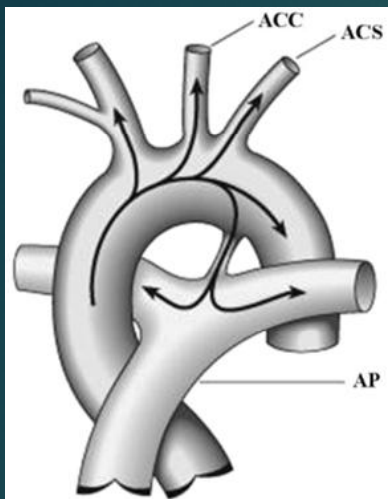

PERSISTENTA CANALULUI ARTERIAL



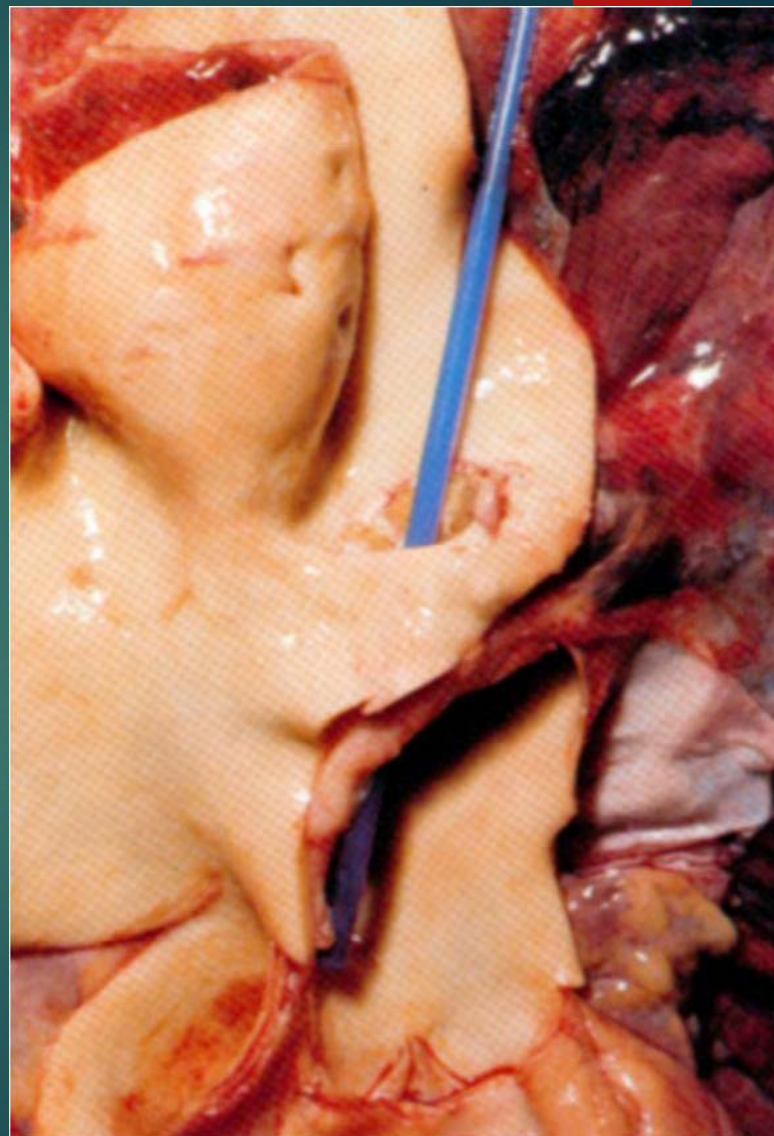

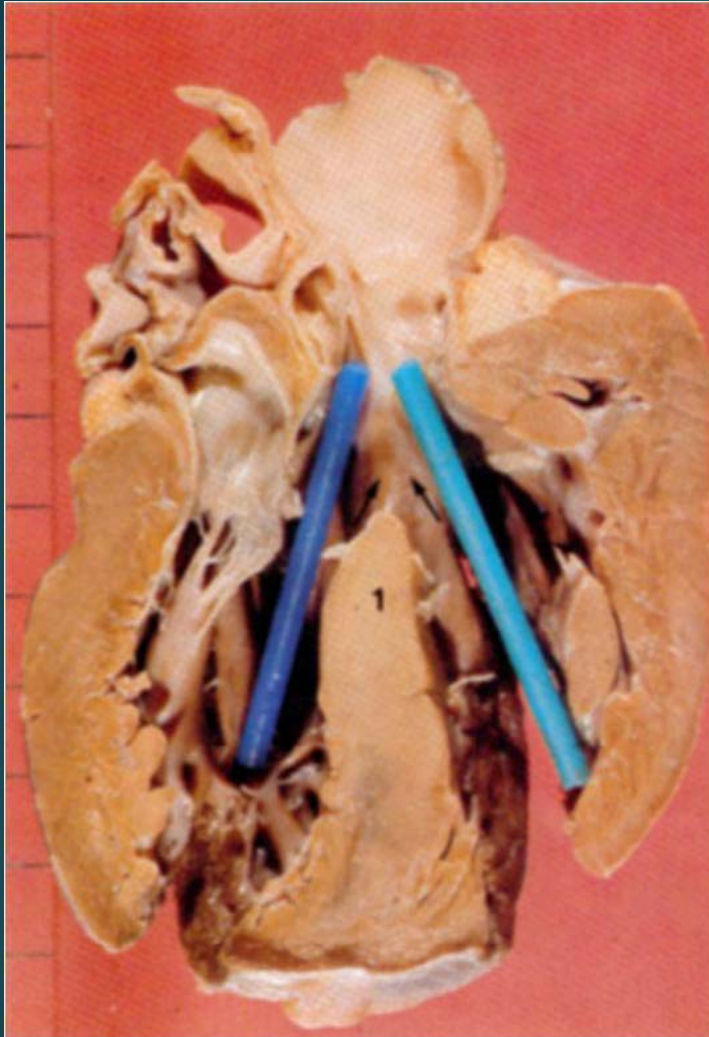

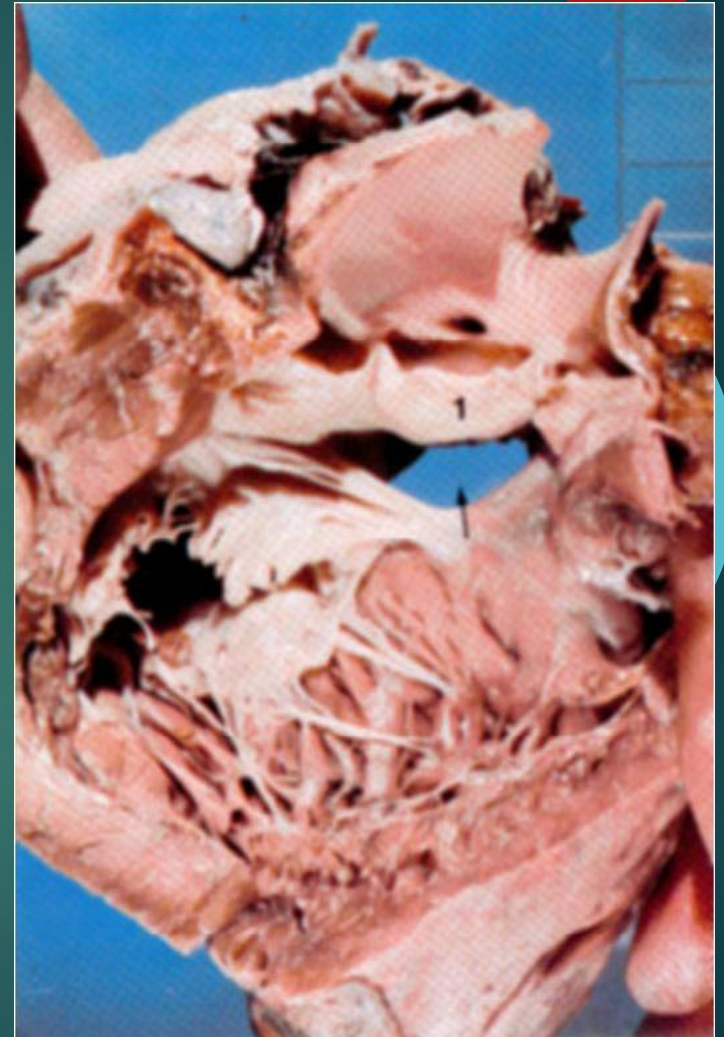

TETRALOGIA FALLOT

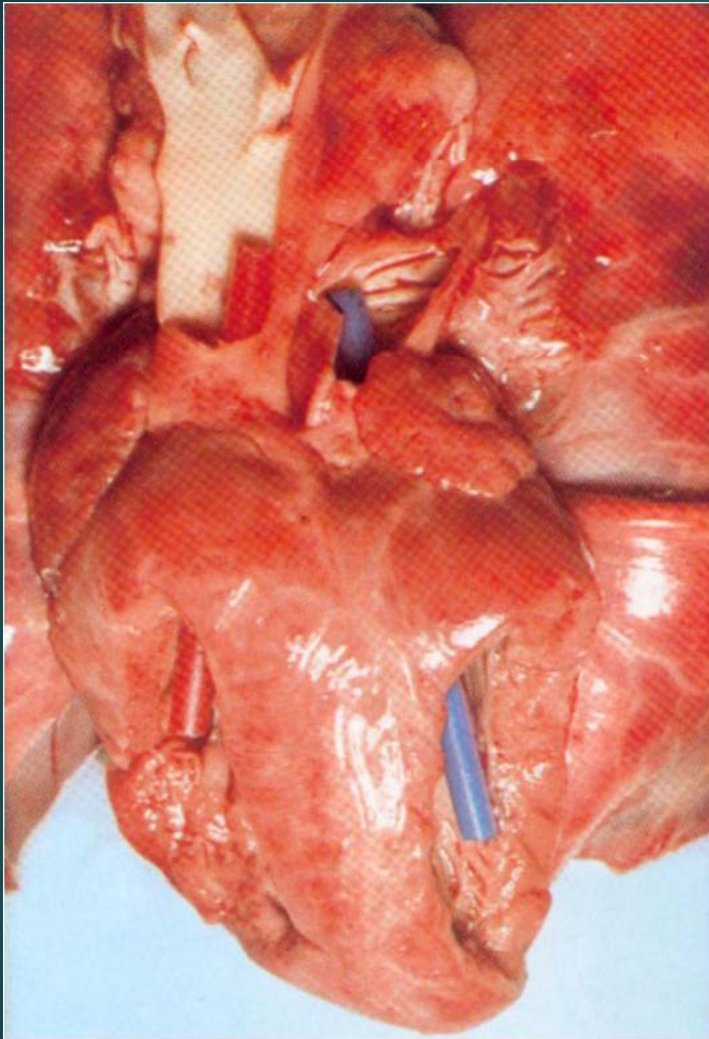

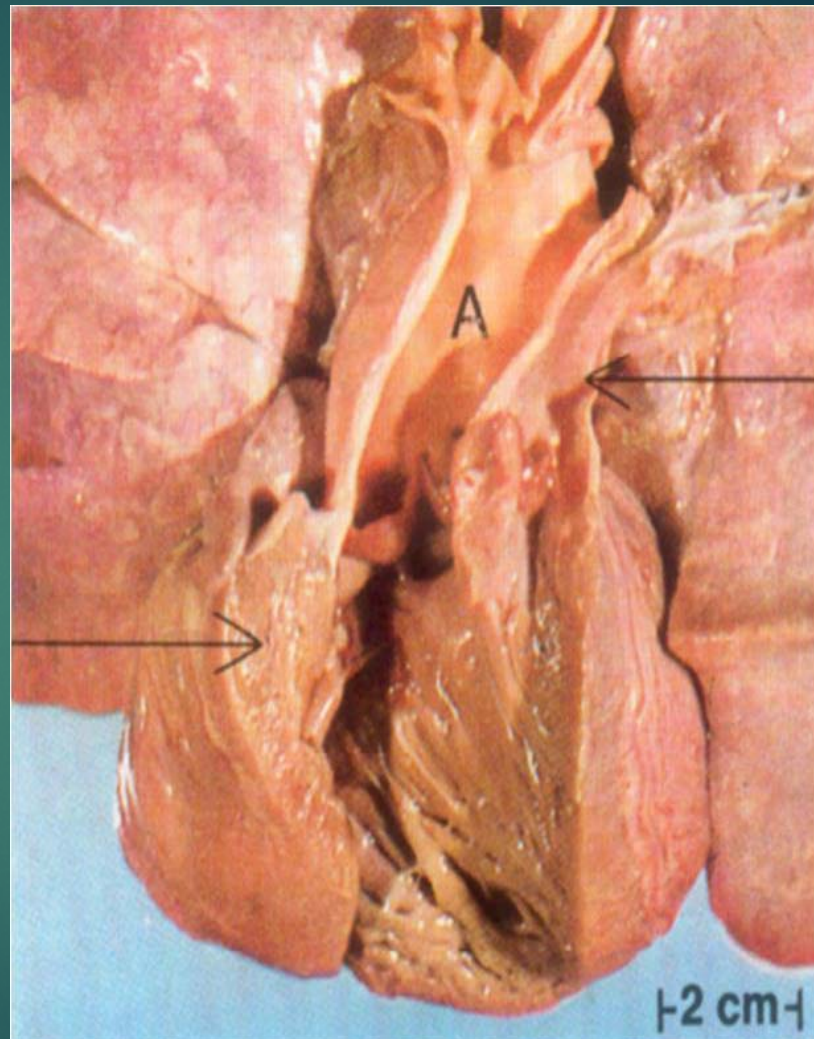

TRANSPOZITIA VASELOR MARI

BOALA
REUMATISMALA



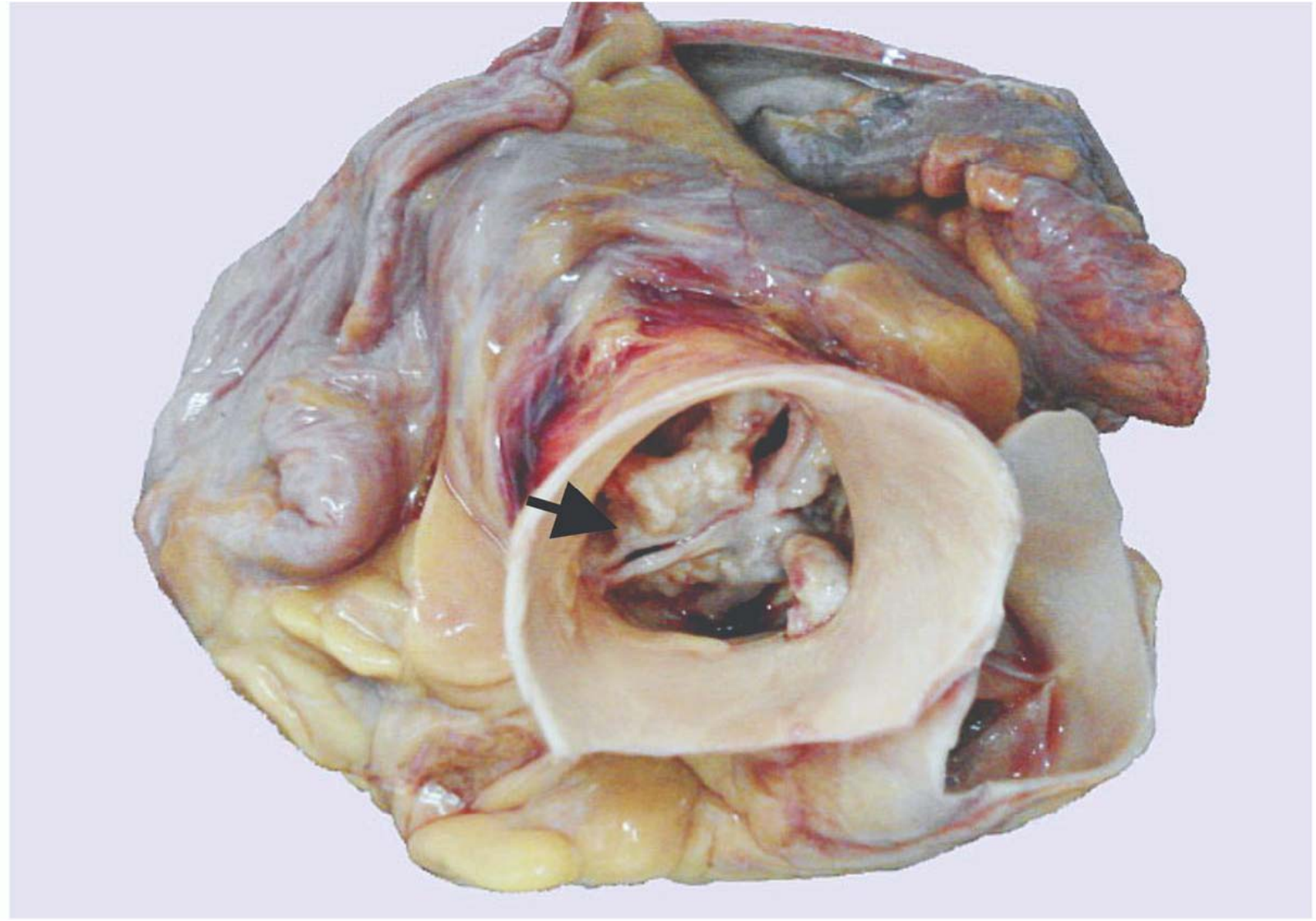

ENDOCARDITA REUMATISMALA (VERUCOASA)



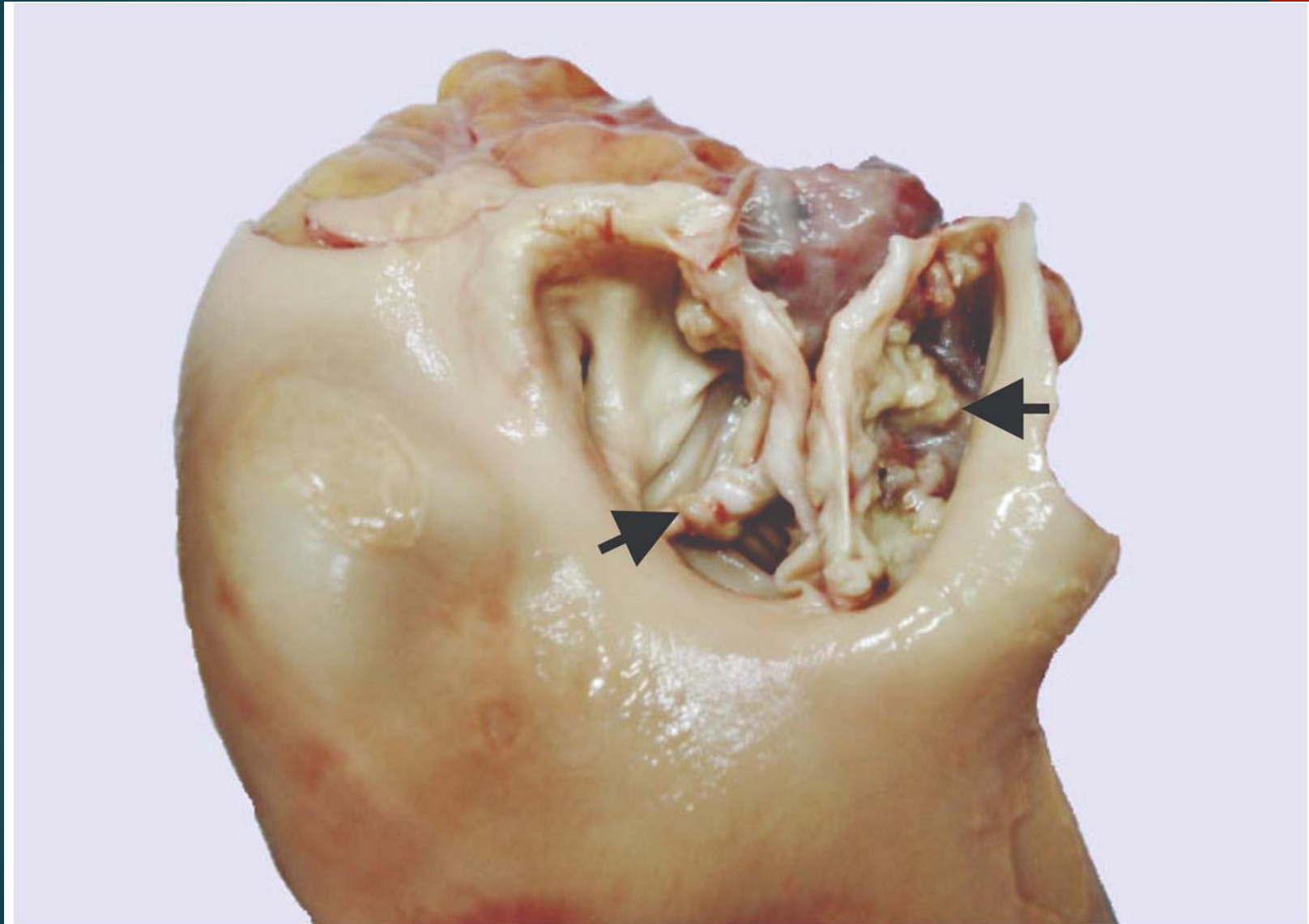

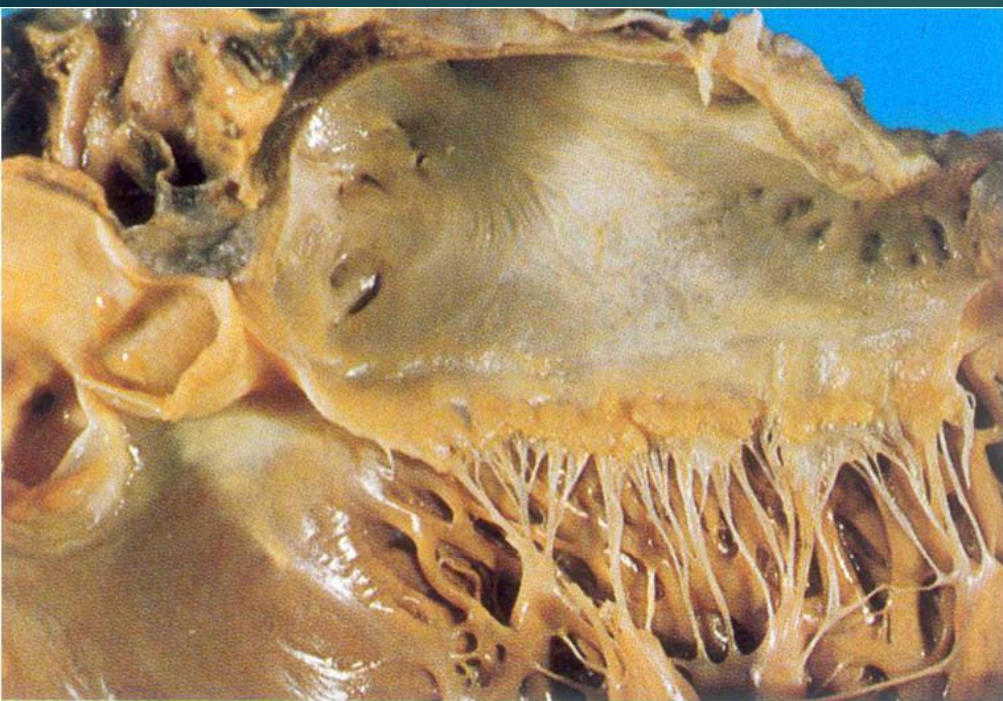

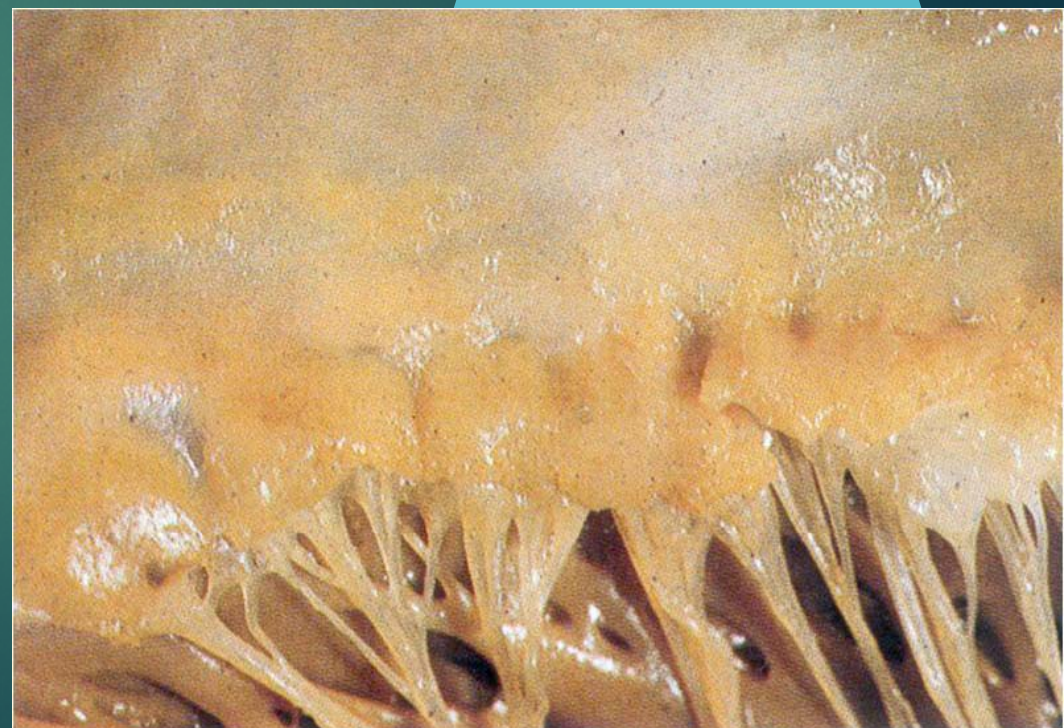

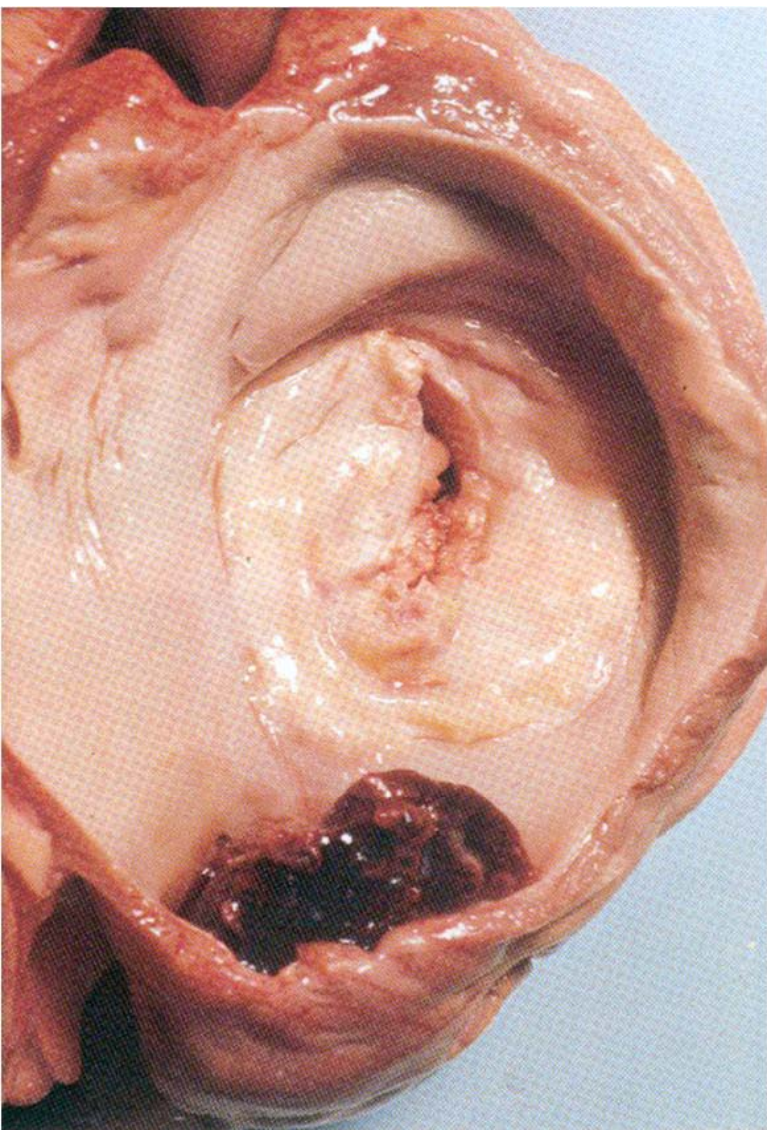

STENOZA MITRALA

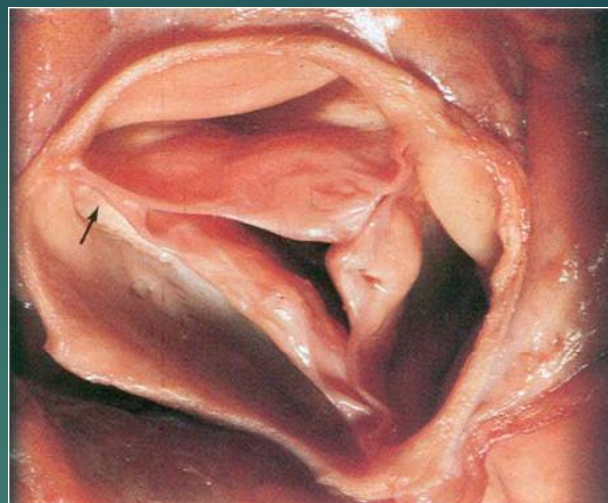

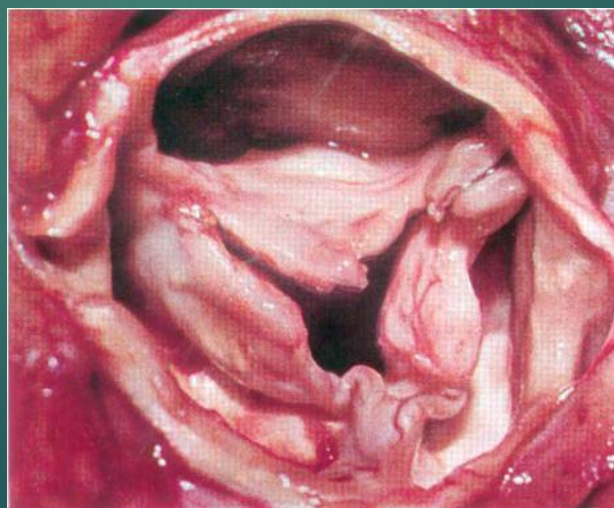

STENOZA AORTICA

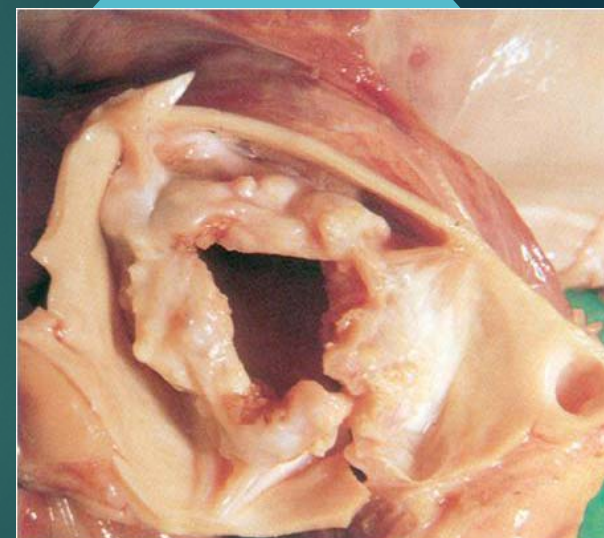

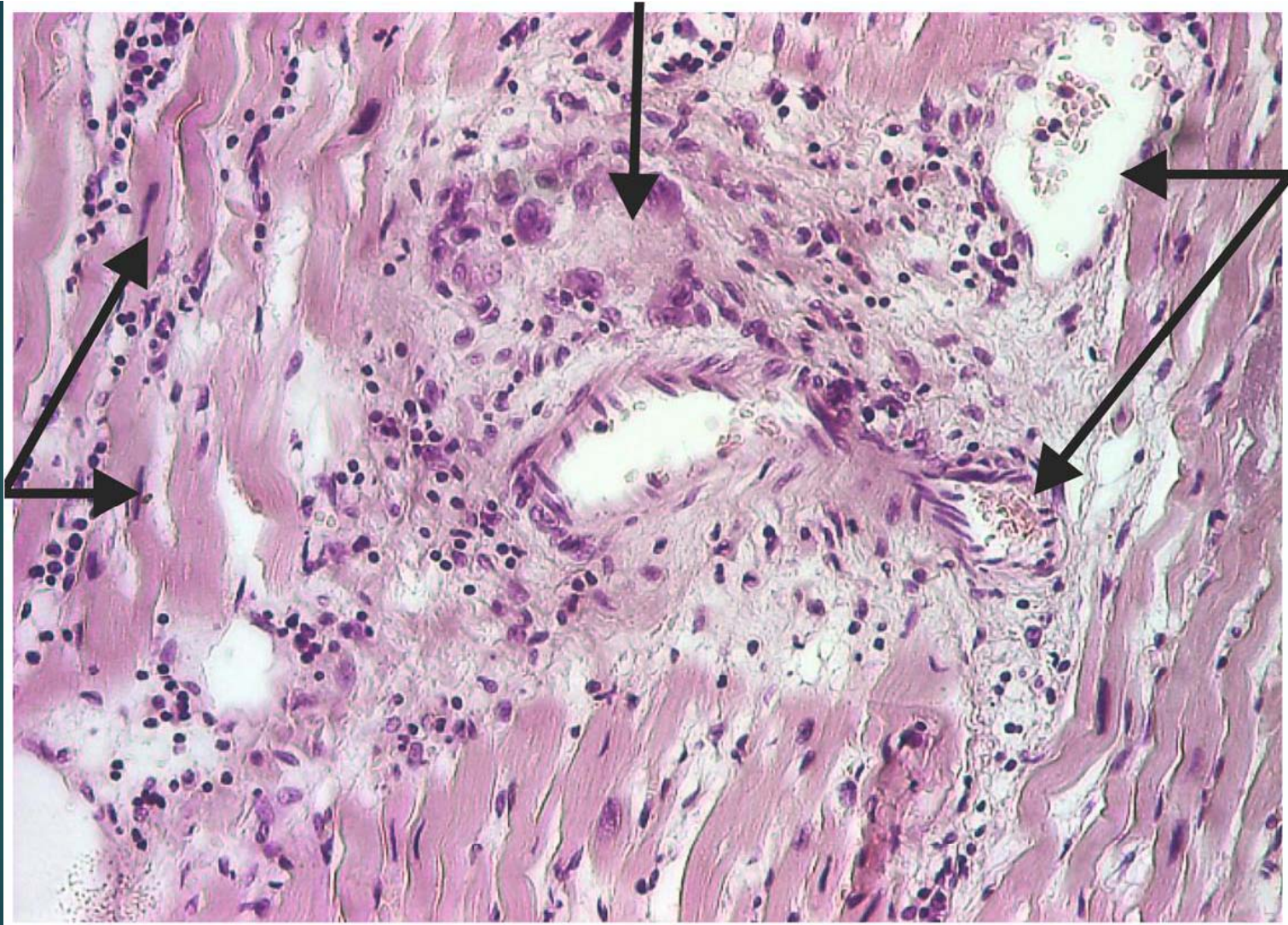

MIOCARDITA REUMATISMALA

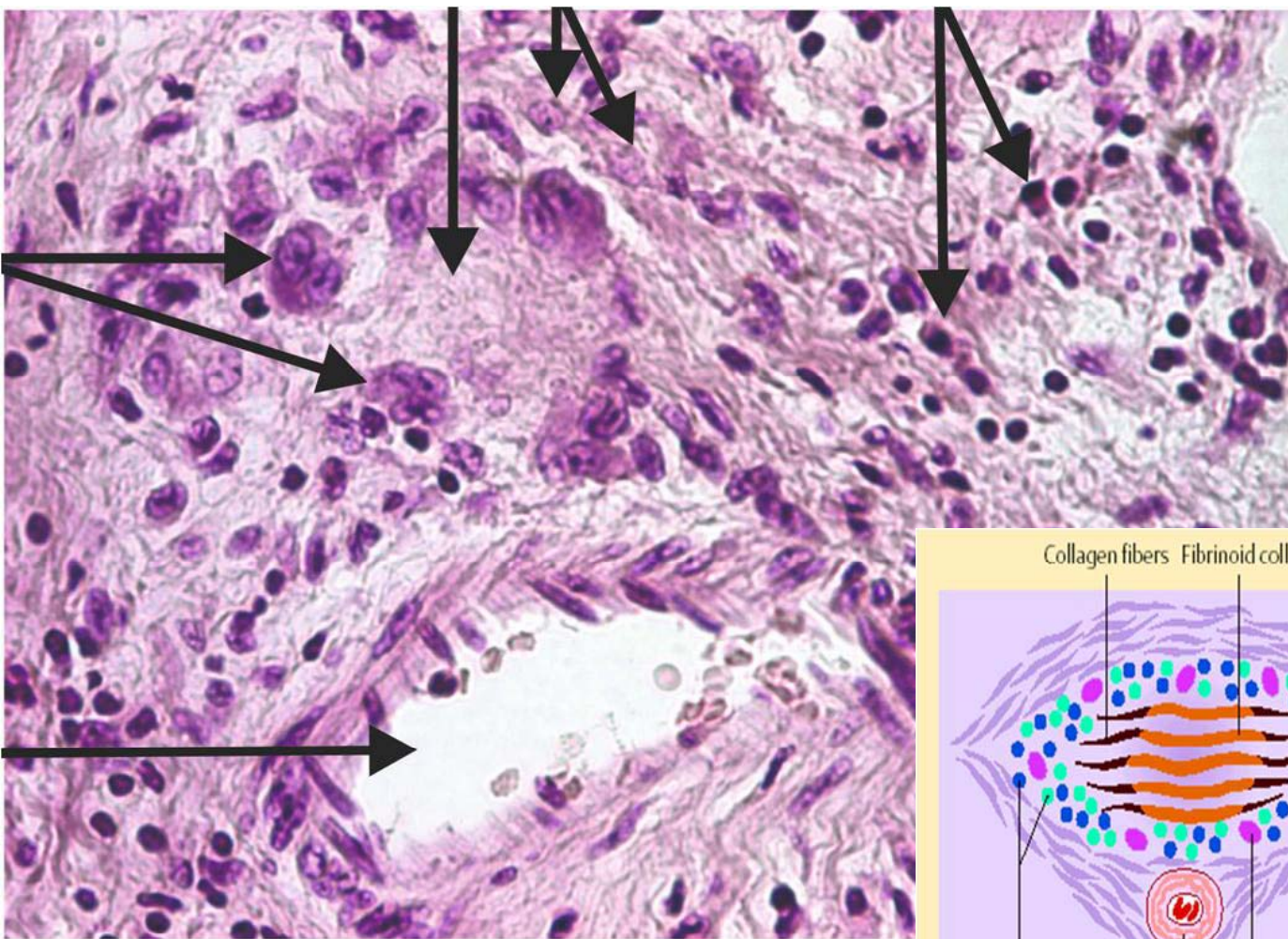

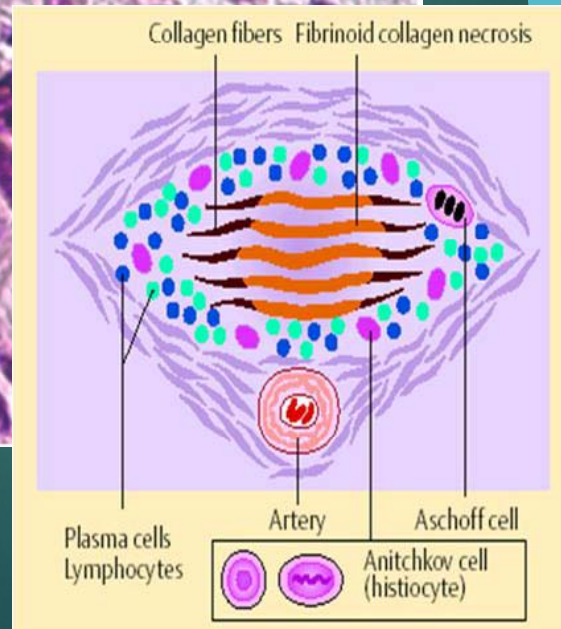

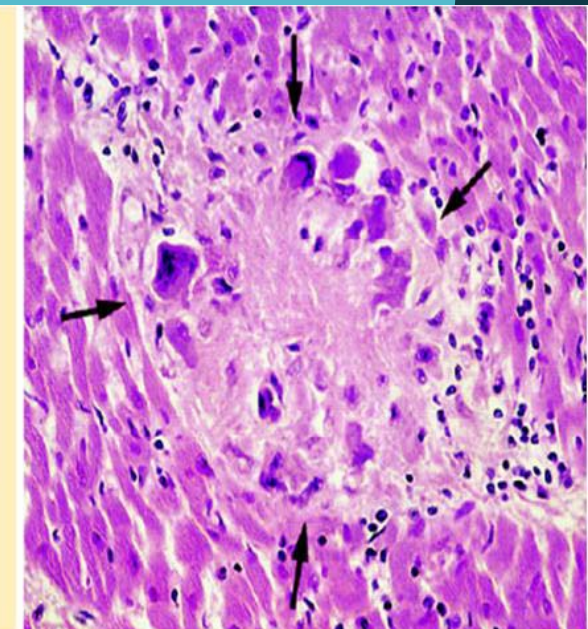

ENDOCARD

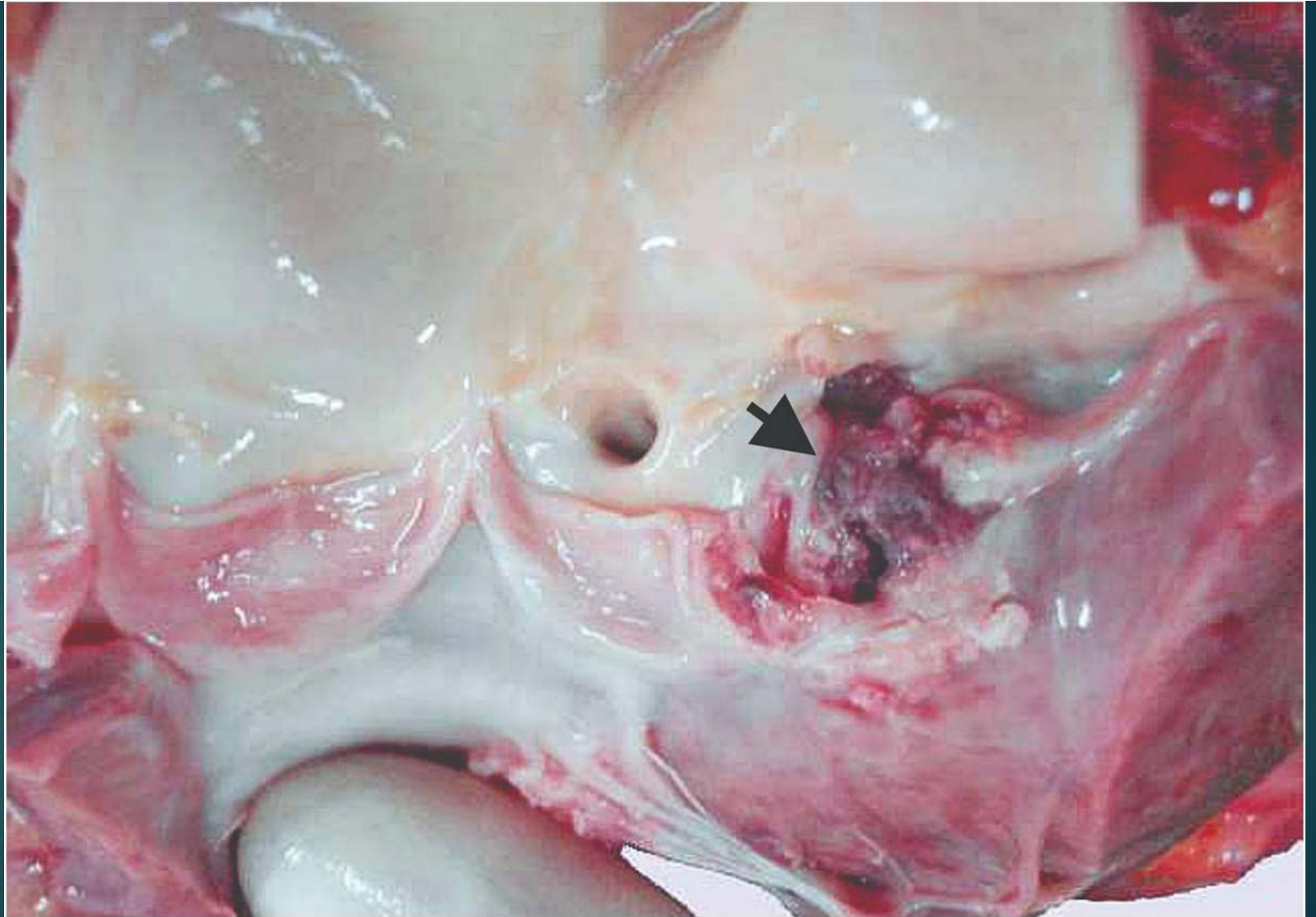

ENDOCARDITA BACTERIANA (VEGETANTA)



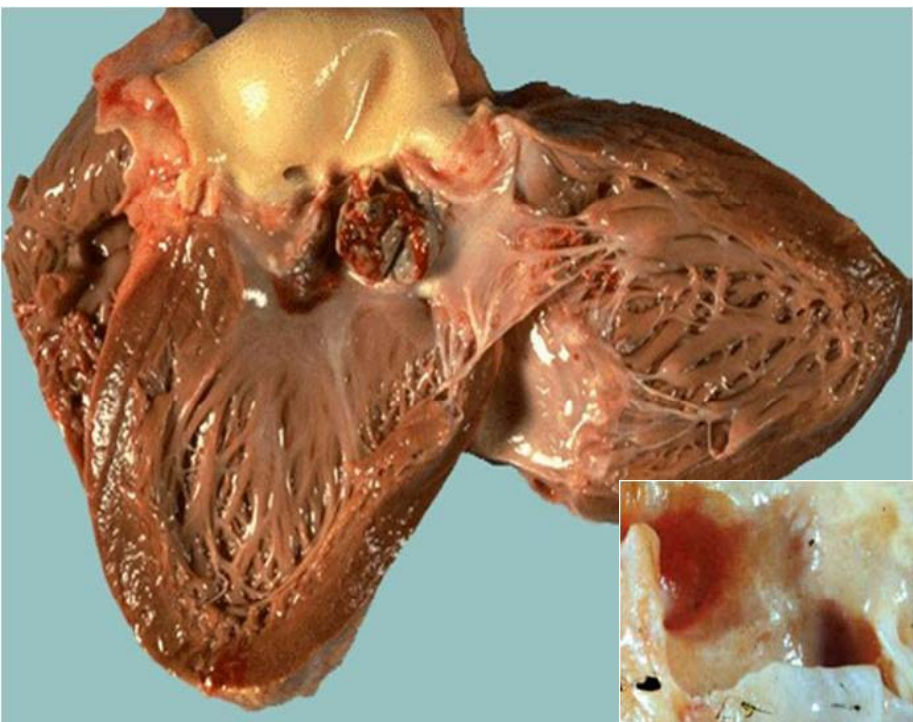

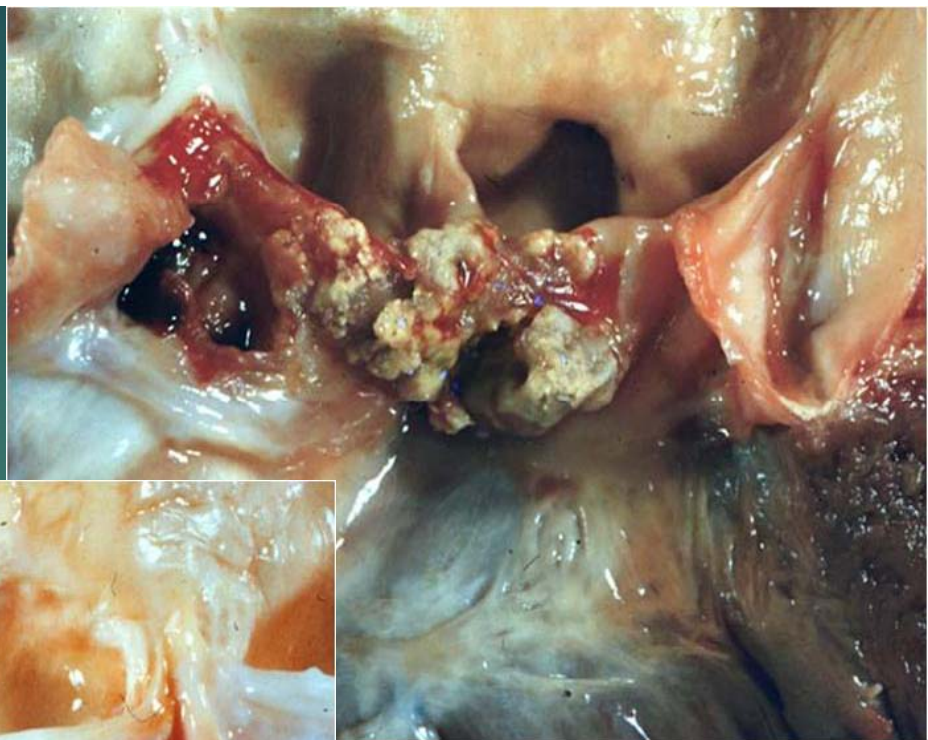

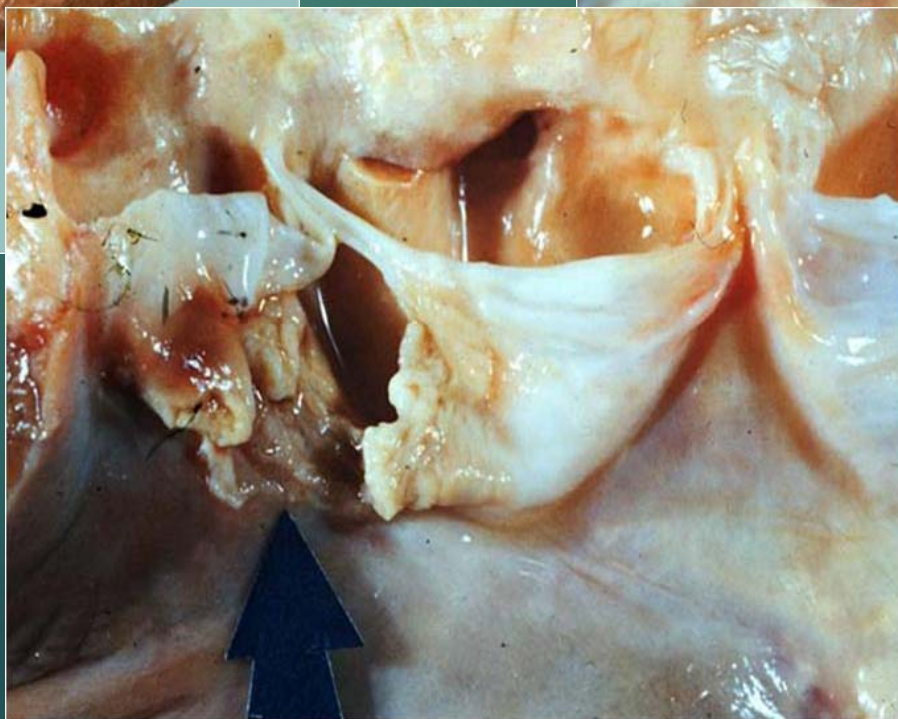

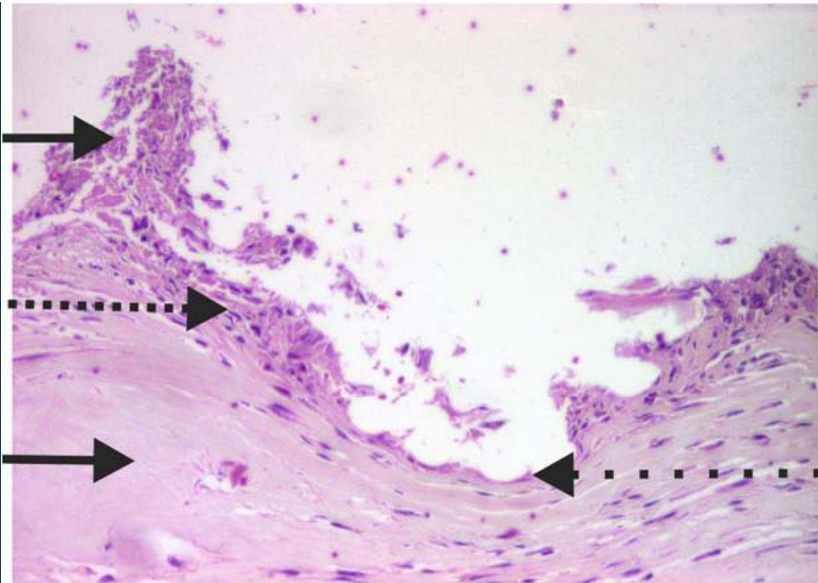

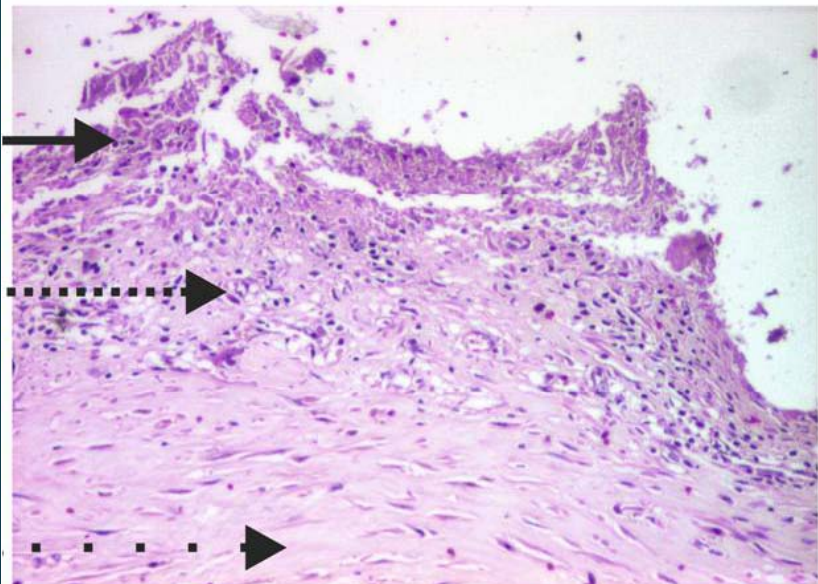

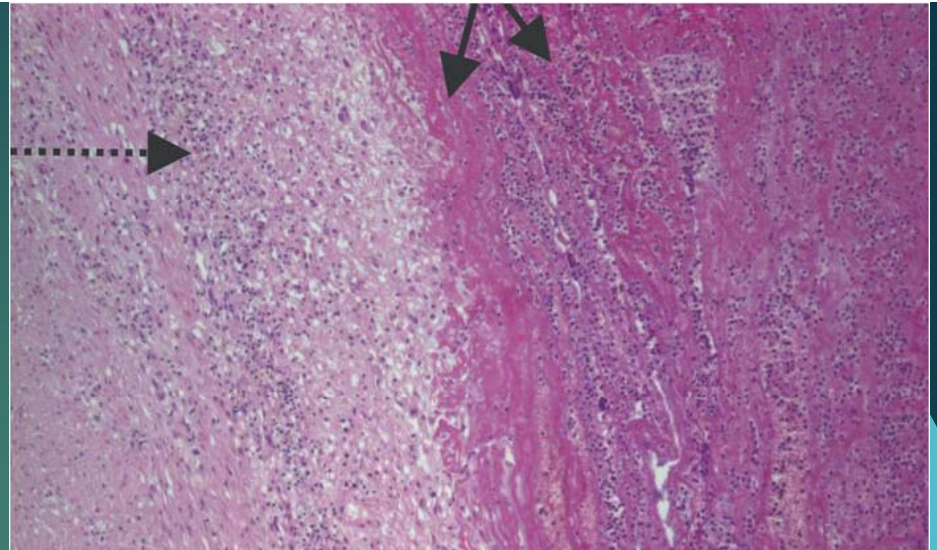

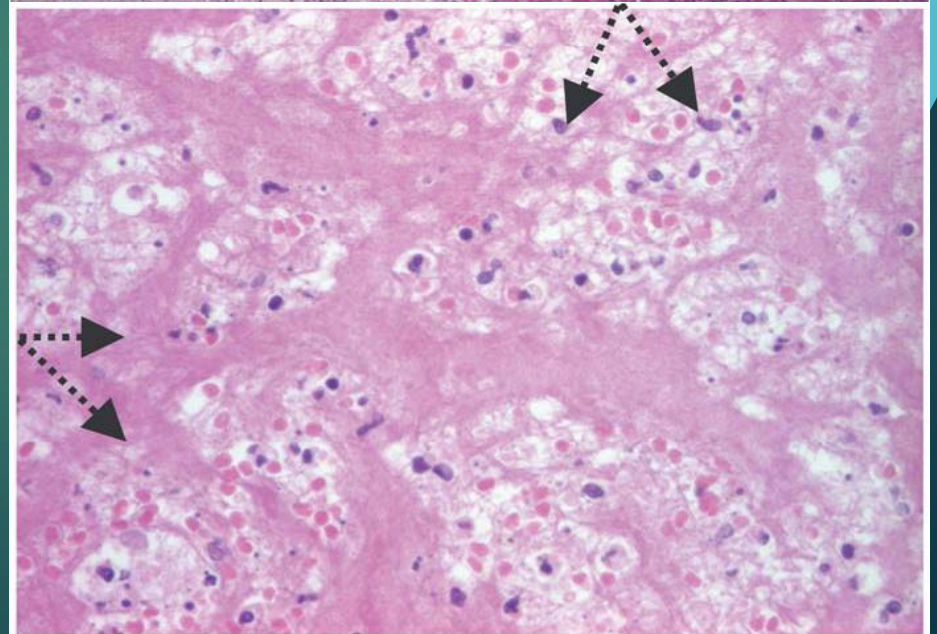

MIOCARD



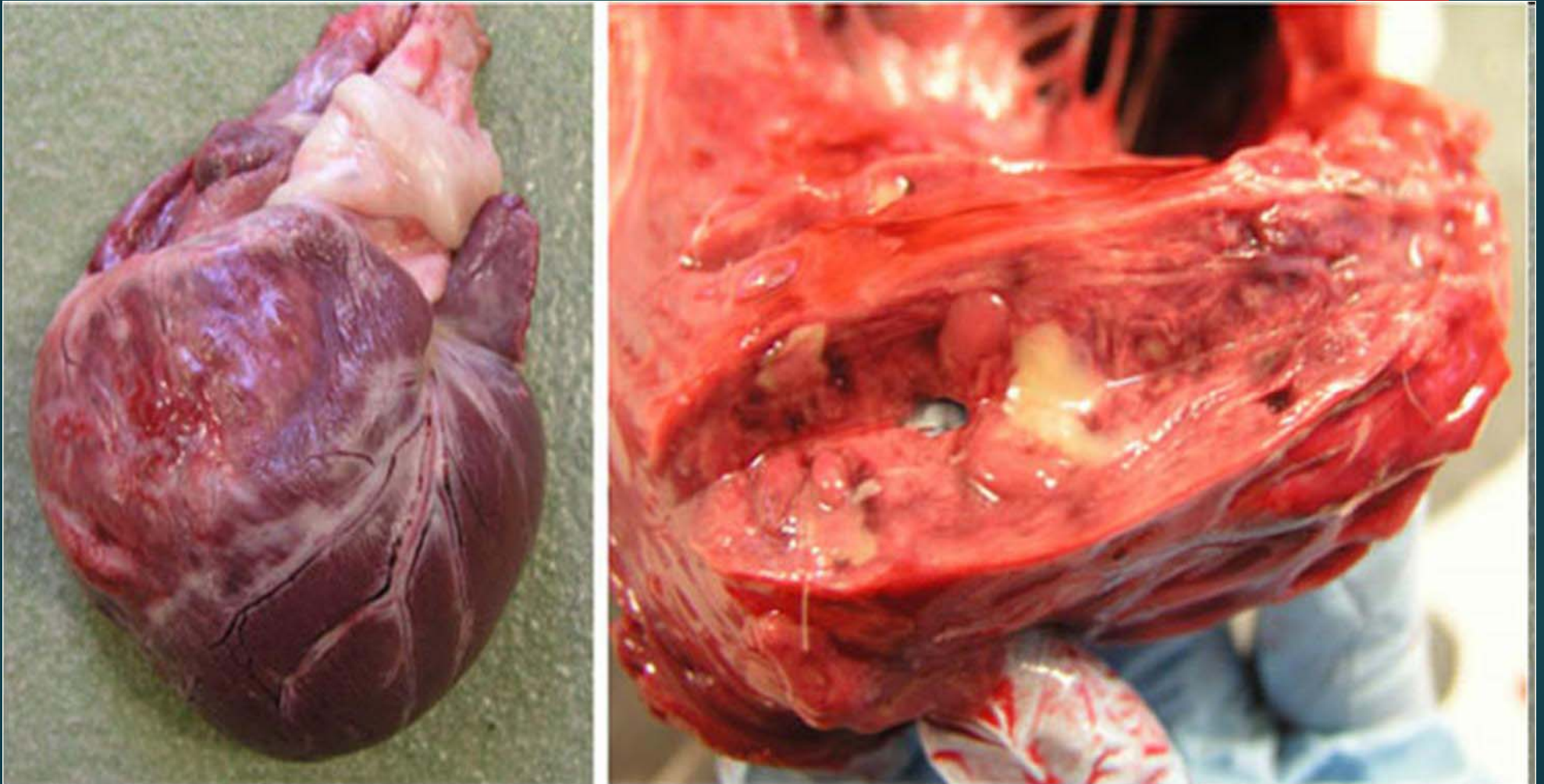

MIOCARDITA

PERICARD



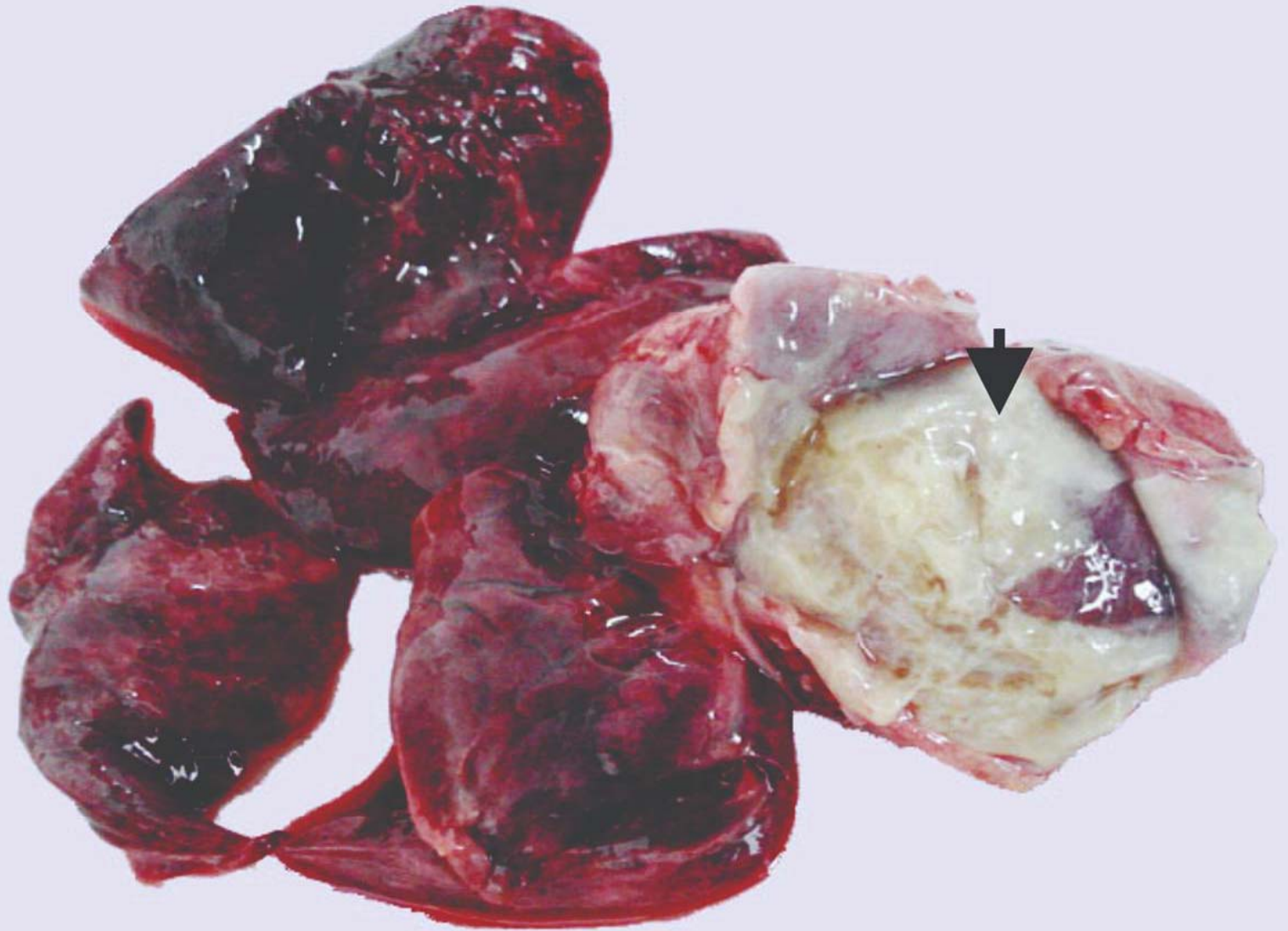

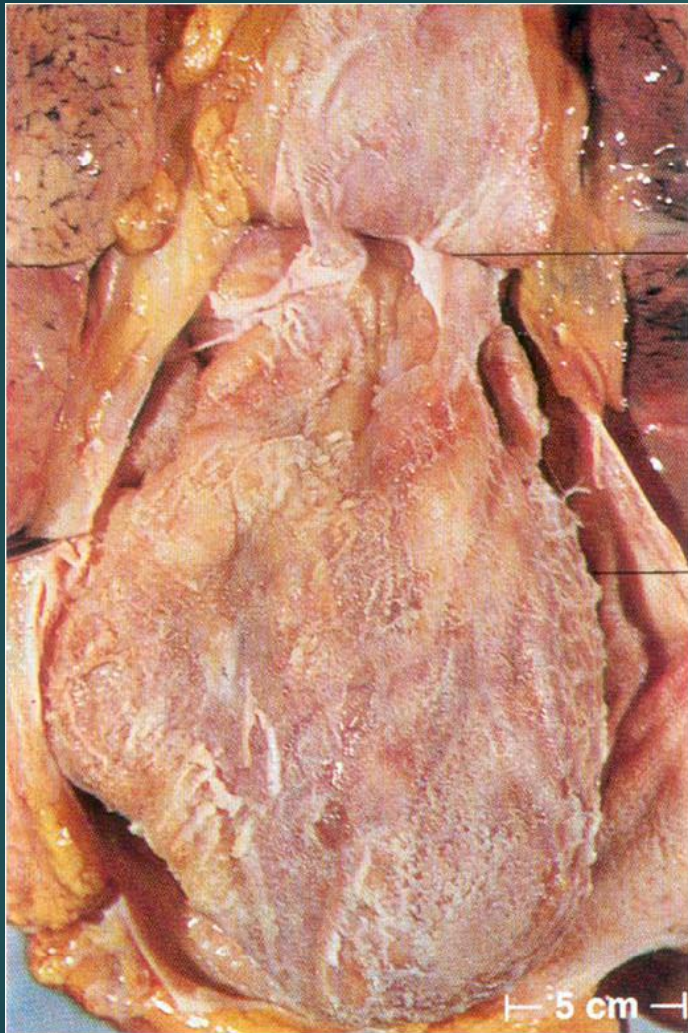

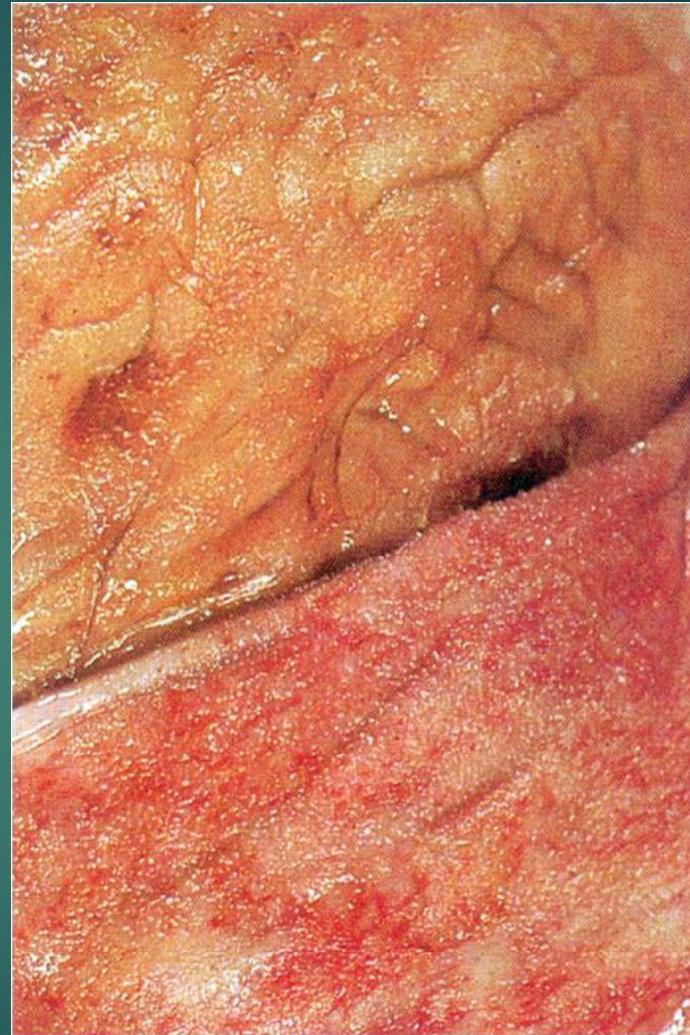

PERICARDITA FIBRINOASA



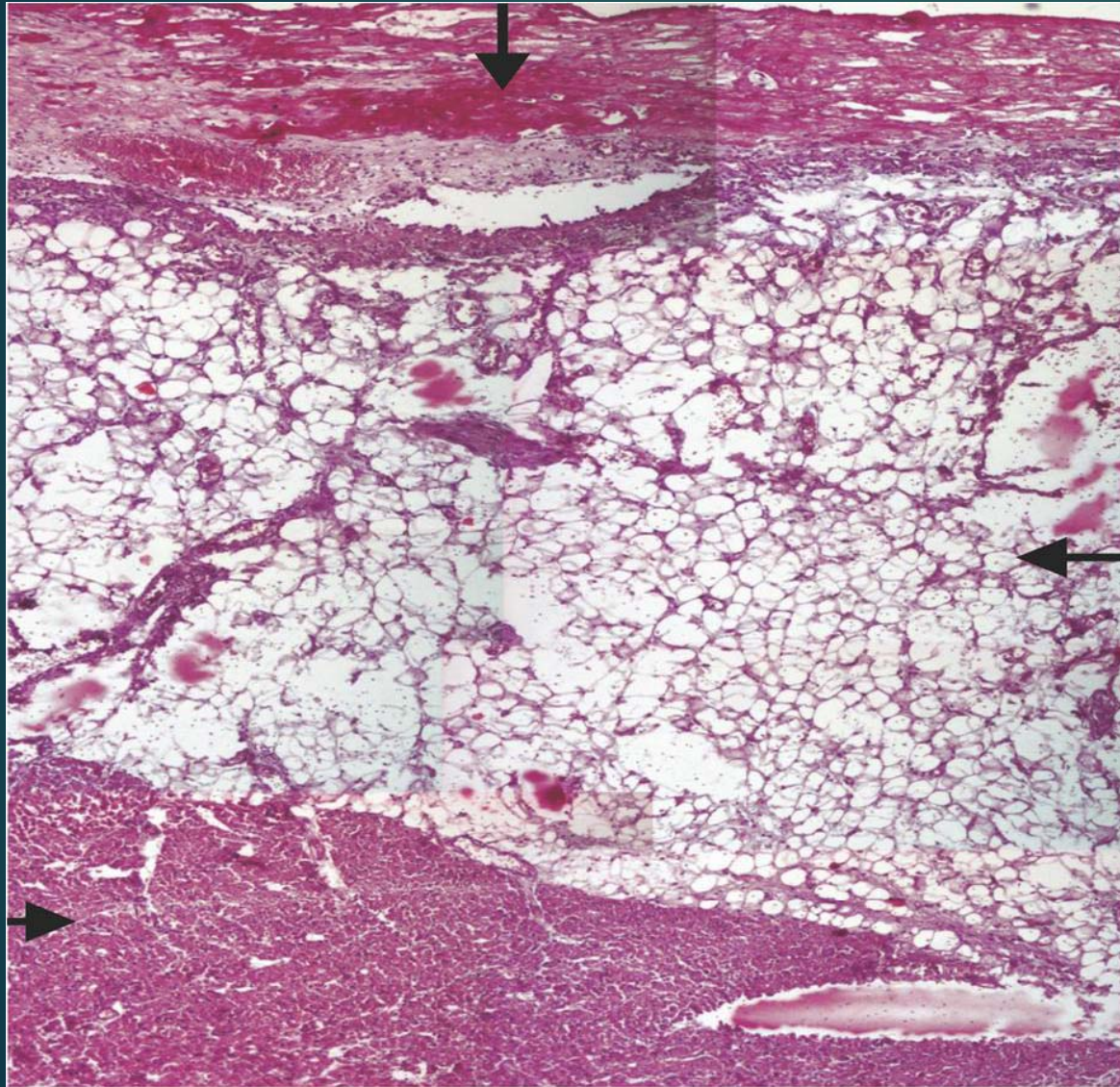

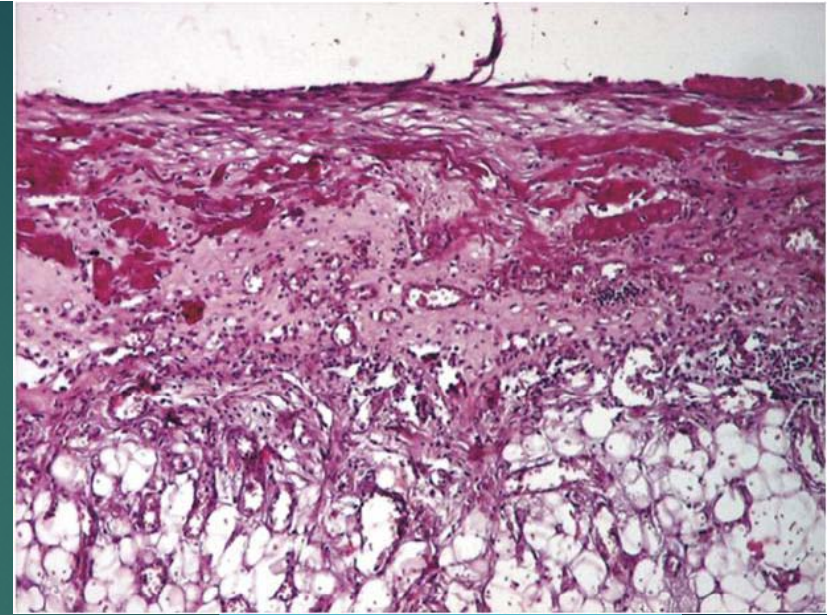

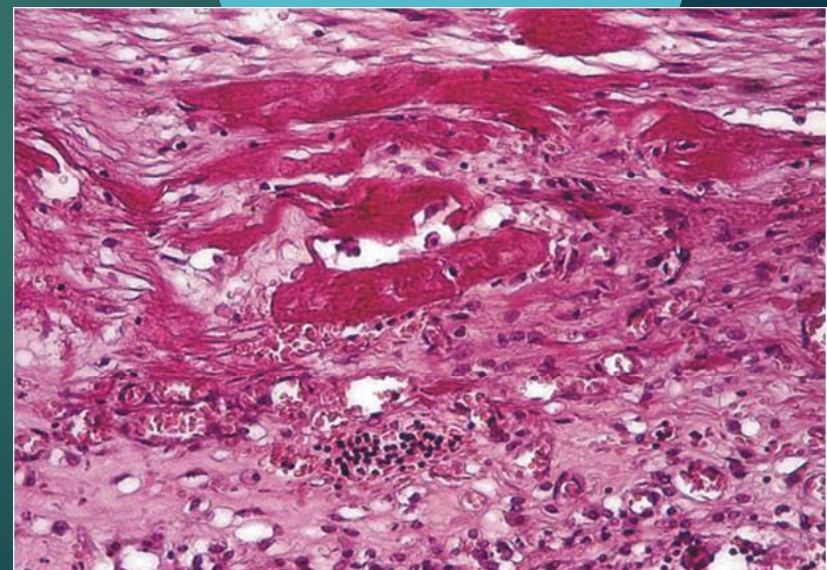

PERICARDITA HEMORAGICA





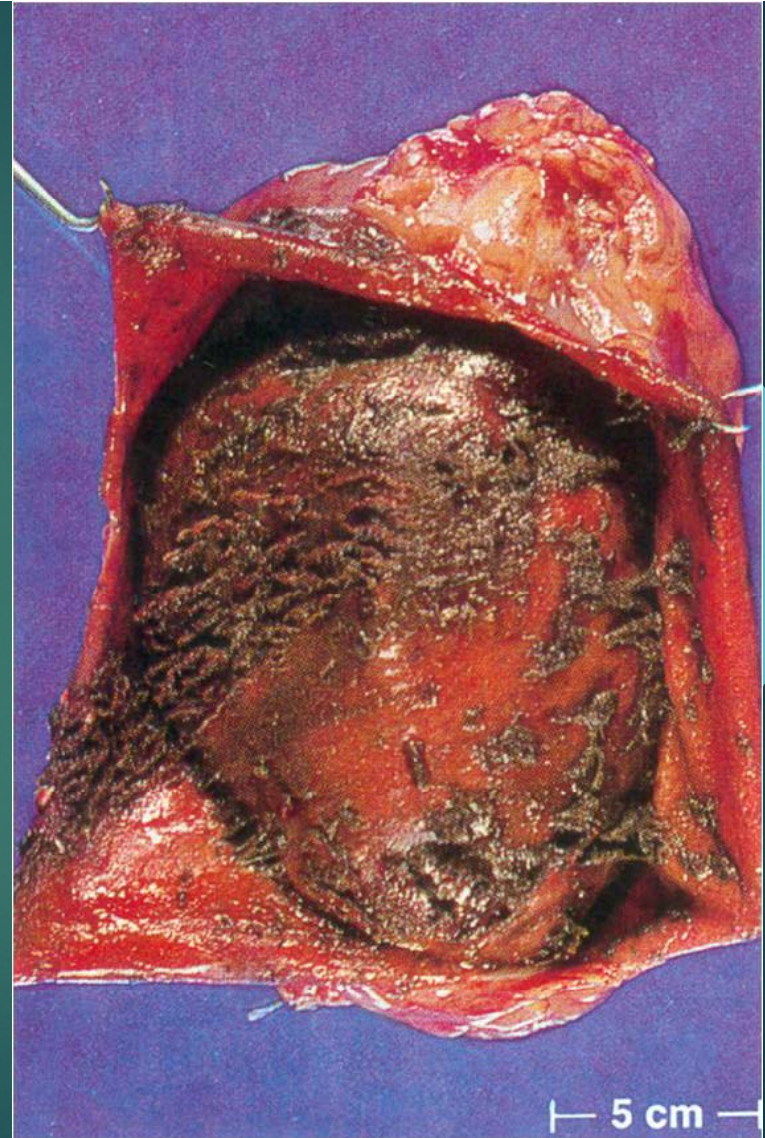

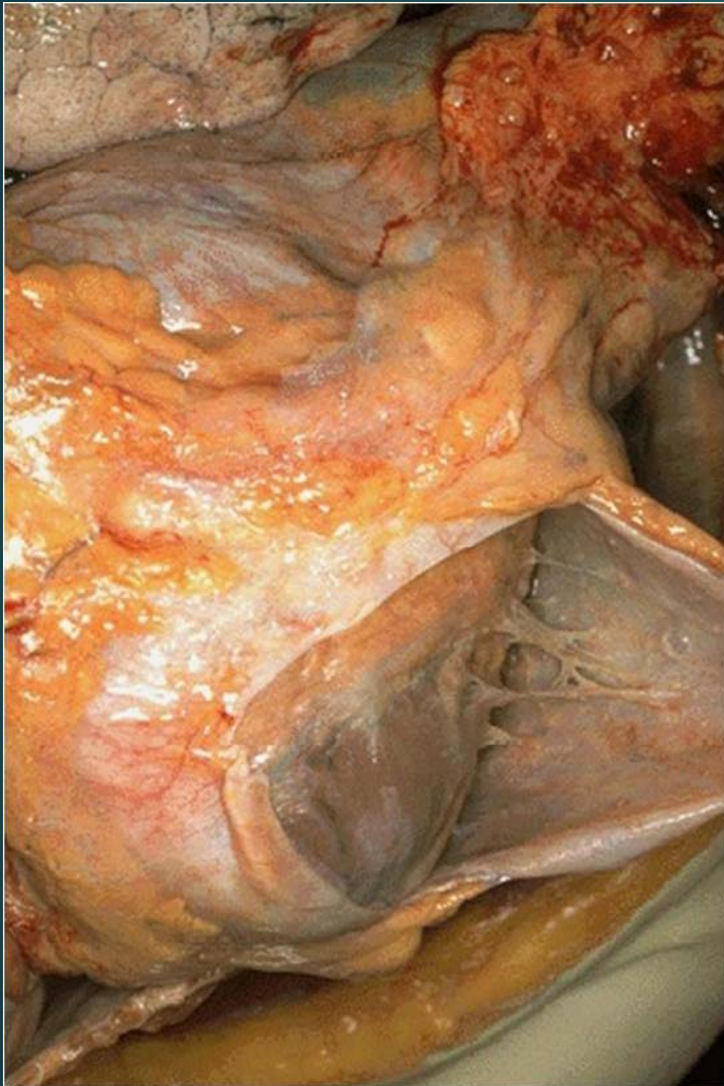

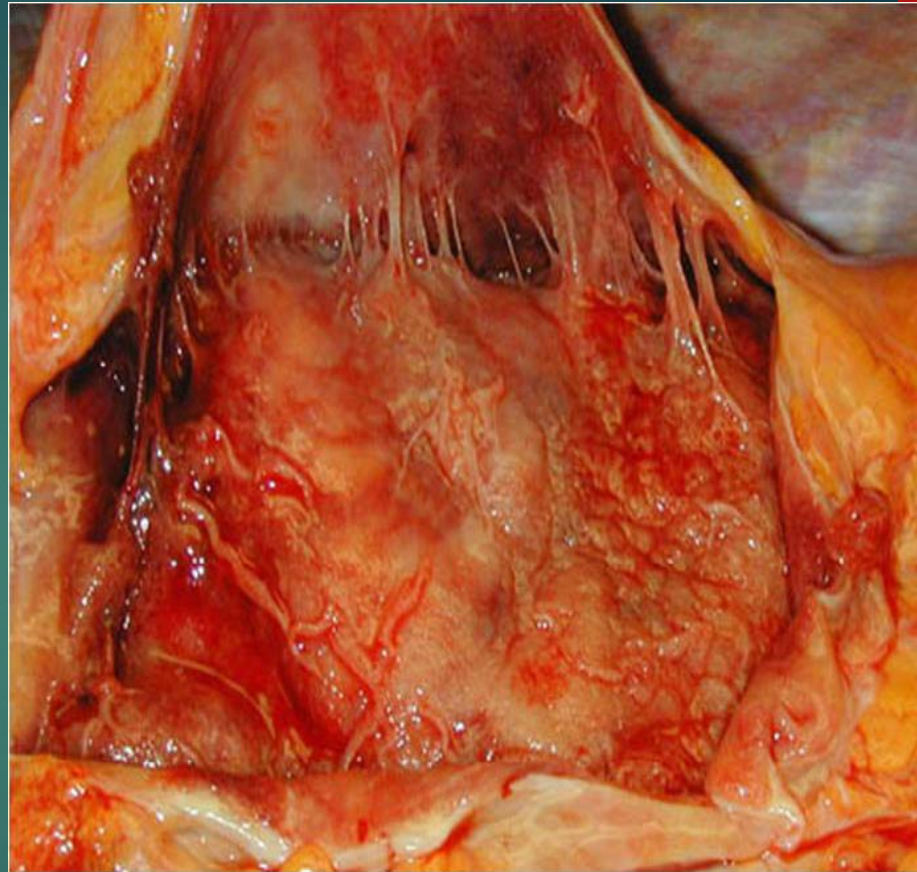

PERICARDITA CRONICA ADEZIVA

PERICARDITA CRONICA
CONSTRUCTIVA – BOALA PICK

