

Patologia aparaturului digestiv



LEZIUNI INFLAMMATORIE

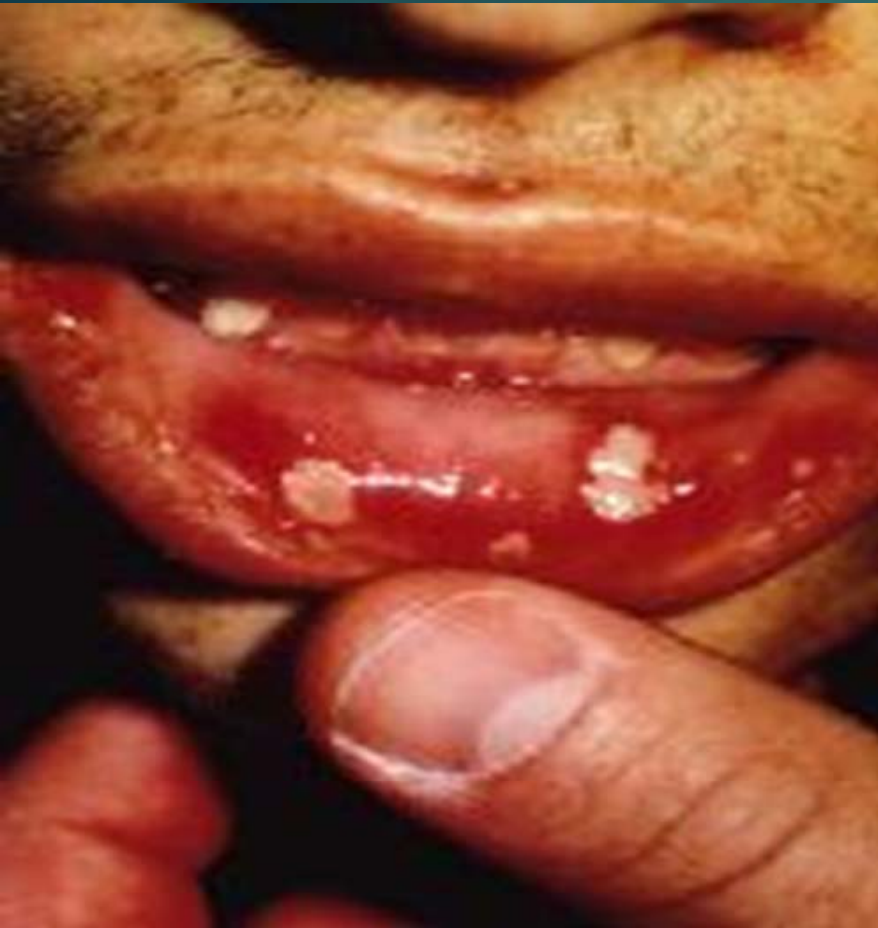

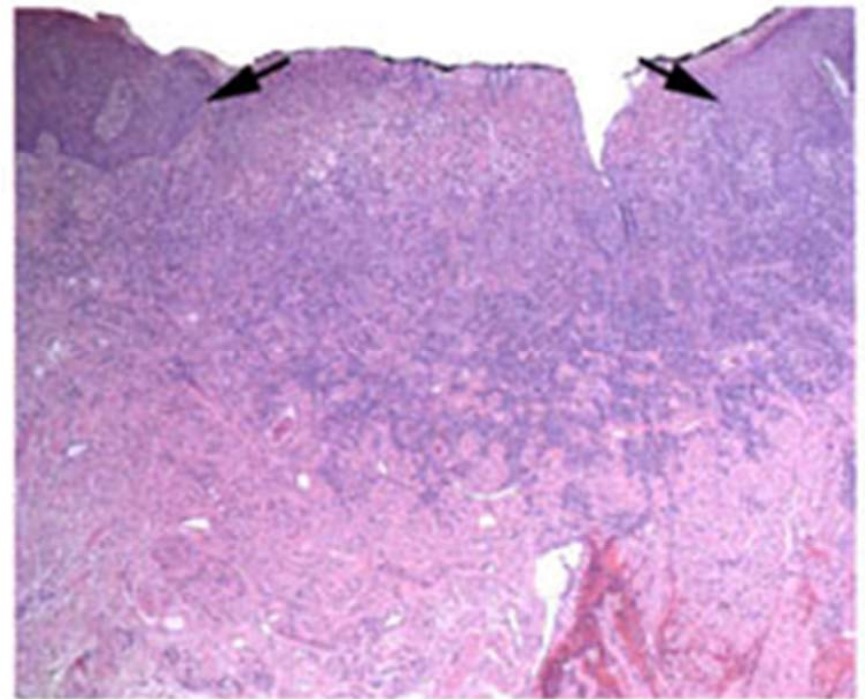

Figure 1. Low-power microscopic image shows a traumatic ulcer of the lateral tongue. A hypertrophic squamous epithelium (arrows) is immediately adjacent to the ulcer, showing an abrupt transition. Note the extension of the inflammatory infiltrate into the muscle at the bottom of the photo.

TUMORI BENIGNE

► PAPILOM



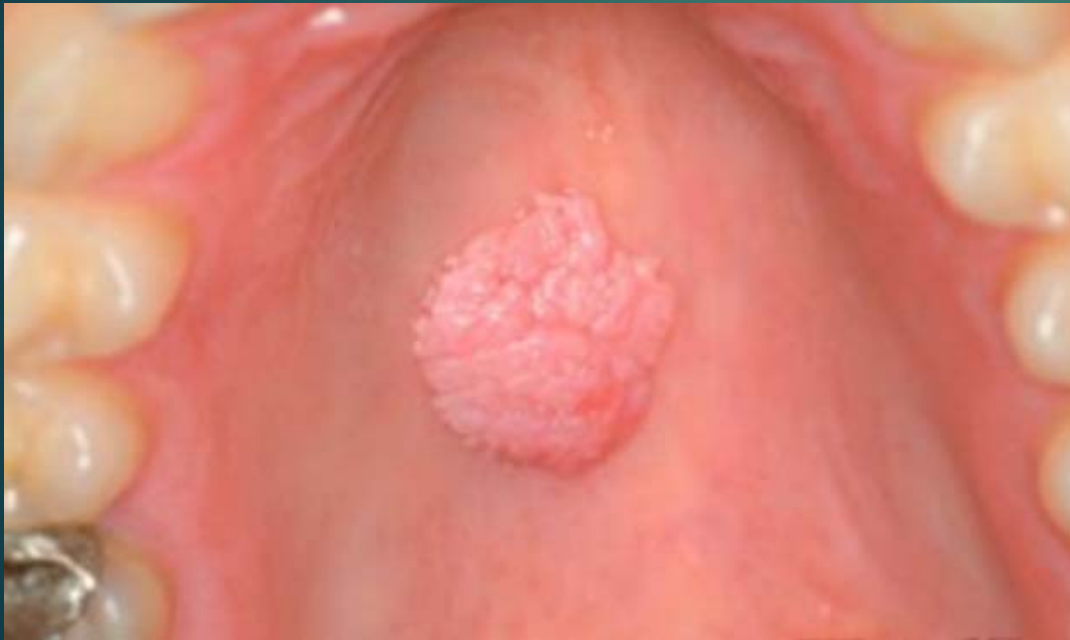

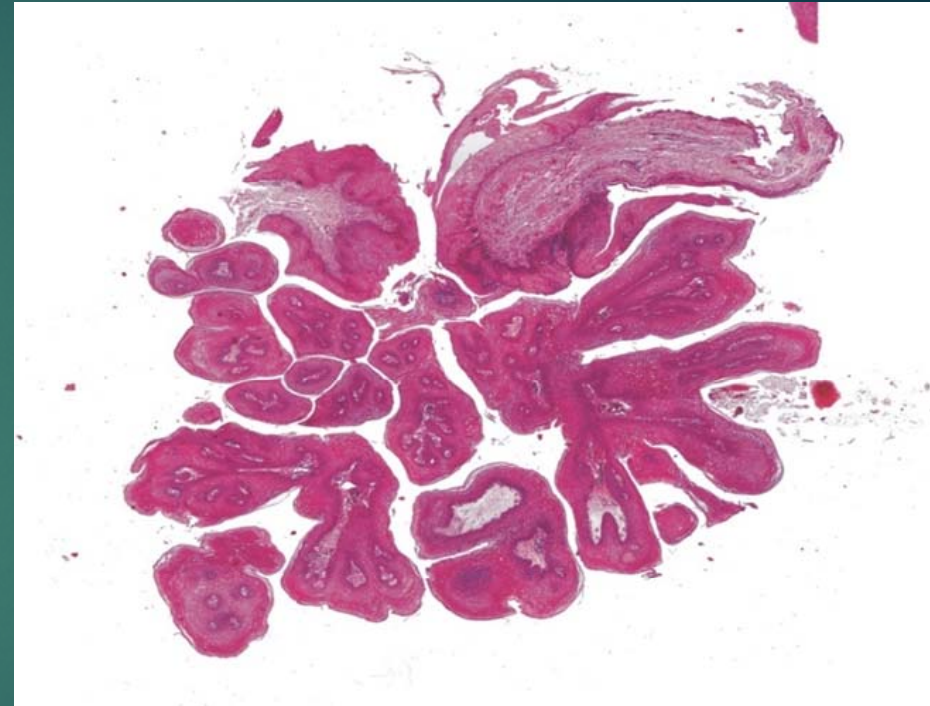

► HEMANGIOMUL



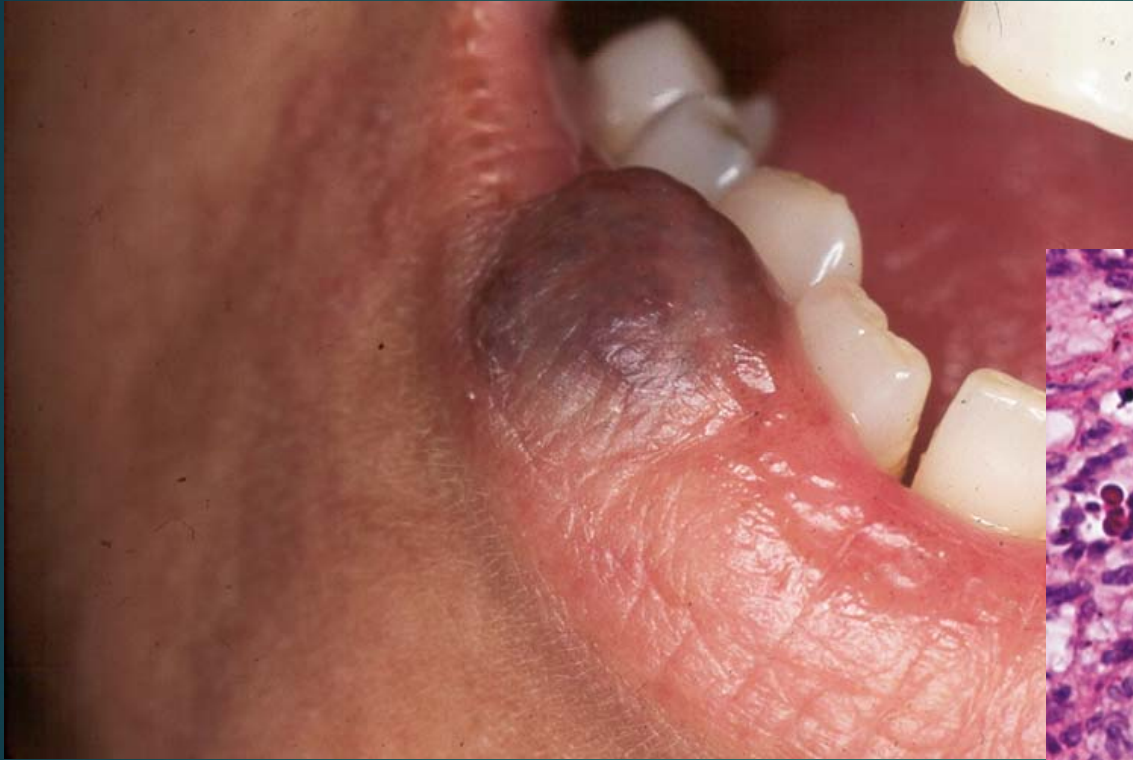

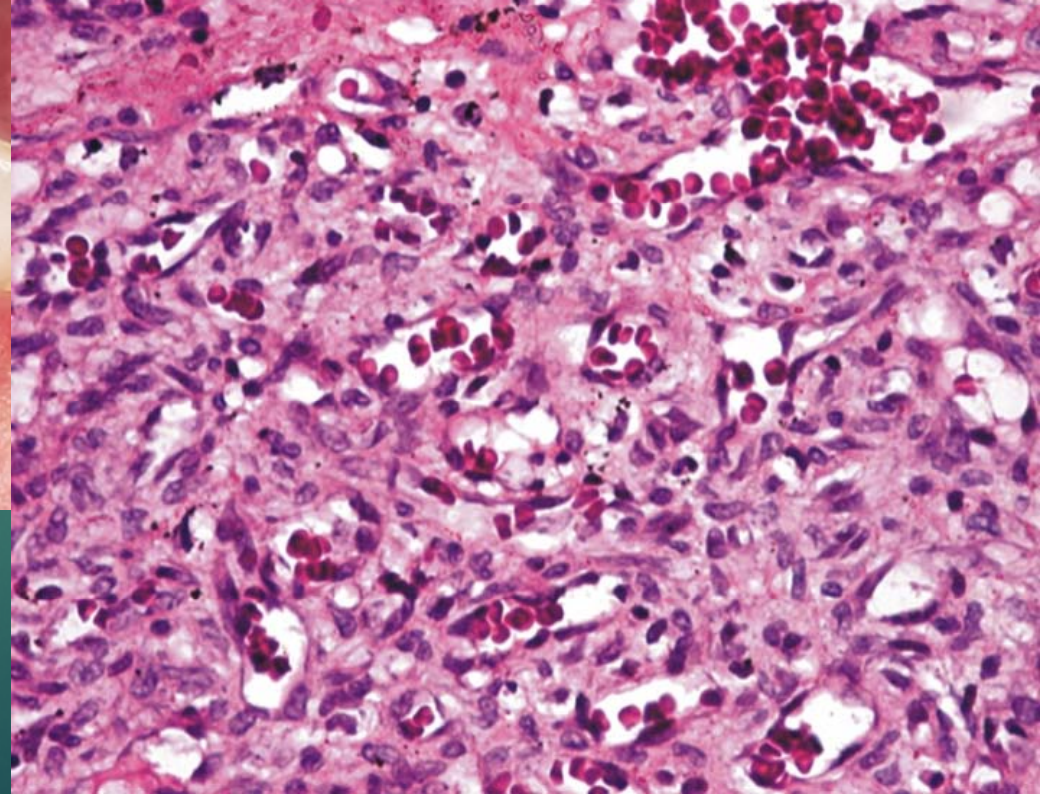

TUMORI MALIGNI

► CARCINOMI





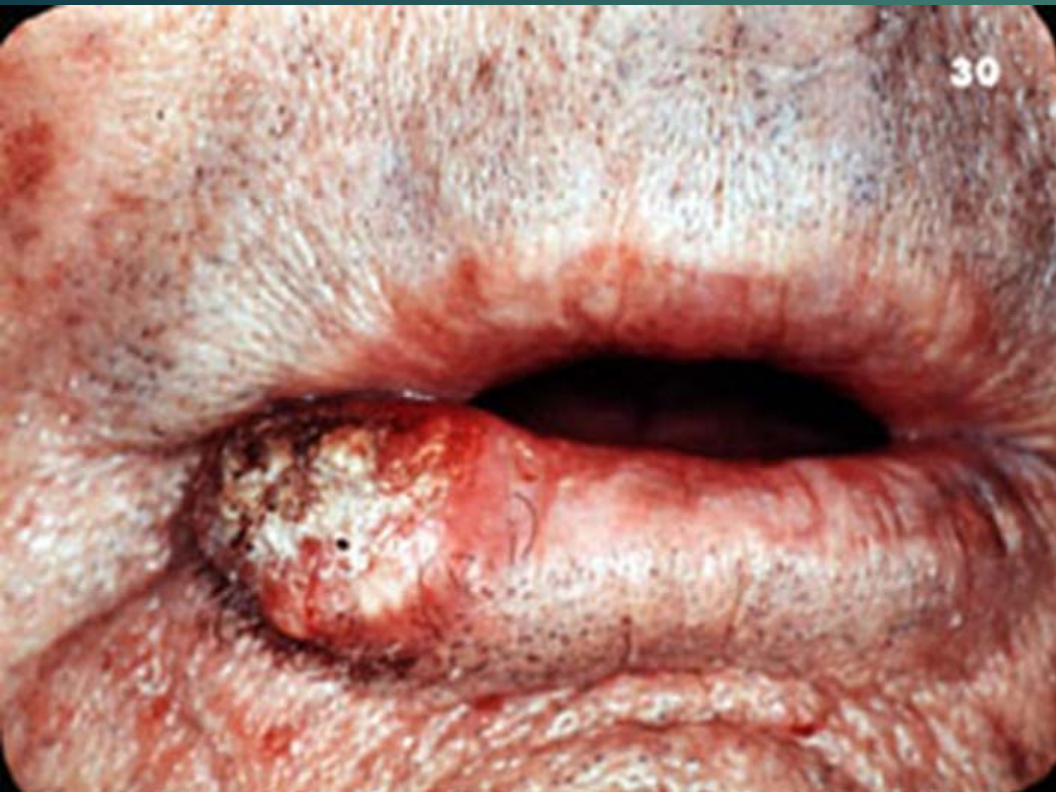

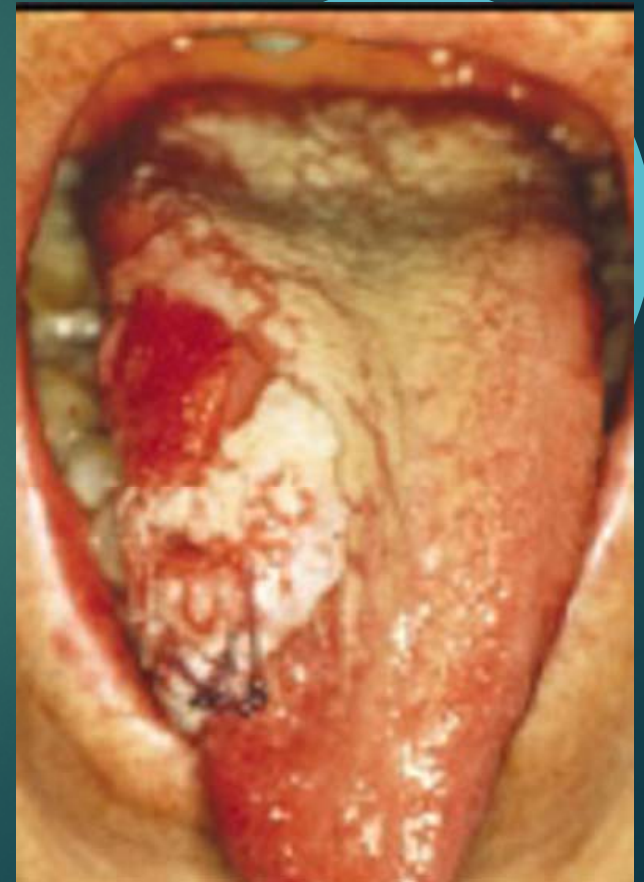

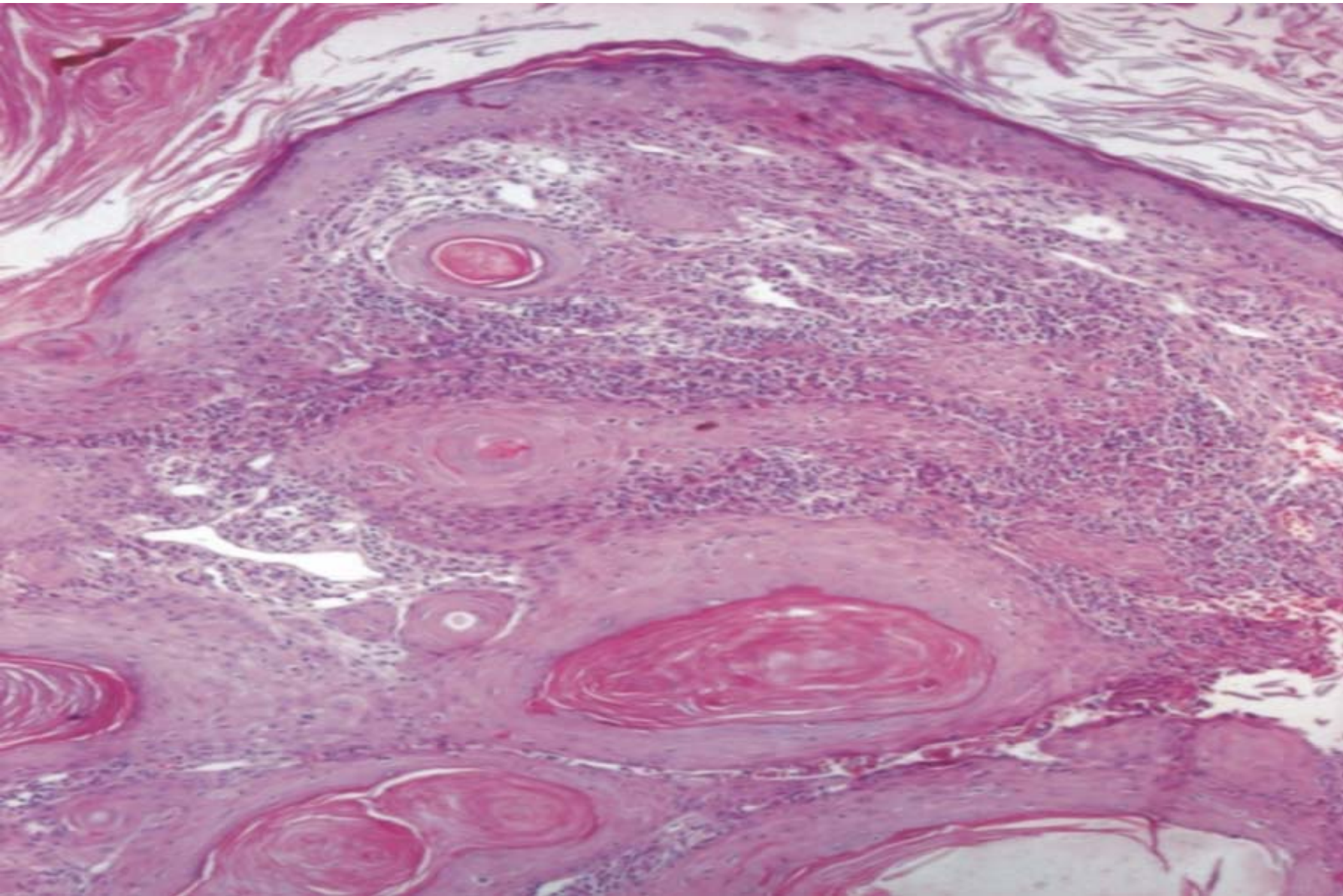

PATOLOGIA GLANDELOR SALIVARE

- ▶ LEZIUNI INFLAMATORII
 - ▶ SIALADENITE ACUTE
 - ▶ SIALADENITE CRONICE

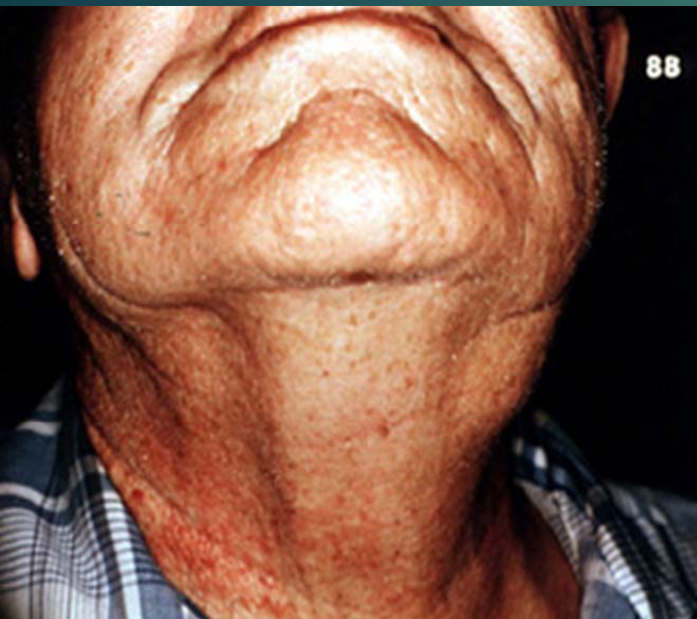

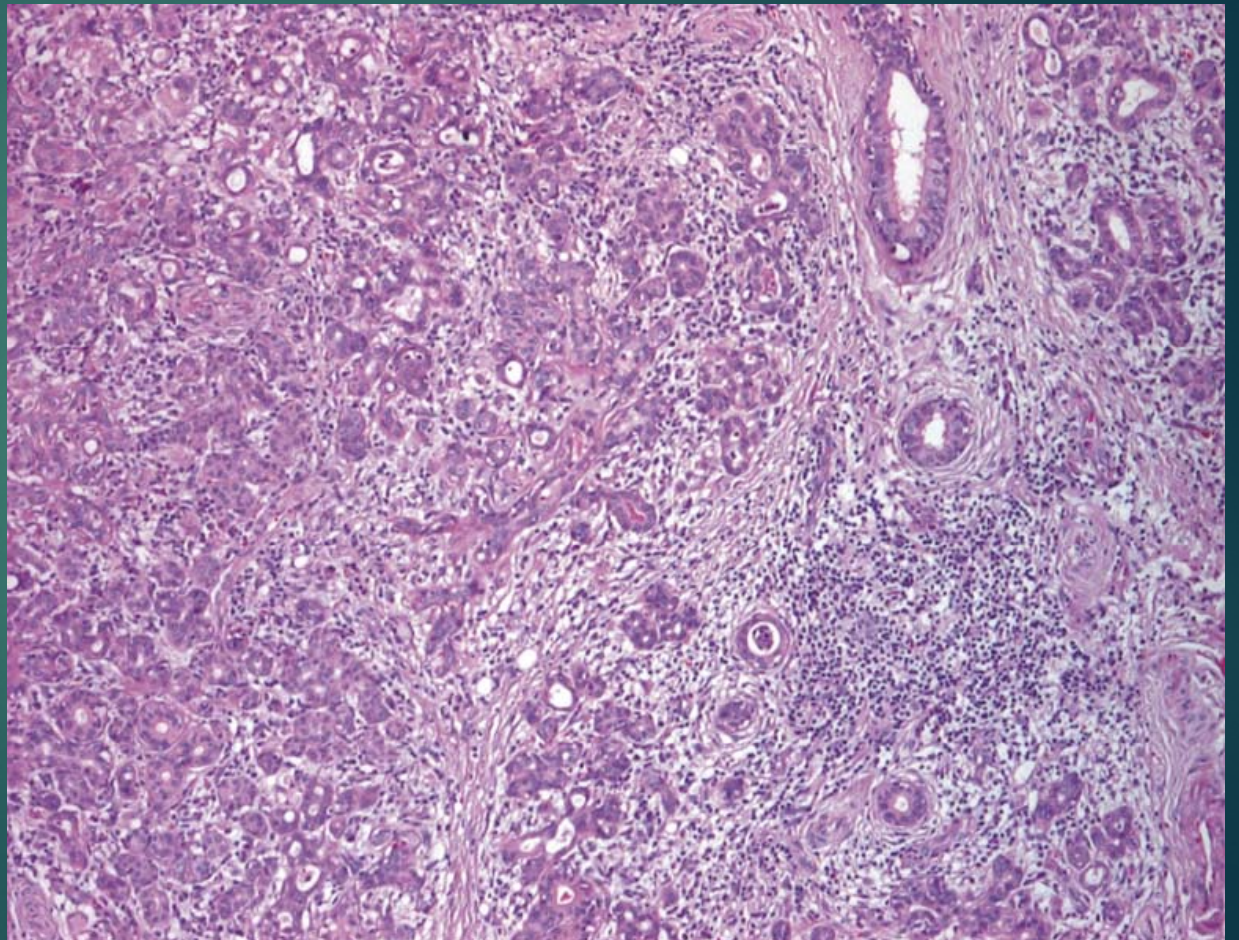

LEZIUNI TUMORALE

► PSEUDOTUMORI

► MUCOCELUL

► RANULA

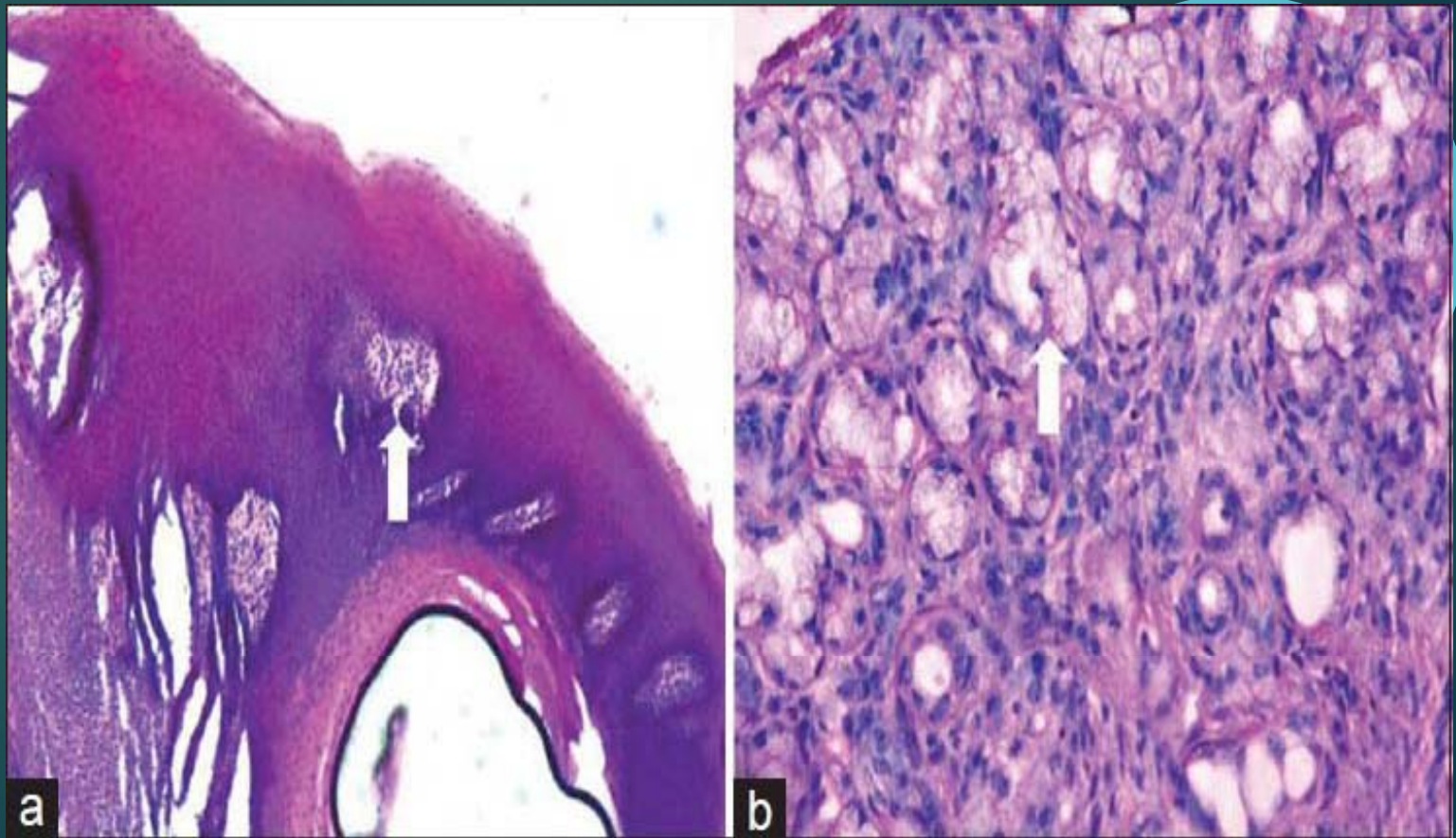

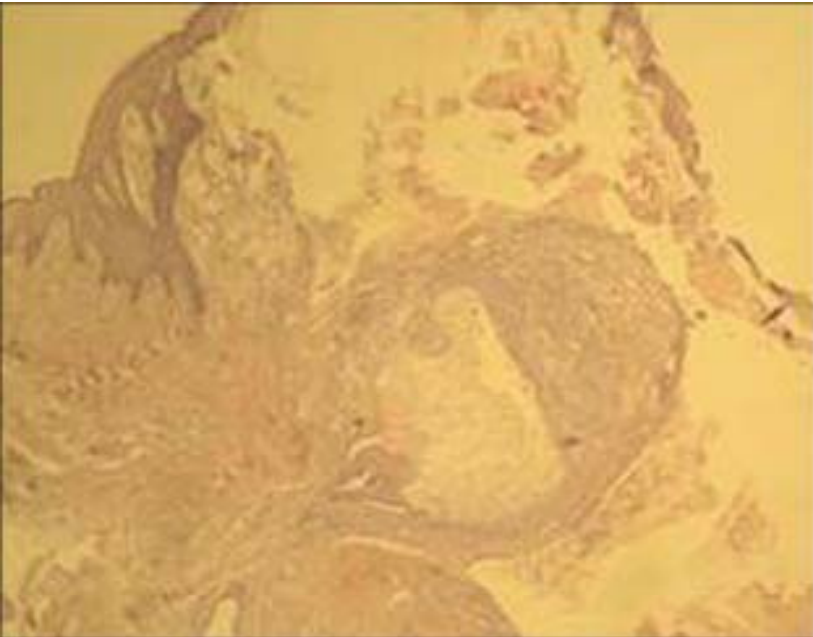

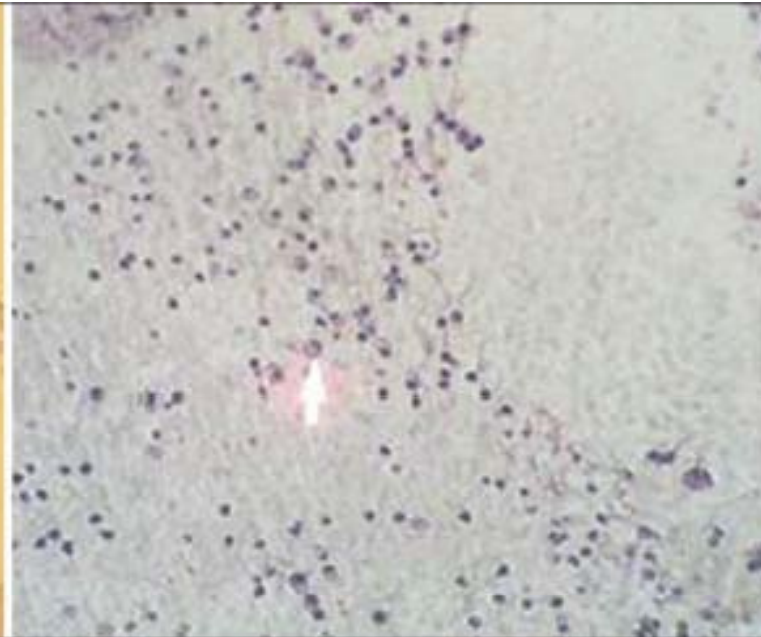

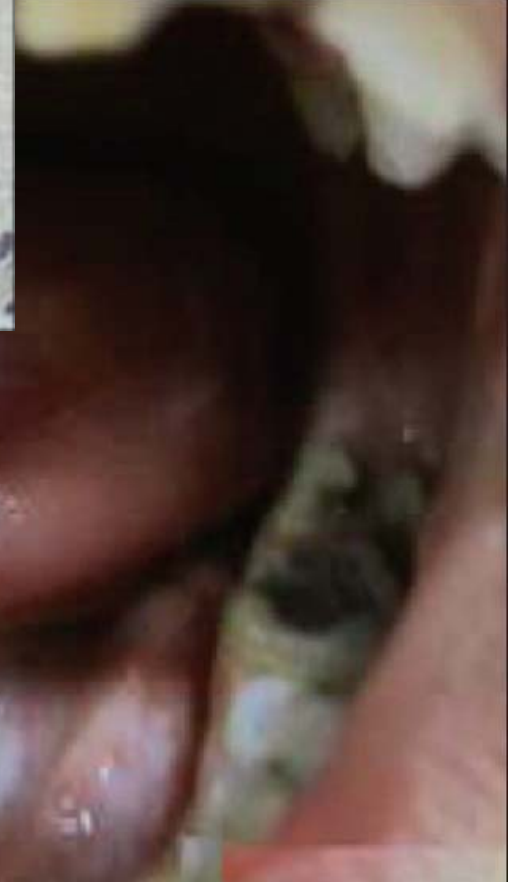

► RANULA

LEZIUNI TUMORALE

► ADENOMUL PLEIOMORF



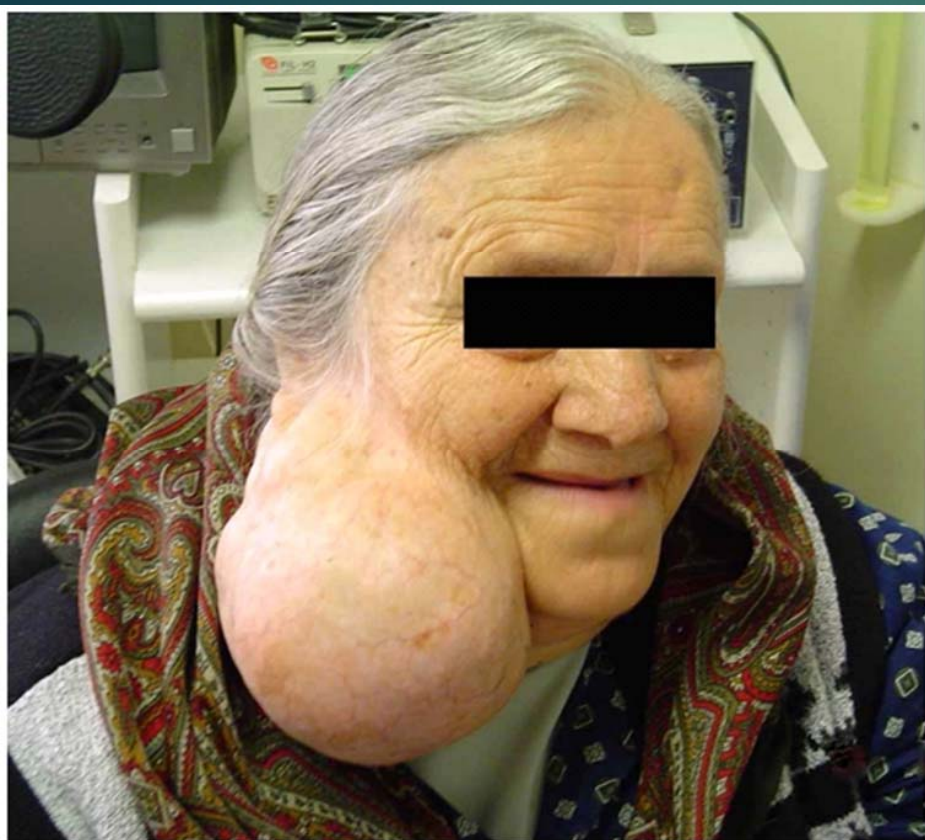

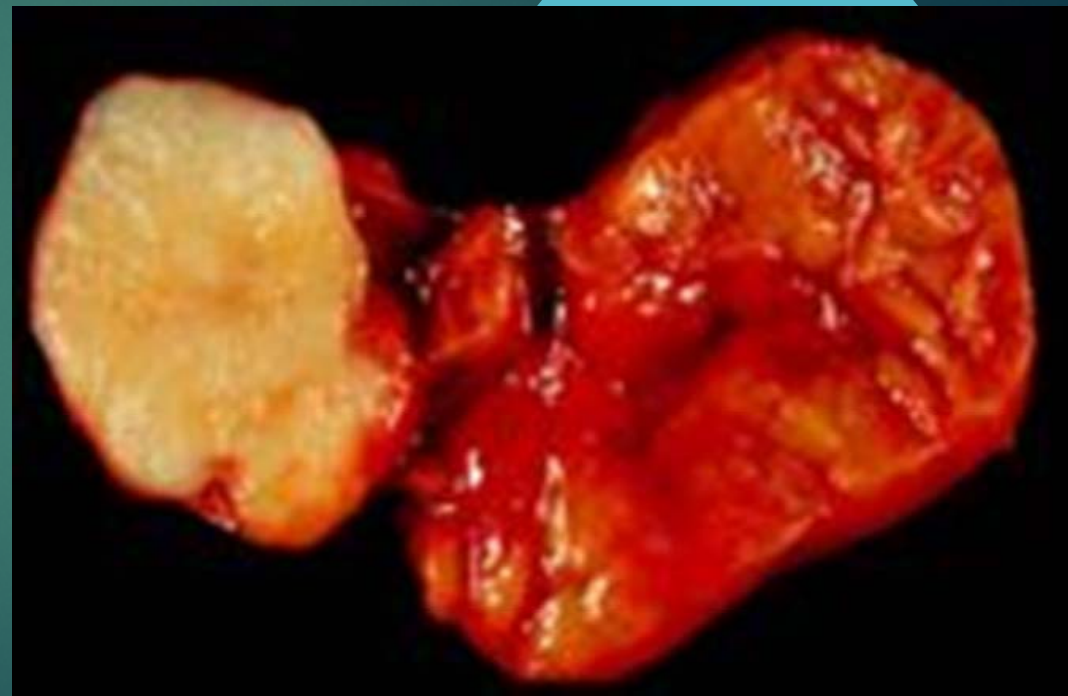

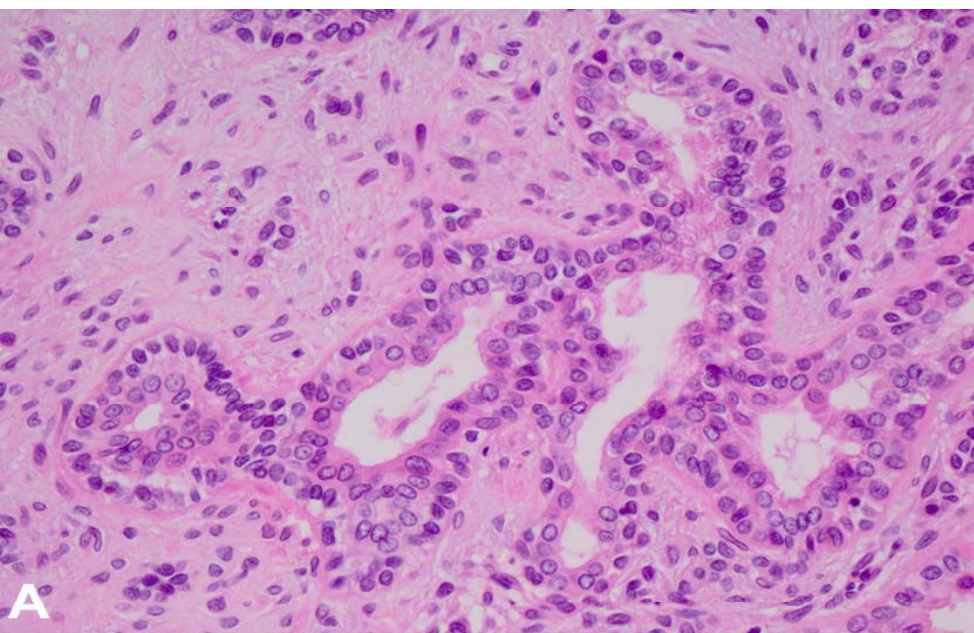

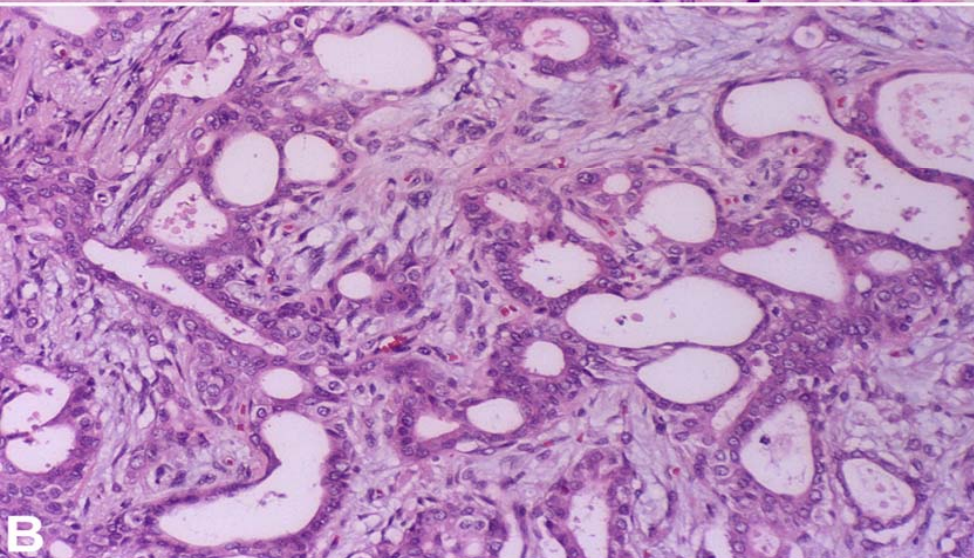

©WebPathology



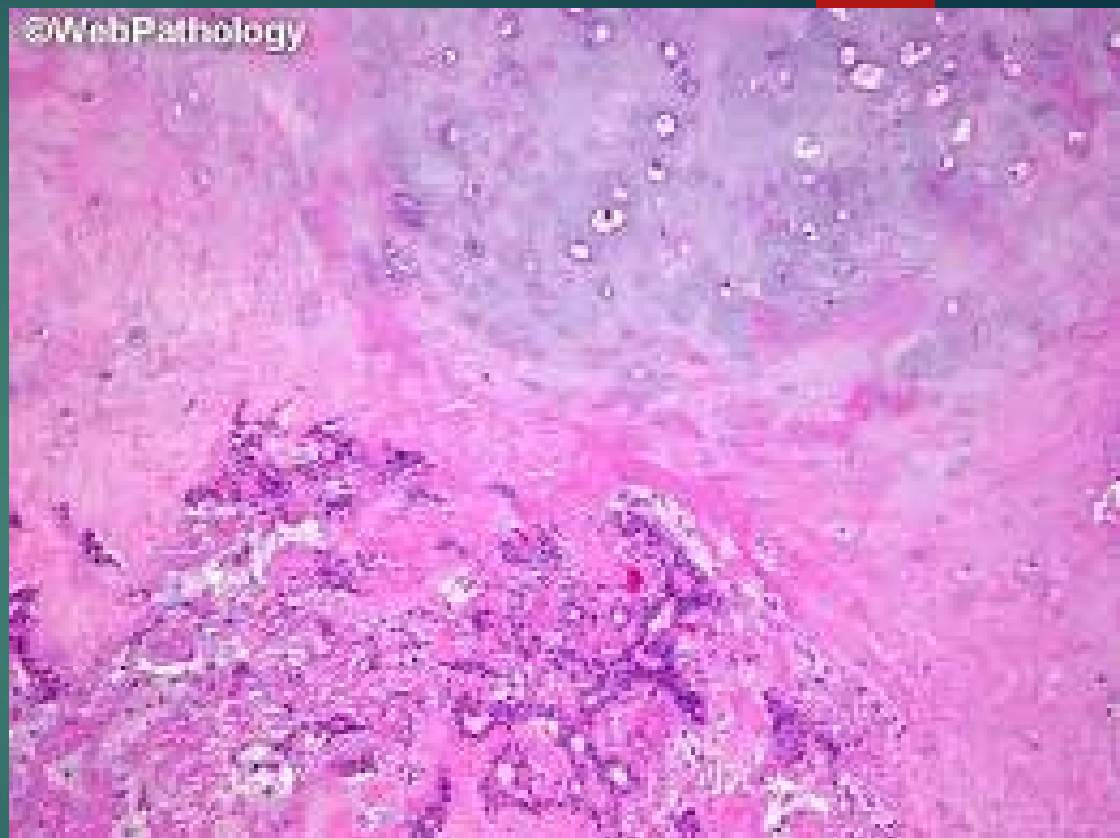

PATOLOGIA ESOFAGULUI

► VARICE ESOFAGIENE





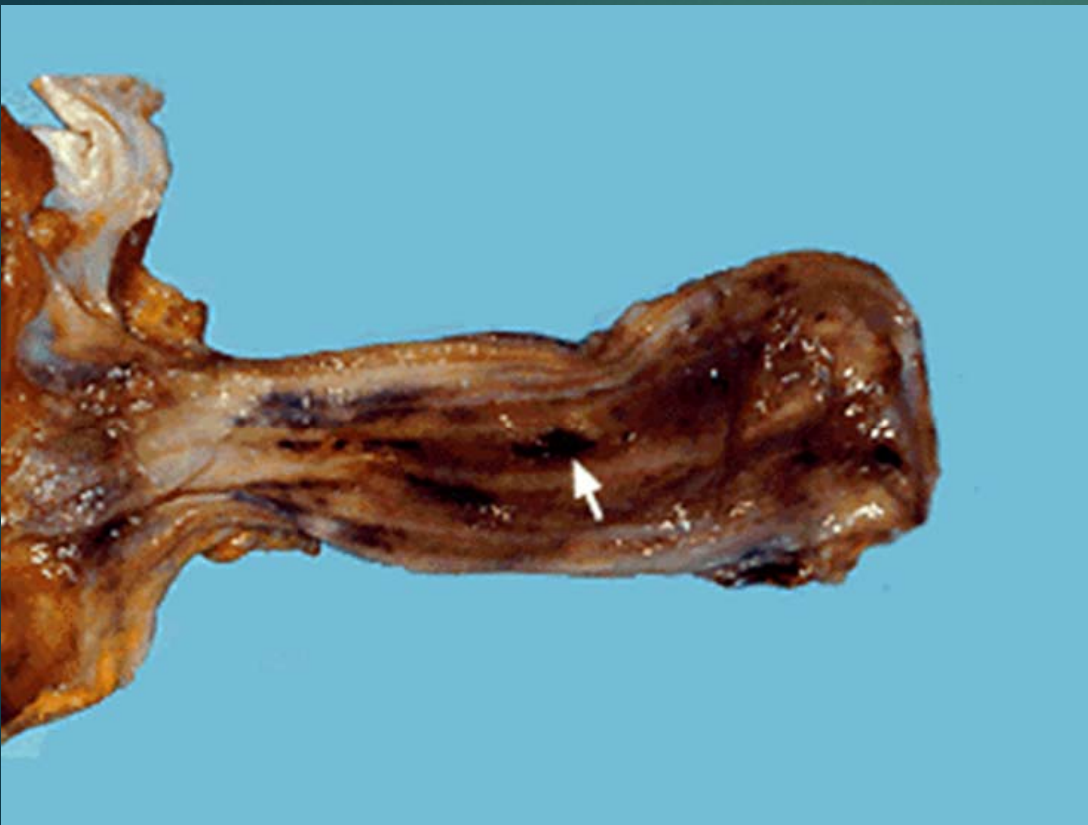

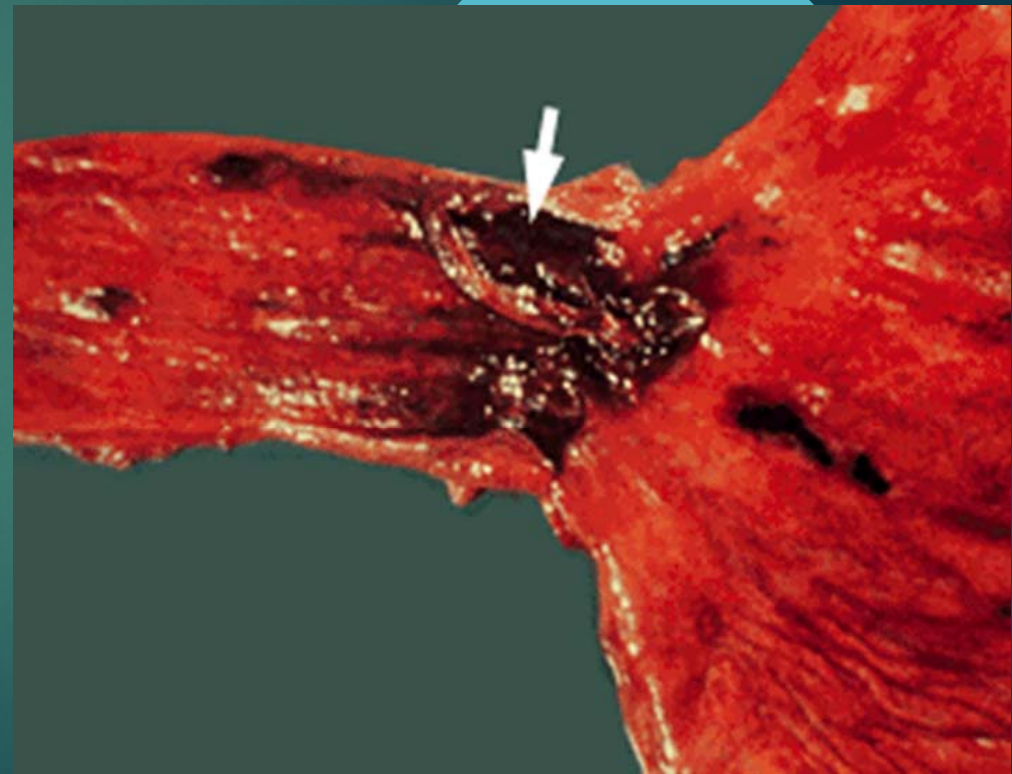

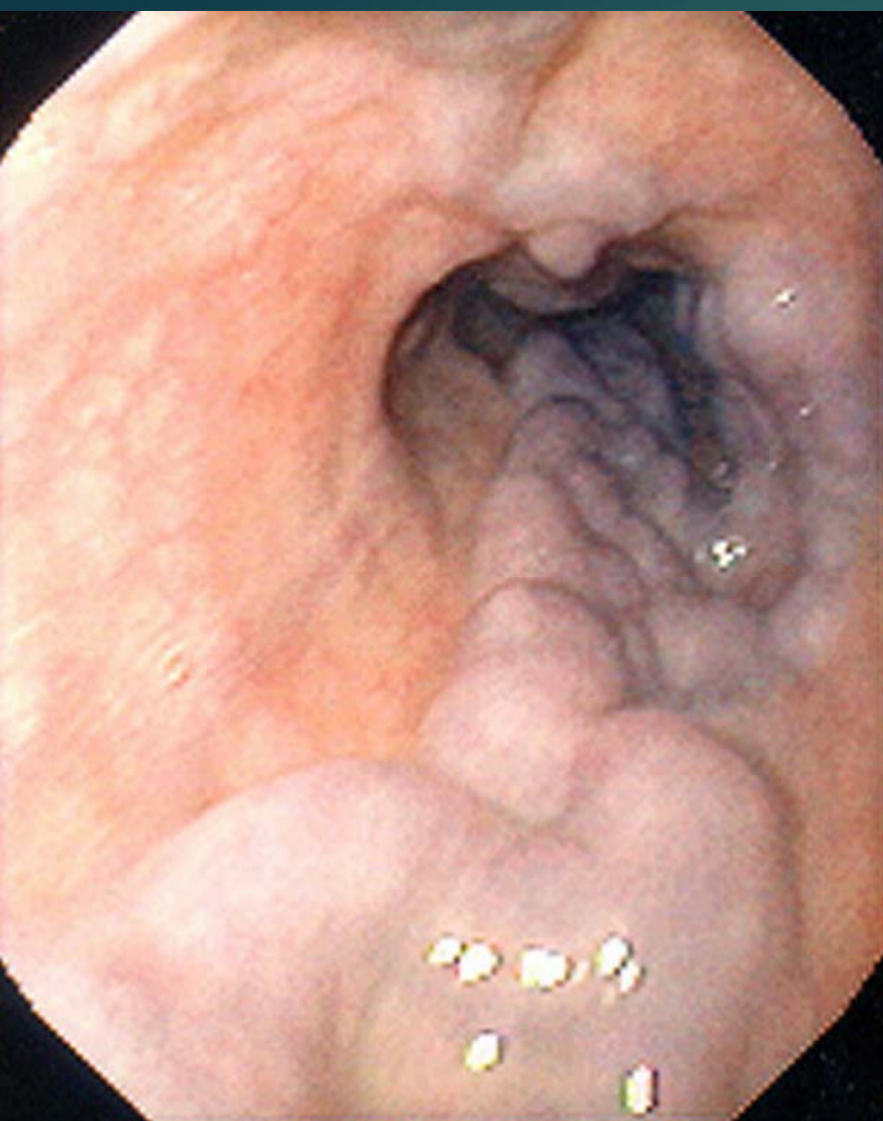

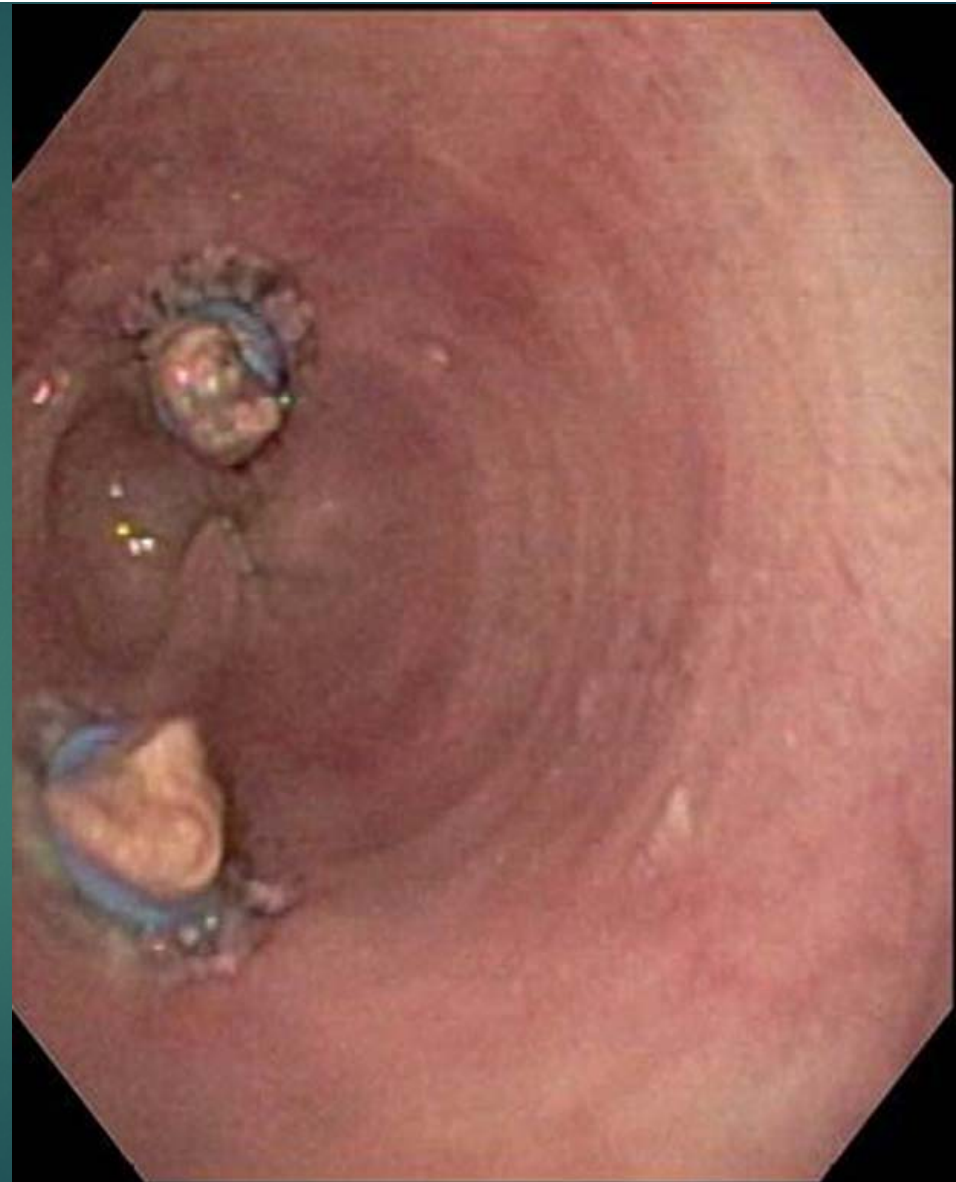

- ▶ TUMORI MALIGNI
- ▶ CARCINOAME
- ▶ ADENOCARCINOAME



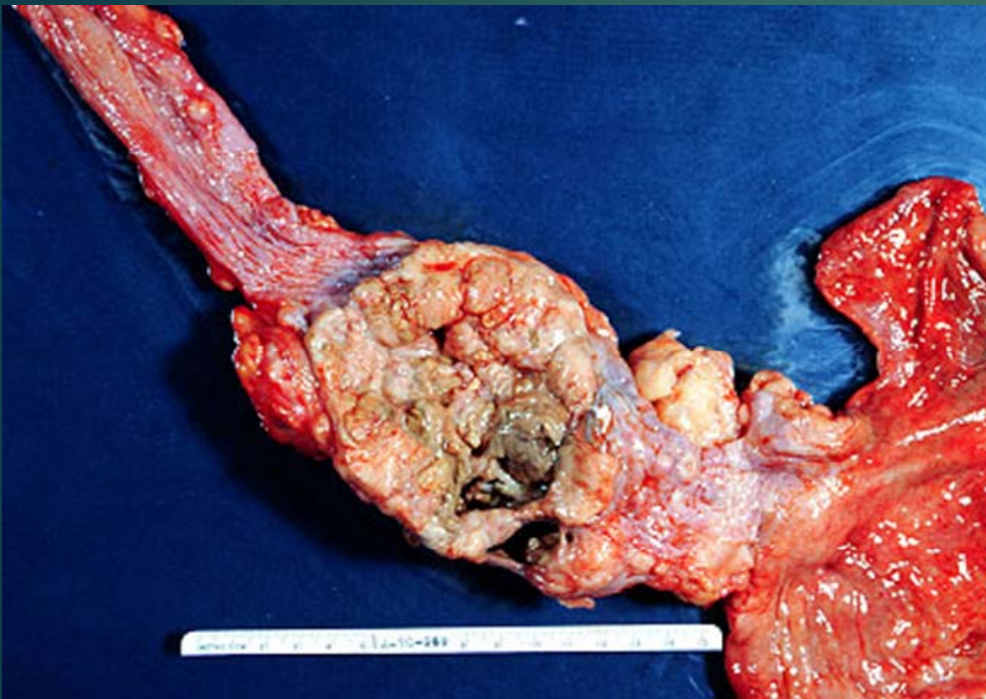

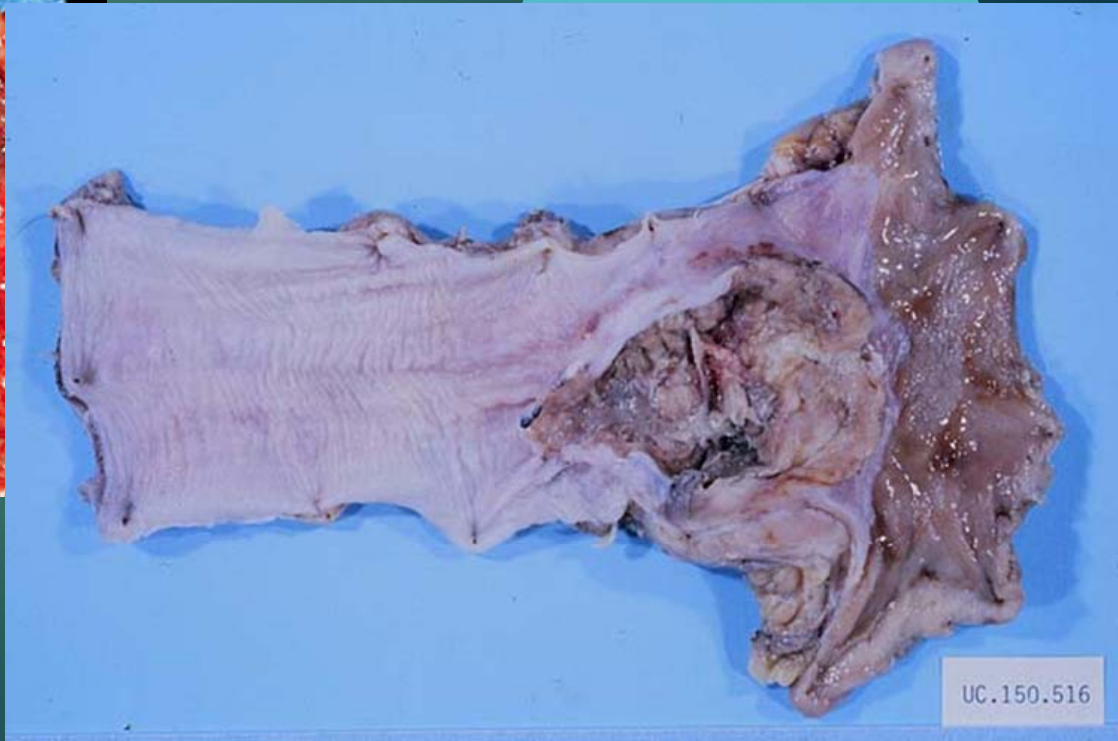

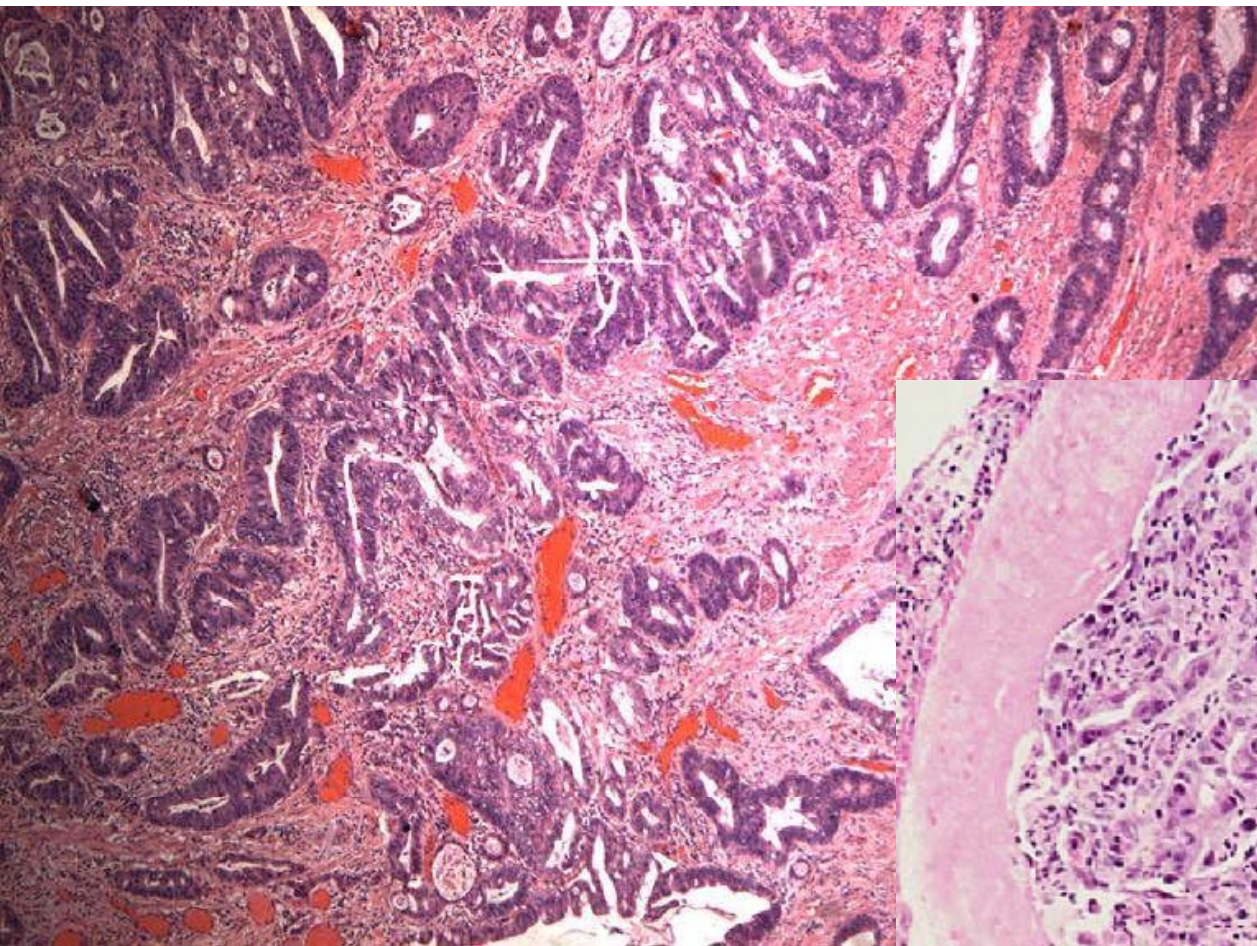

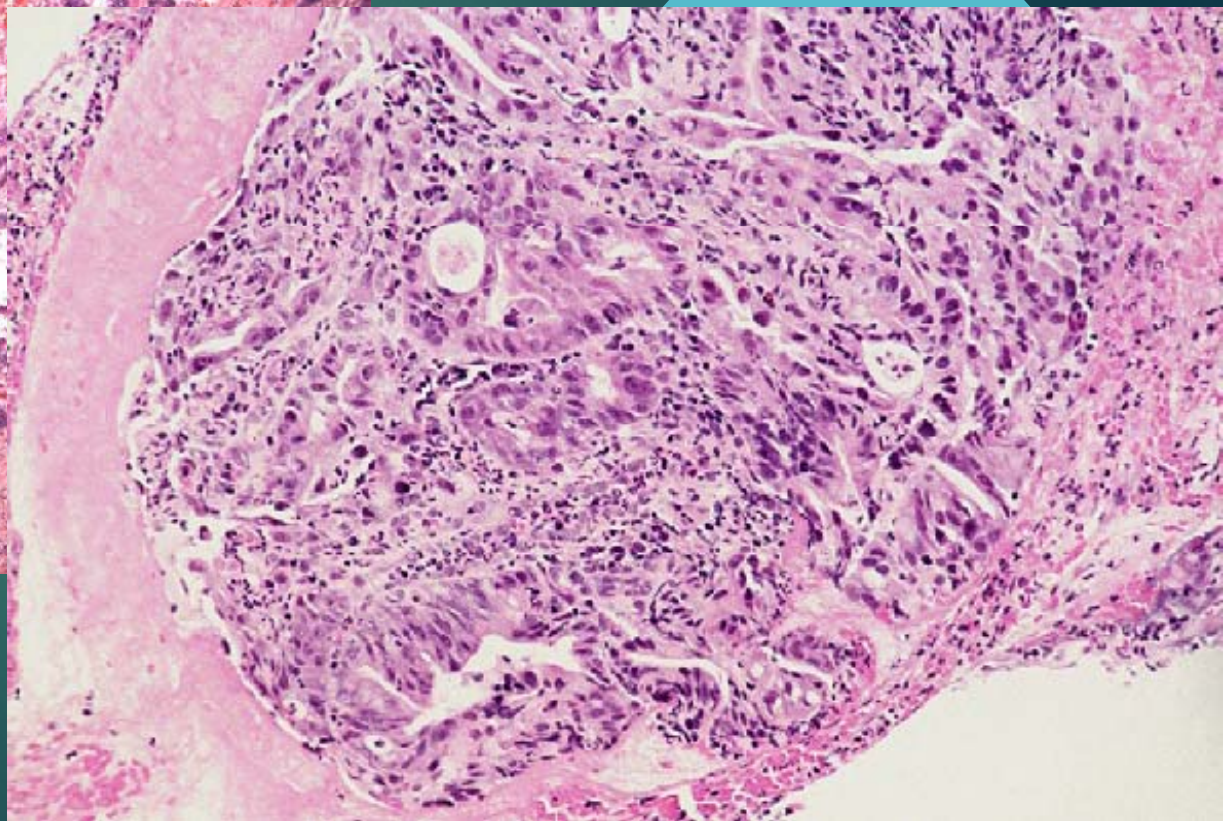

PATOLOGIA STOMACULUI

- ▶ LEZIUNI INFLAMATORII
 - ▶ GASTRITE ACUTE (EROZIVE)
 - ▶ CATARALĂ
 - ▶ PSEUDOMEMBRANOASA
 - ▶ SUPURATĂ
 - ▶ HEMORAGICĂ
 - ▶ COROZIVĂ
 - ▶ GASTRITE CRONICE
 - ▶ AUTOIMUNĂ
 - ▶ IDIOPATICĂ
 - ▶ INFECȚIOASĂ
 - ▶ DE REFLUX
 - ▶ GRANULOMATOASĂ
 - ▶ EOZINOFILICĂ
 - ▶ HIPERPLAZICĂ



GASTRITĂ HEMORAGICĂ



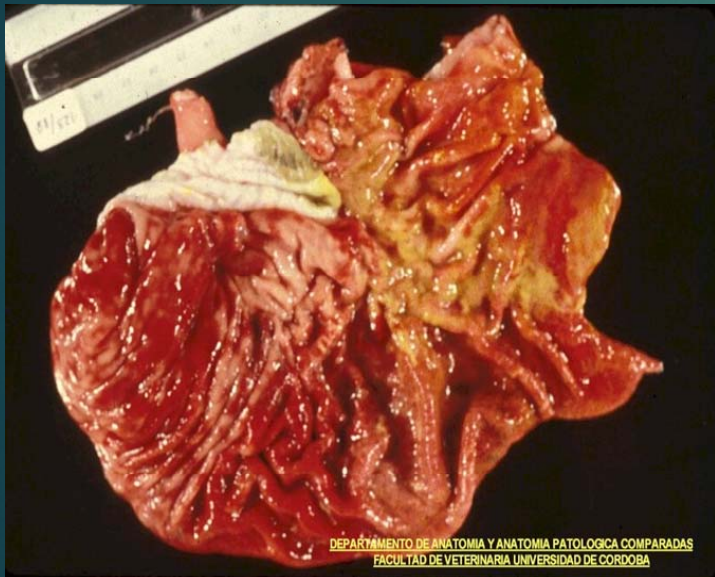

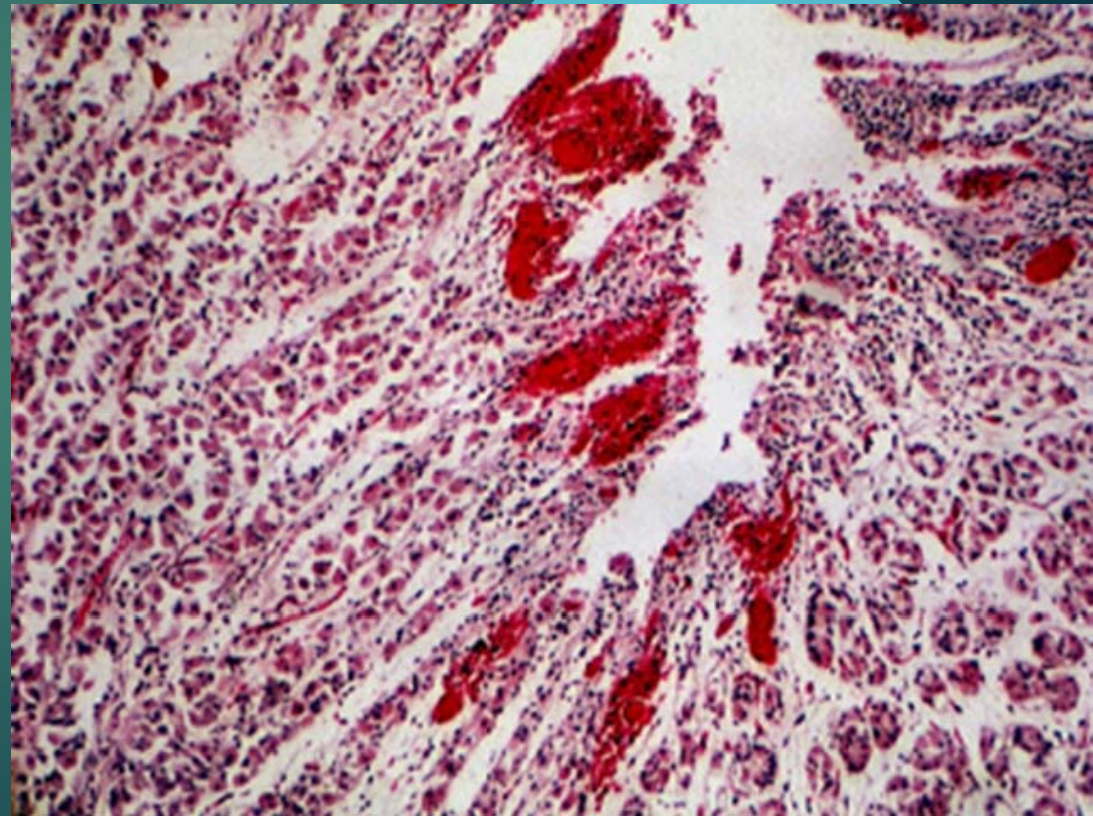

GASTRITĂ HIPERTROFICĂ



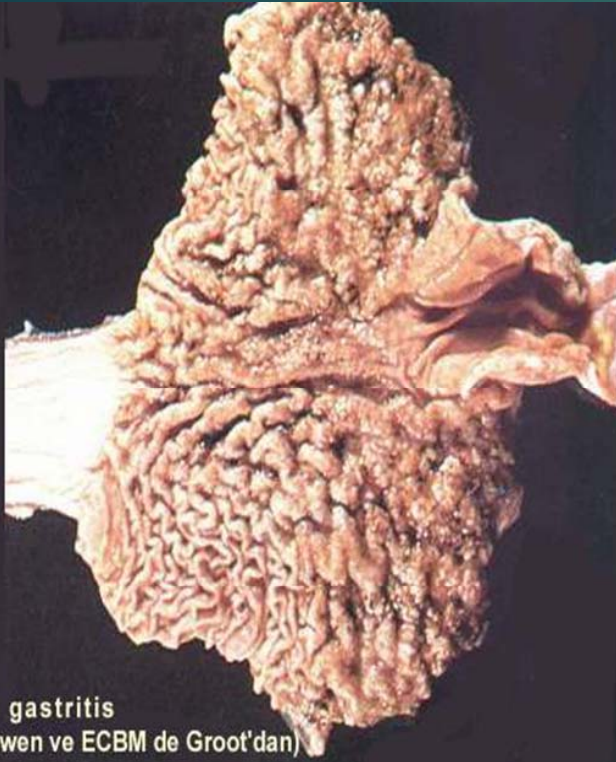

Hipertrofik gastritis
(JMVM Mouewen ve ECBM de Groot'dan)



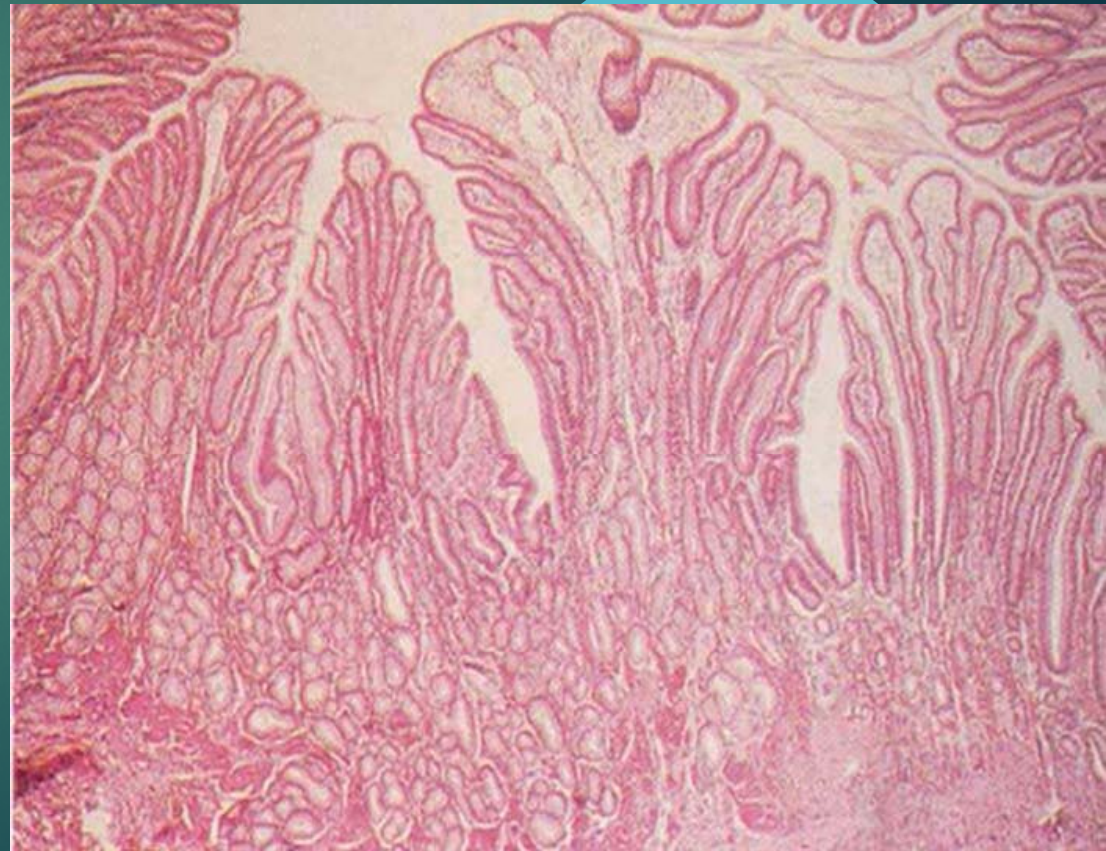

GASTRITĂ ATROFICĂ

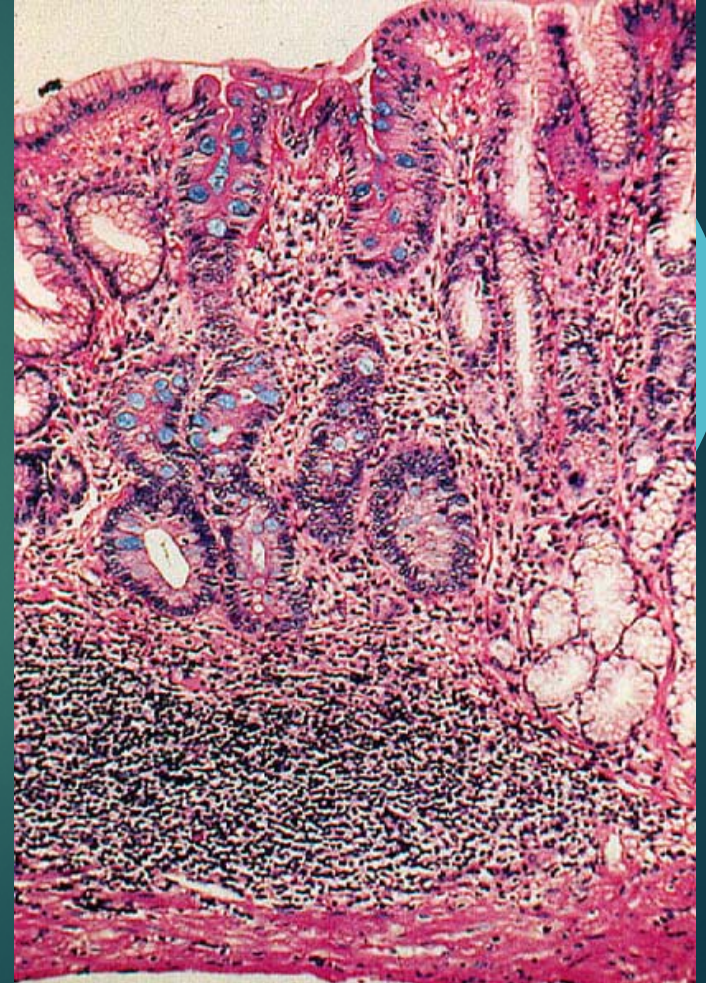

ULCERUL GASTRO-DUODENAL

- ▶ ACUT
 - ▶ STRATUL EXUDATIV
 - ▶ STRATUL DE ALTERARE-NECROZĂ FIBRINOIDĂ
 - ▶ STRATUL ȚESUTULUI DE GRANULAȚIE
- ▶ CRONIC
 - ▶ STRATUL EXUDATIV
 - ▶ STRATUL DE ALTERARE-NECROZA FIBRINOIDĂ
 - ▶ STRATUL ȚESUTULUI DE GRANULAȚIE
 - ▶ STRATUL DE FIBROZĂ COLAGENĂ

ULCERUL ACUT





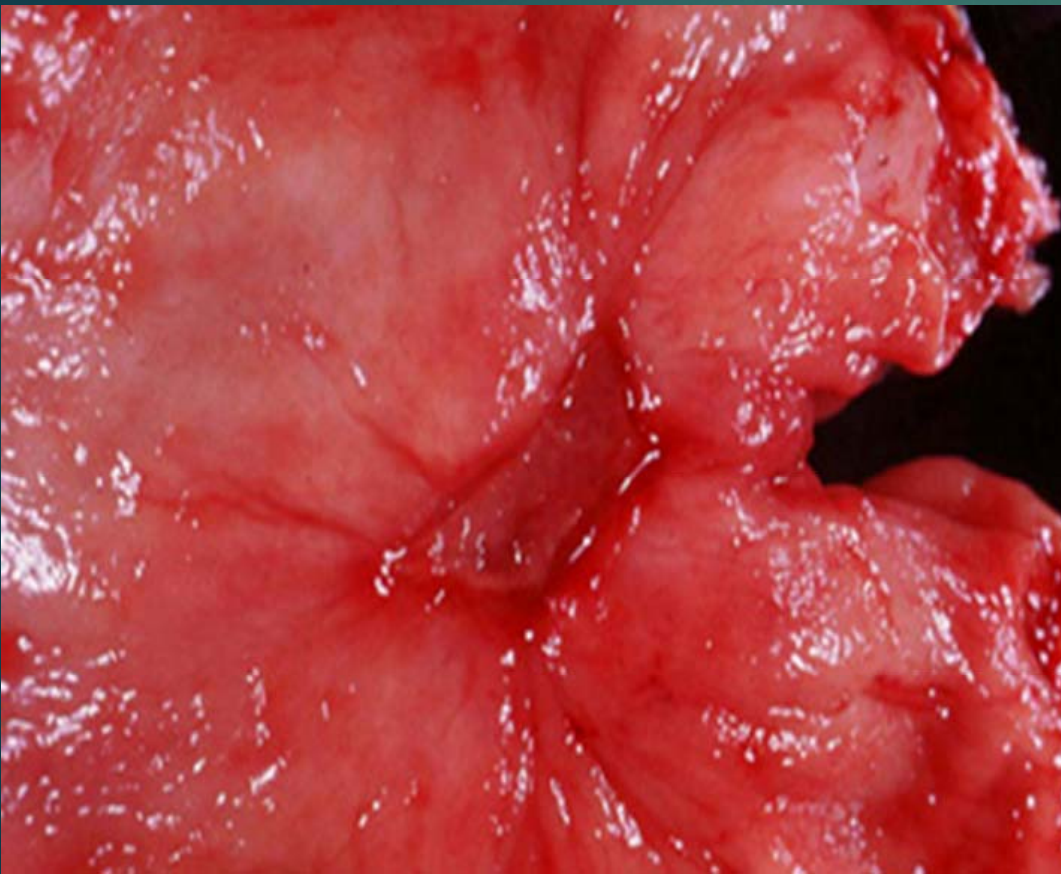

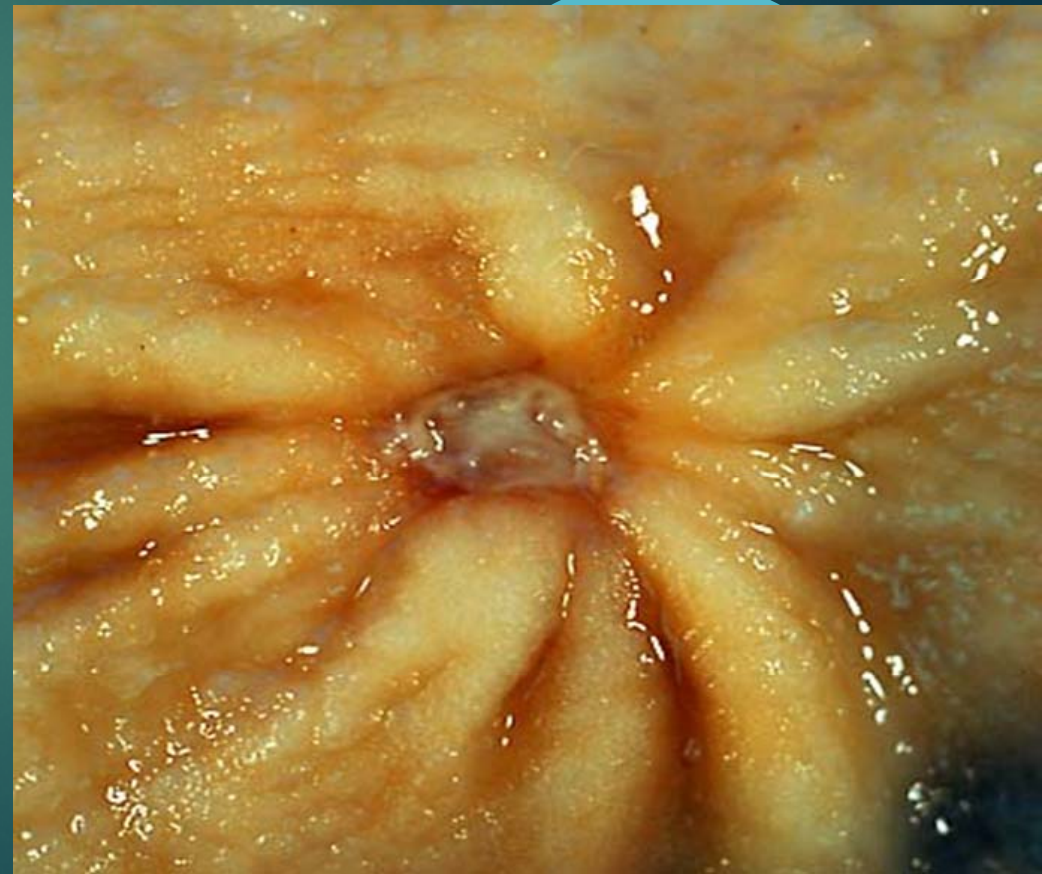

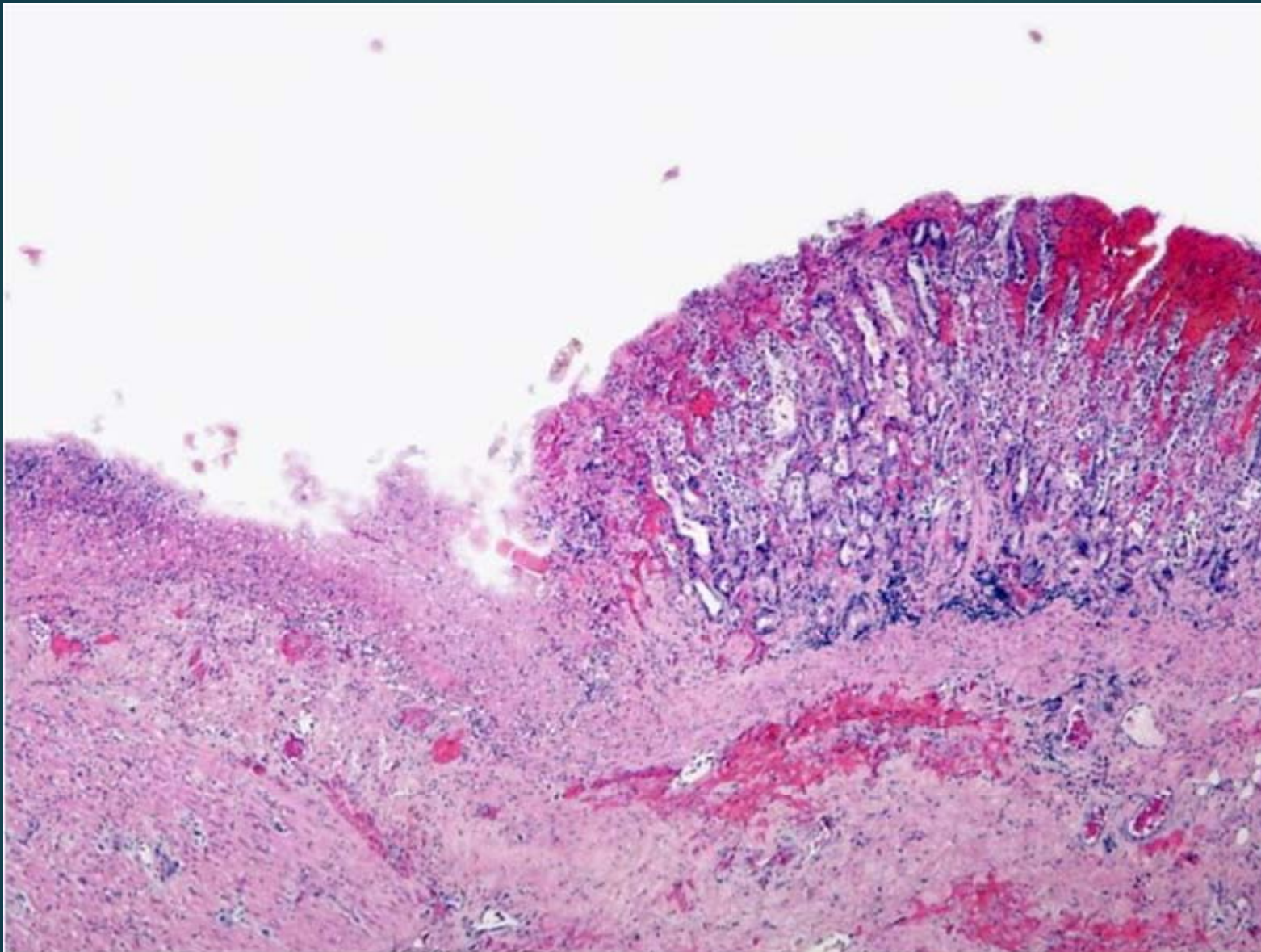

ULCERUL CRONIC





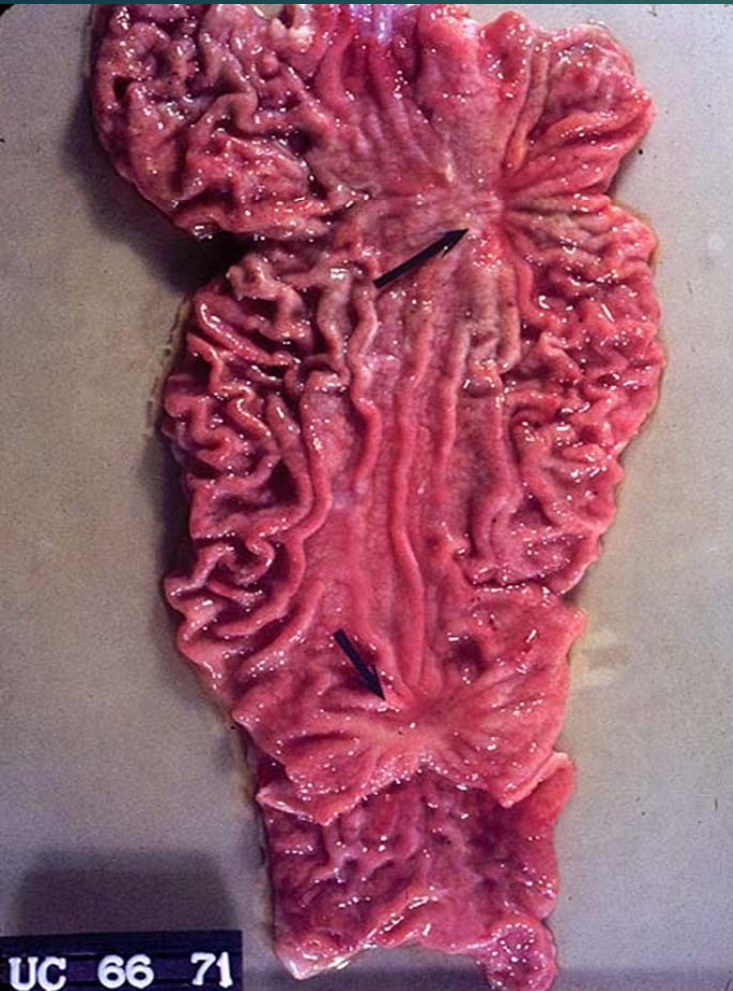

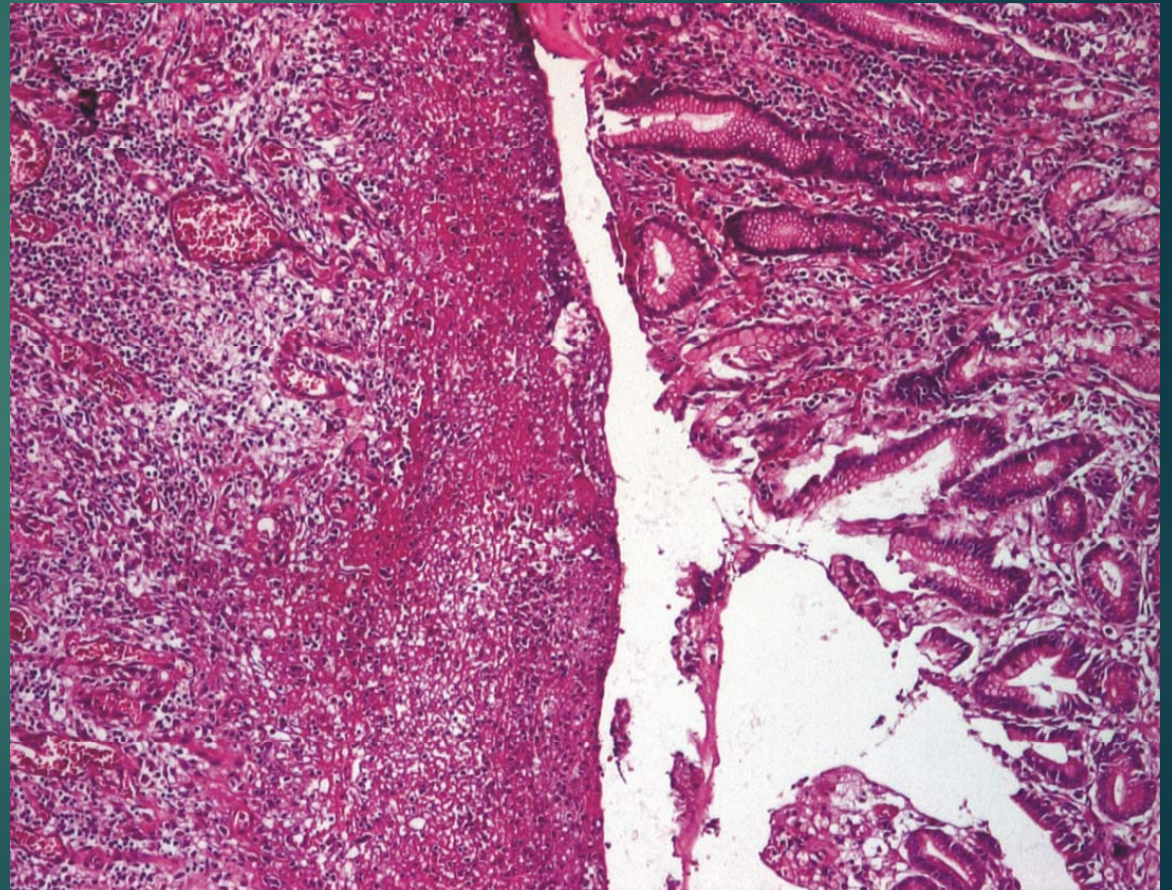

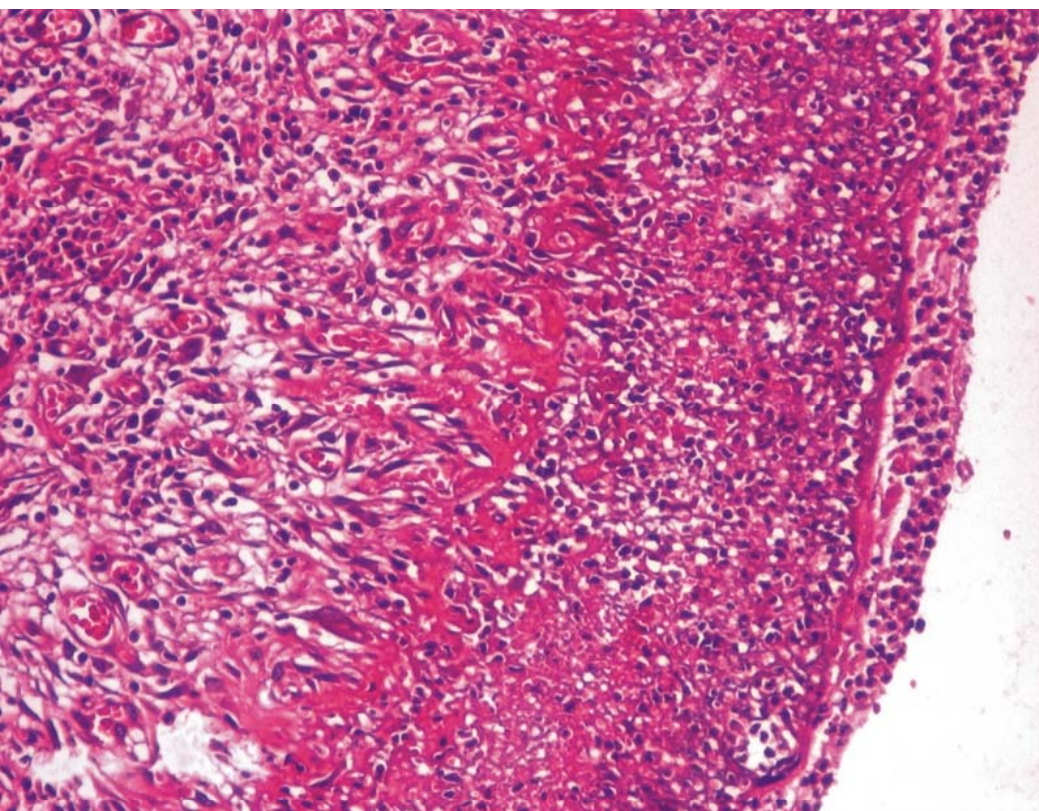

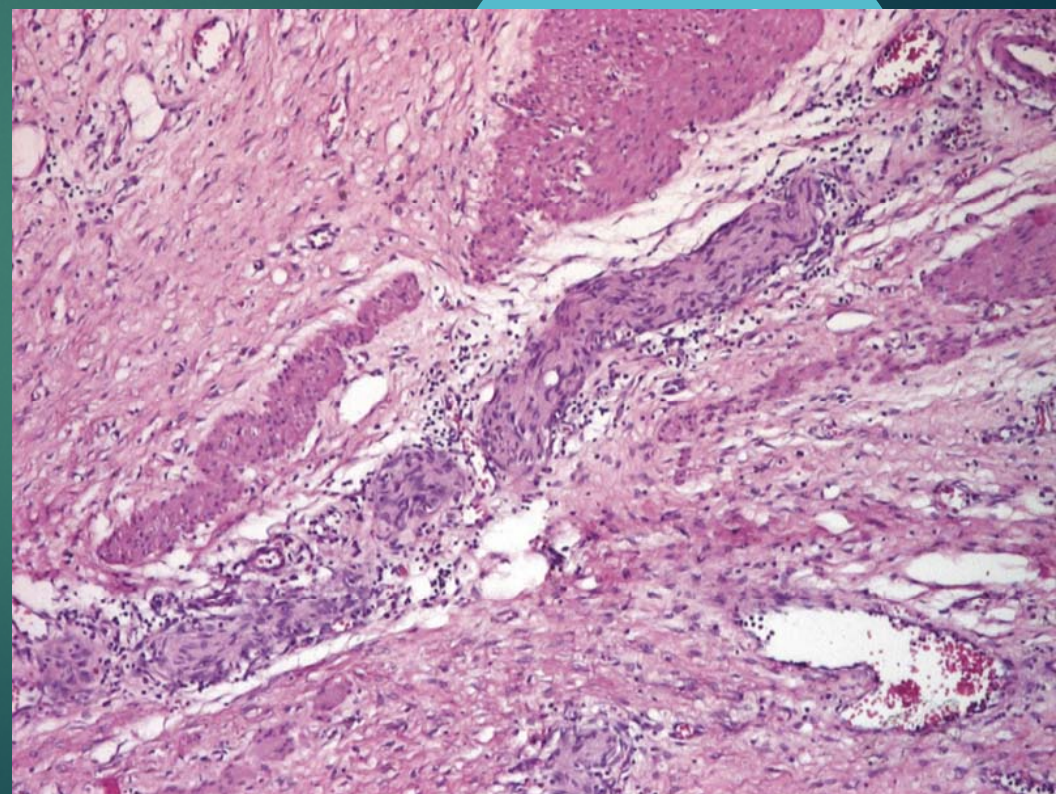

LEZIUNI TUMORALE STOMAC

- ▶ PSEUDOTUMORI
 - ▶ POLIPI HIPERPLAZICI



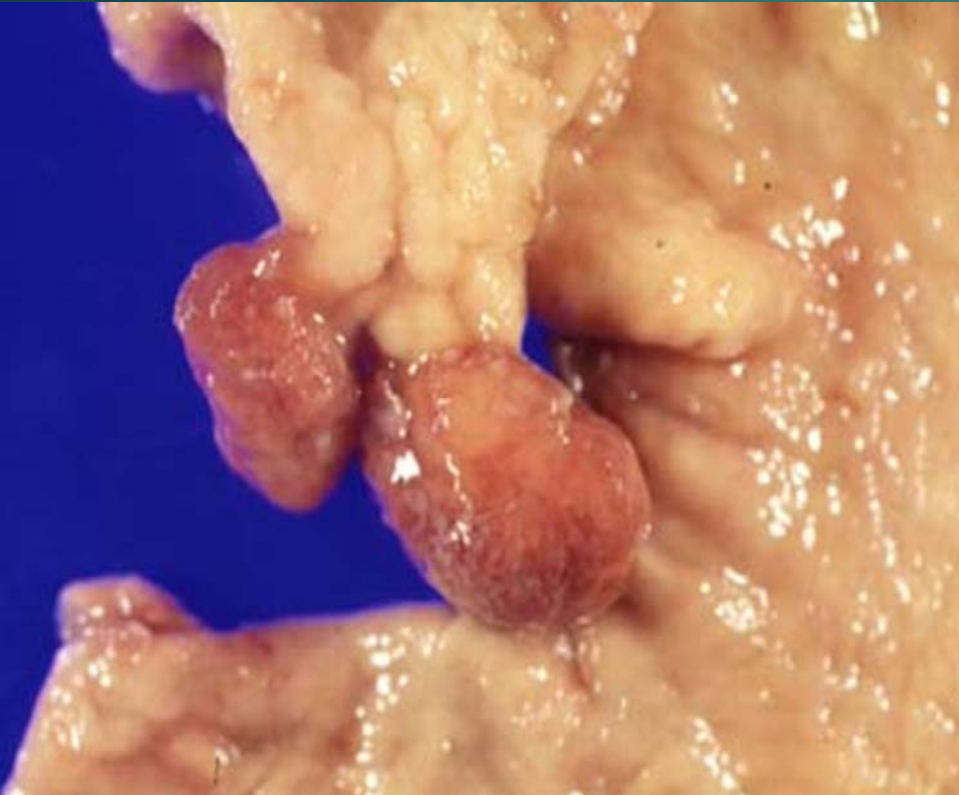

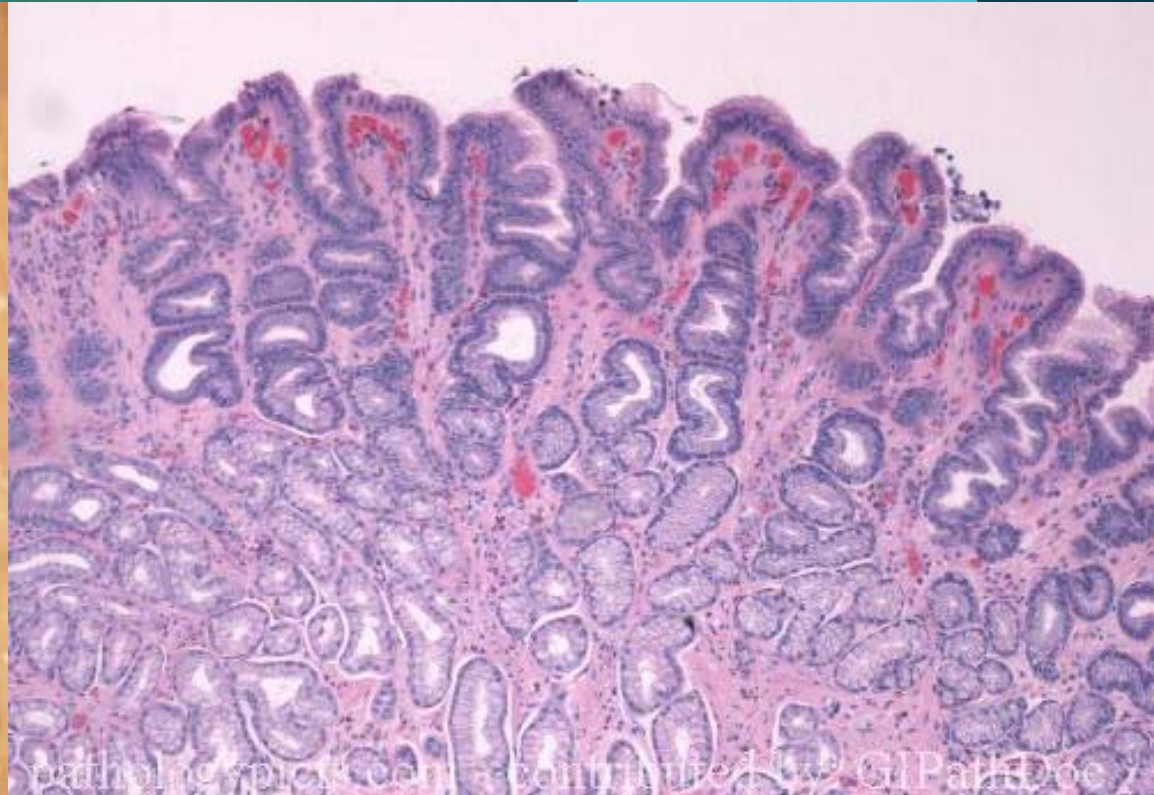

TUMORI BENIGNE

► POLIPI



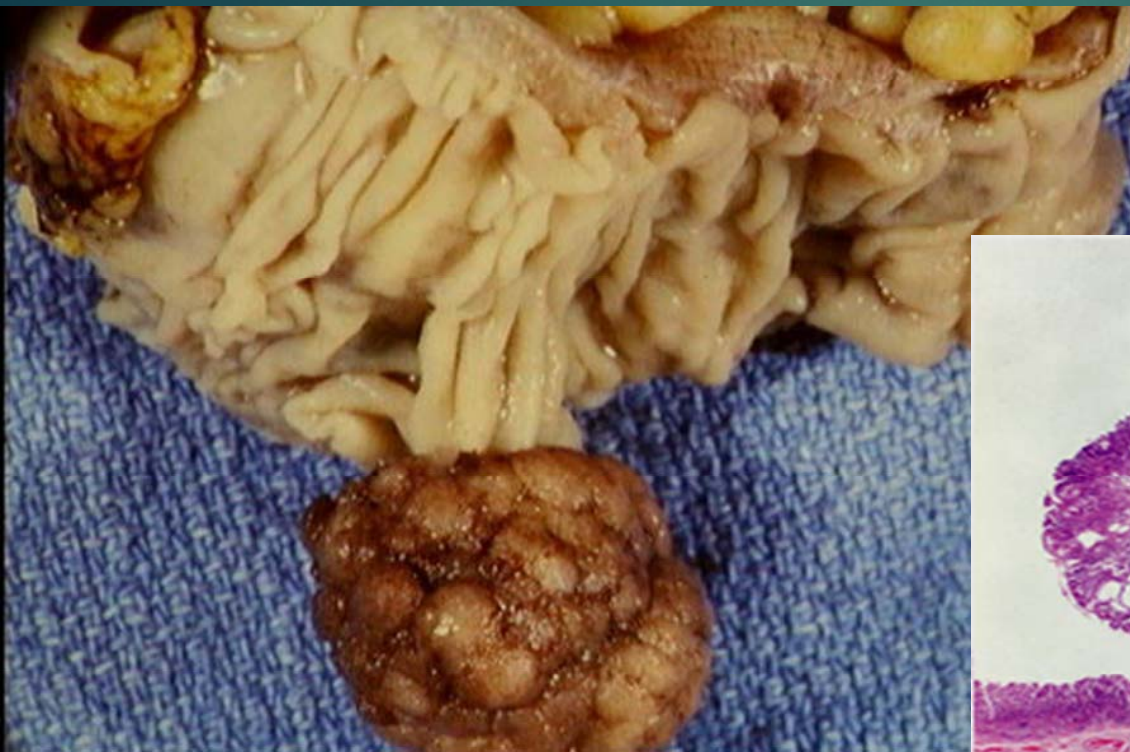

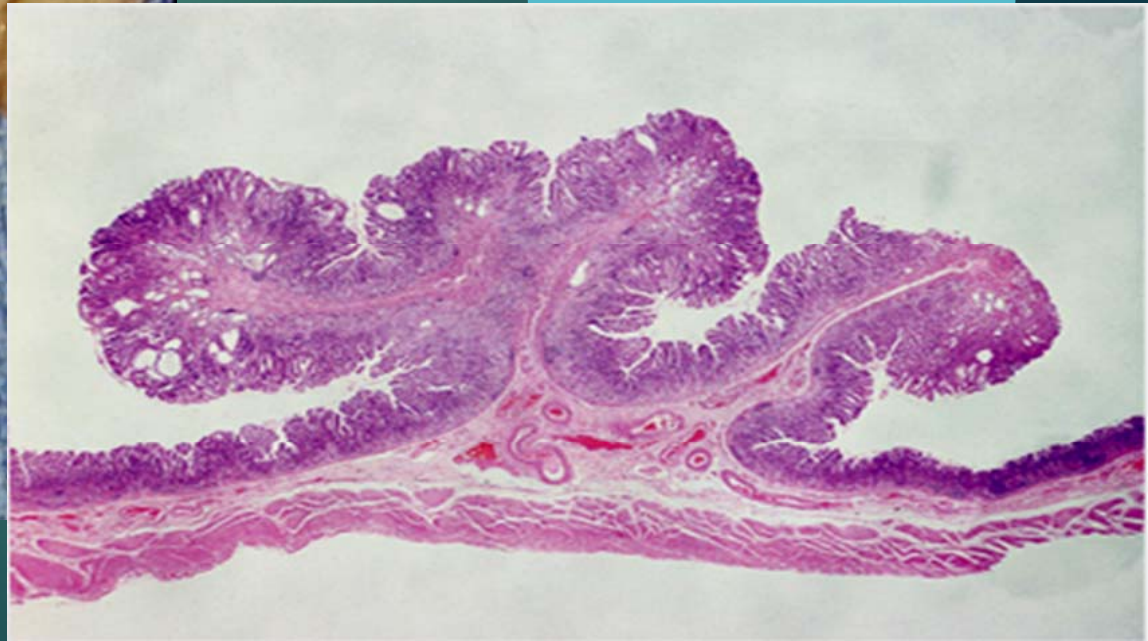

TUMORI MALIGNI

- ▶ CARCINOAME
 - TIP 1 POLIPOID
 - TIP 2 VEGETANT
 - TIP 3 ULCERAT
 - TIP 4 INFILTRATIV



FORMA VEGETANTĂ



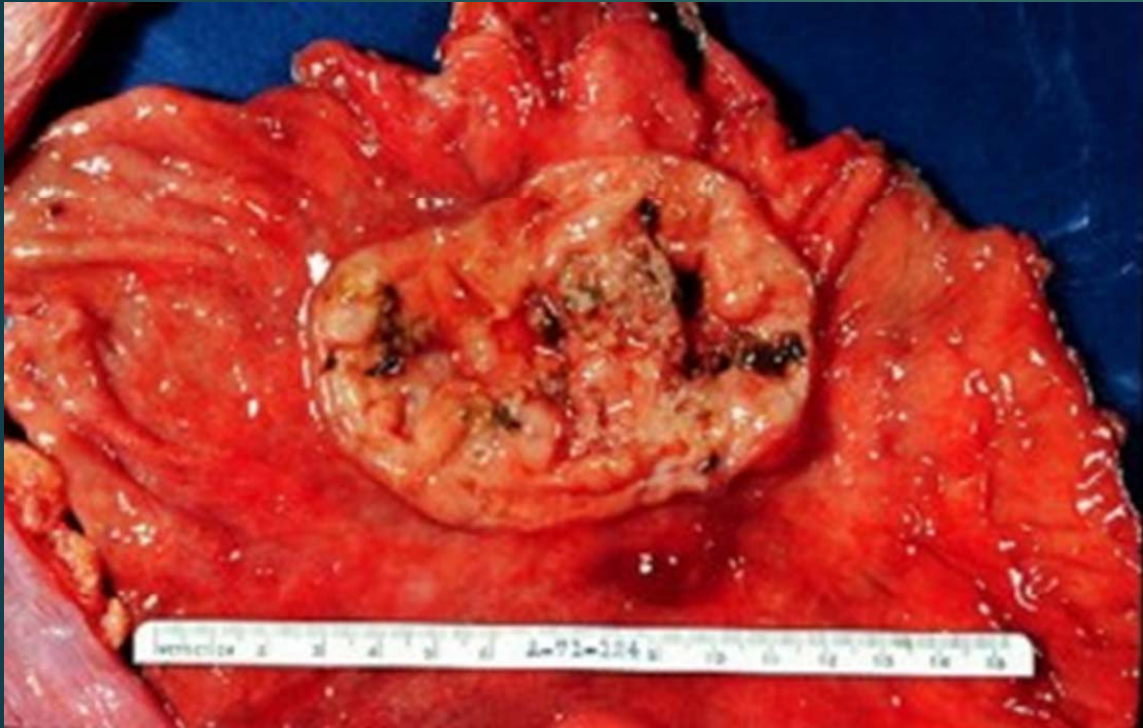

FORMA ULCERATĂ



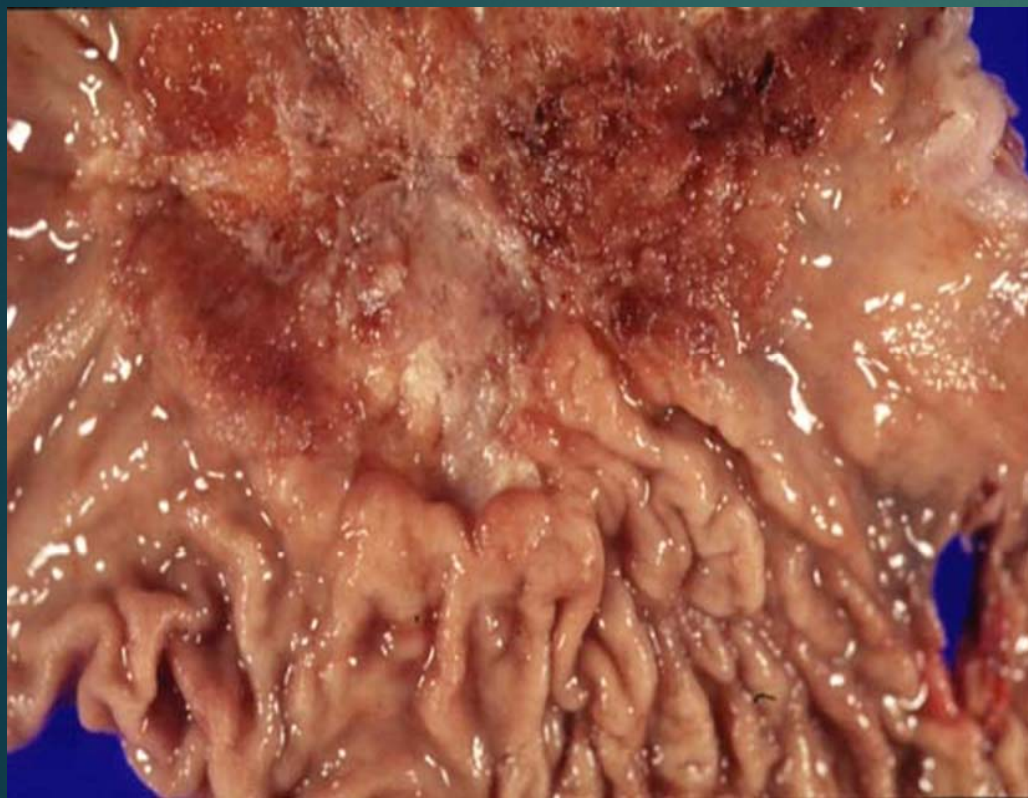

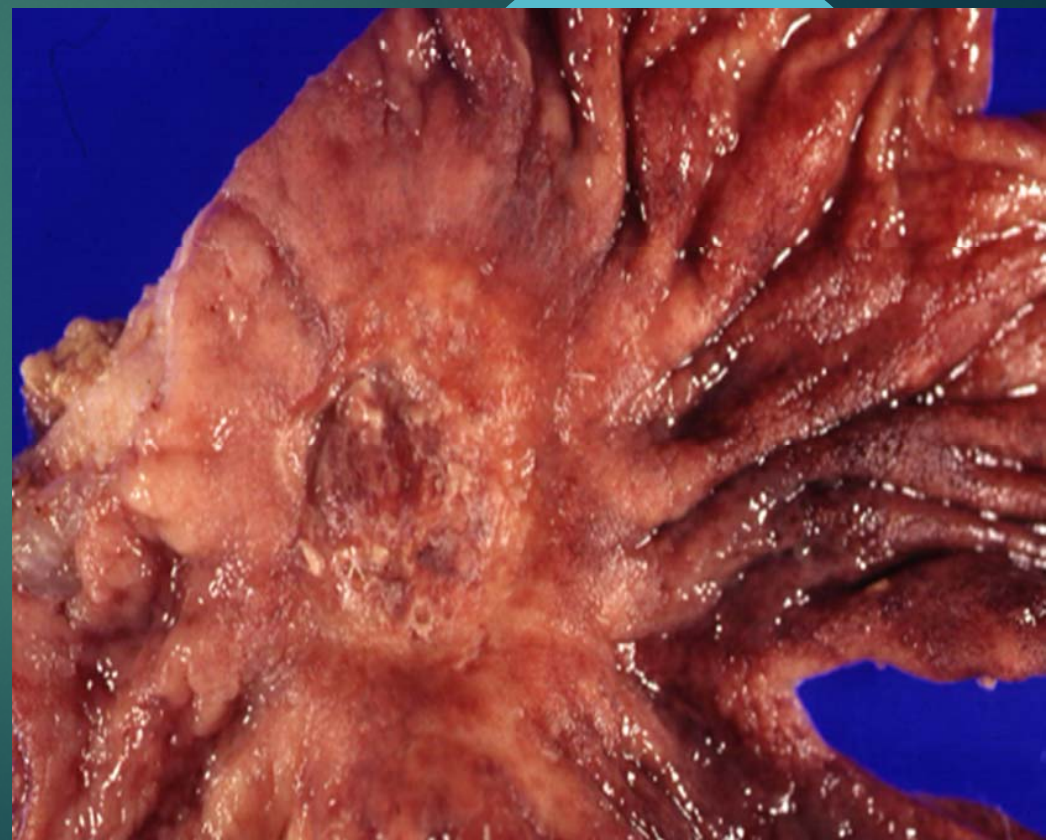

FORMA INFILTRATIVĂ



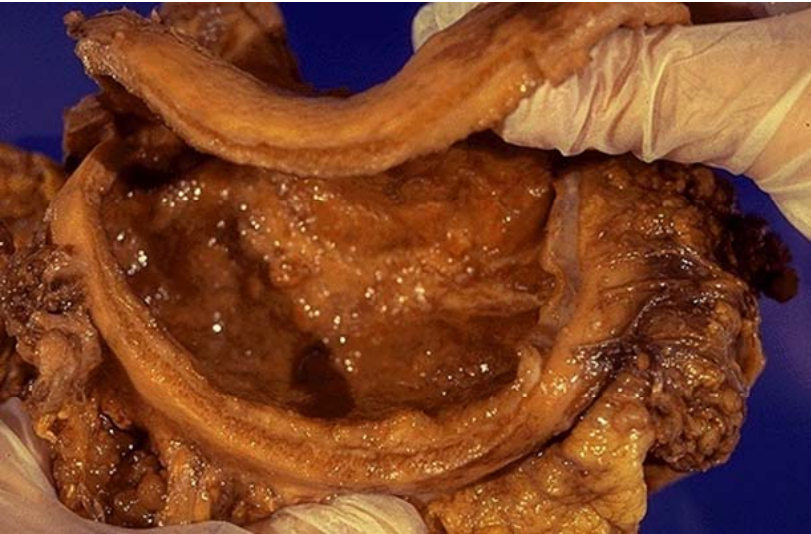

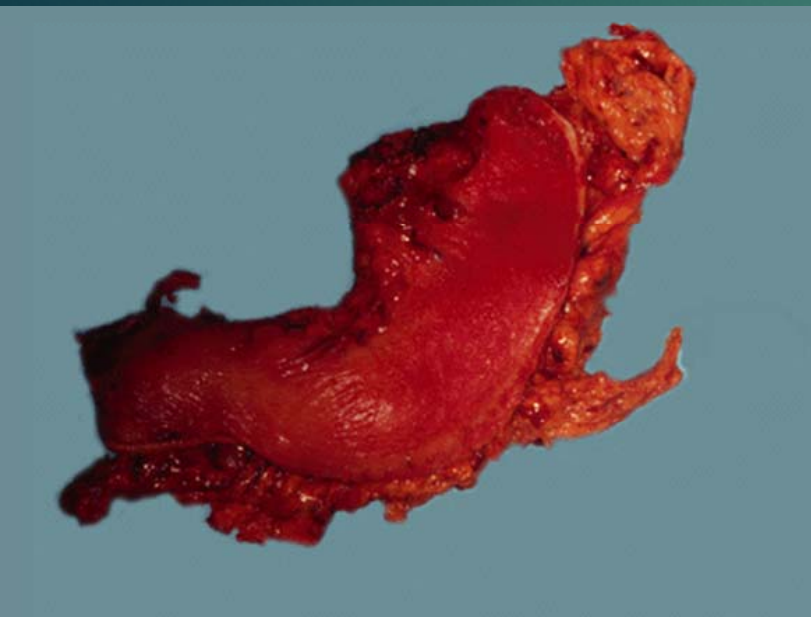

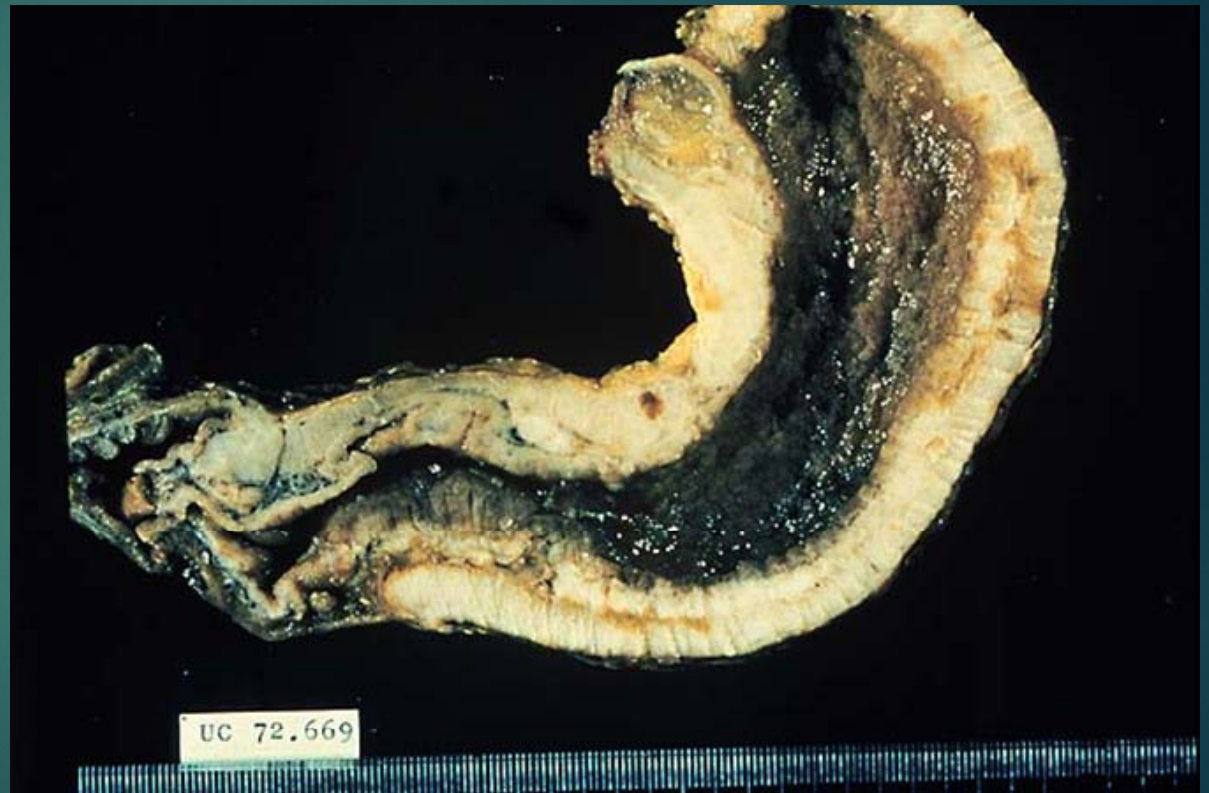

CLASIFICAREA LAUREN

- ▶ DE TIP INTESTINAL
- ▶ DE TIP DIFUZ

