Capturi LAME VIRTUALE- autoevaluare
*Încercați să recunoașteți structura și leziunea
Cardiovascular

1A



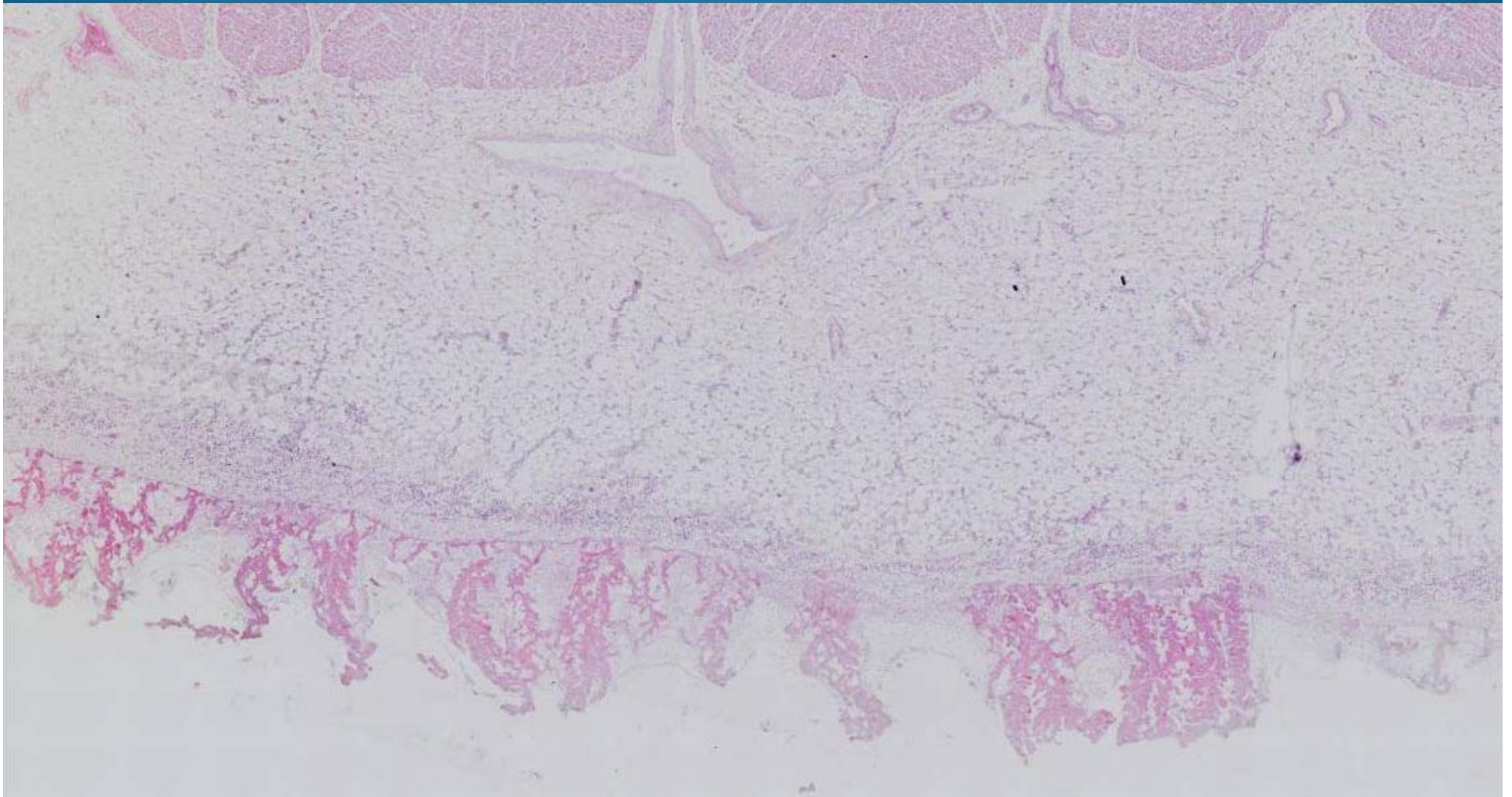

1B



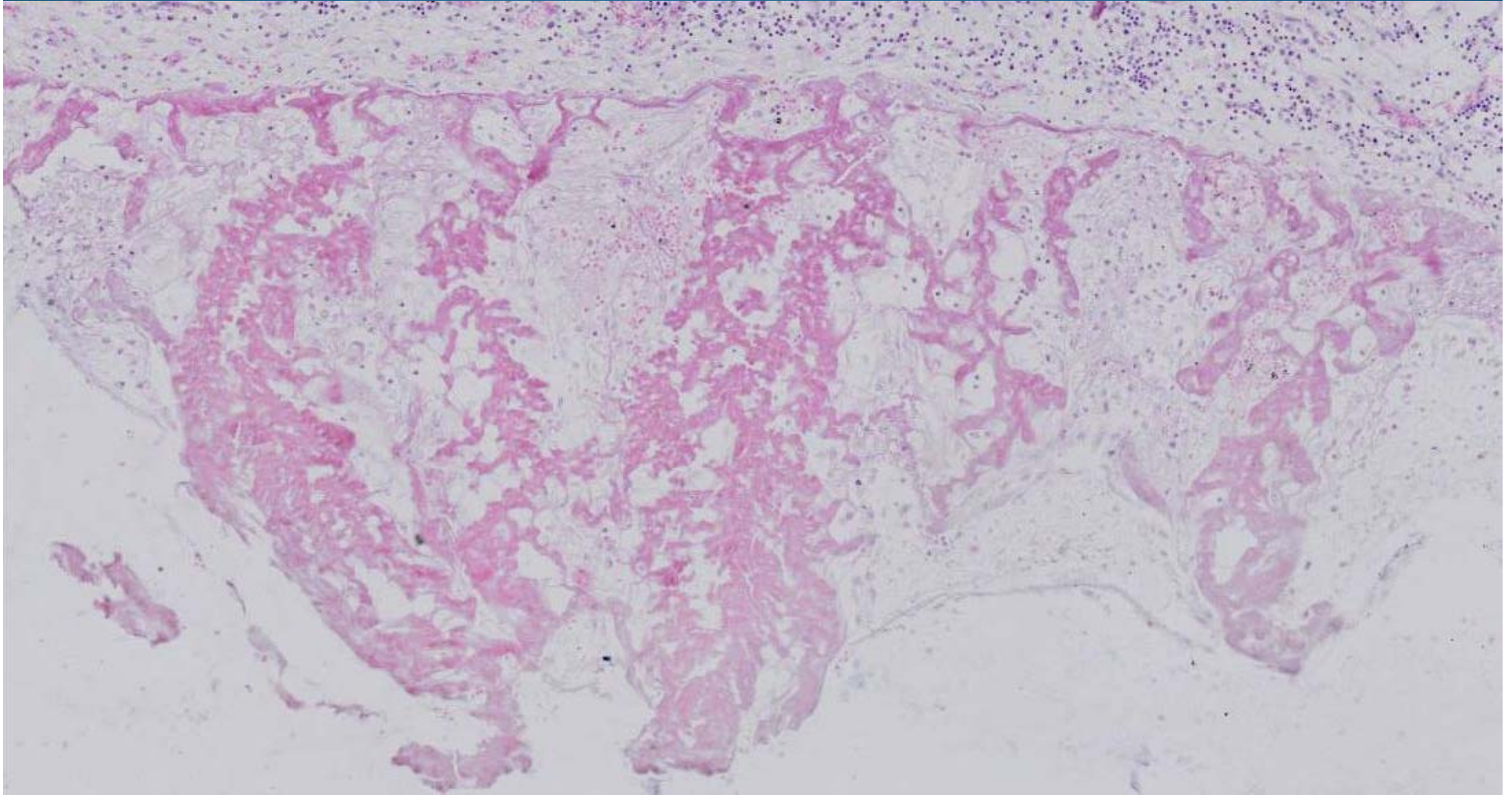

1C



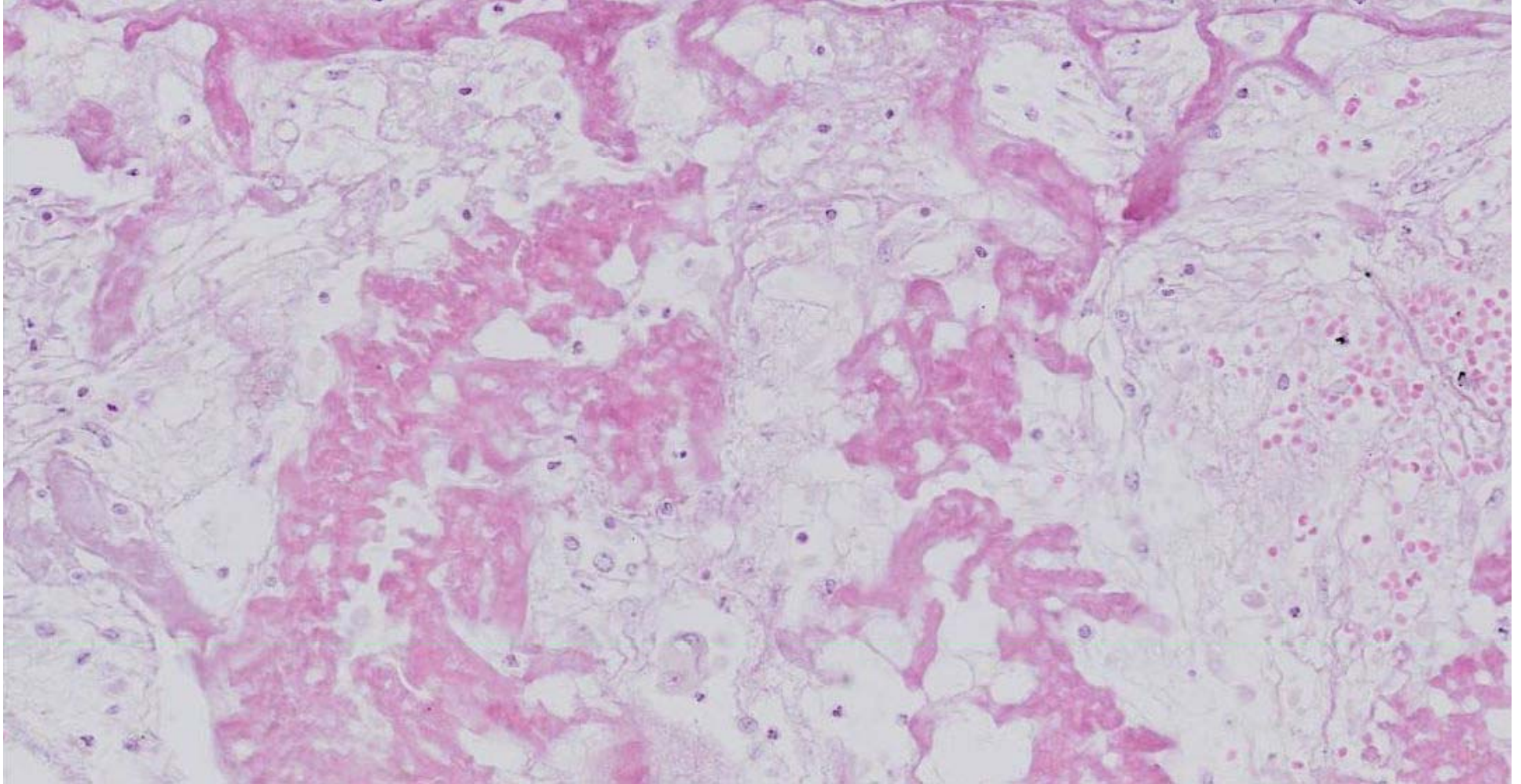

2A



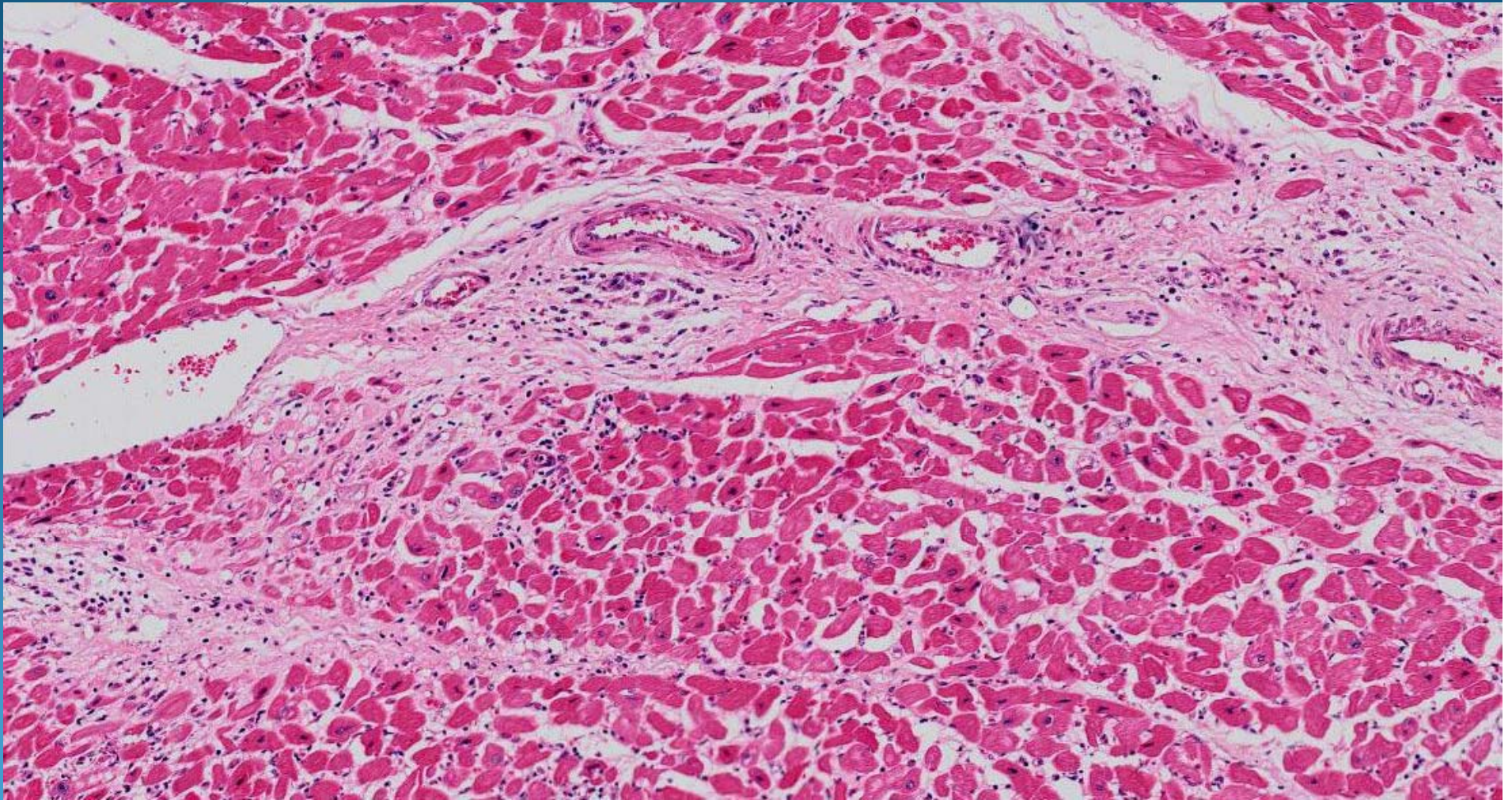

2B



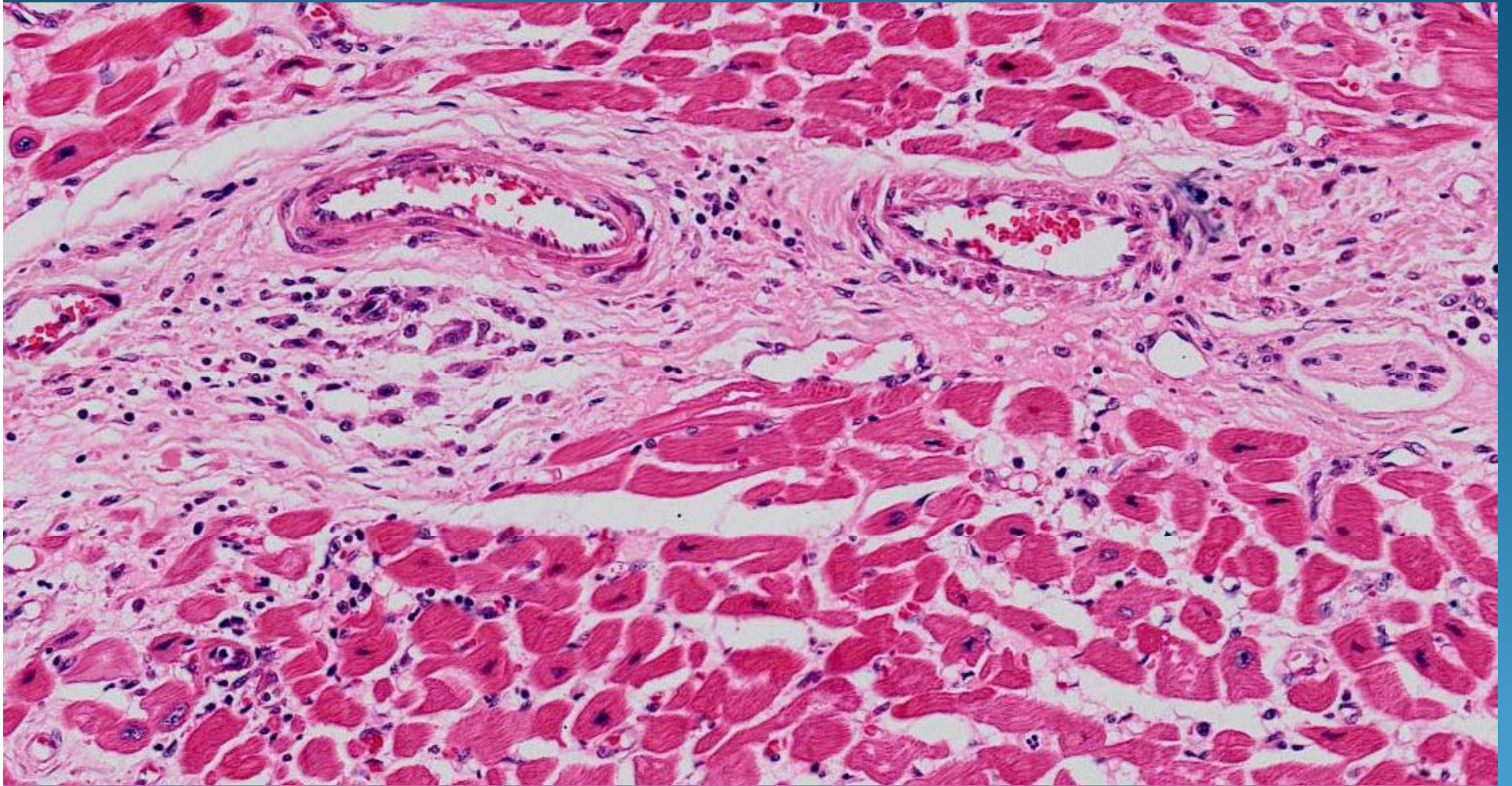

2C



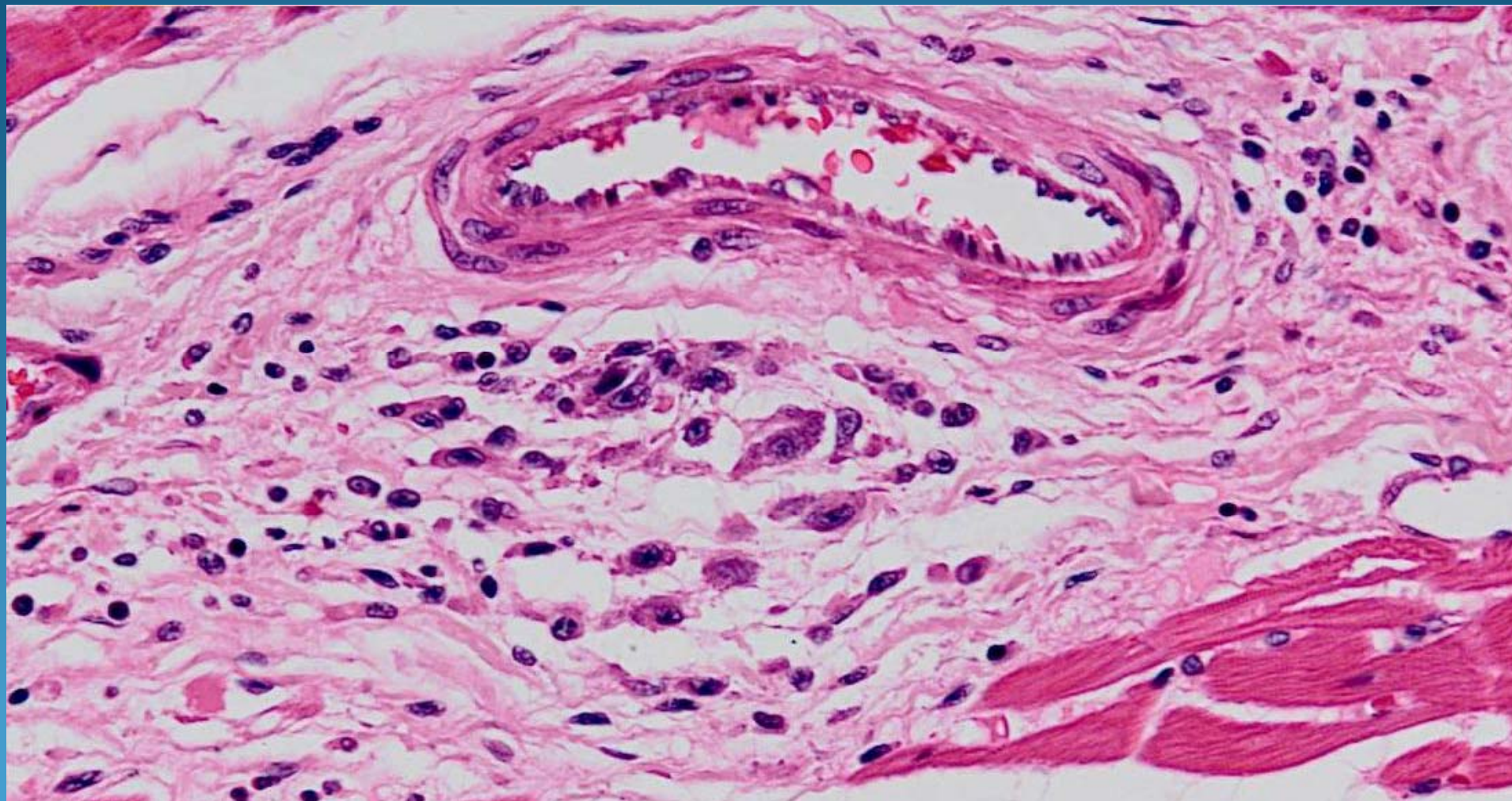

3A



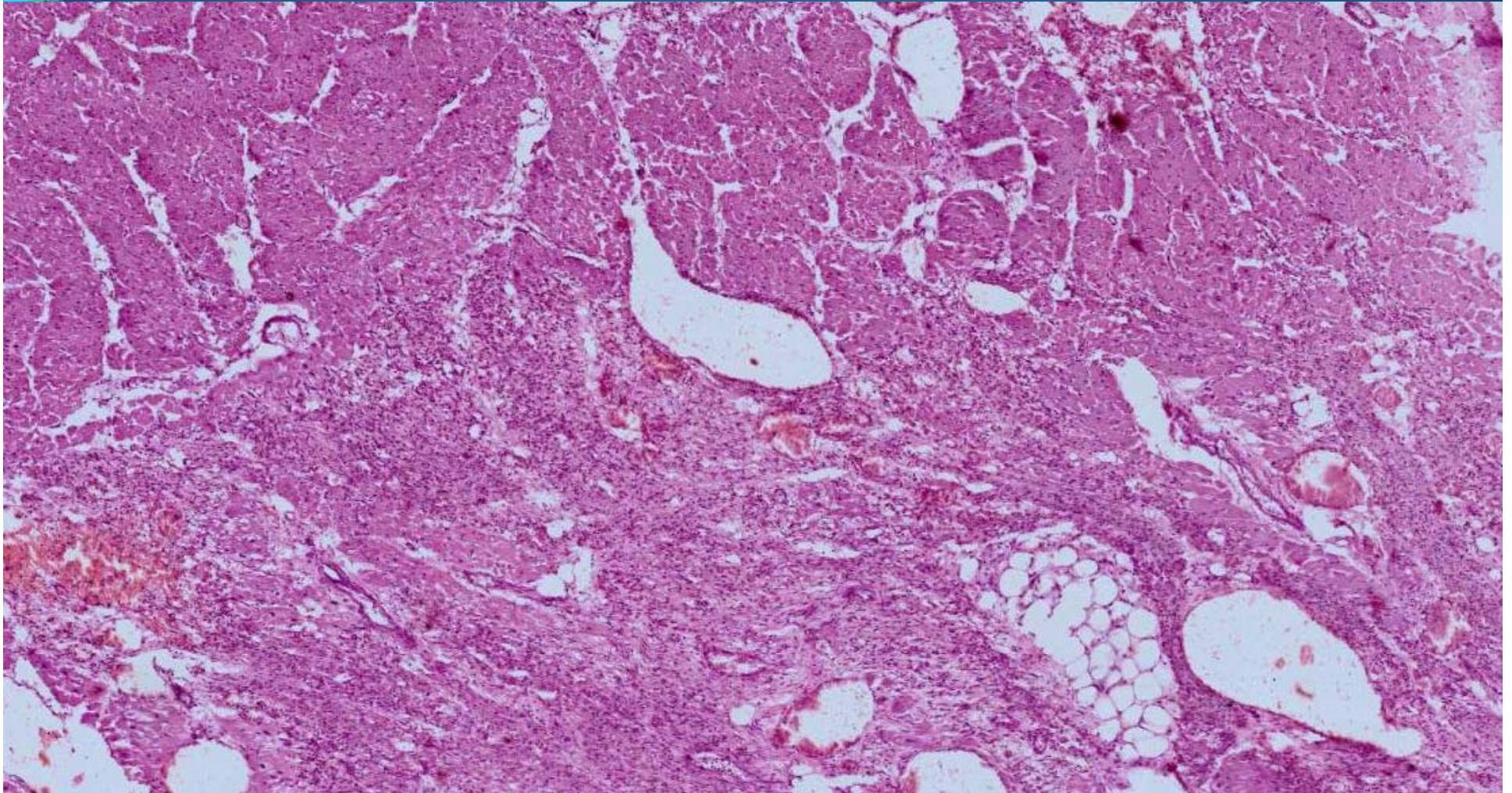

3B



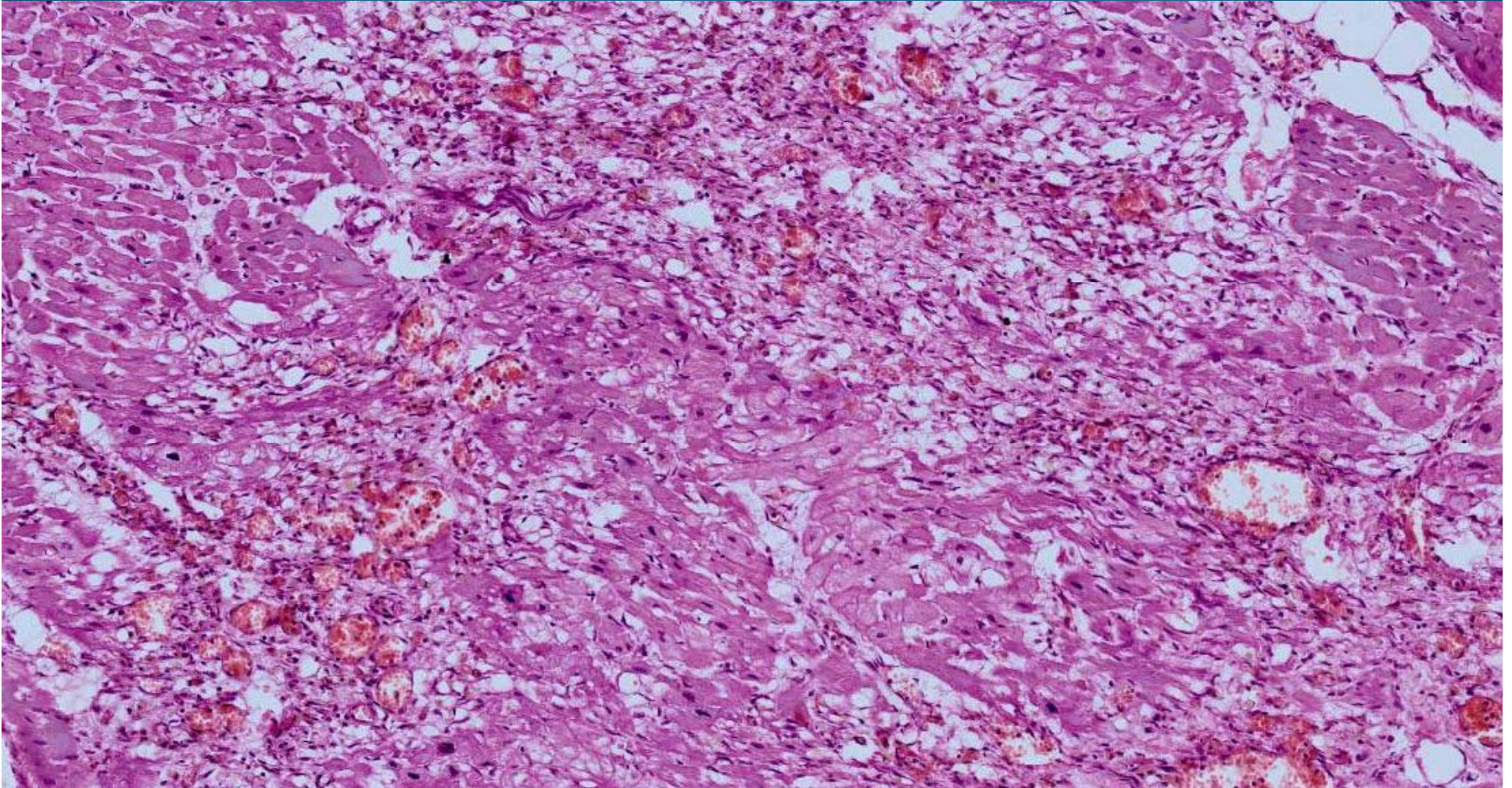

3C



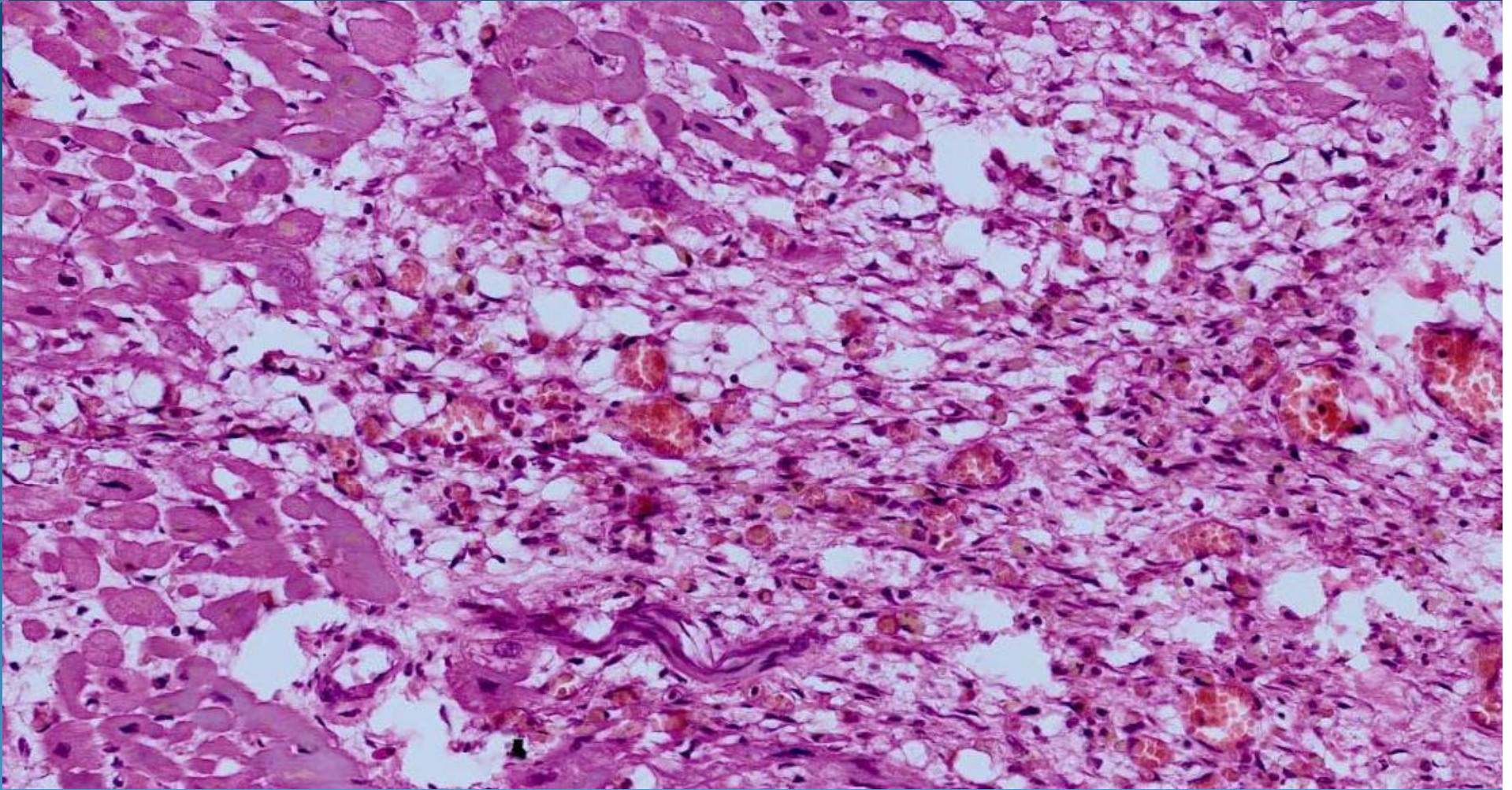

4A



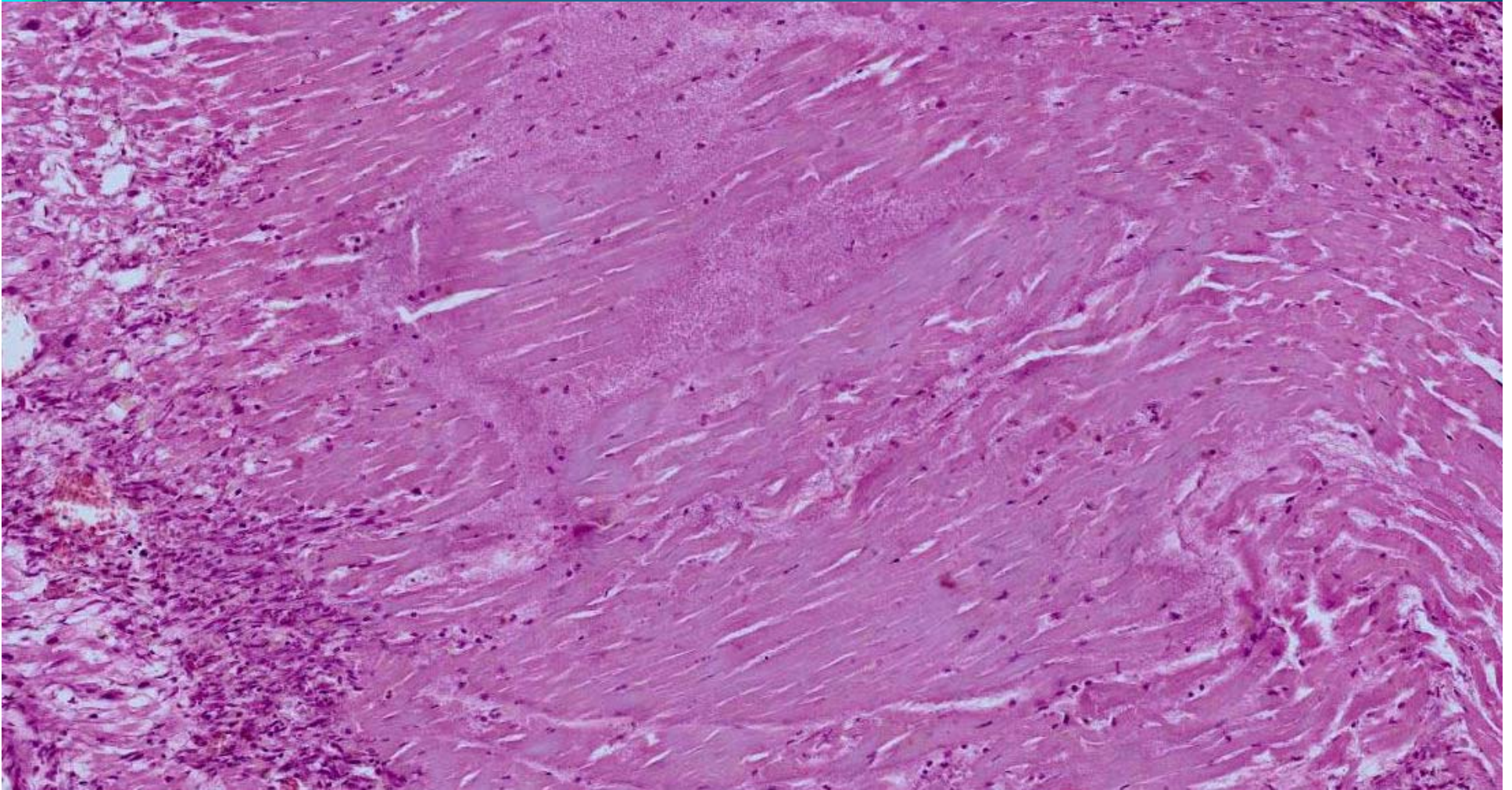

4B



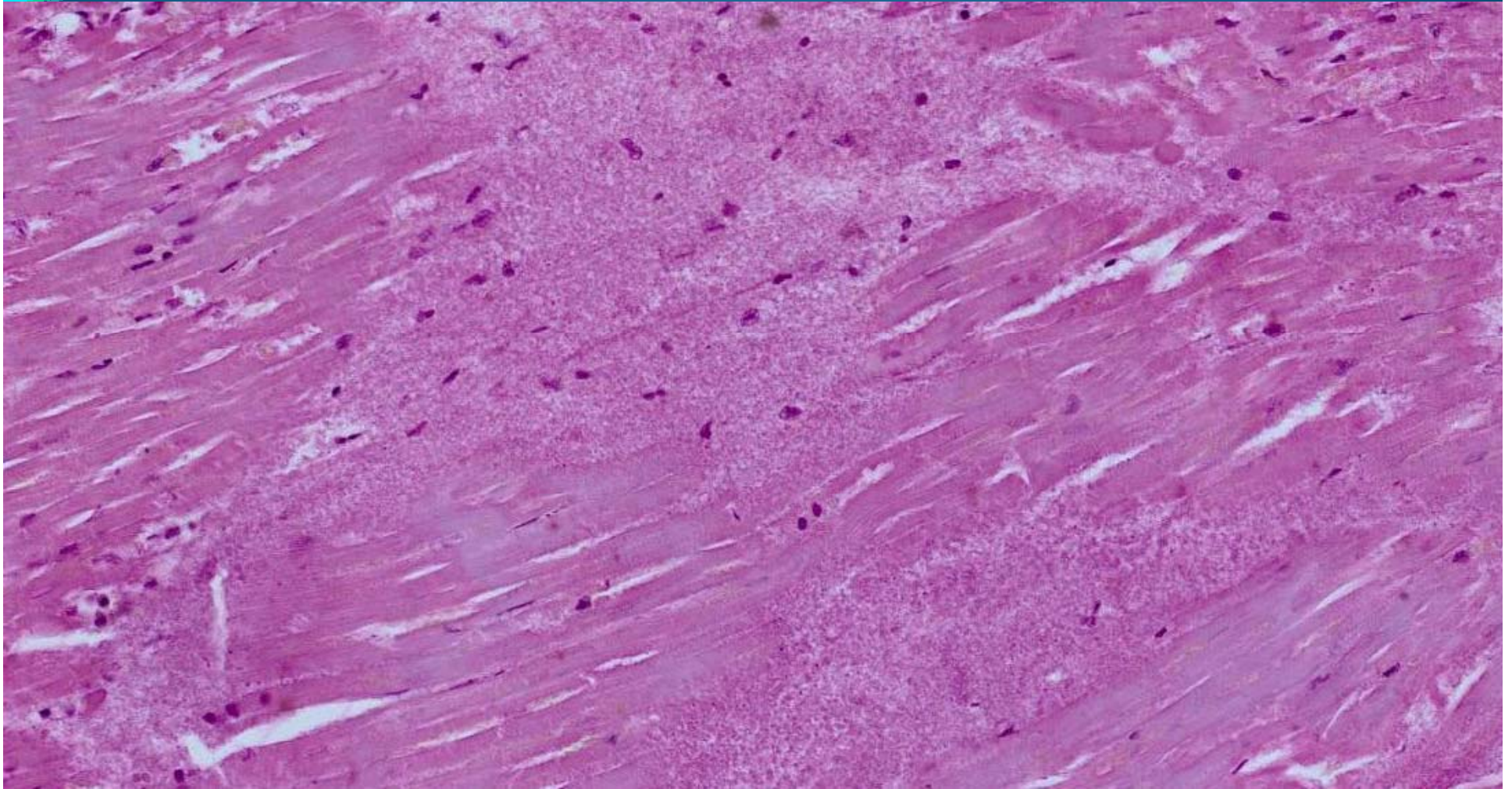

5A



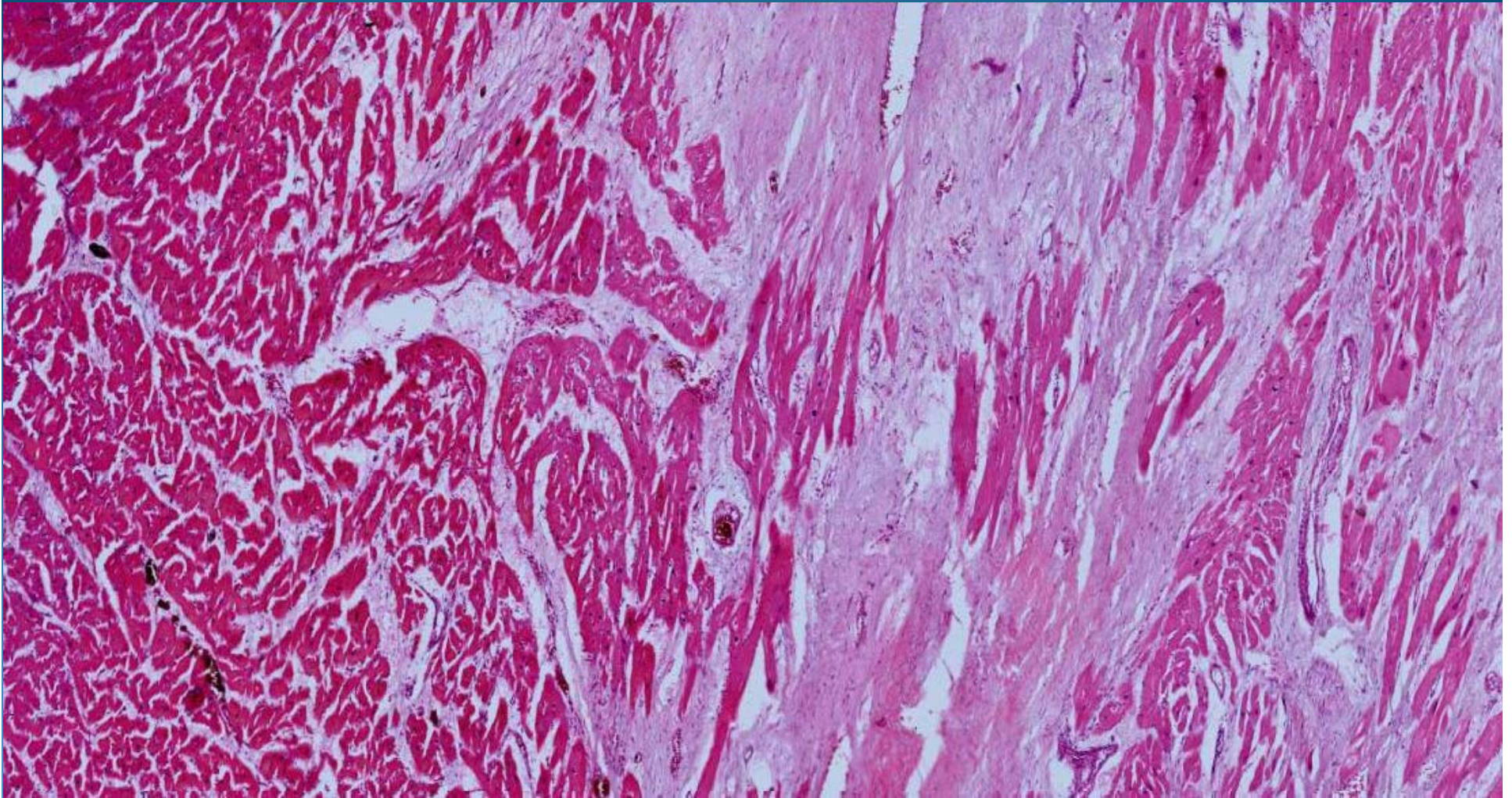

5B

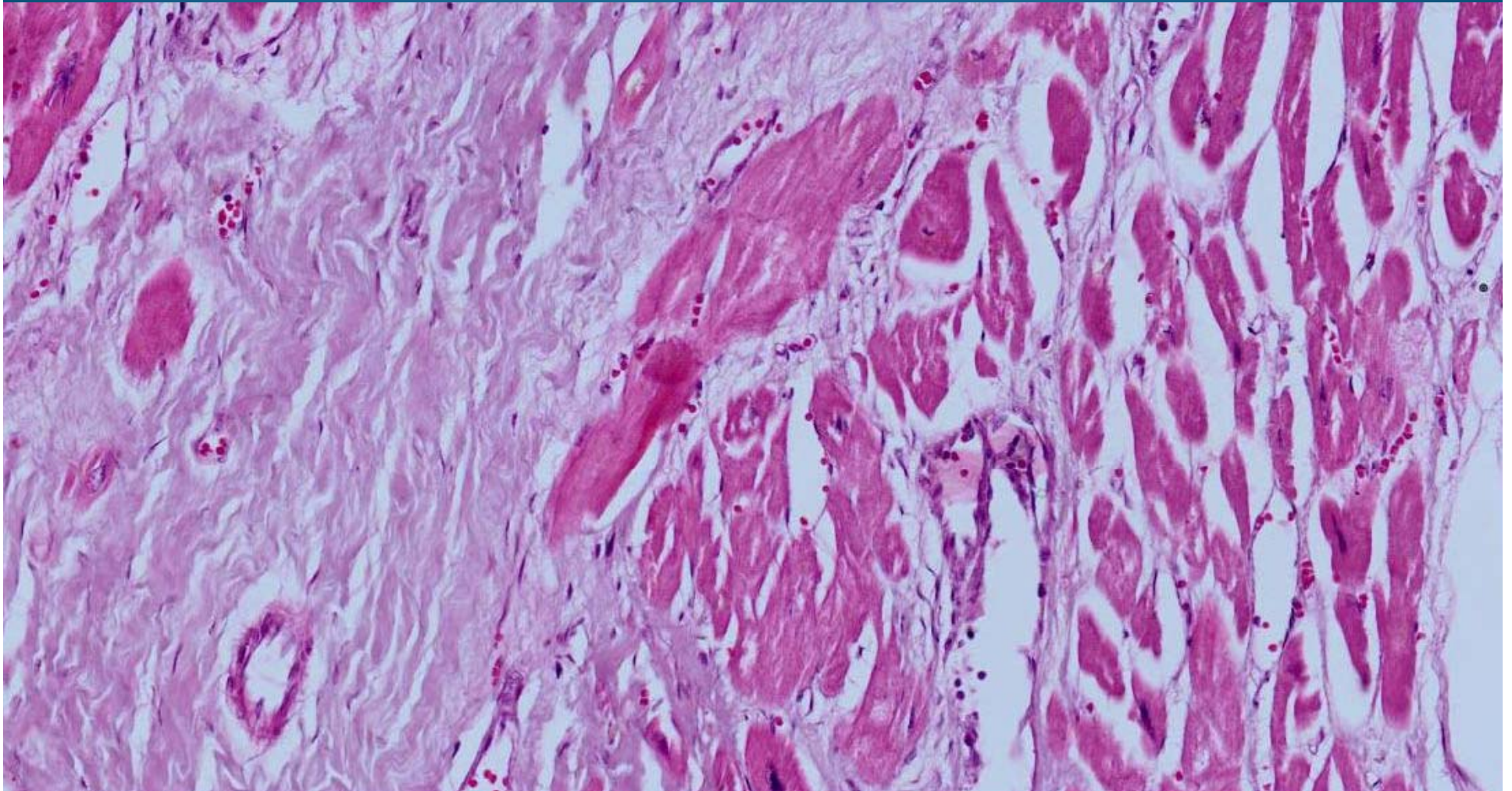

6A

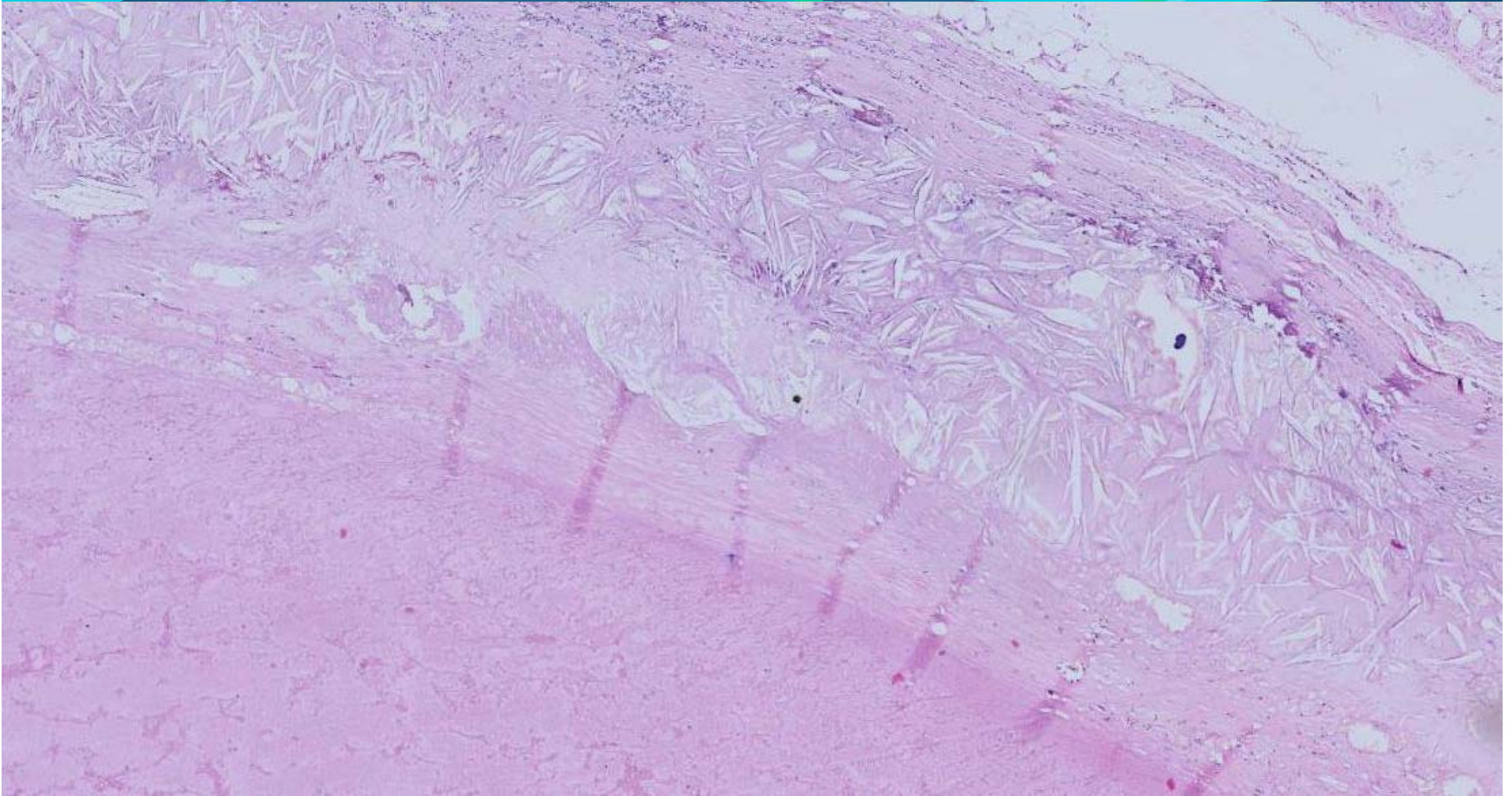

6B

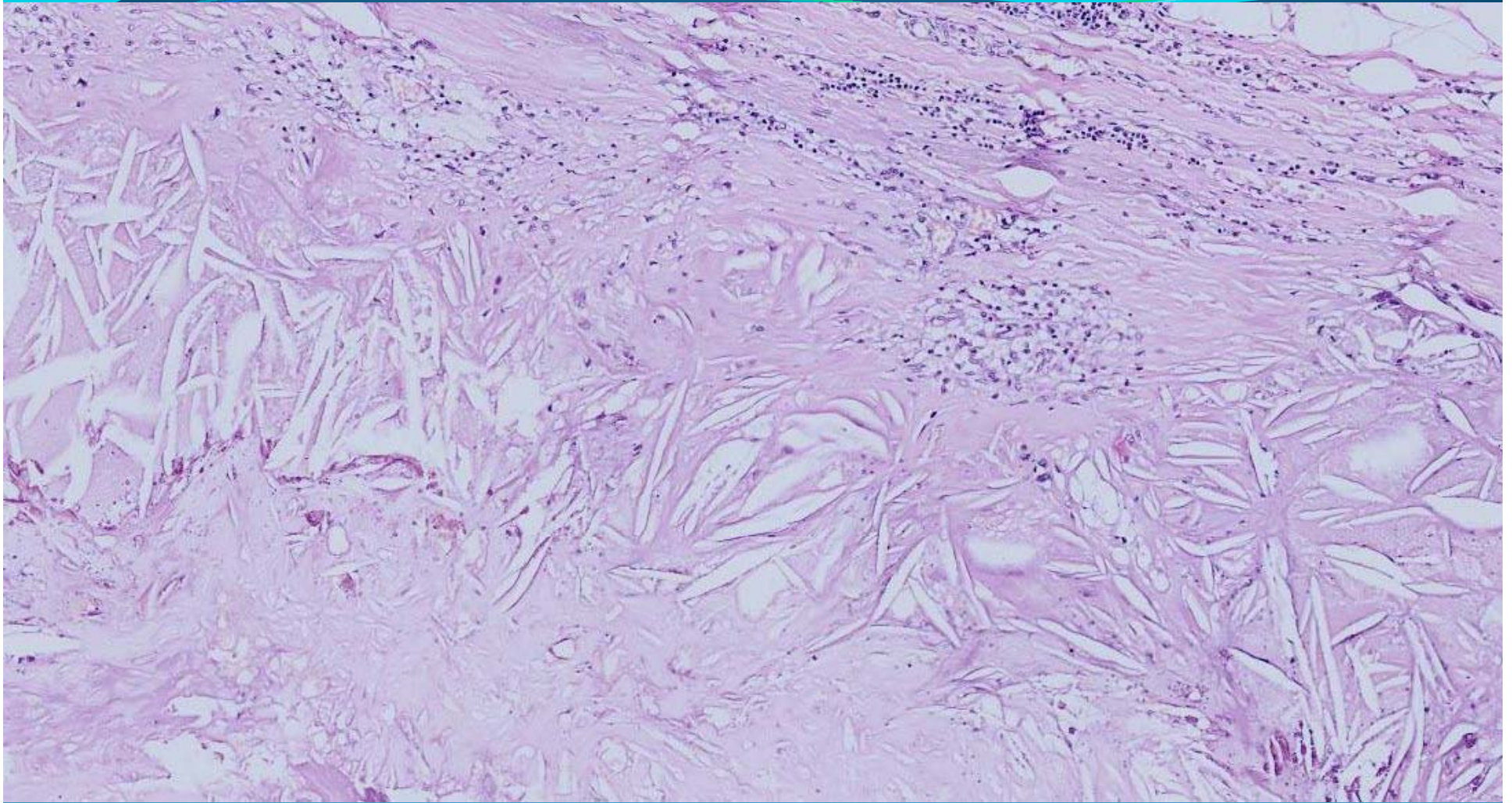

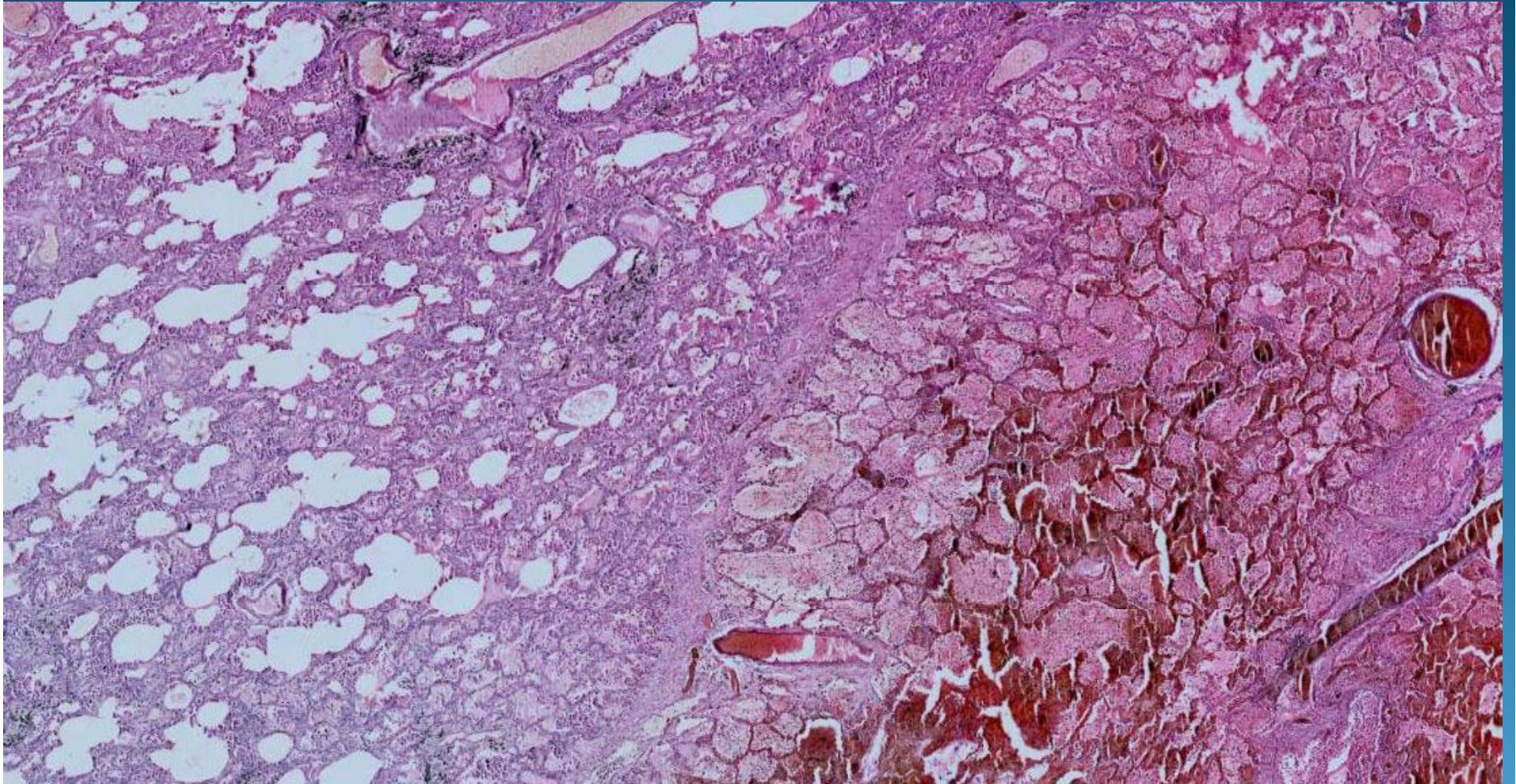

7B



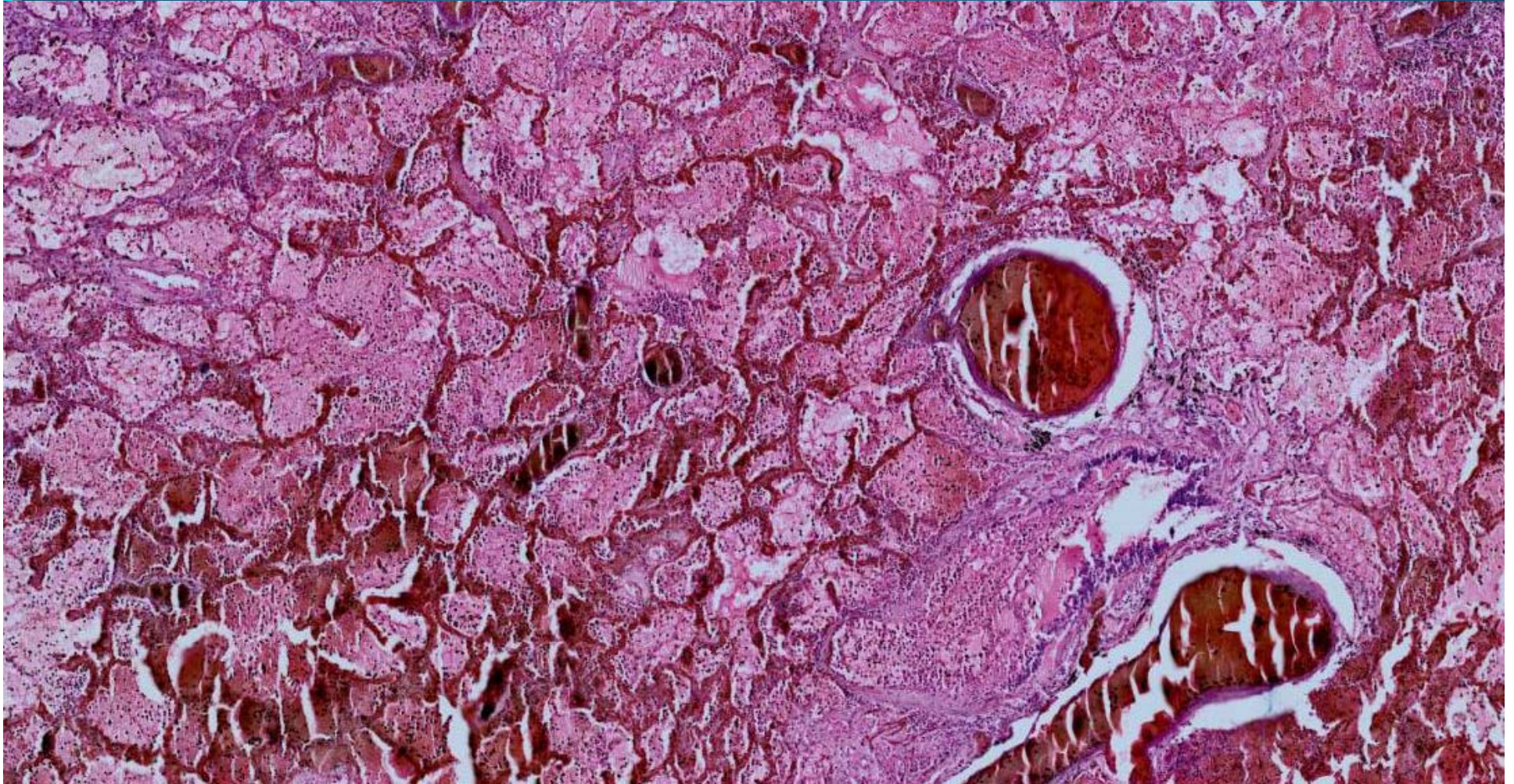

7C



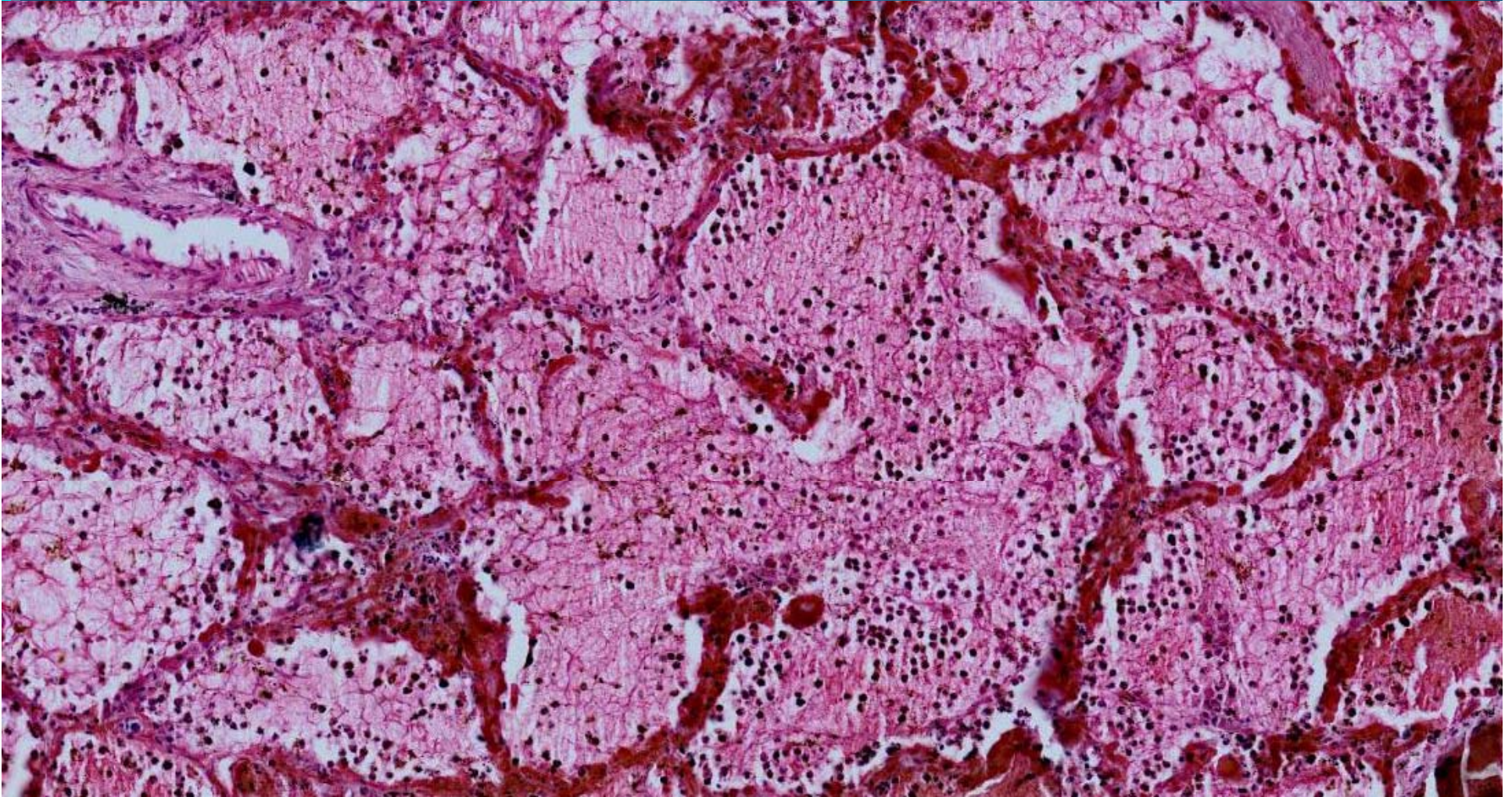

8A



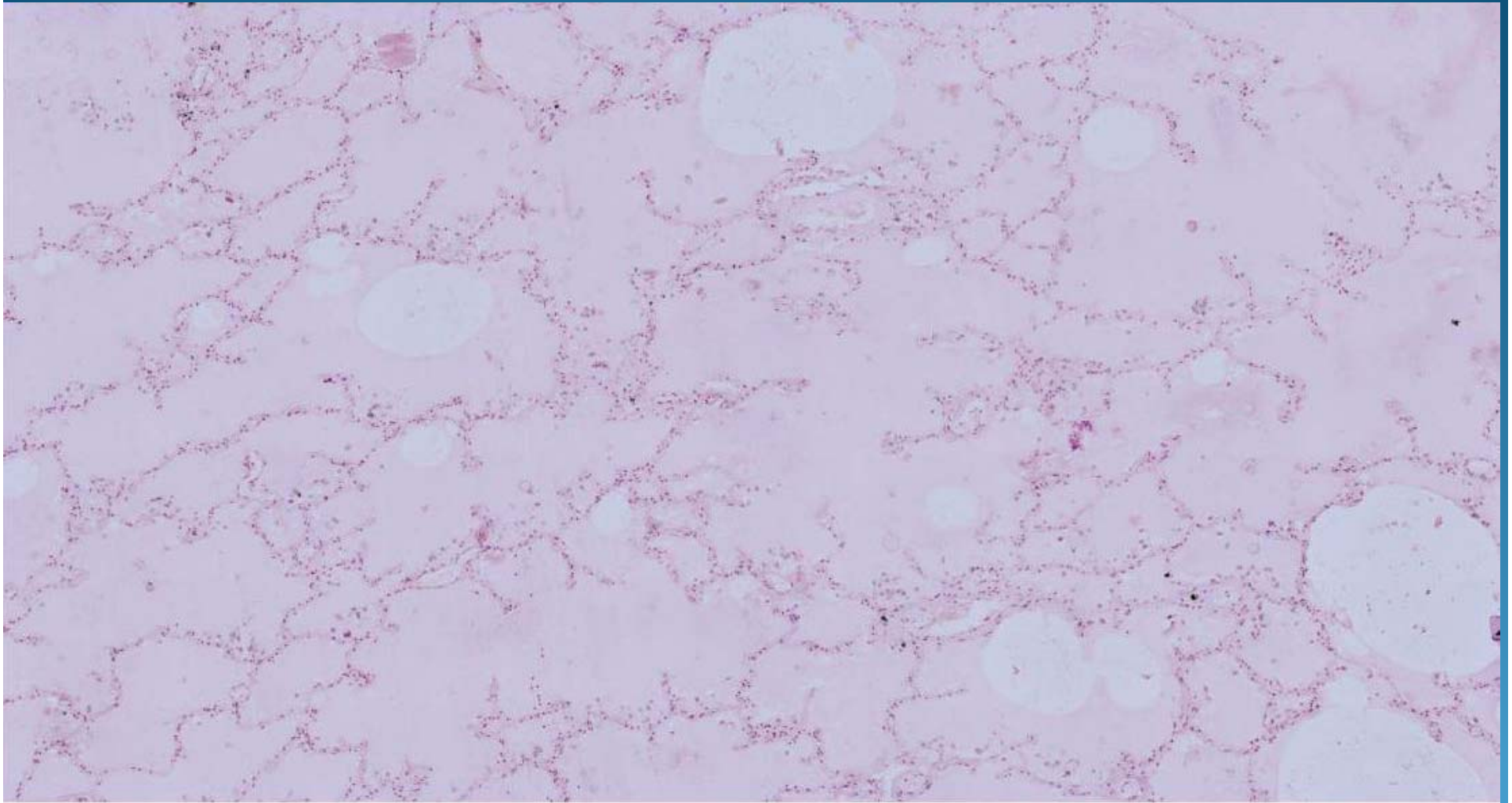

8B



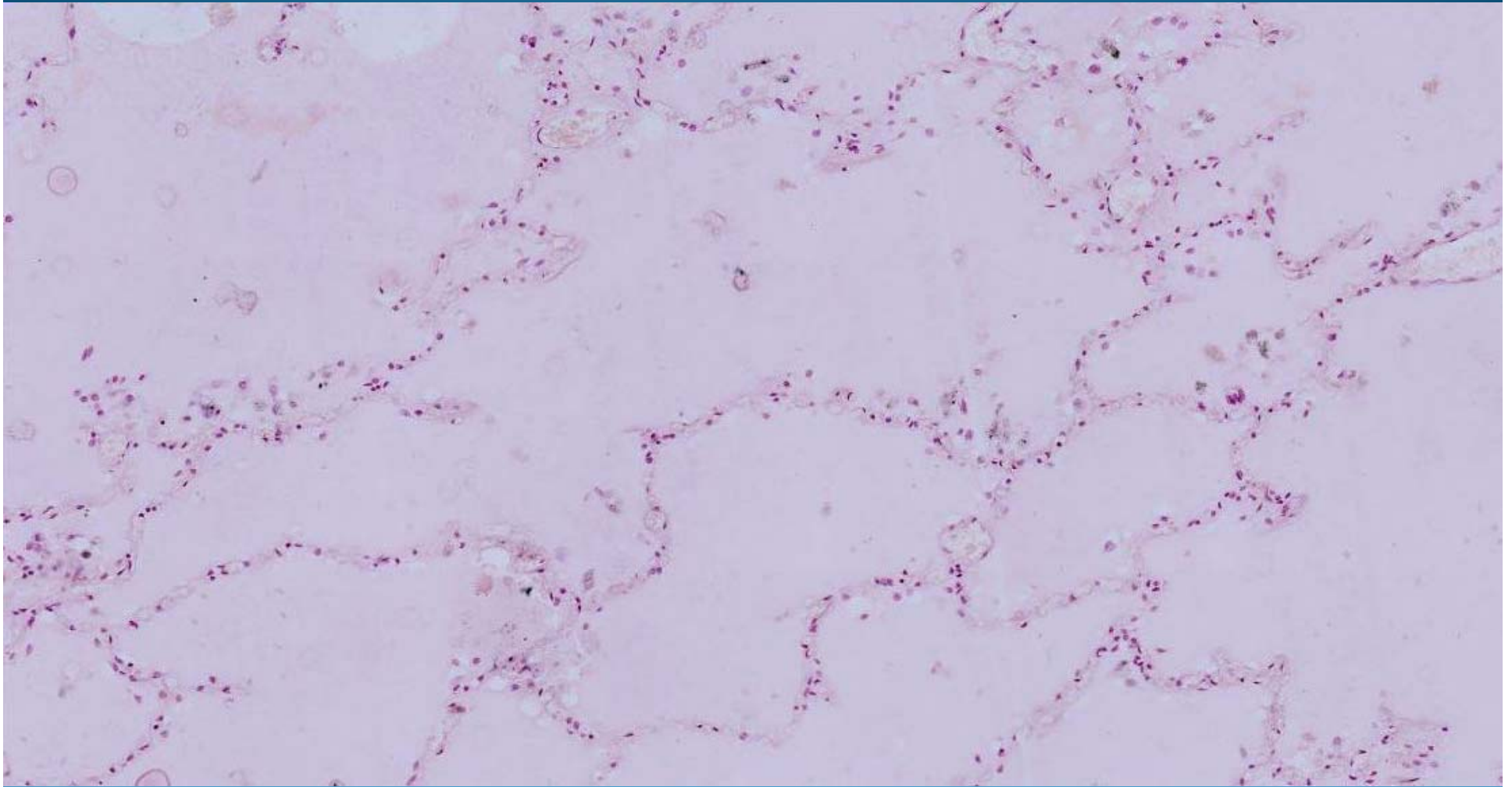

9A



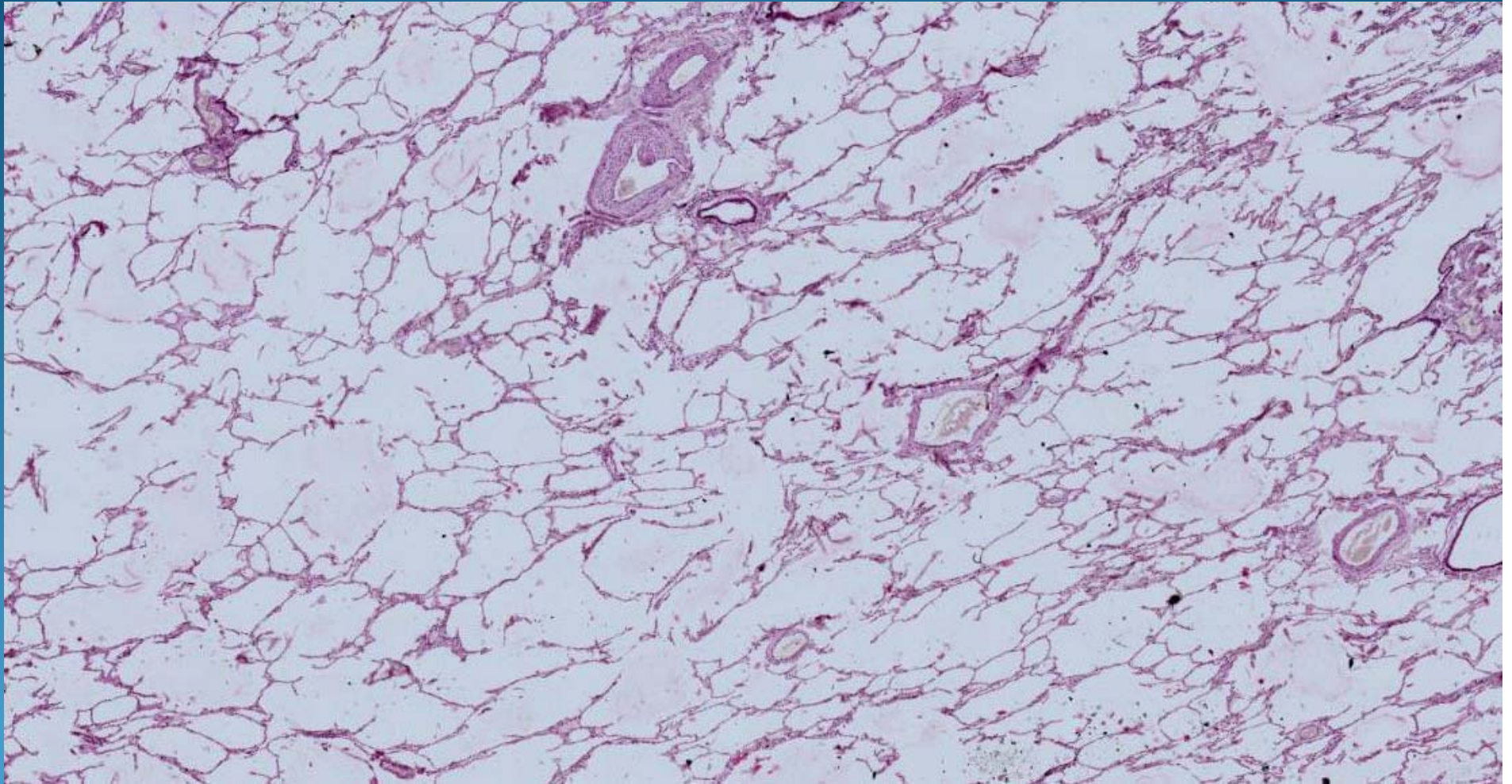

9B



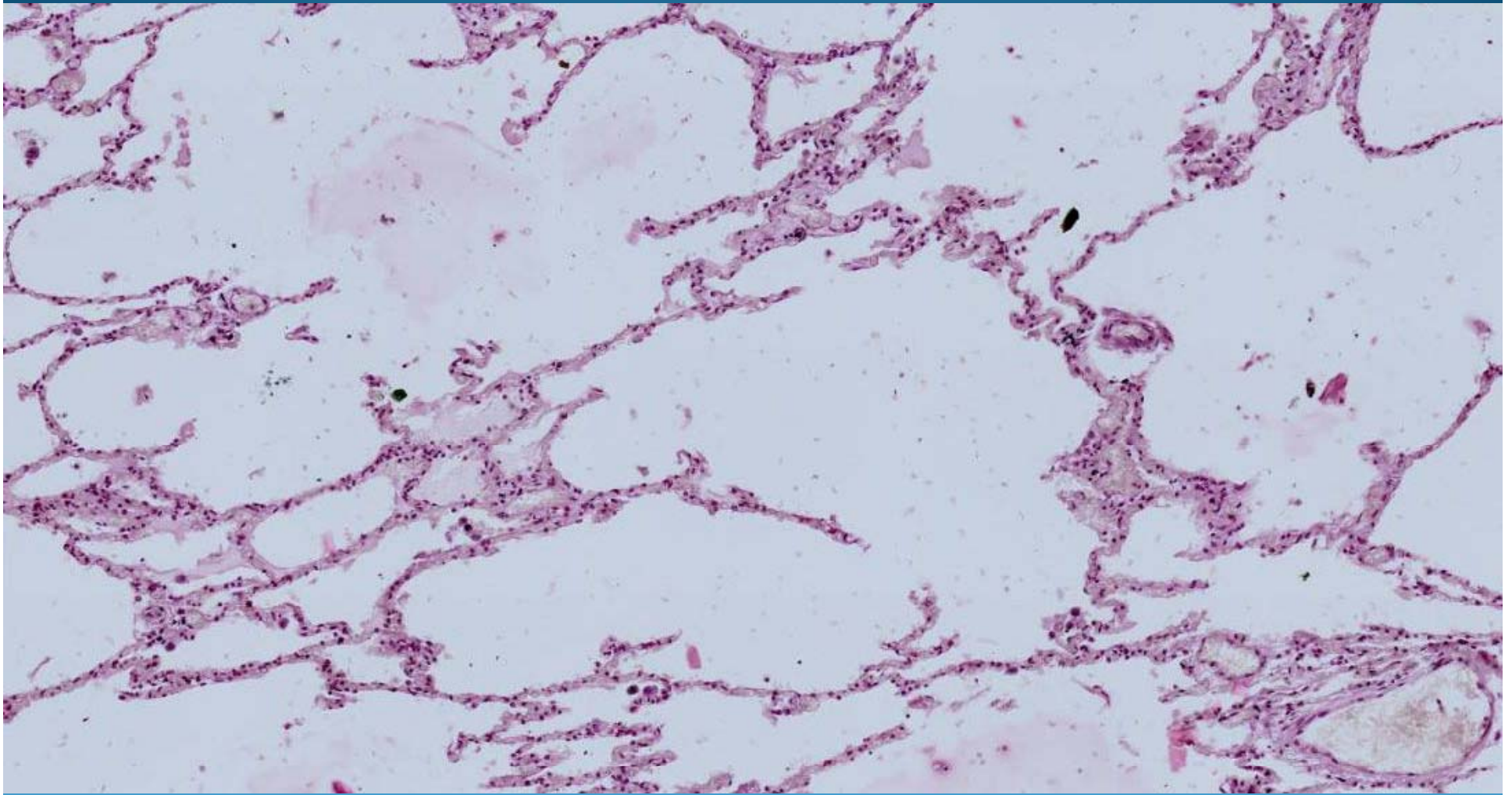

9C



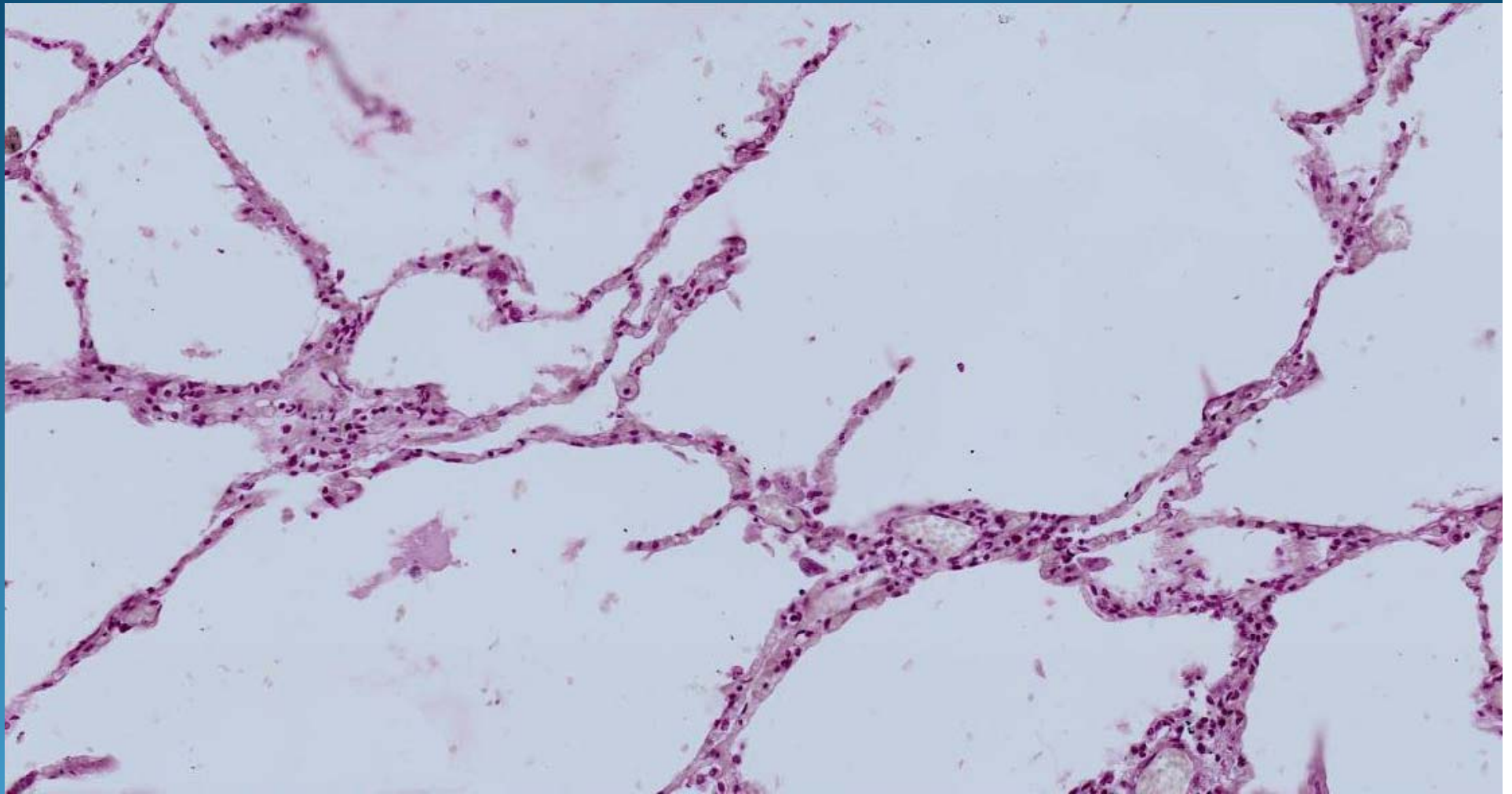

10A



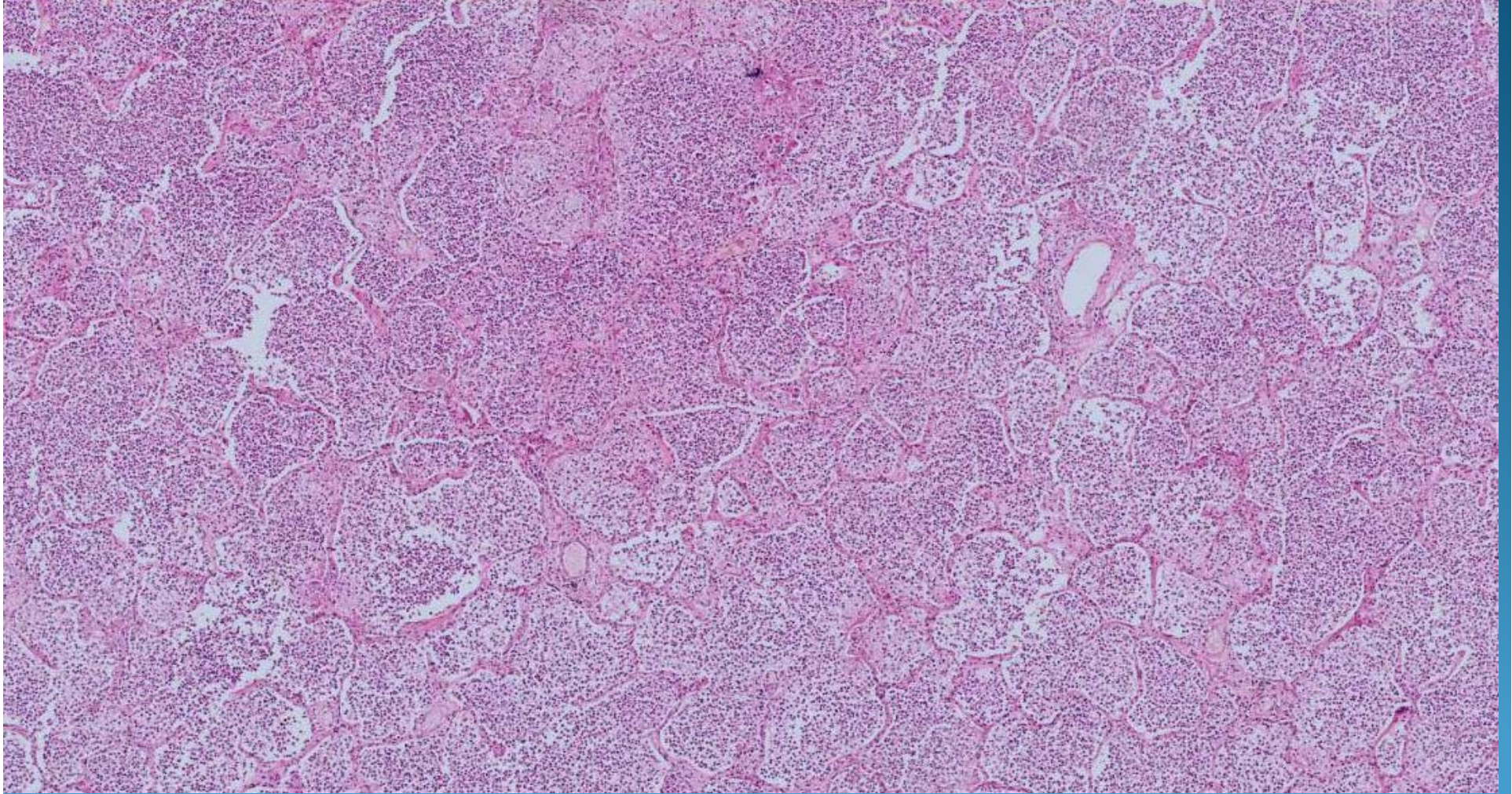

10B



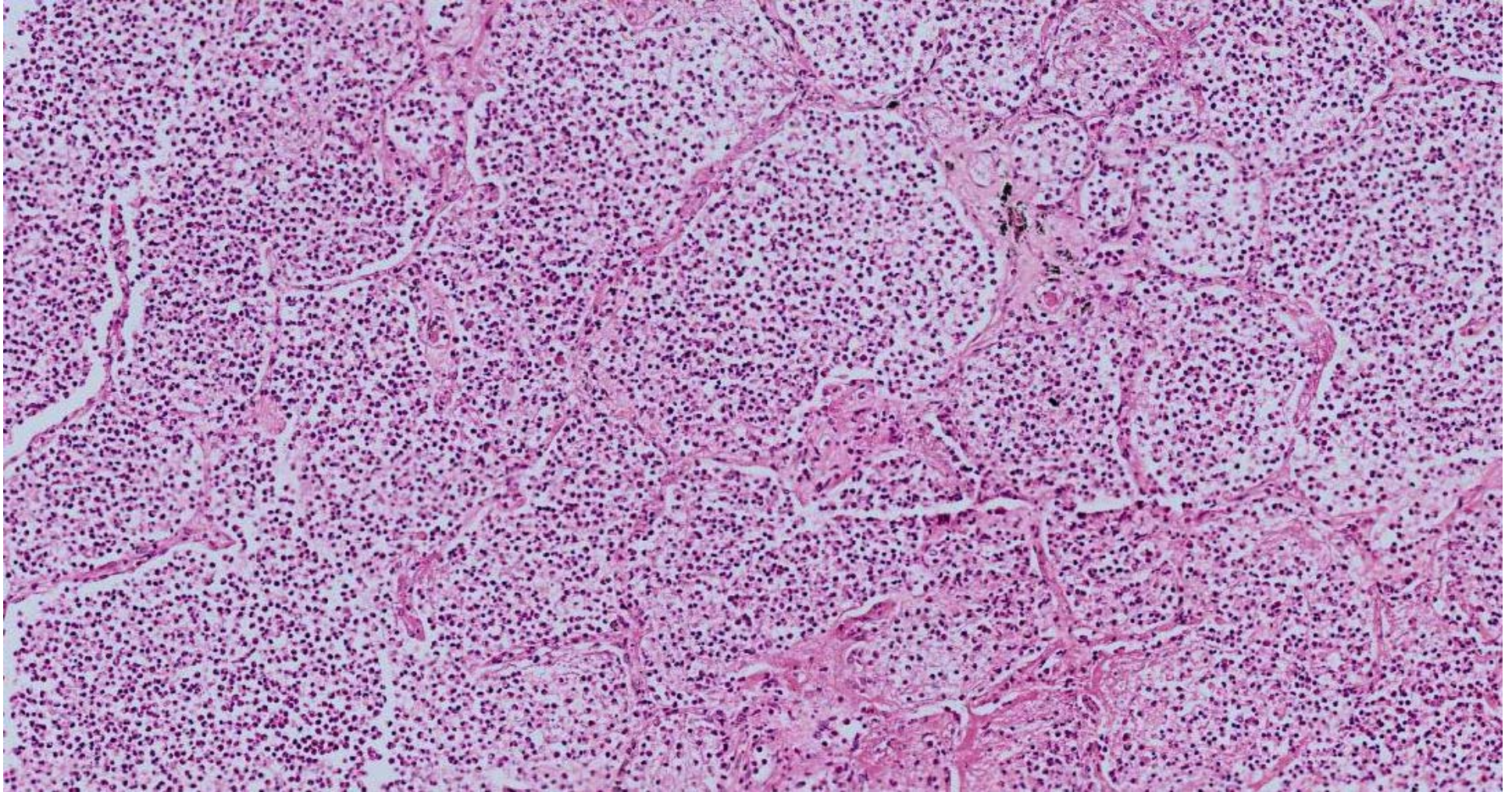

10C



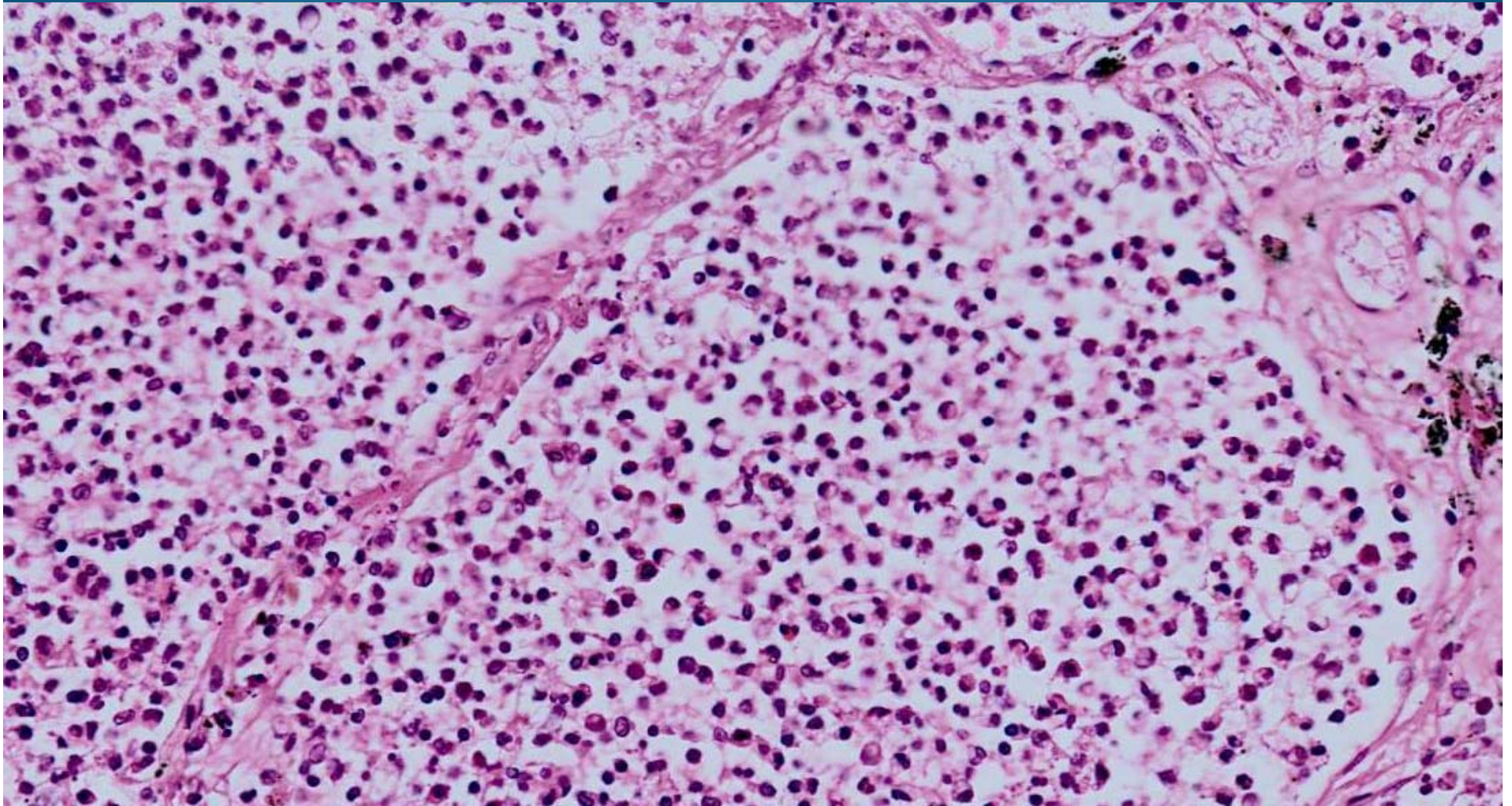

11A



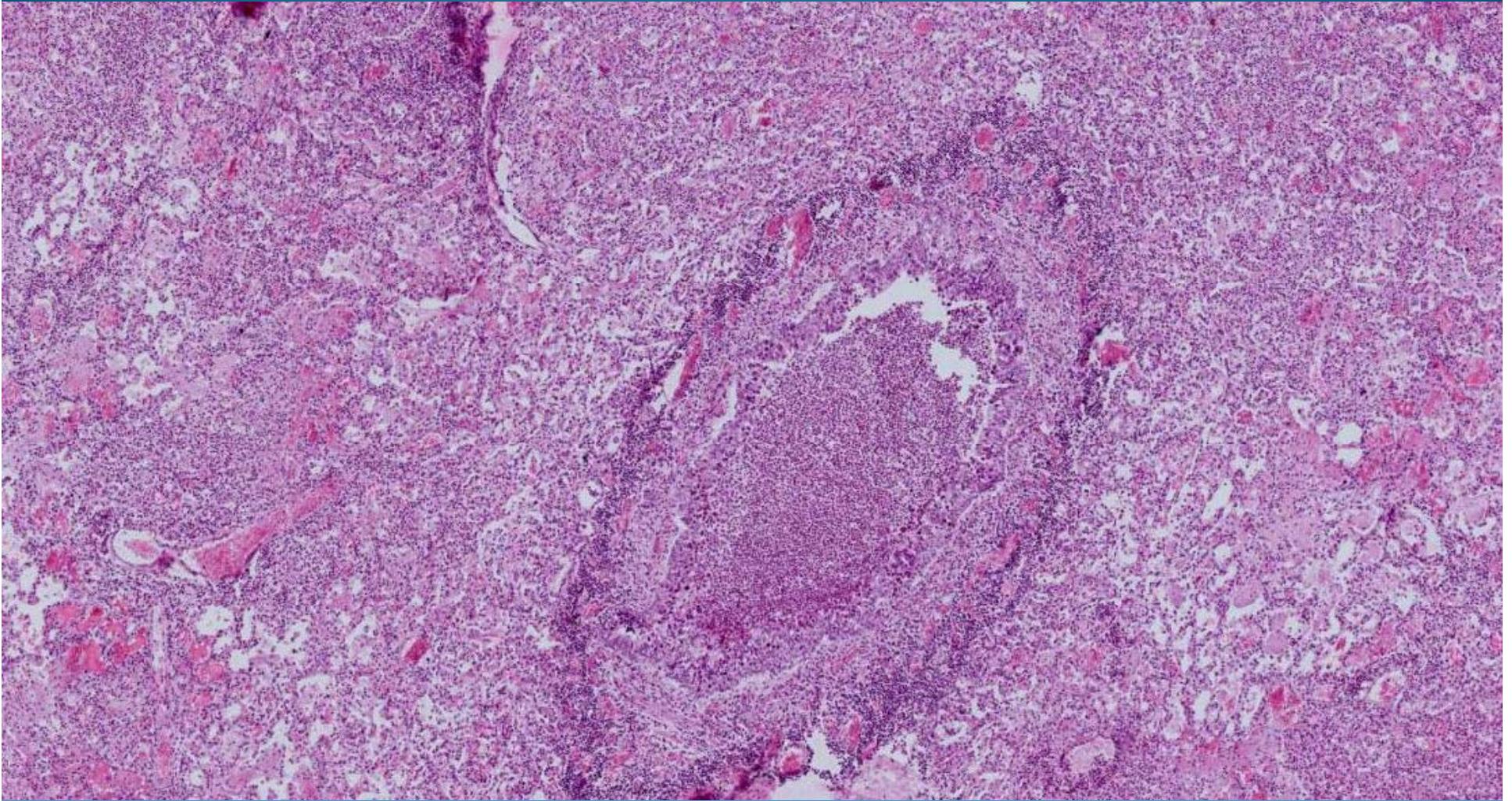

11B



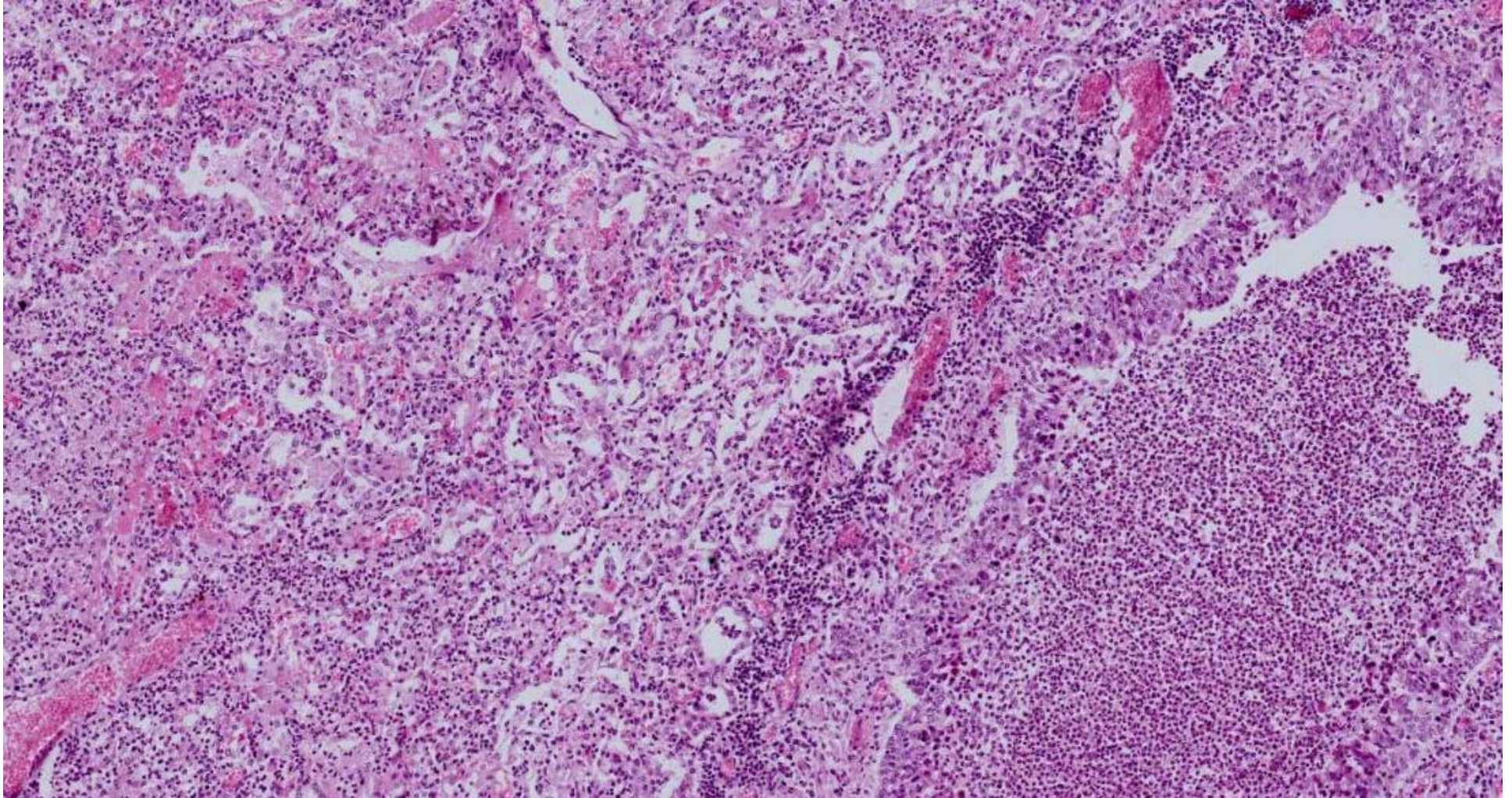

11C



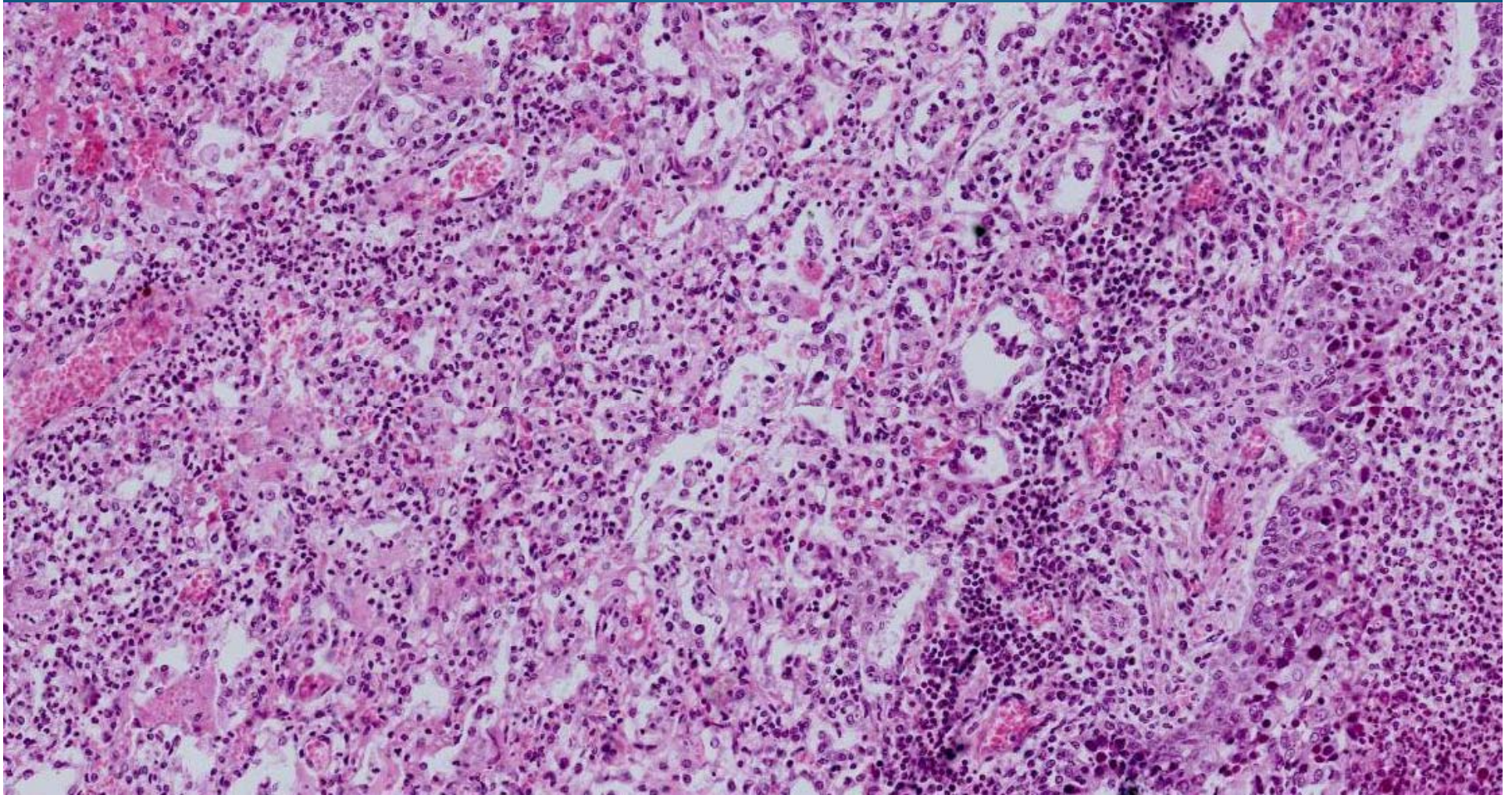

12A



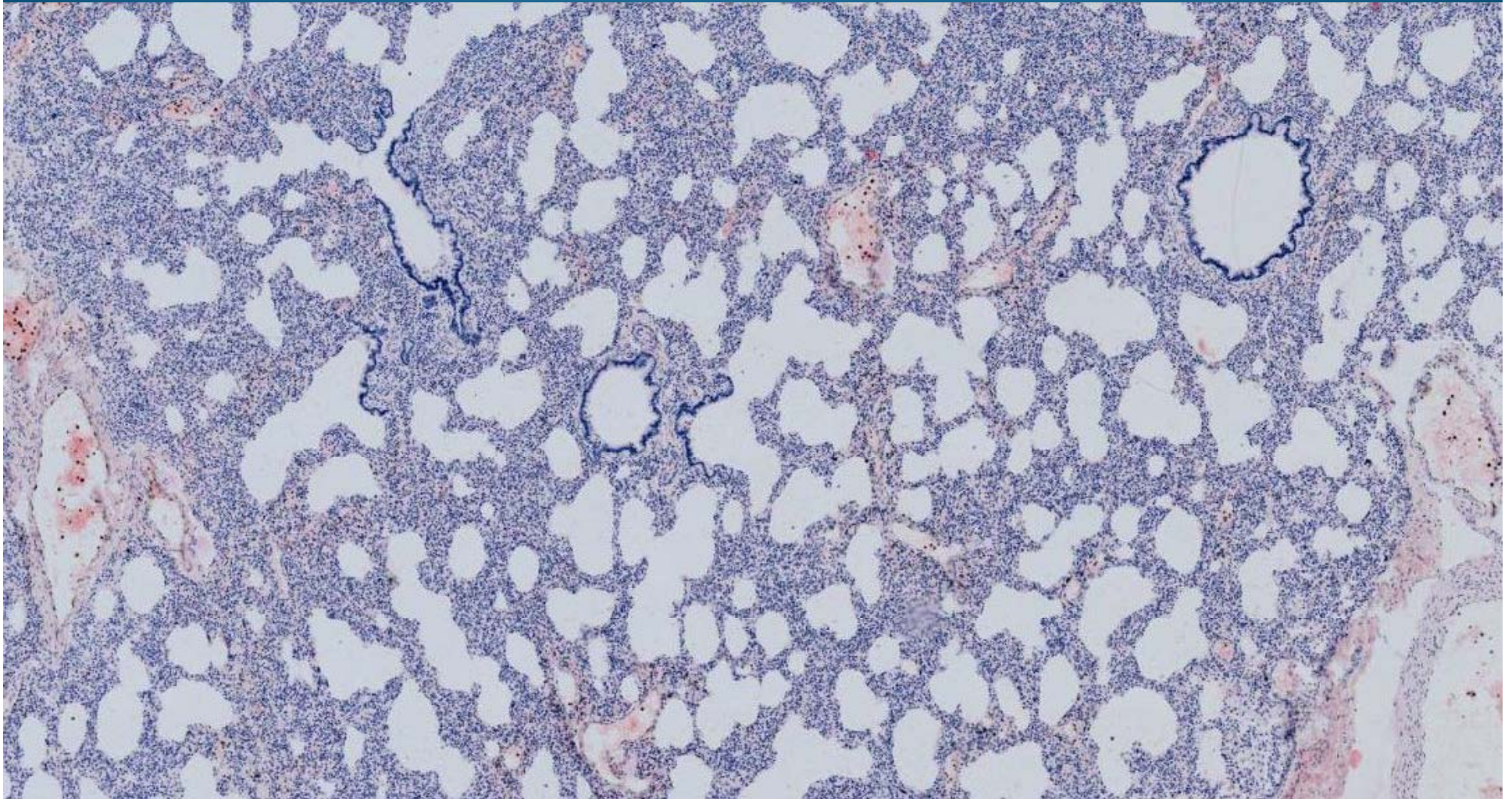

12B



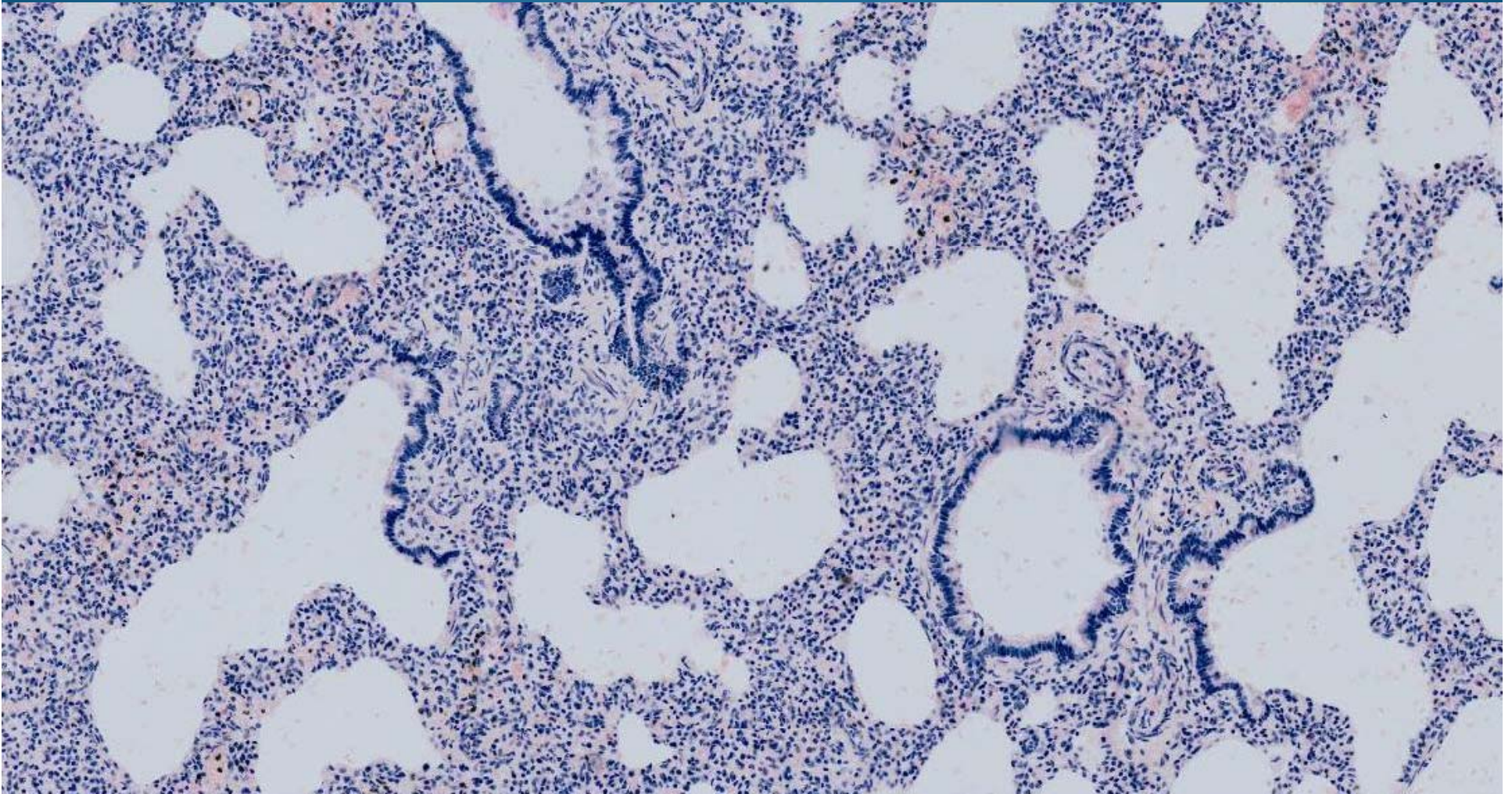

12C



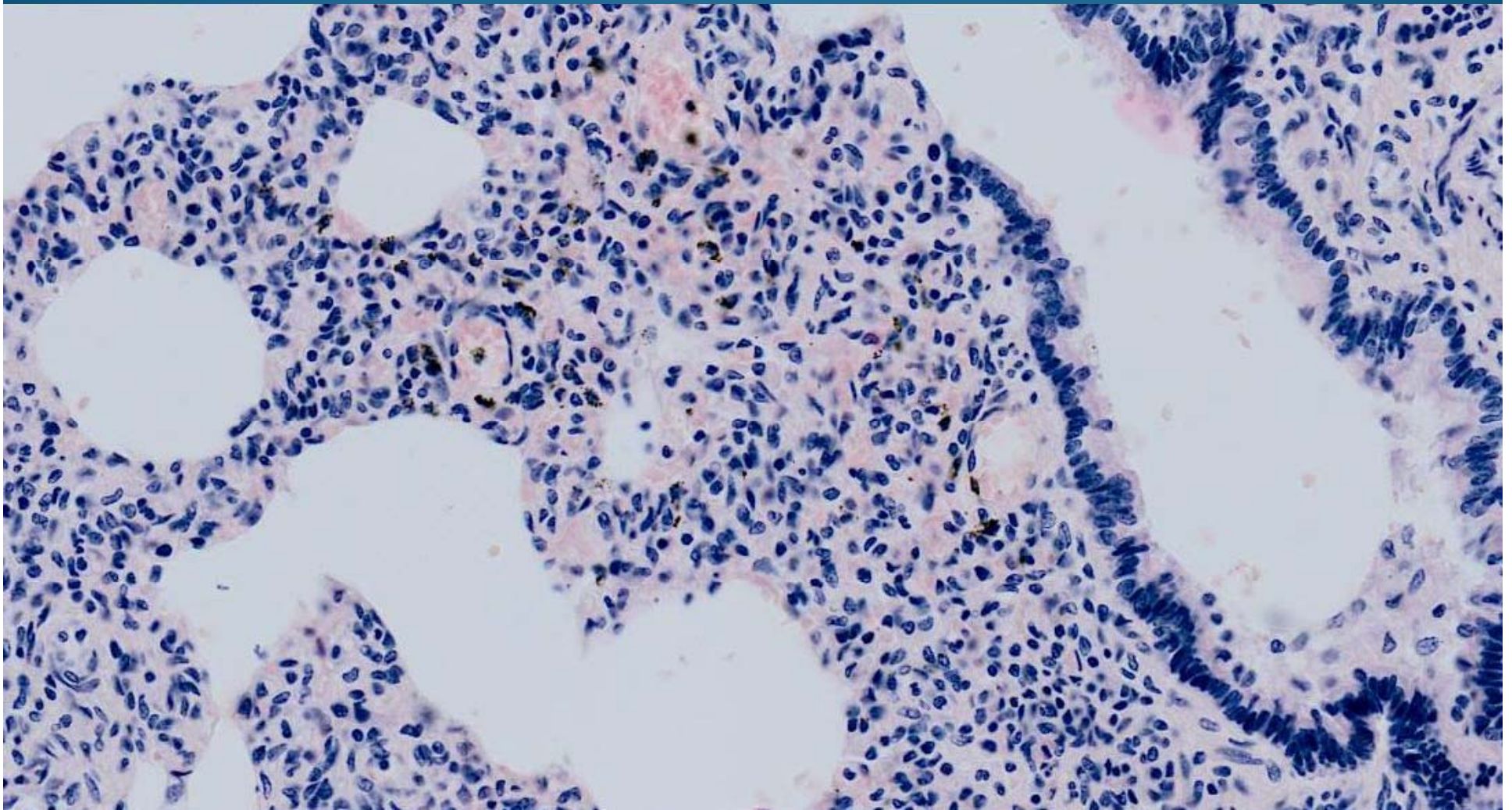

13A



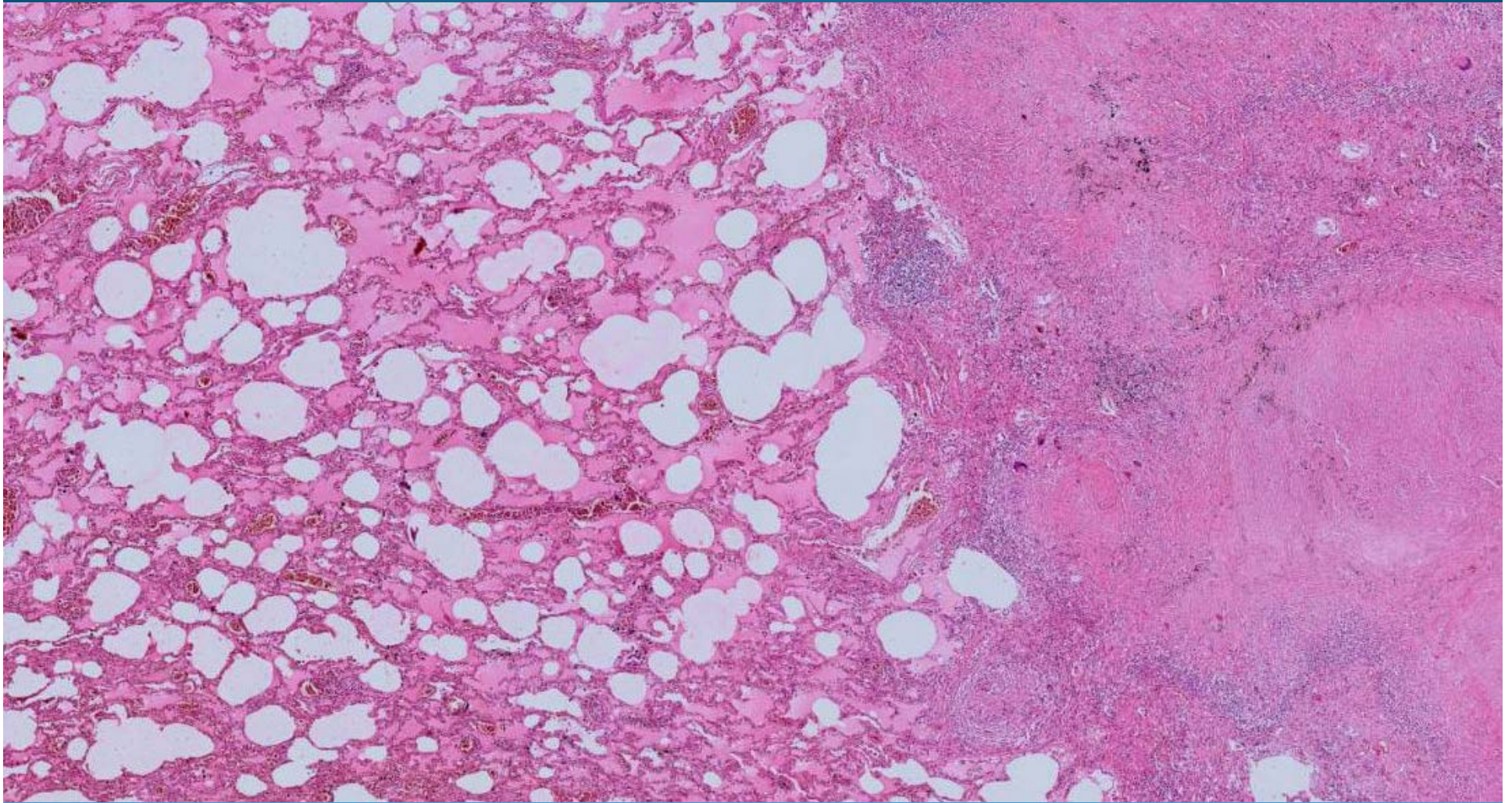

13B



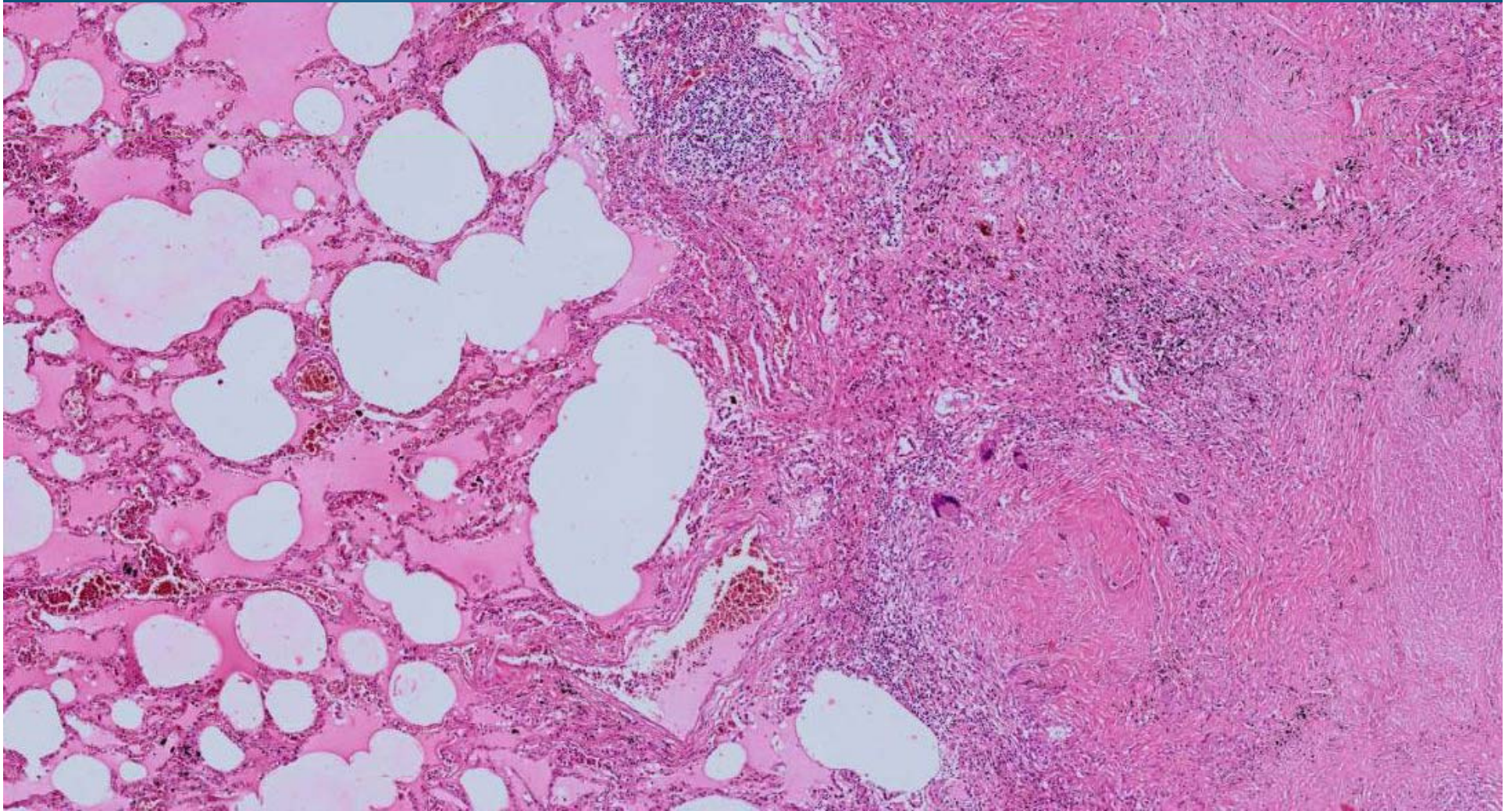

13C



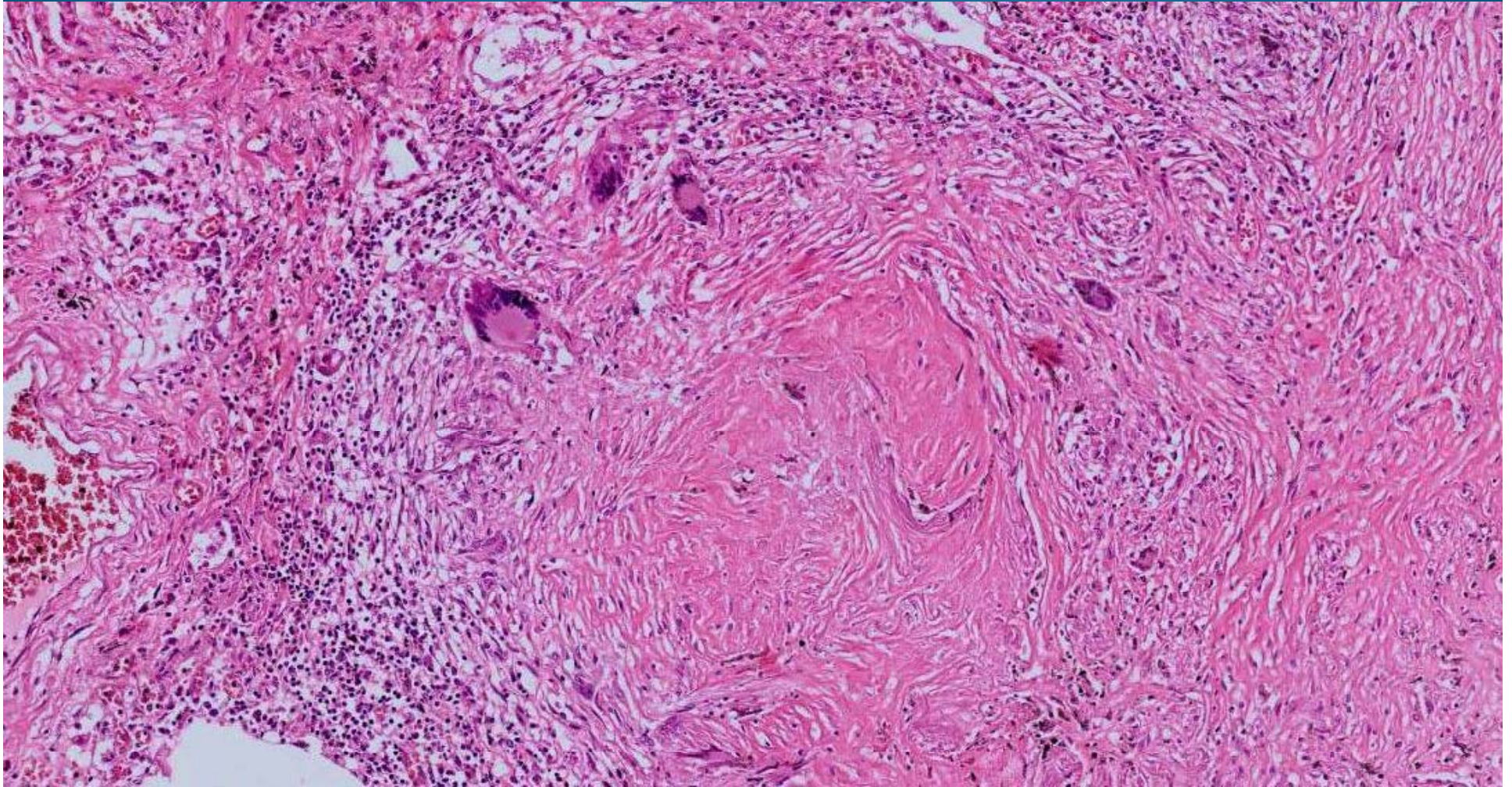

14A



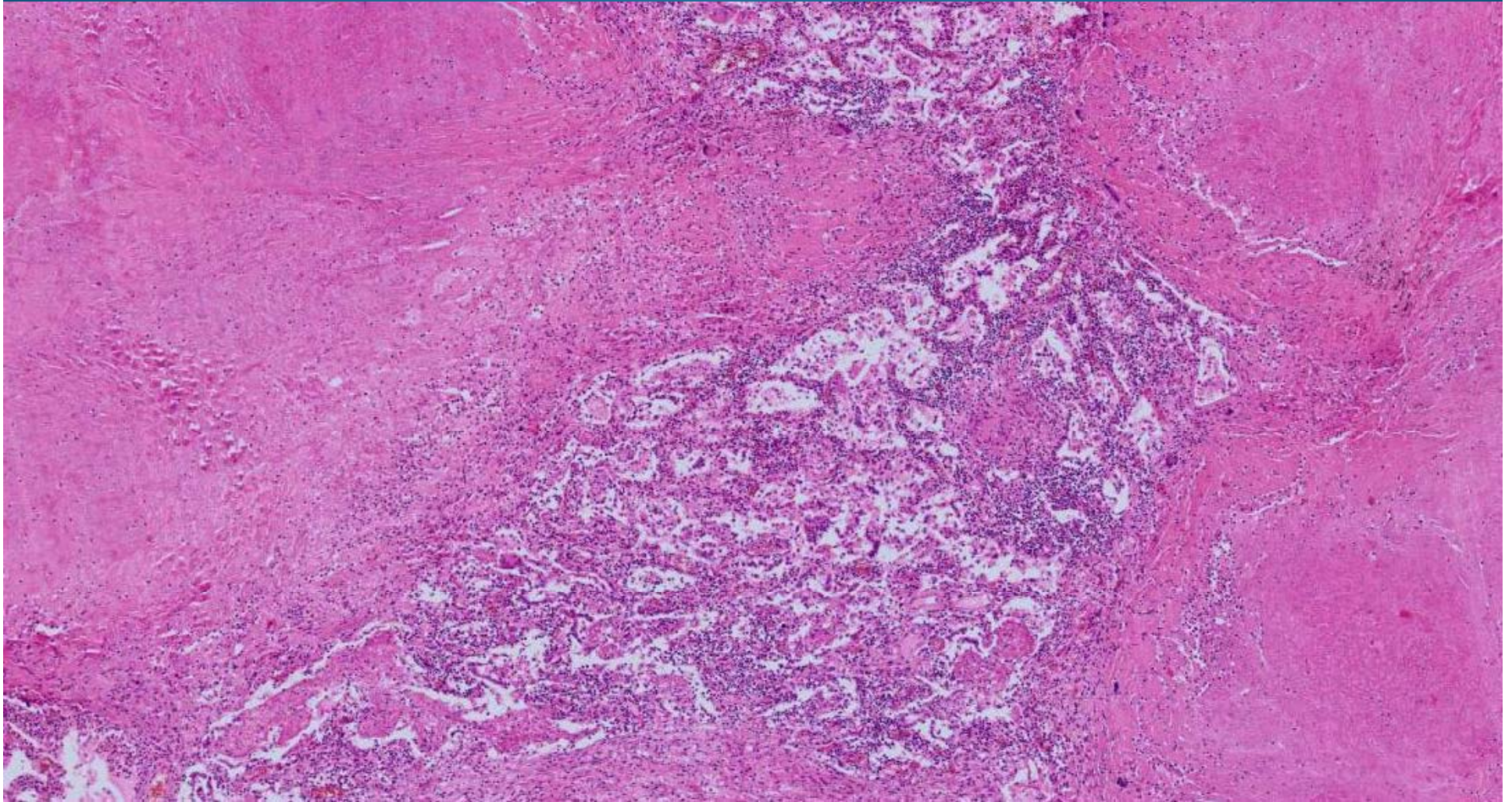

14B



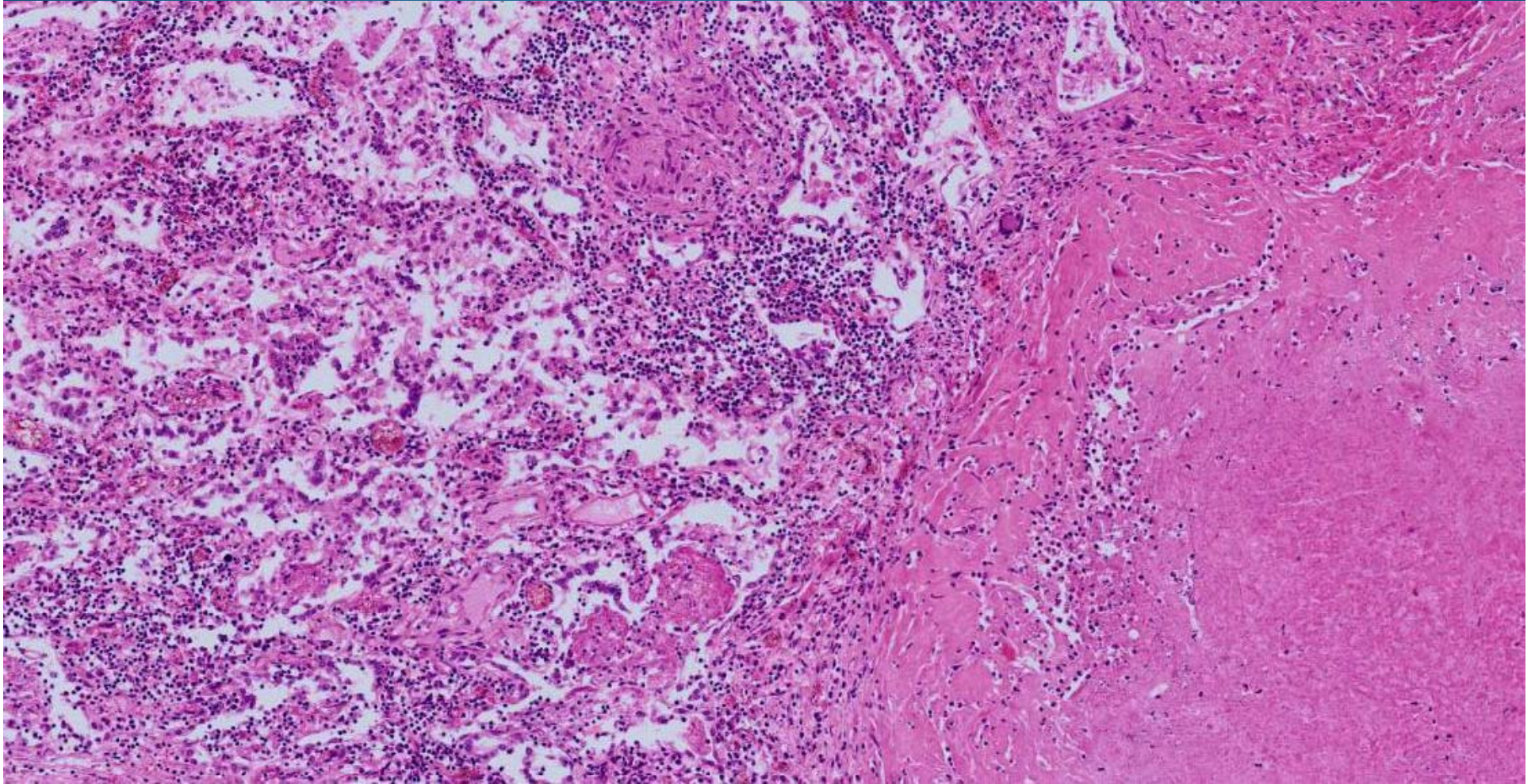

14C



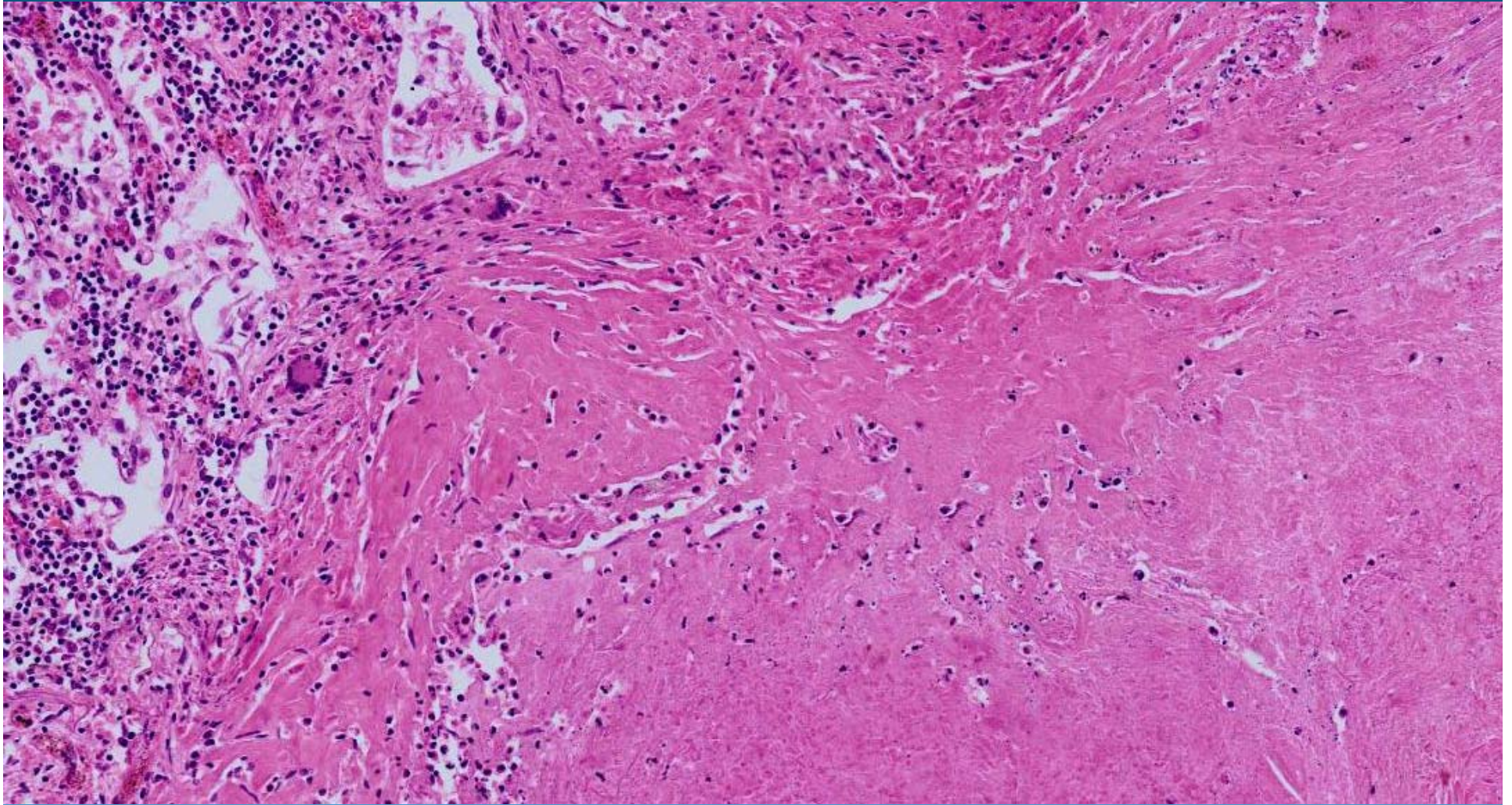

14D



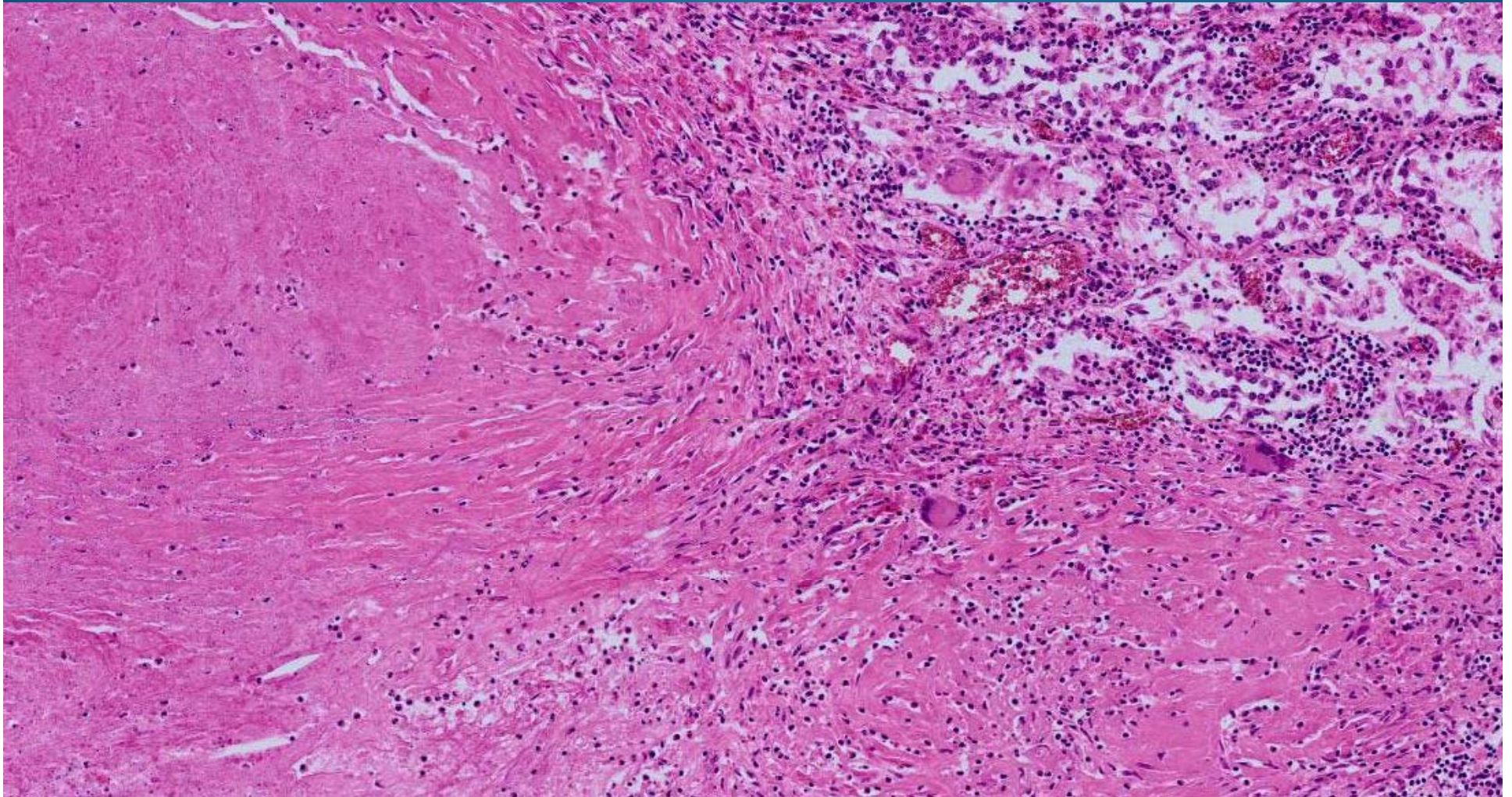

15A

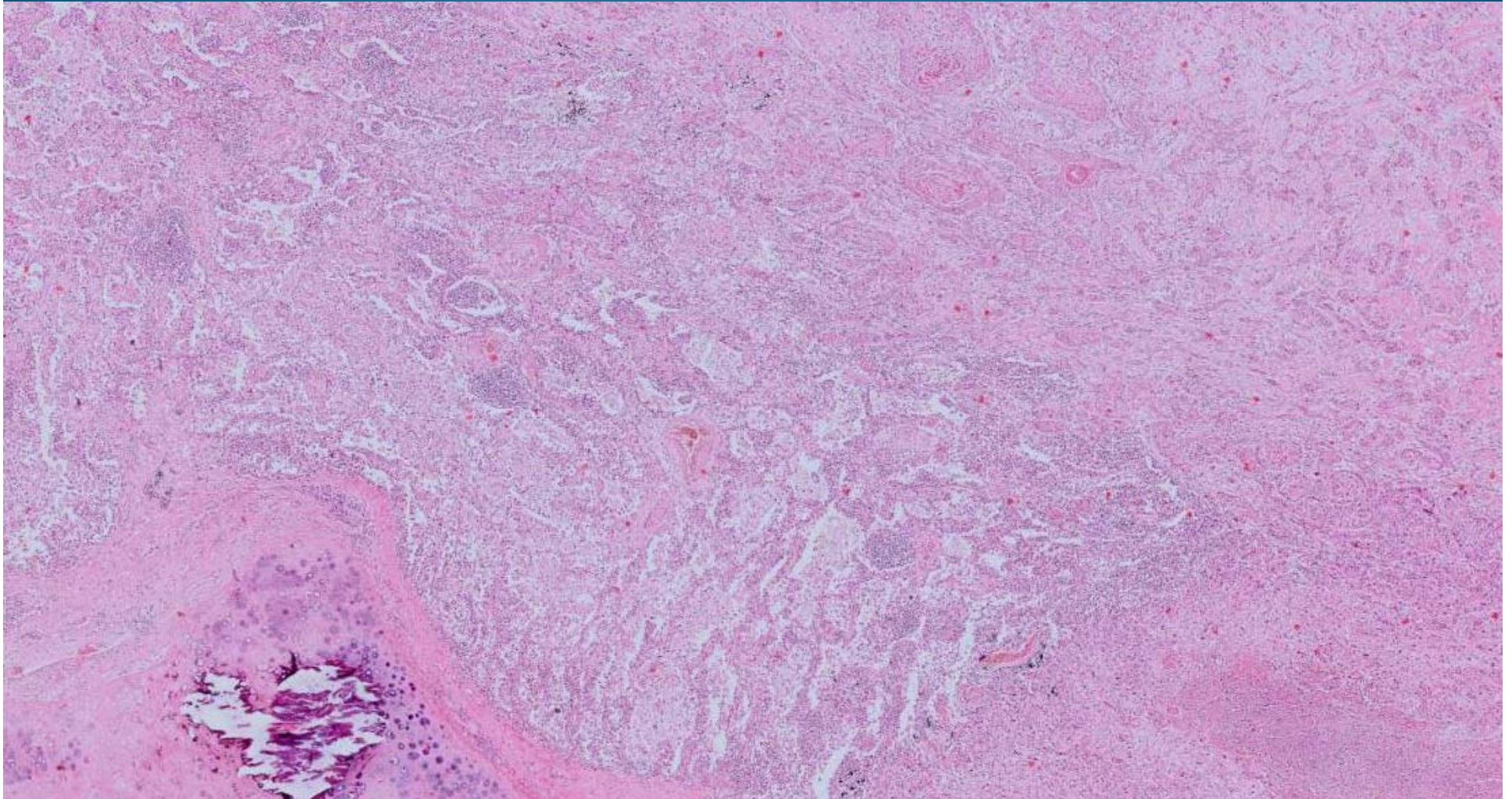

15B

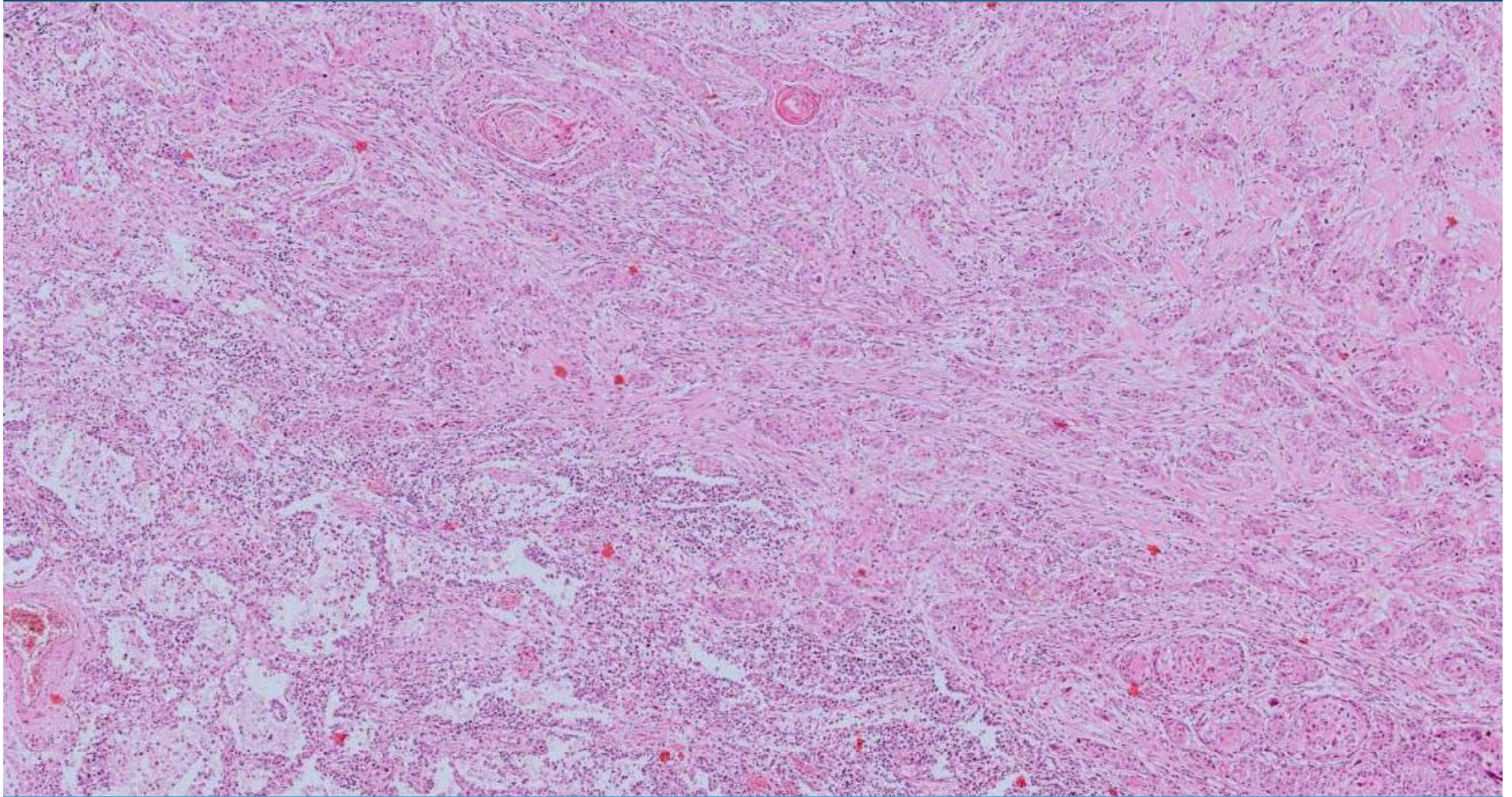

15C

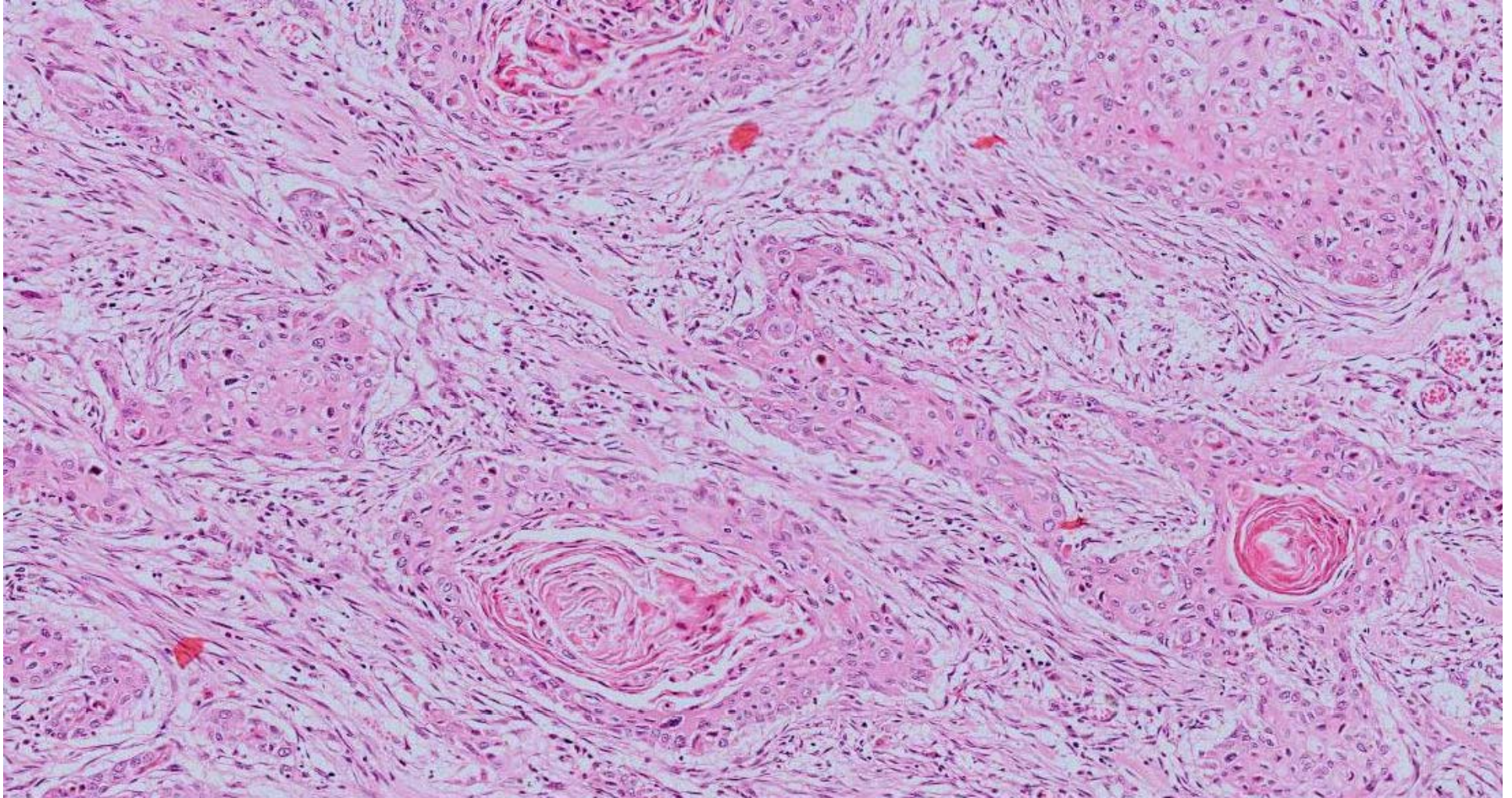

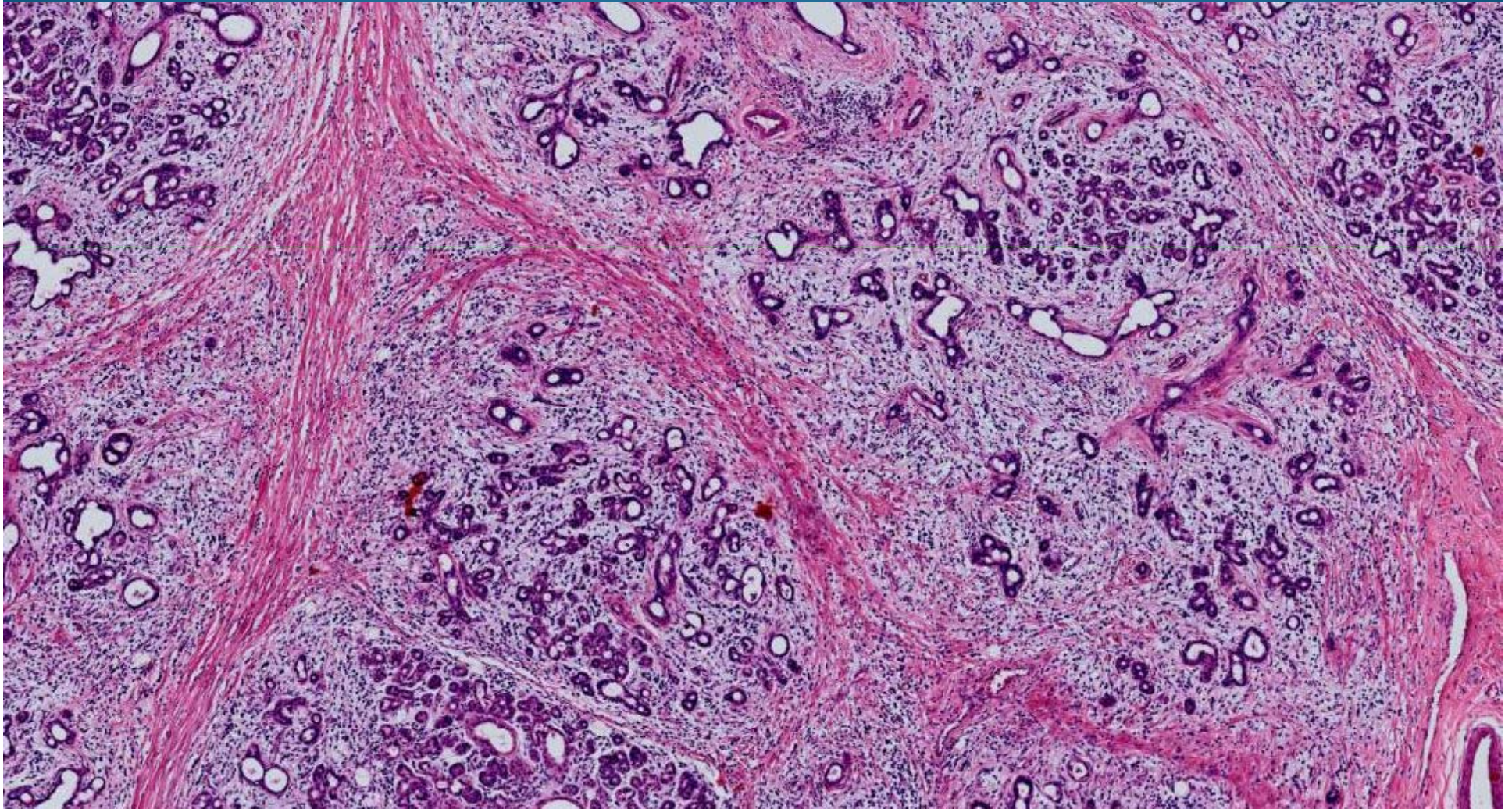

16B



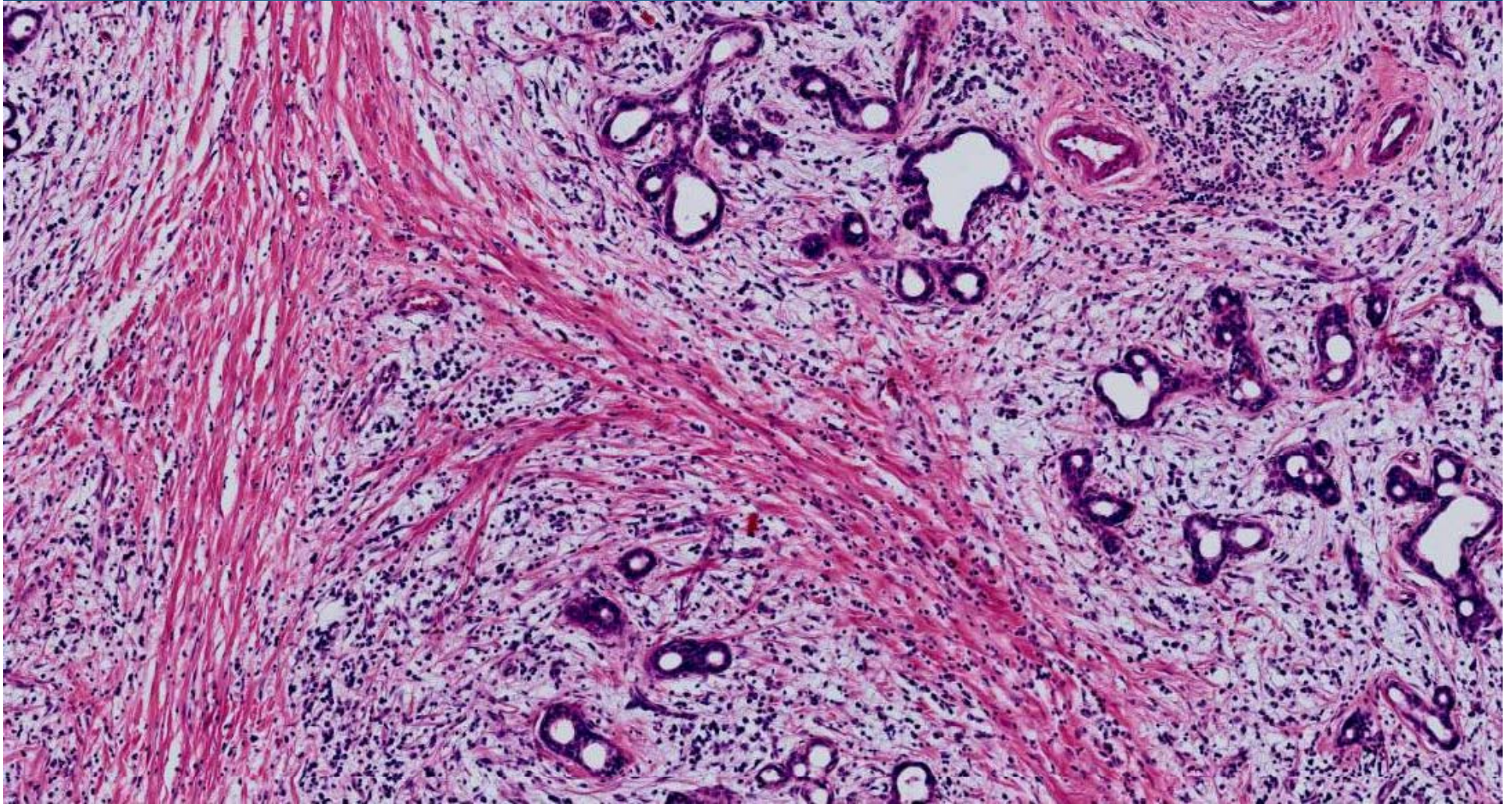

17A



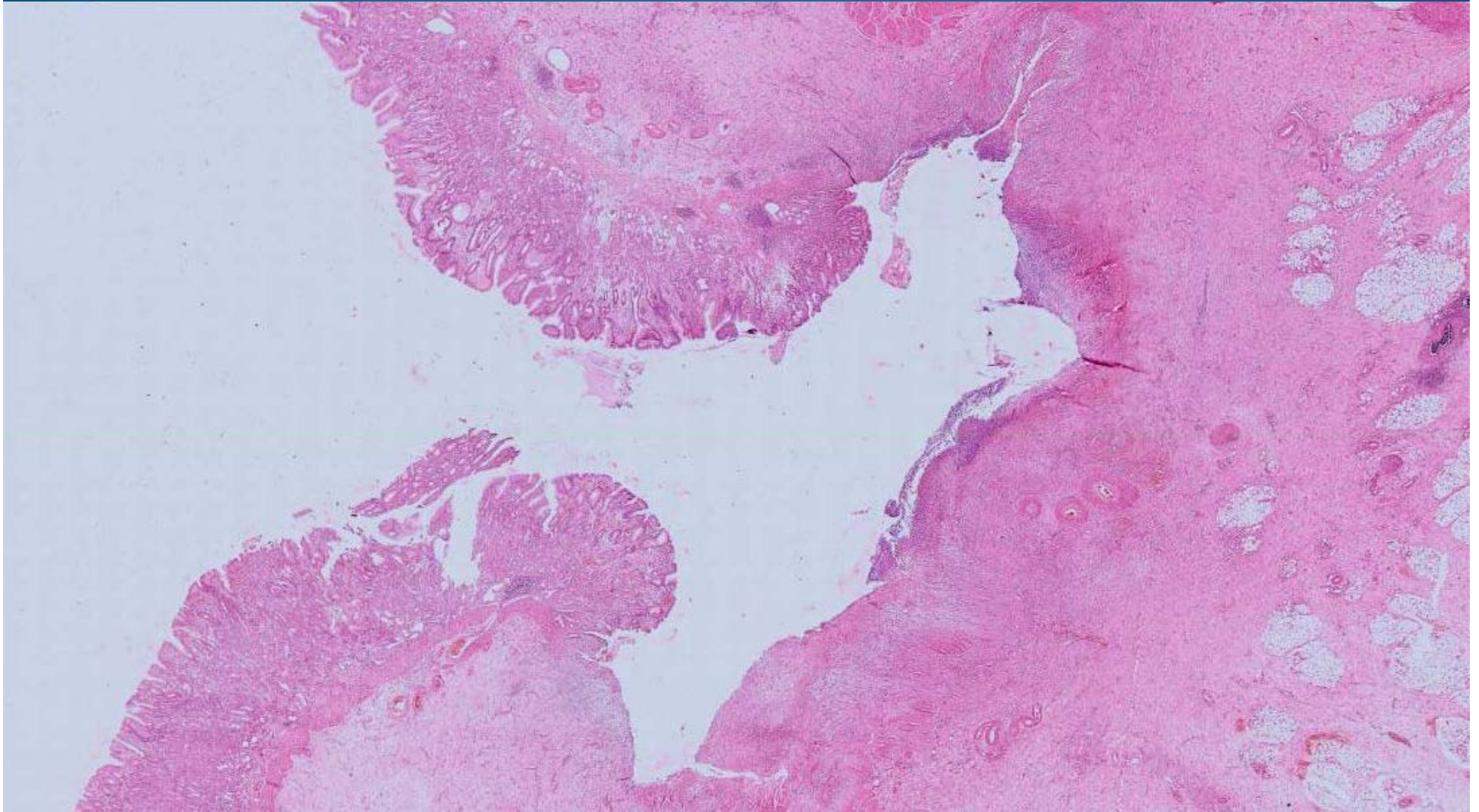

17B



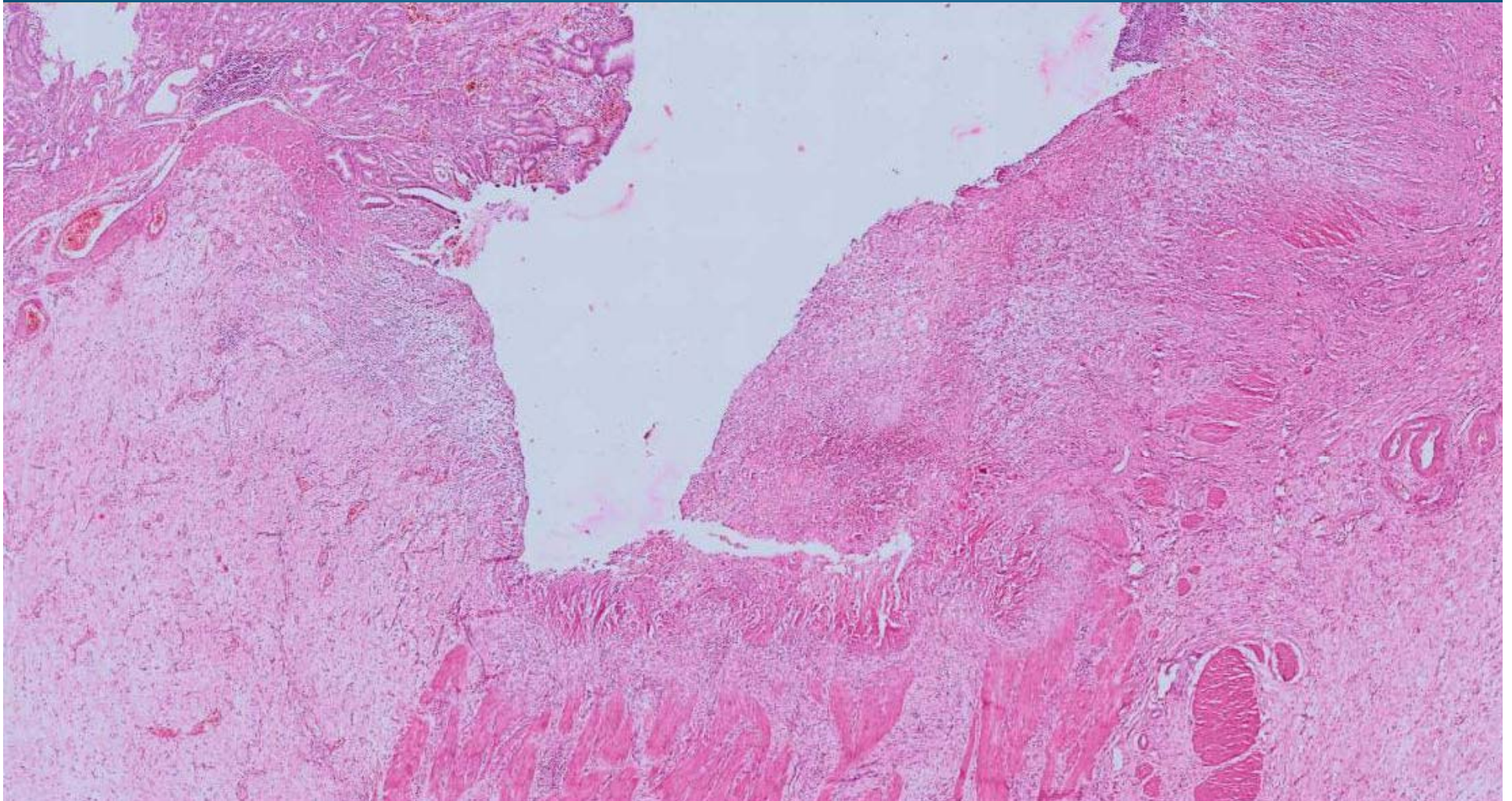

17C



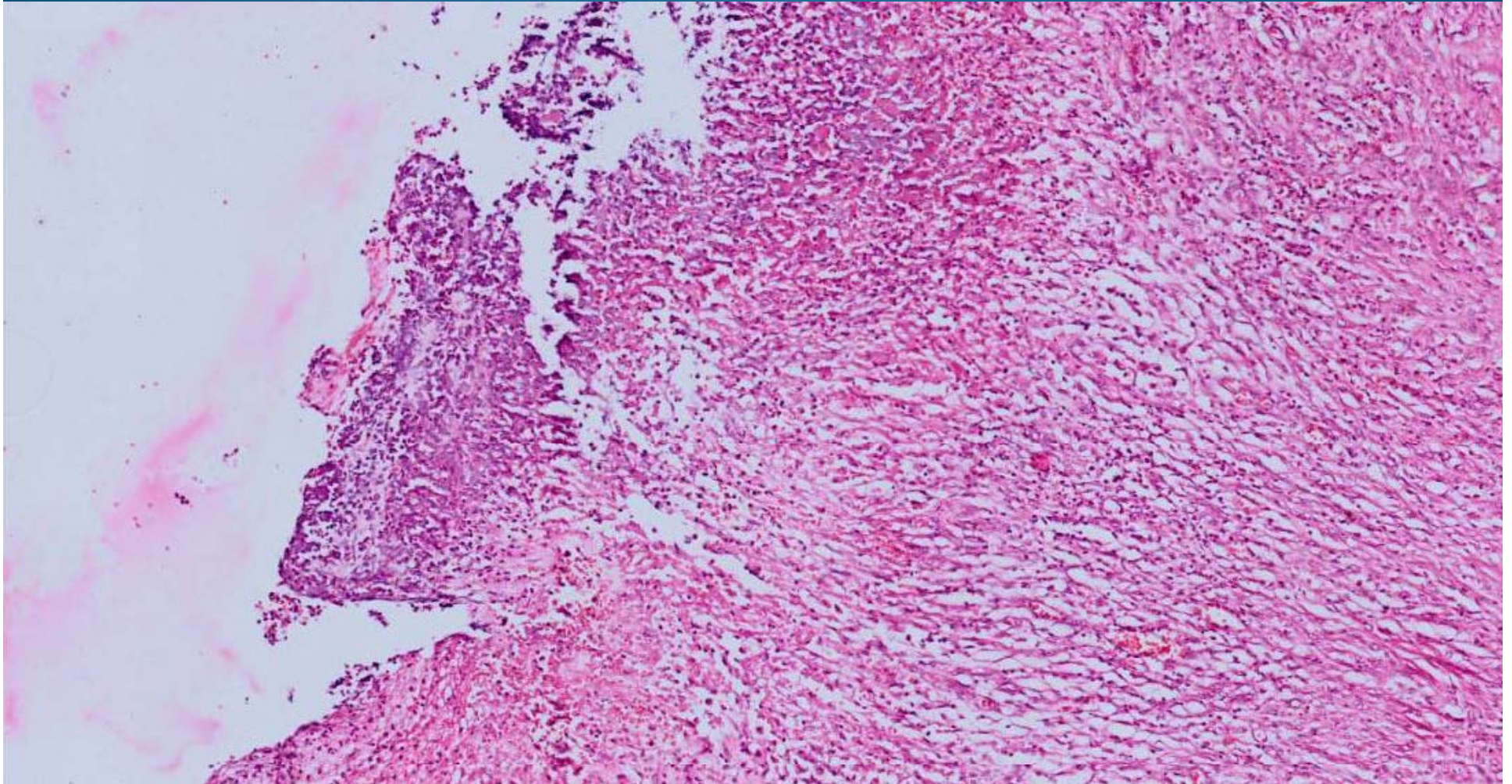

17D



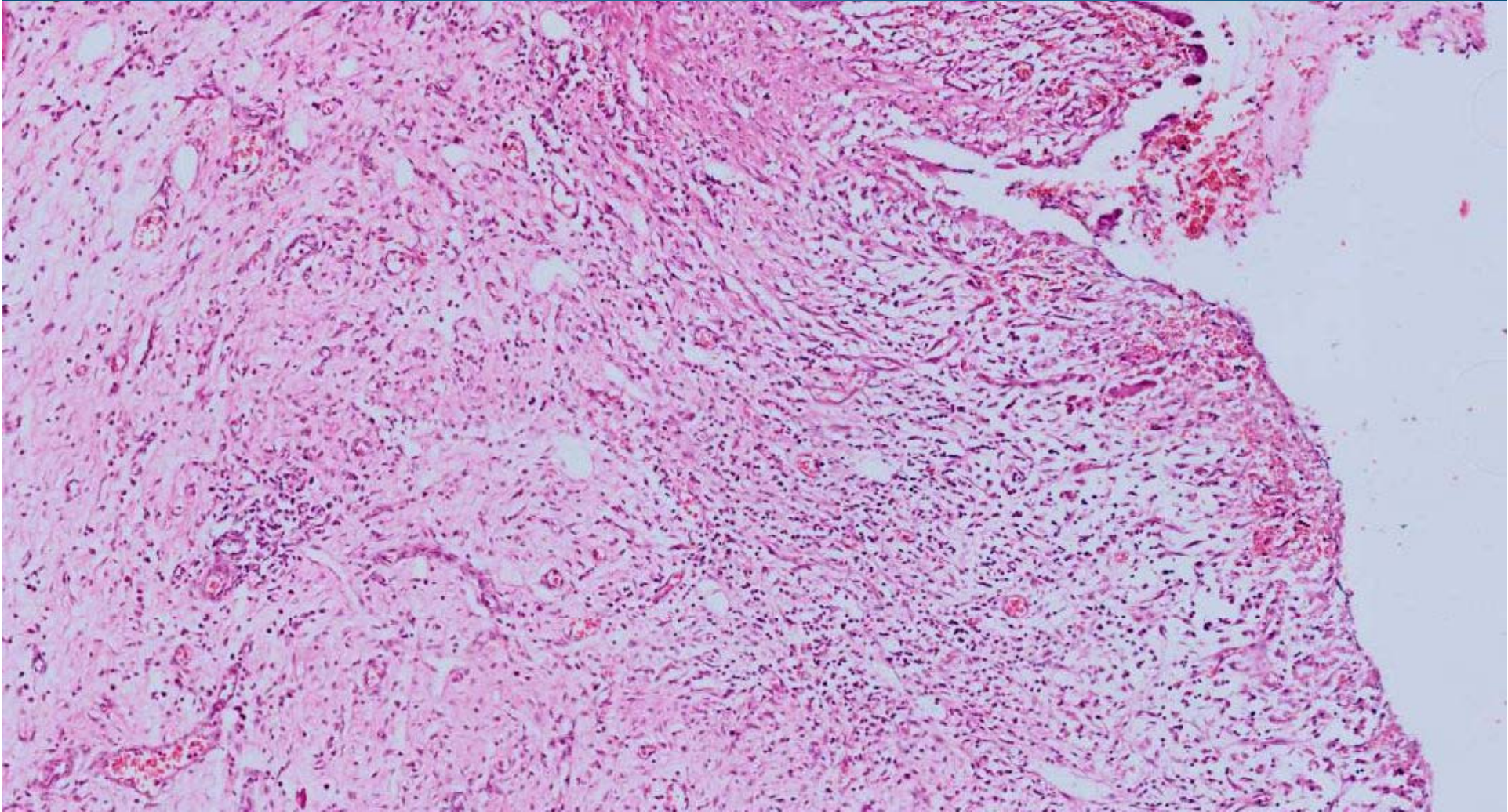

17E



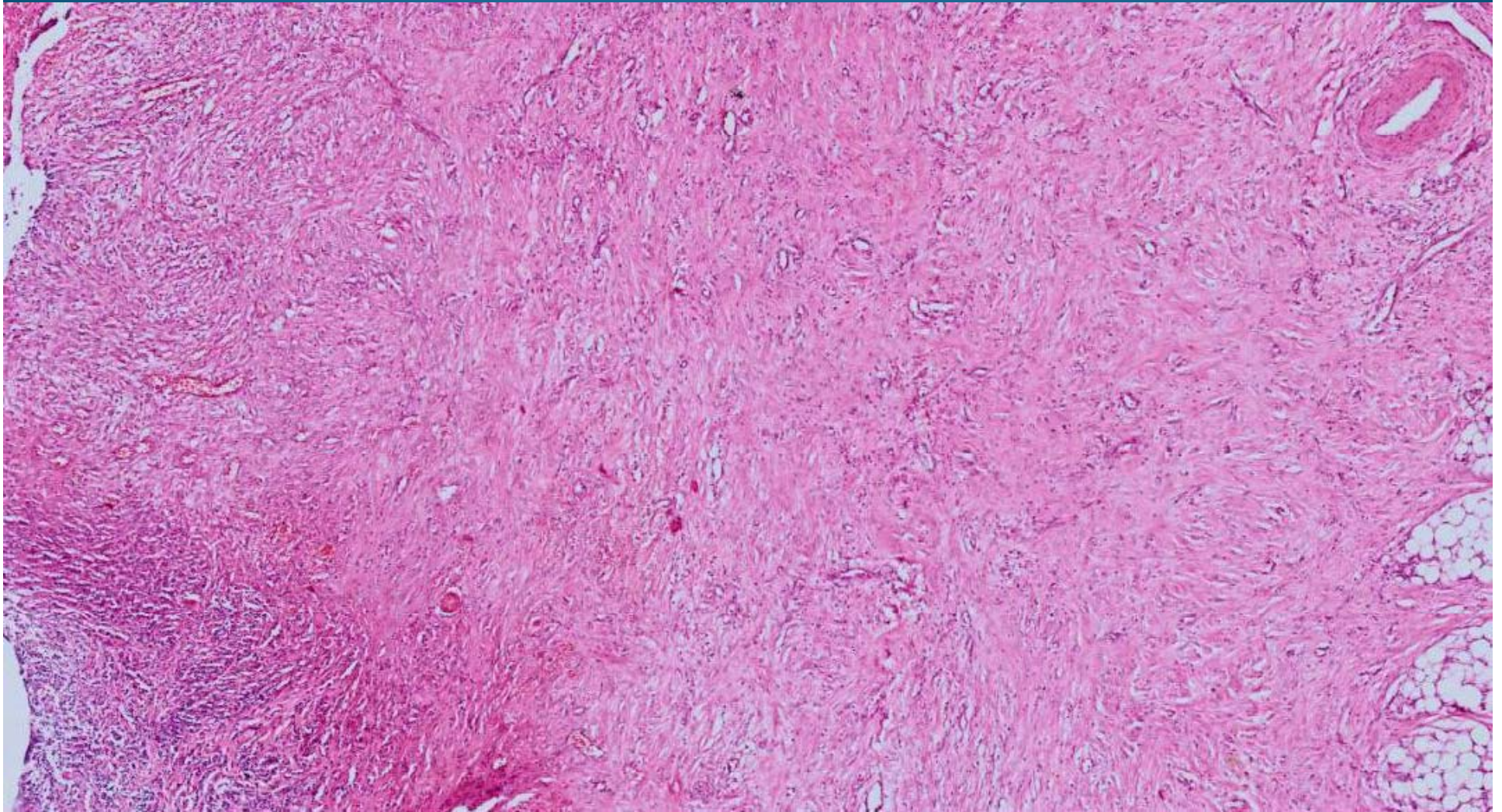

18A



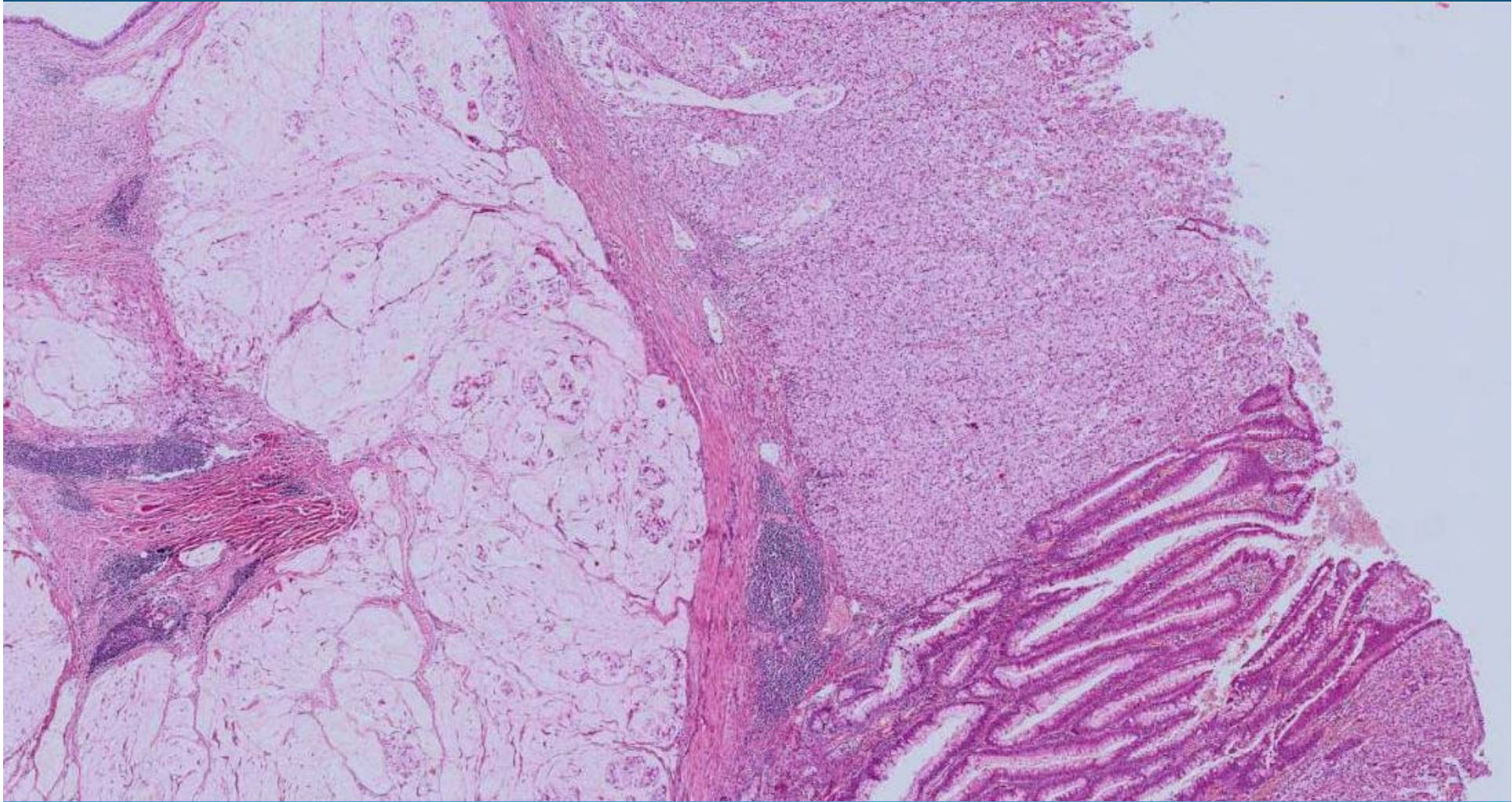

18B



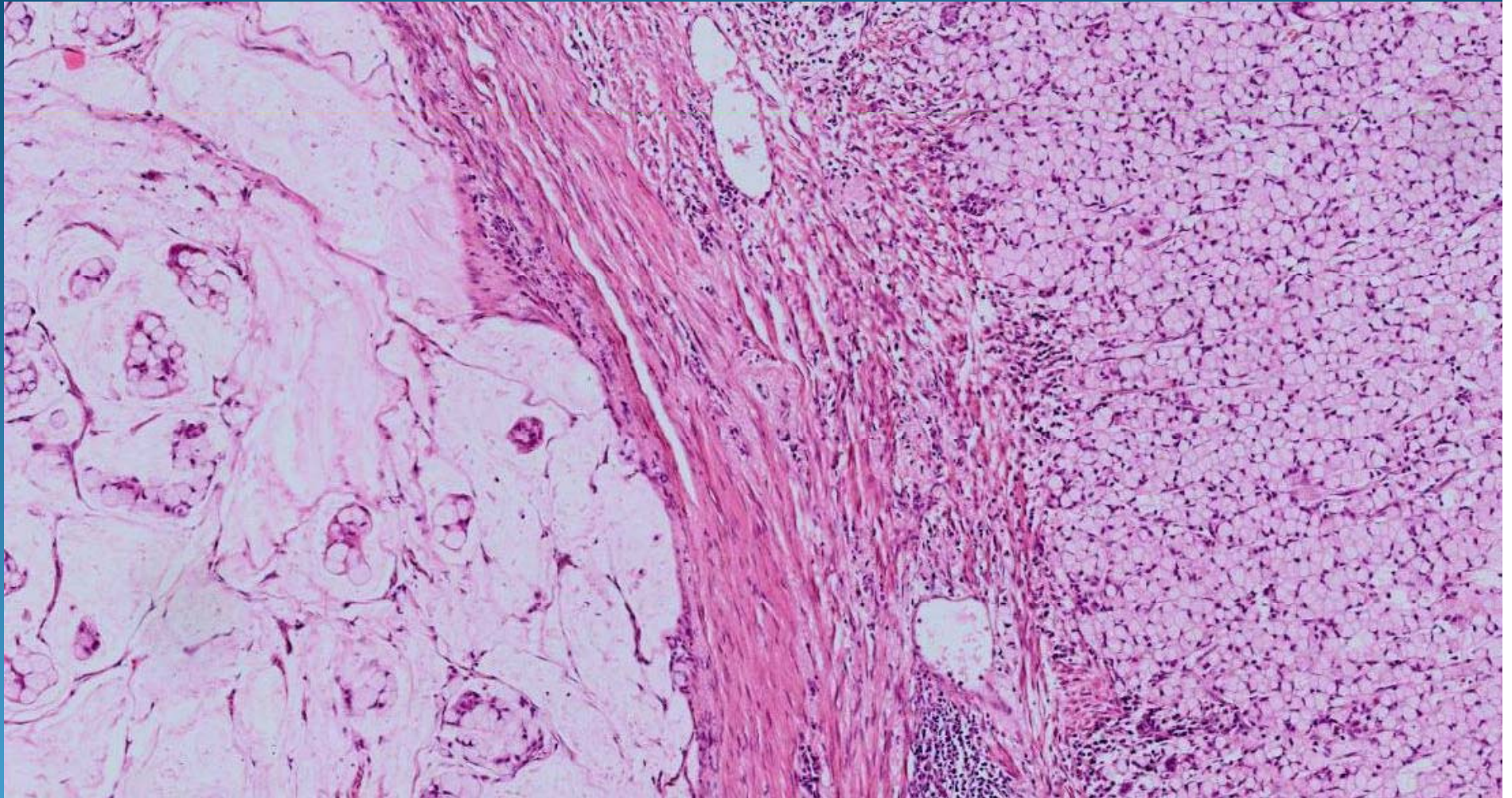

18C



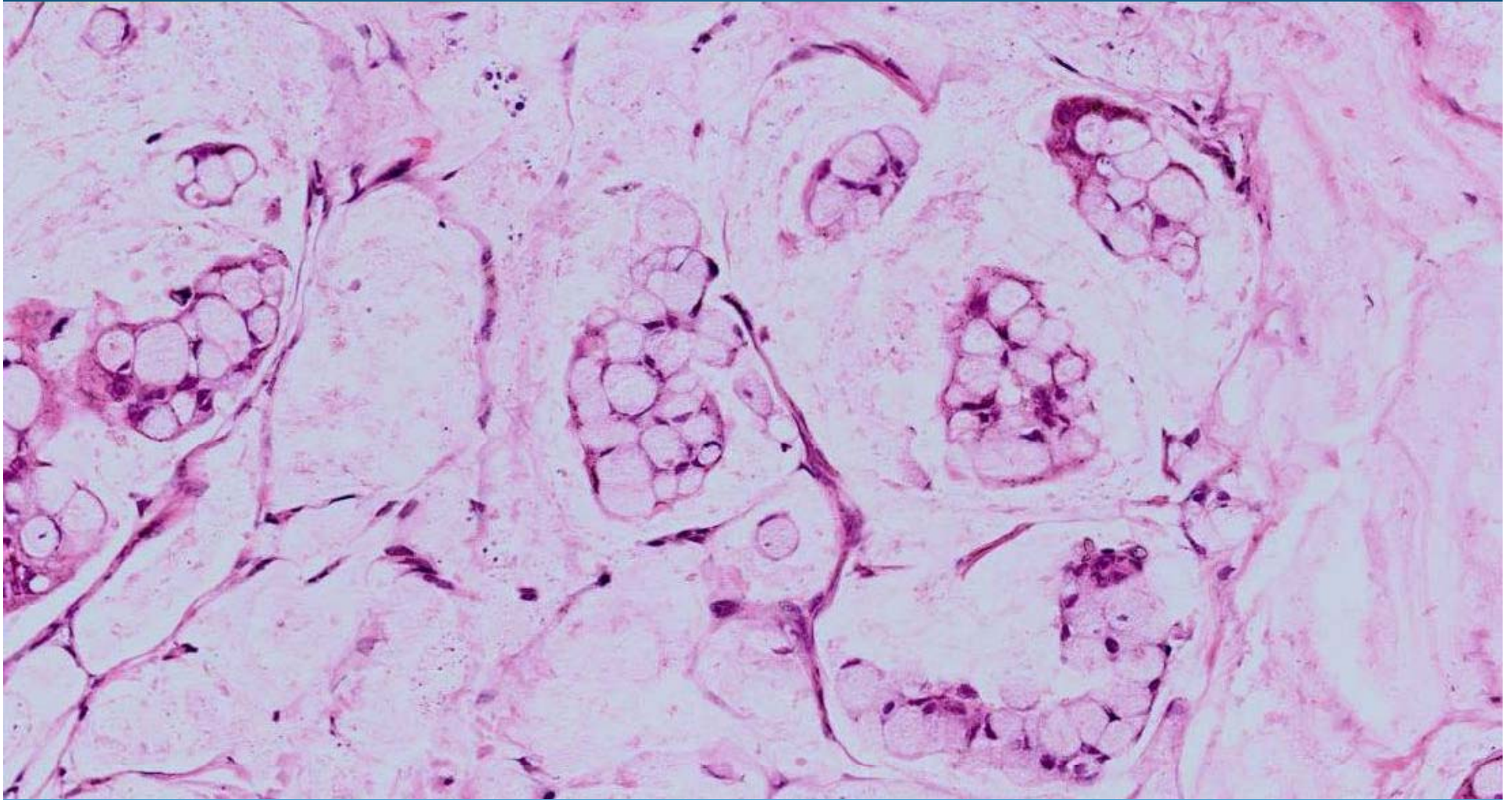

18D



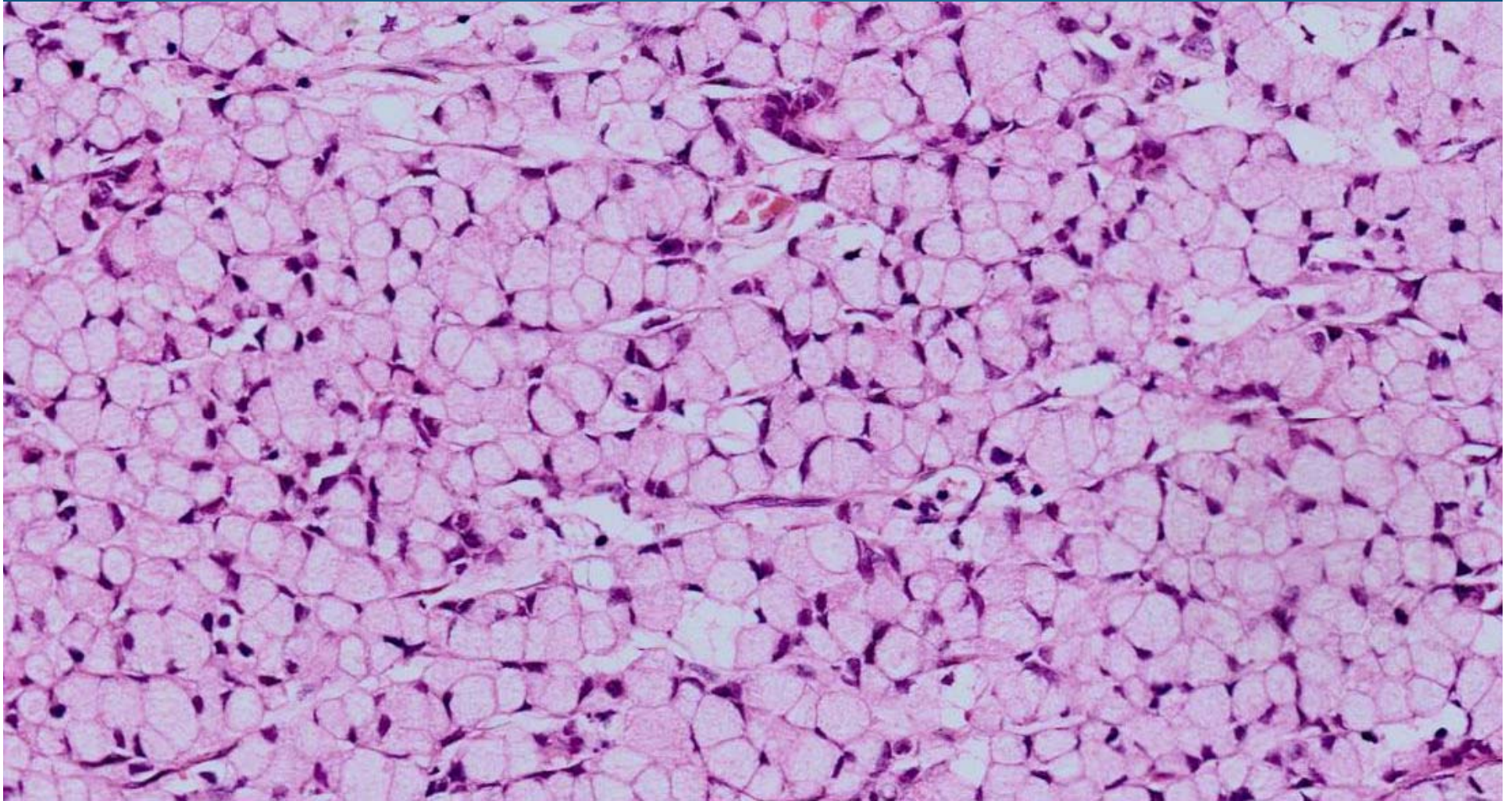

19A



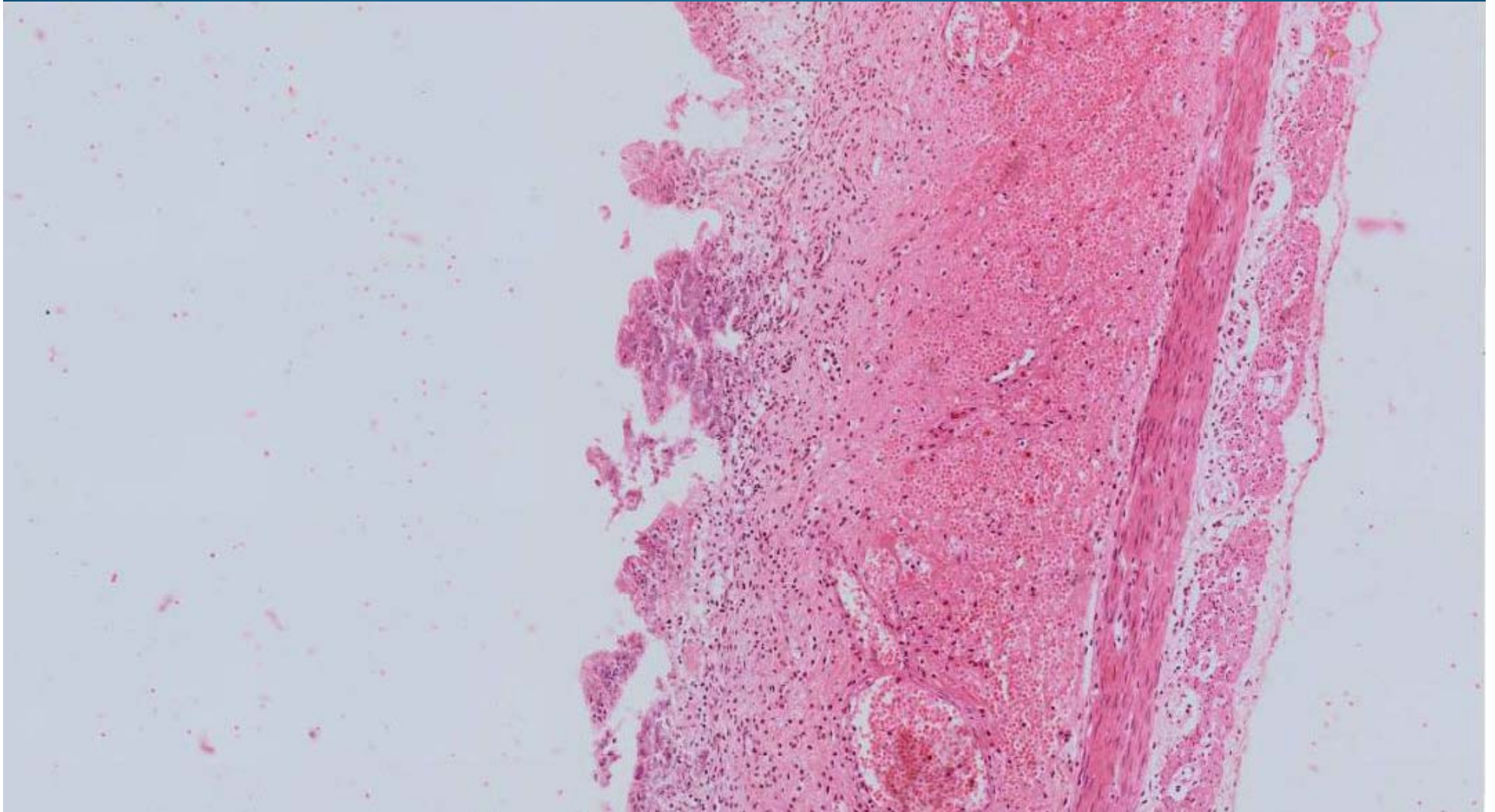

19B



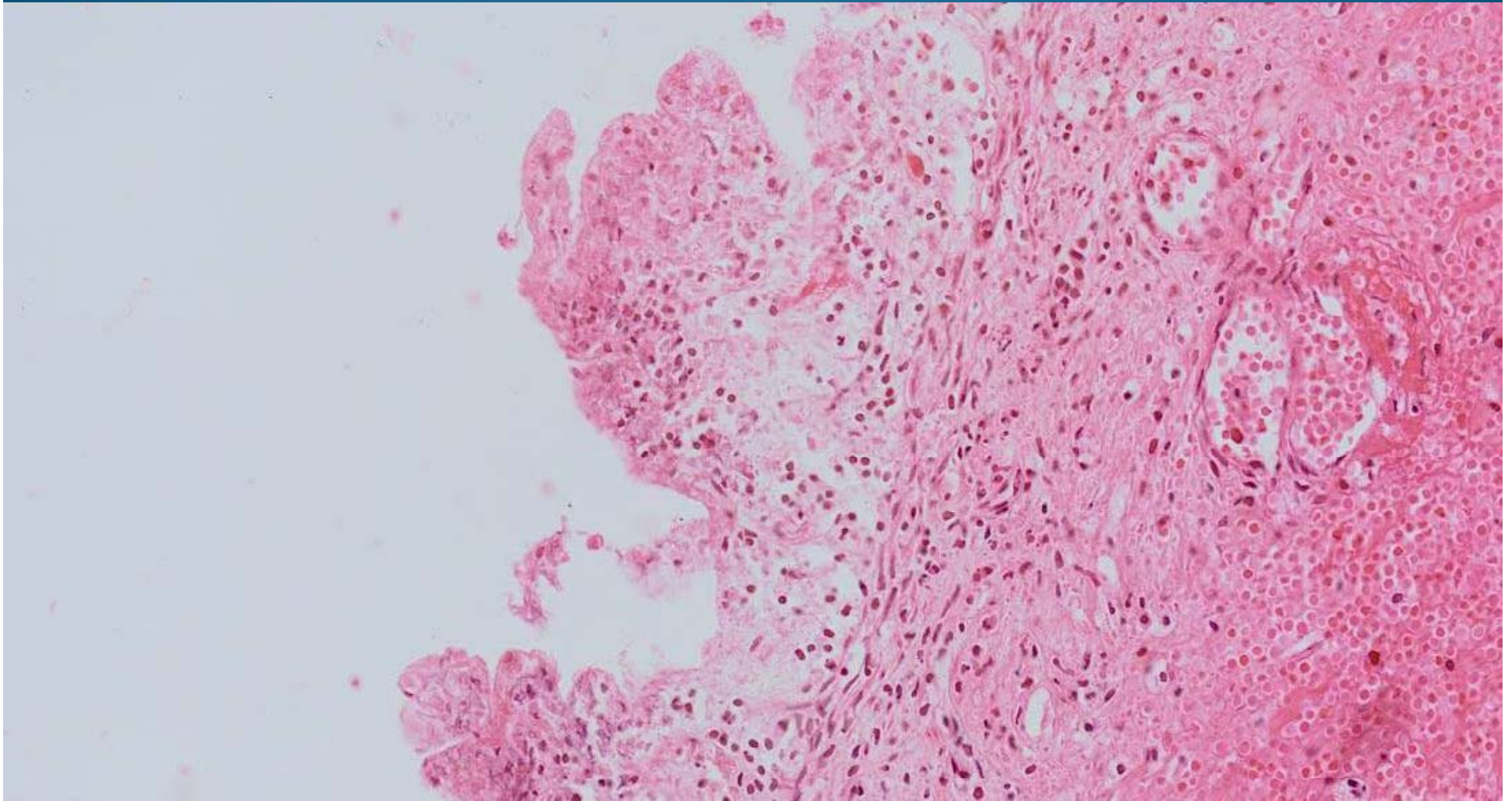

20A



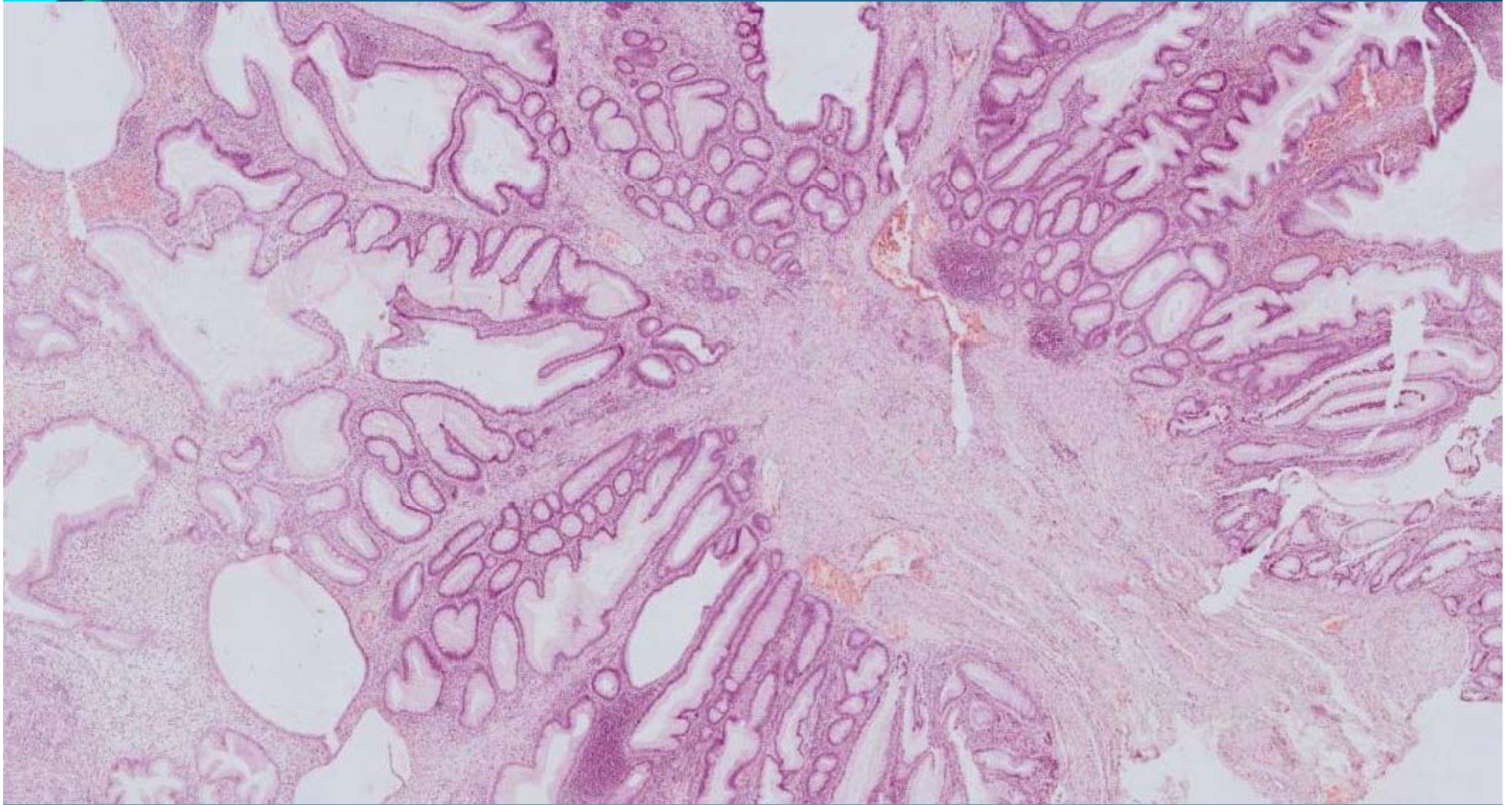

20B



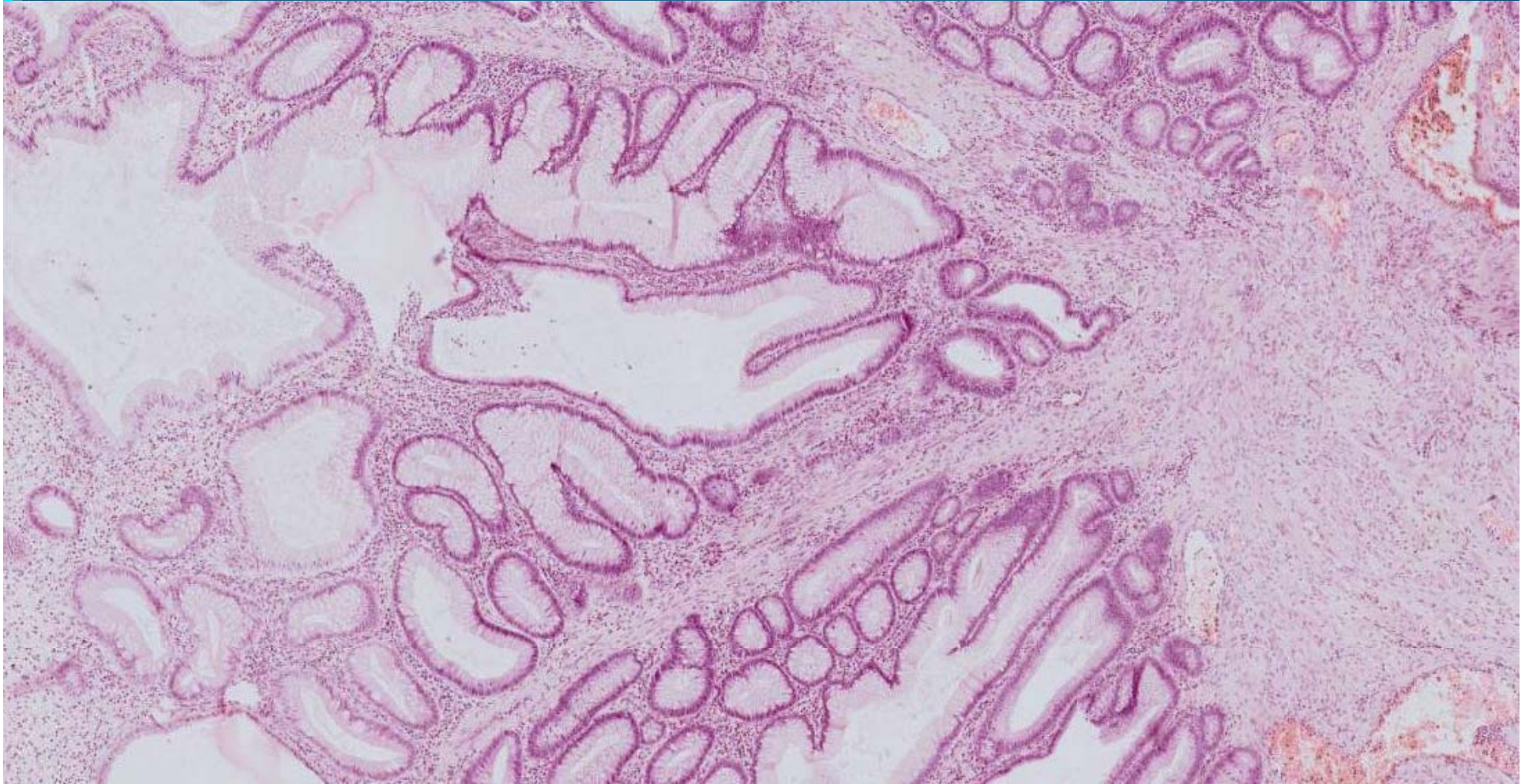

21A



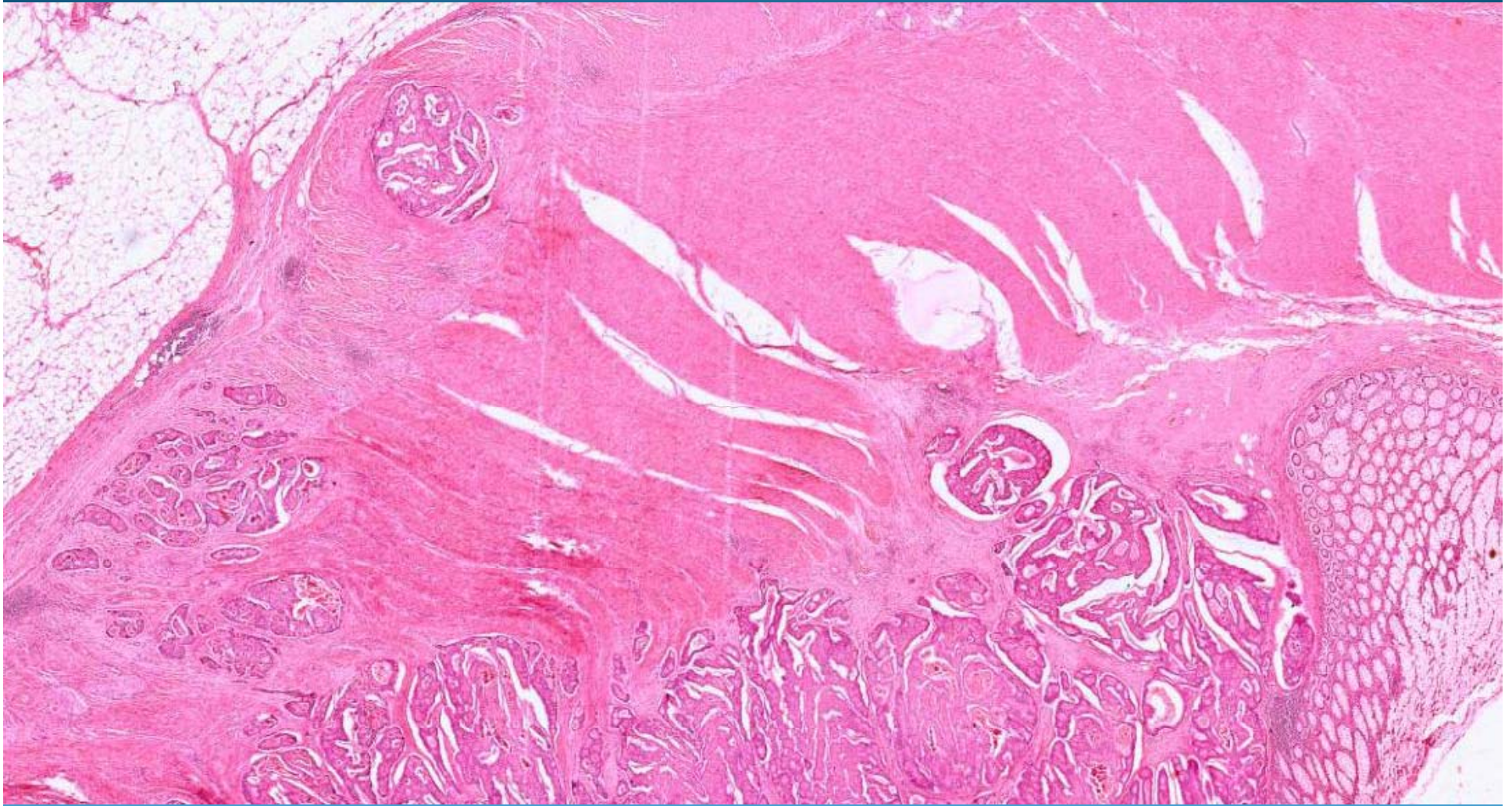

21B



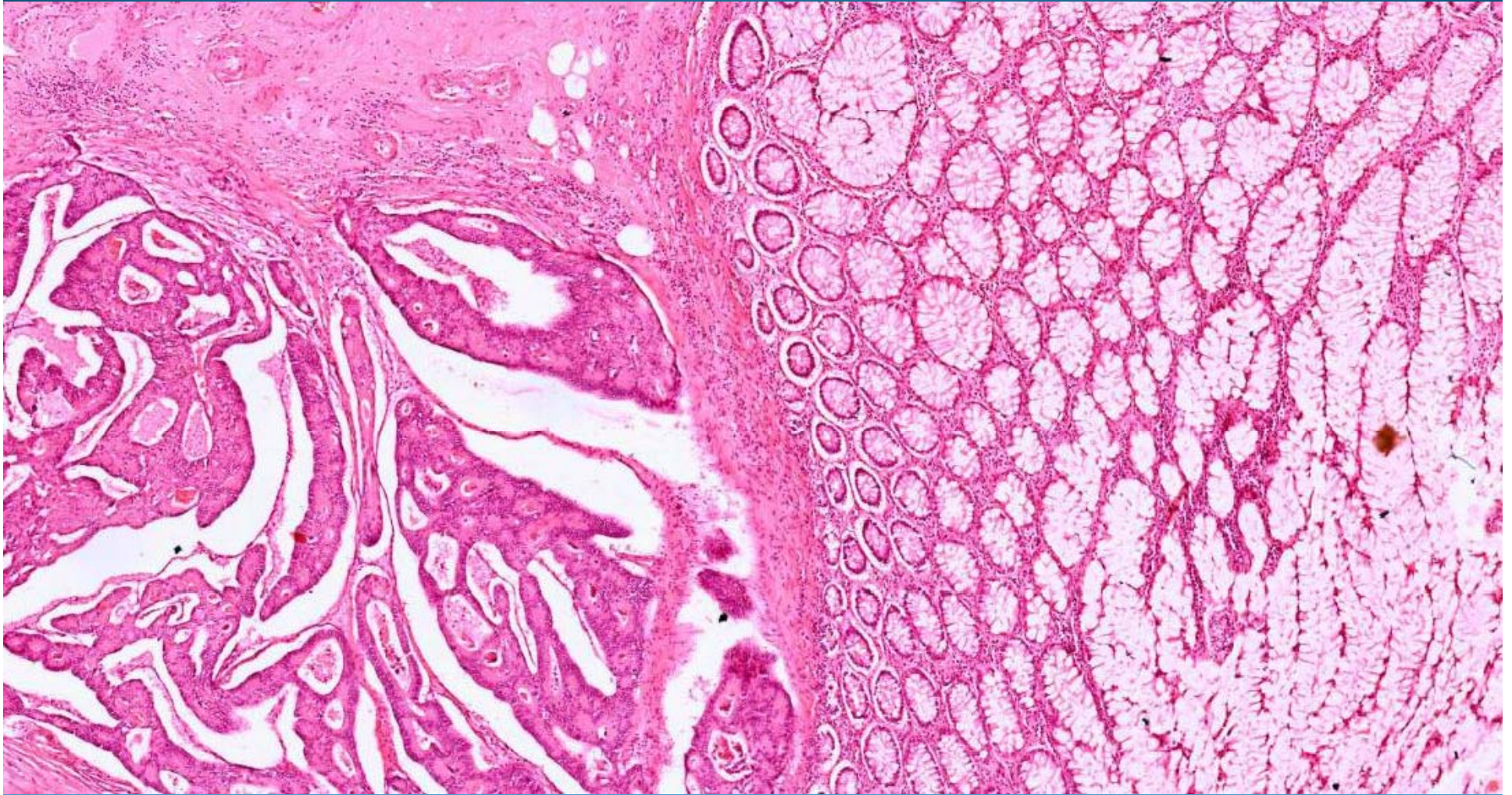

21C



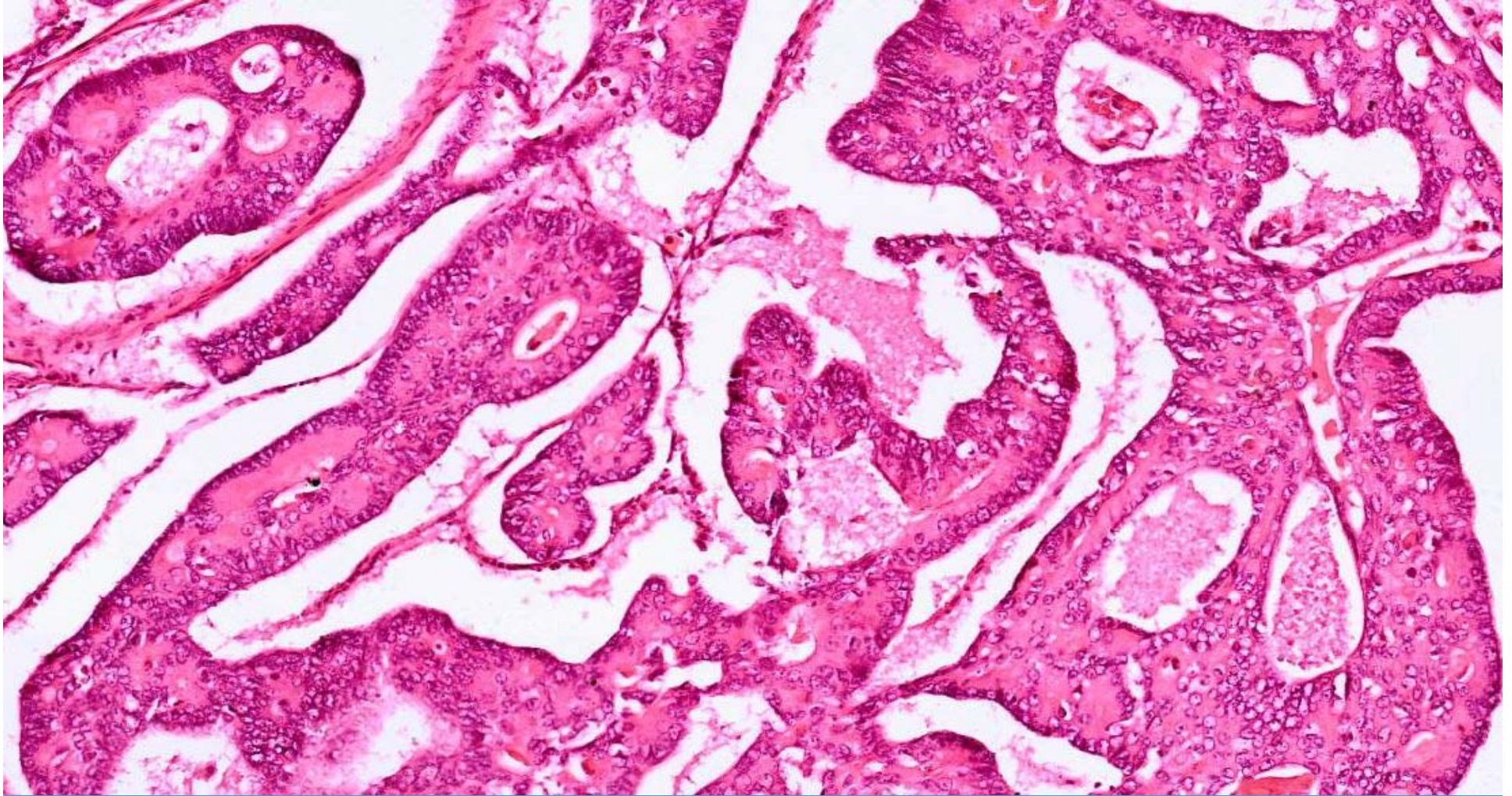

22A



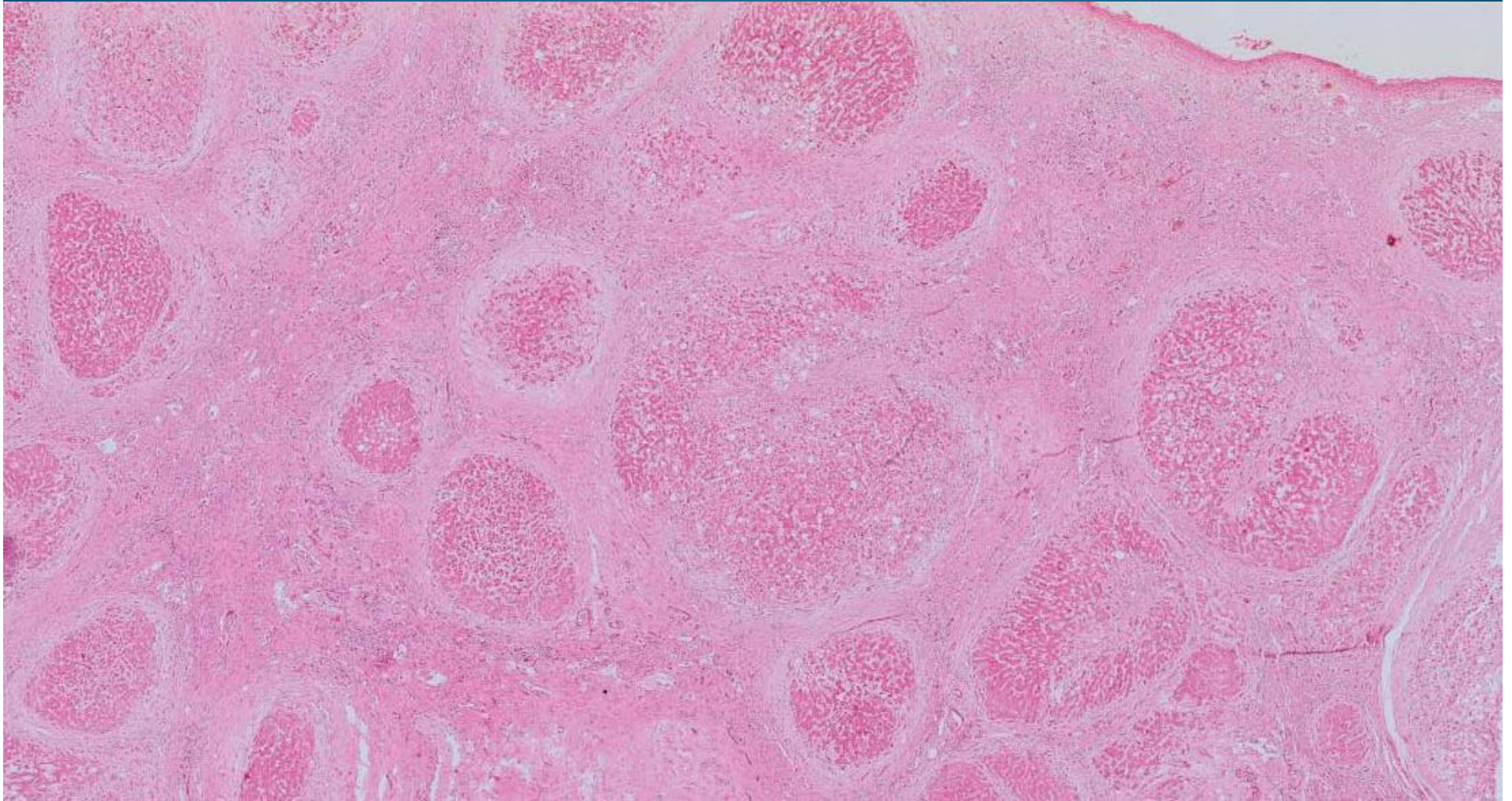

22B



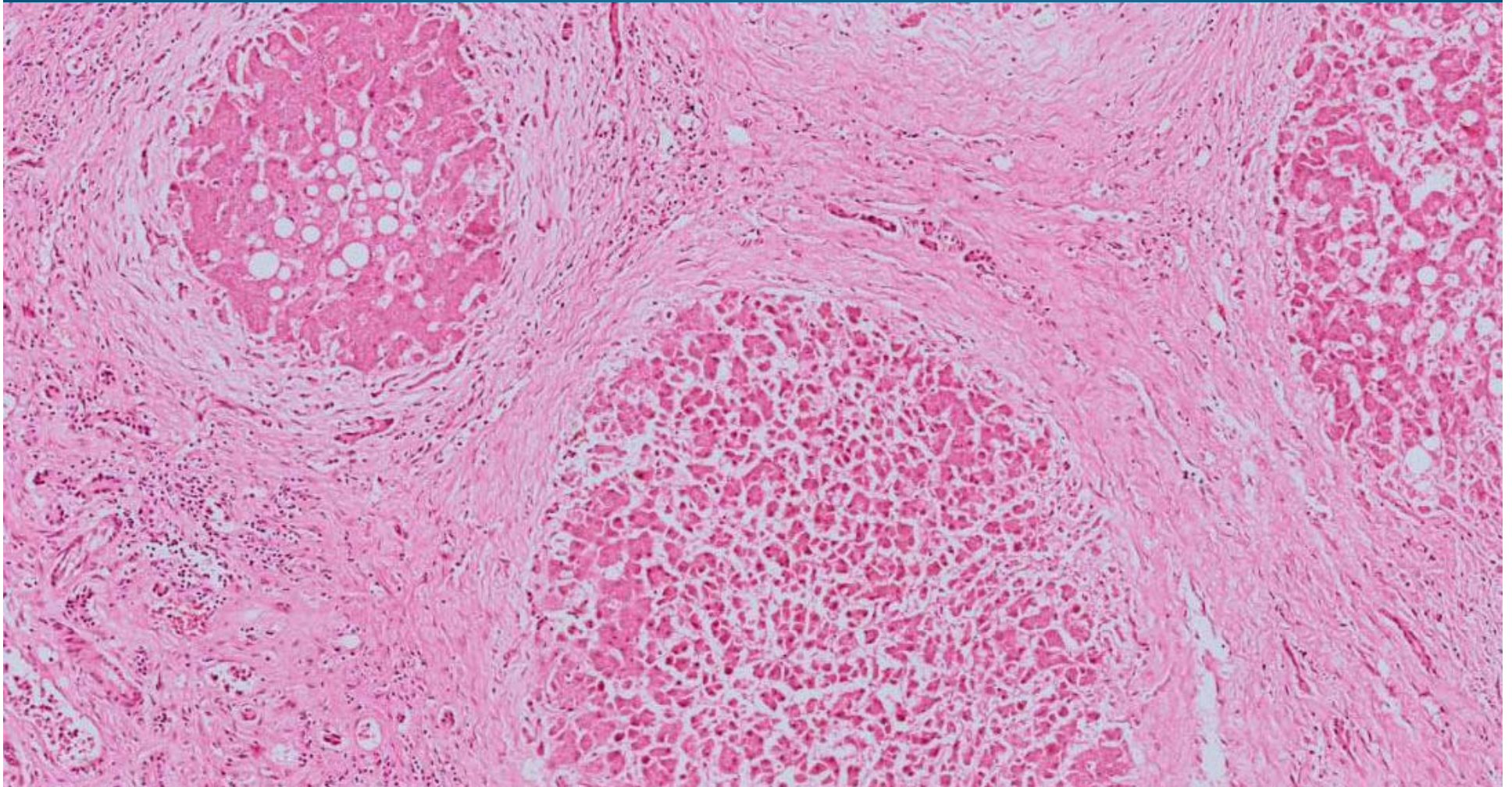

22C



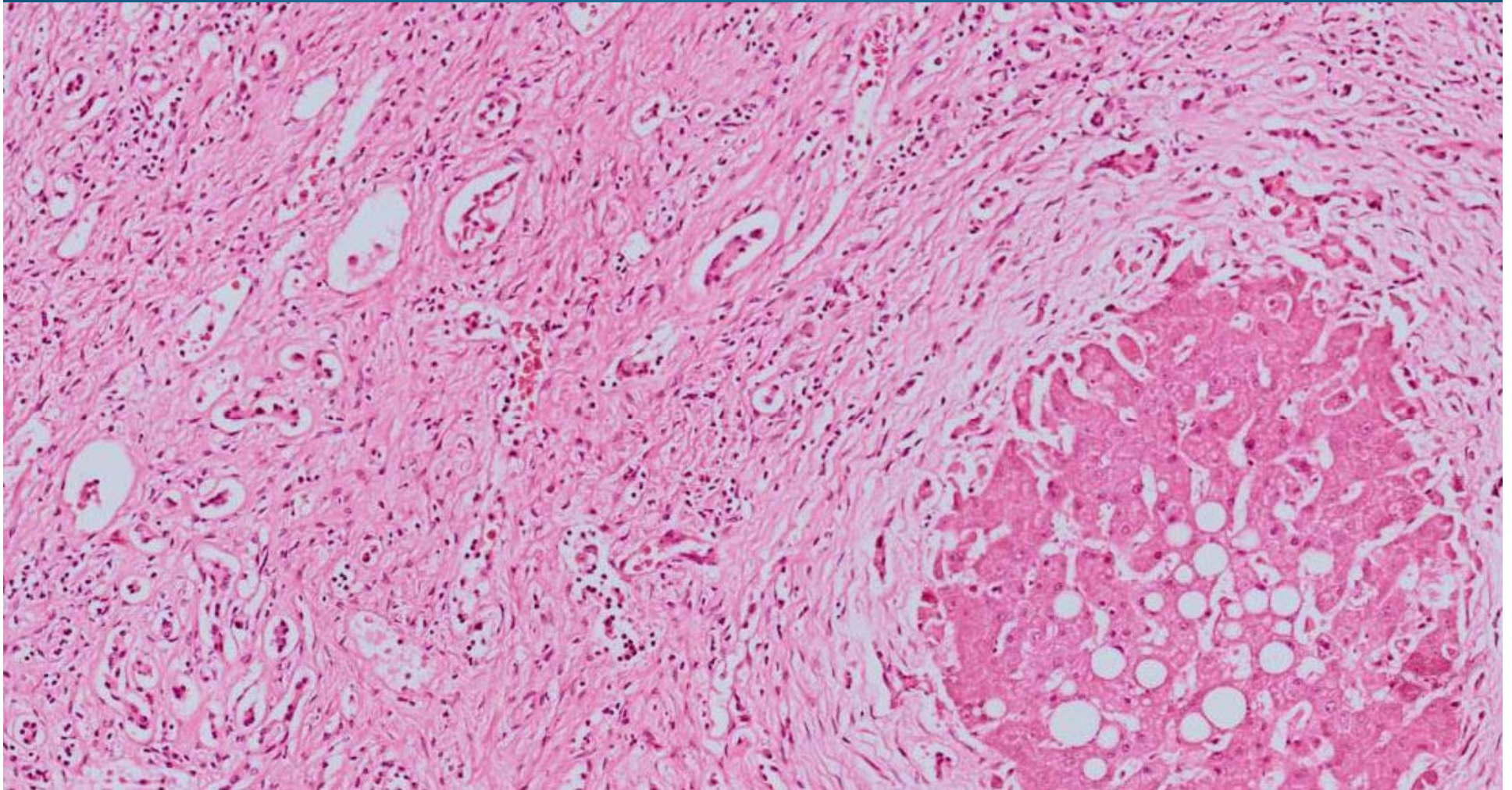

23A



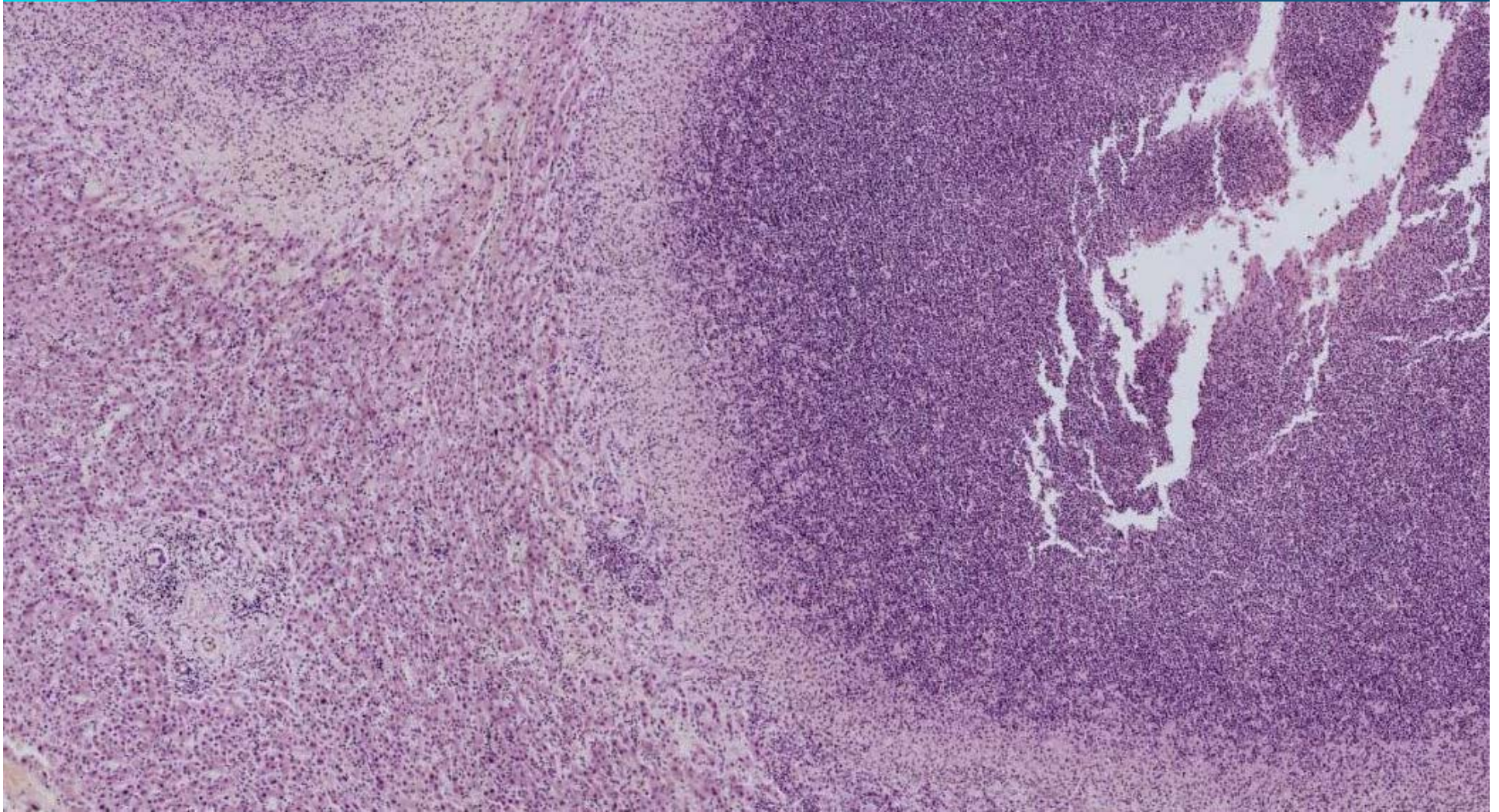

23B



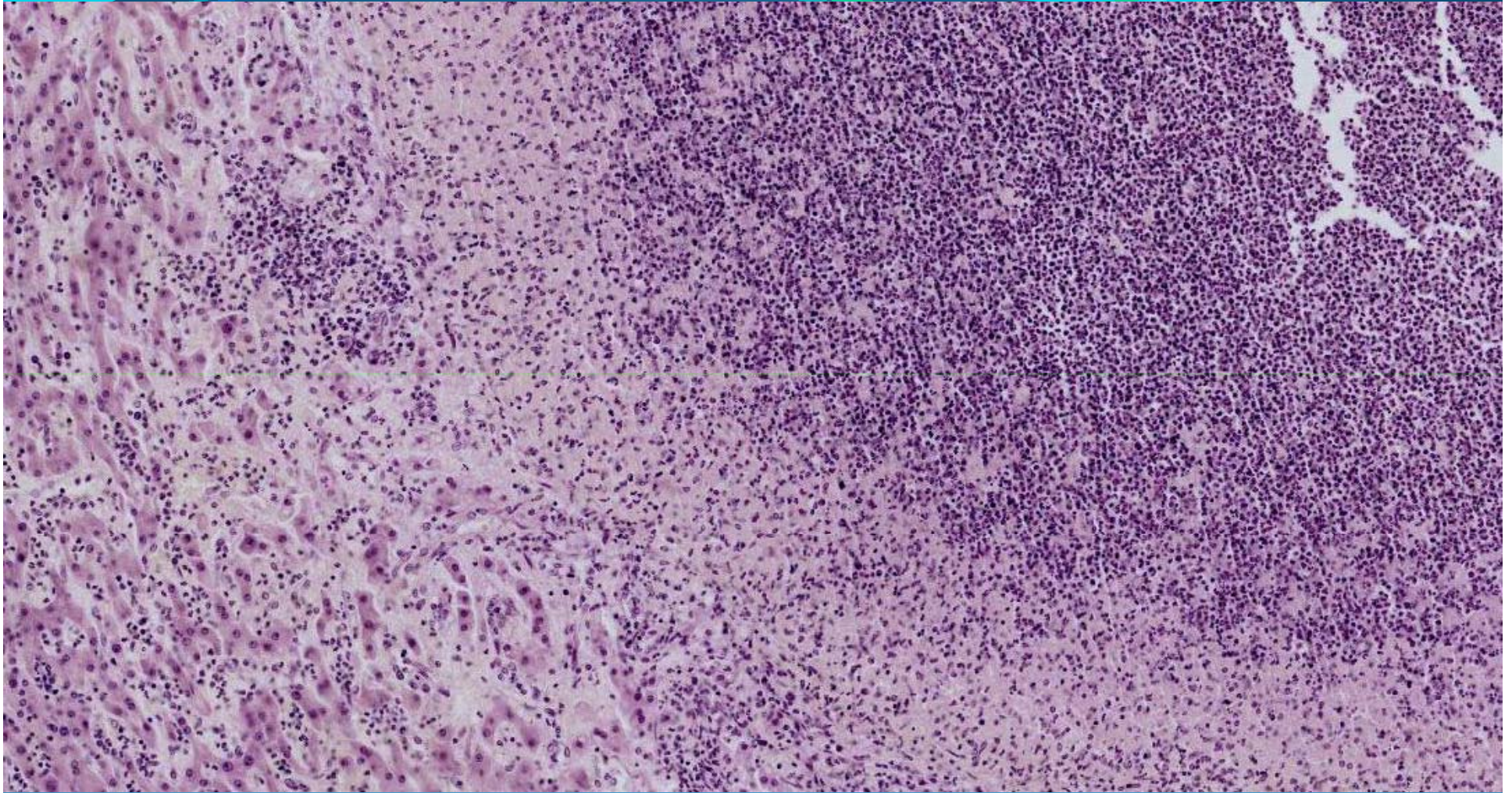

24A



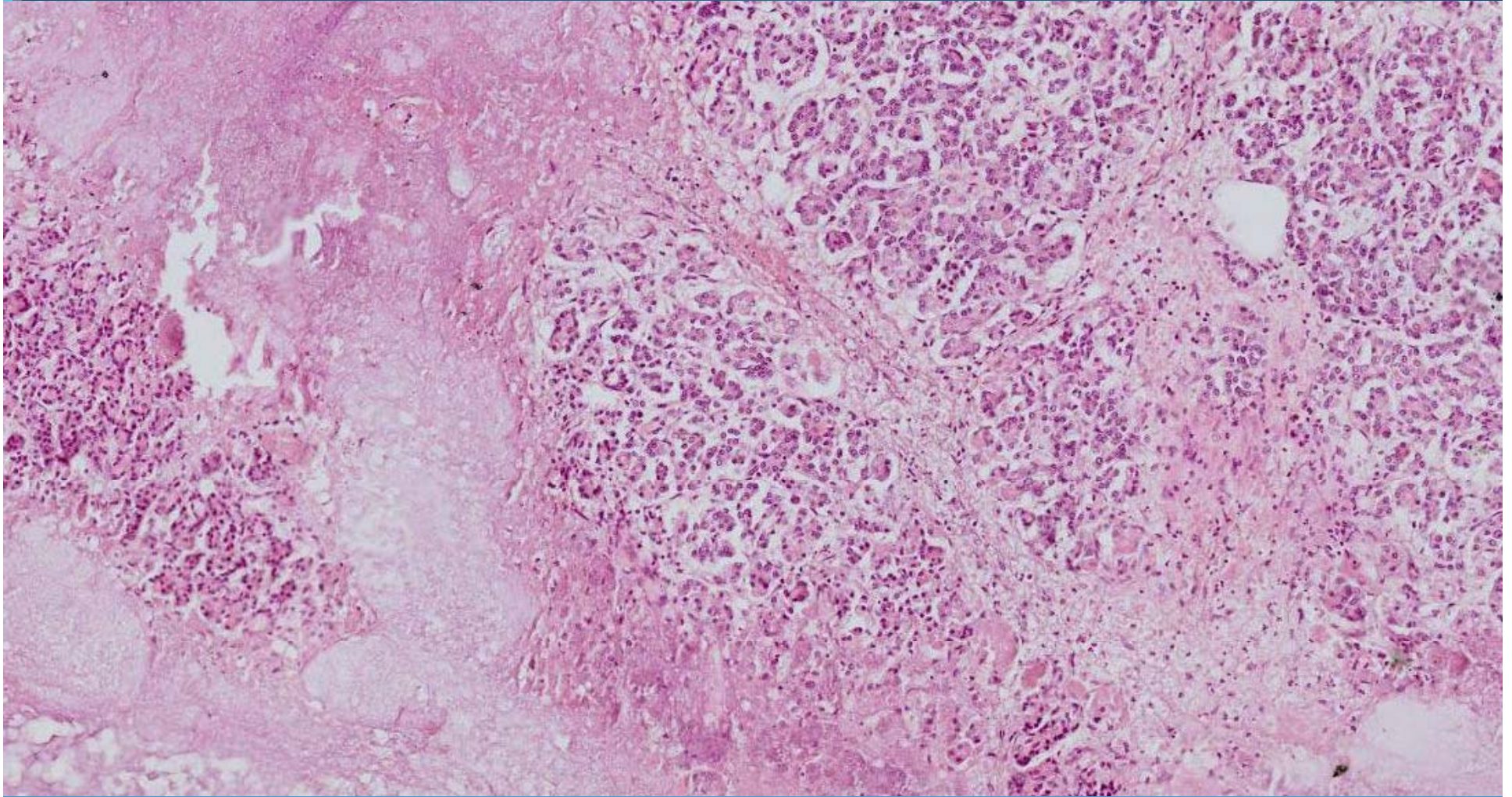

24B



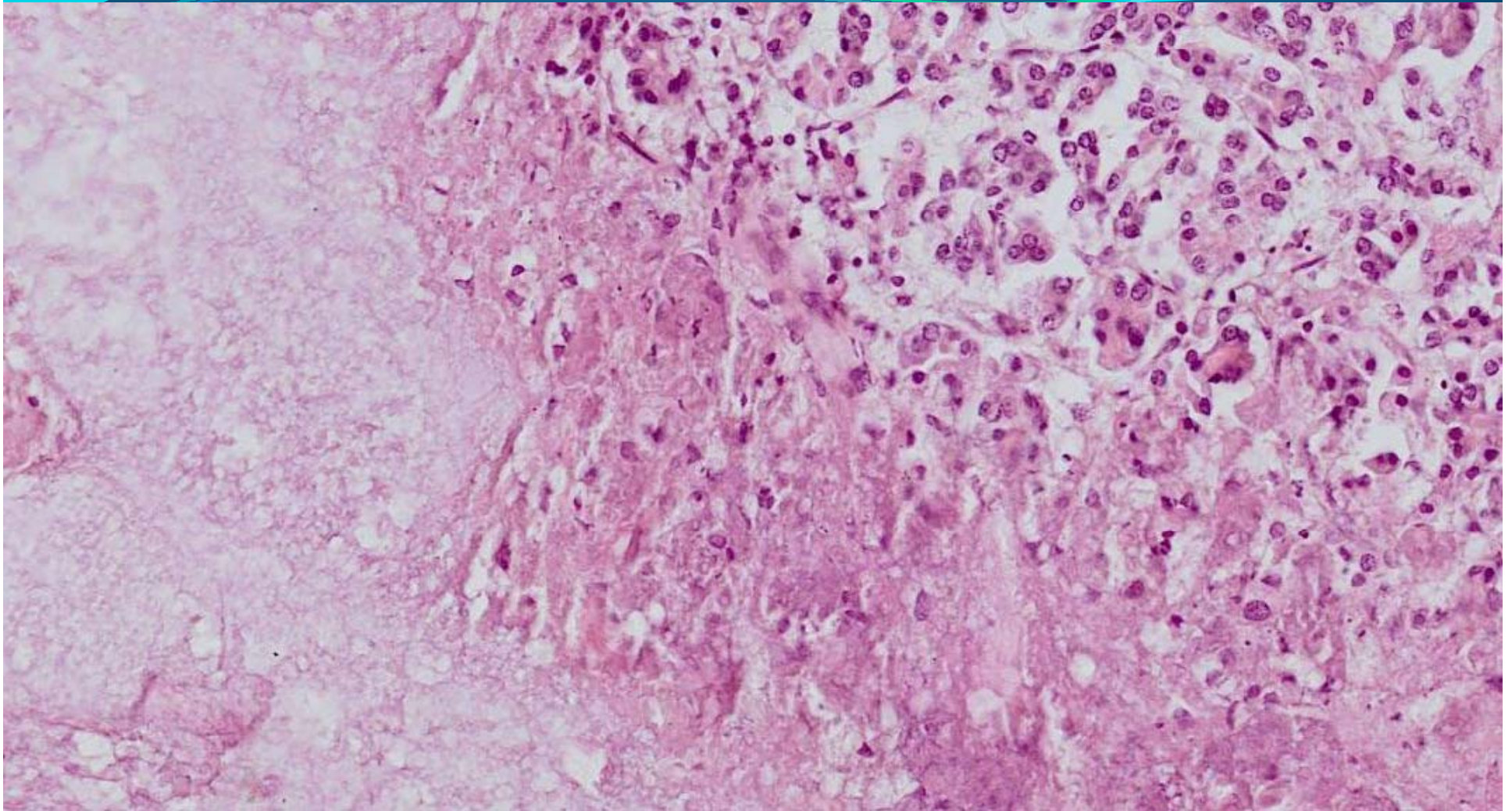

24C

