TUMORILE MALIGNNE

CARCINOM SCUAMOS



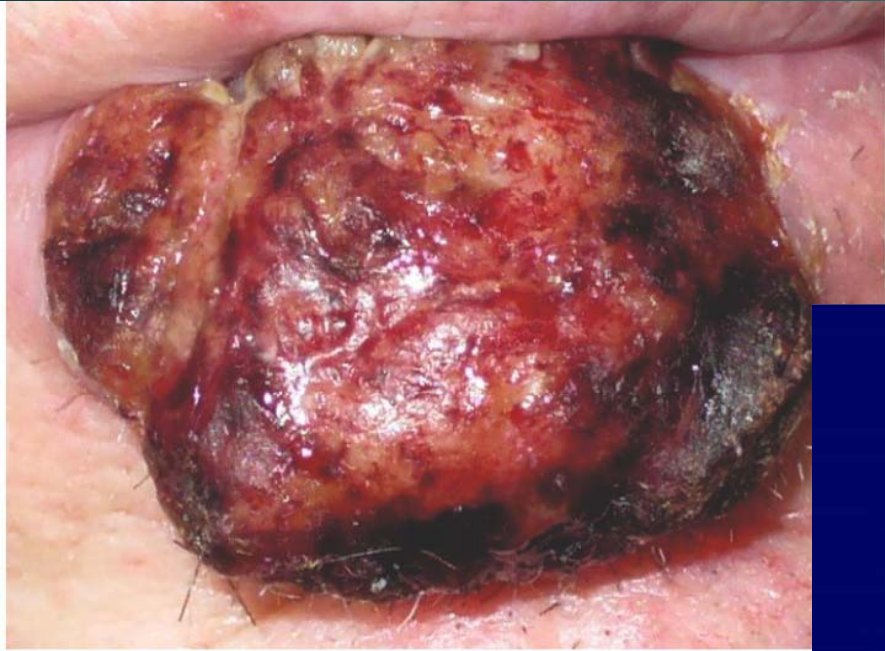

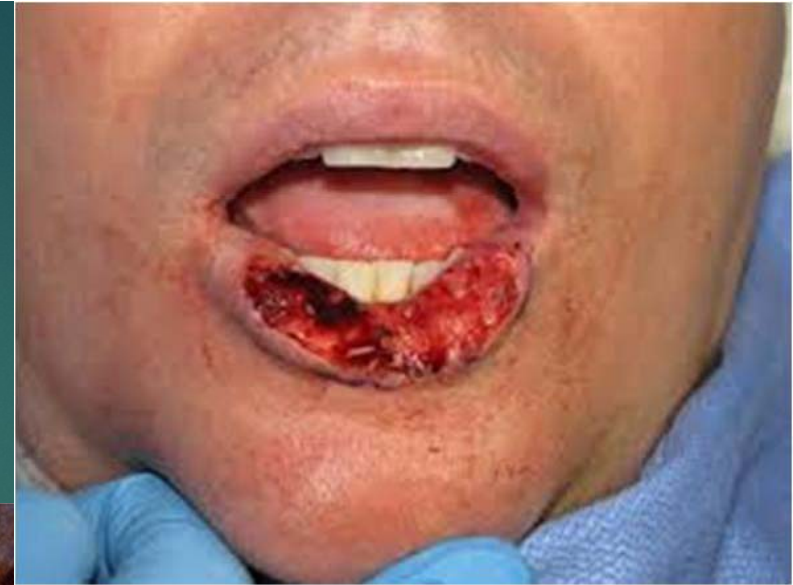

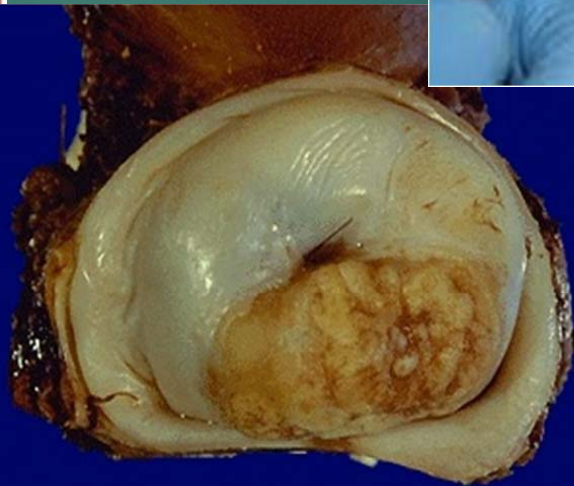

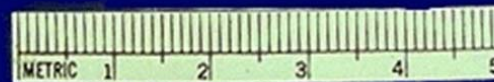

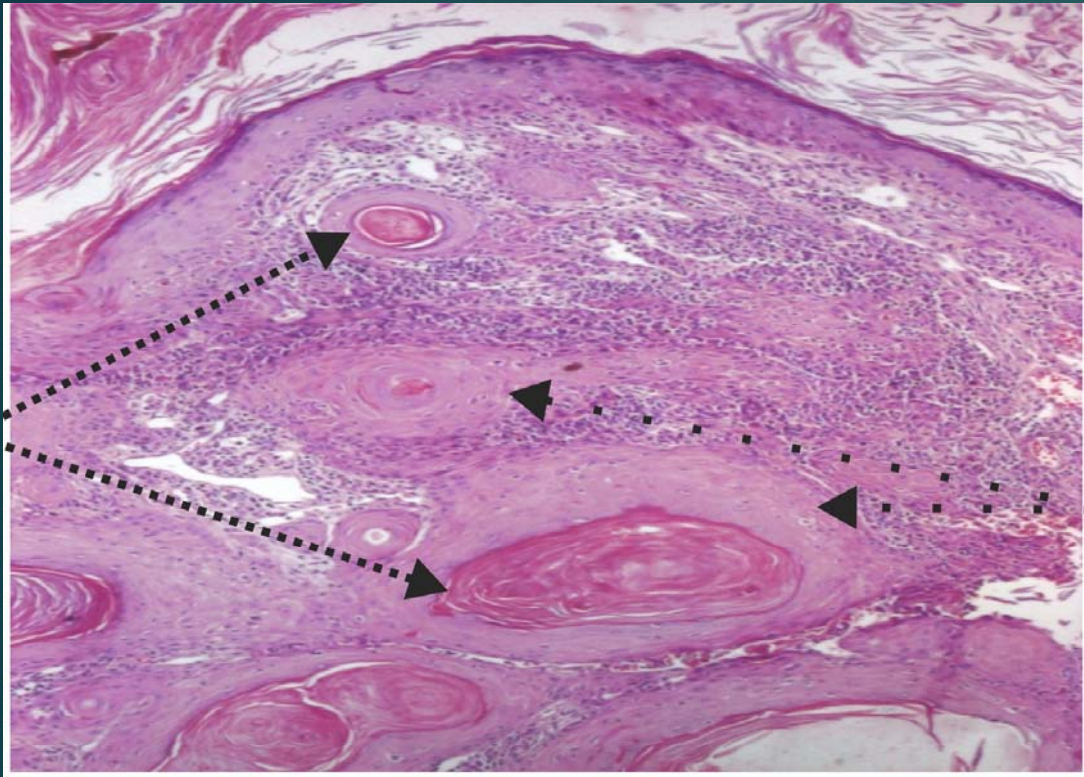

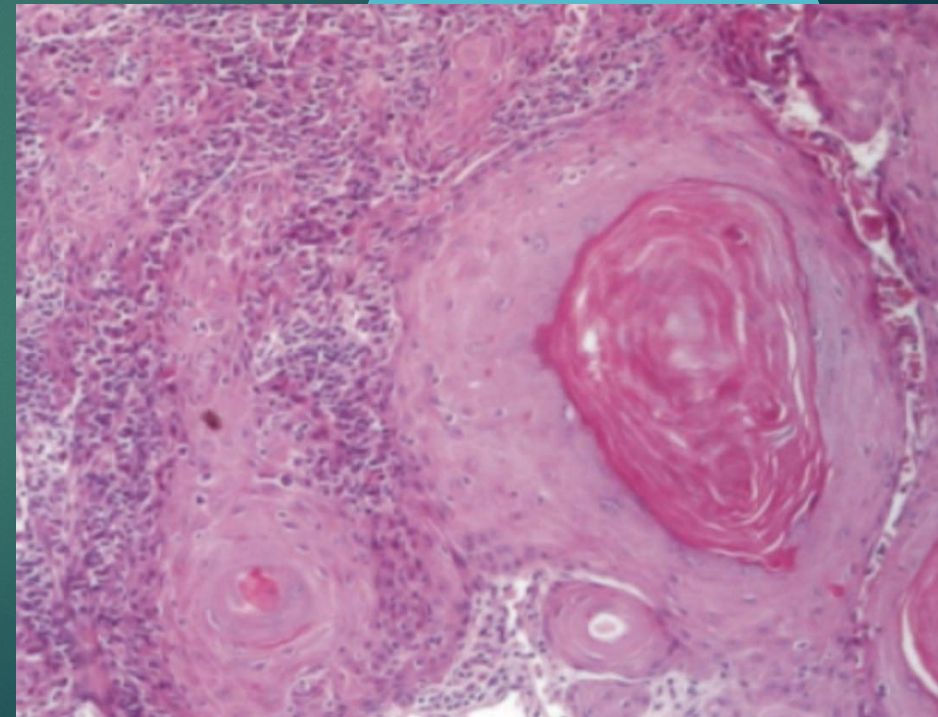

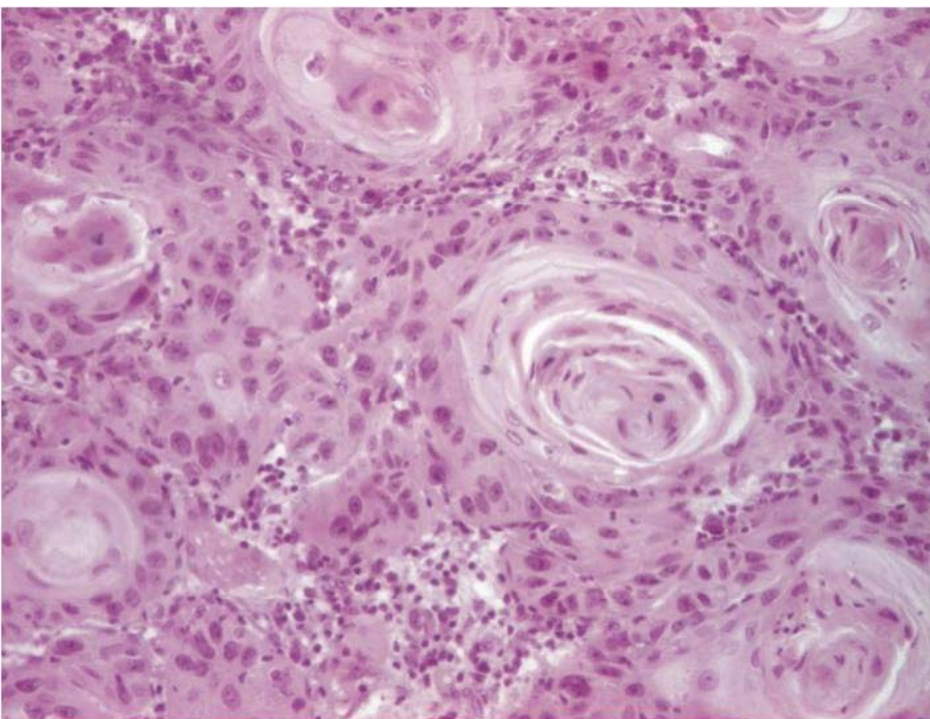

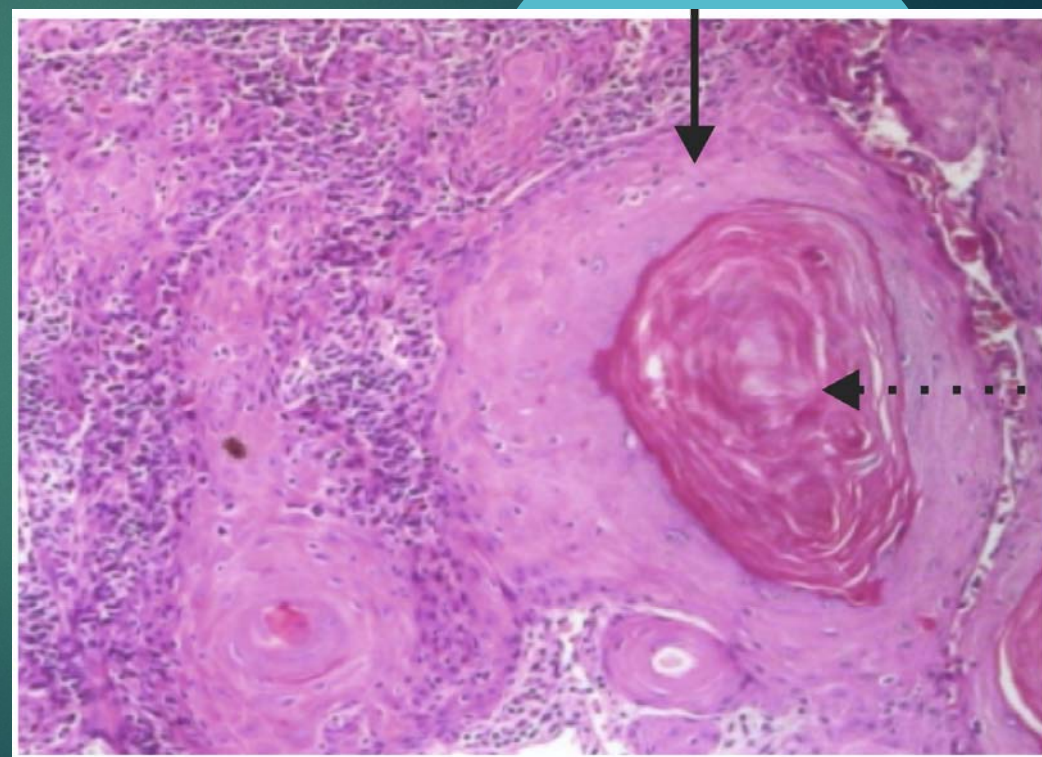

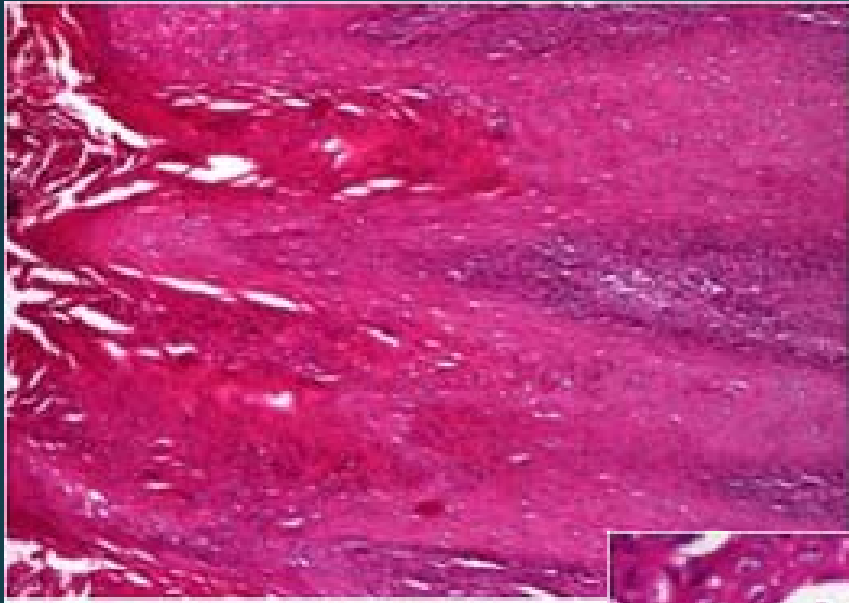

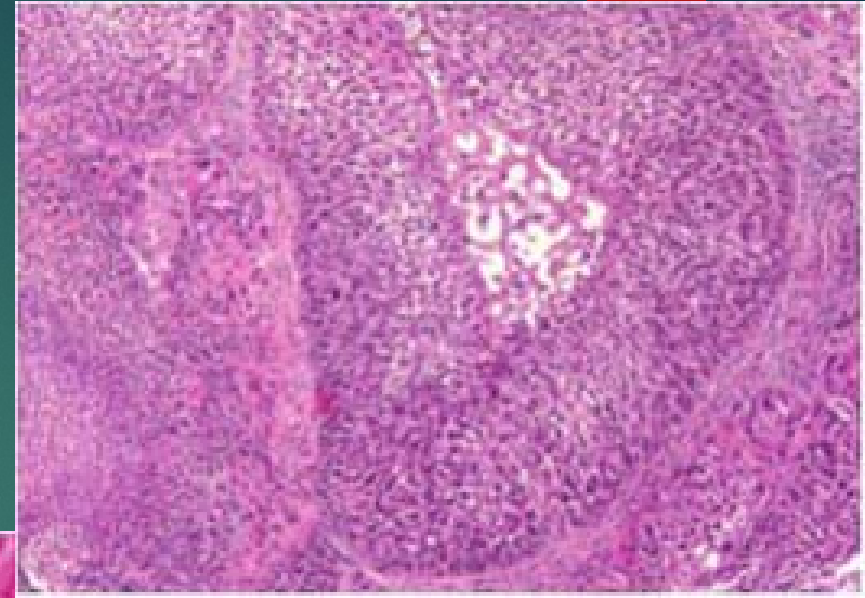

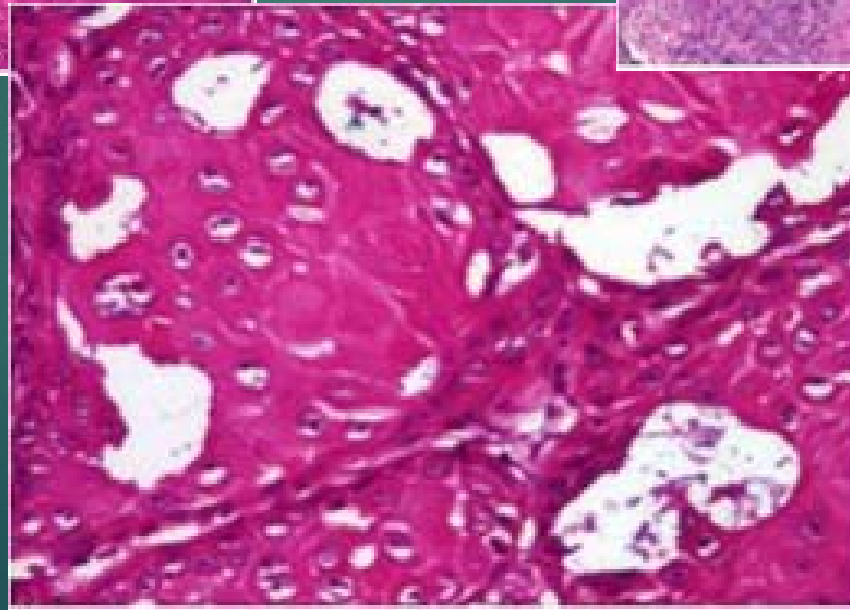

CARCINOM BAZOCELULAR

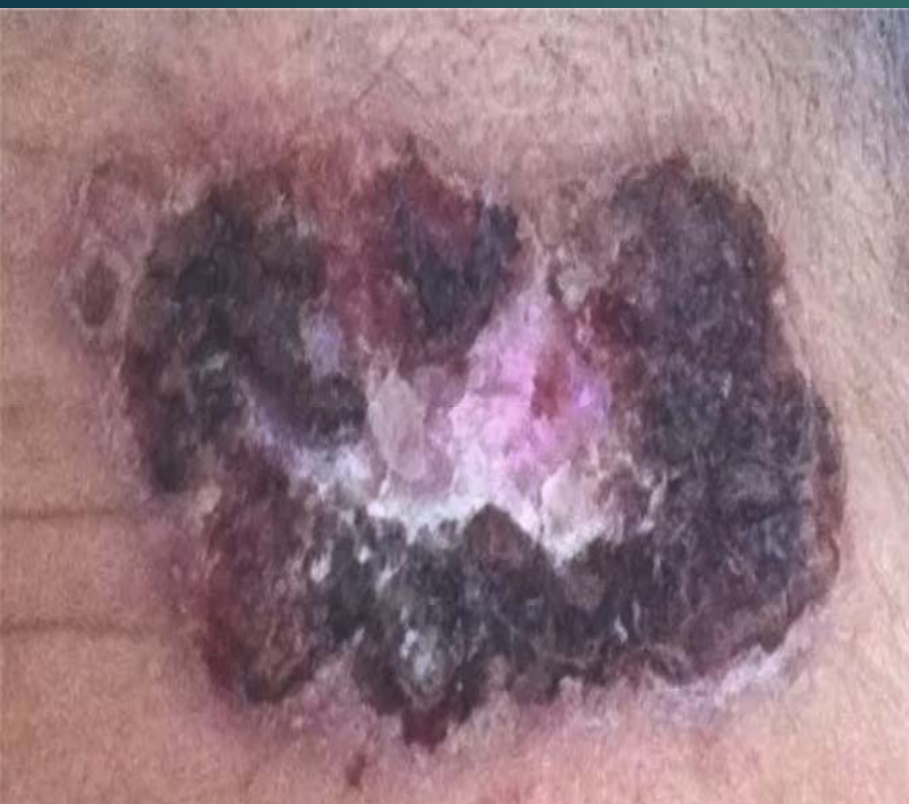

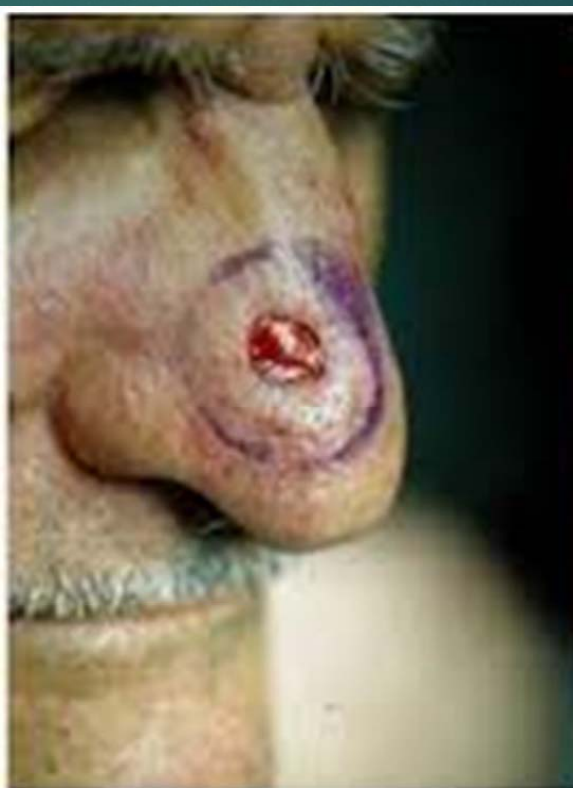

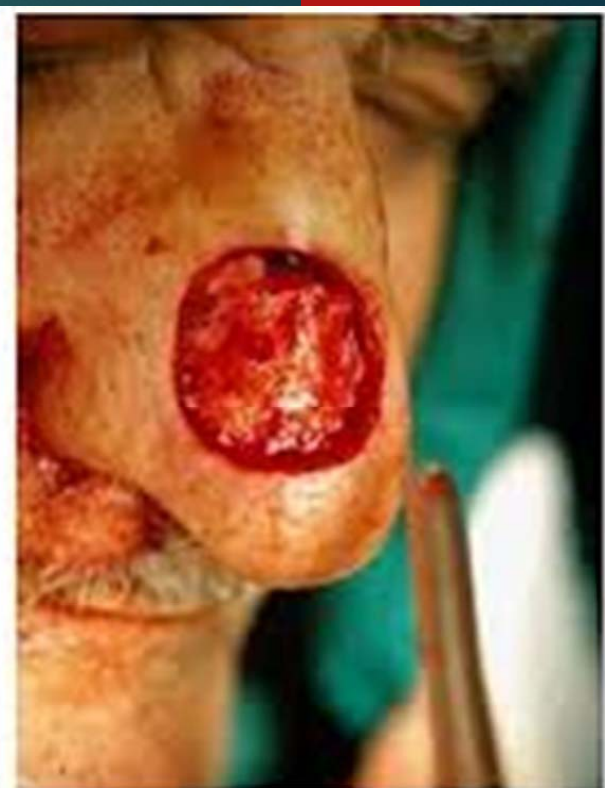

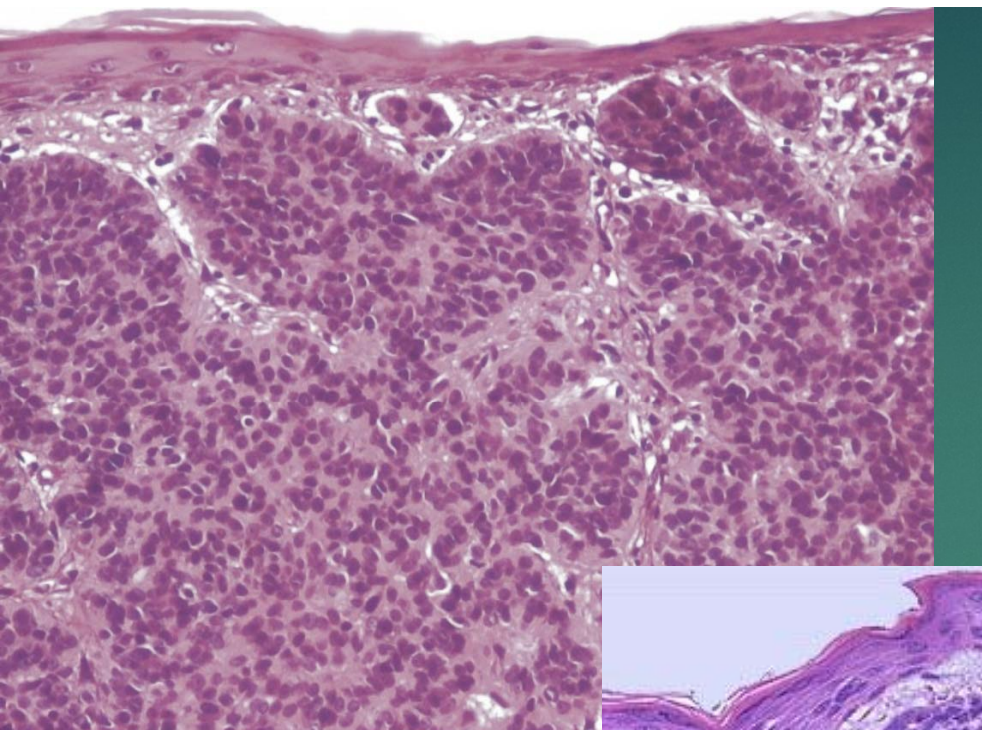

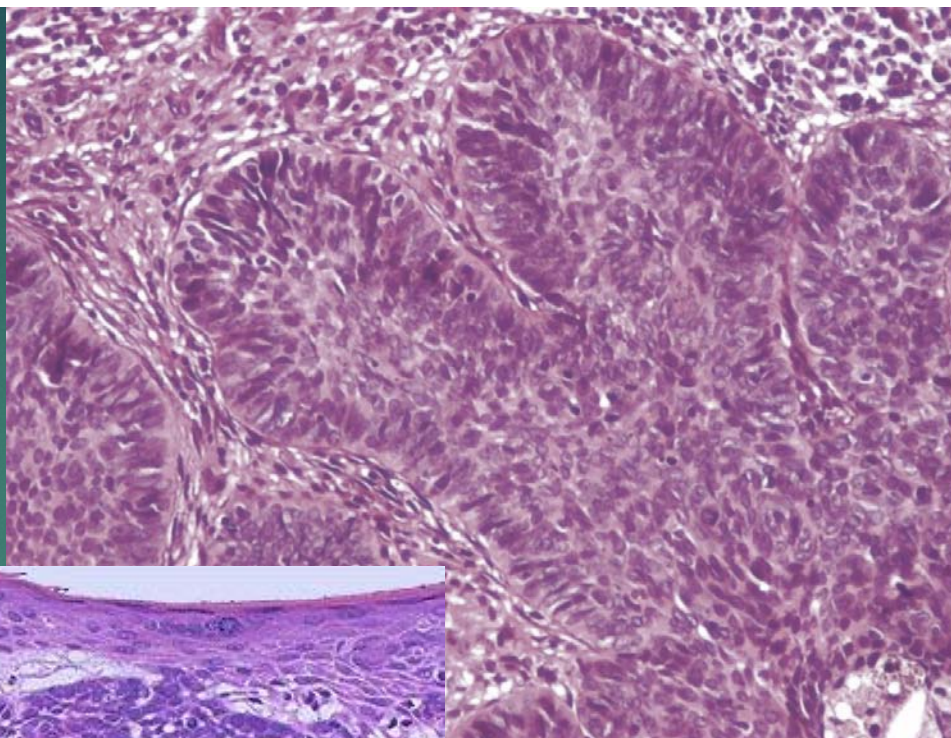

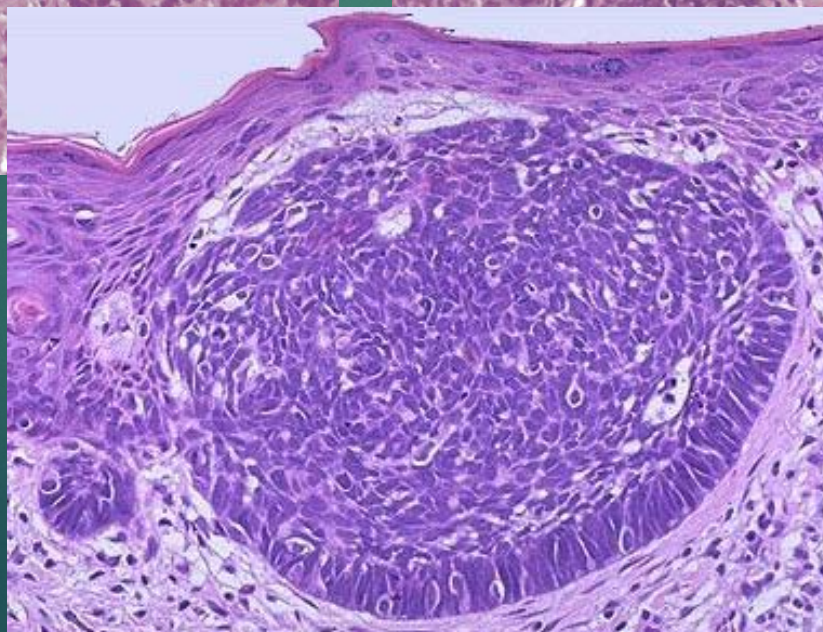

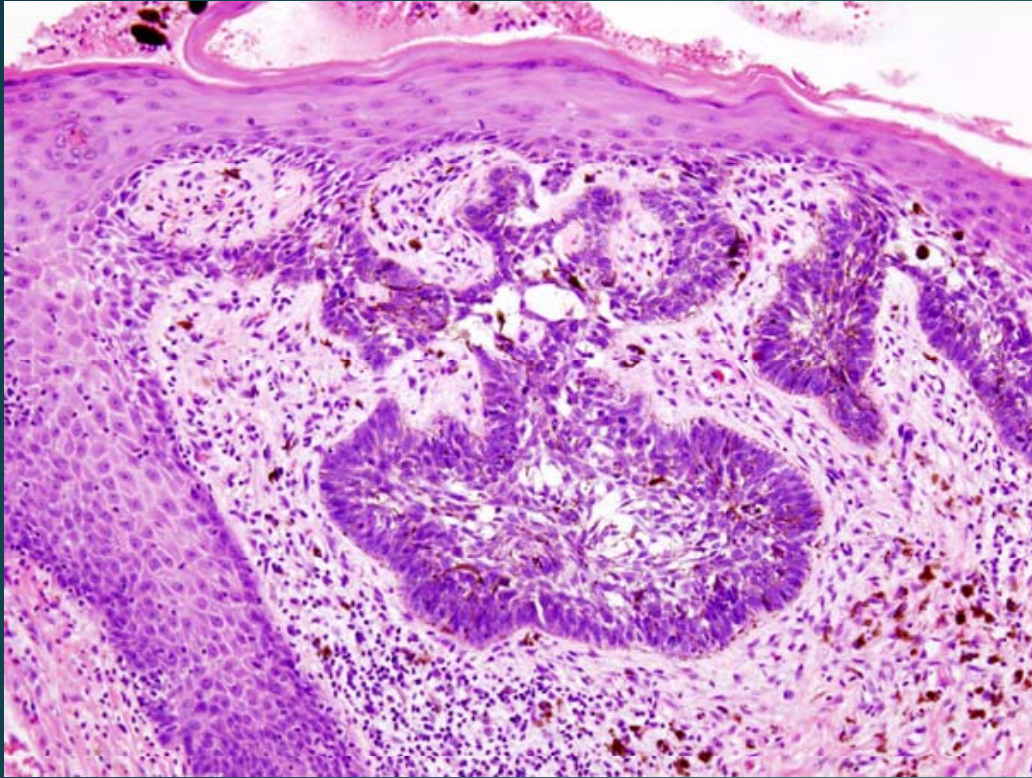

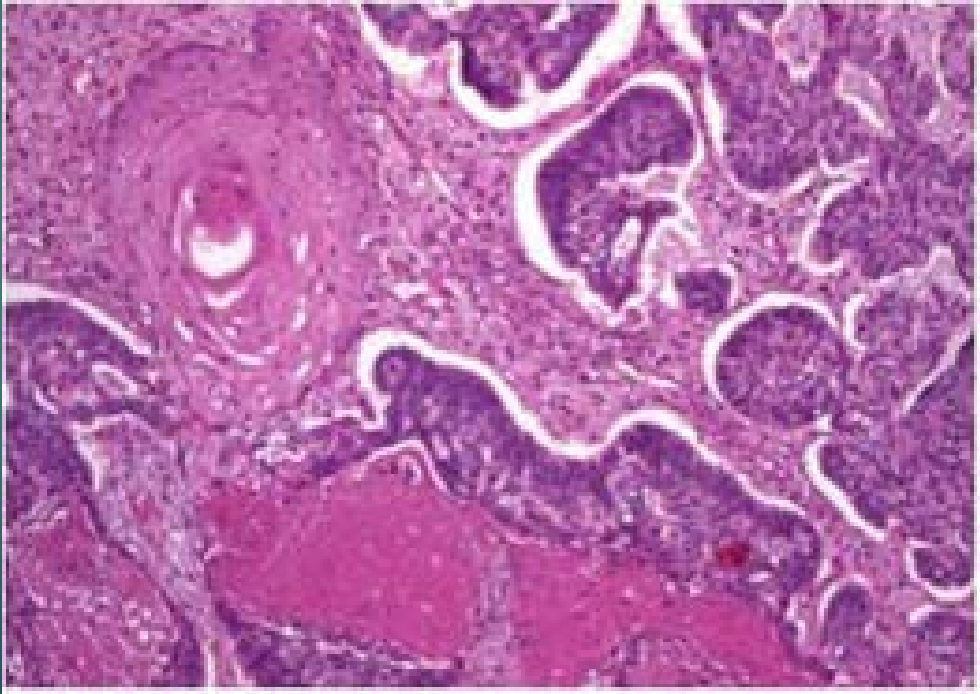

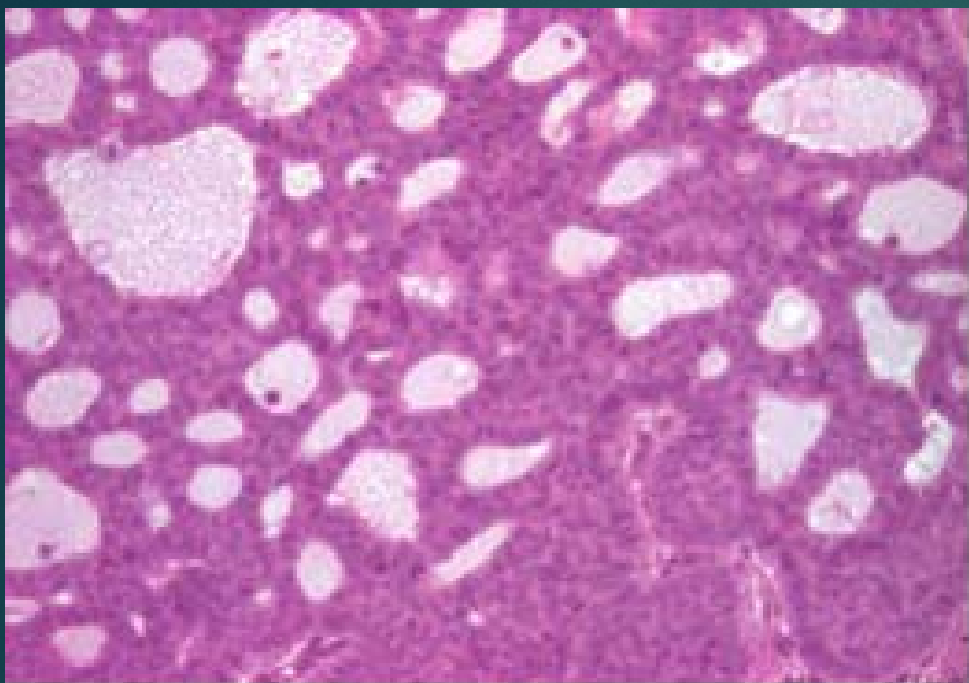

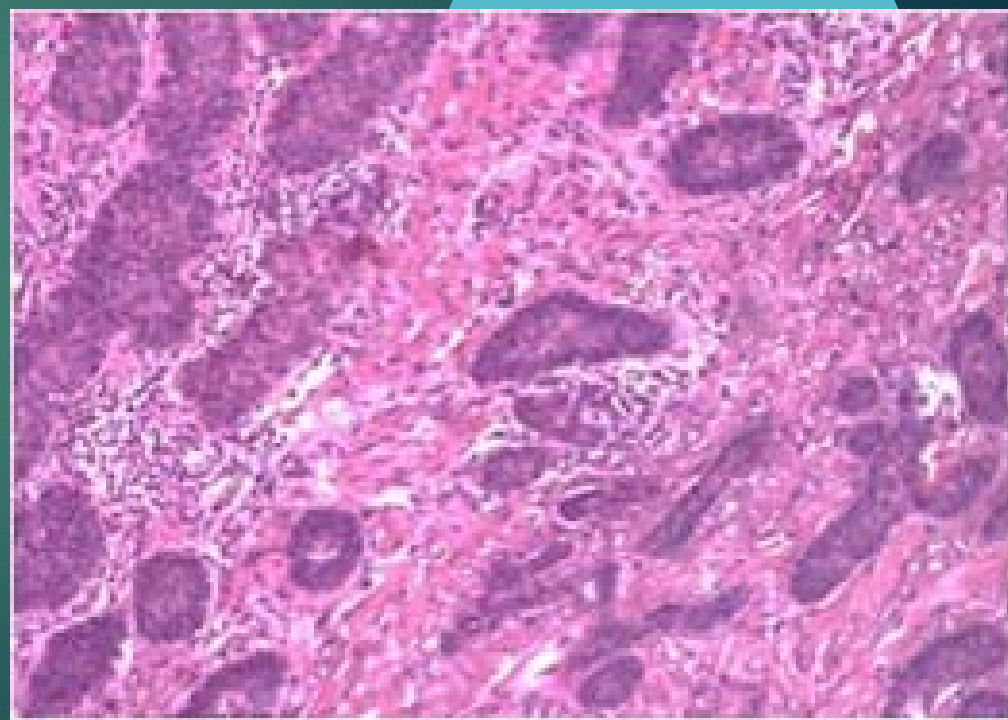

ADENOCARCINOM

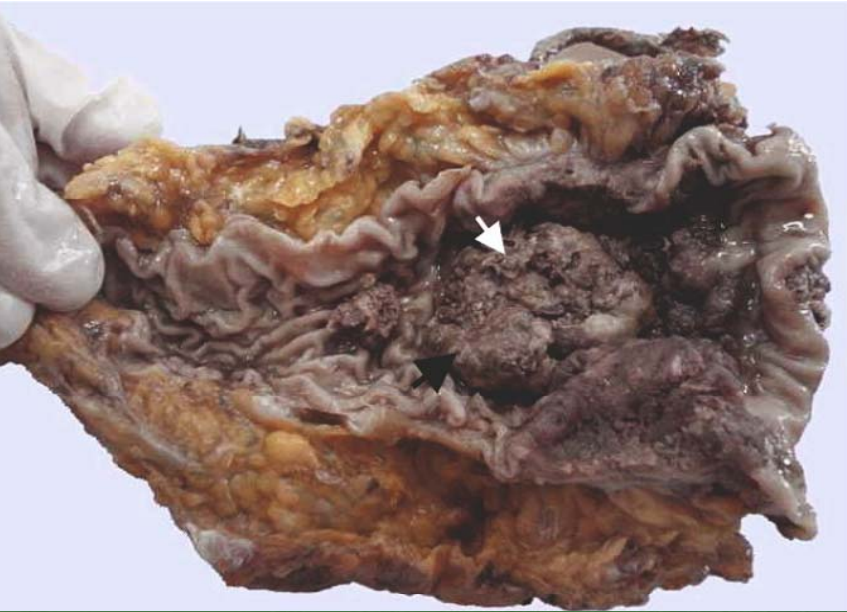

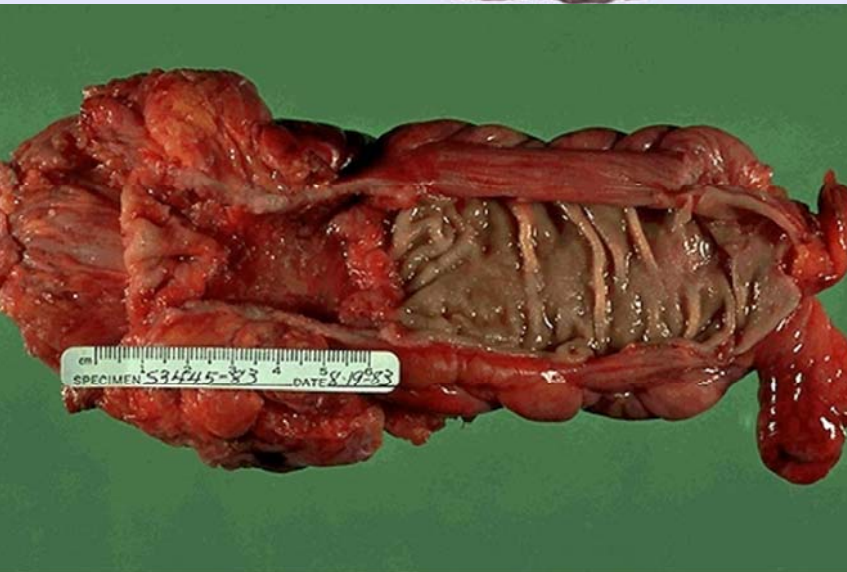

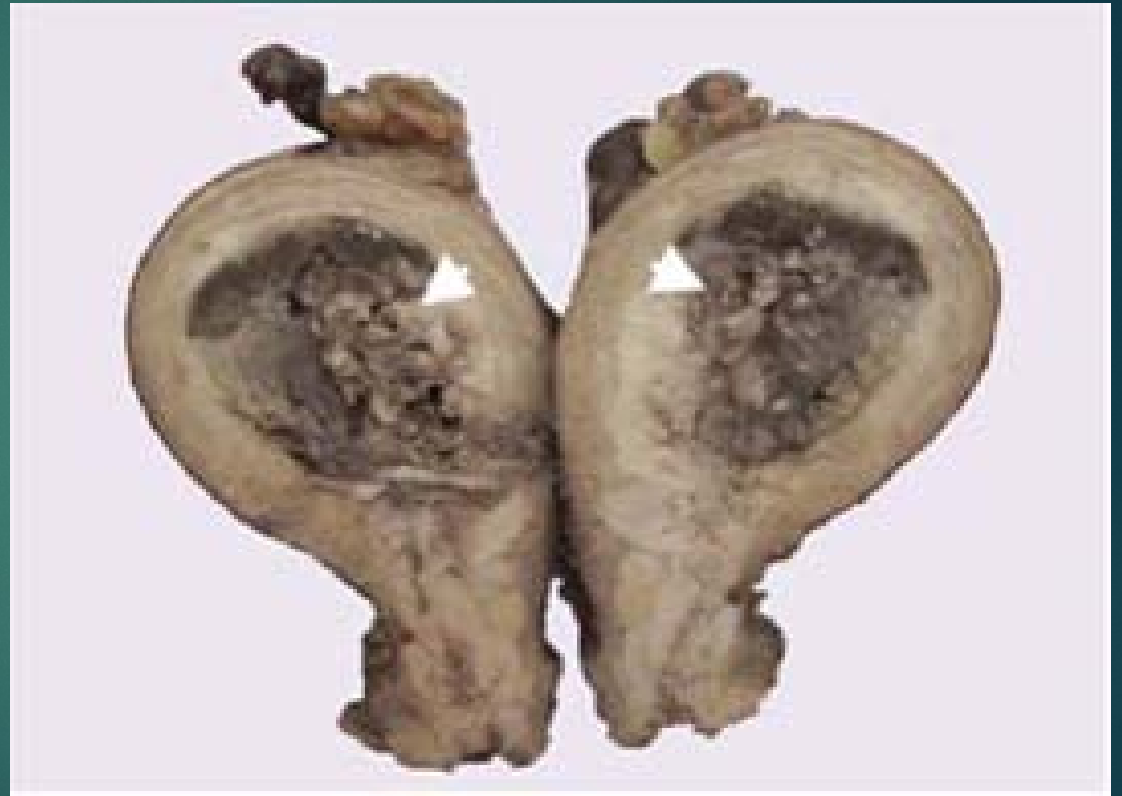

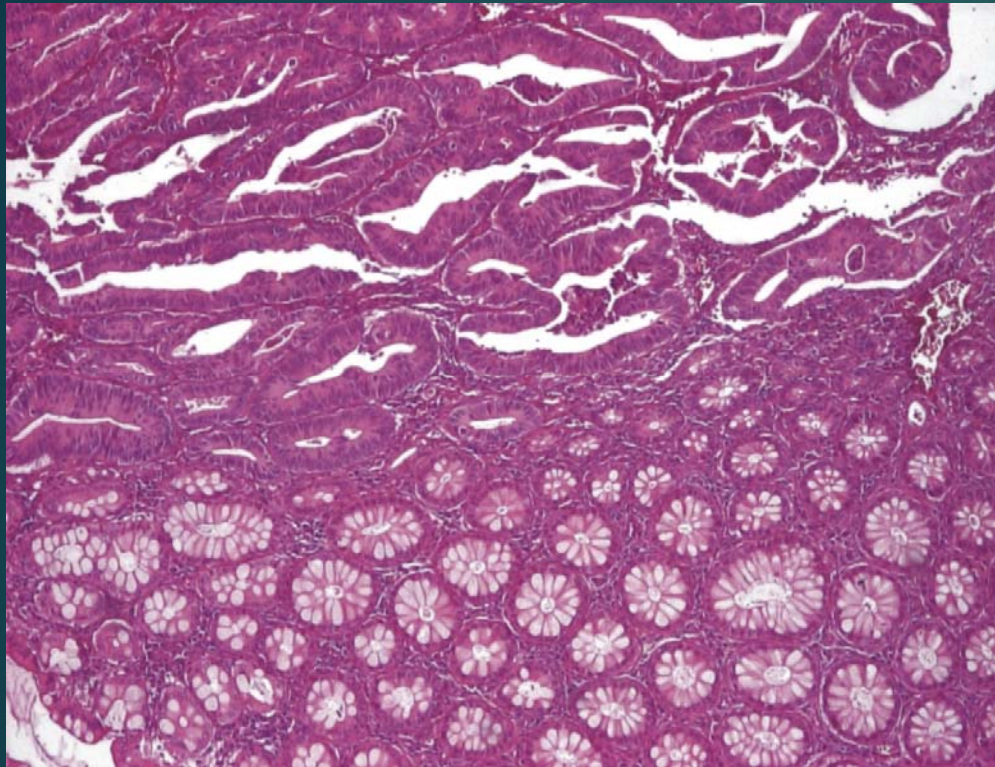

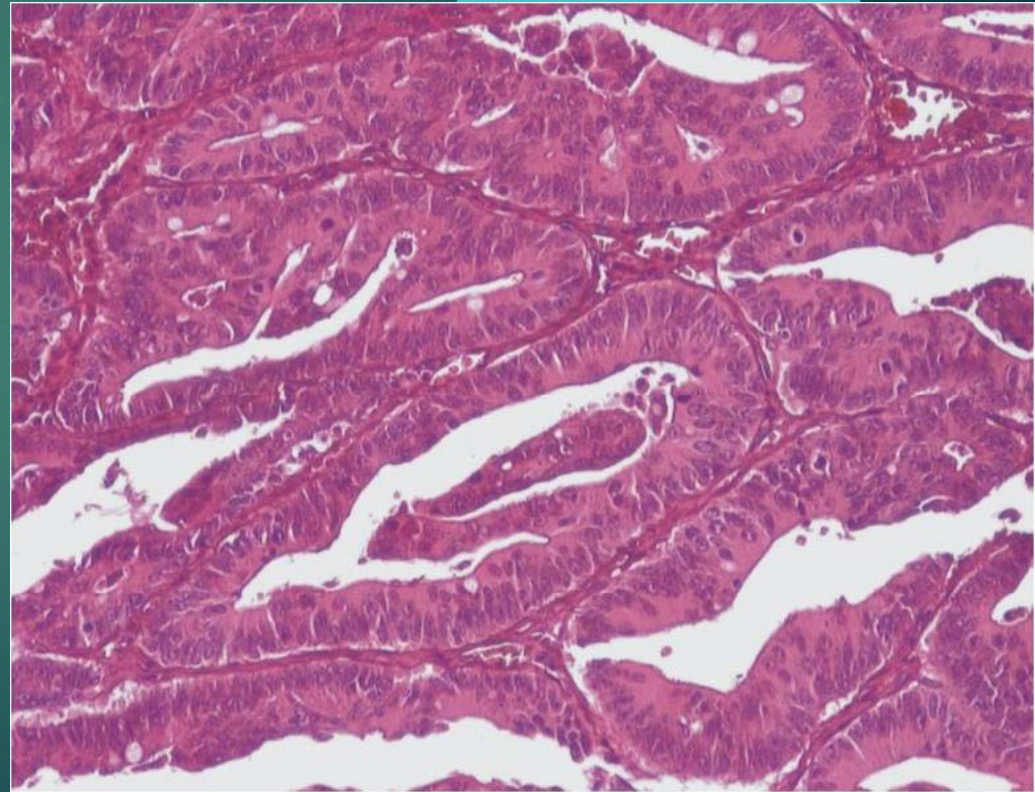

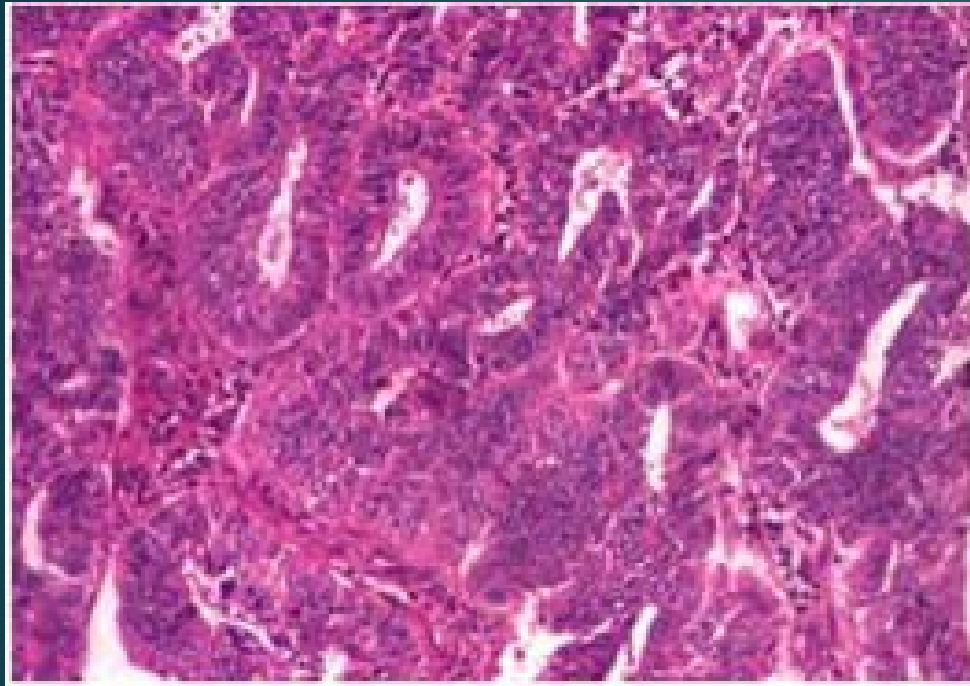

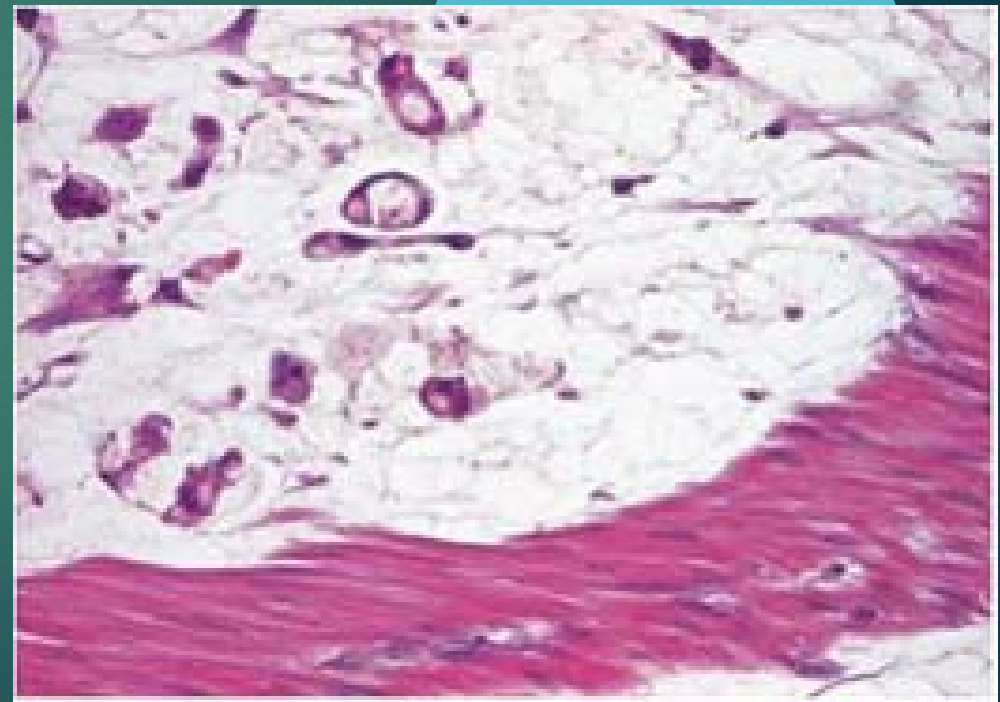

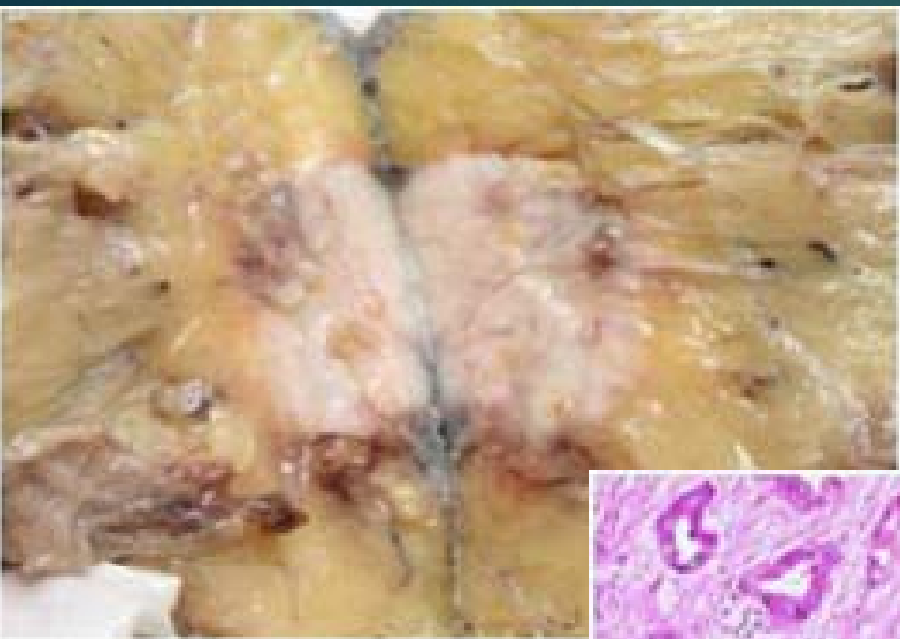

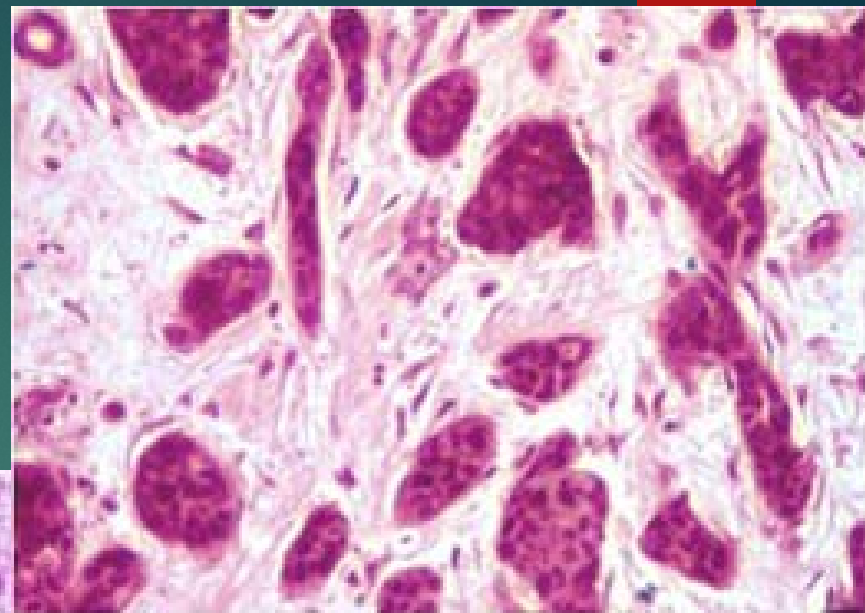

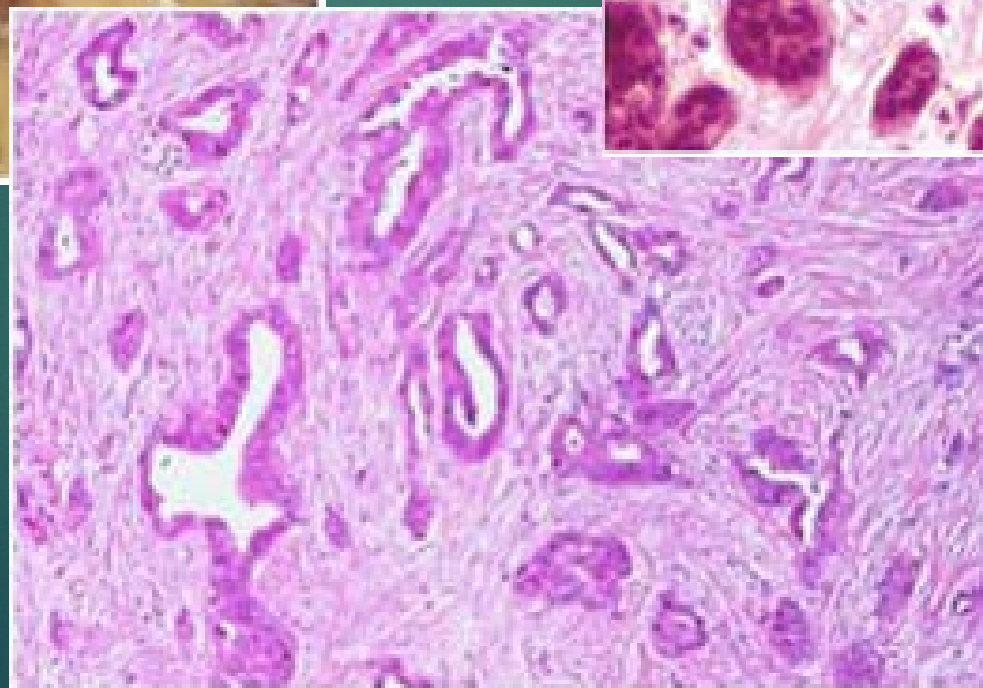

LEIOMIOSARCOM



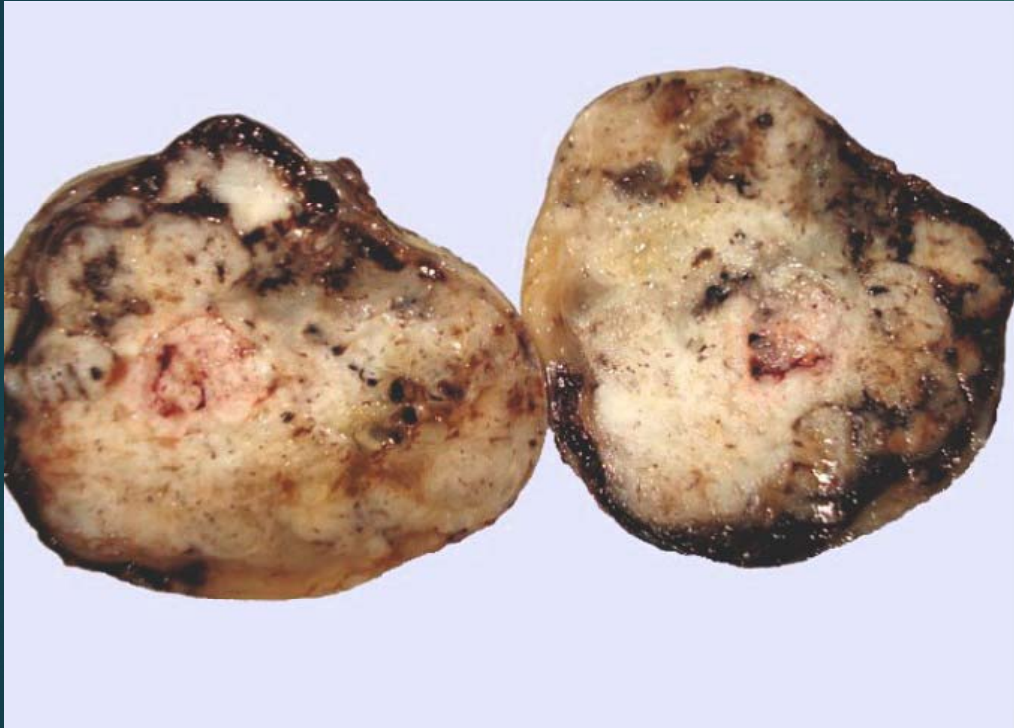

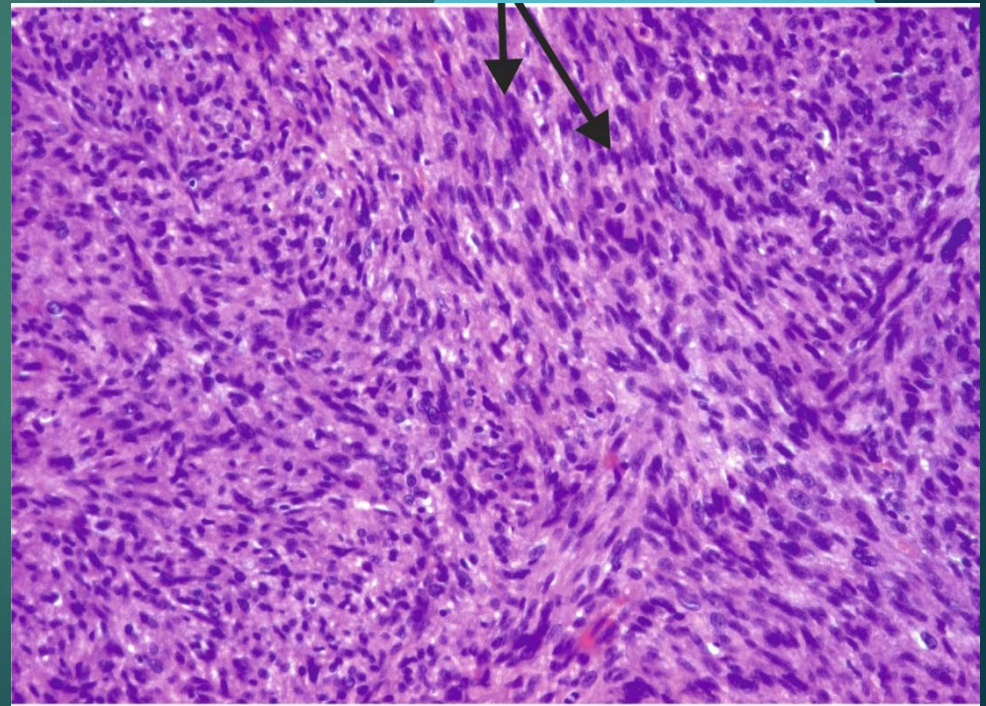

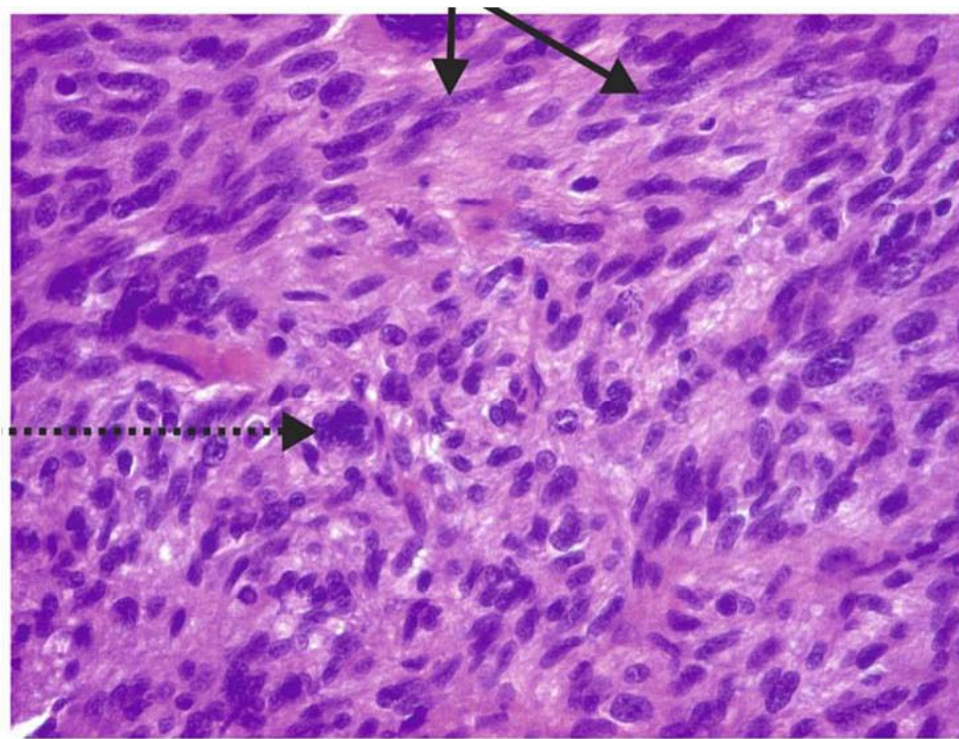

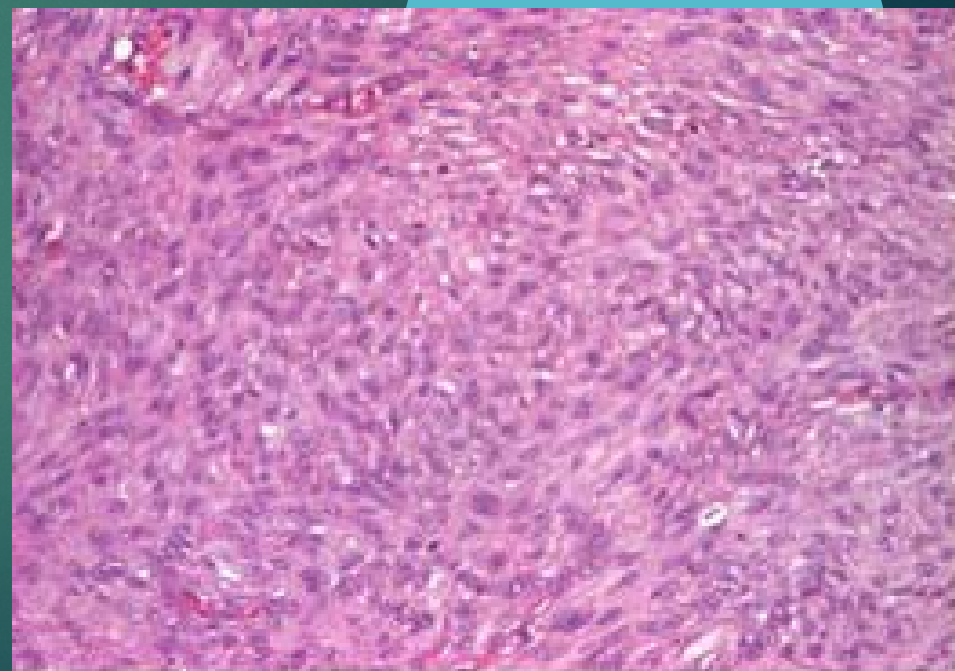

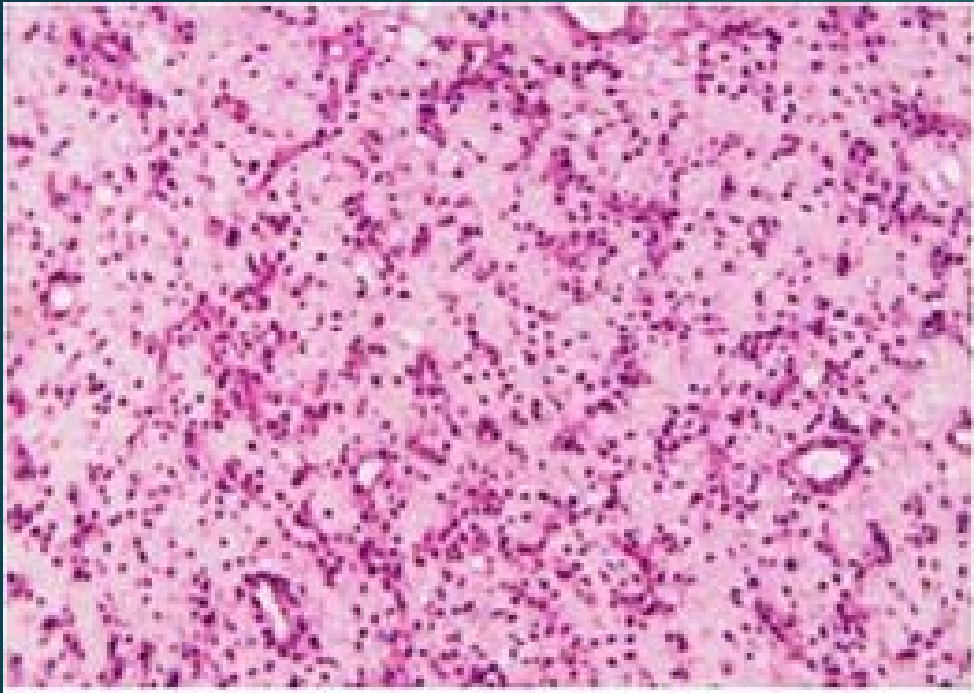

Liposarcom mixoid



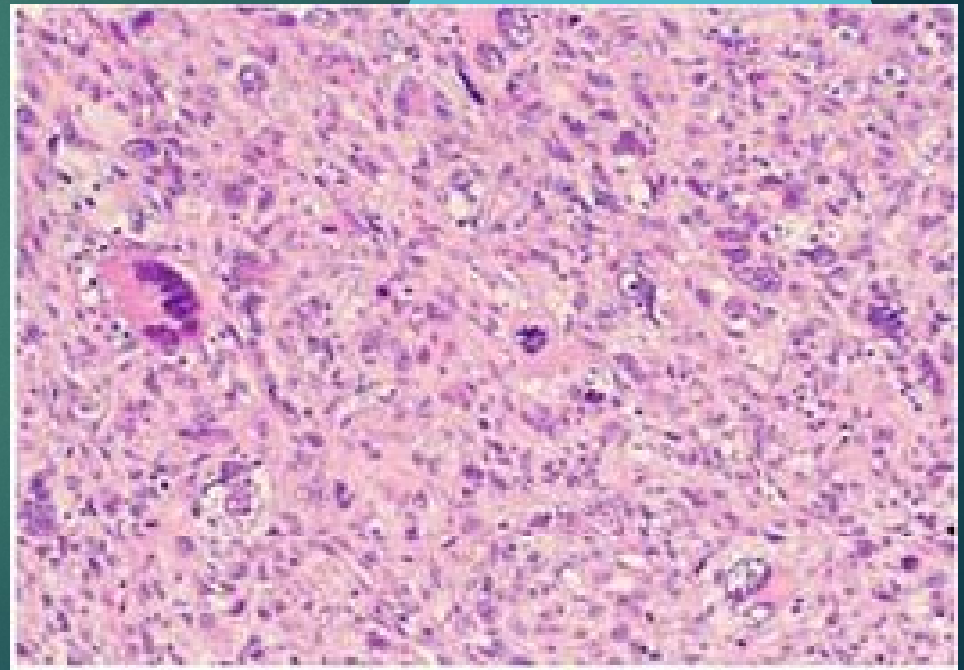

Rabdomiosarcom pleiomorf



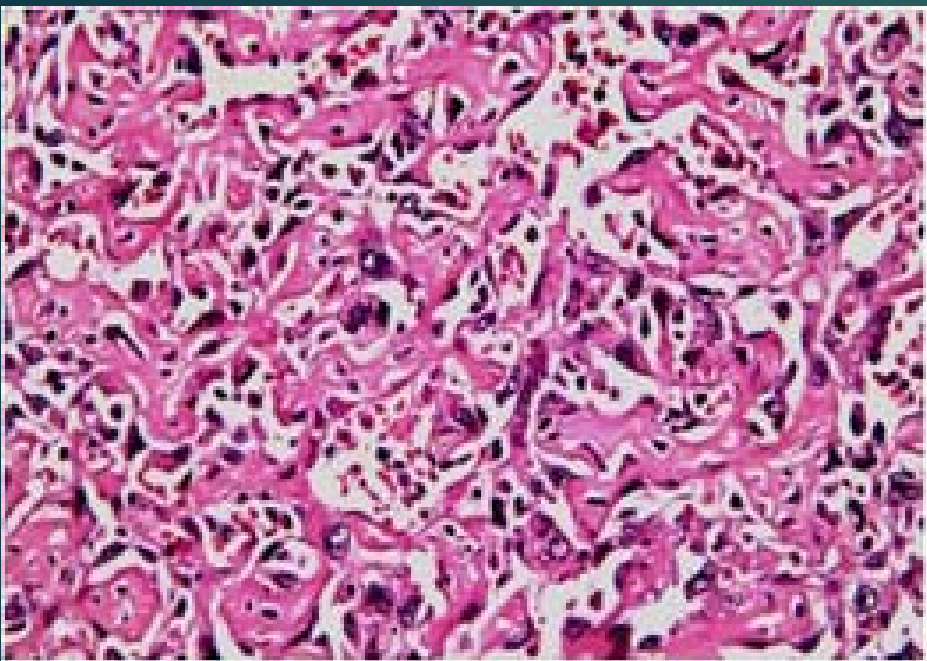

Angiosarcom

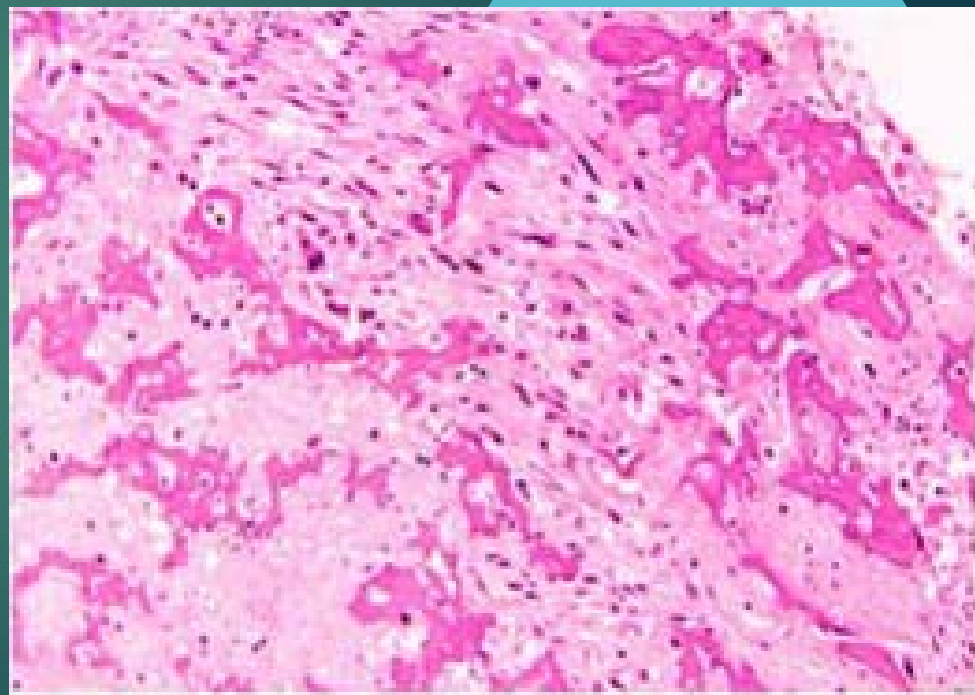

Osteosarcom

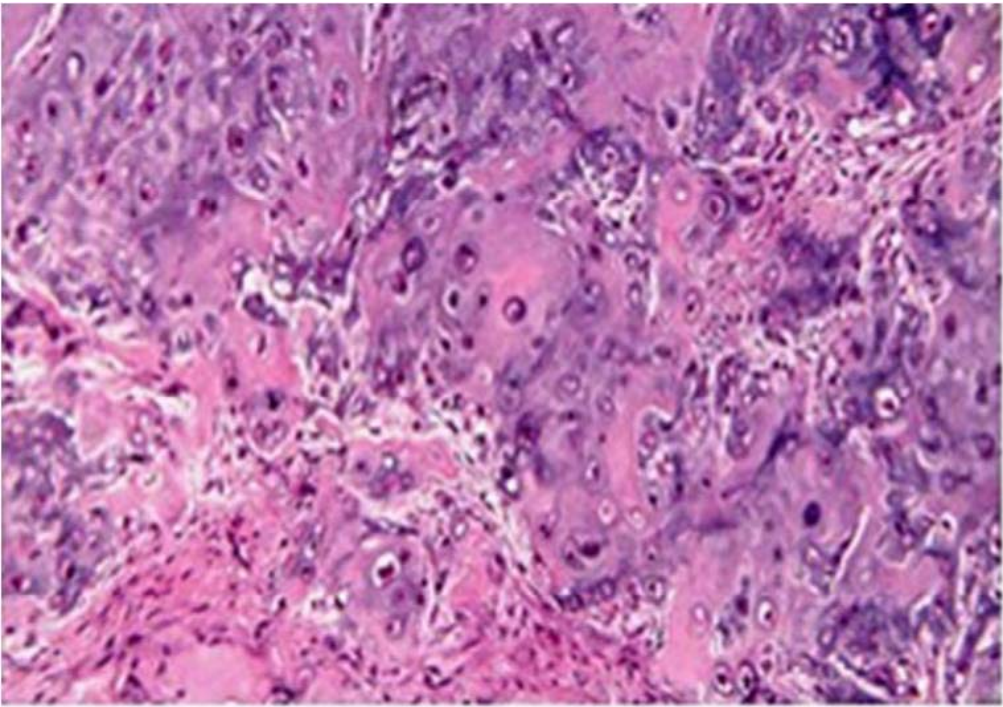

Condrosarcom



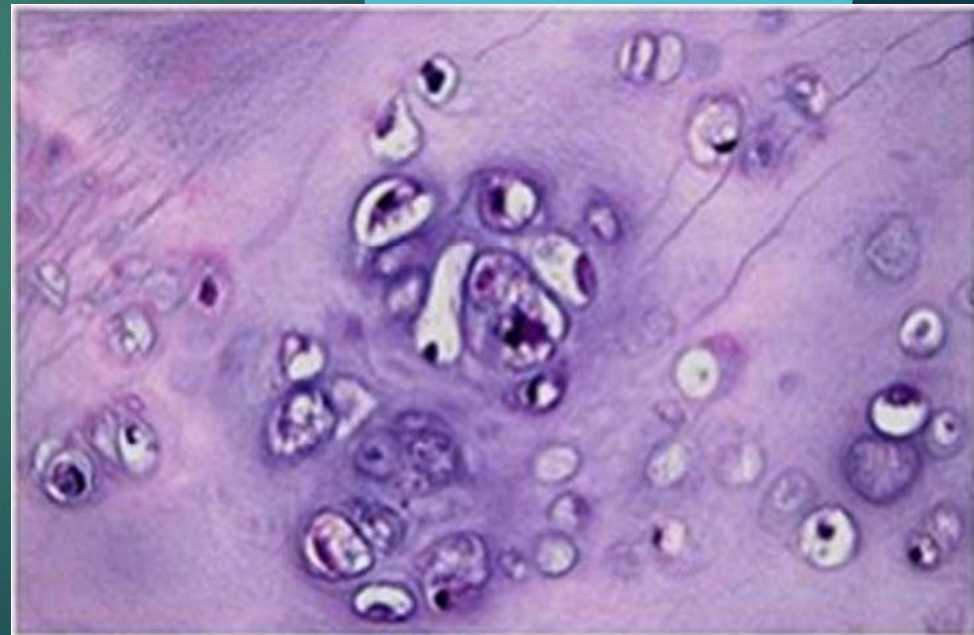

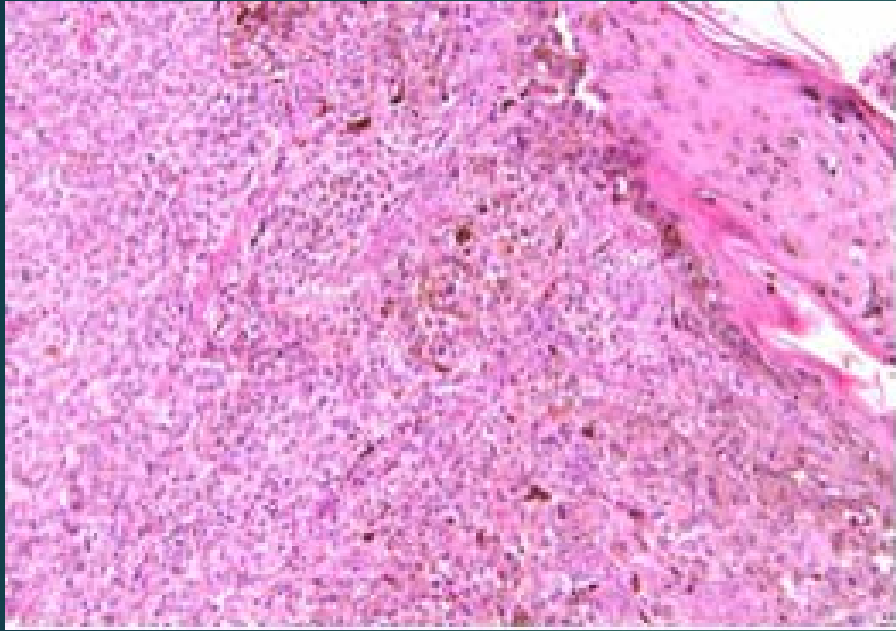

Melanom malign



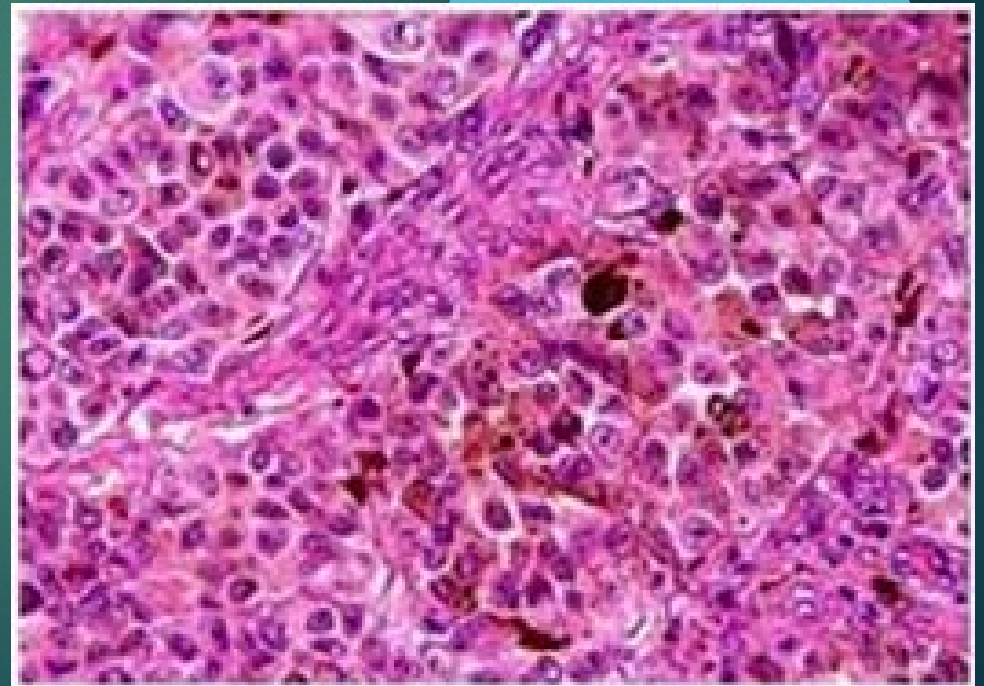

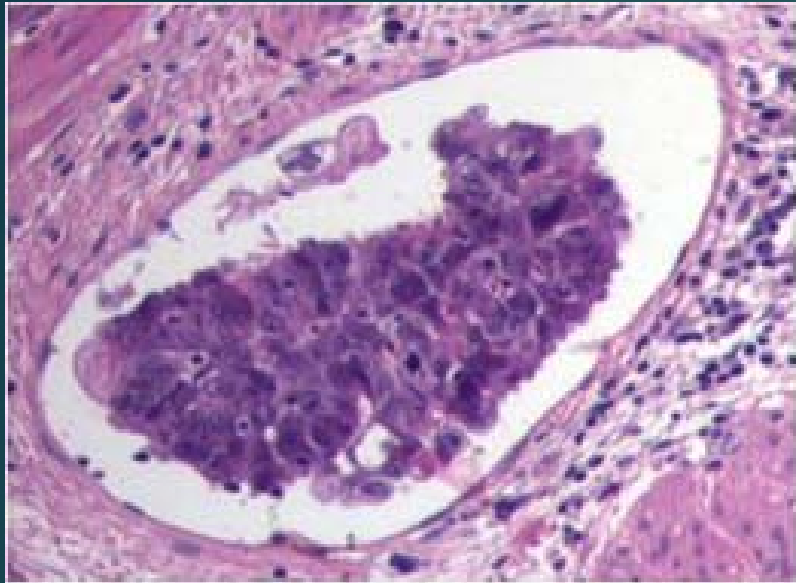

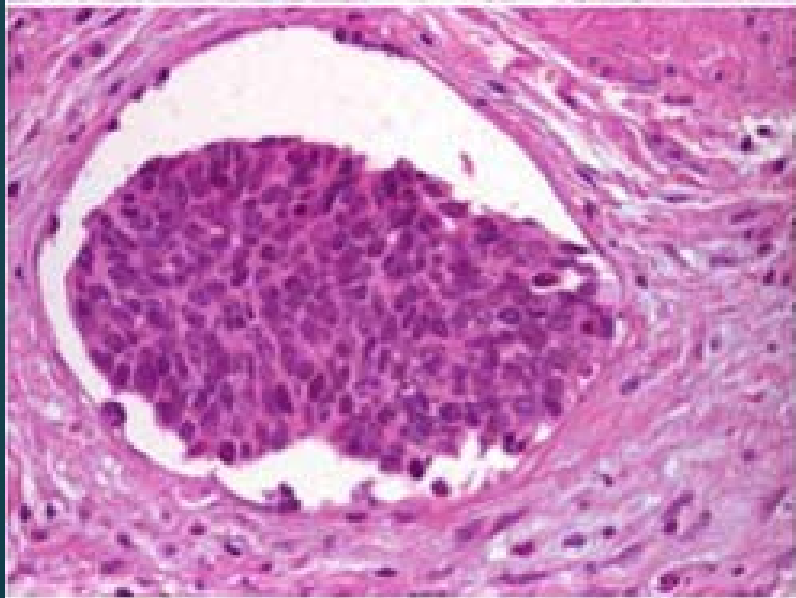

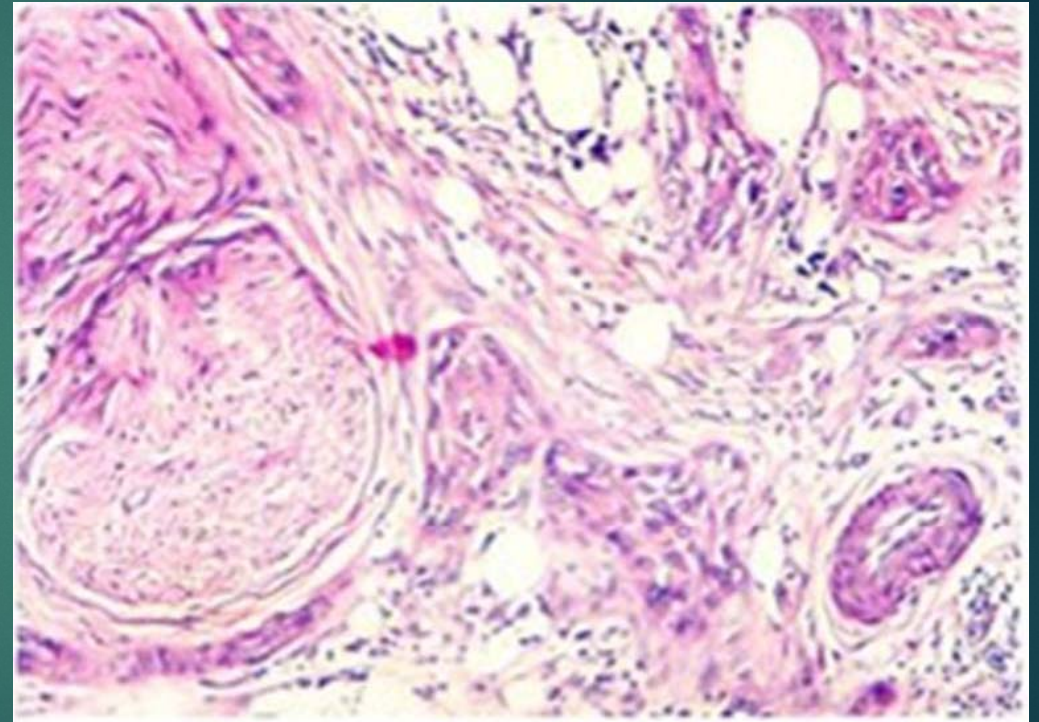

METASTAZA GANGLIONARĂ

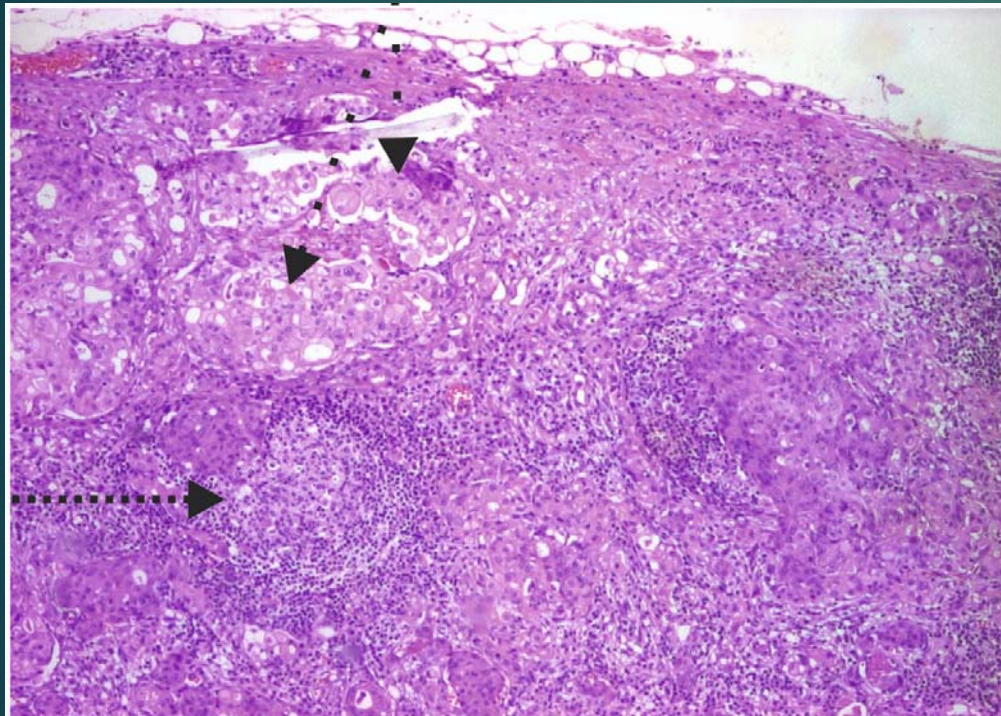

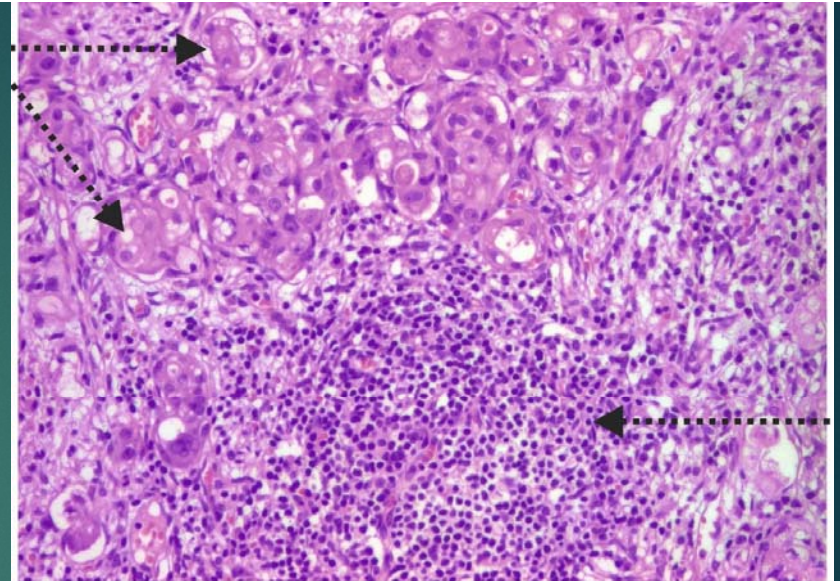

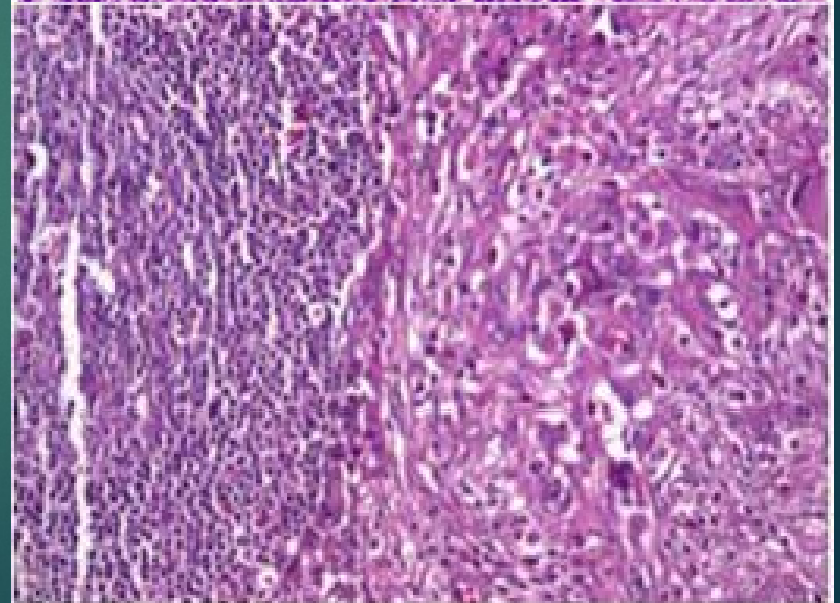

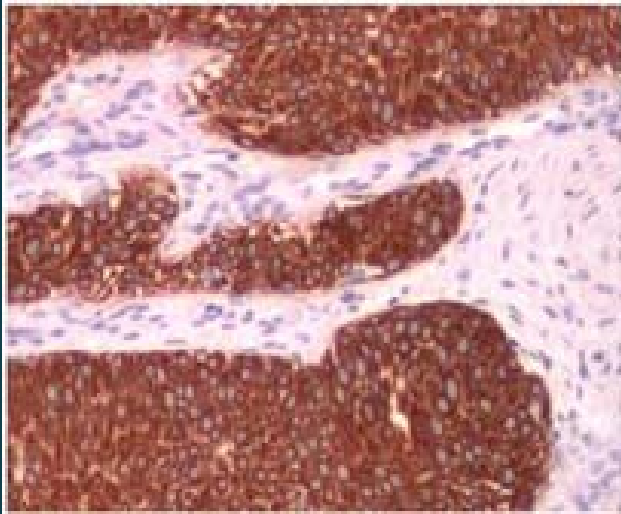

CK 5/6 CARCINOM SCUAMOS



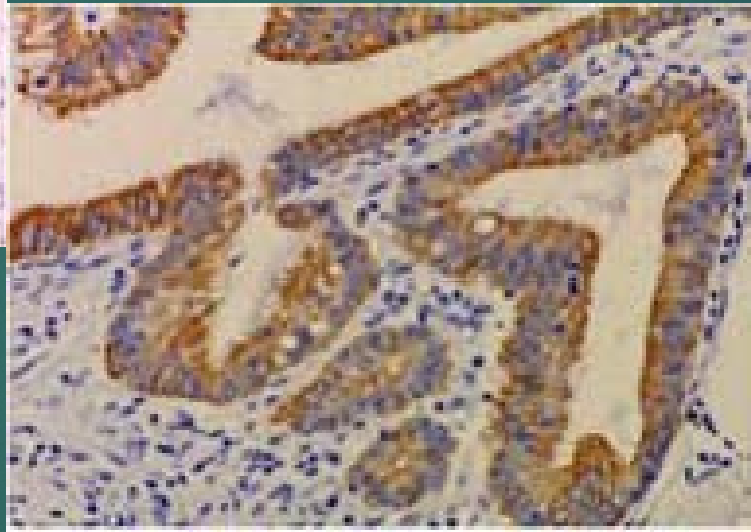

CK 20 CARCINOM COLONIC



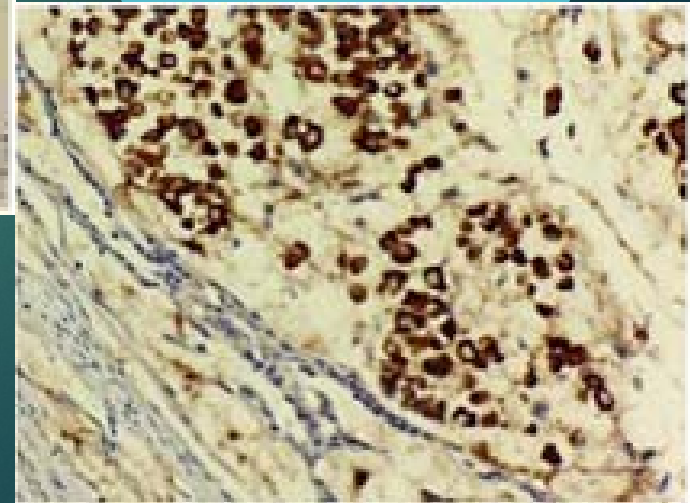

CK 20 CARCINOM COLONIC