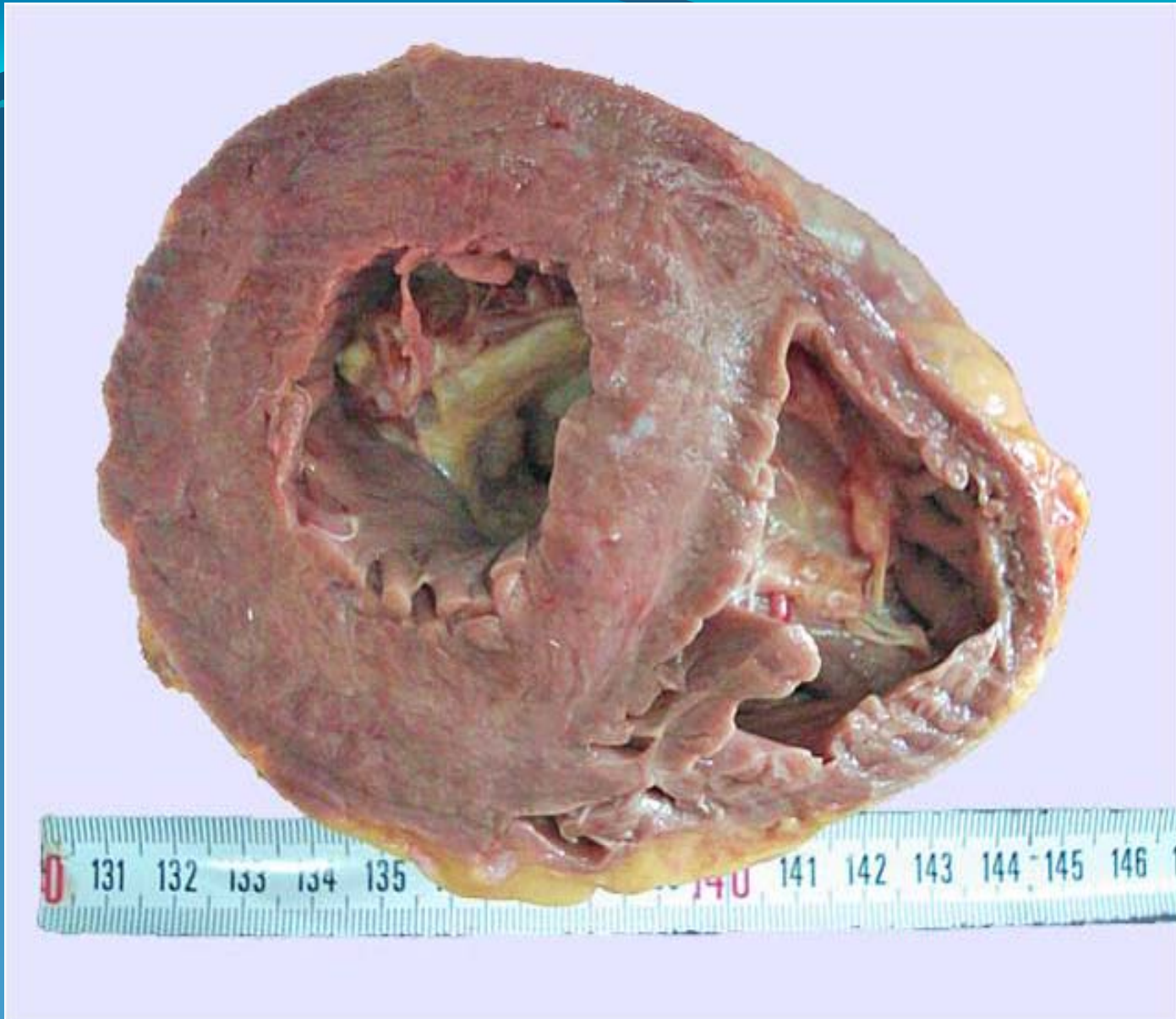
HIPERTROFIE CARDIACA CONCENTRICA, LIPOMATOZA



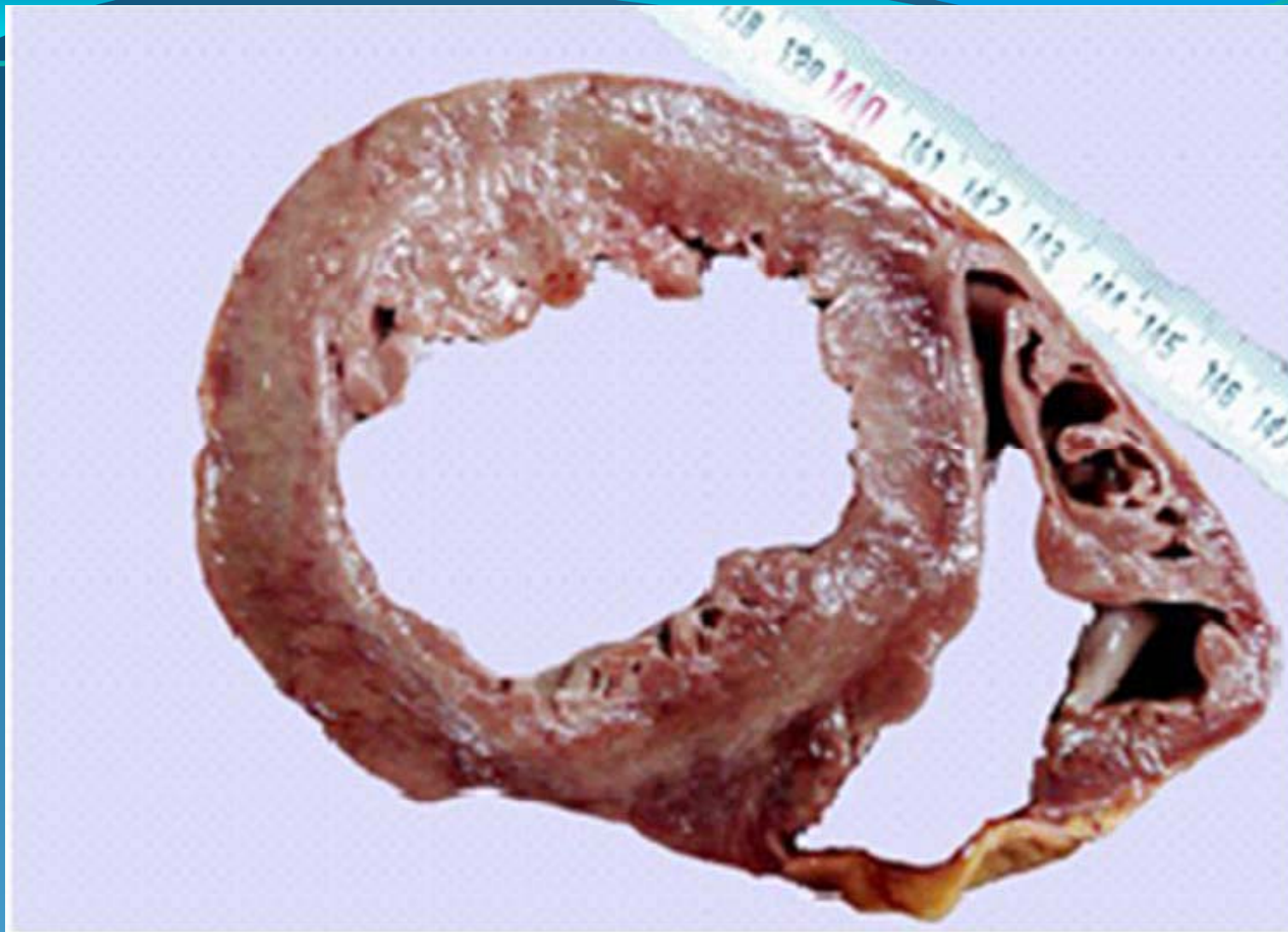

HIPERTROFIE CARDIACA EXCENTRICA



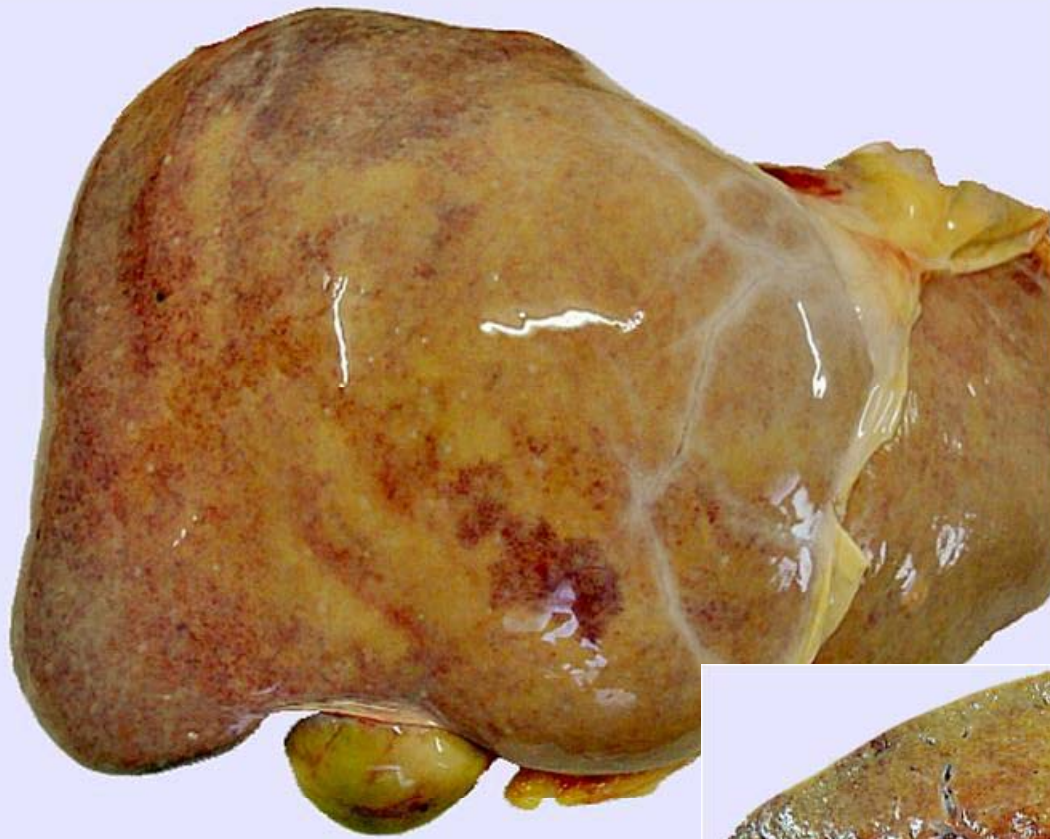

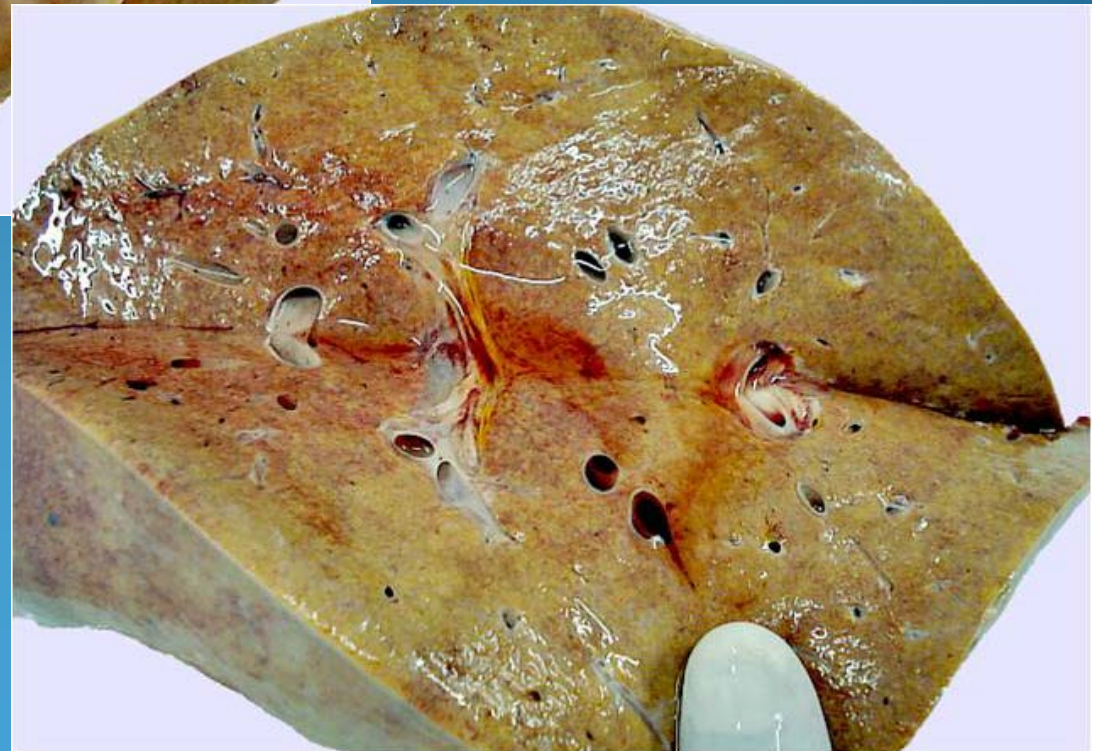

**STEATOZA HEPATICA
DIFUZA**



**STEATOZA HEPATICA CENTRO /
MEDILOBULARA**



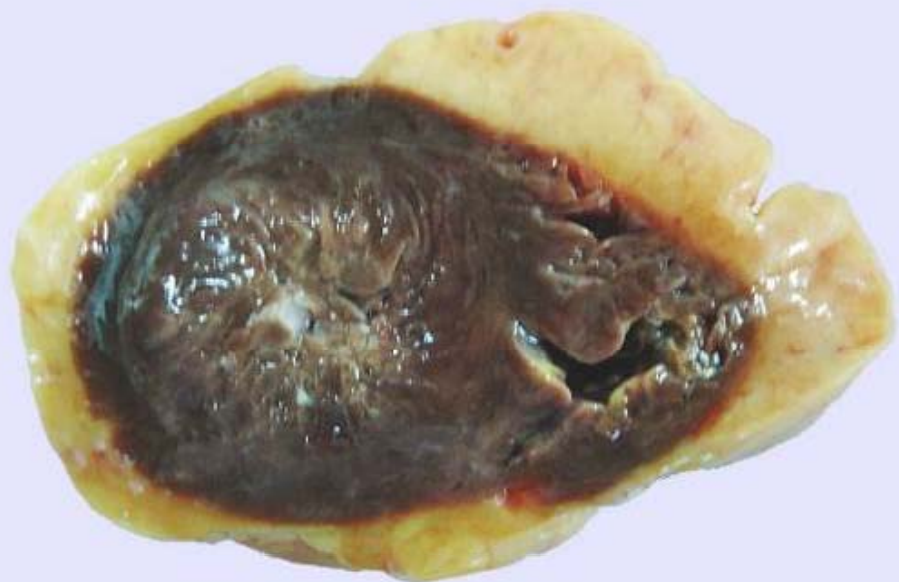

LIPOMATOZA CARDIACA

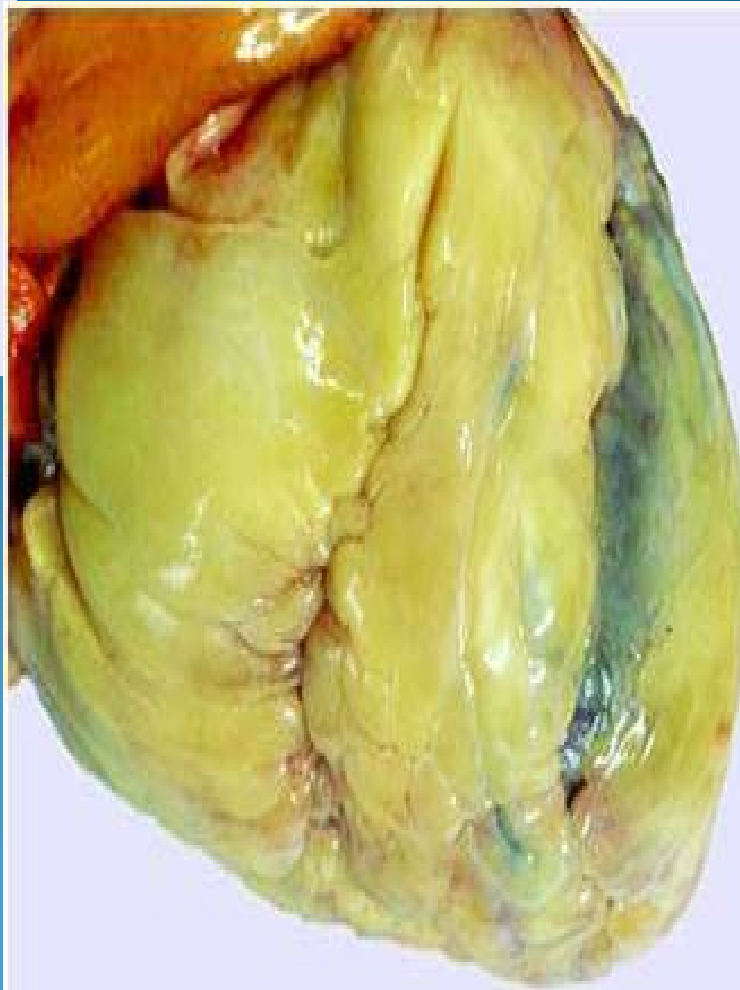

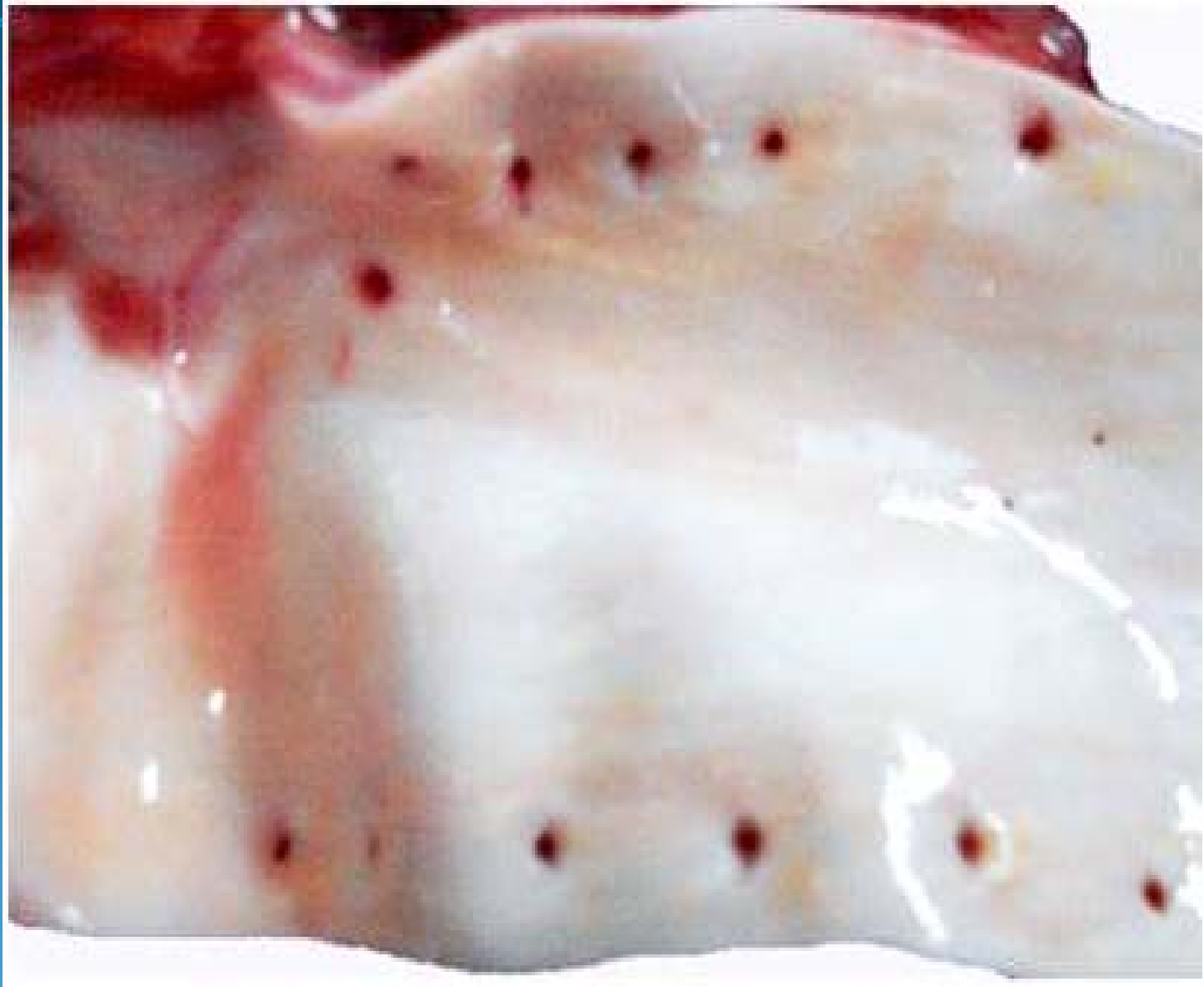

STRIA LIPIDICA - AORTA



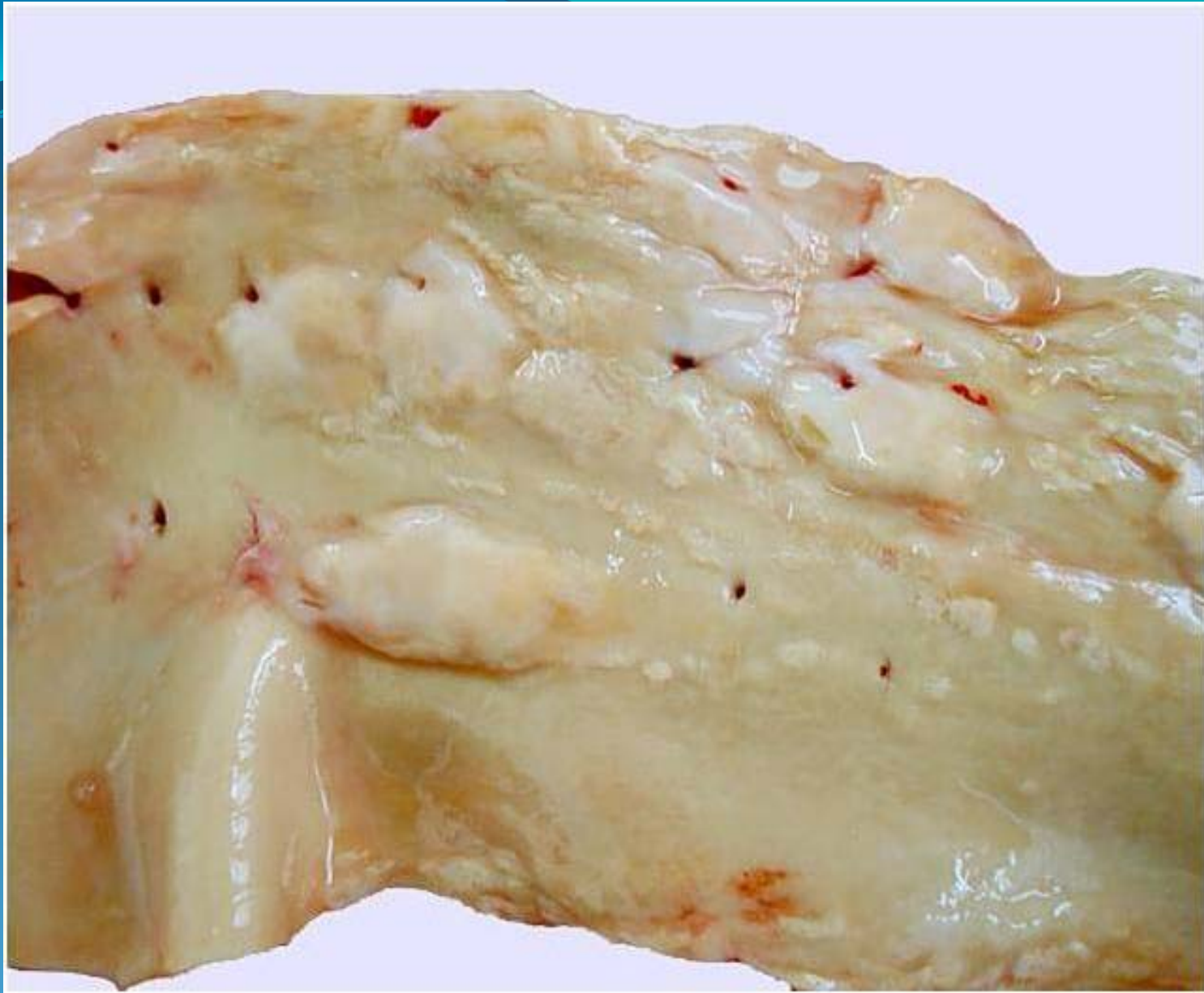

PLACI DE ATEROM SI STRIA LIPIDICA - AORTA



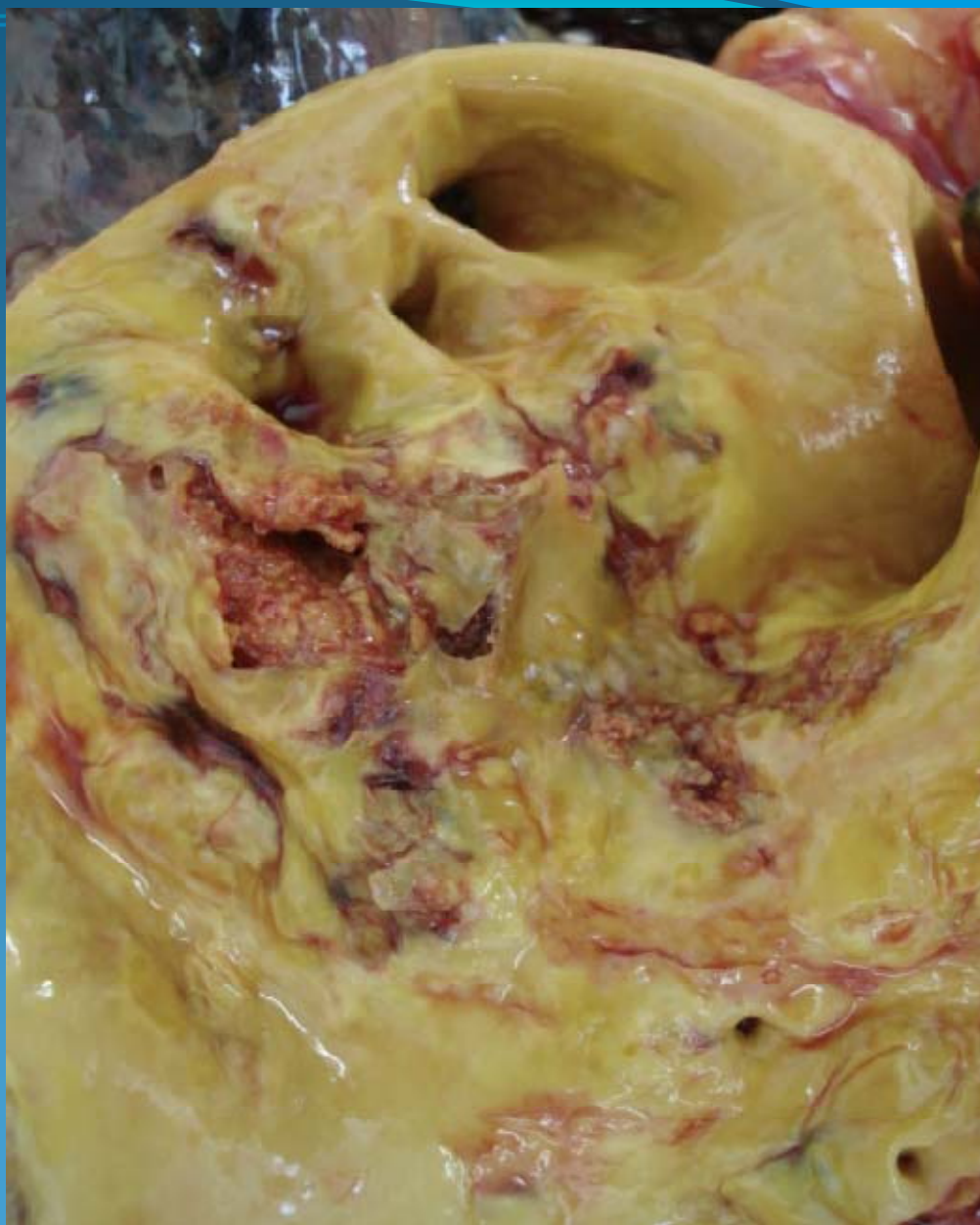

PLACI DE ATEROM ULCERATE- AORTA



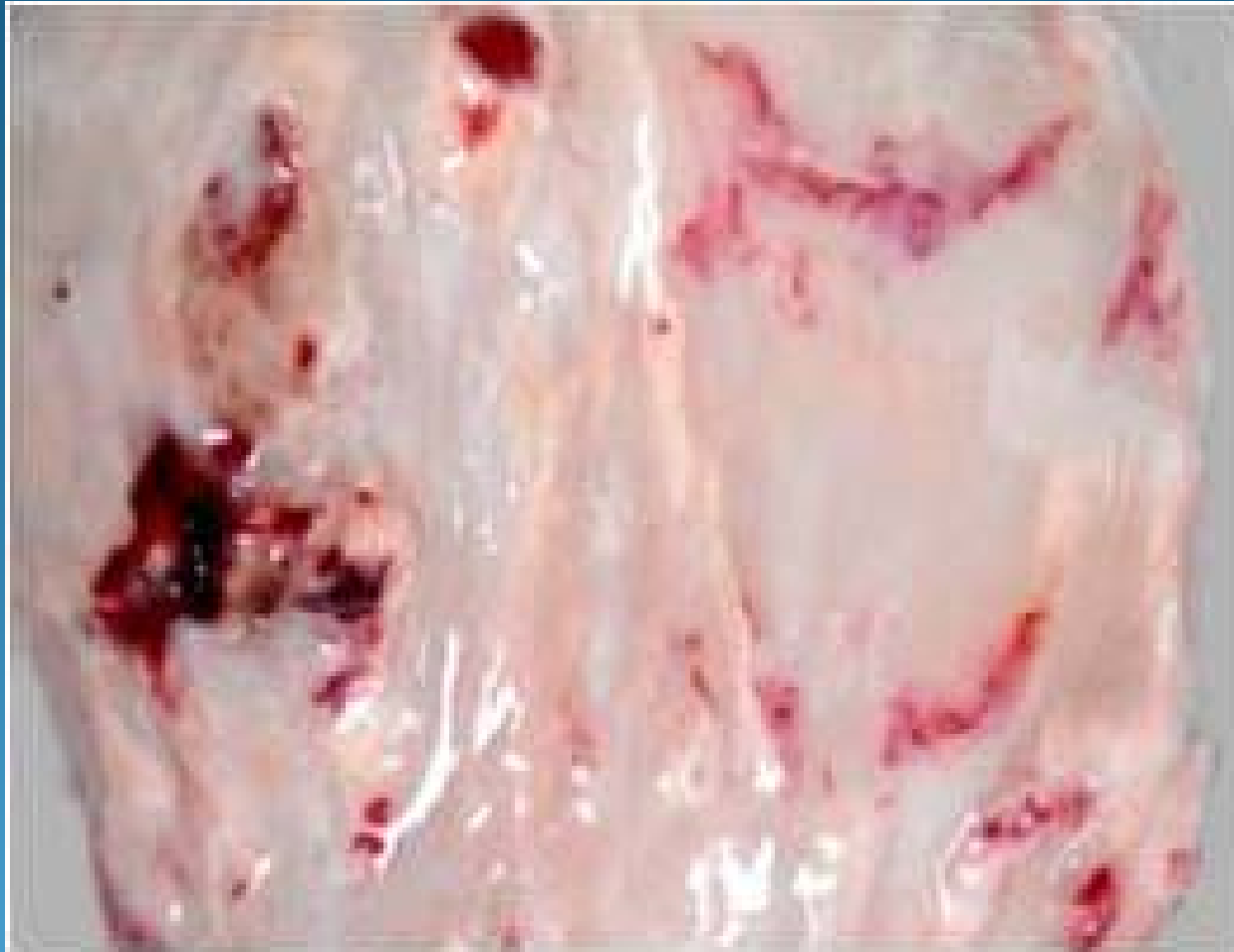

PLACI DE ATEROM ULCERATE- AORTA



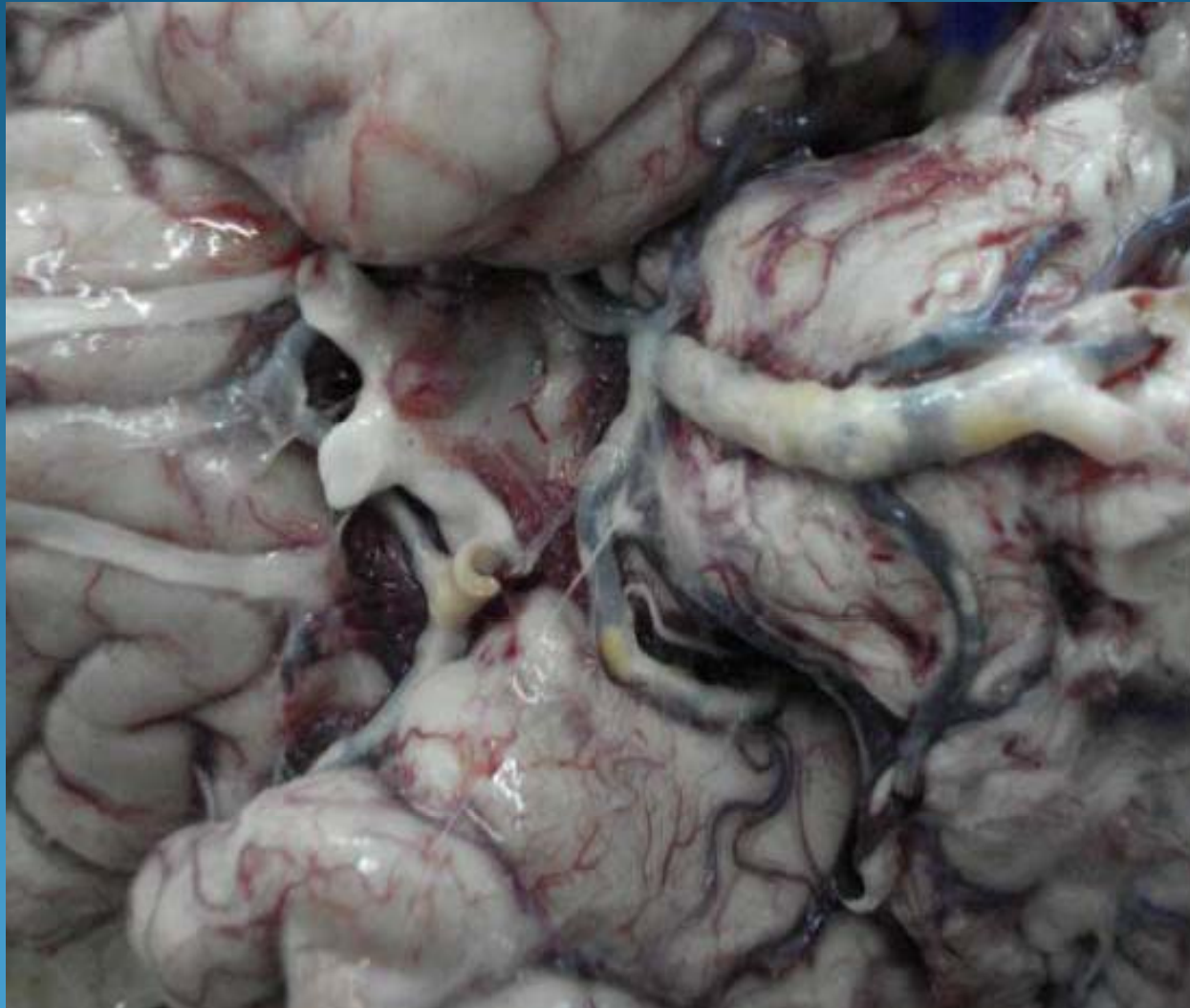

PLACI DE ATEROM – A. BAZILARE



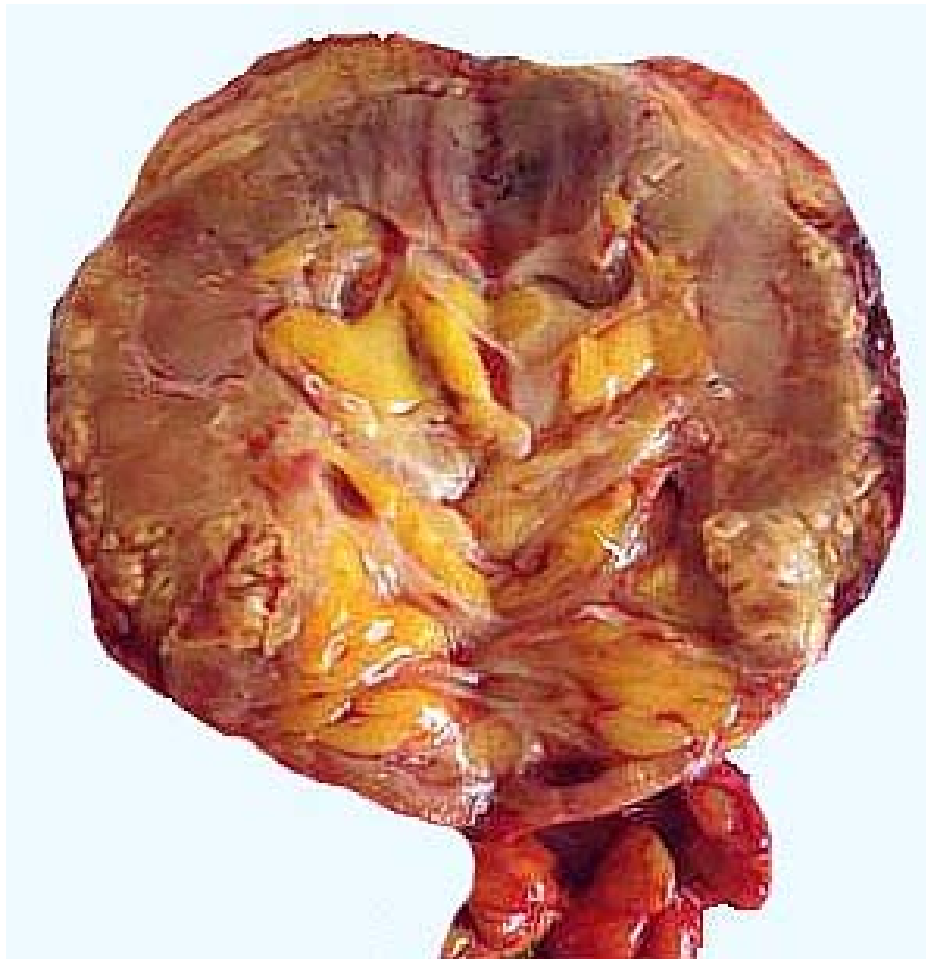

NEFROPATIA URATICA

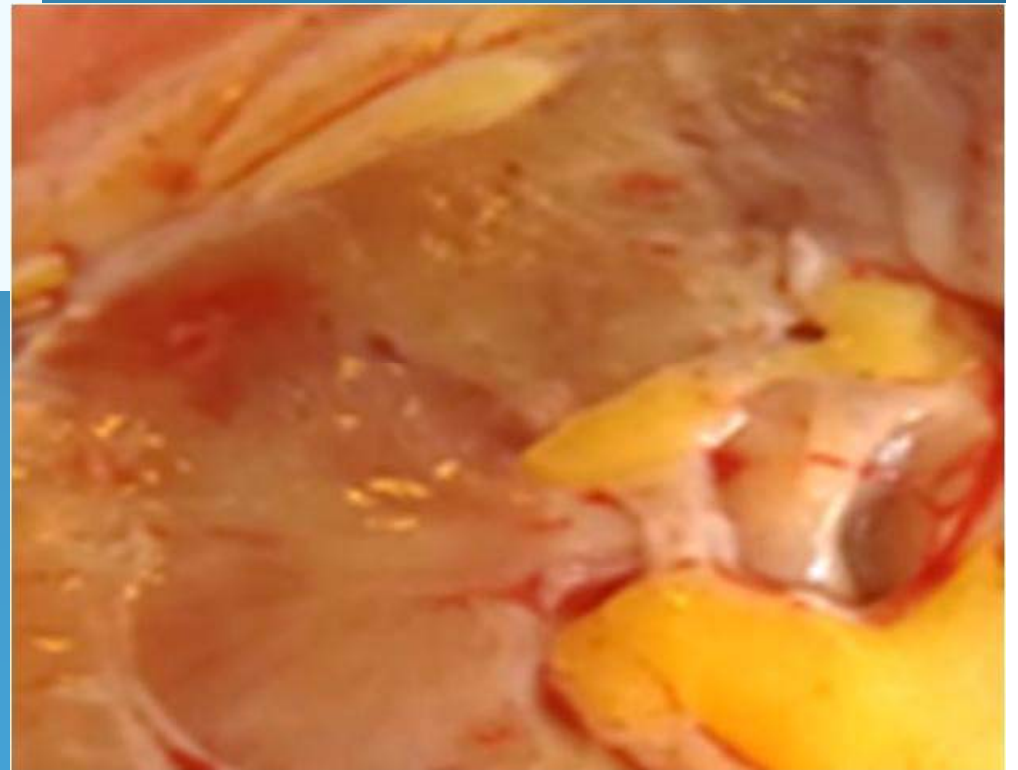

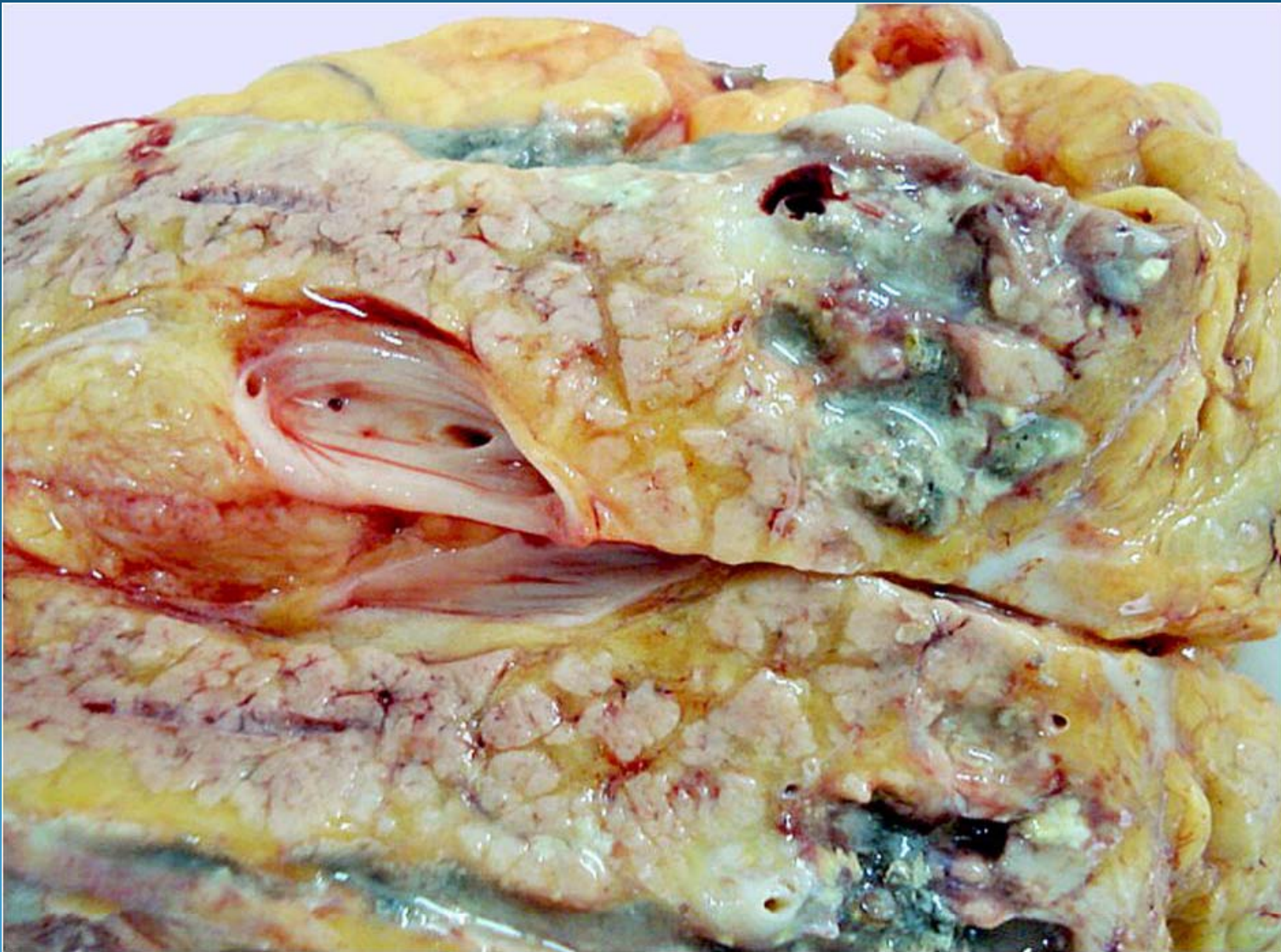

CITOSTEATONECROZA PANCREATICA



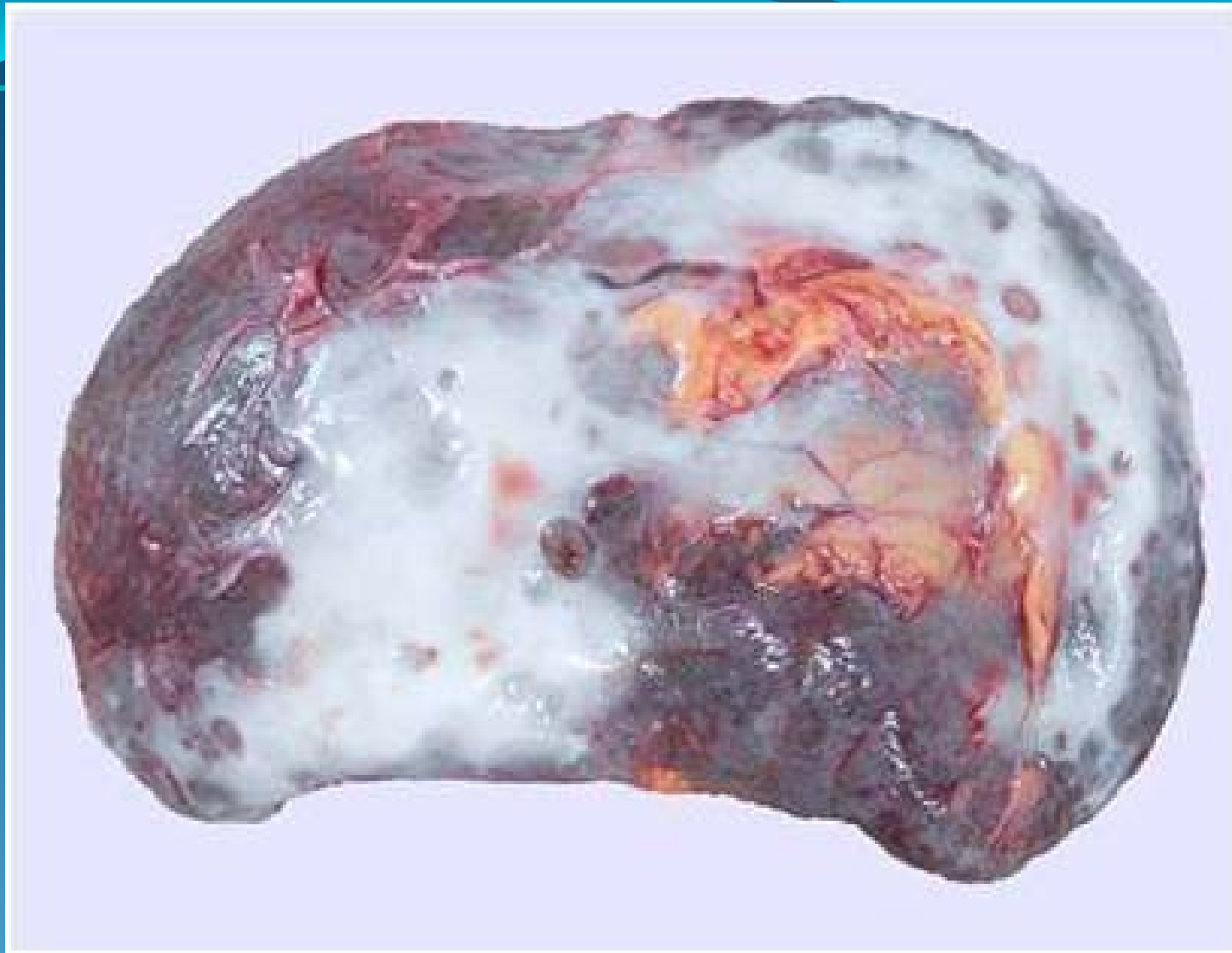

HALINOZA CAPSULEI SPLENICE



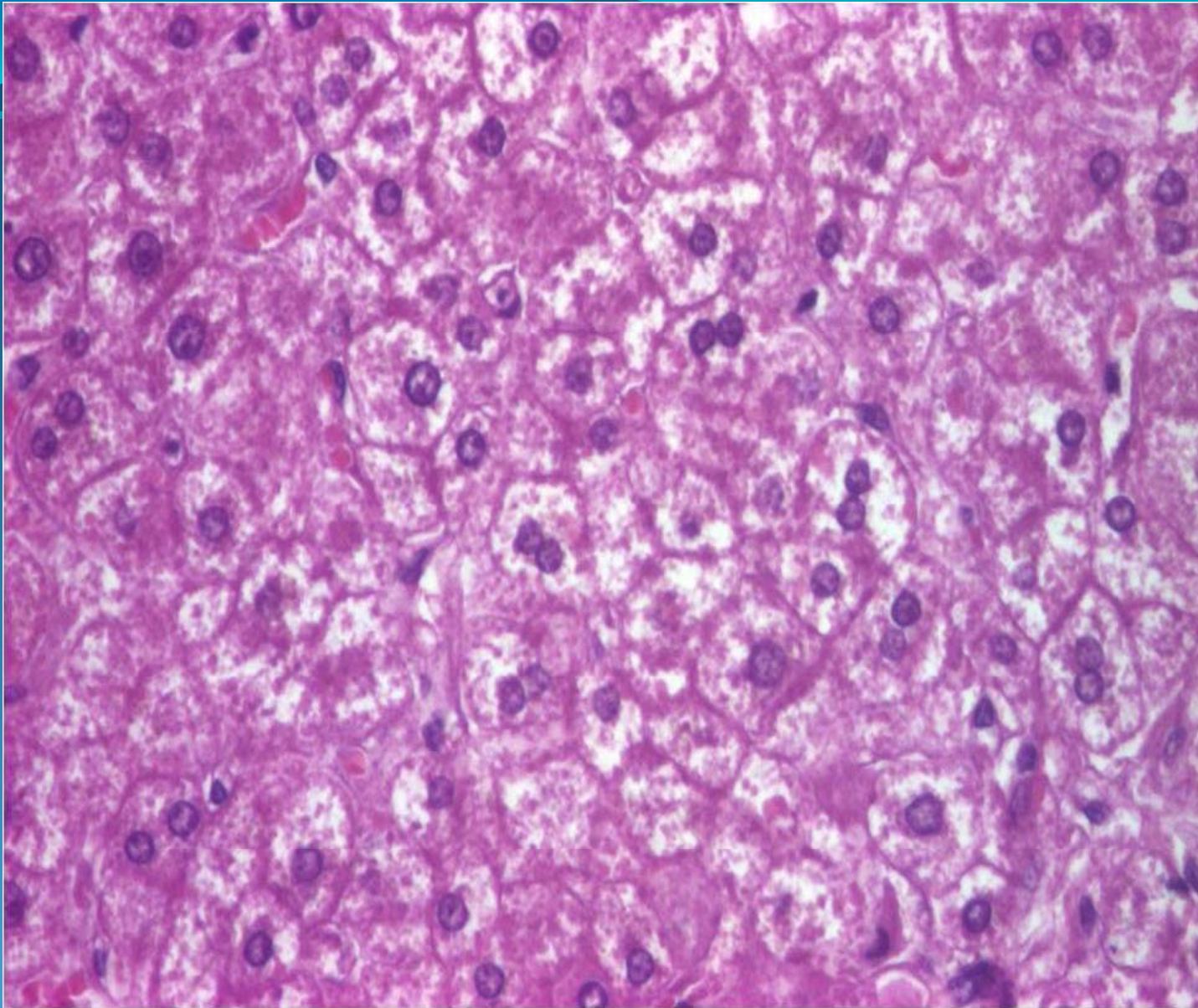

DEGENERESCENTA HIDROPICA - FICAT



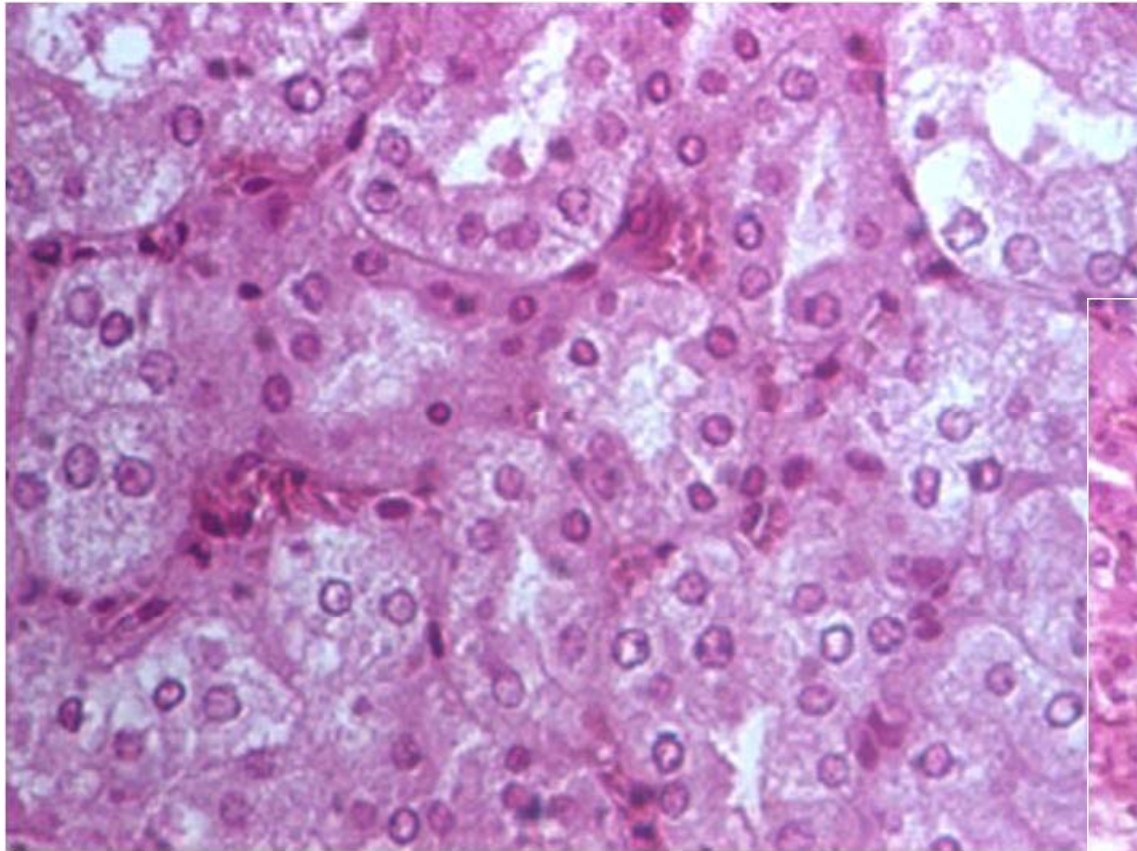

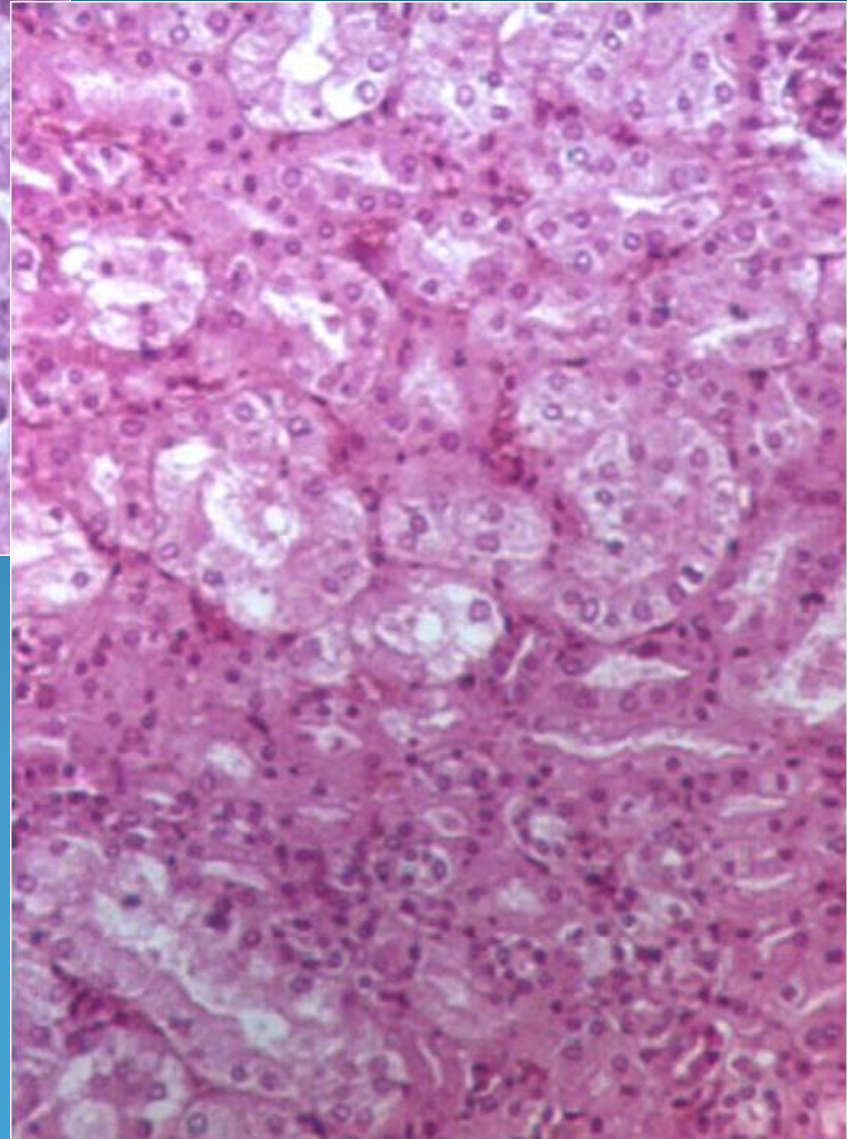

DEGENERESCENTA HIDROPICA - RINICHI

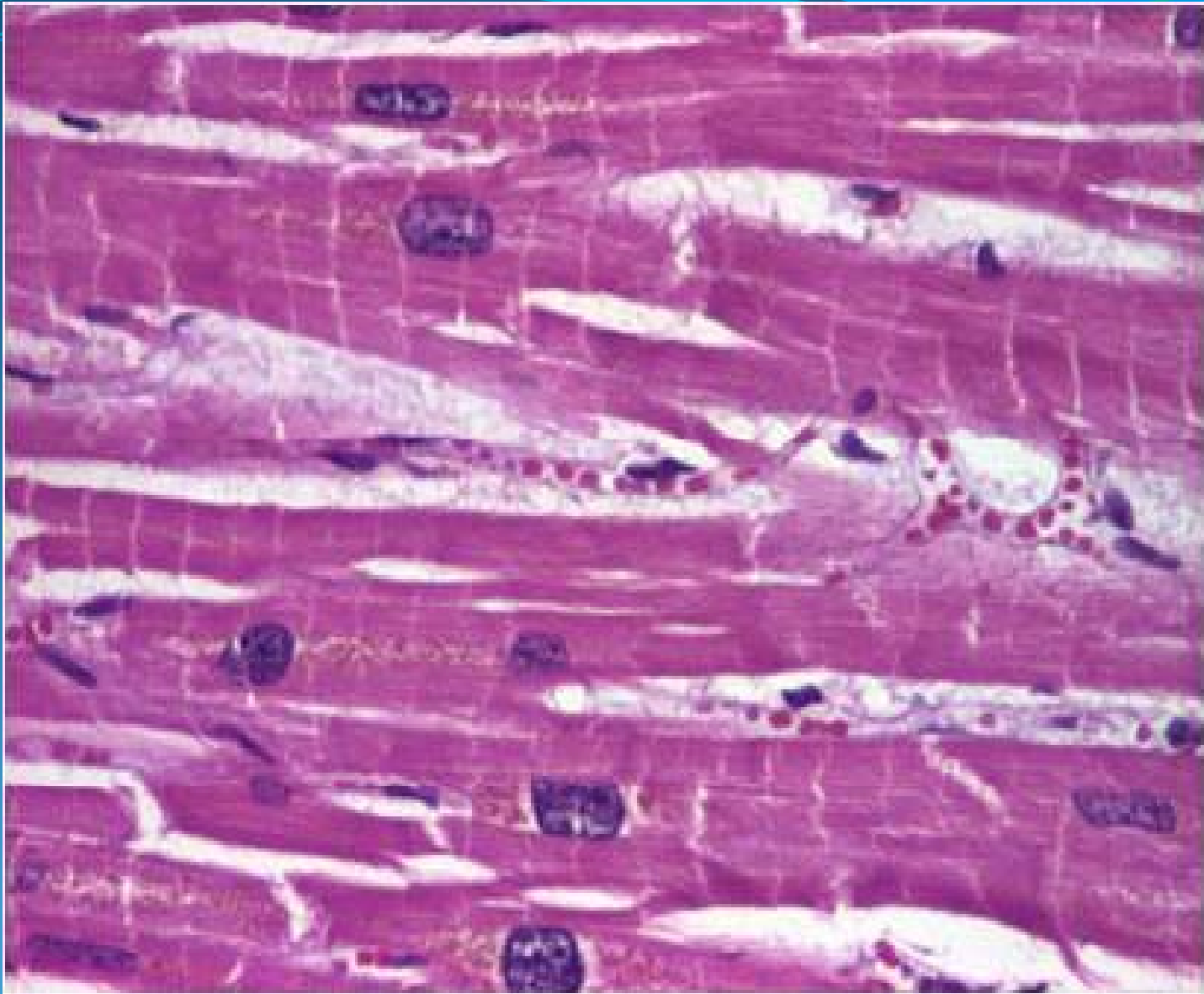

HIPERTROFIA MIOCARDOCITELOR

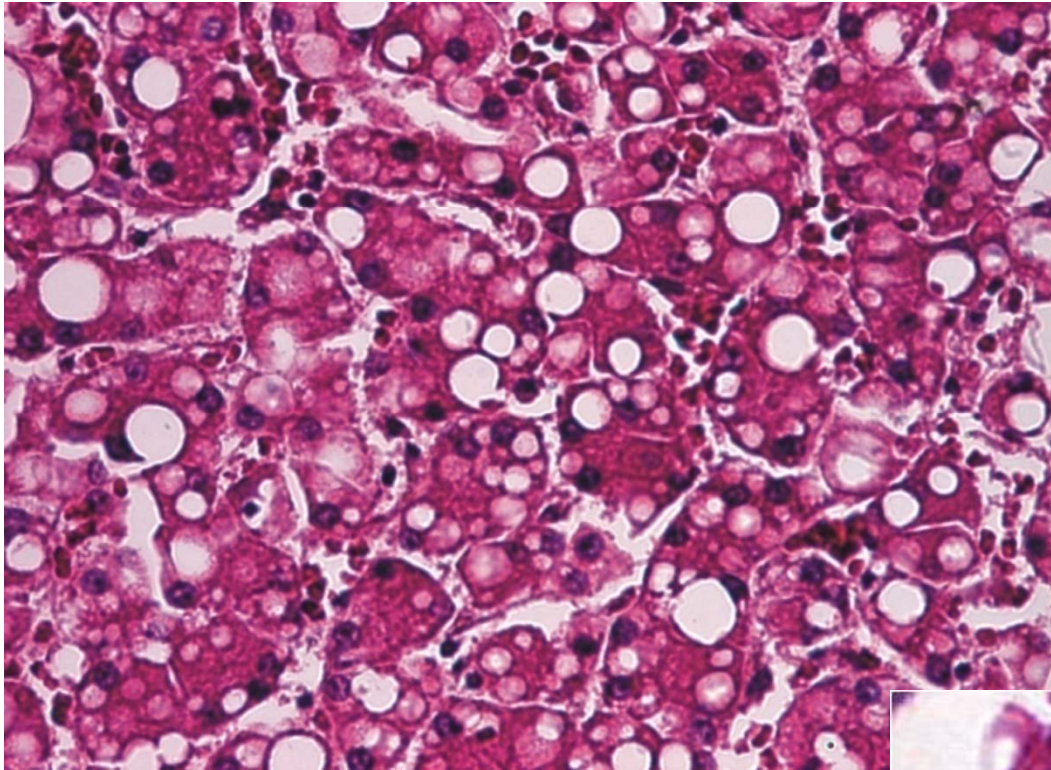

STEATOZA HEPATICA



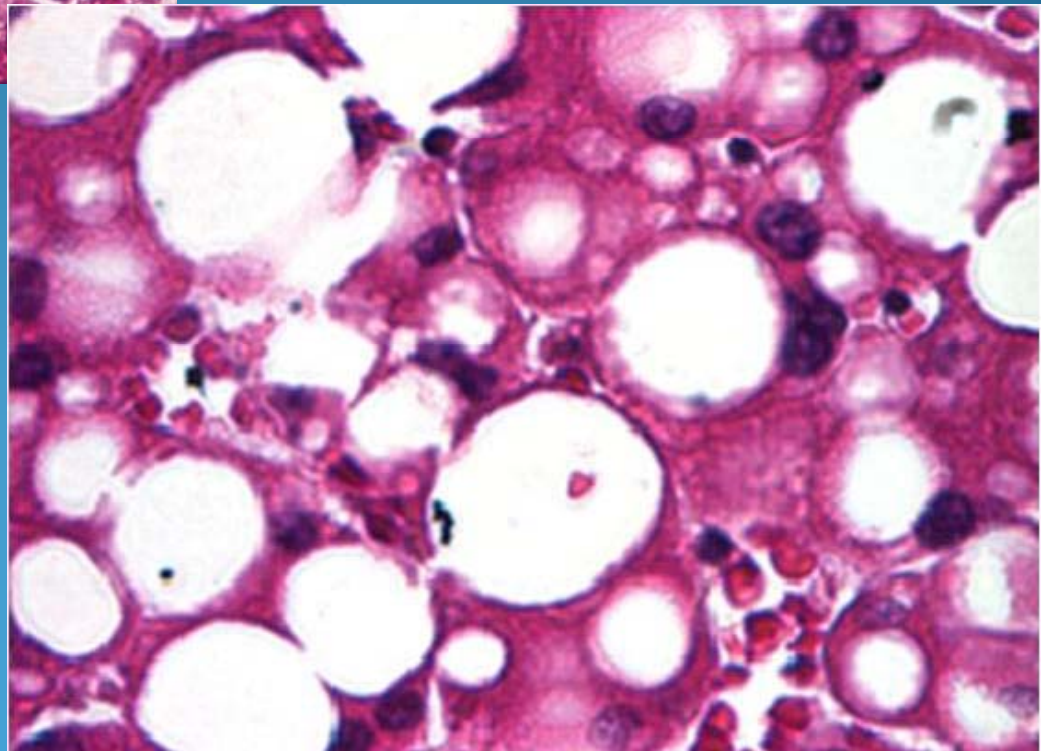

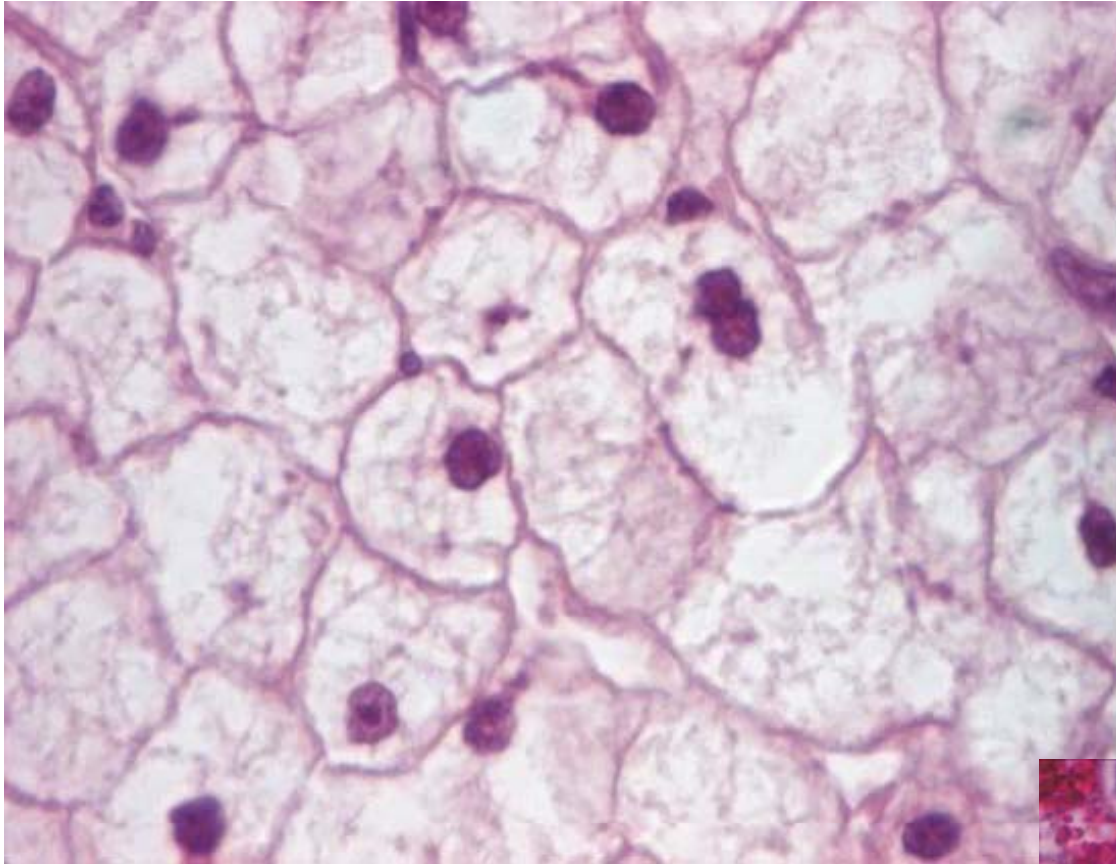

GLICOGENOZA HEPATICA





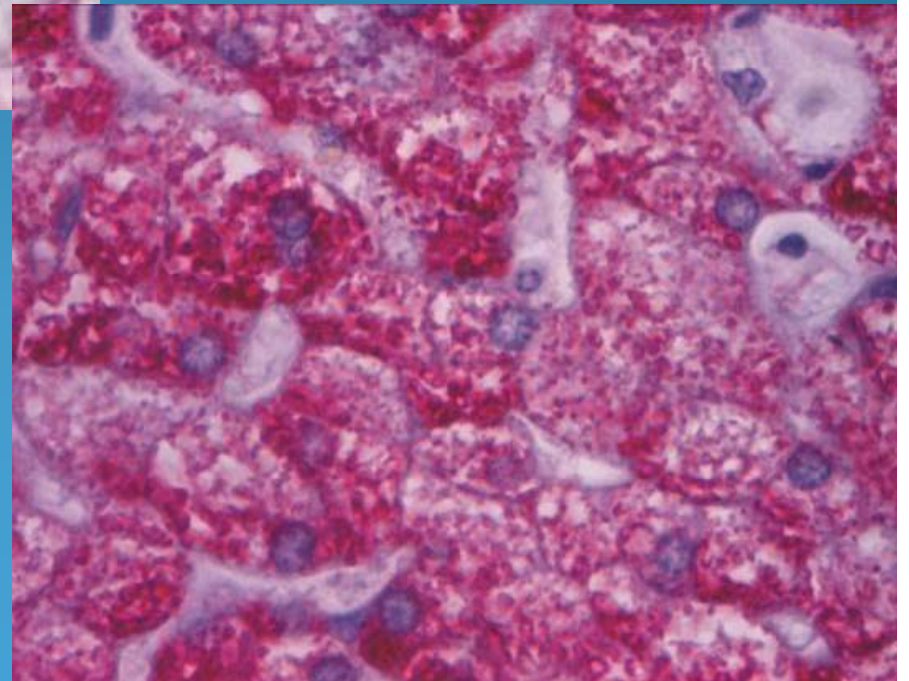

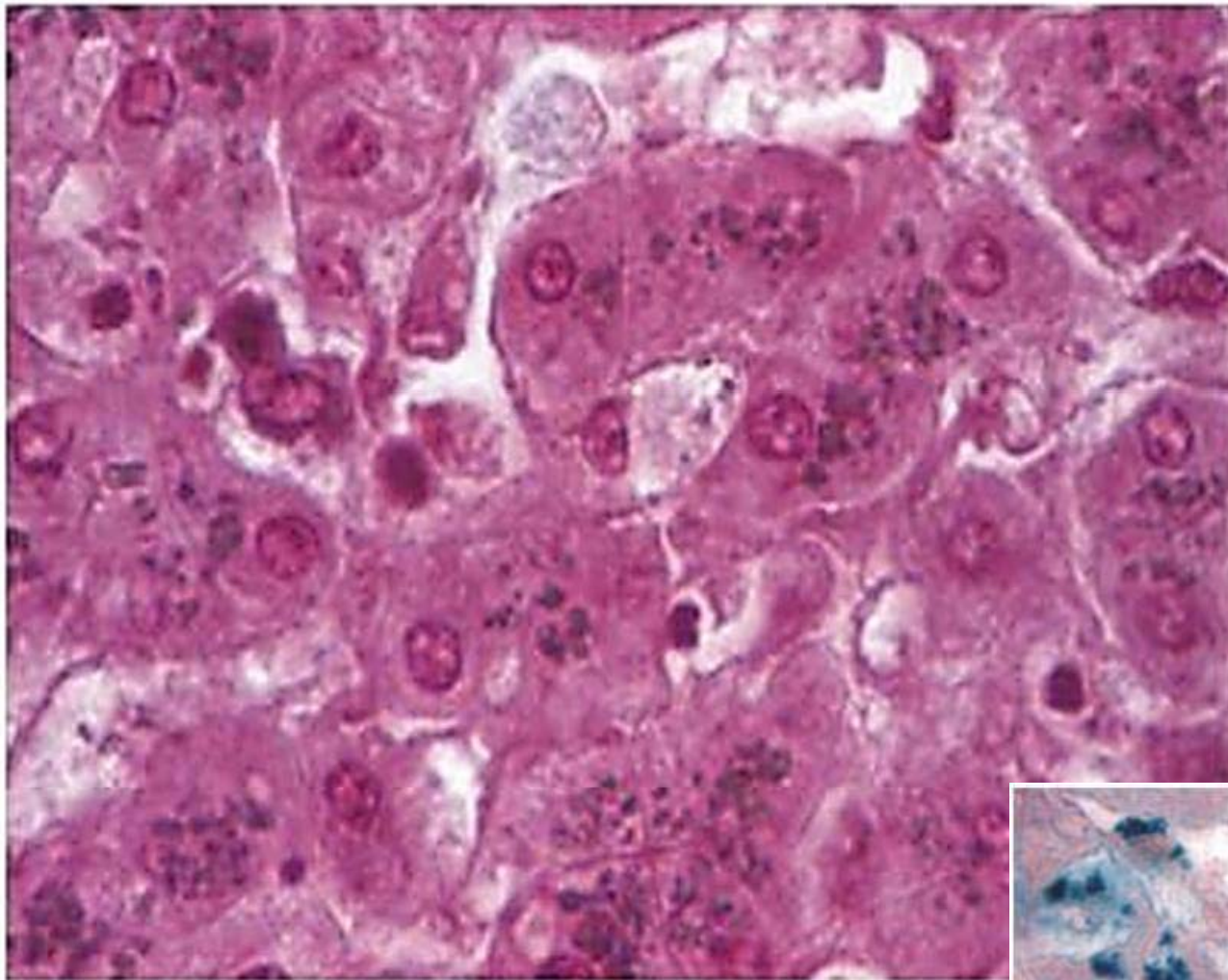

HEMOCROMATOZA





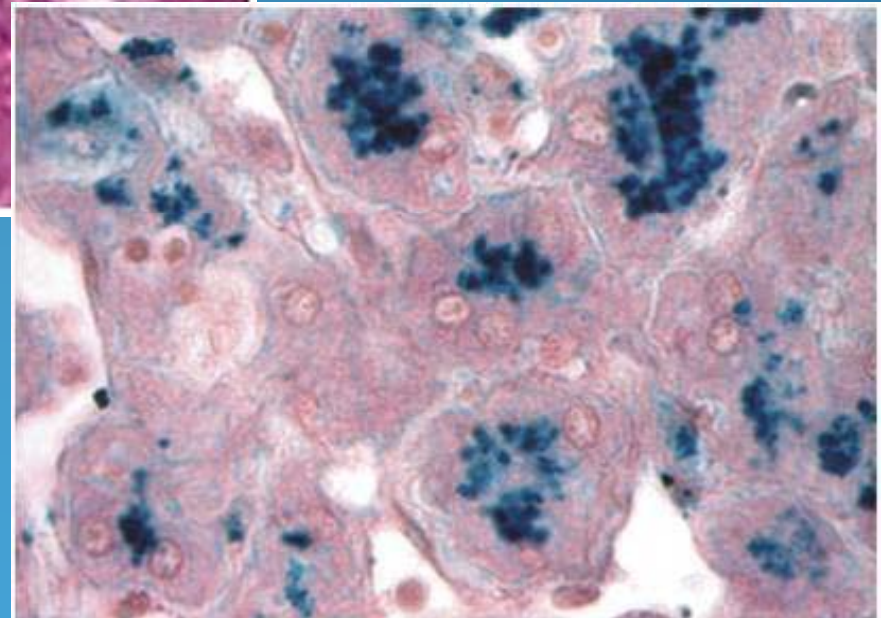

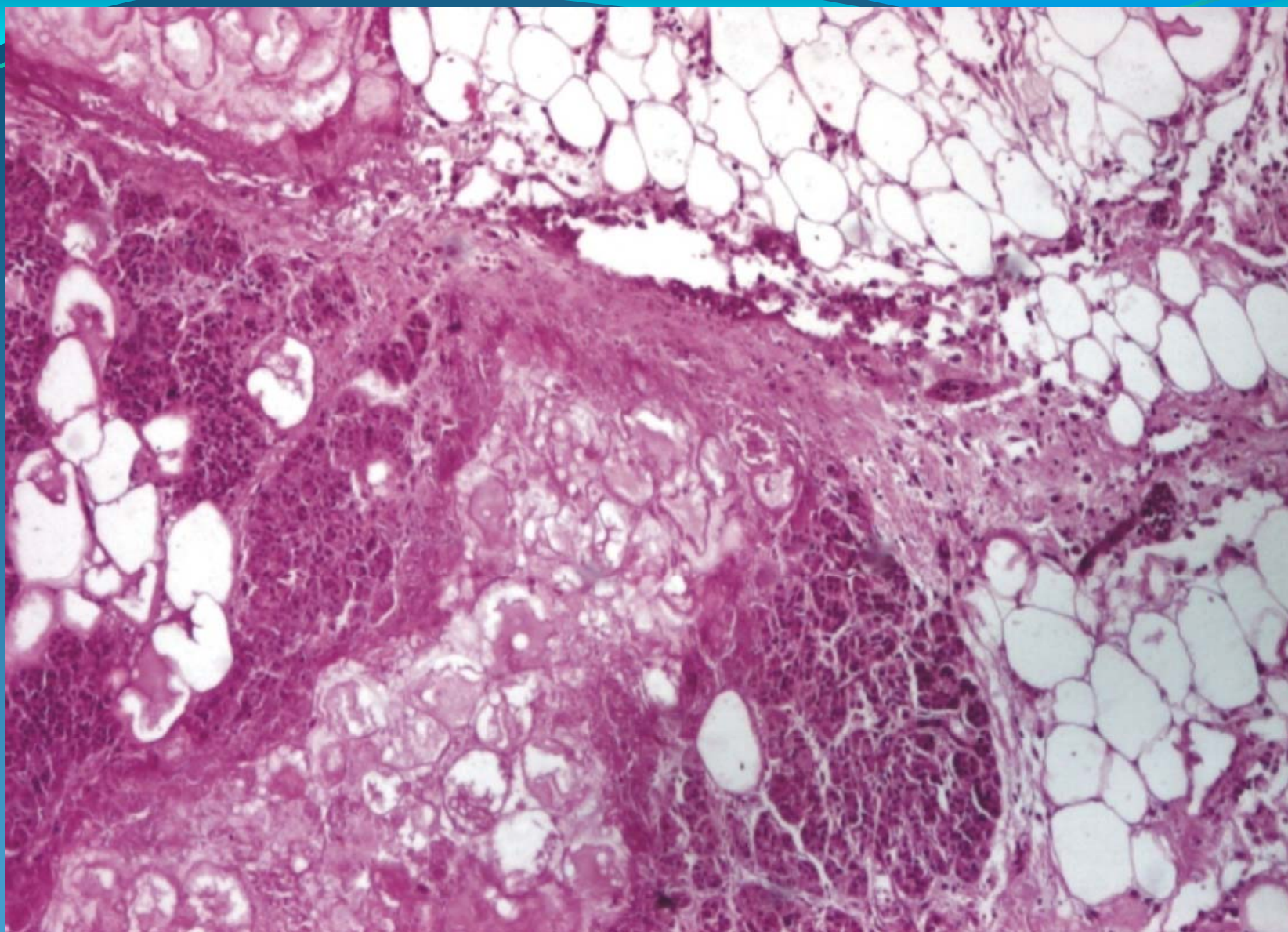

CITOSTEATONECROZA PANCREATICA



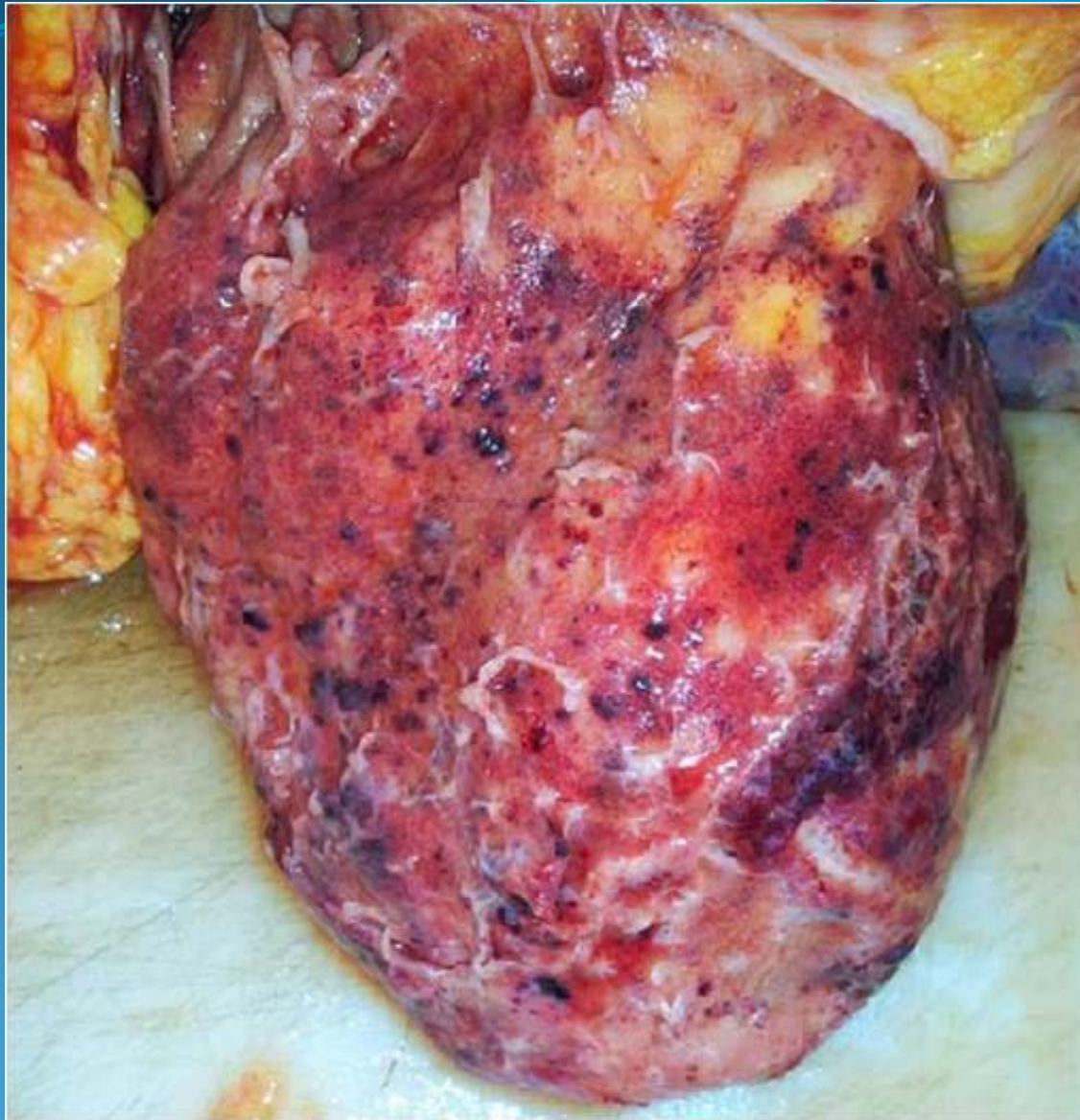

PERICARDITA FIBRINOASA



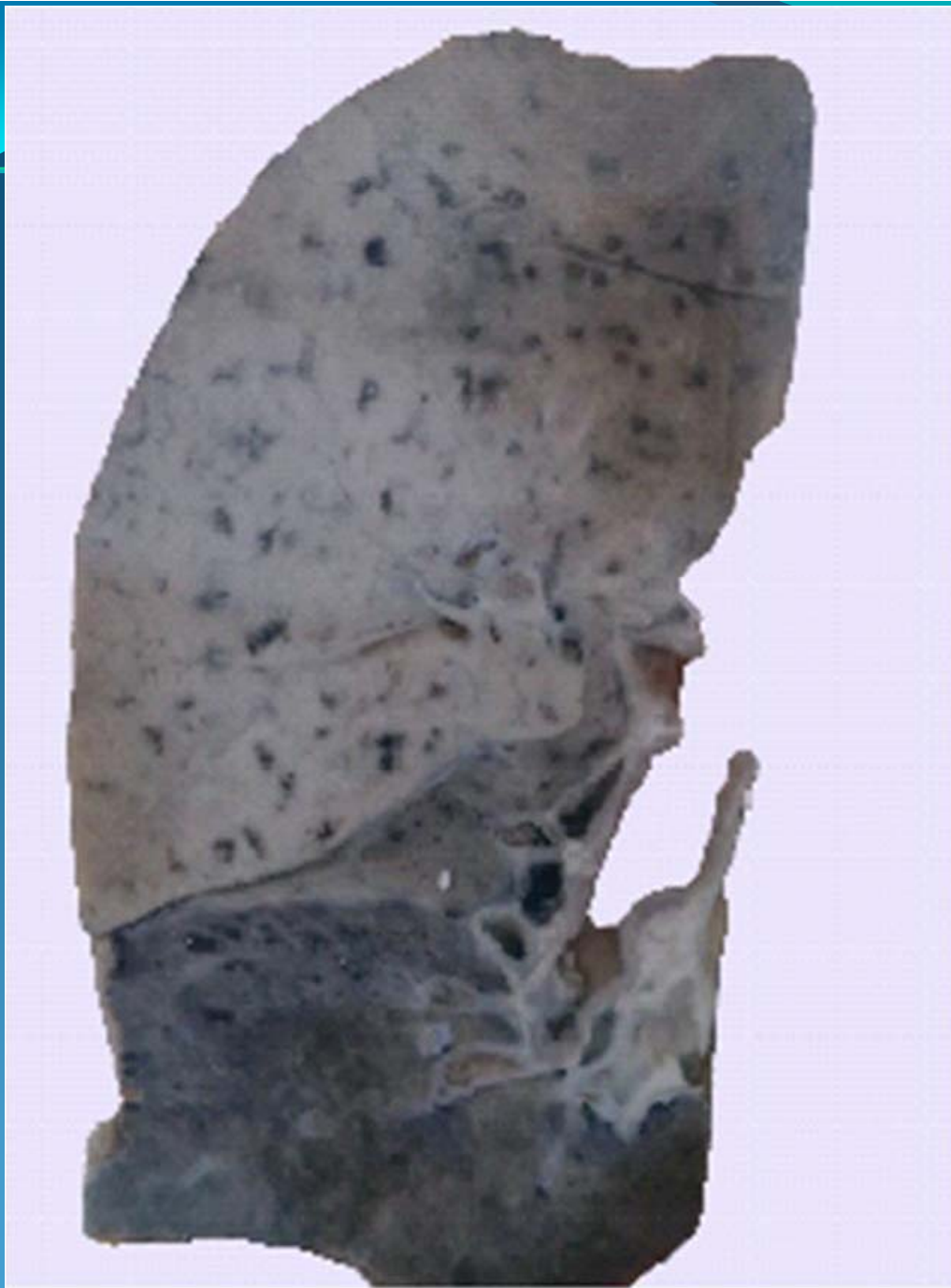

**PNEUMONIA FRANCA LOBARA,
FAZA DE HEPATIZATIE CENUSIE**



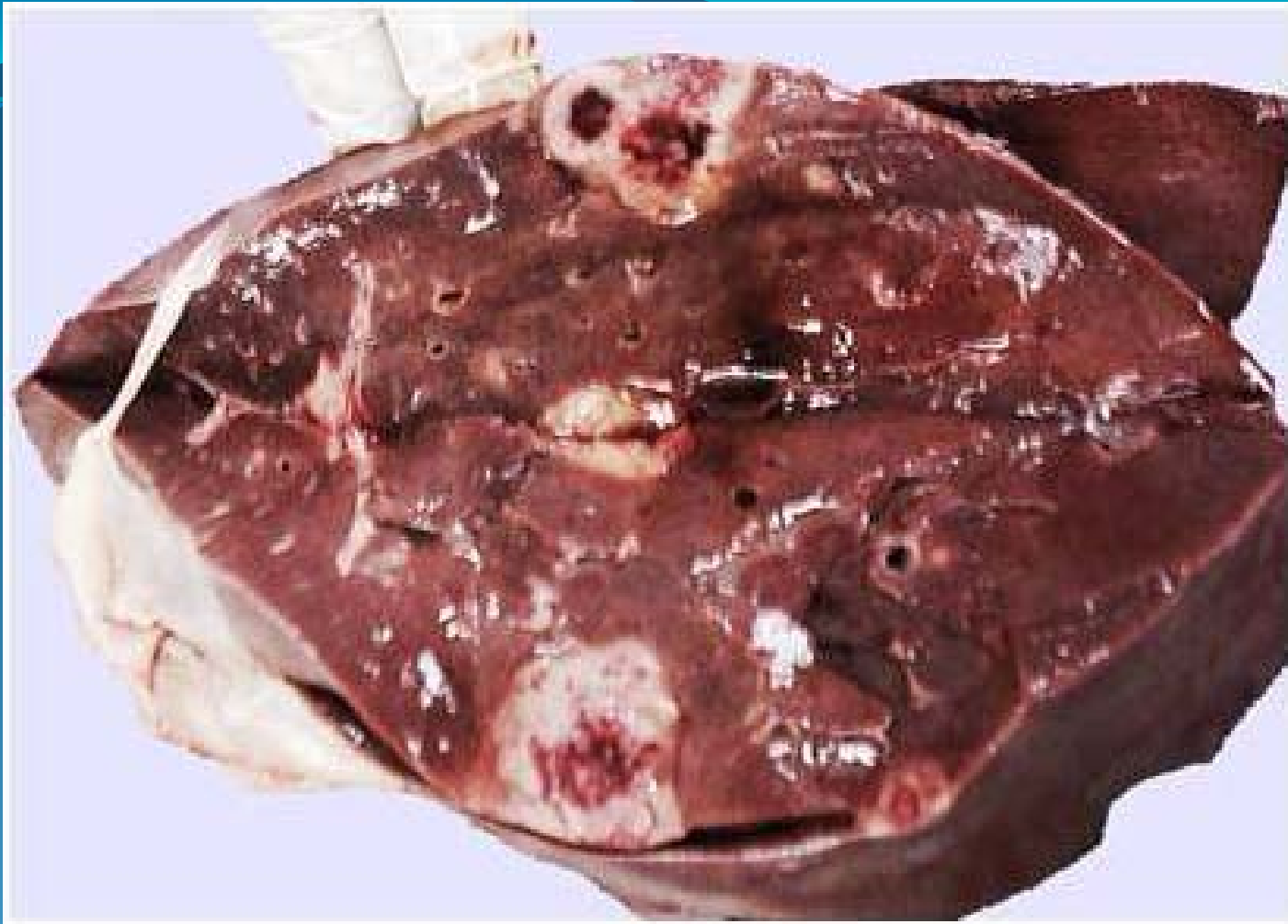

ABCESE HEPATICE



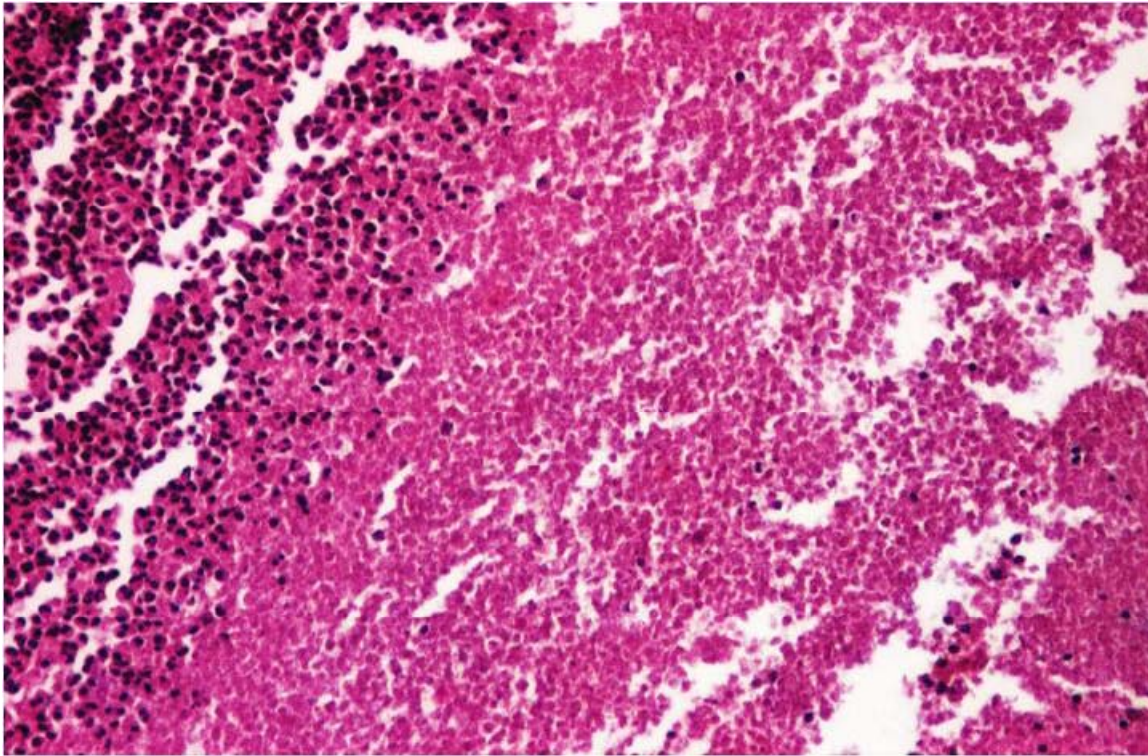

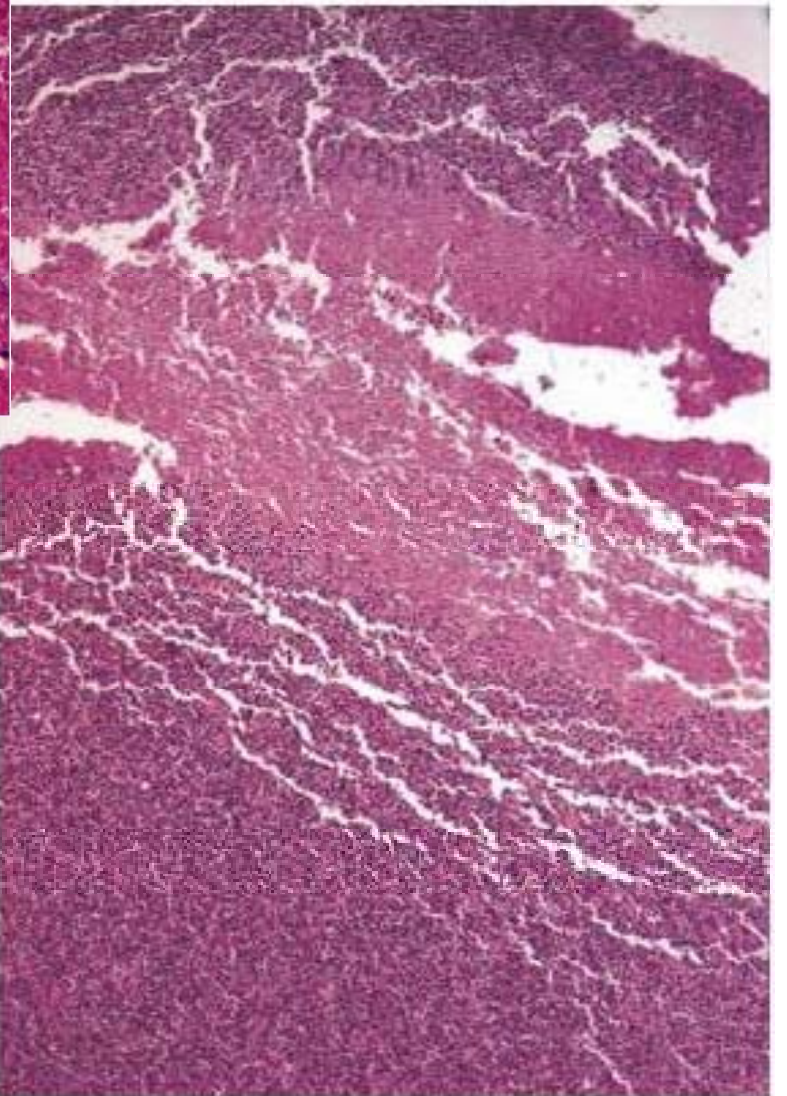

ABCES



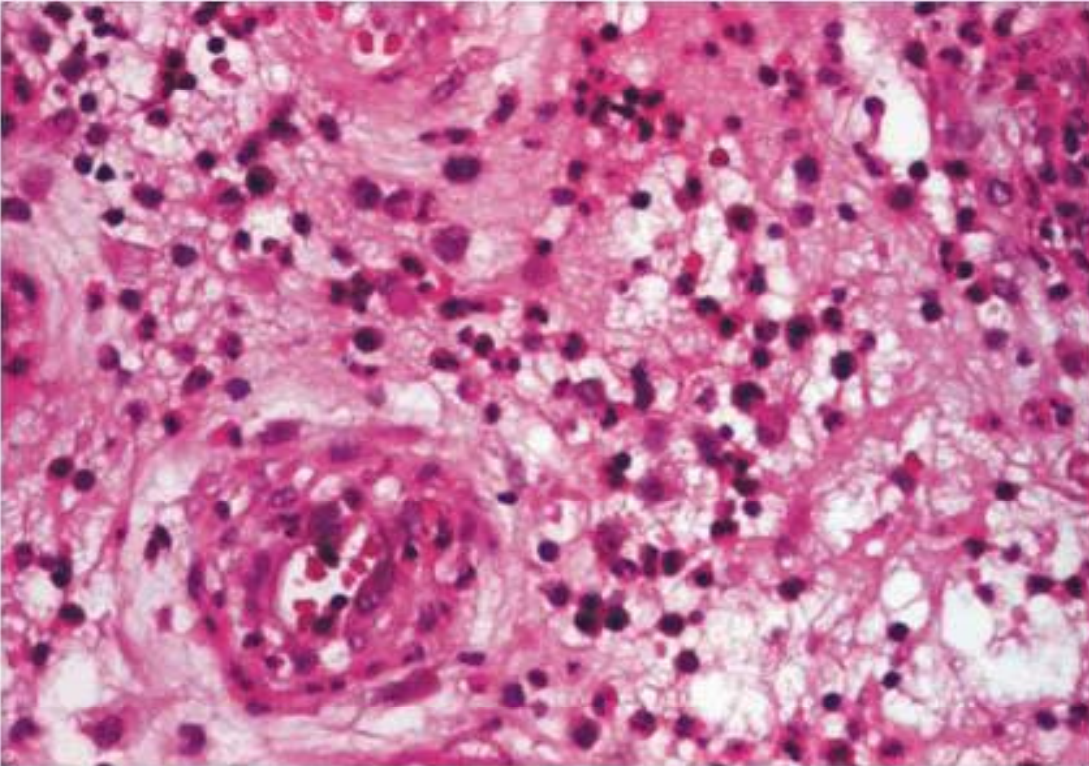

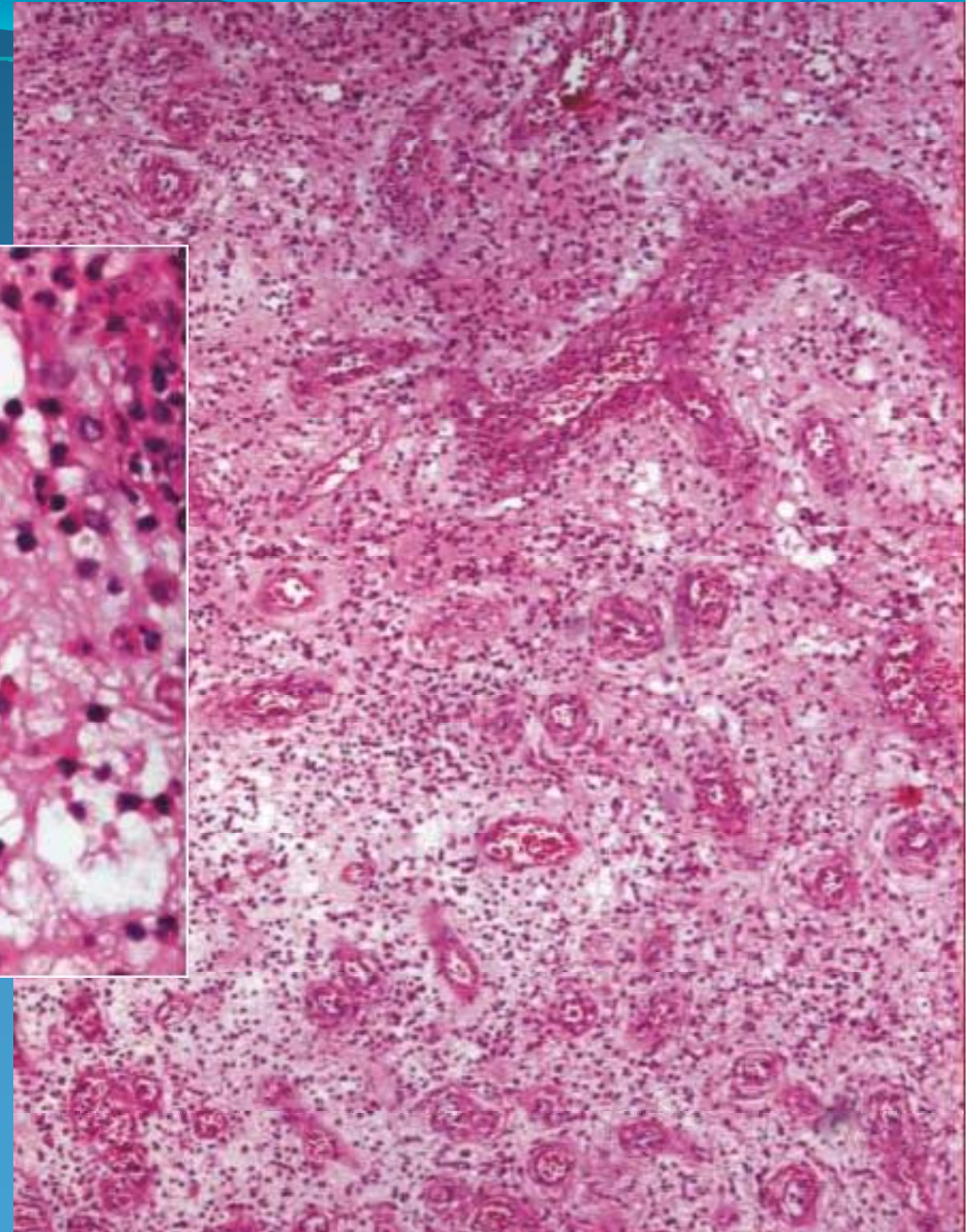

TESUT DE GRANULATIE



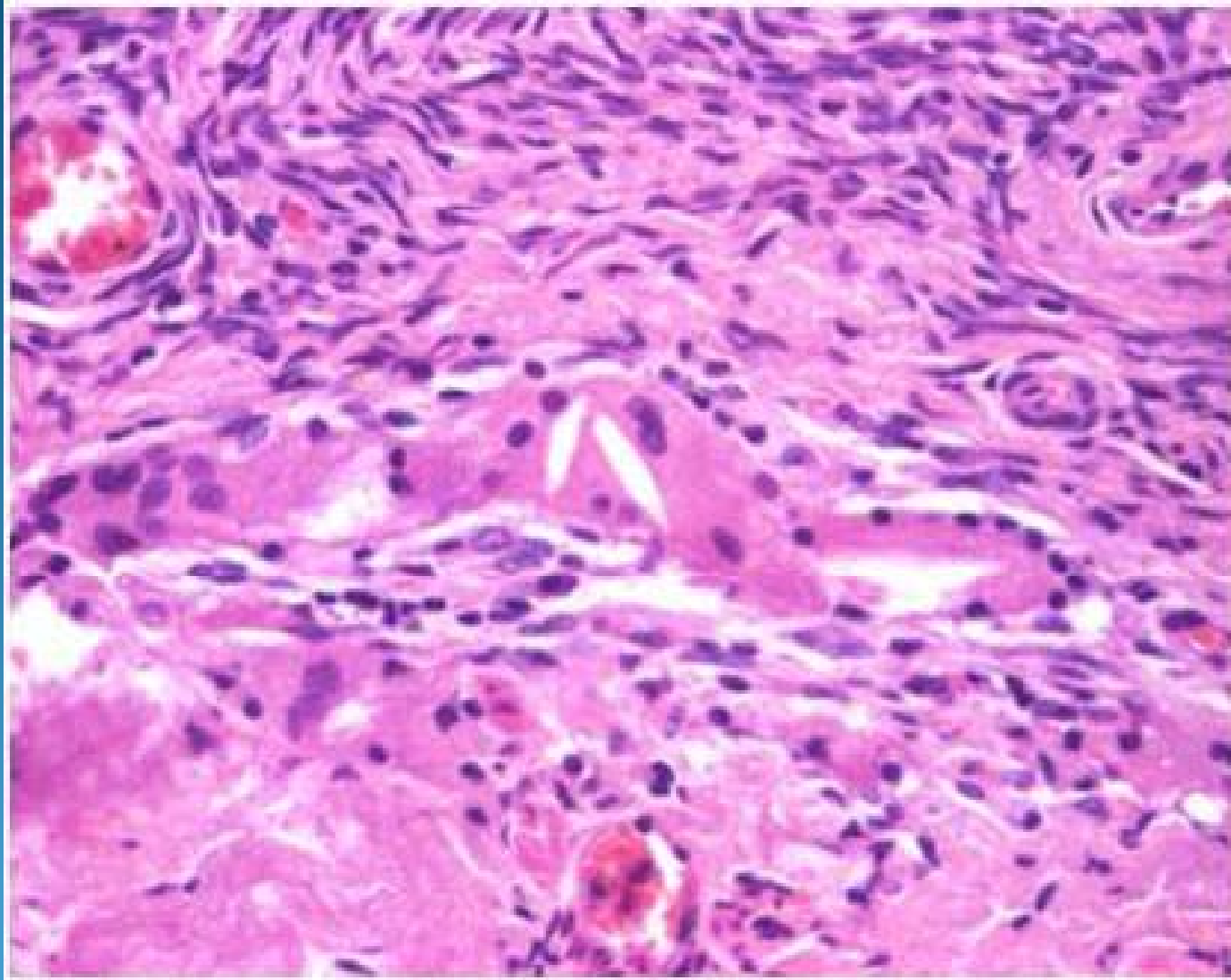

GRANULOM DE CORP STRAIN



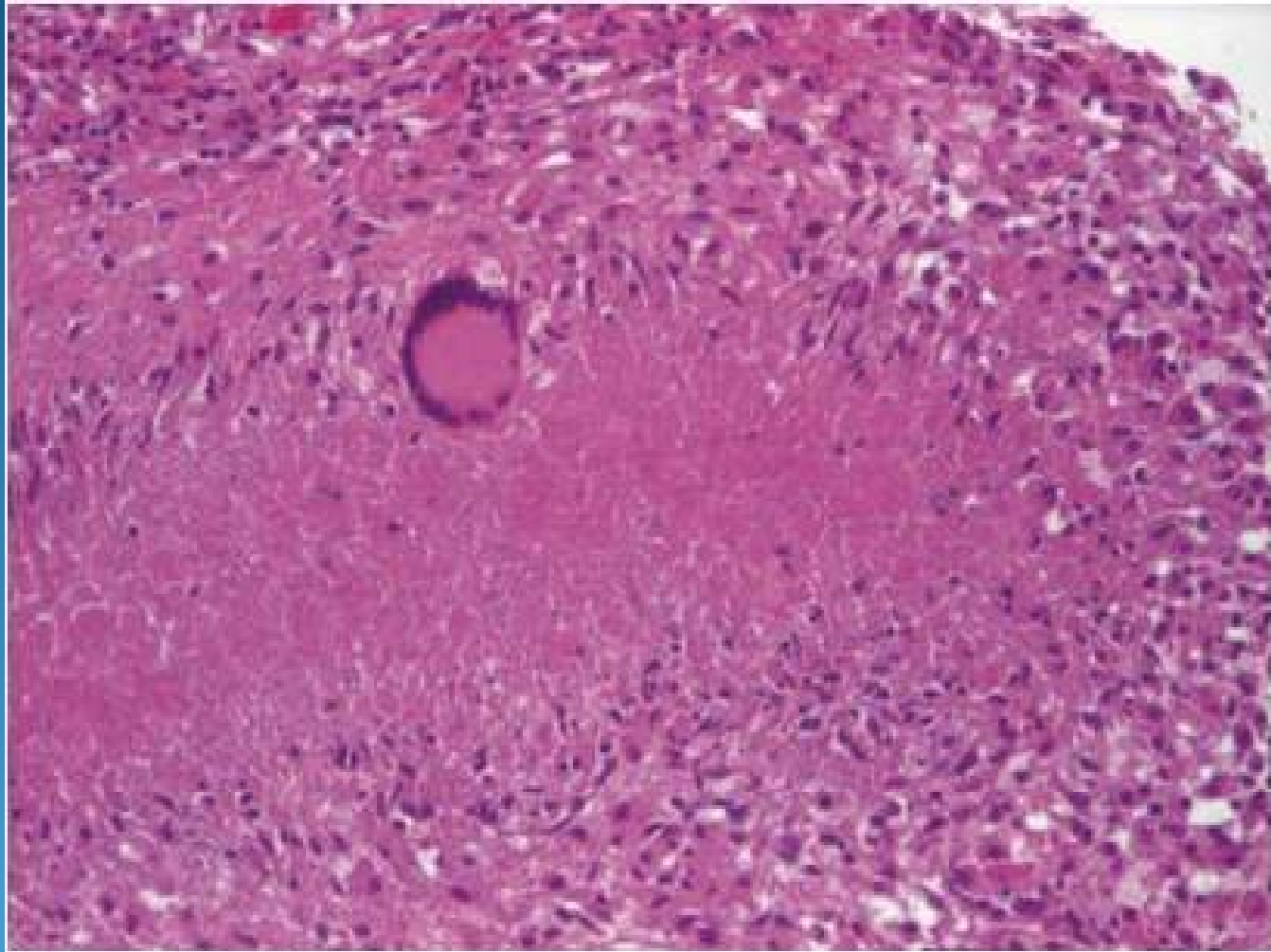

GRANULOM TUBERCULOS



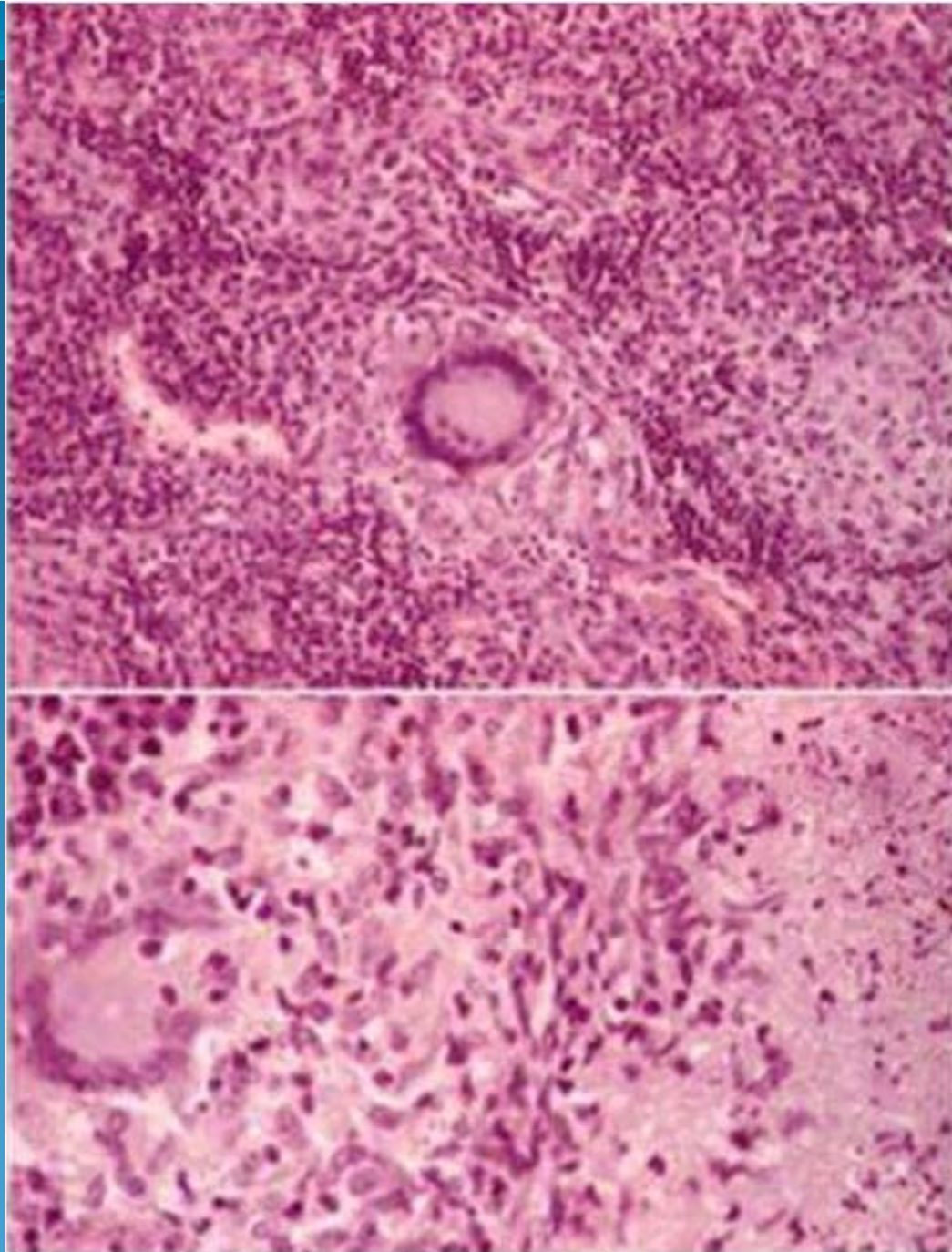

GRANULOM TUBERCULOS



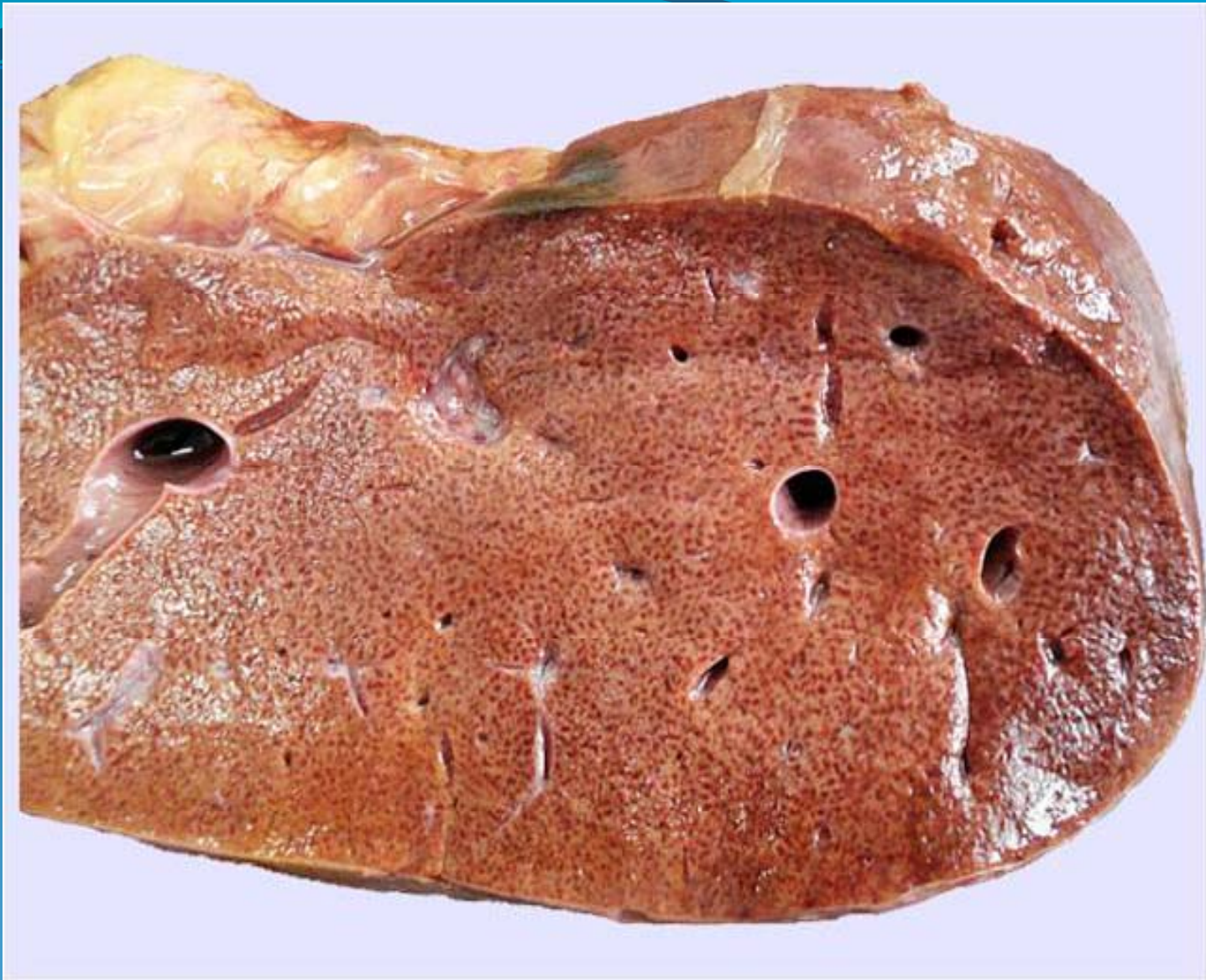

FICAT DE STAZA CRONICA



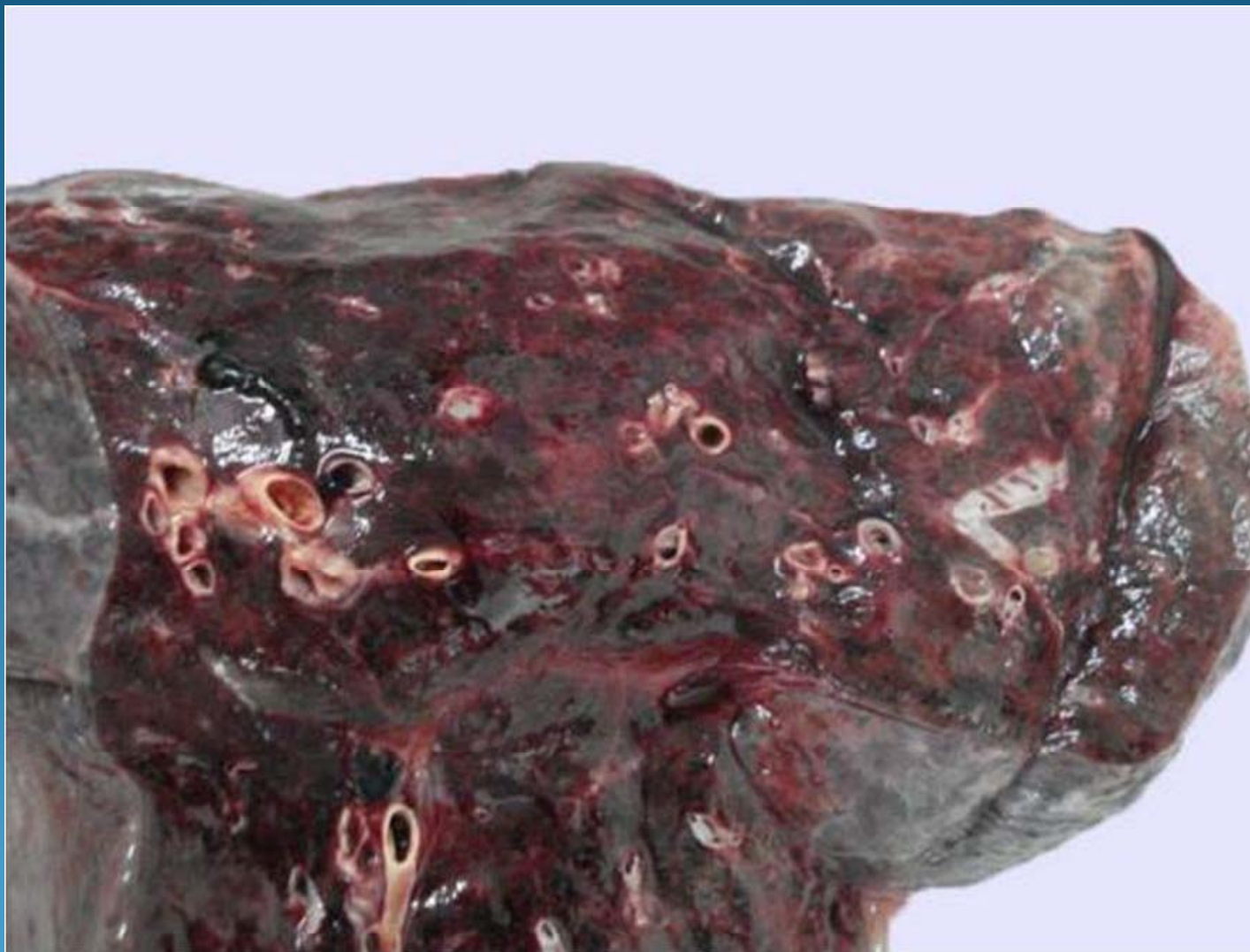

PLAMAN DE STAZA



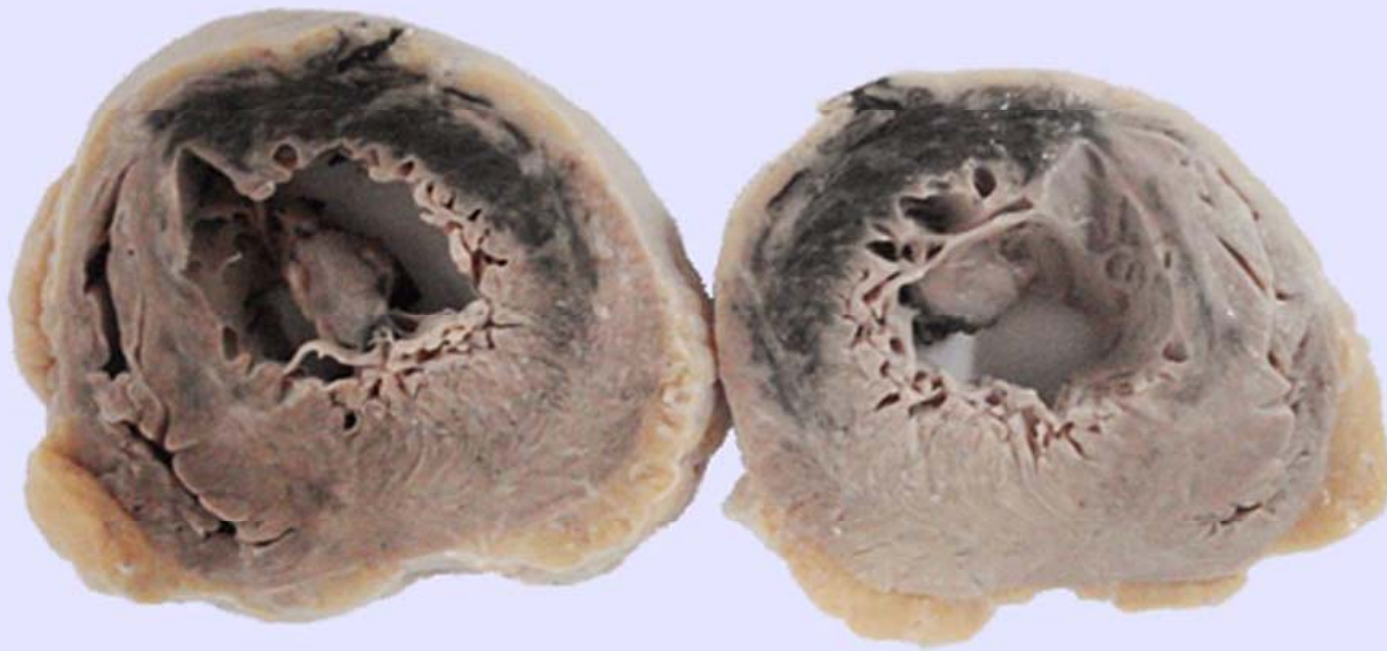

INFARCT MIOCARDIC RECENT



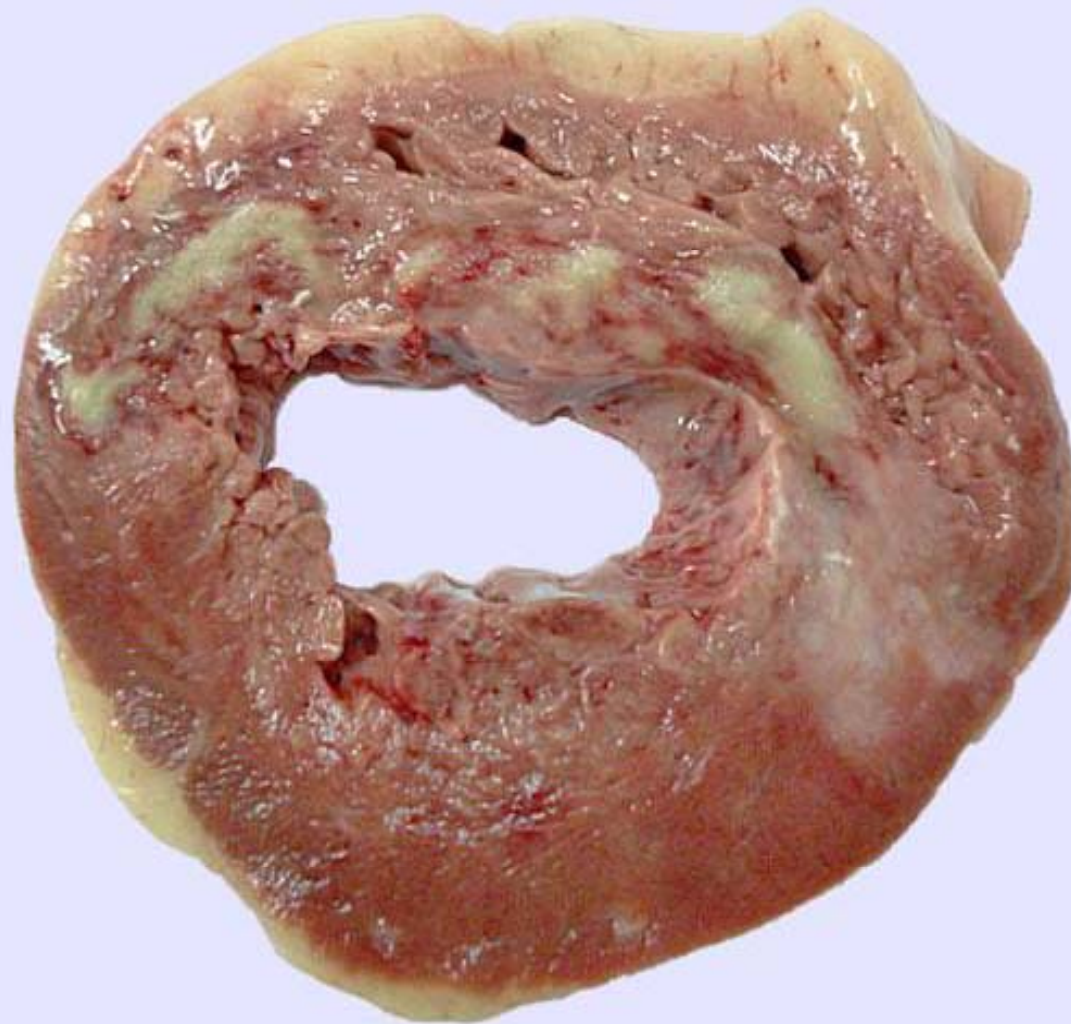

INFARCT MIOCARDIC RECENT SI CICATRICAL



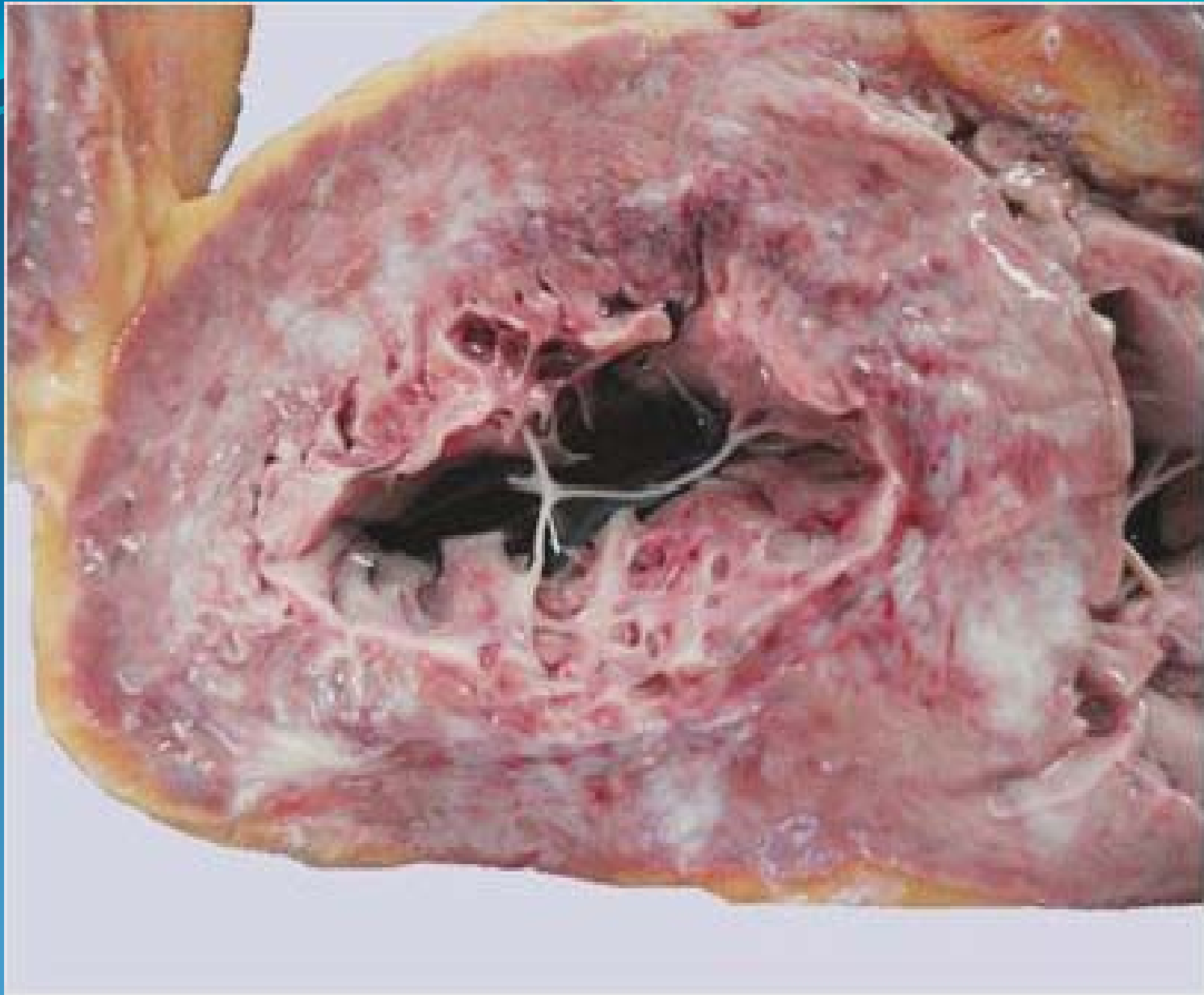

INFARCT MIOCARDIC CICATRICAL



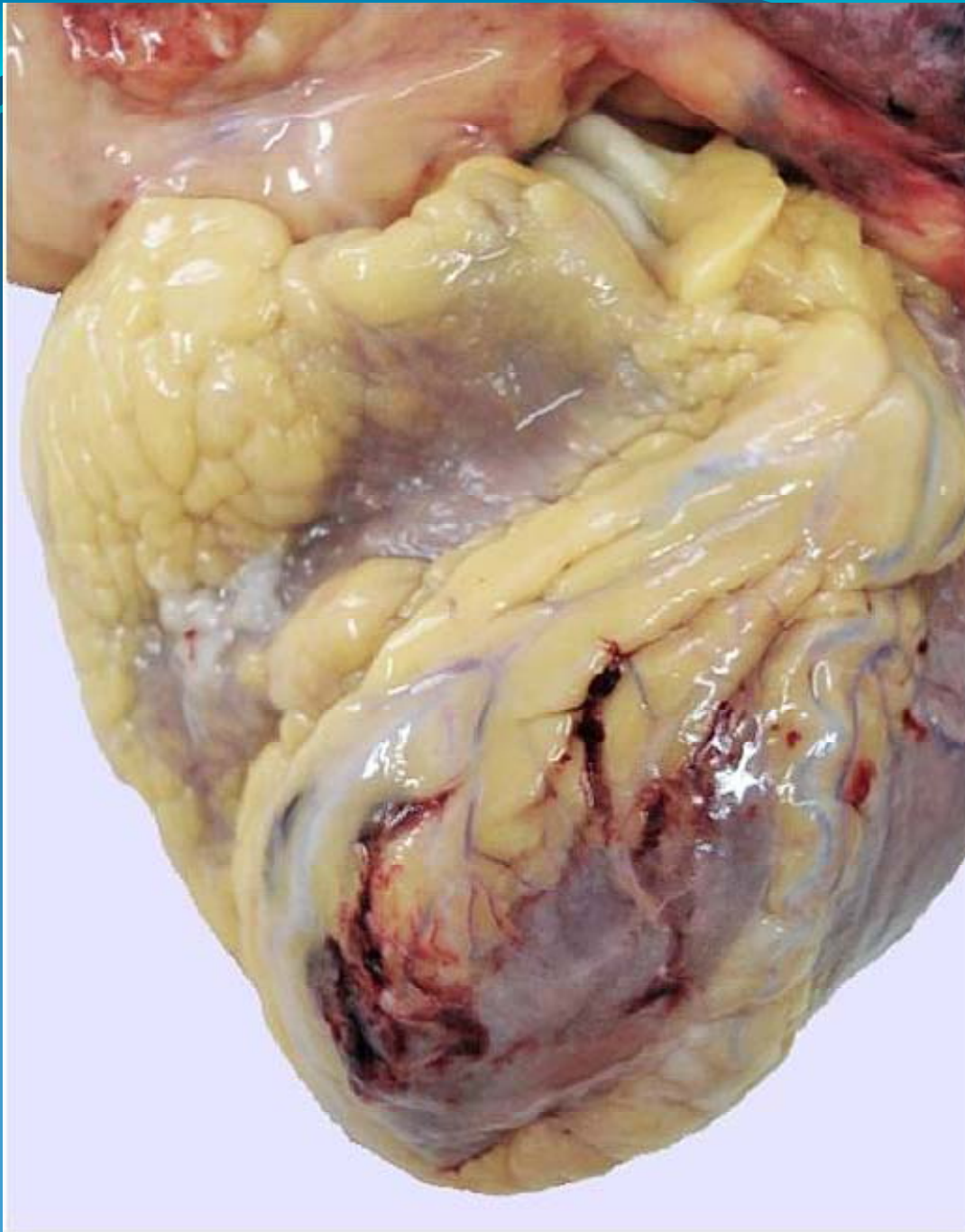

RUPTURA CARDIACA



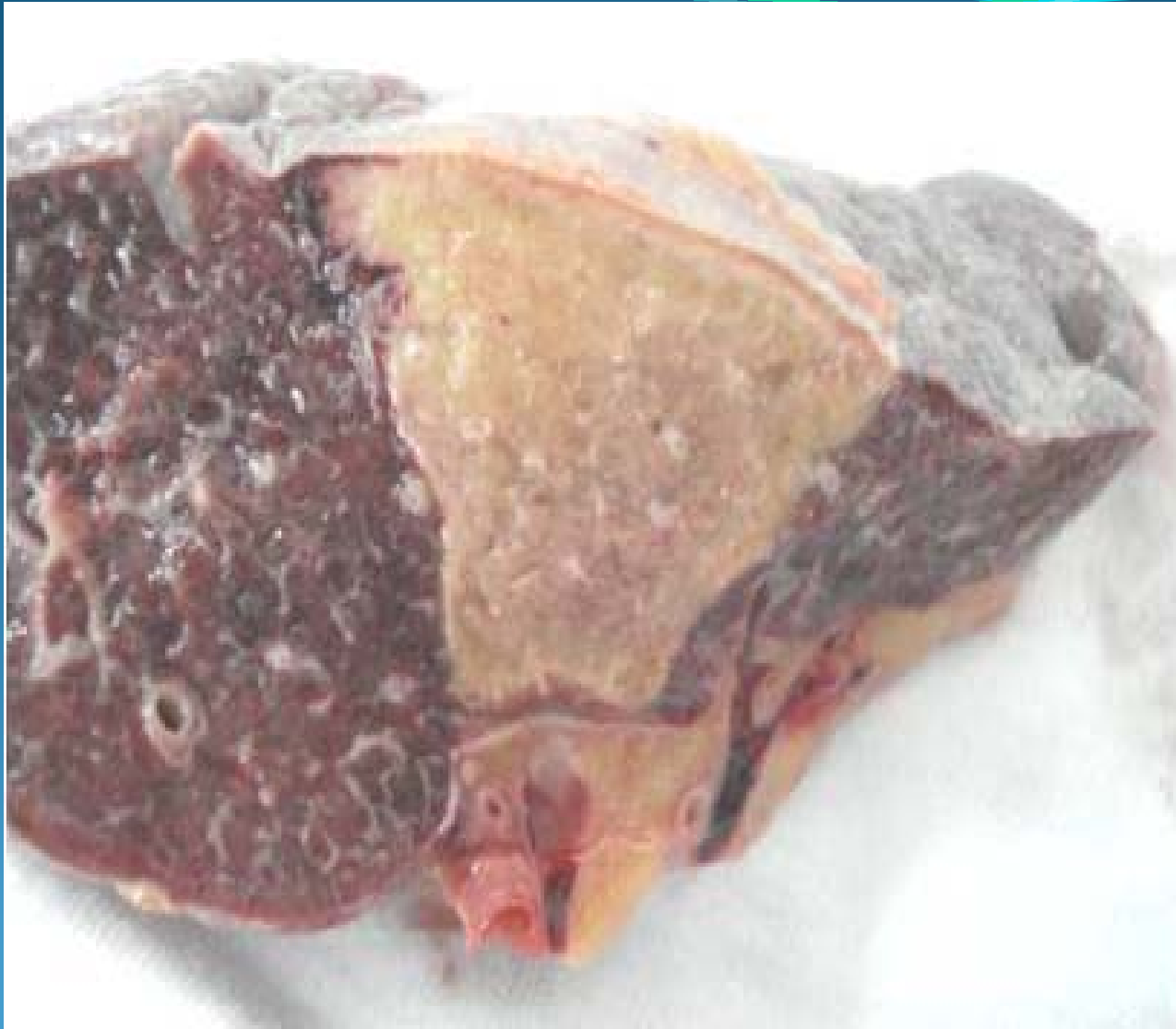

INFARCT SPLENIC RECENT



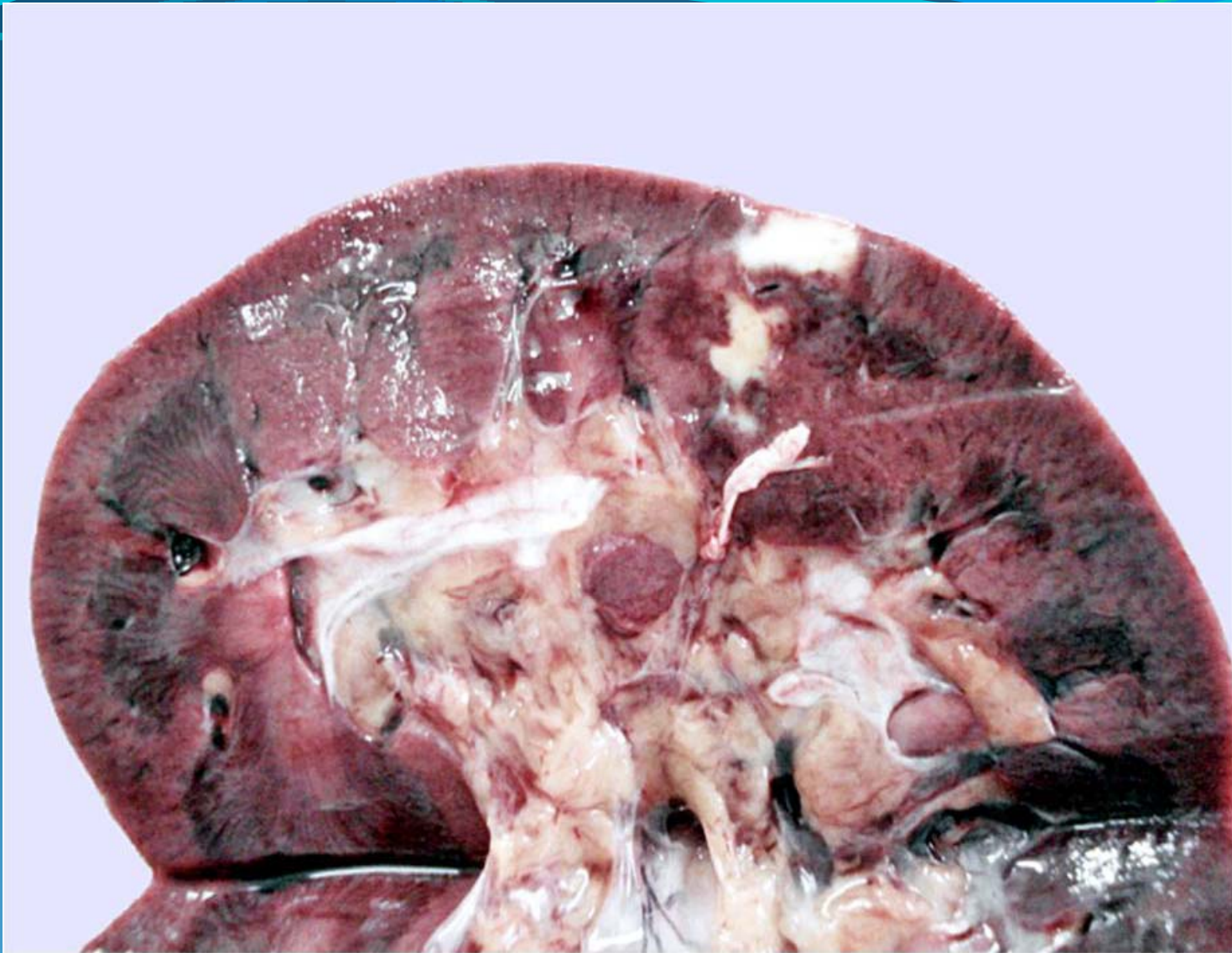

INFARCT RENAL RECENT



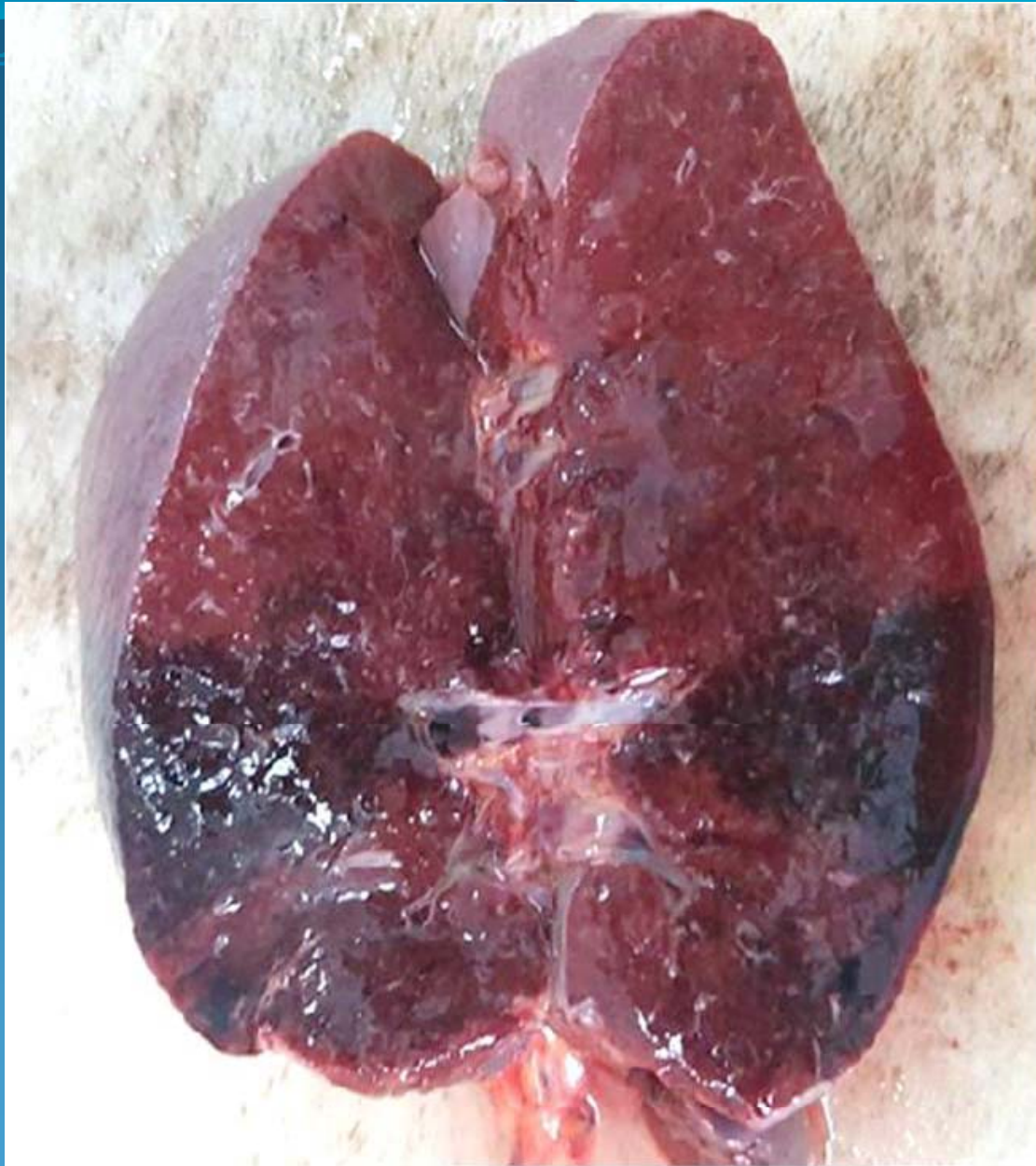

INFARCT PULMONAR RECENT



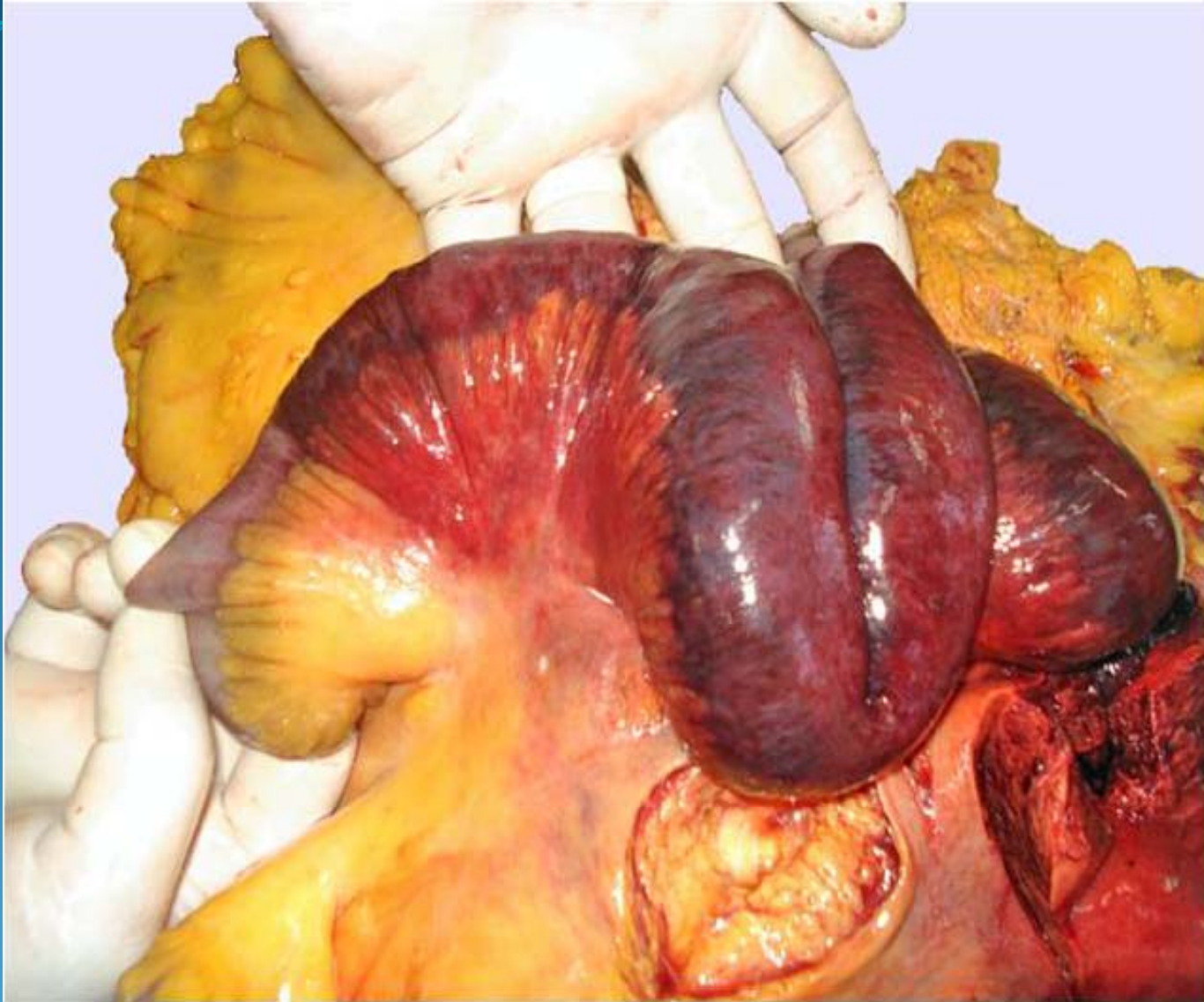

INFARCT INTESTINAL RECENT



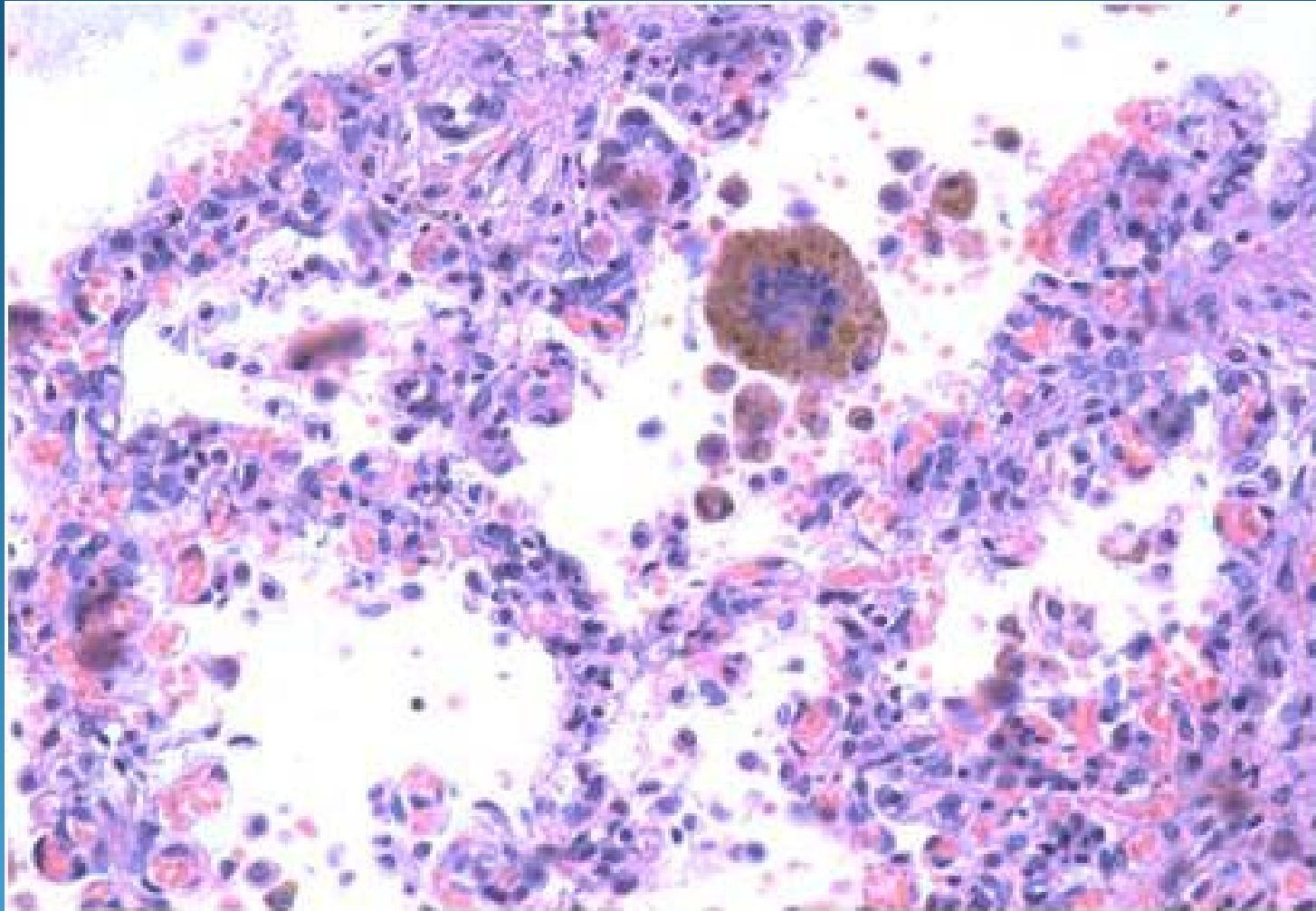

PLAMAN DE STAZA CRONICA



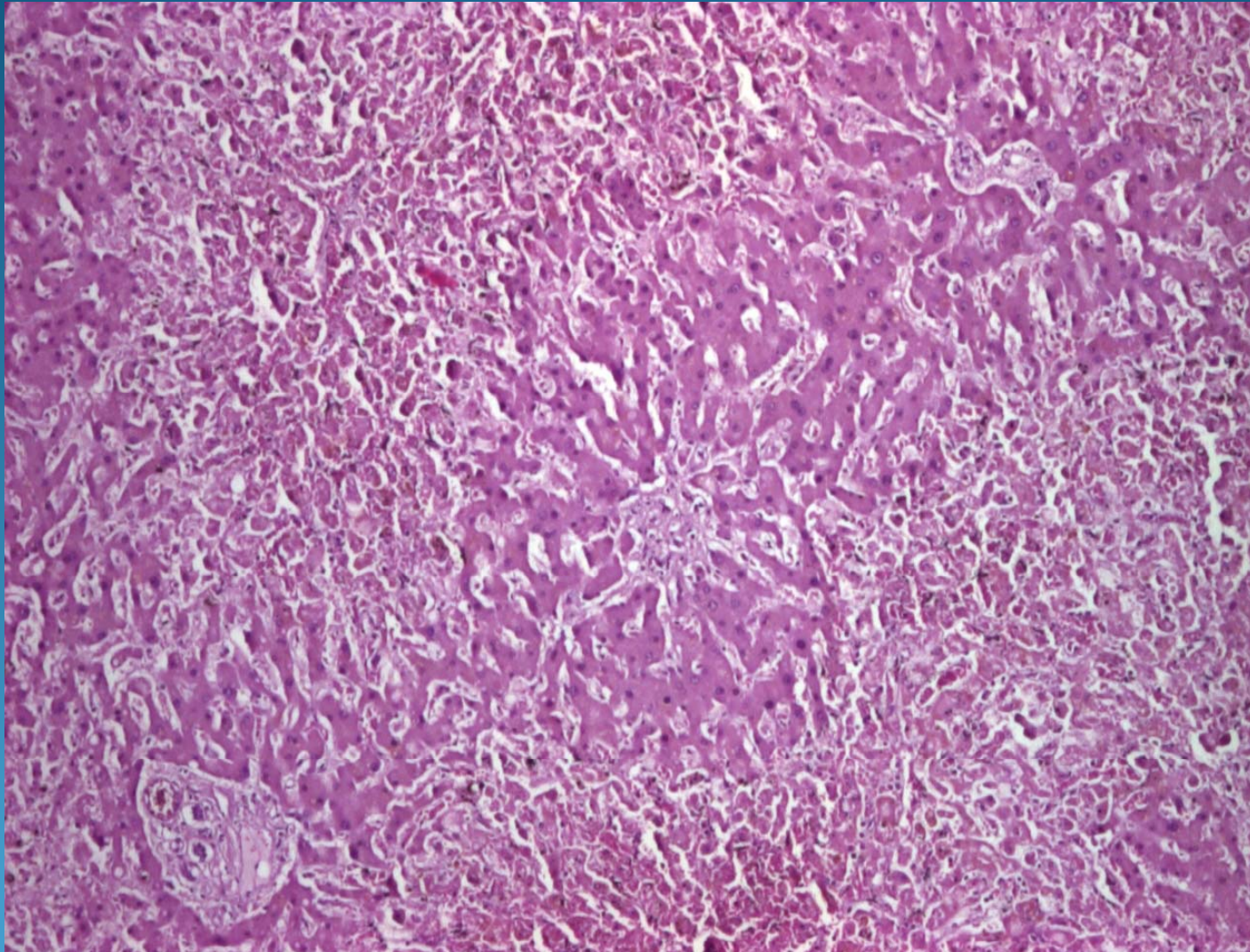

FICAT DE STAZA CRONICA



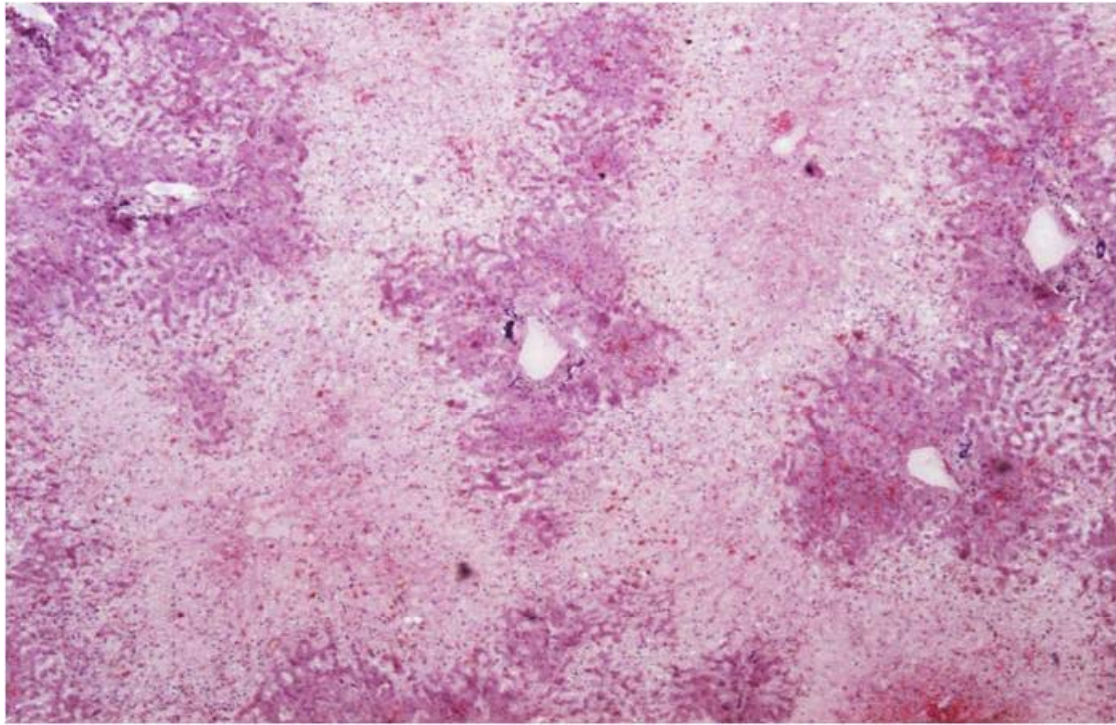

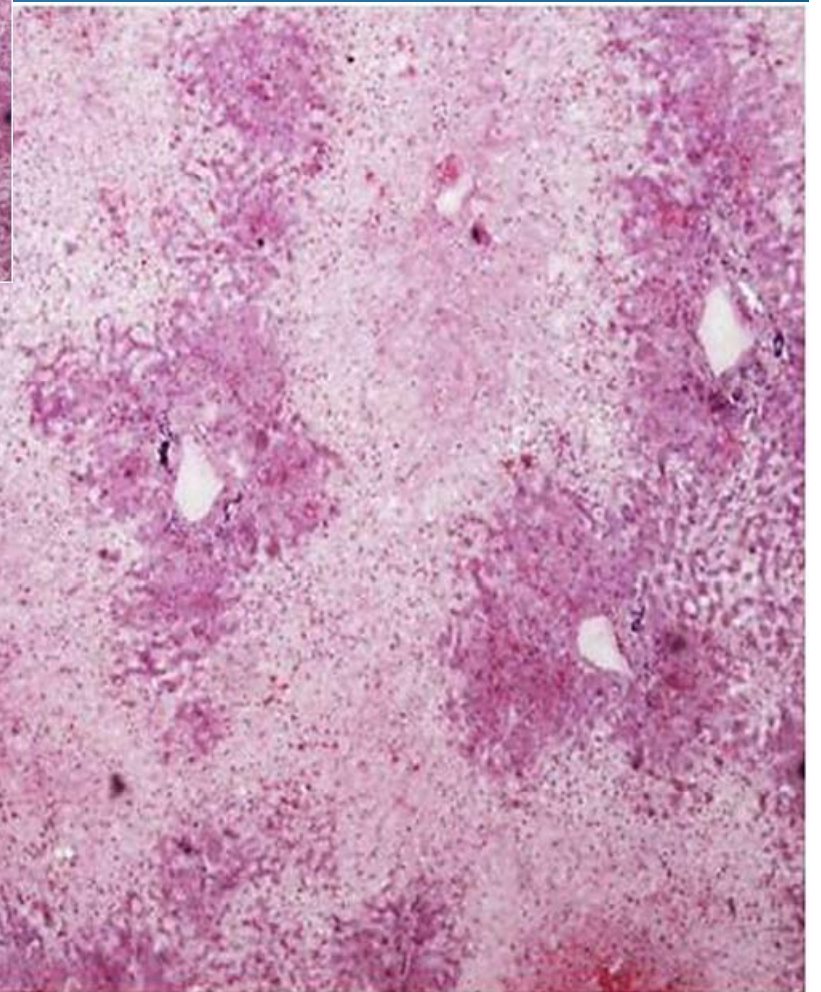

FICAT DE STAZA CRONICA

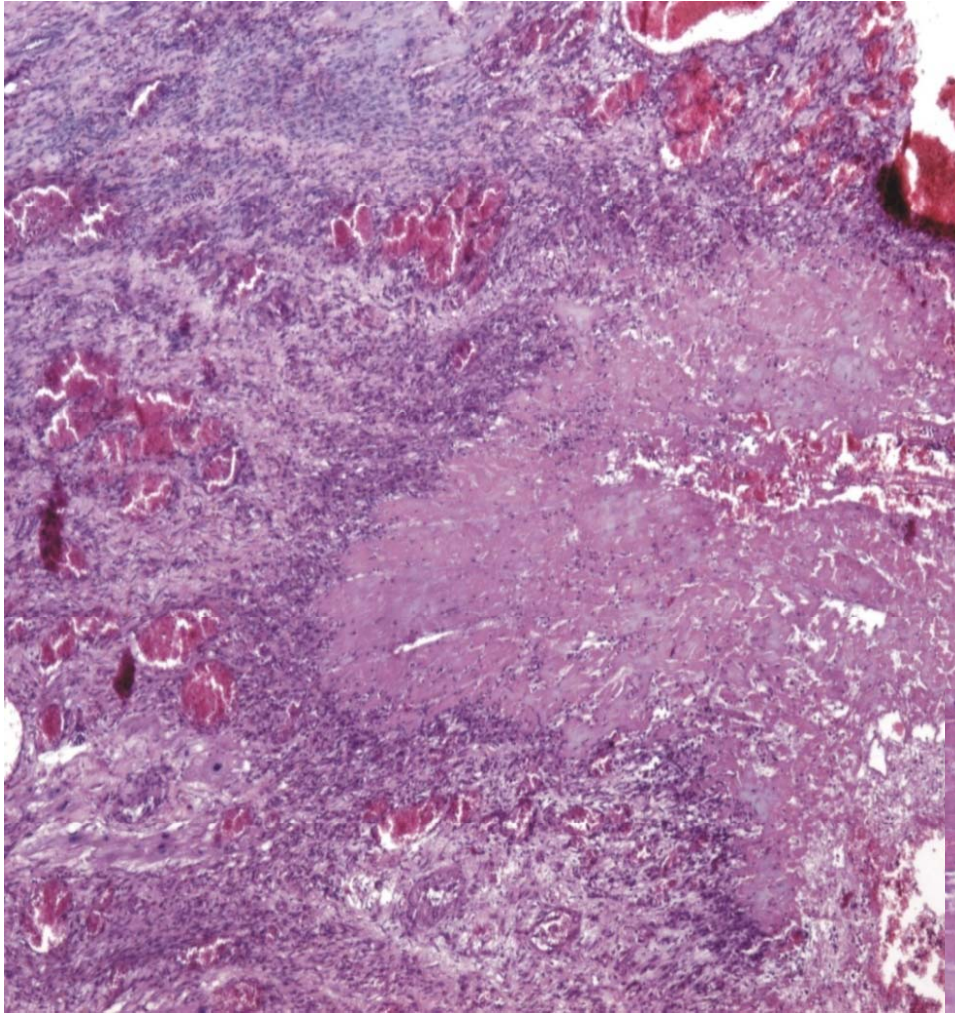

INFARCT MIOCARDIC RECENT



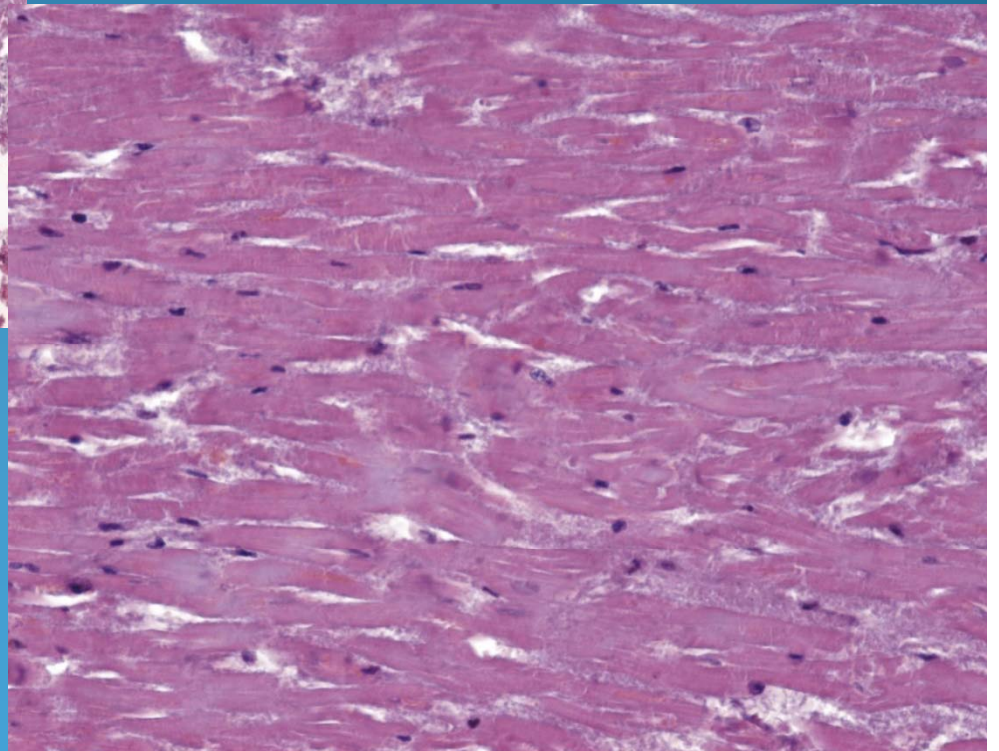

INFARCT RENAL RECENT





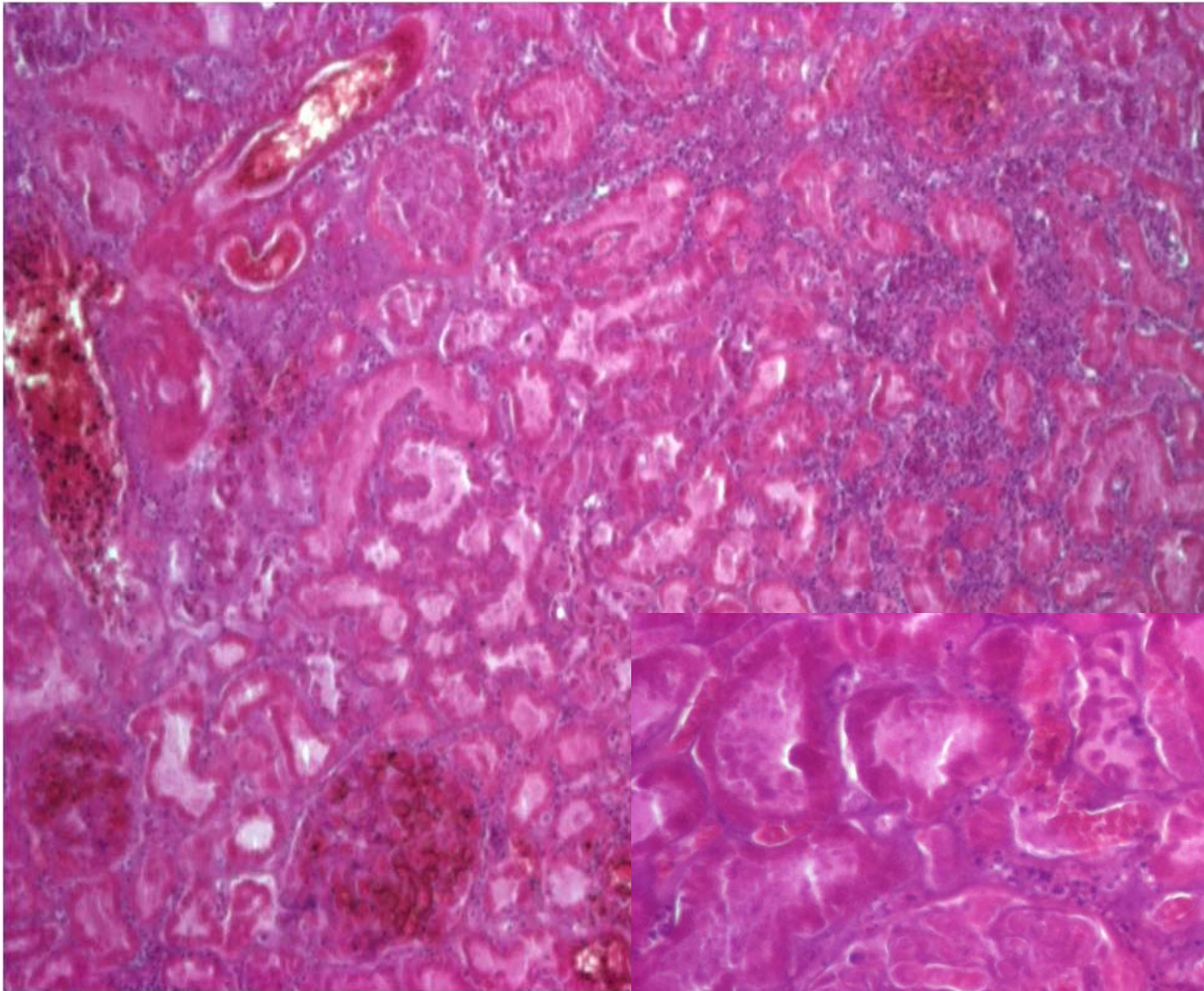

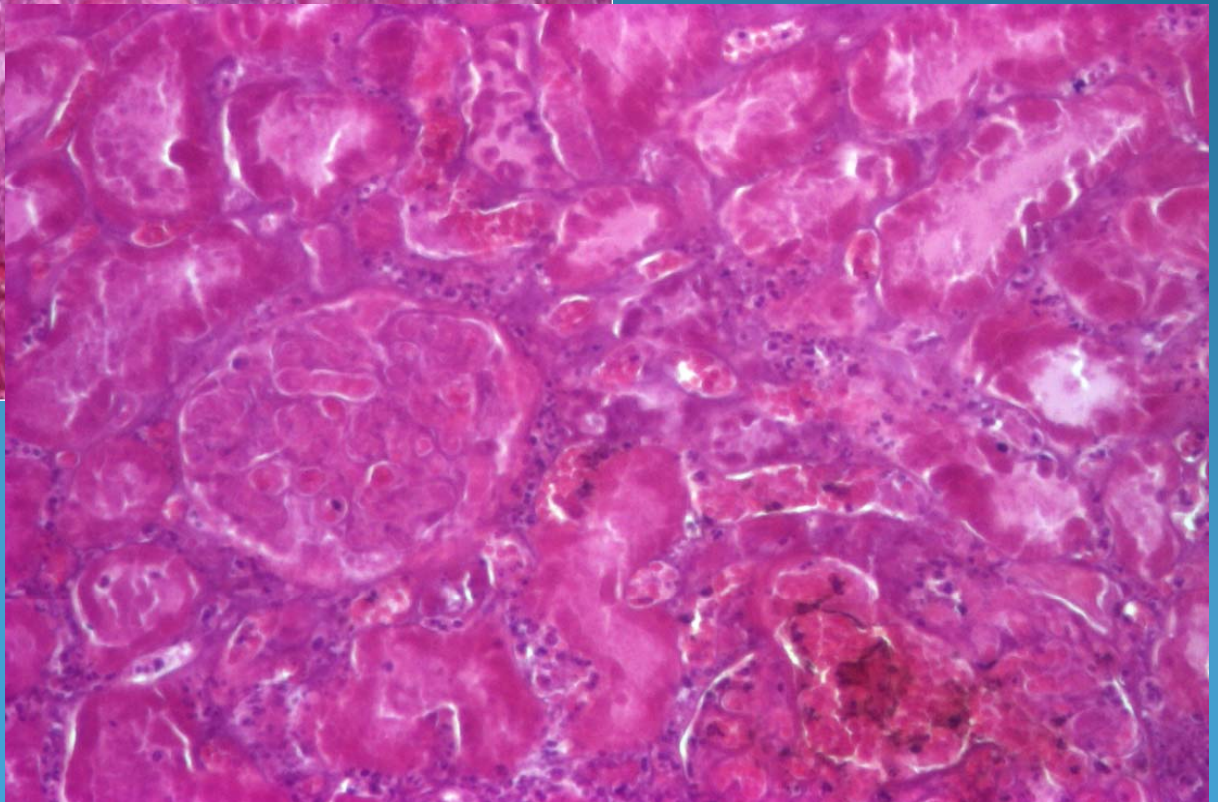

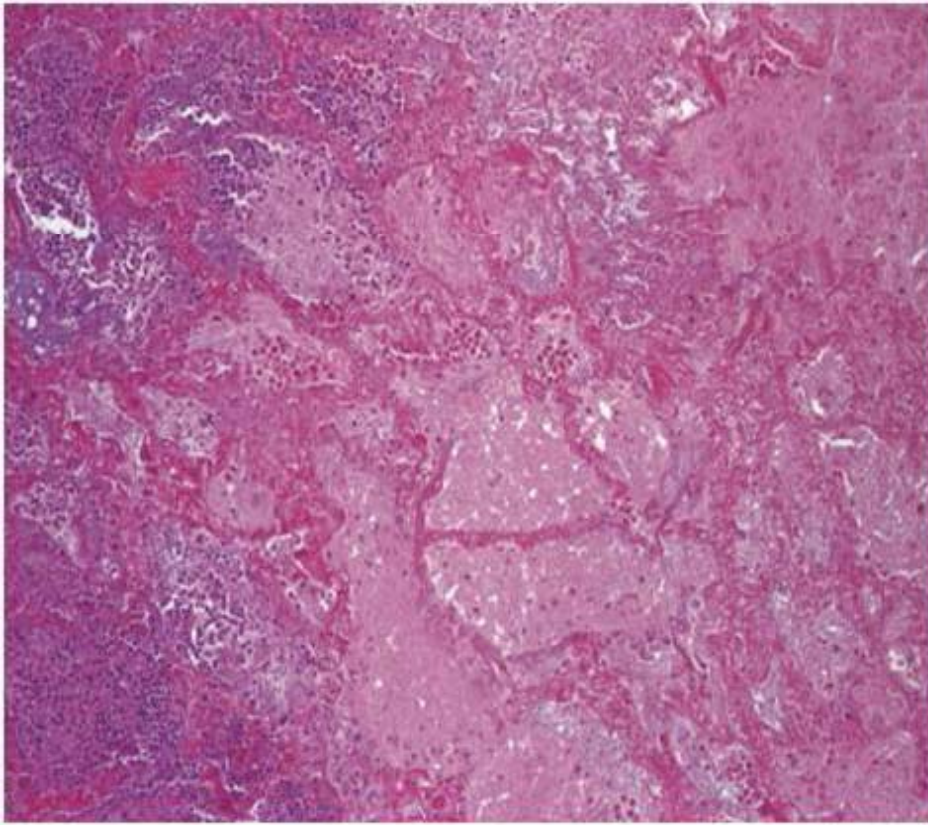

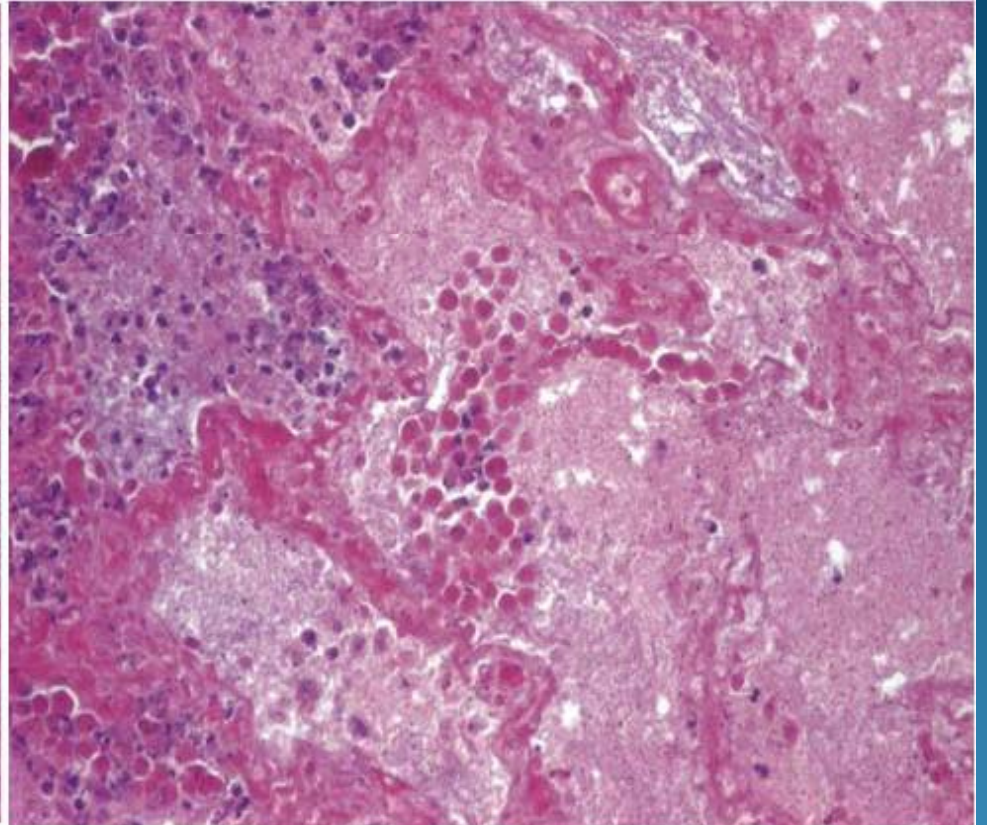

INFARCT PUMONAR RECENT



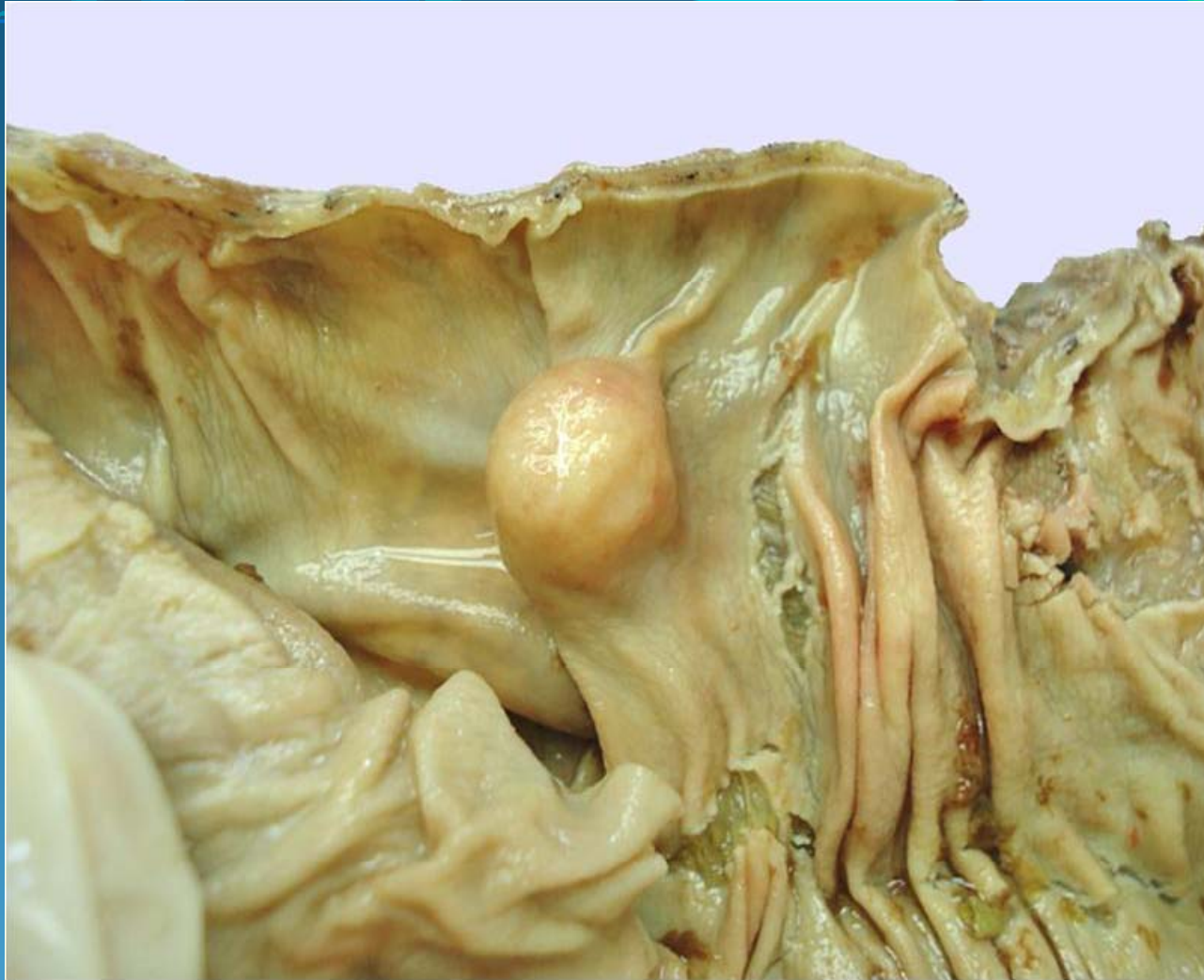

POLIP INTESTINAL

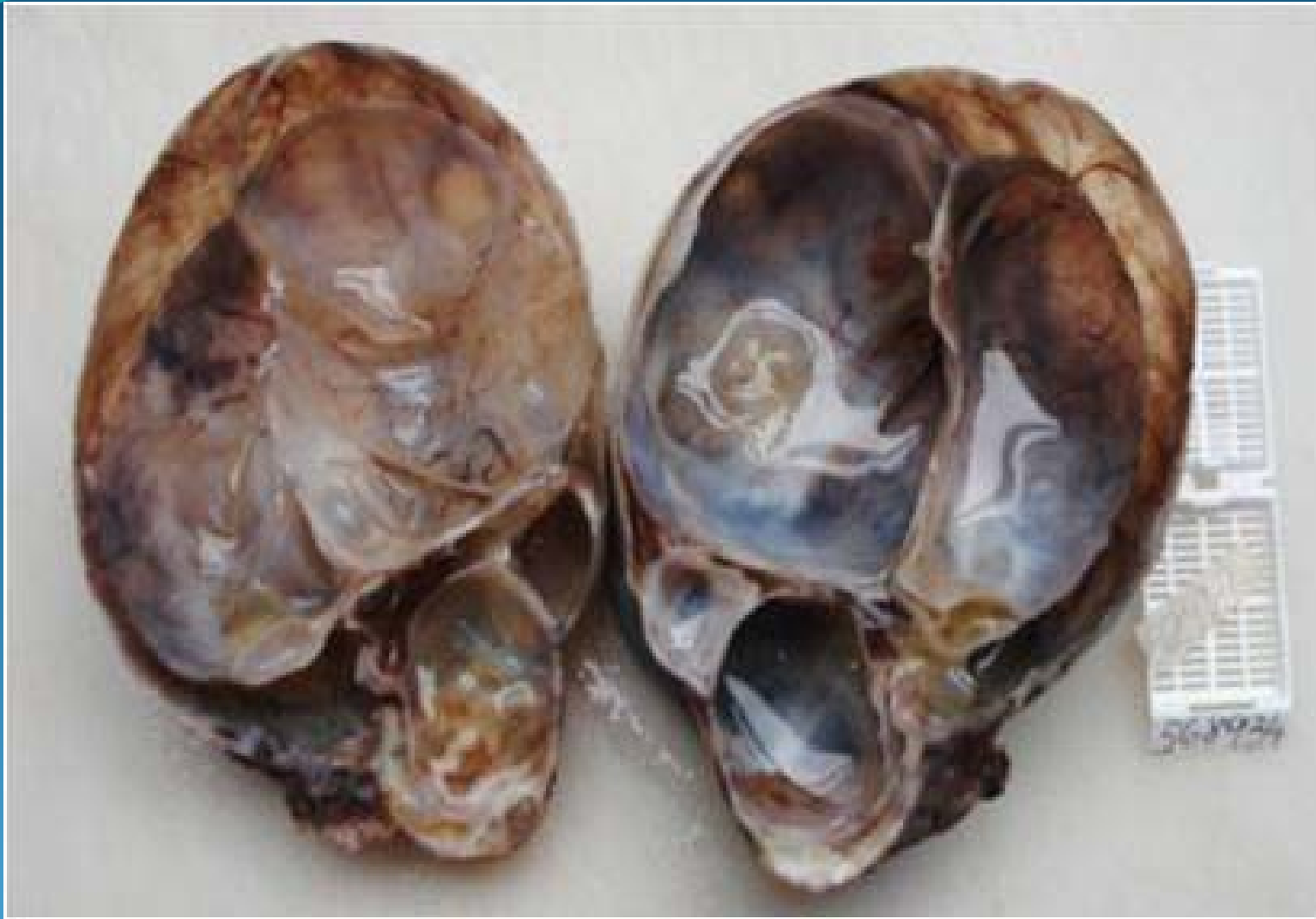

CHISTADENOM OVARIAN



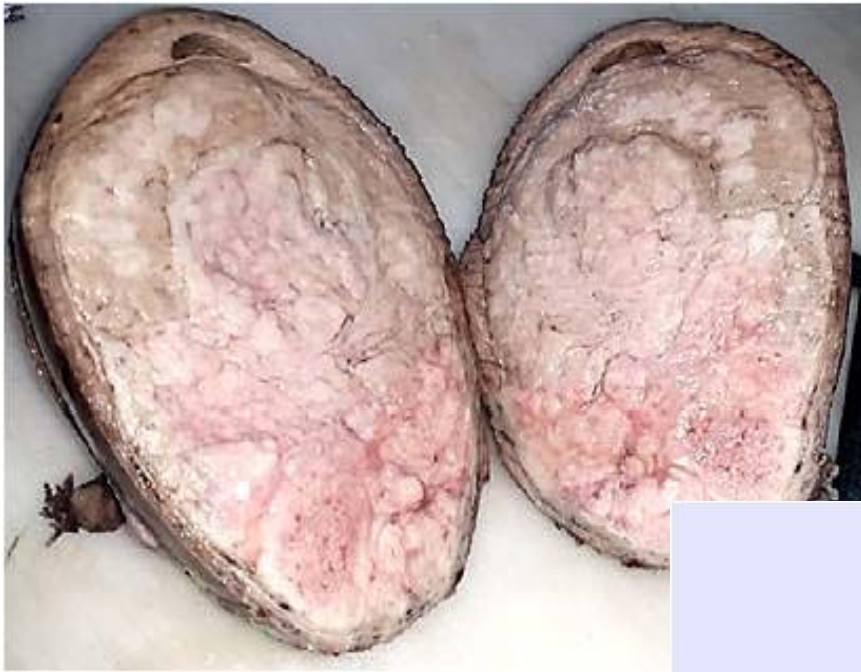

LEIOMIOM UTERIN

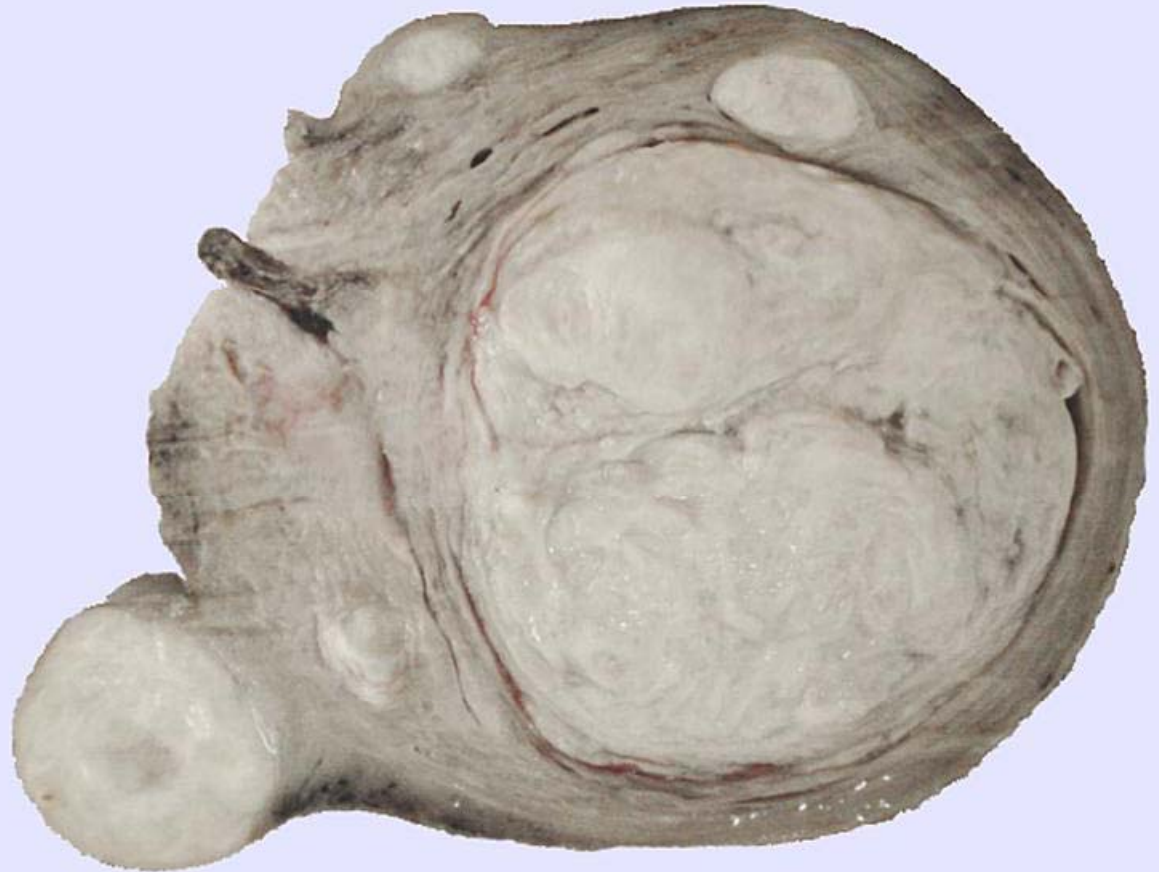

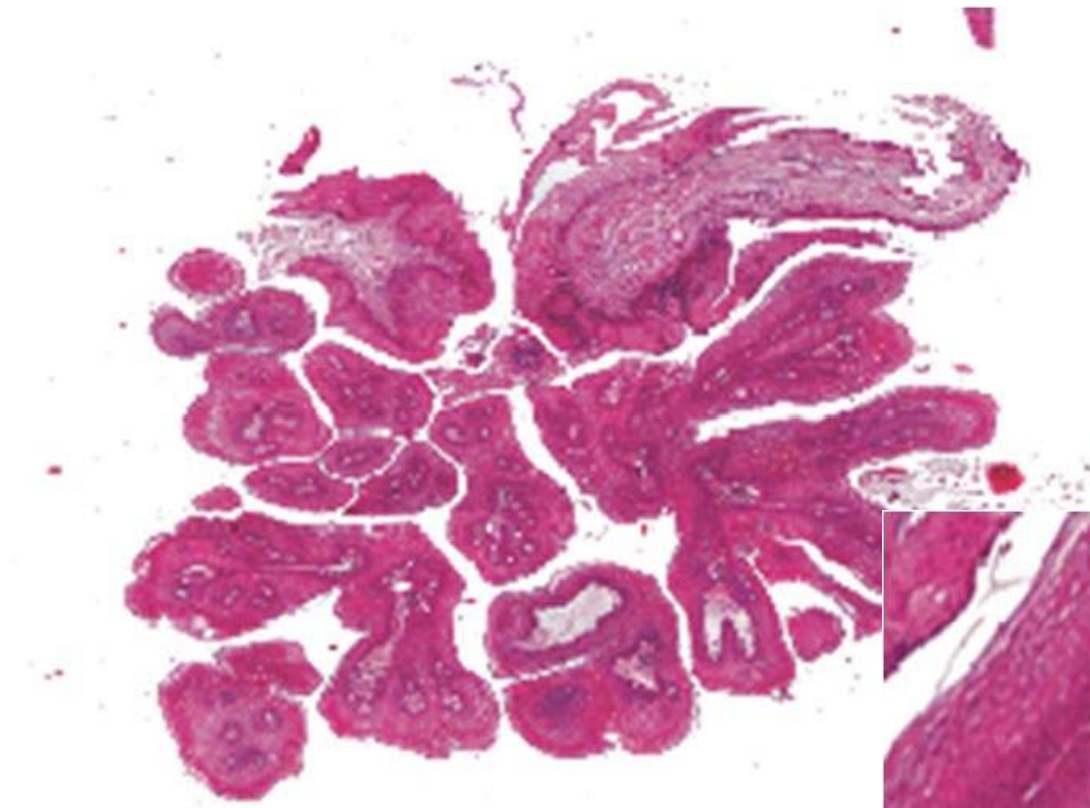

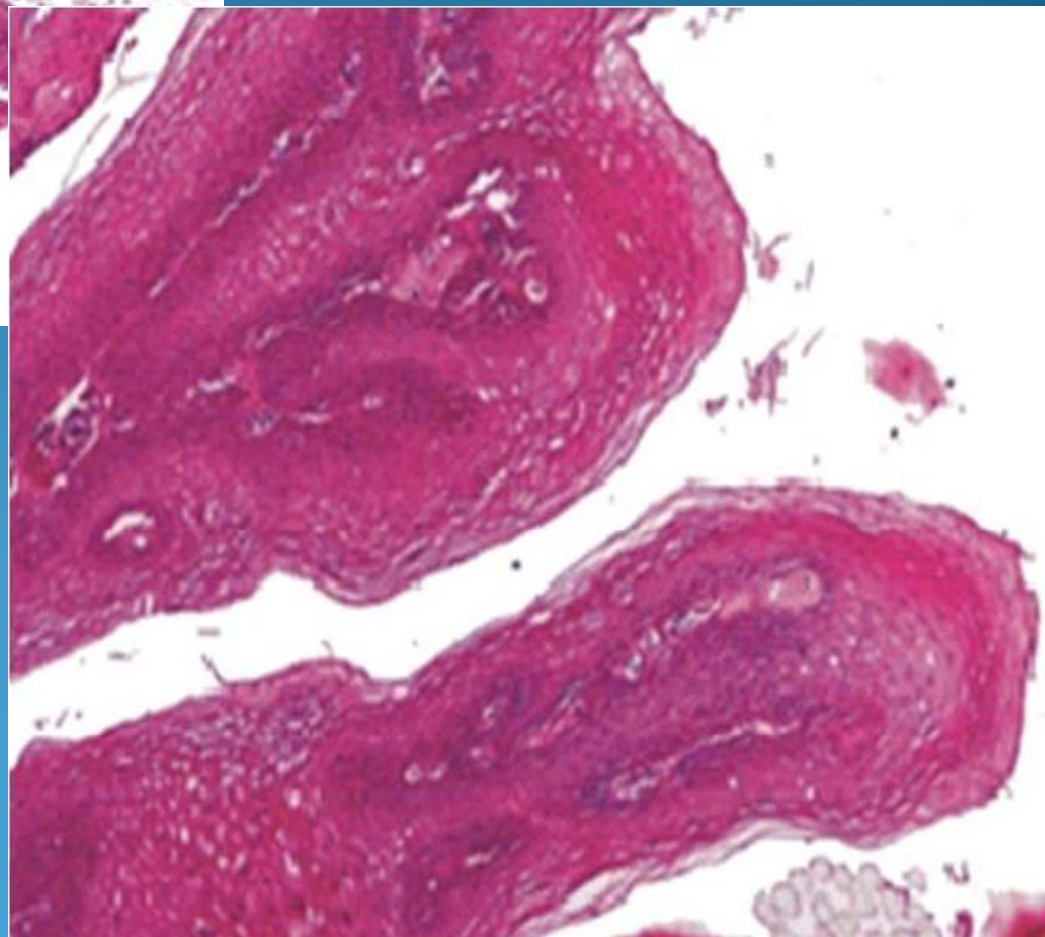

PAPILOM

CONDILOM



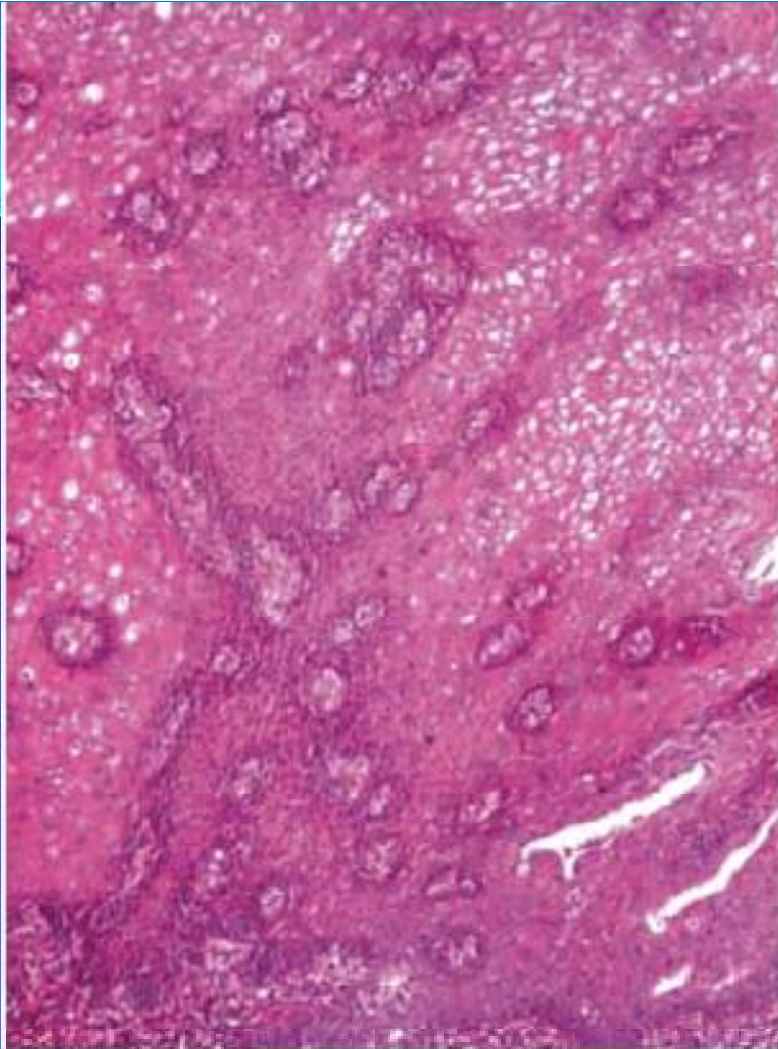

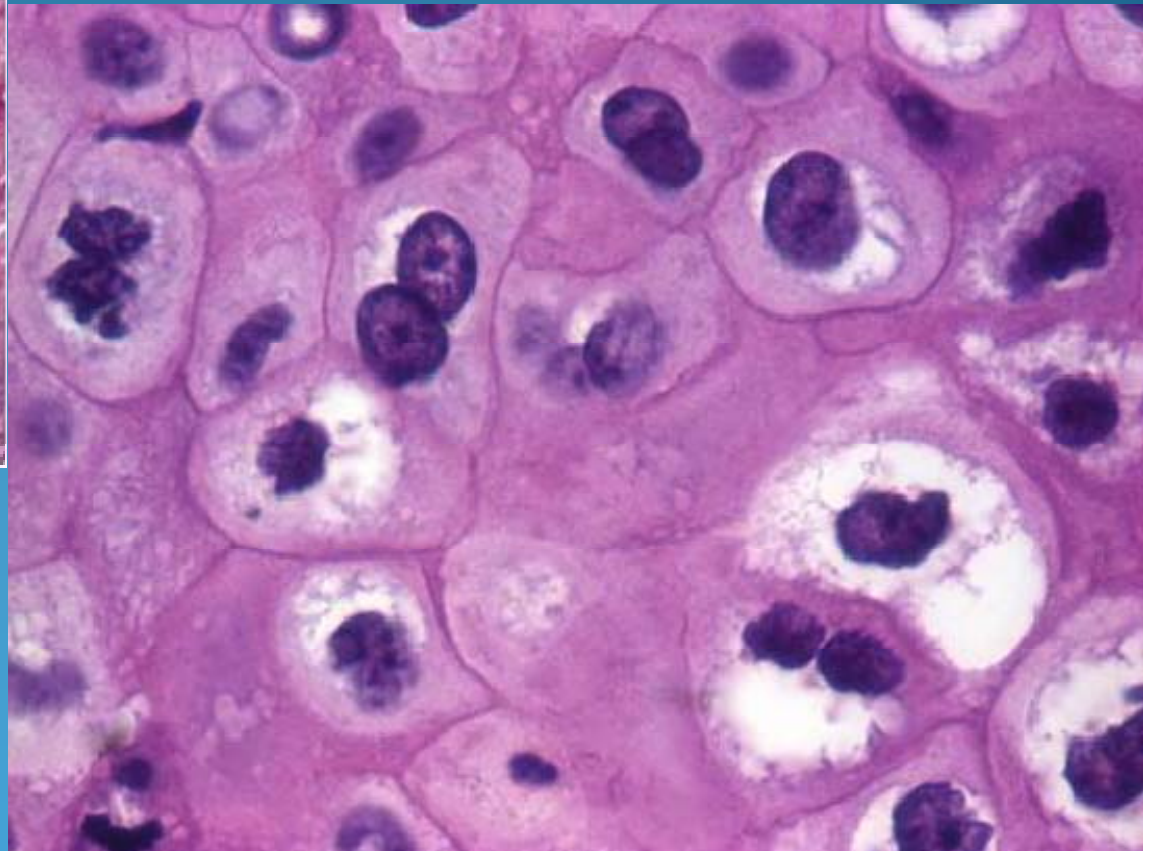

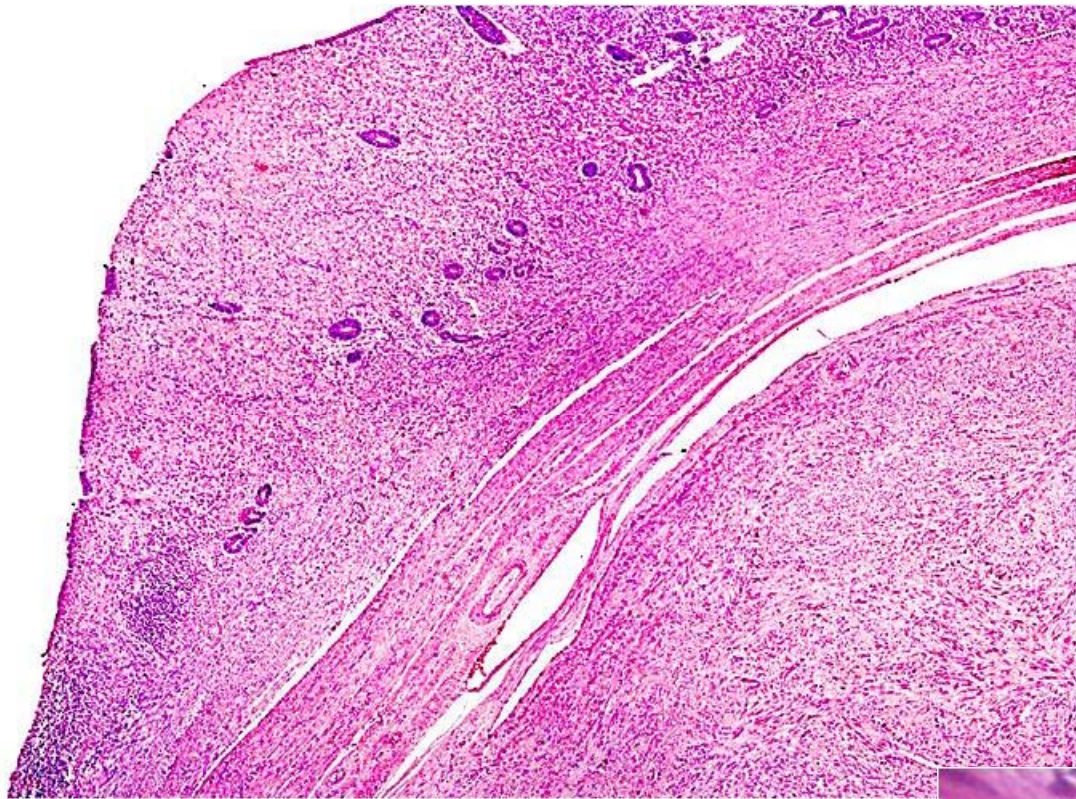

LEIOMIOM UTERIN

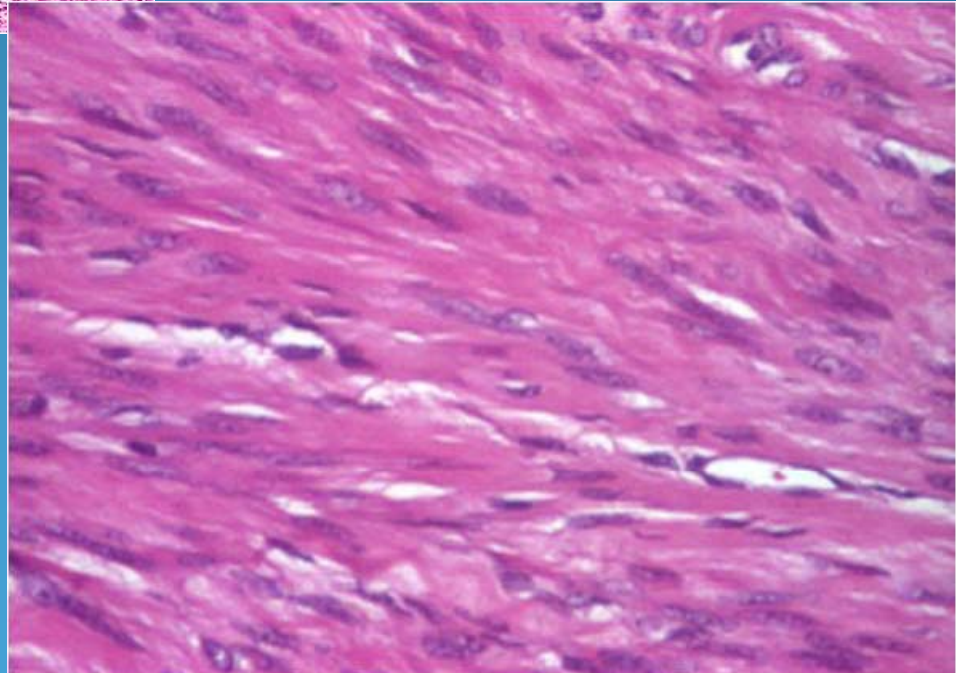

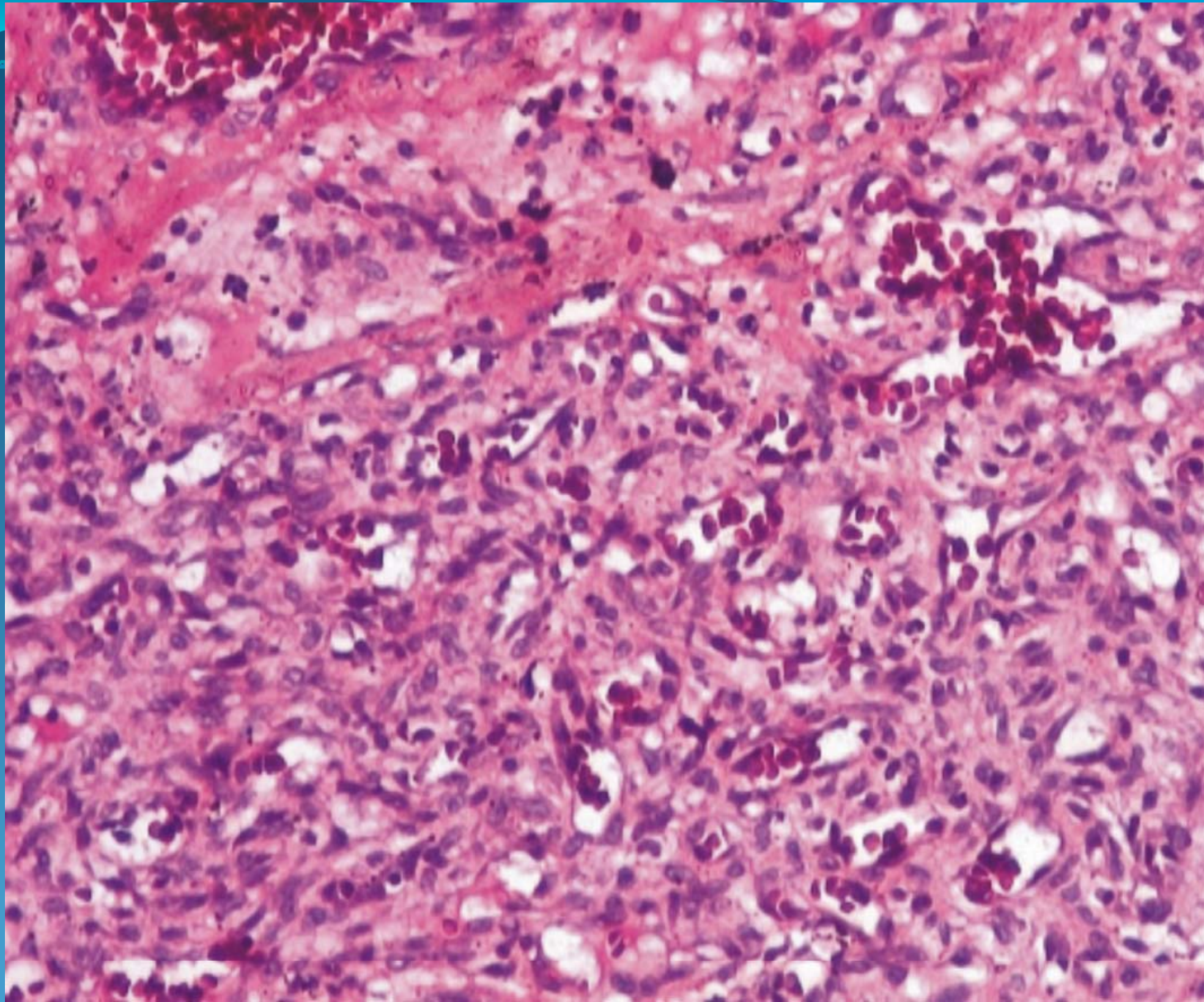

HEMANGIOM CAPILAR



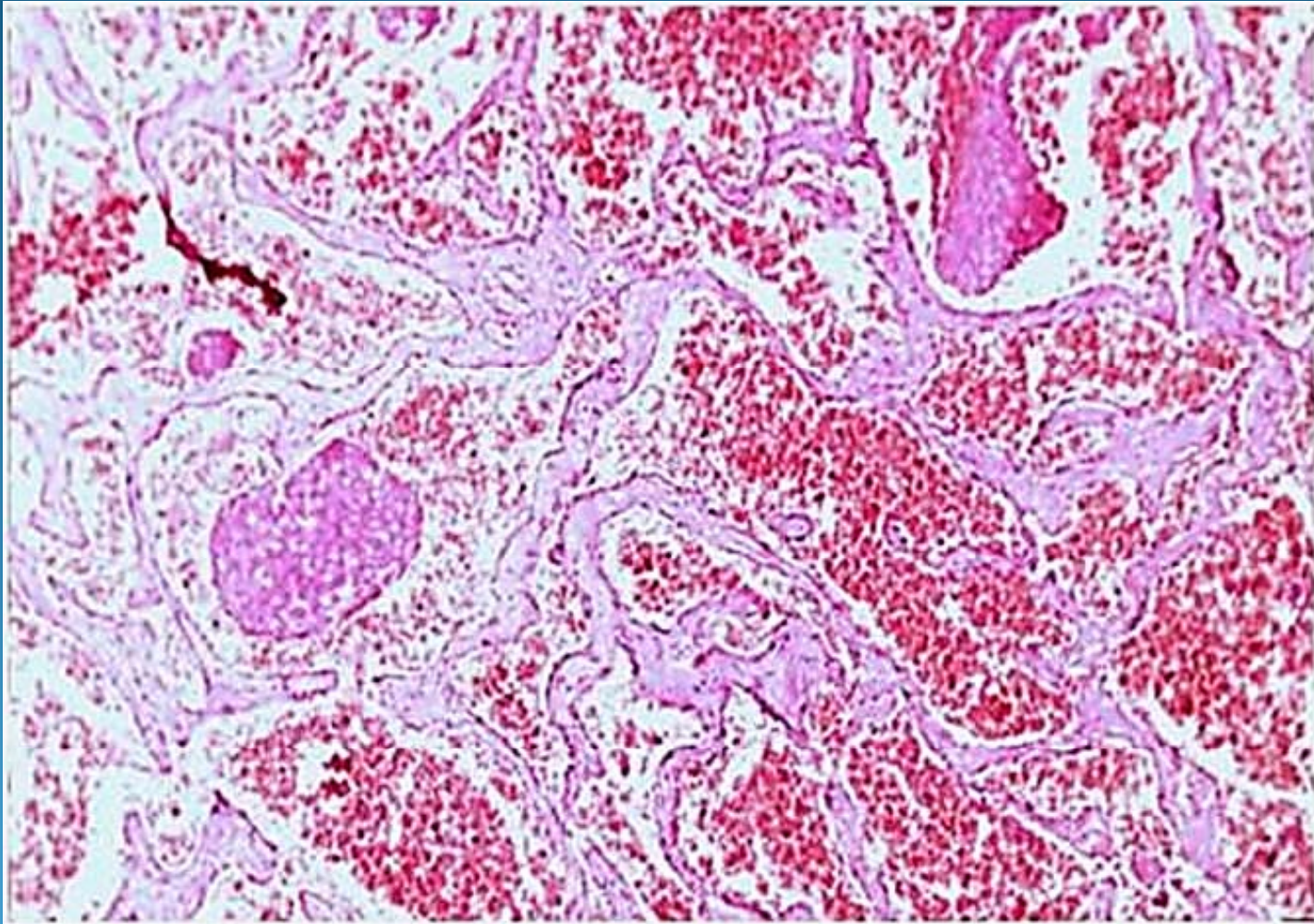

HEMANGIOM CAVERNOS TROMBOZAT



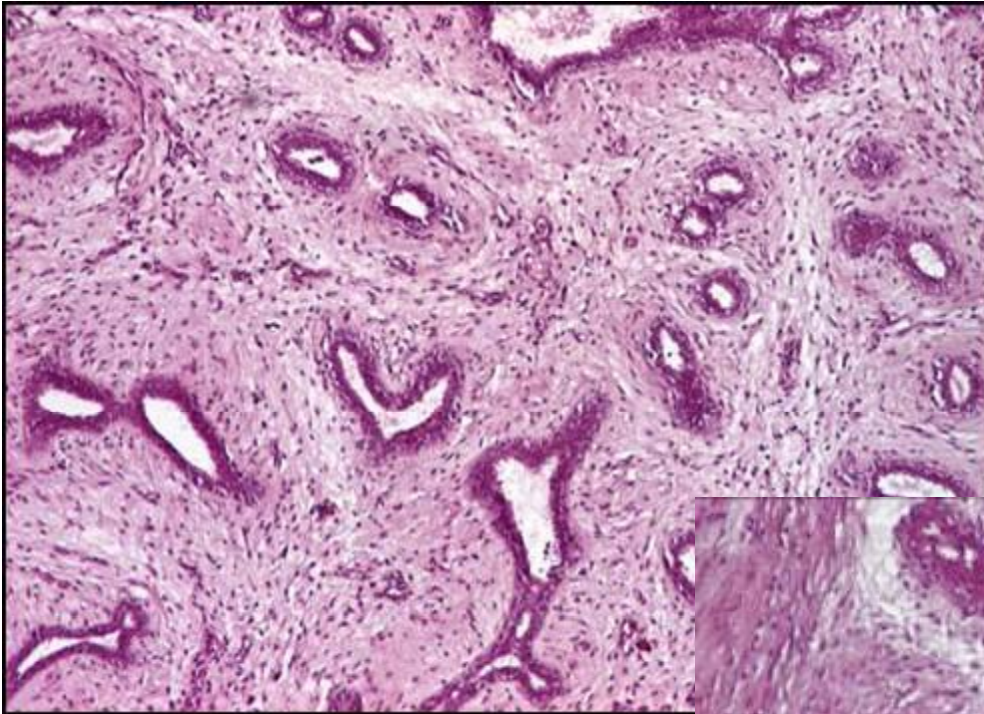

FIBROADENOM MAMAR





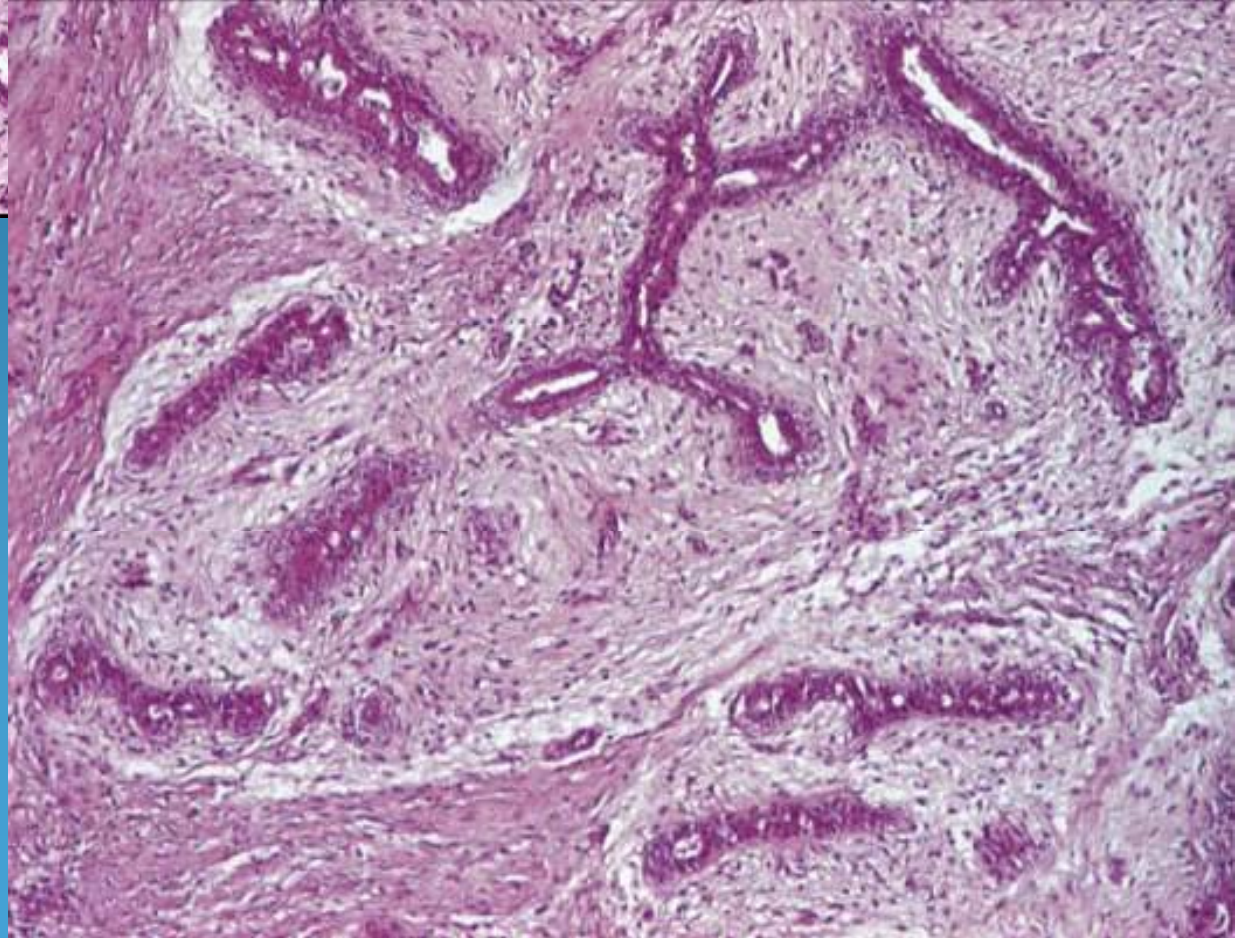

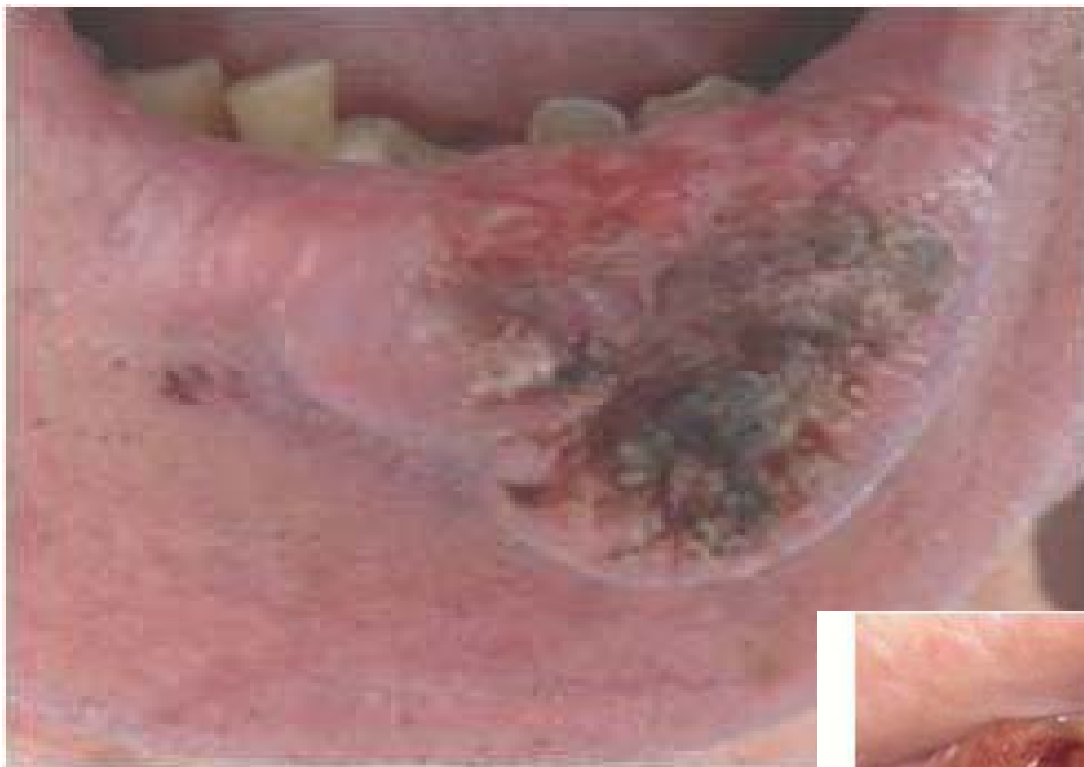

**CARCINOM VEGETANT SAU ULCERAT
AL BUZEI INFERIOARE**

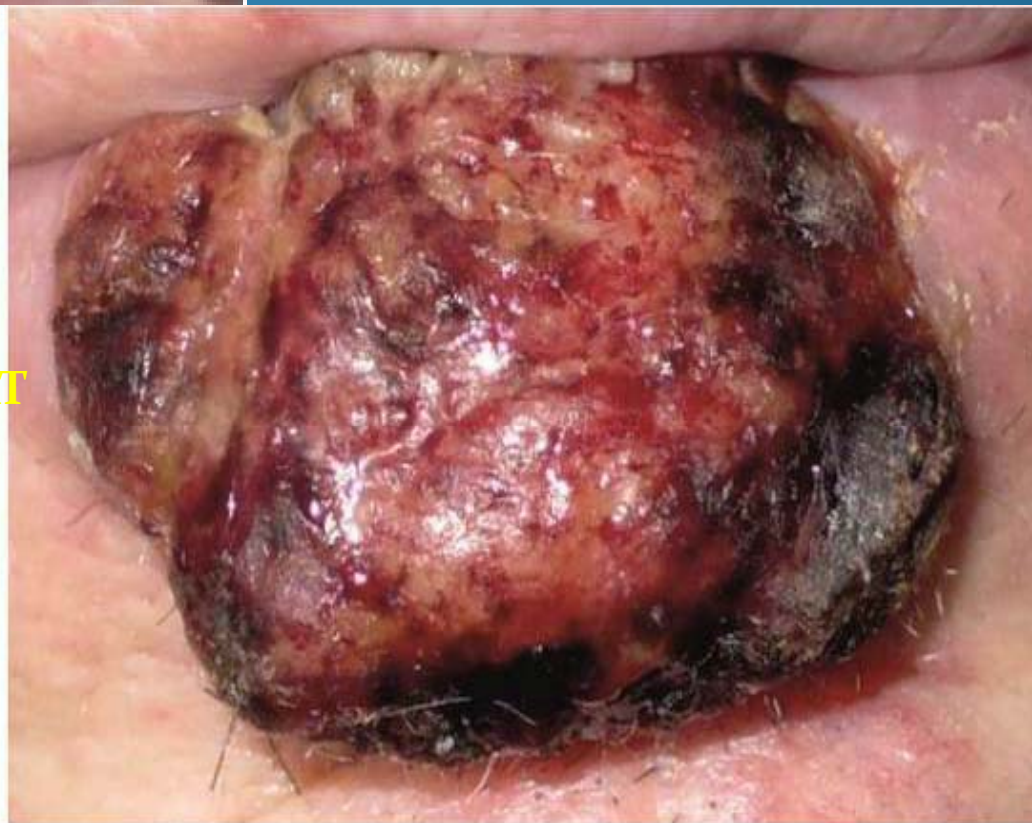

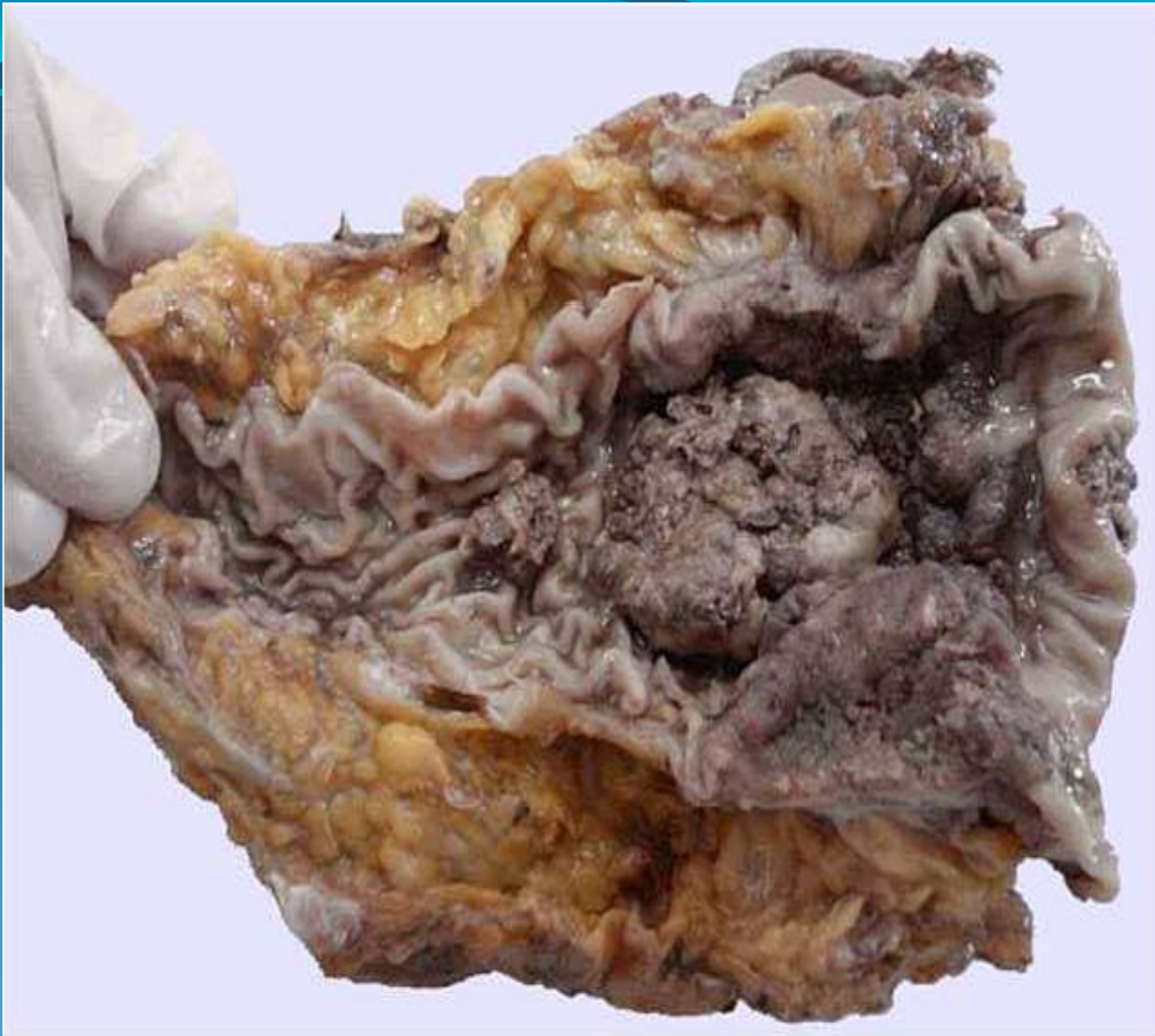

CARCINOM COLIC VEGETANT



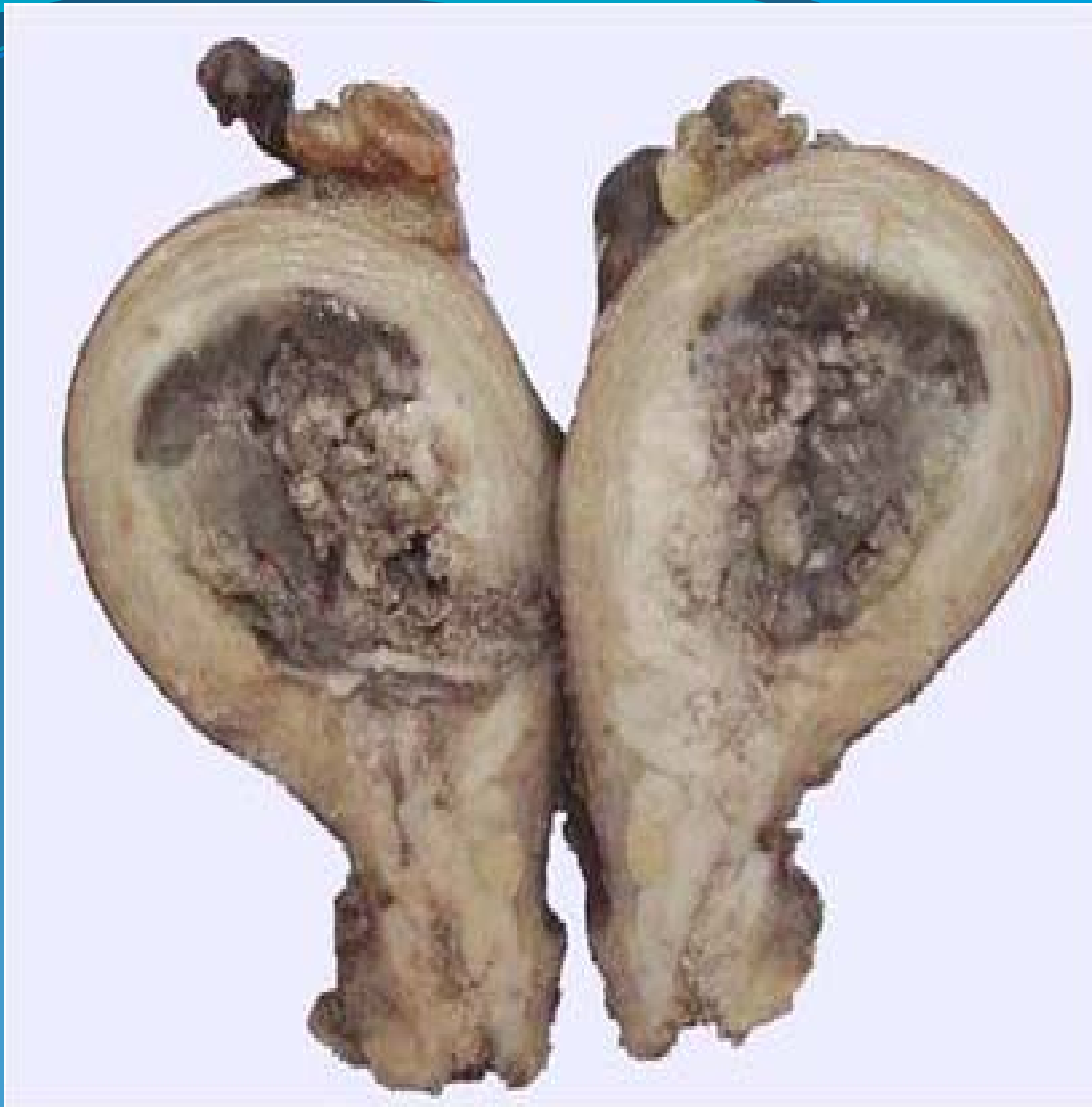

CARCINOM ENDOMETRIAL VEGETANT



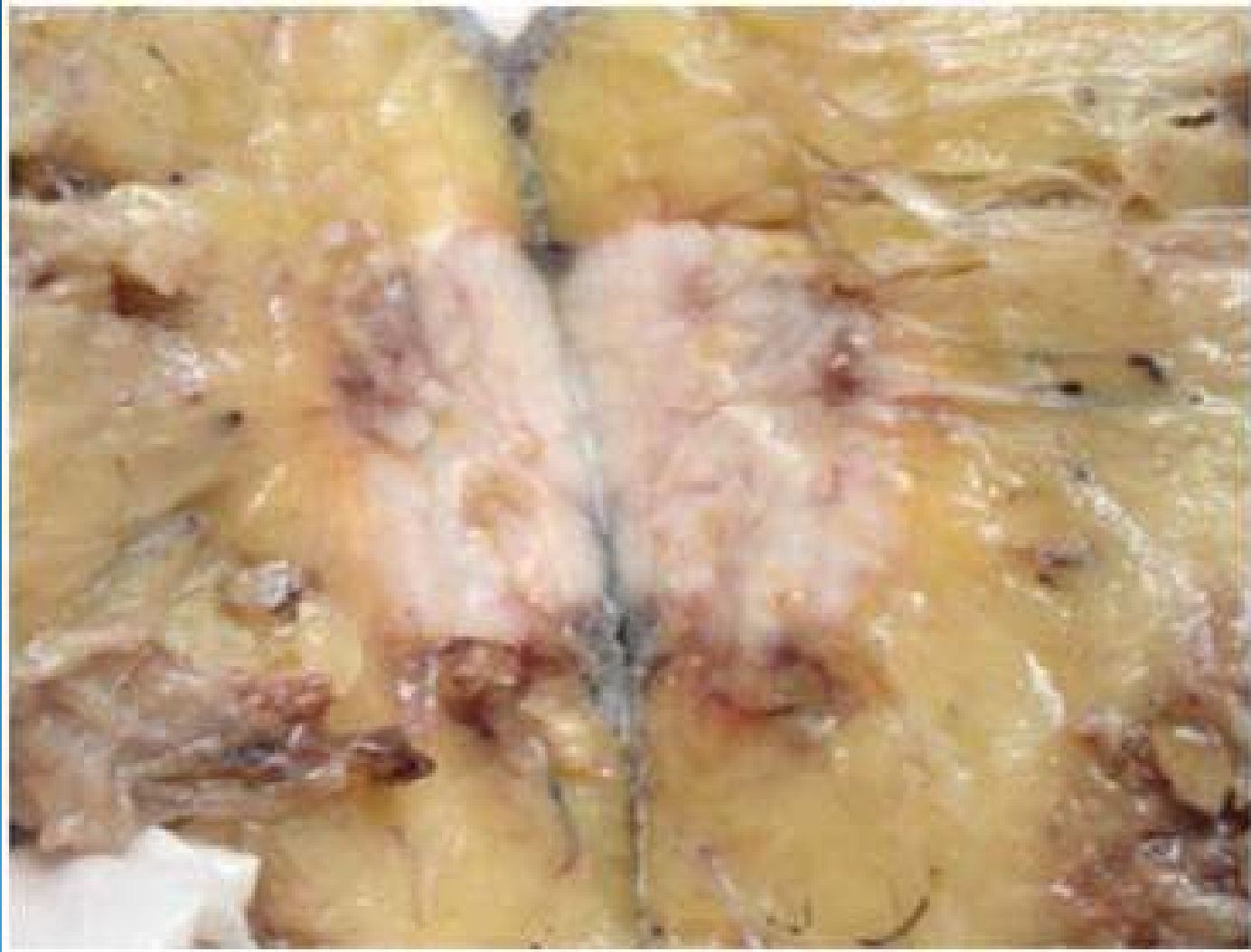

CARCINOM MAMAR INFILTRATIV



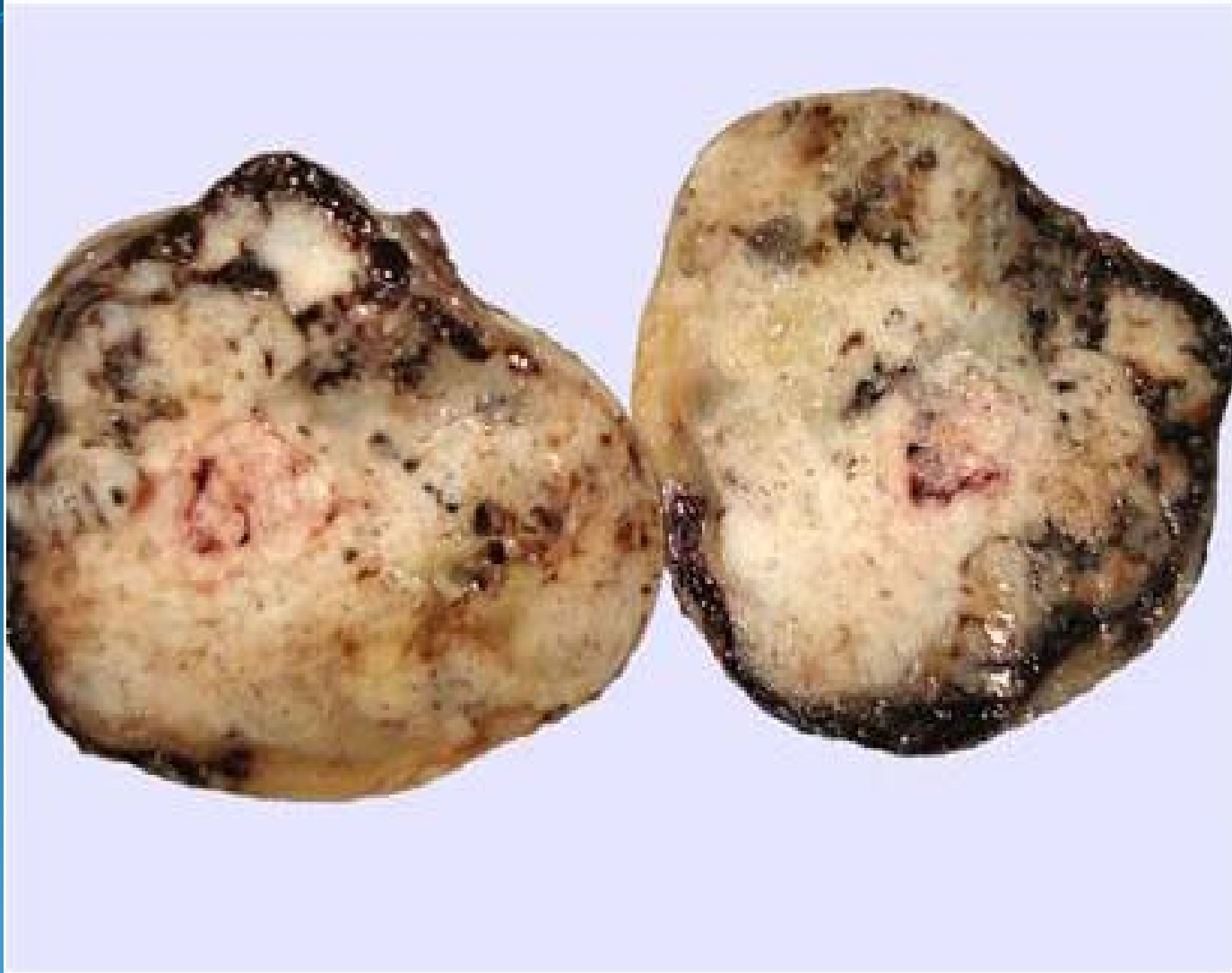

SARCOM



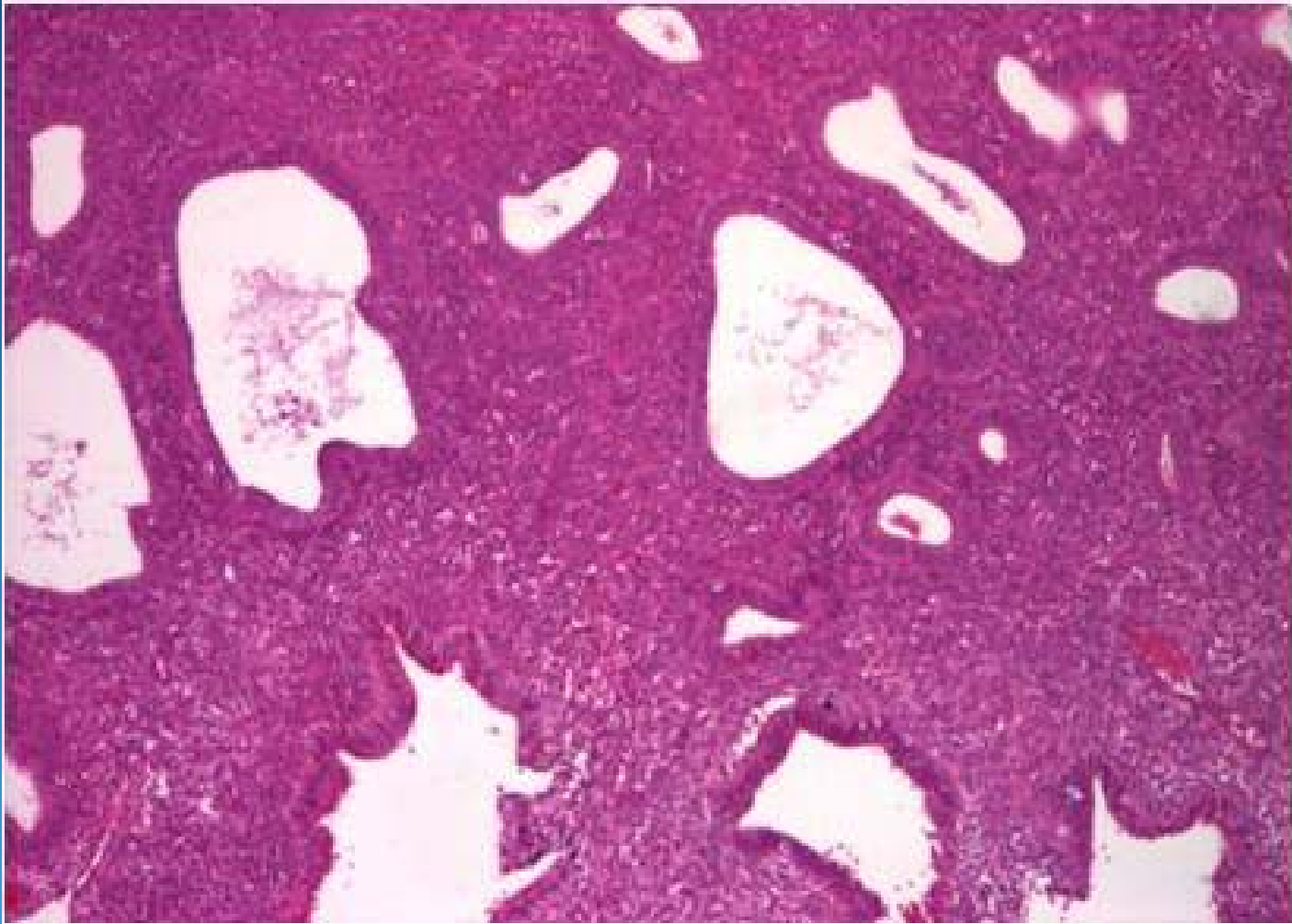

HIPERPLAZIE ENDOMETRIALA



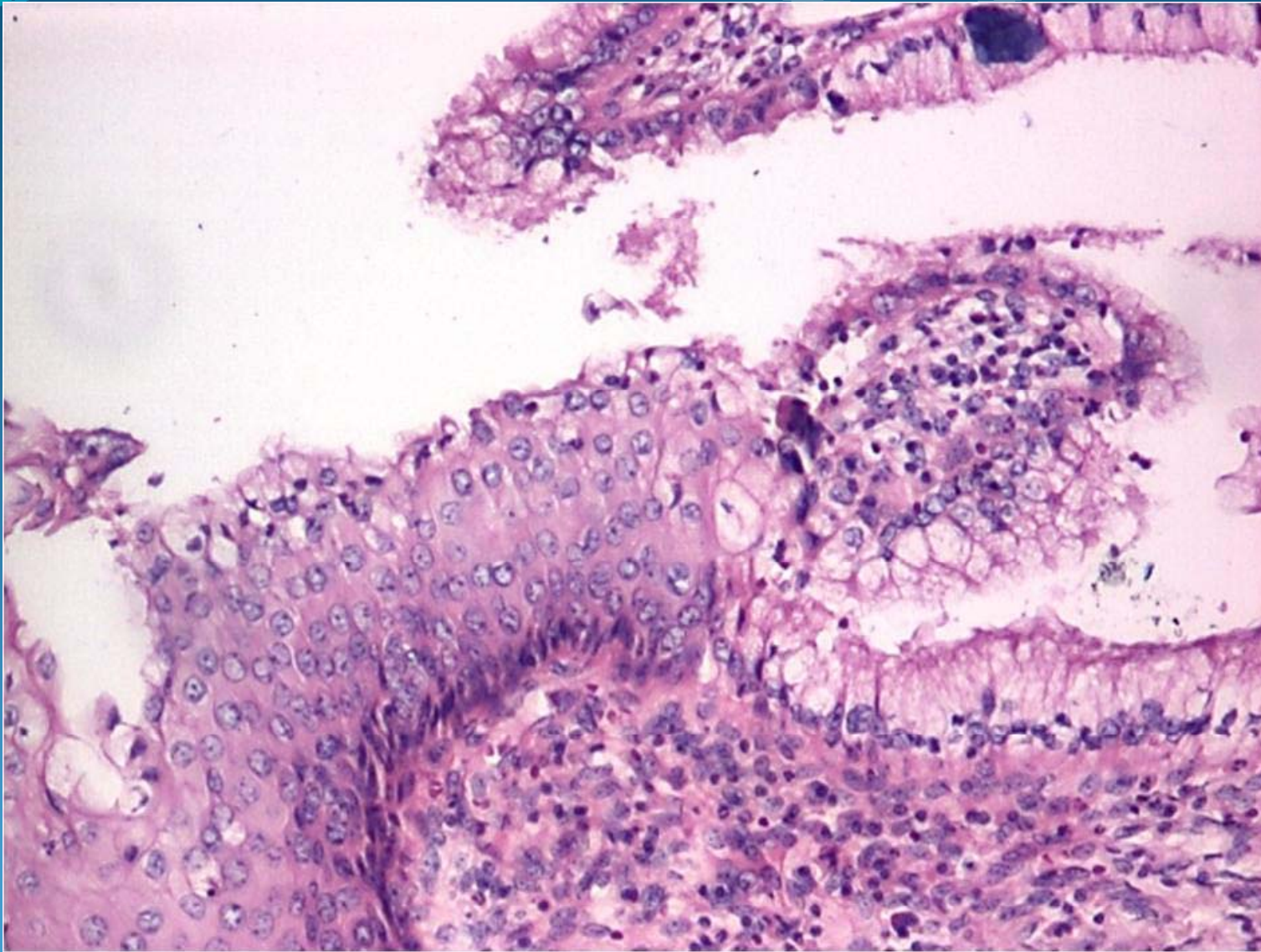

METAPLAZIE SCUAMOASA IMATURA



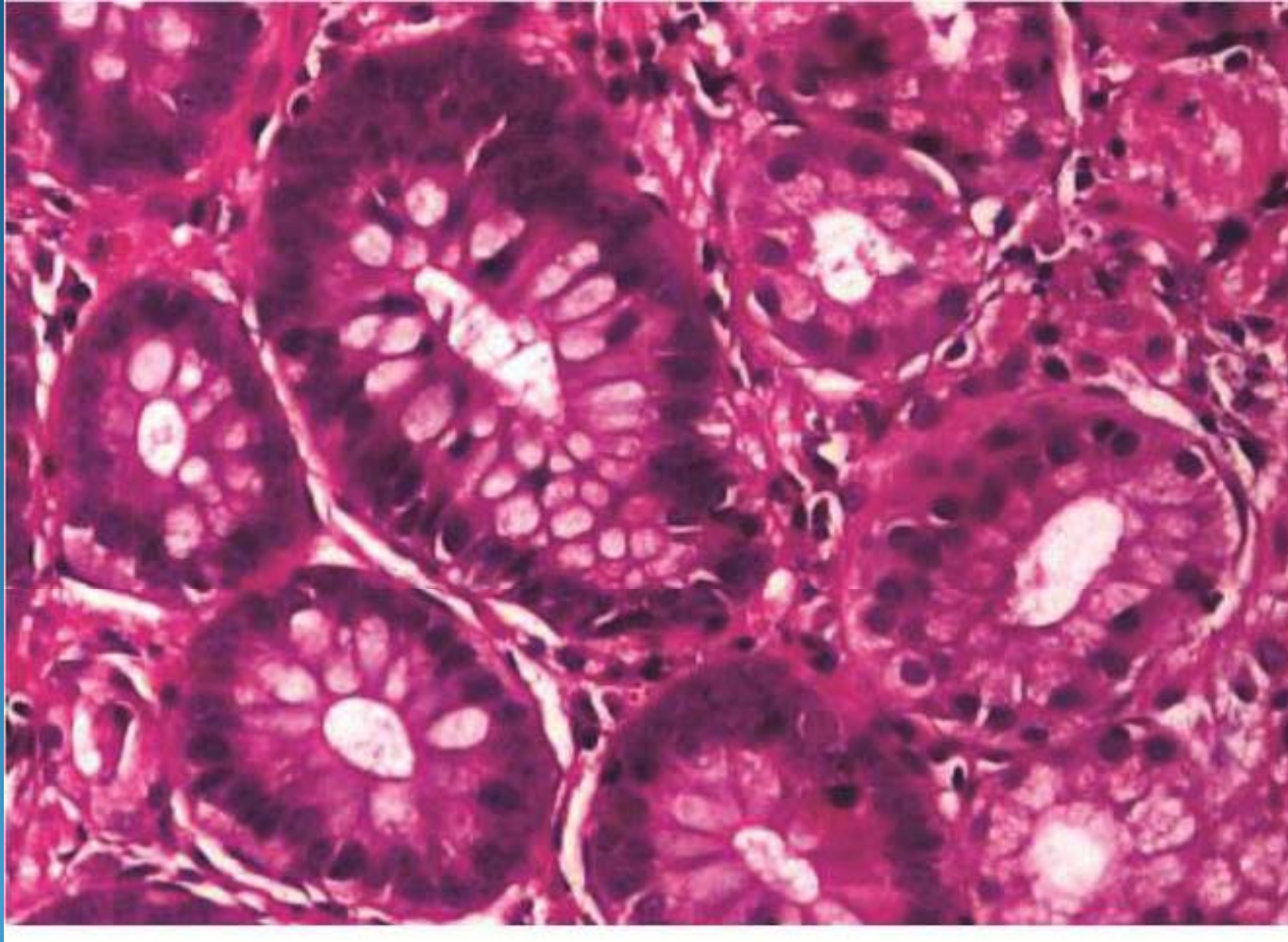

DISPLAZIE DE GRAD SCAZUT



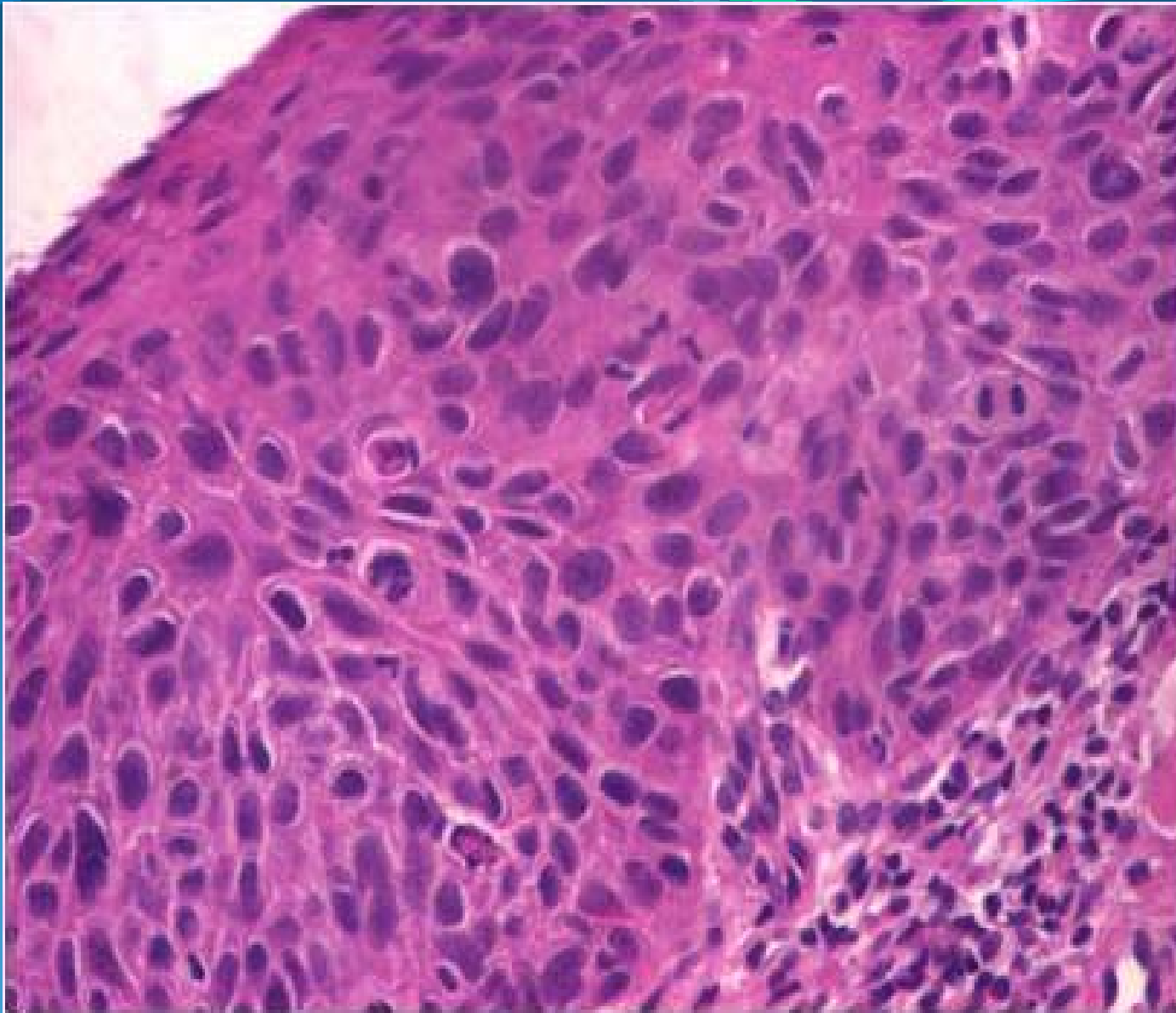

DISPLAZIE DE GRAD INALT



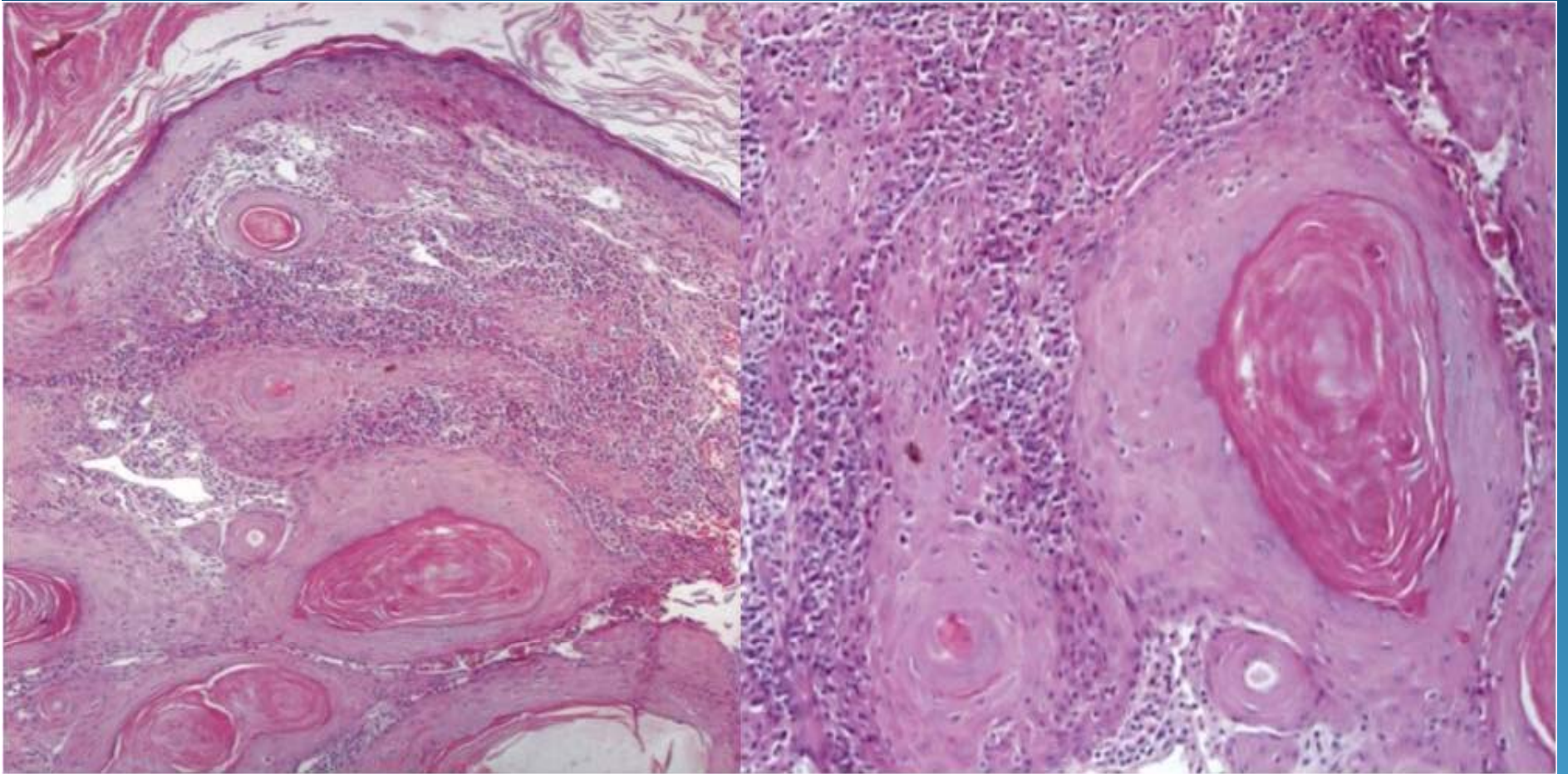

CARCINOM SCUAMOS BINE DIFERENTIAT



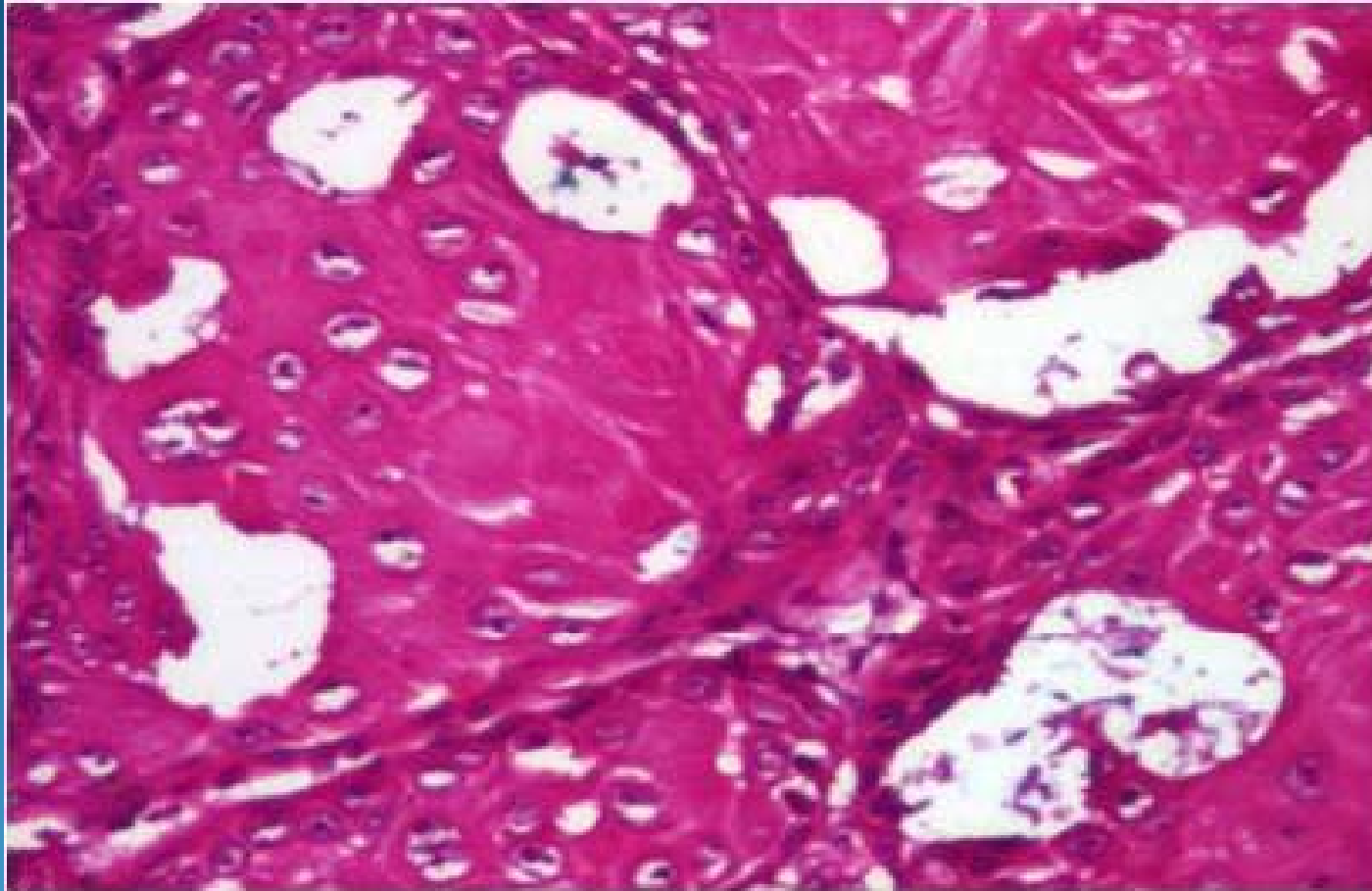

**CARCINOM SCUAMOS, FORMA
ADENOIDA**



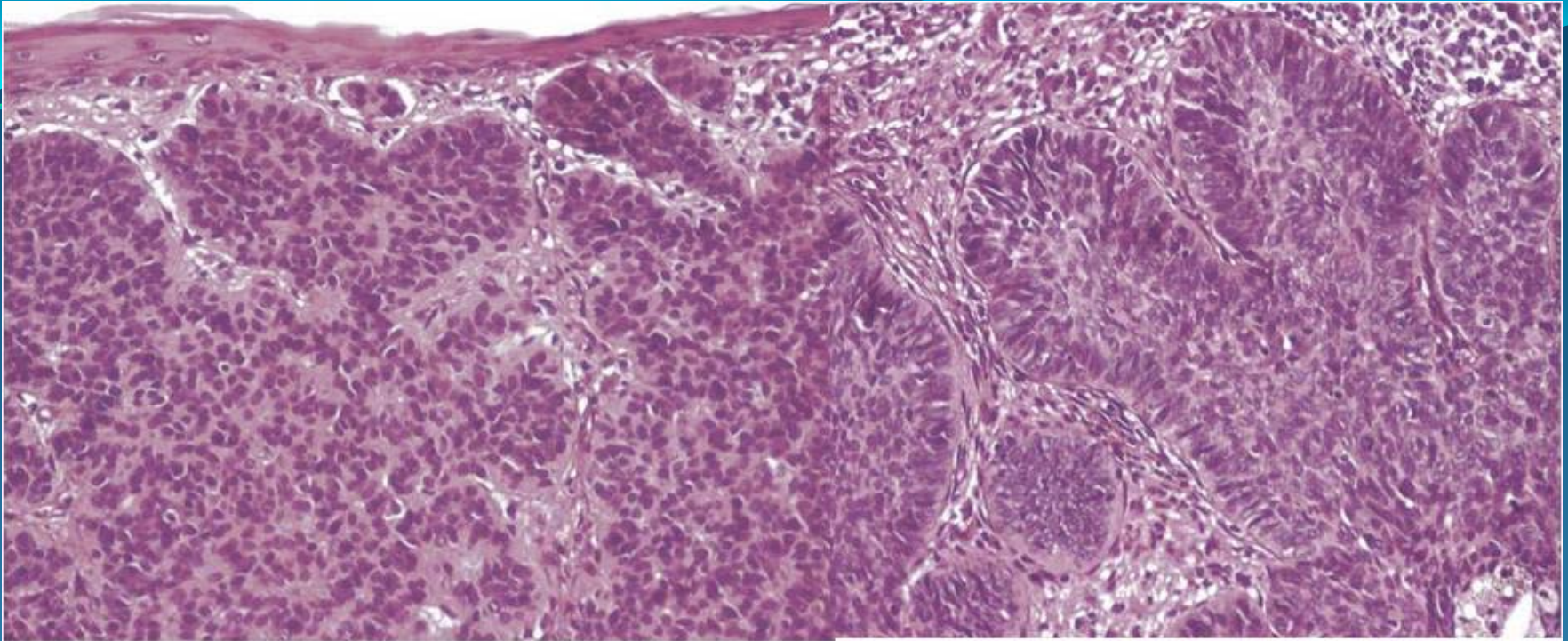

CARCINOM BAZOCELULAR



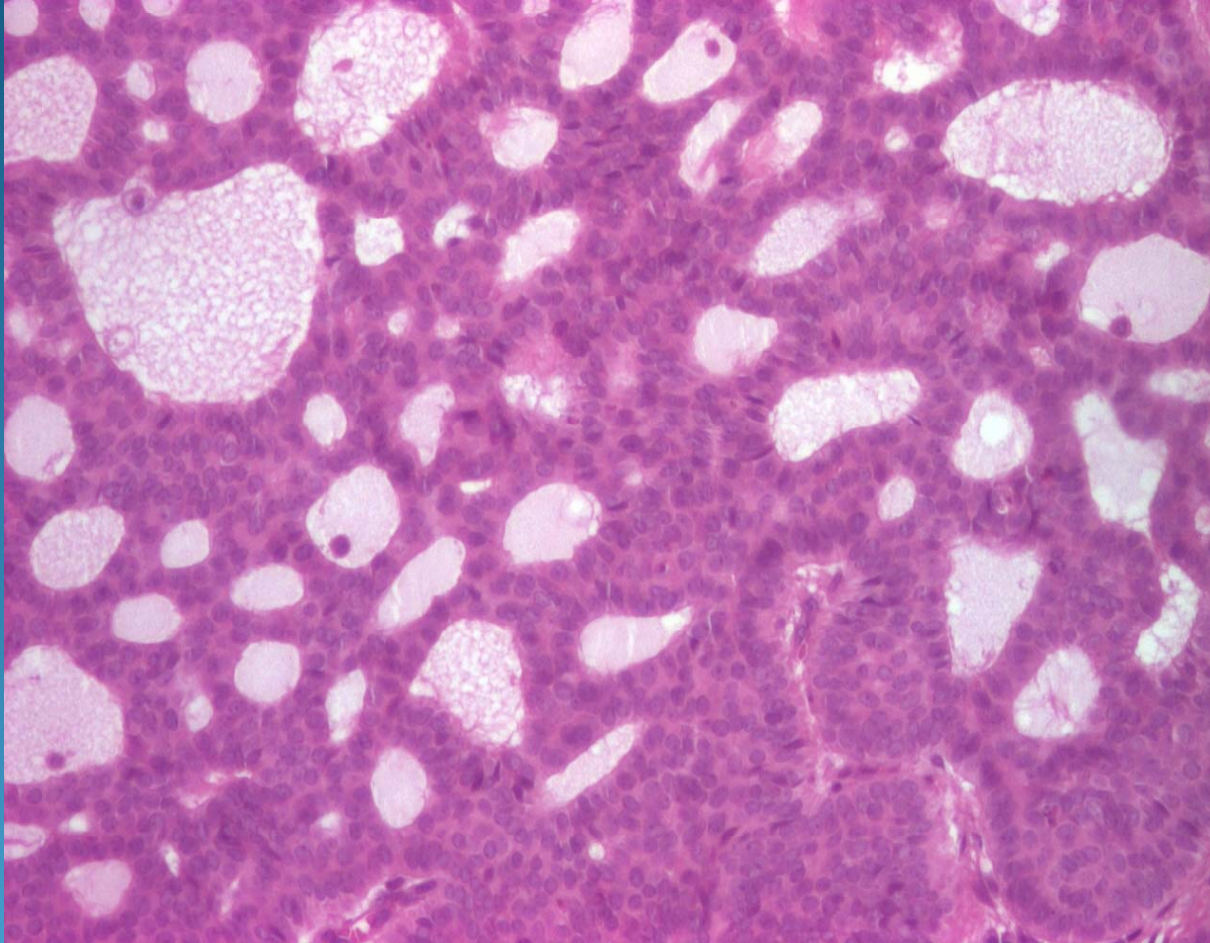

**CARCINOM BAZOCELULAR, FORMA
ADENOIDA**



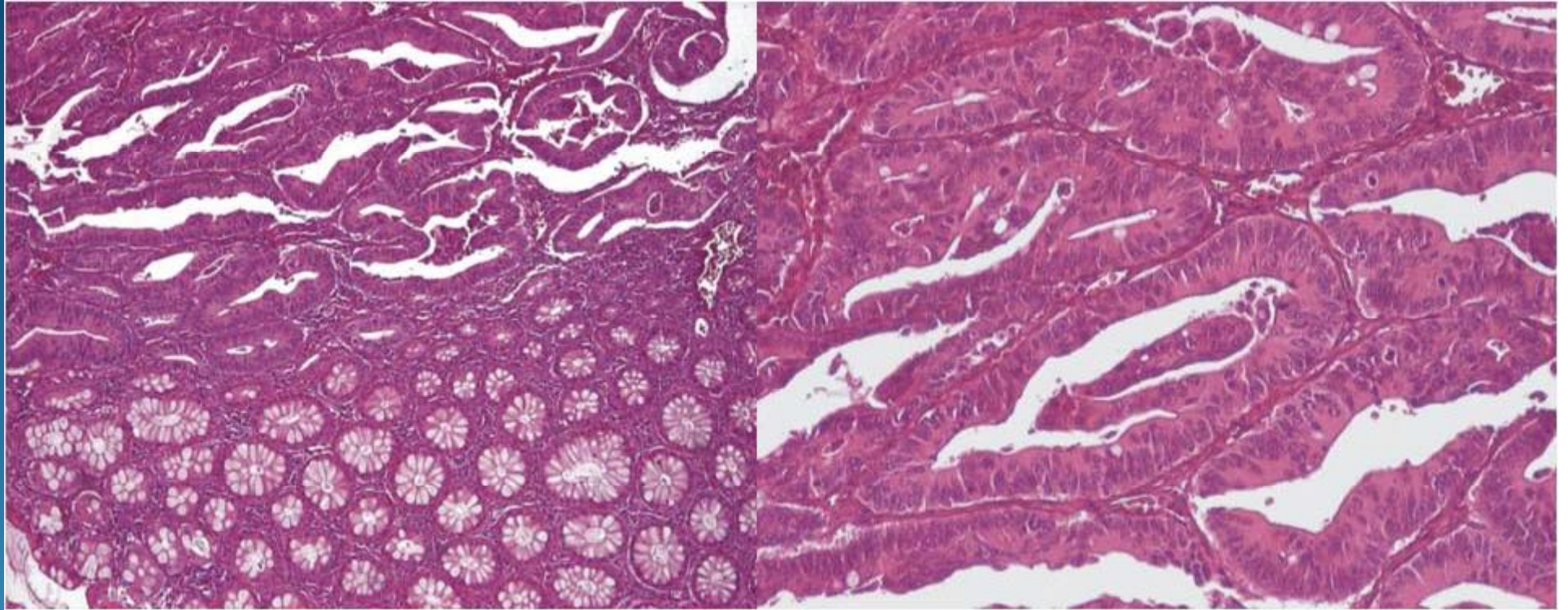

**ADENOCARCINOM COLIC MODERAT
DIFFERENTIAT**



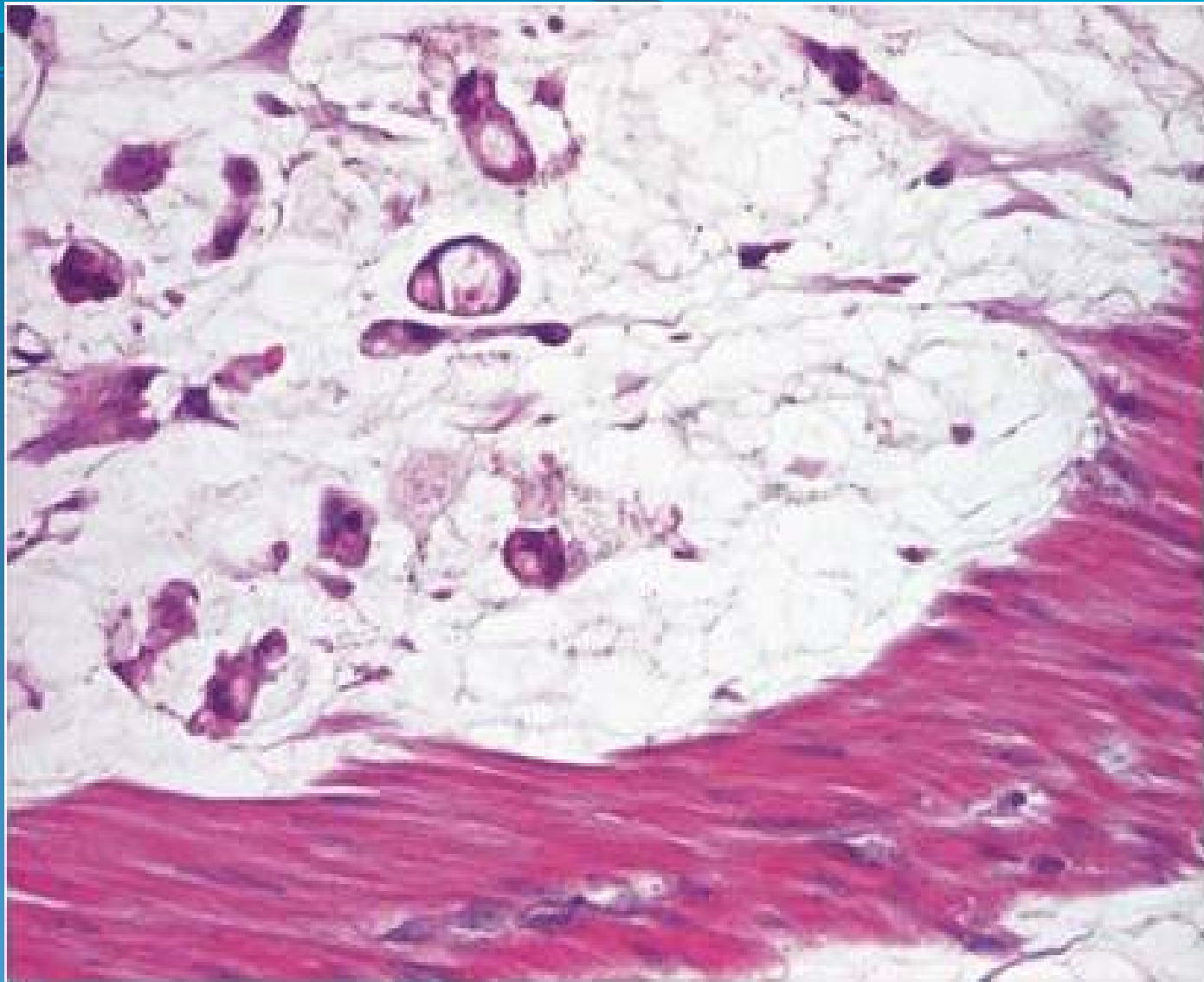

CARCINOM MUCINOS



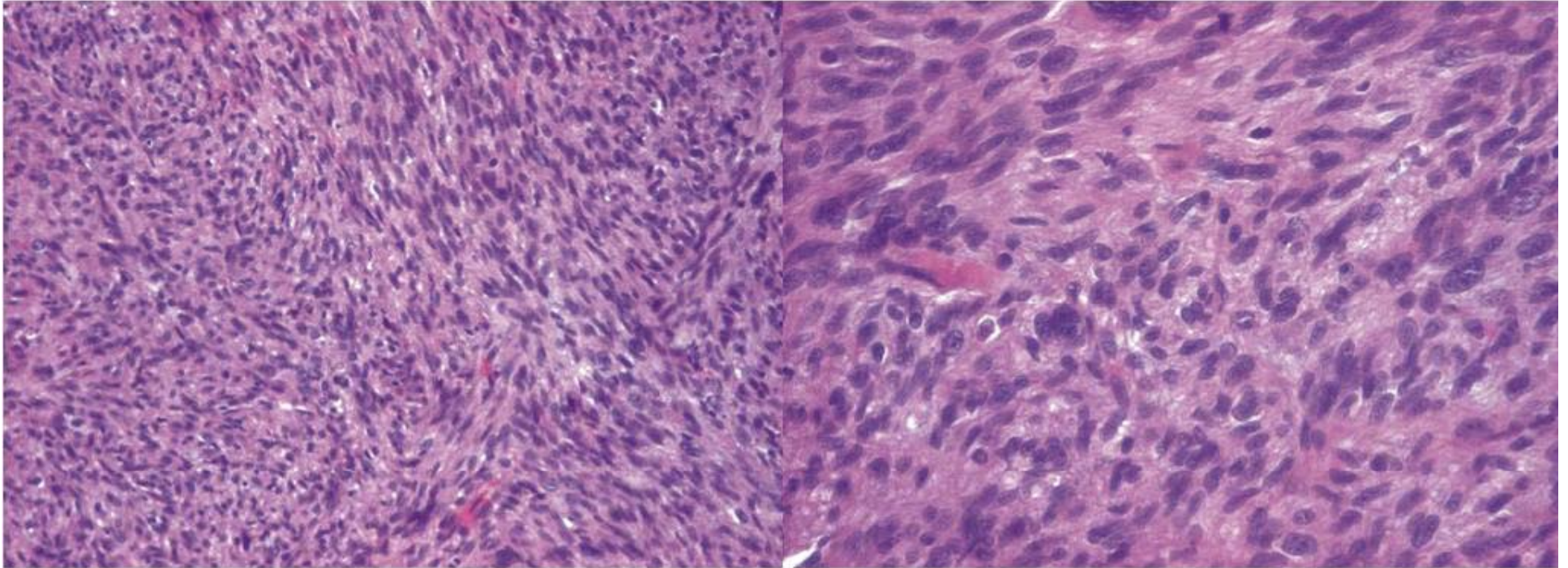

LEIOMIOSARCOM



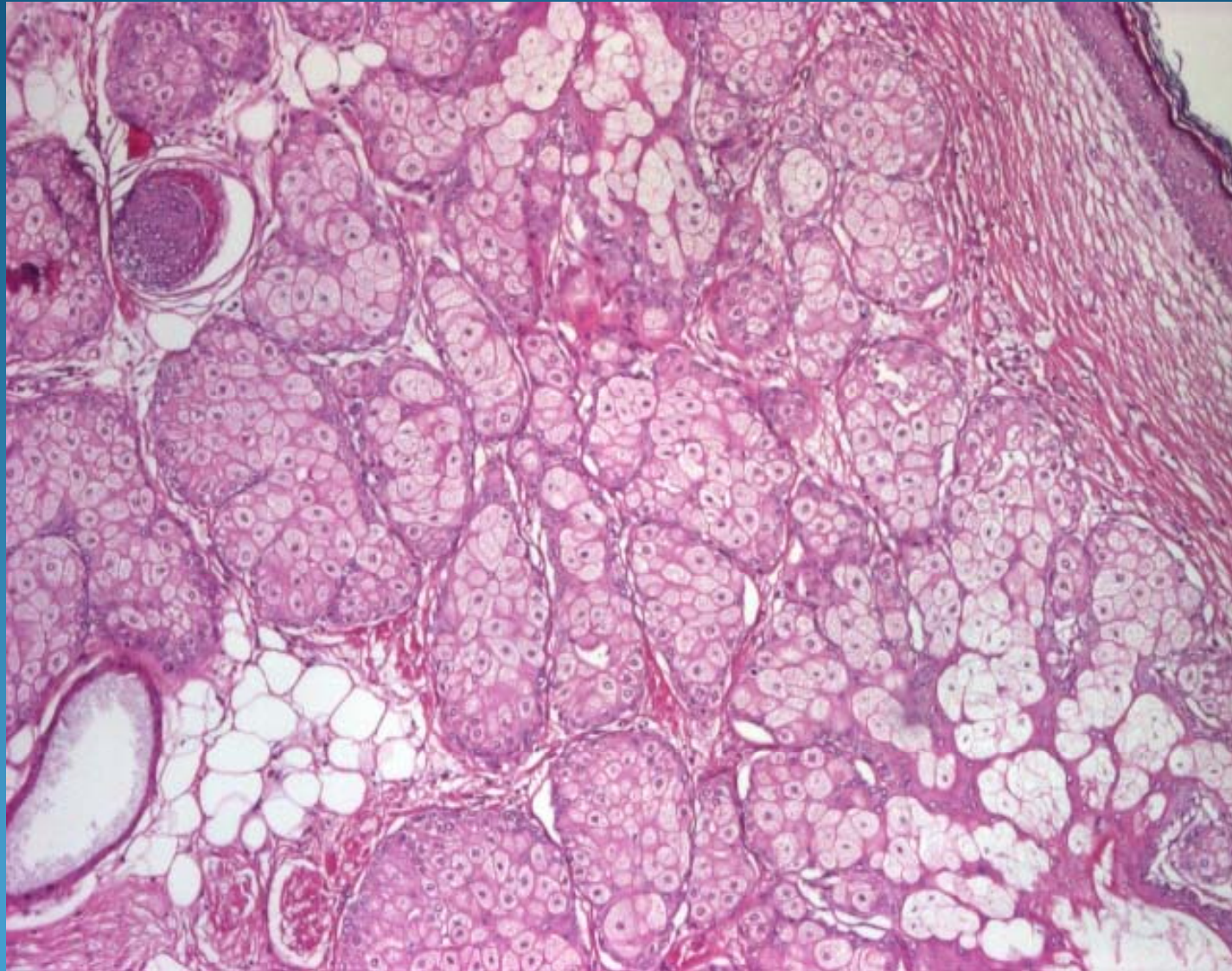

CHIST DERMOID