

Varietăți macroscopice ale inflamației tuberculoase

▶ LEZIUNI NODULARE, CIRCUMSCRISE

- ▶ Granulații miliare
- ▶ Nodulii simpli
- ▶ Nodulii acinoși
- ▶ Tuberculomul

▶ LEZIUNI DIFUZE

- ▶ Pleurezii
- ▶ Pneumonii

▶ LEZIUNI ULCERATIVE

- ▶ Ulcerația
- ▶ Fistula
- ▶ Caverna



Granulații miliare-TBC







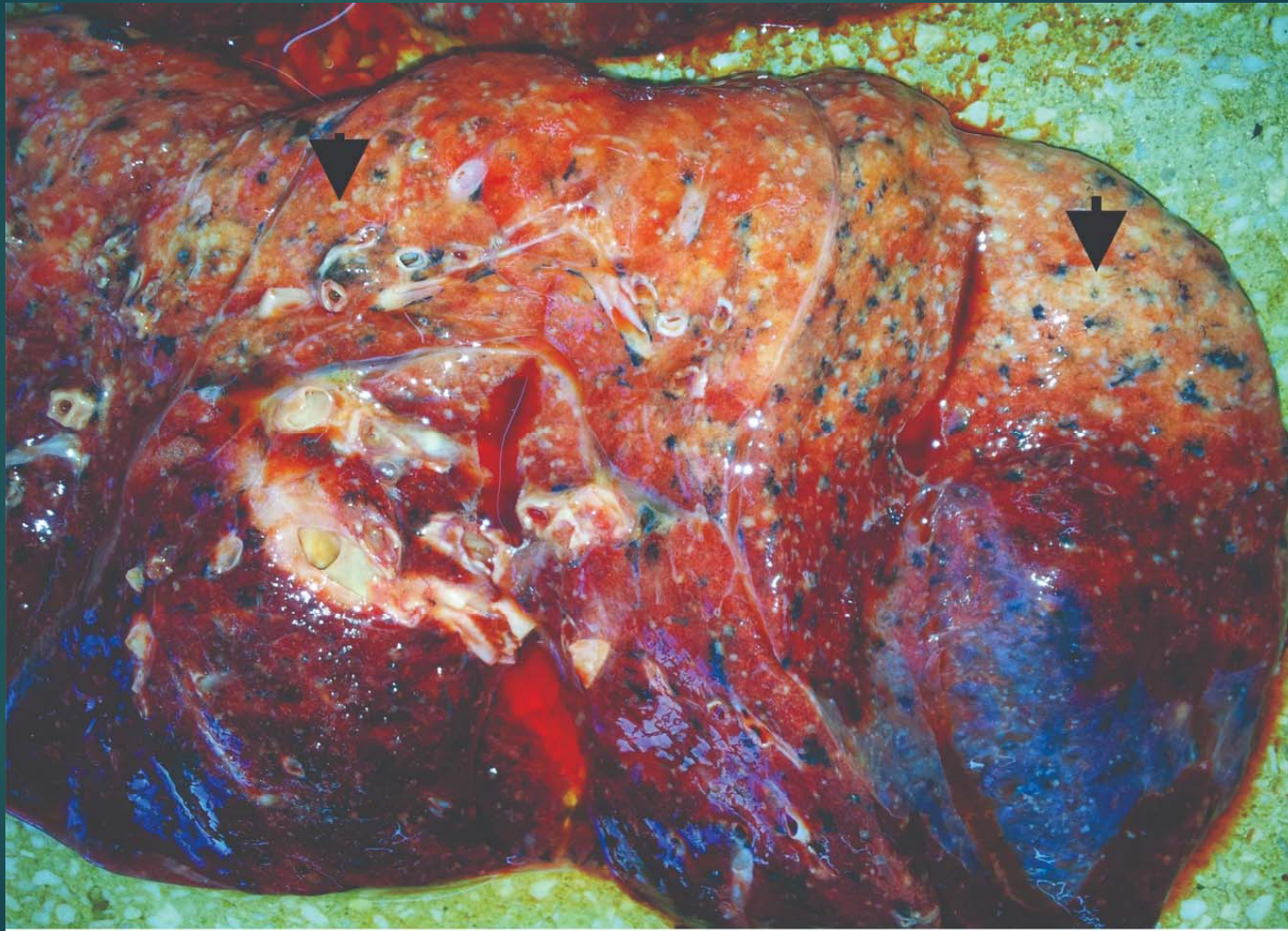

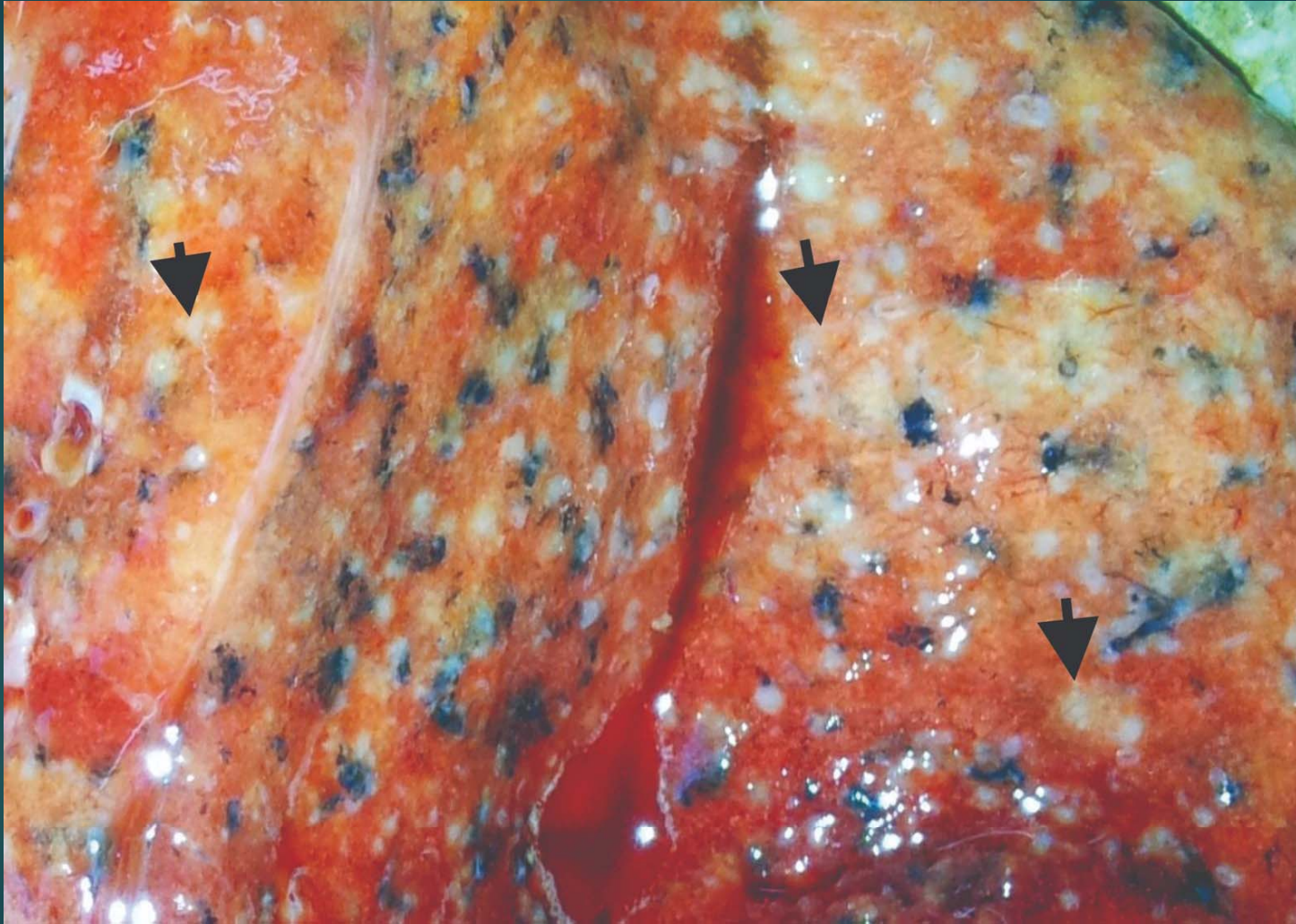

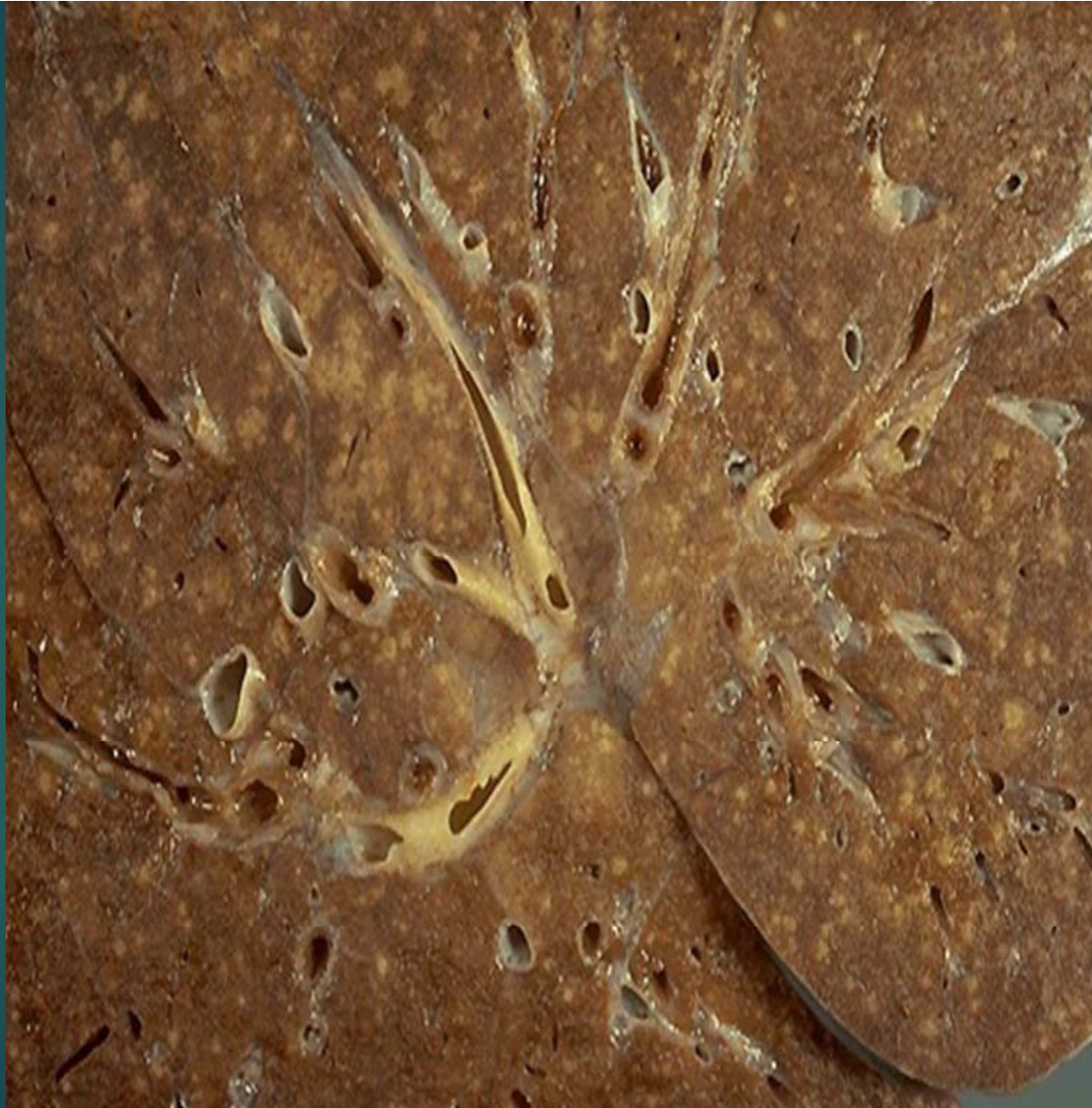

Nodulii simplii - TBC





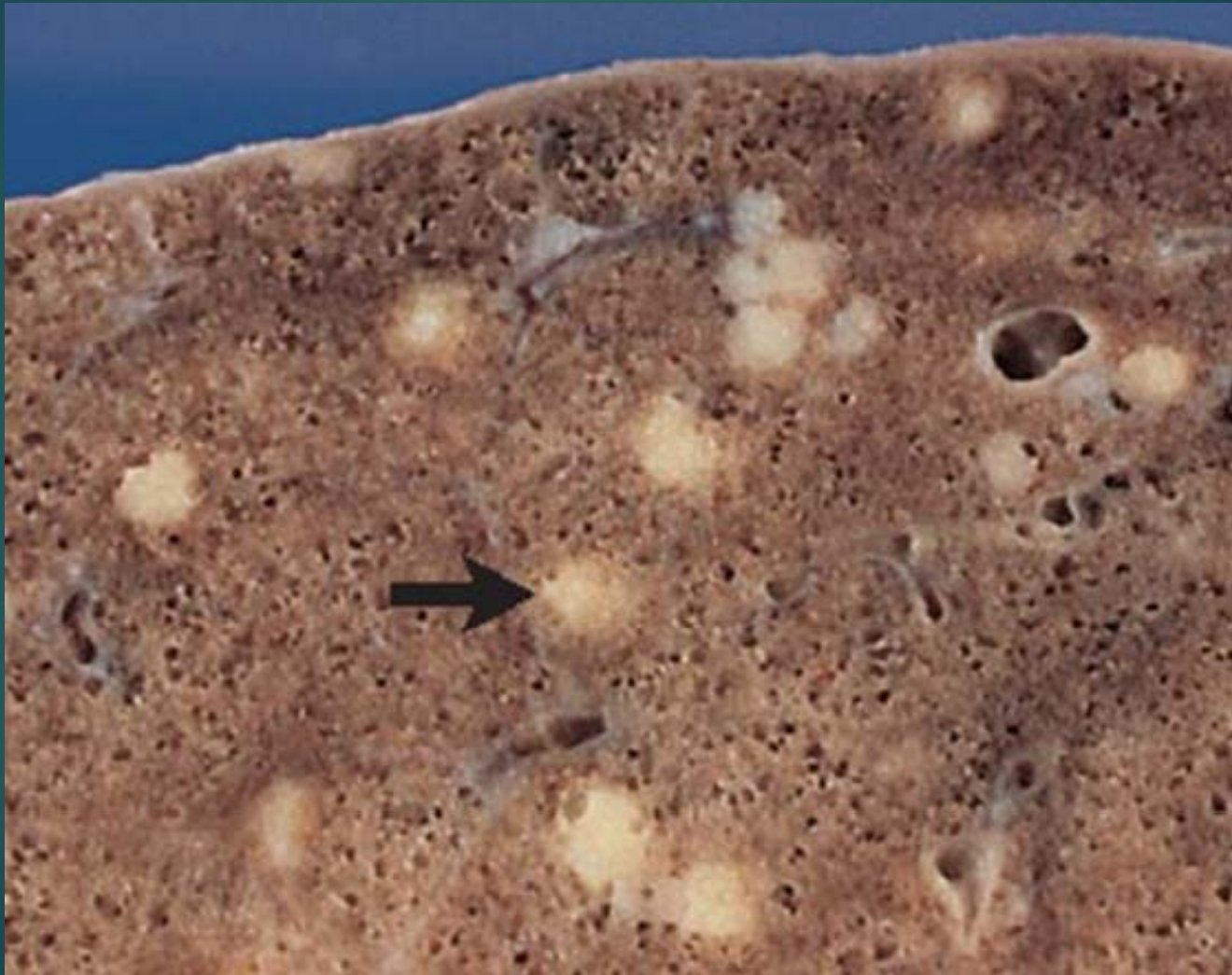

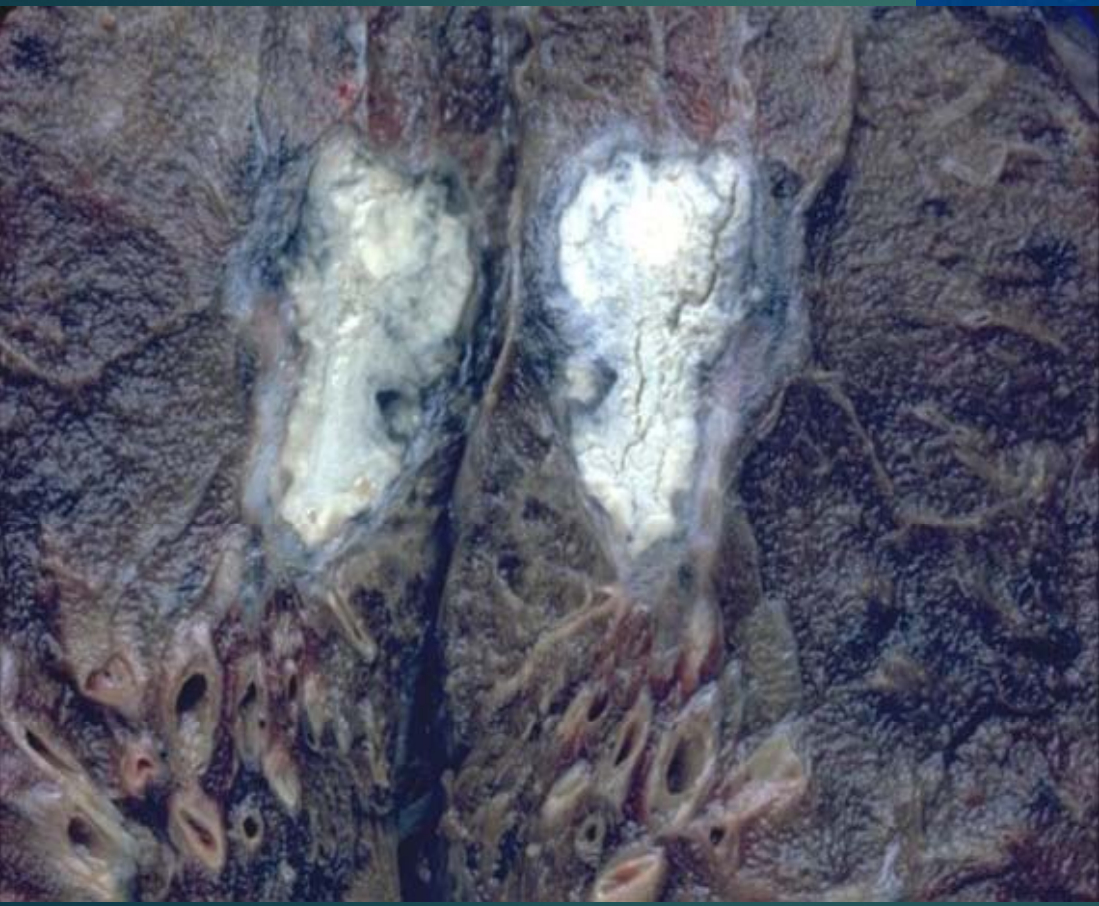

Nodulii acinoși - TBC



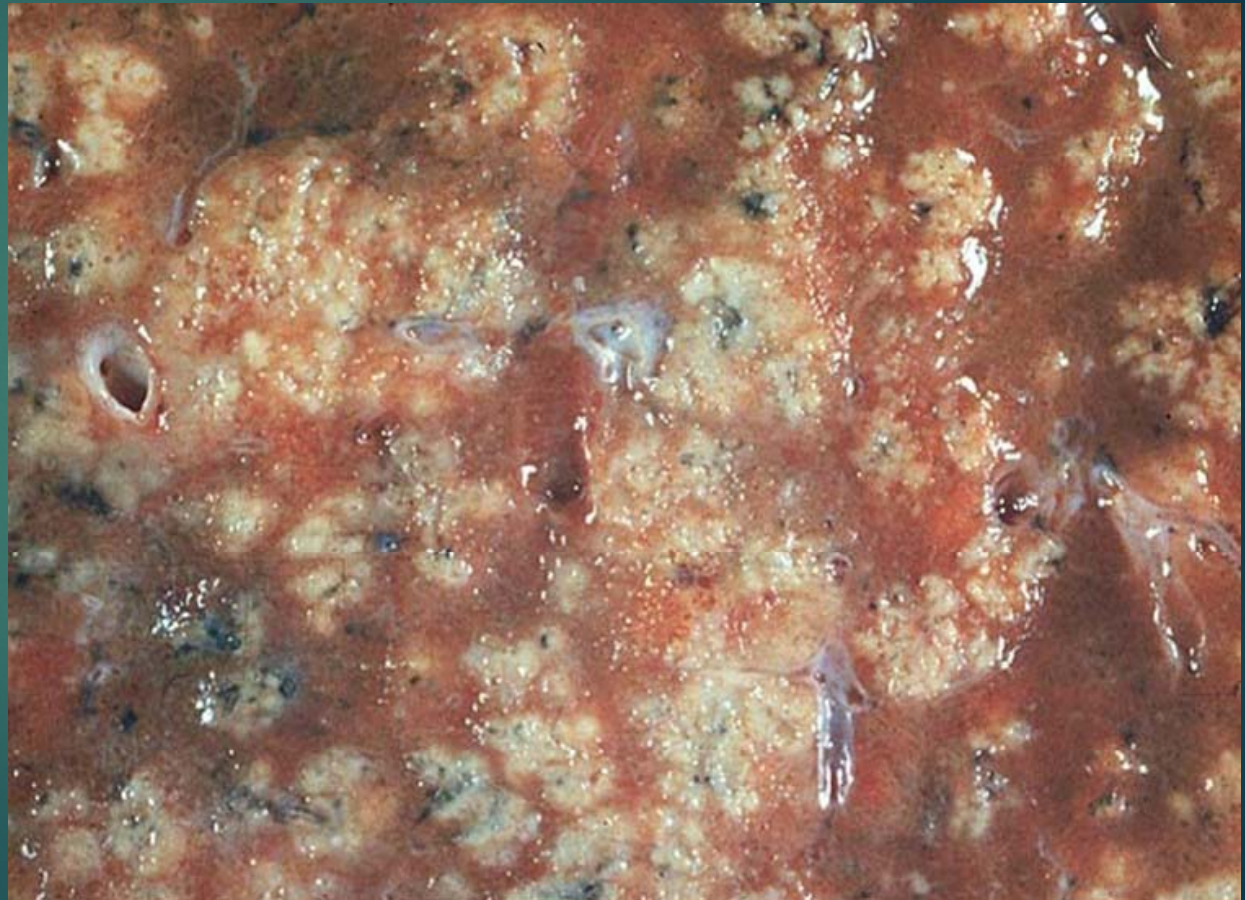

Tuberculomul - TBC



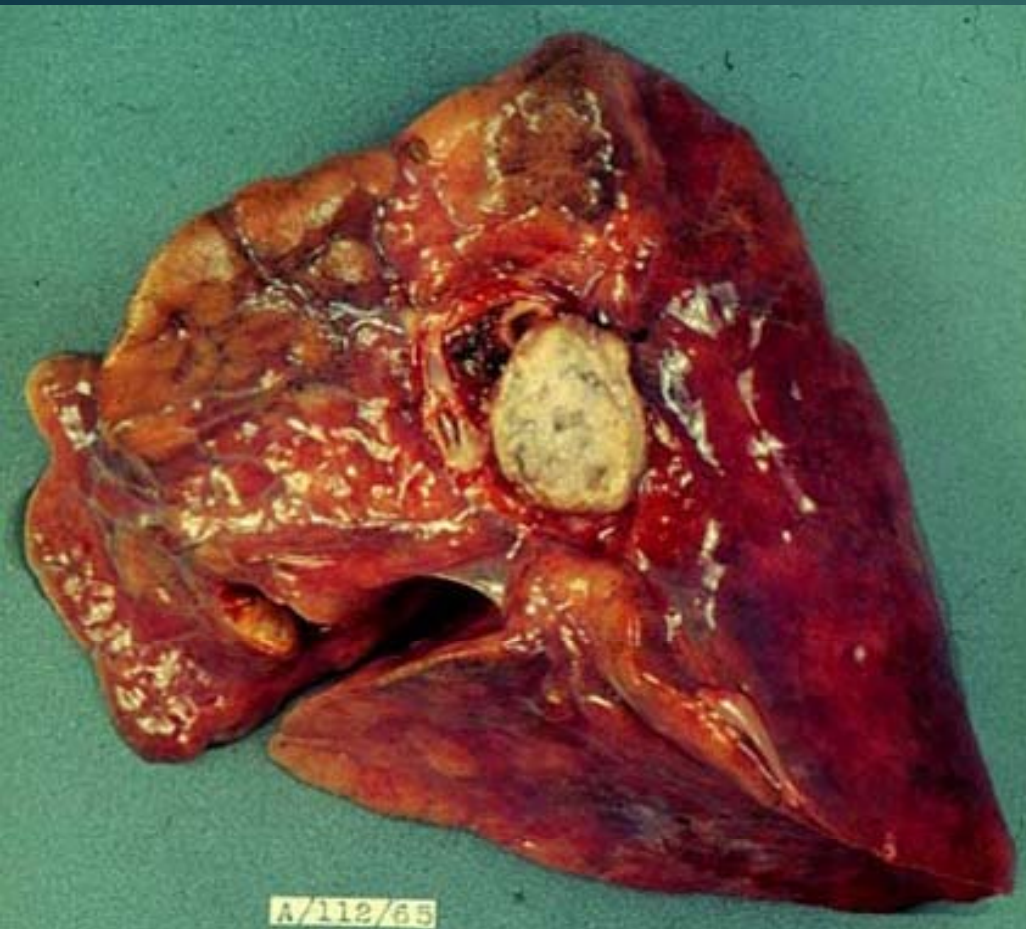

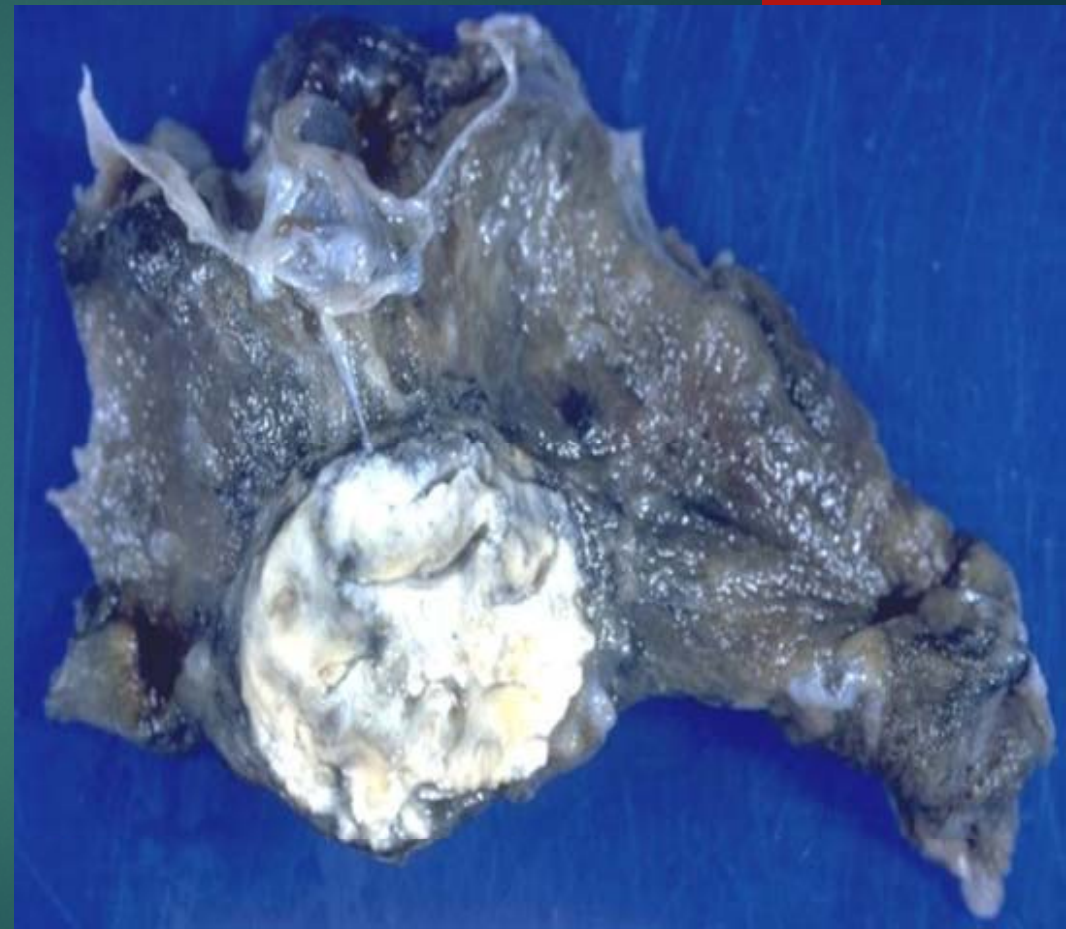

Bronhopneumonia - TBC



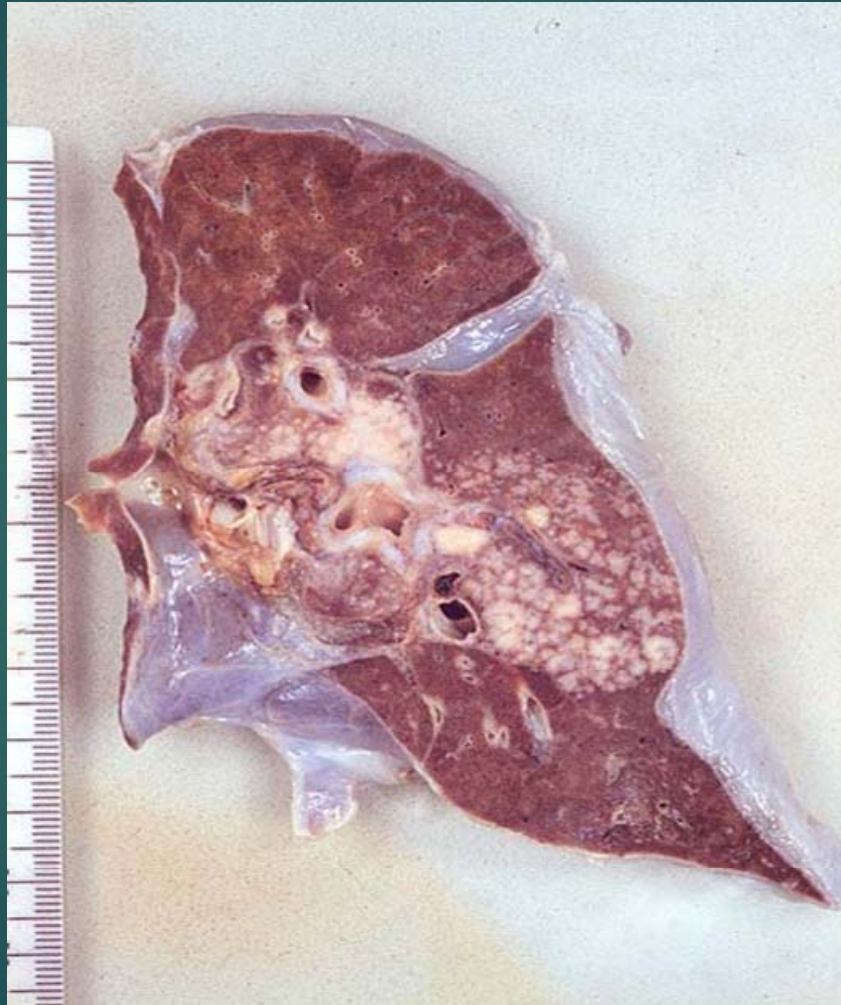

Pneumonia - TBC

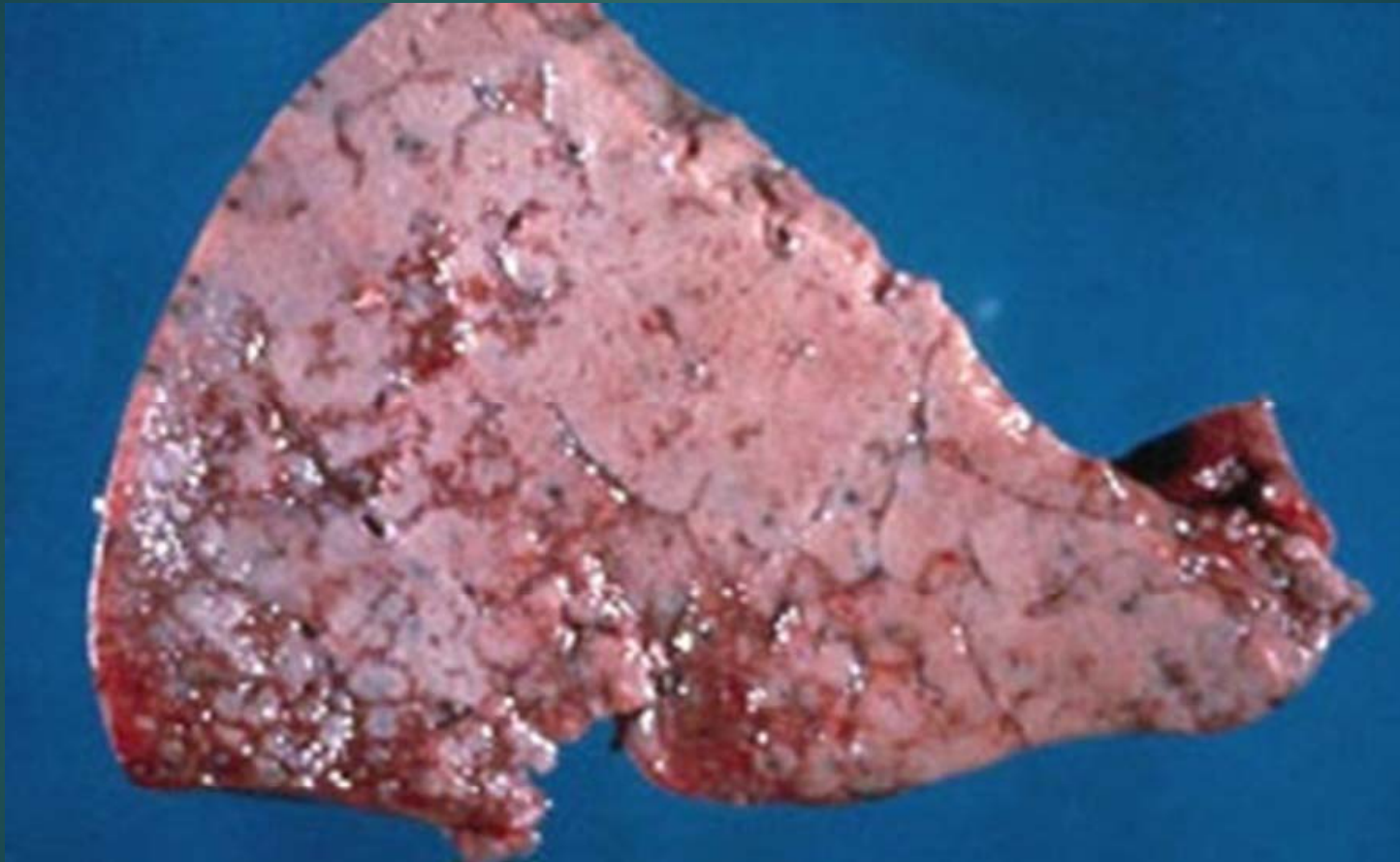

Caverna tuberculoasă



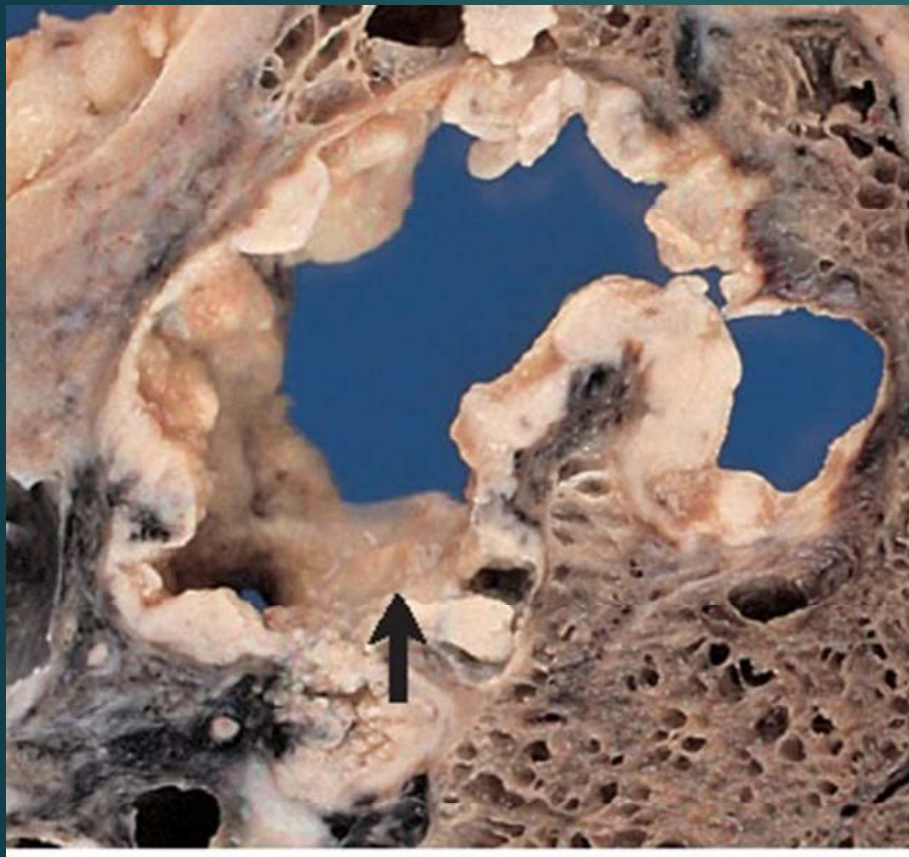

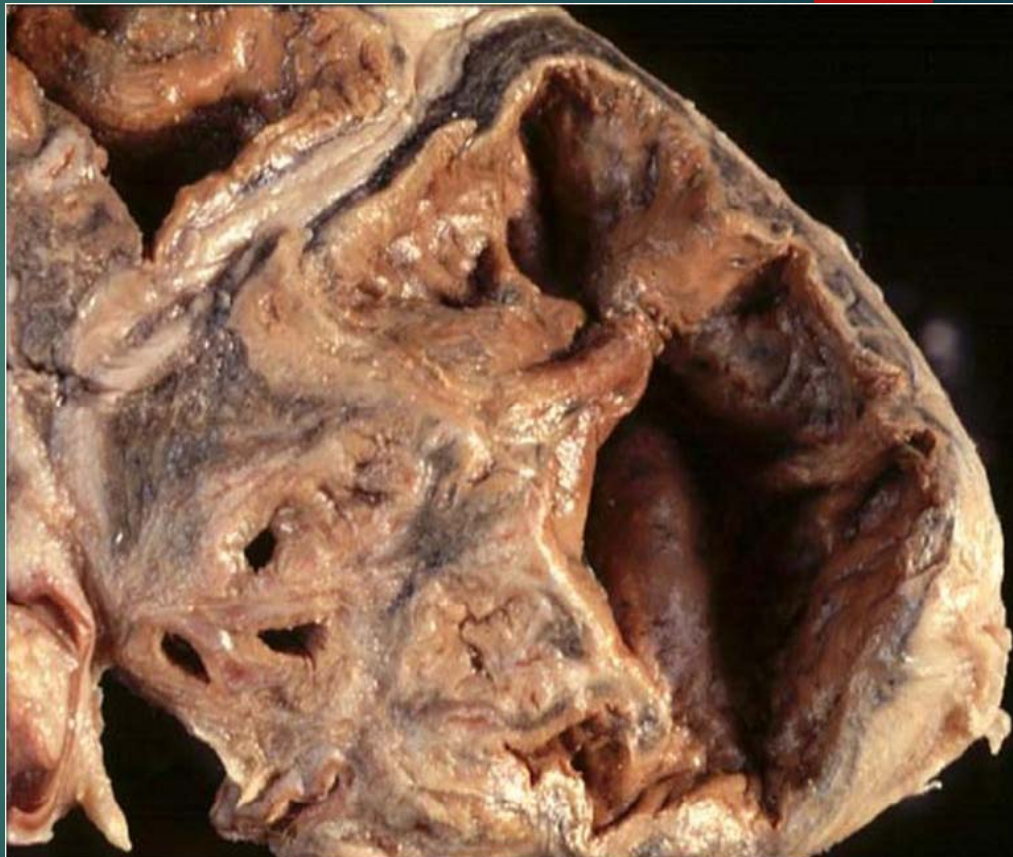

Rinichi – TBC (rinichi mastic)

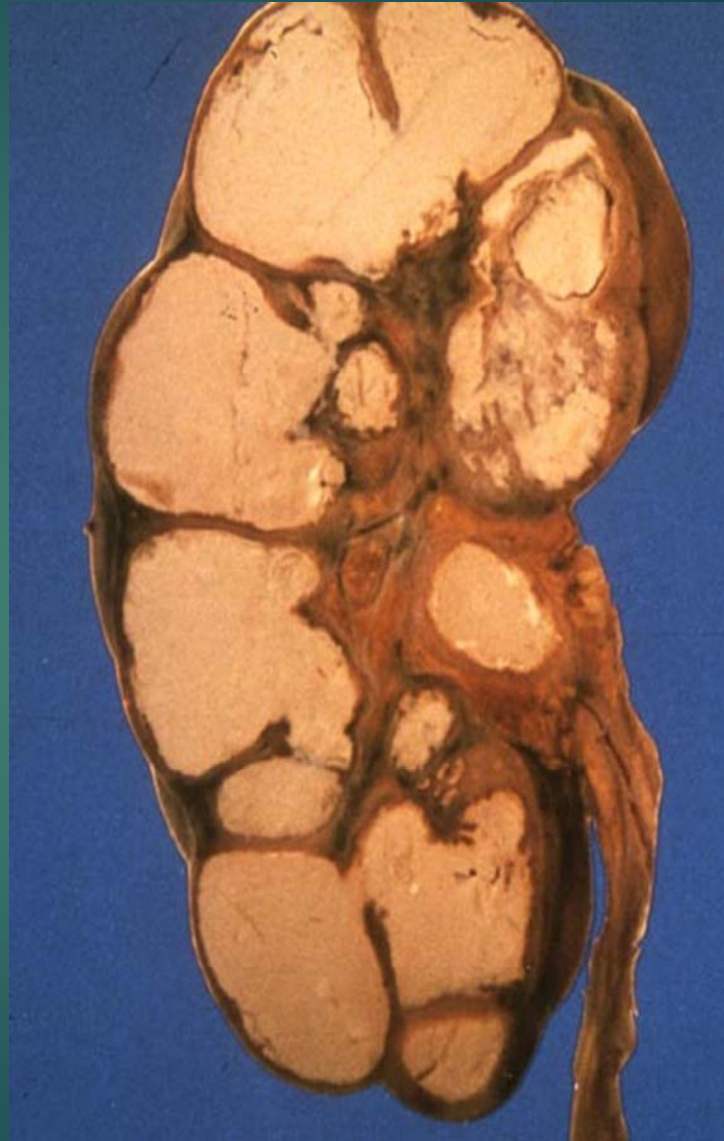

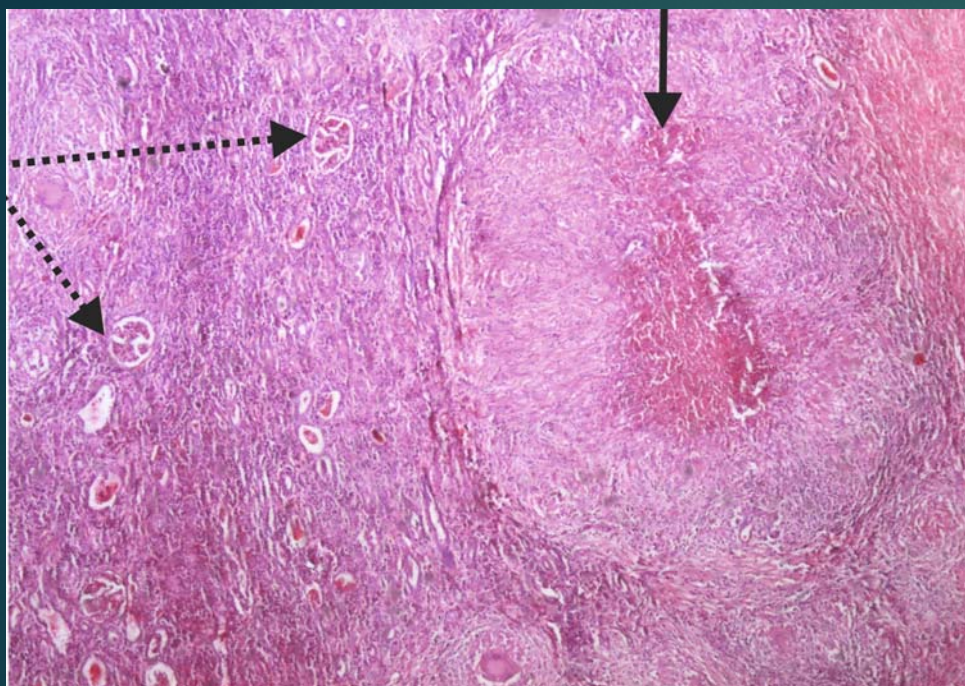

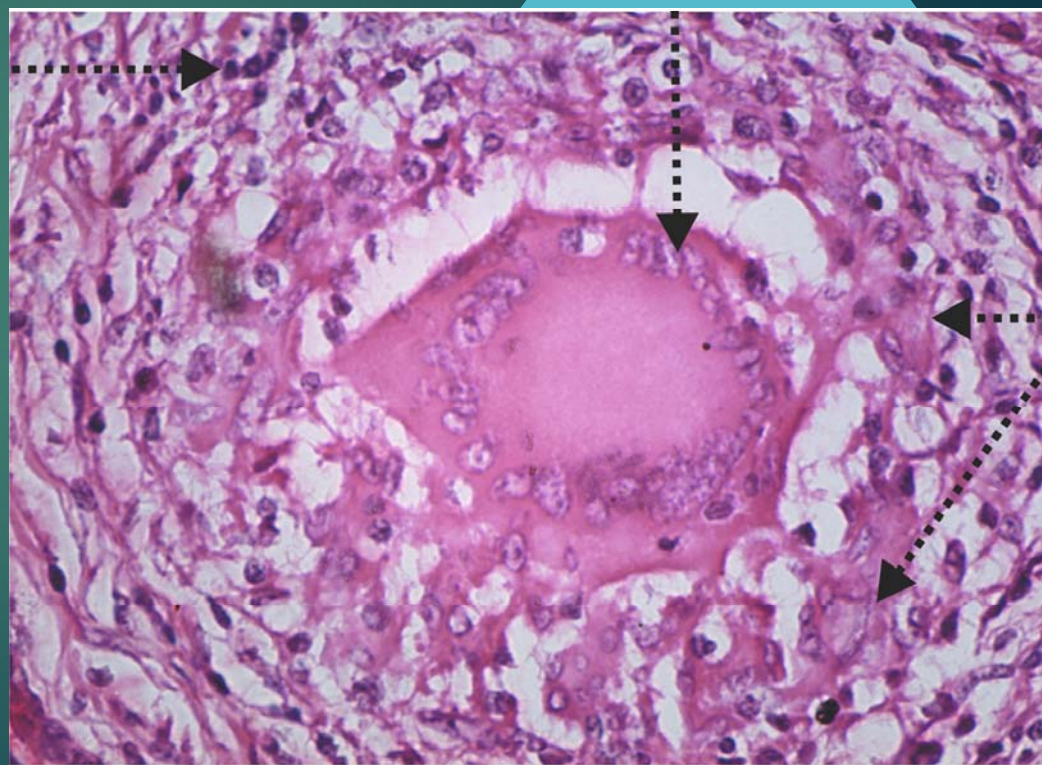

GRANULOAME HISTIOCITARE

Granulomul de colesterol

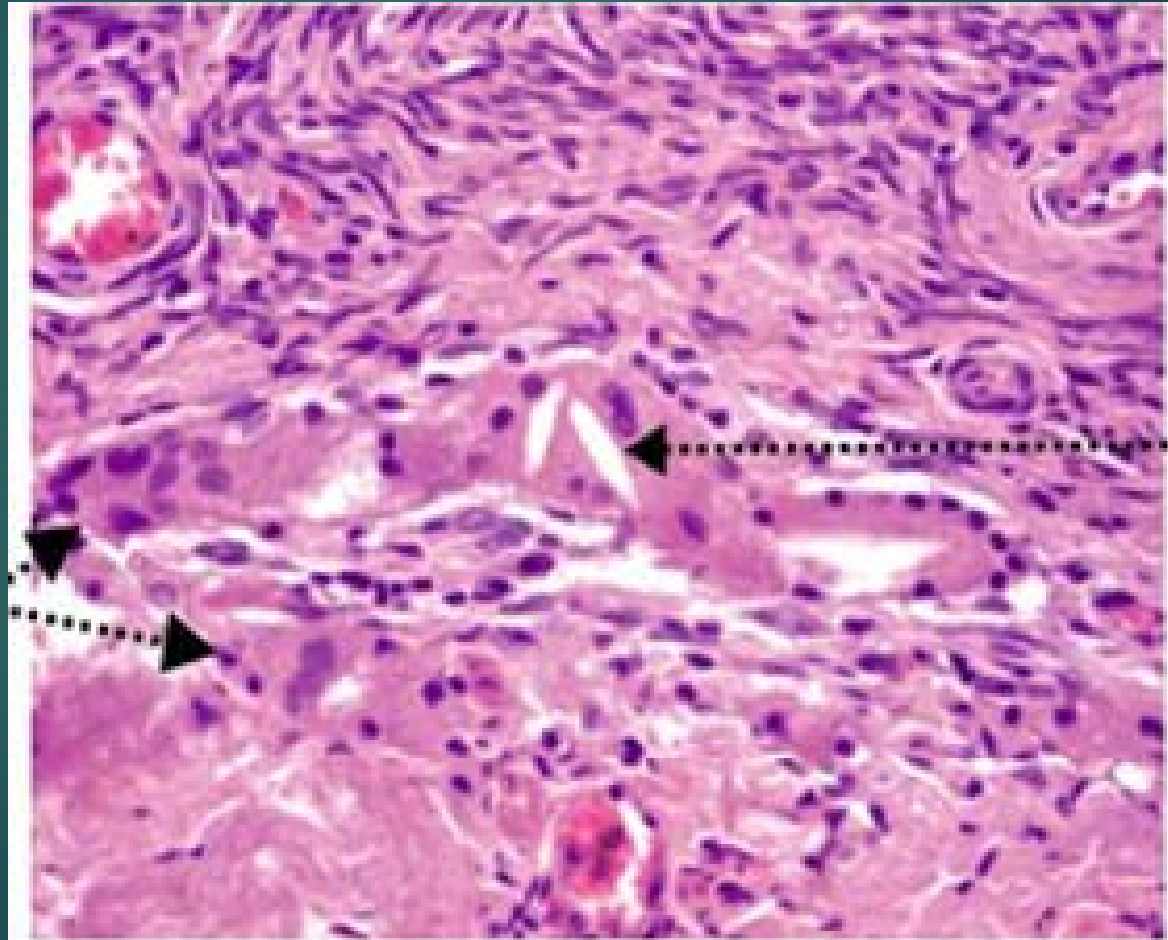

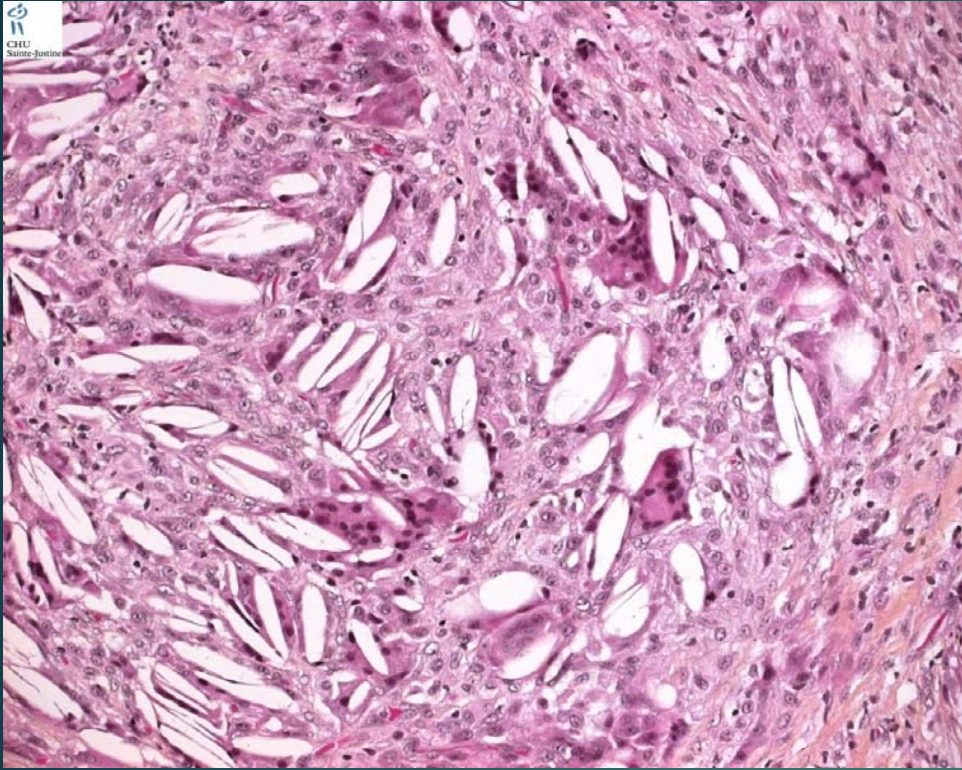

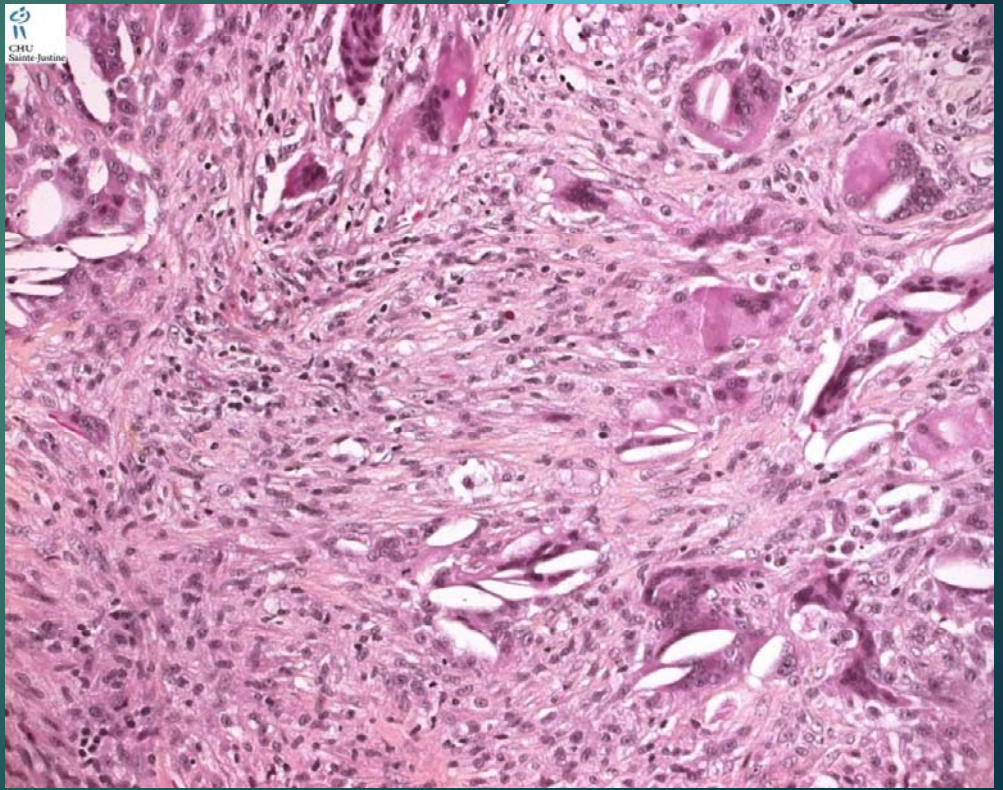

Nodulul reumatoid



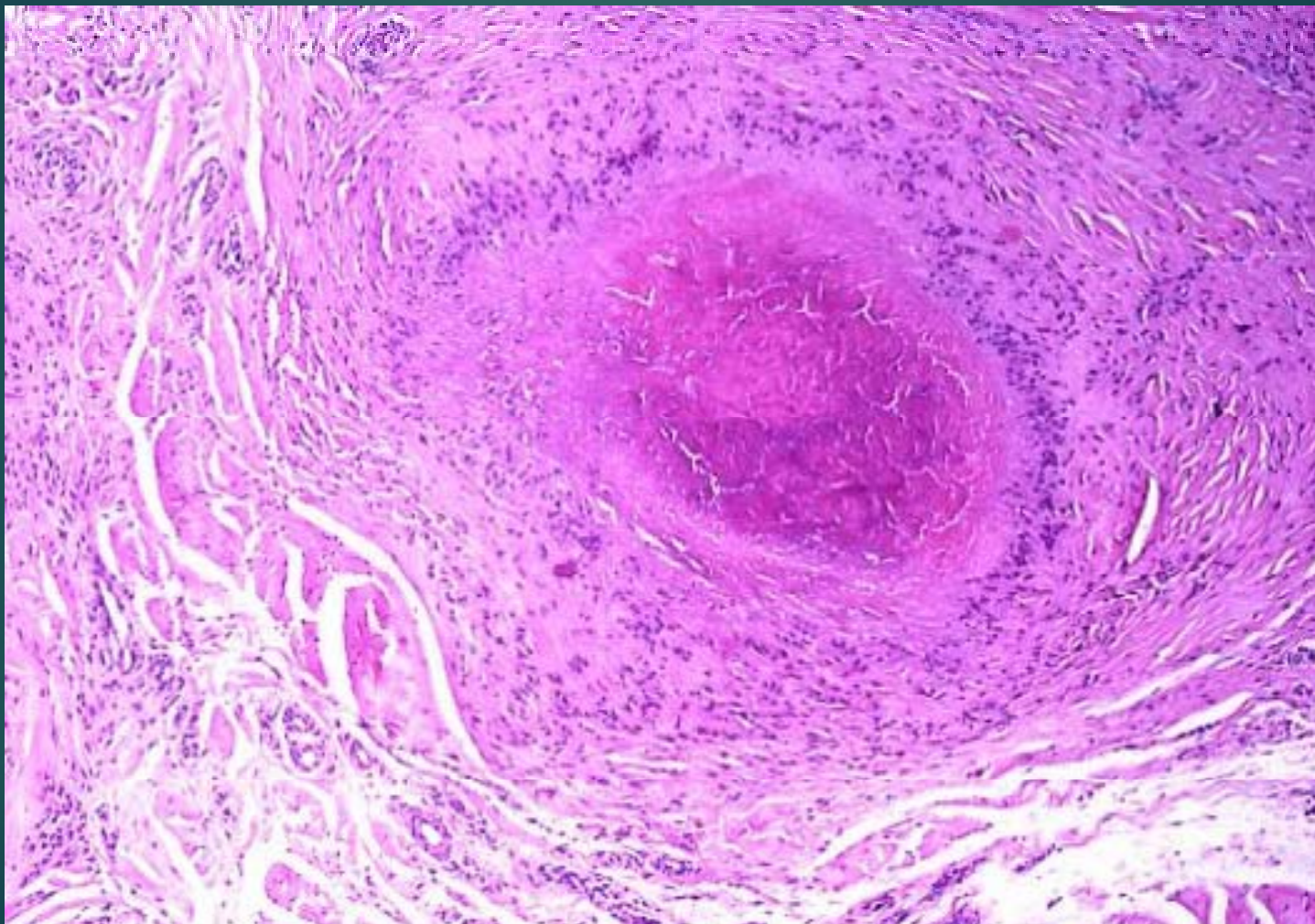

Granulomul de cheratină

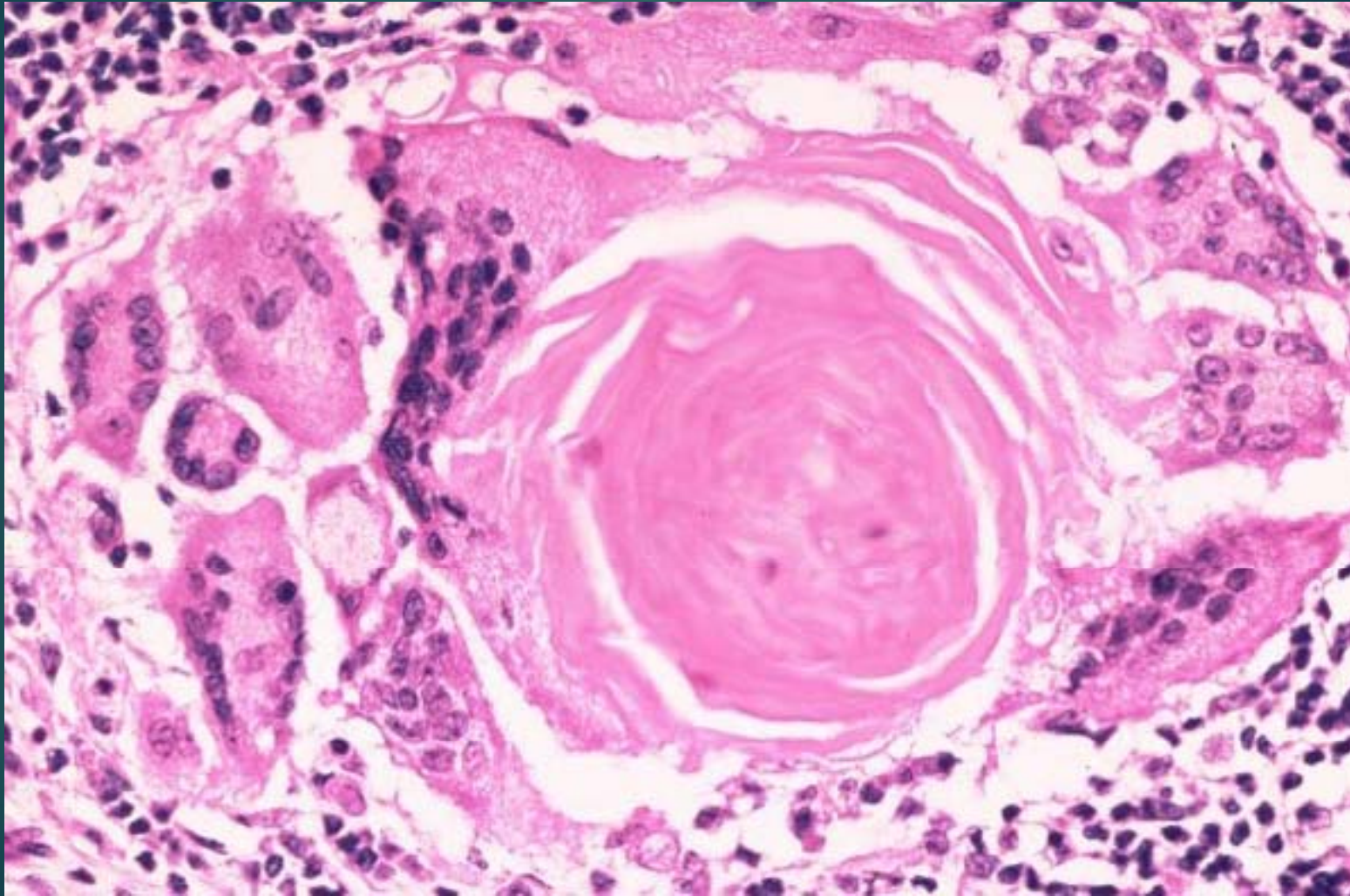

Granulomul de cutgut



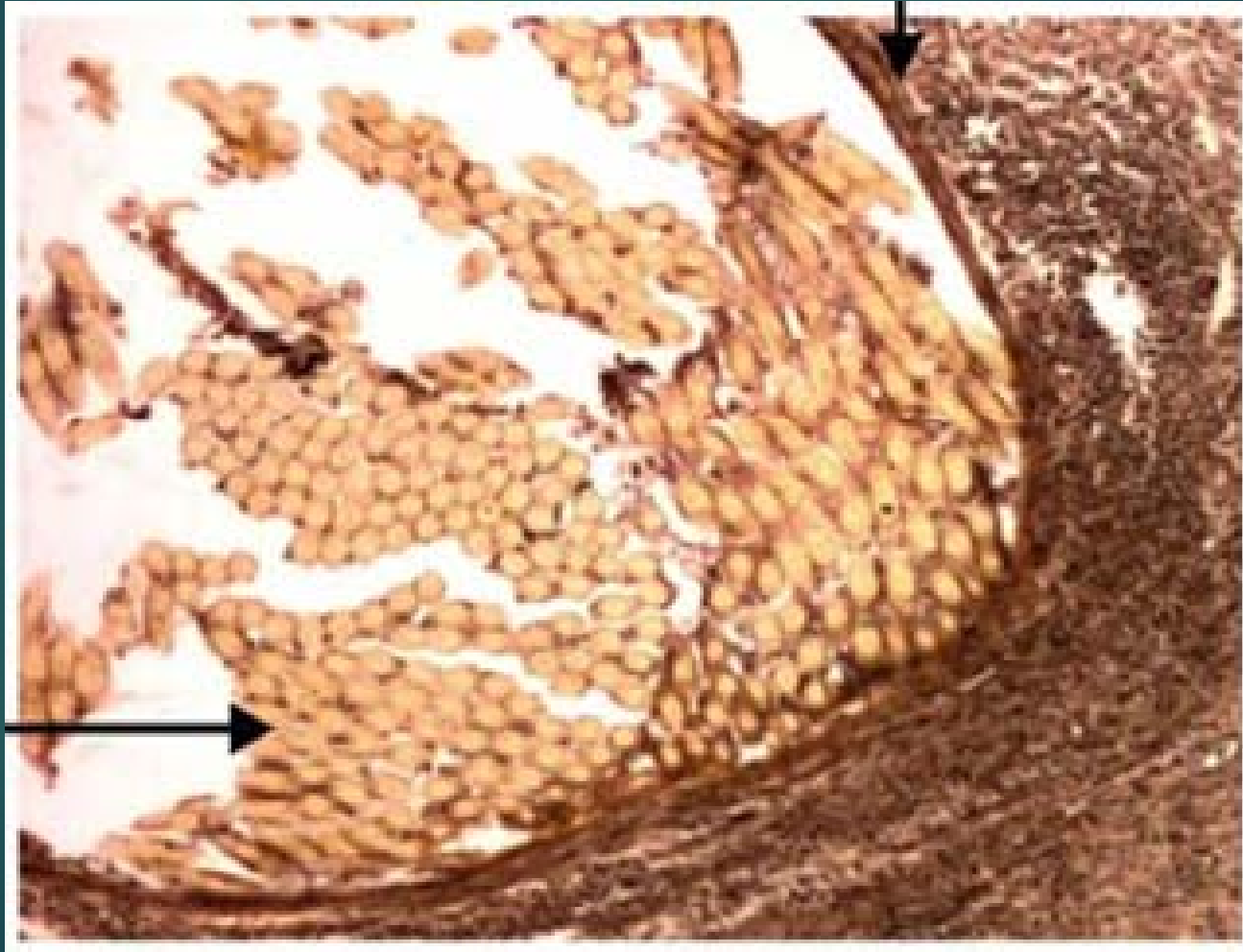

Tofu gutos



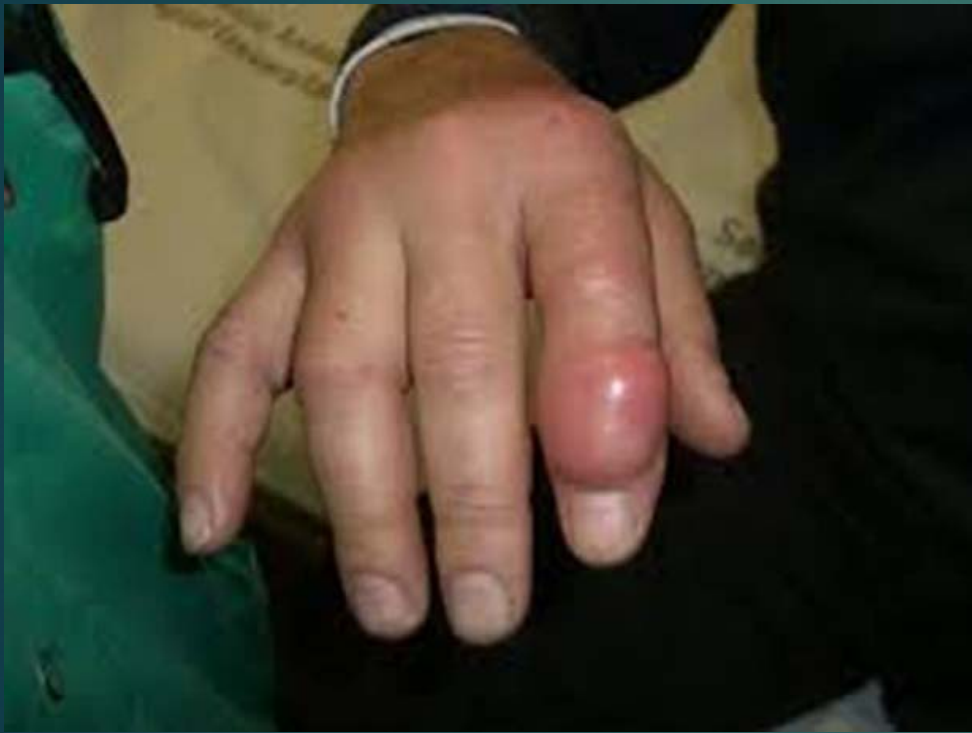

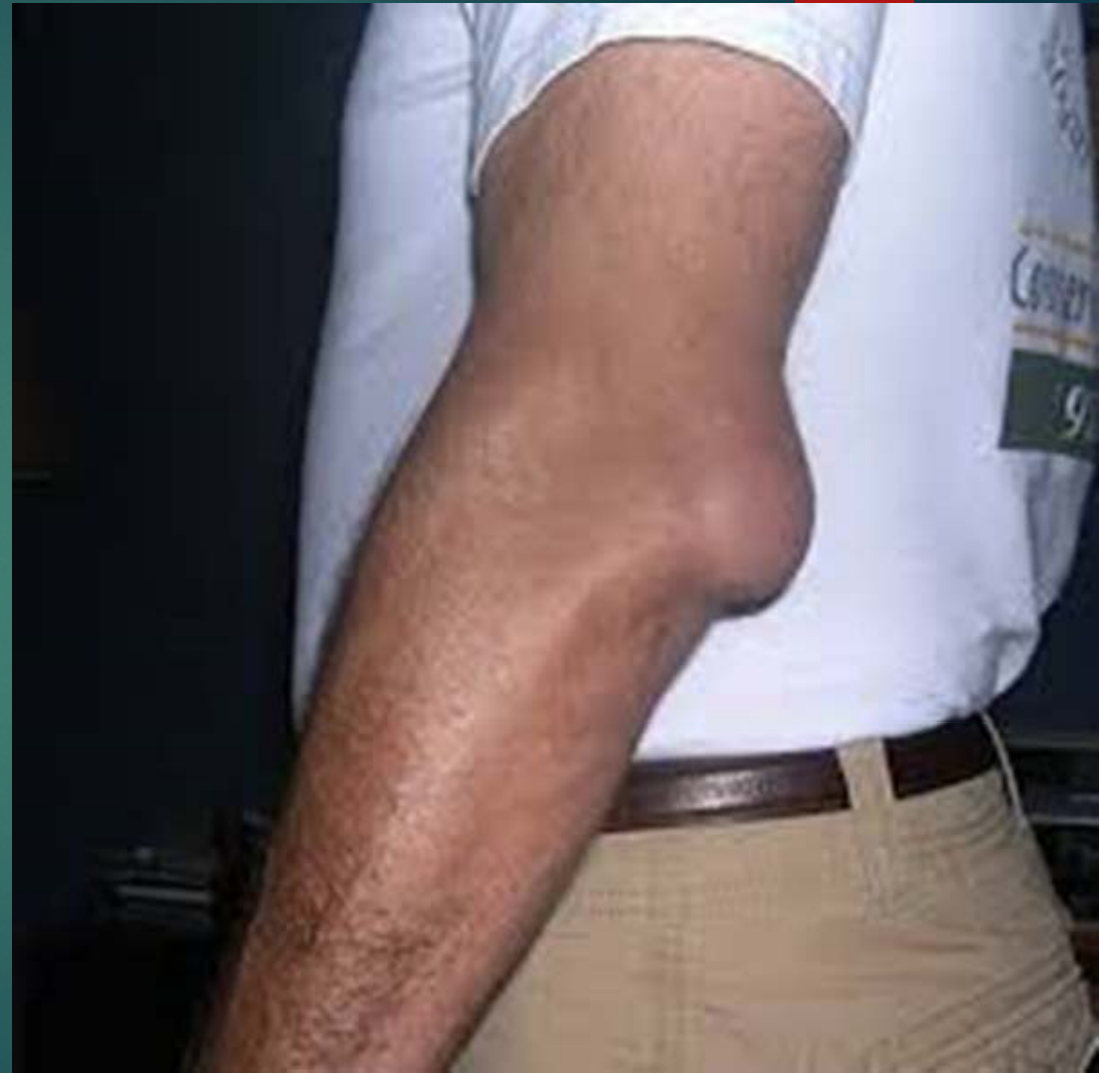

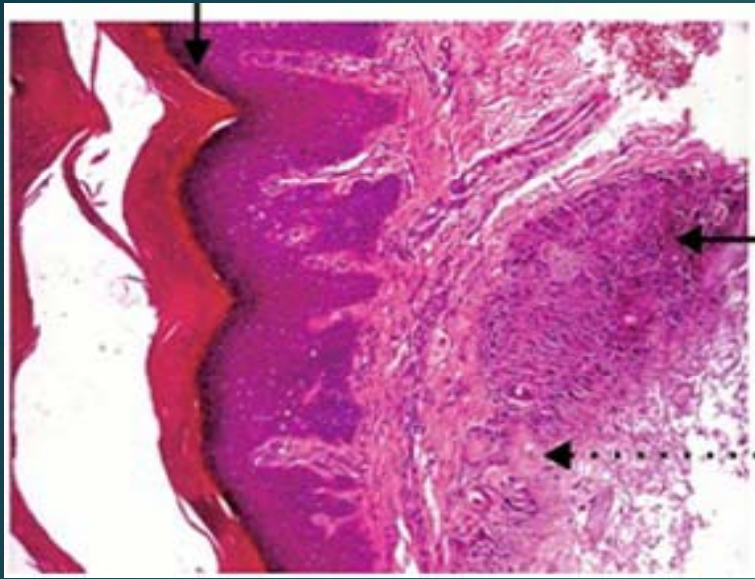

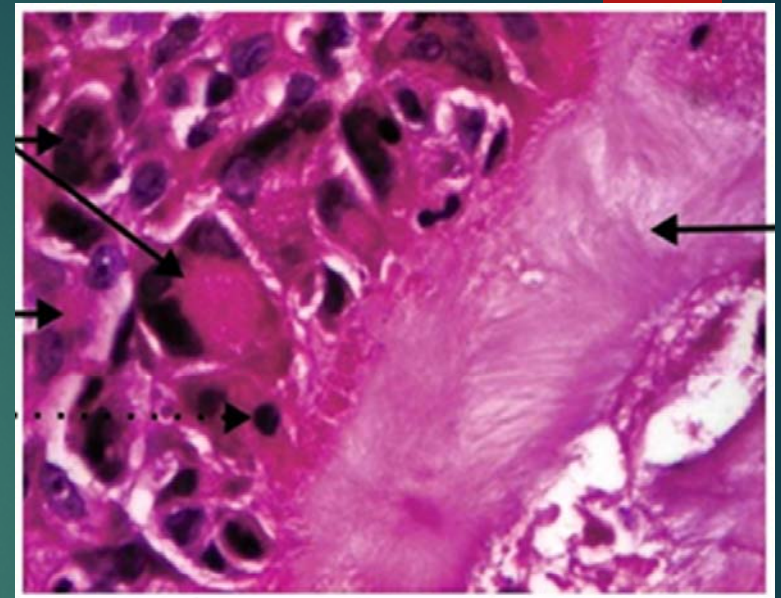

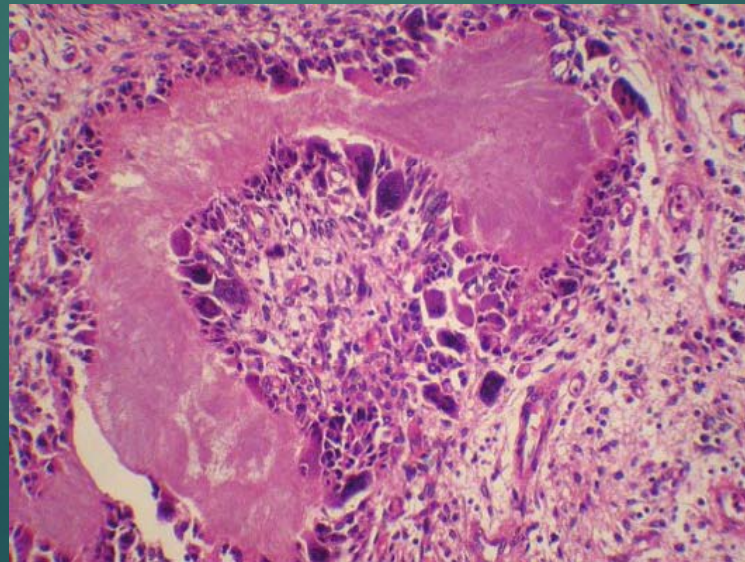

CICATRICEA



Cicatrice tegumentară







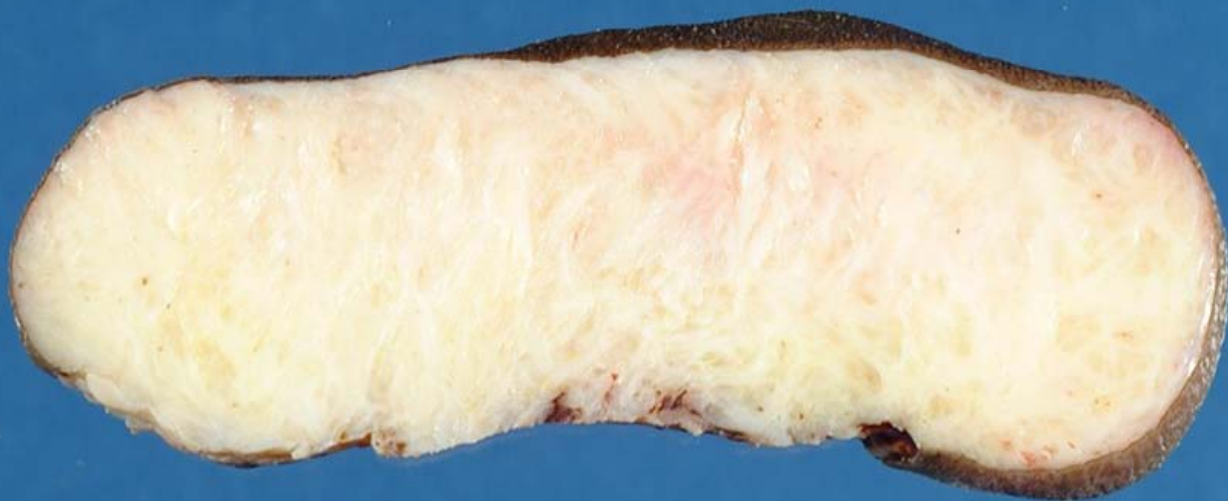

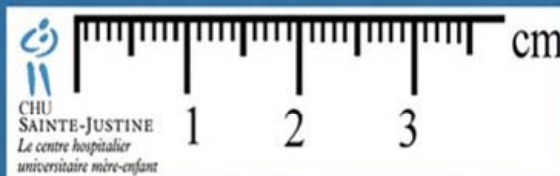

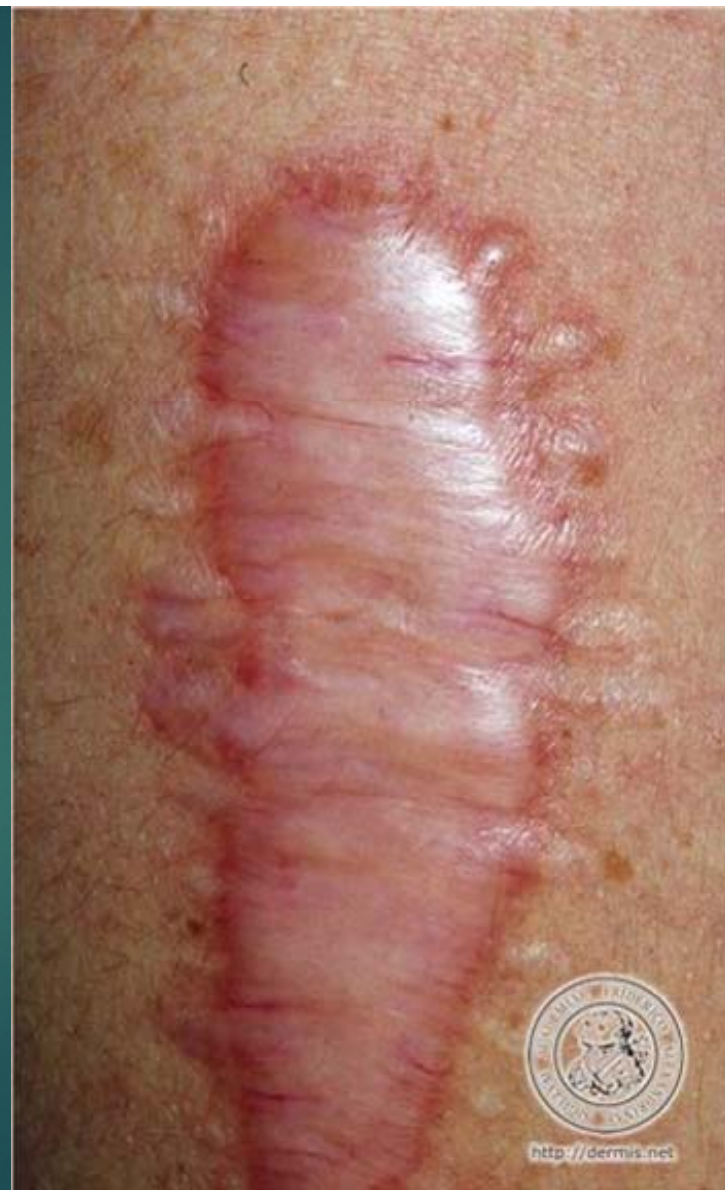

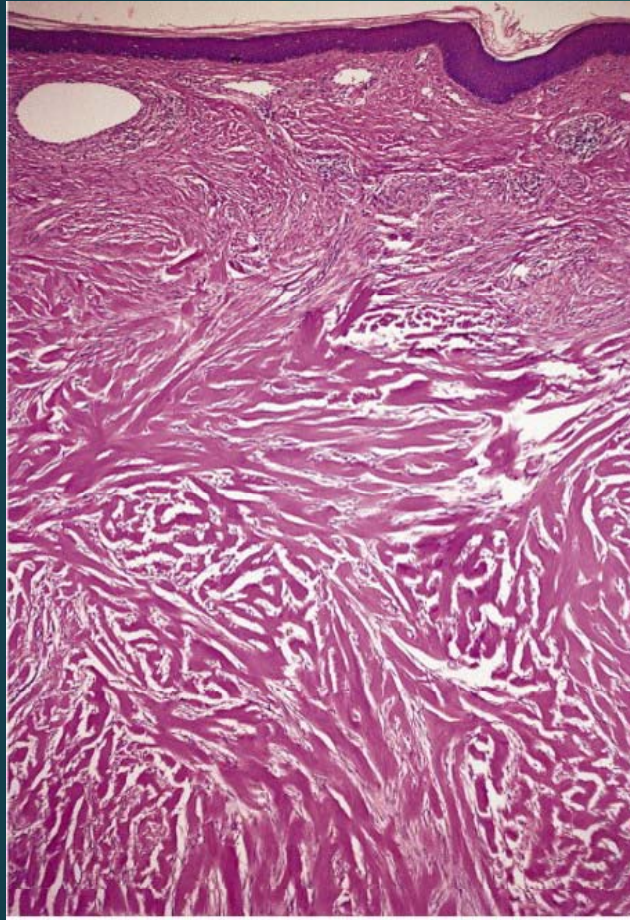

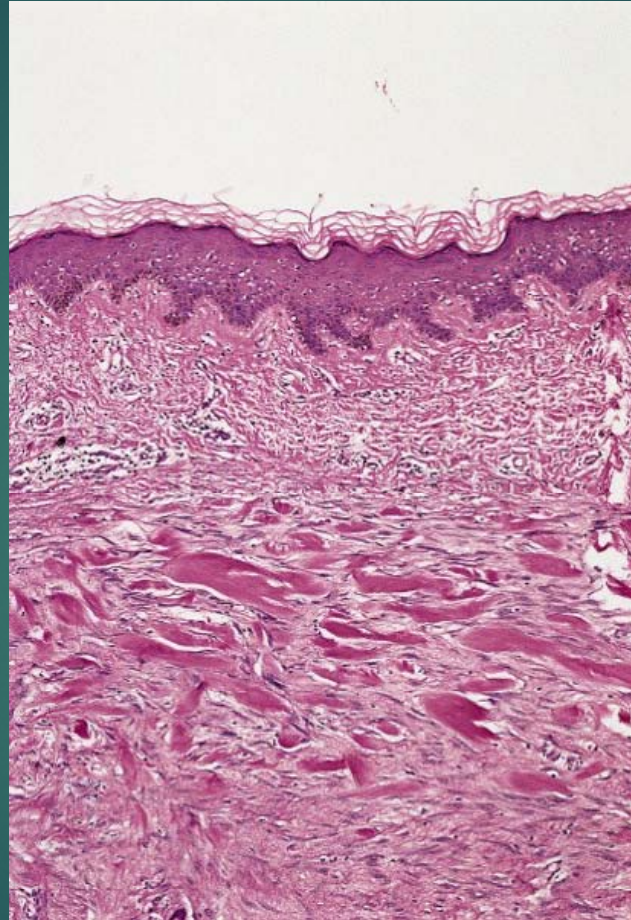

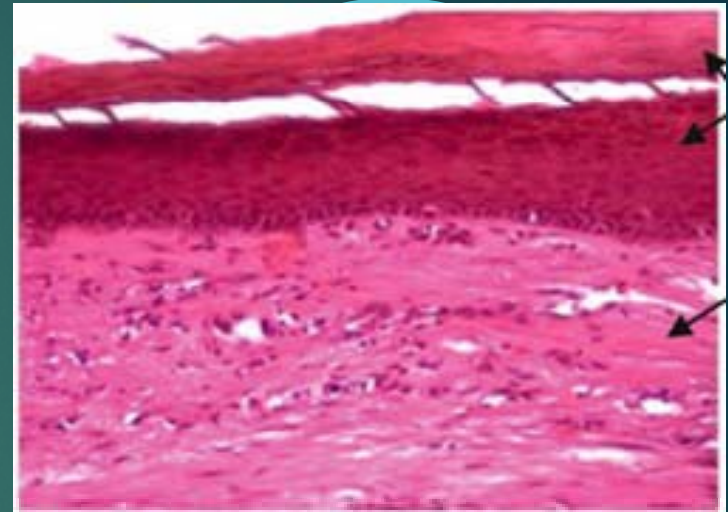

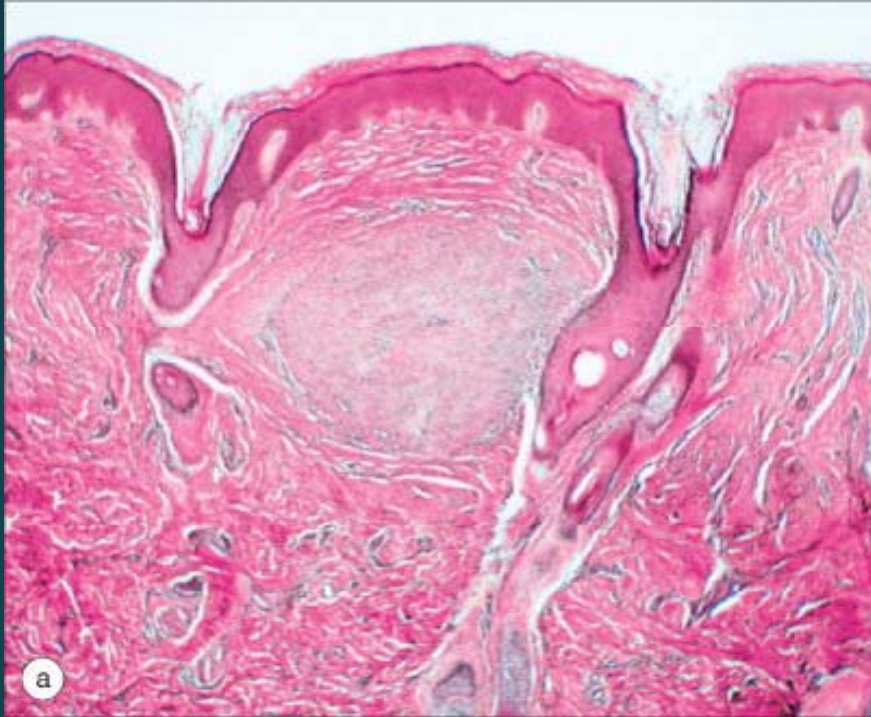

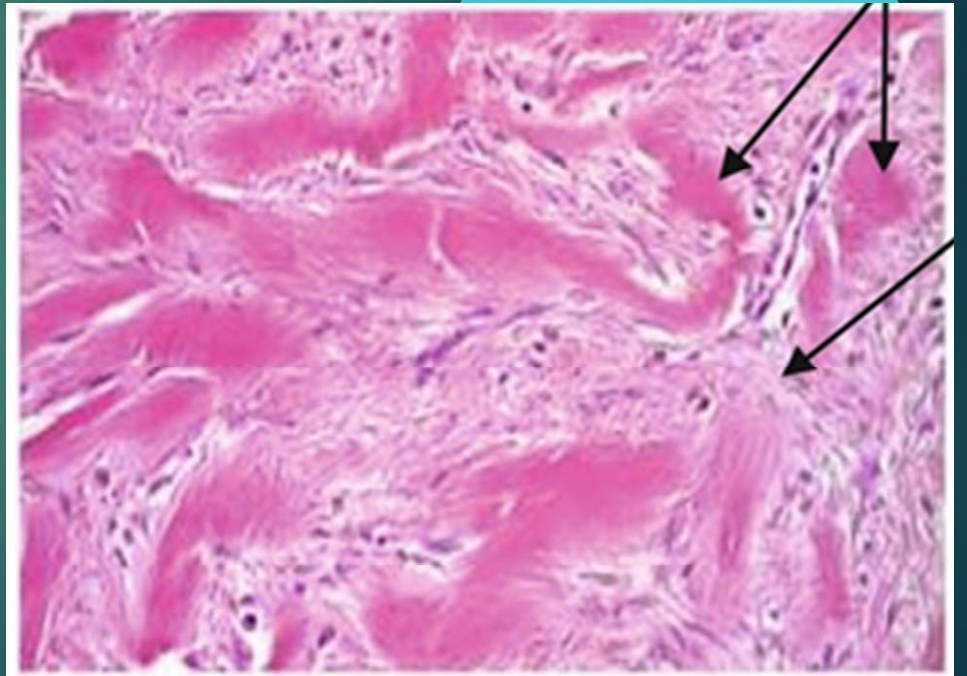

Miocardoscleroză

