LP OBSTETRICA SI GINECOLOGIE

Aspect CT de uter retroversat



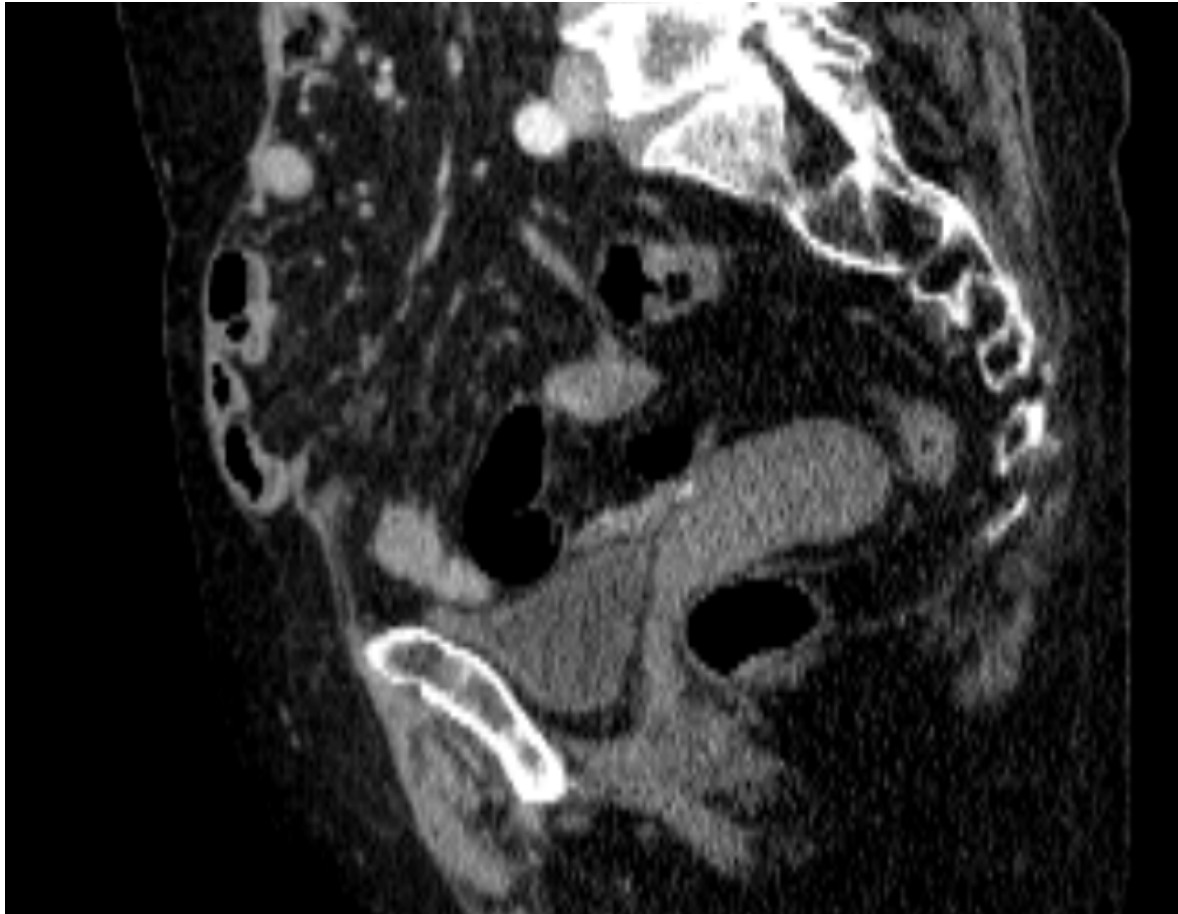

Leiomiom (Fibrom) uterin, aspect IRM, secventa T2



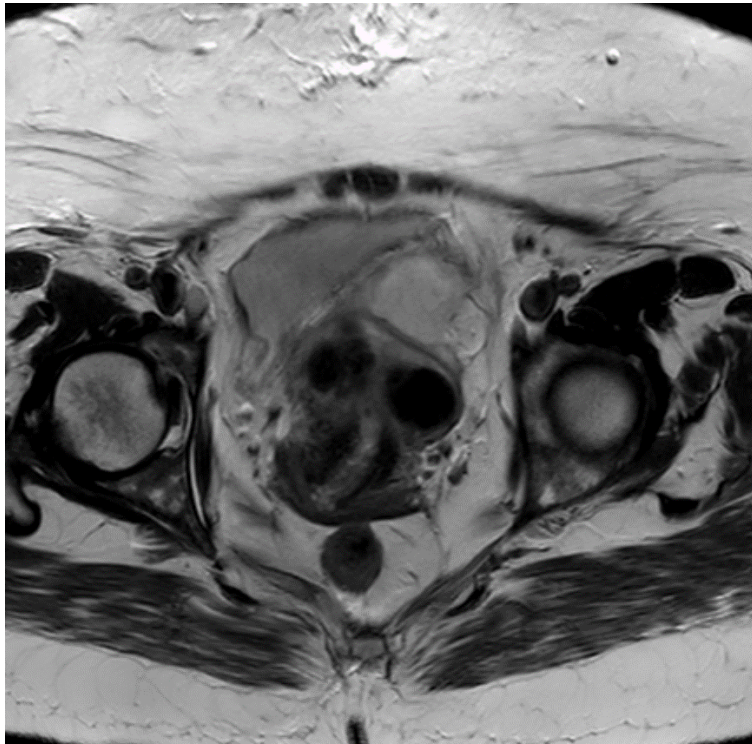

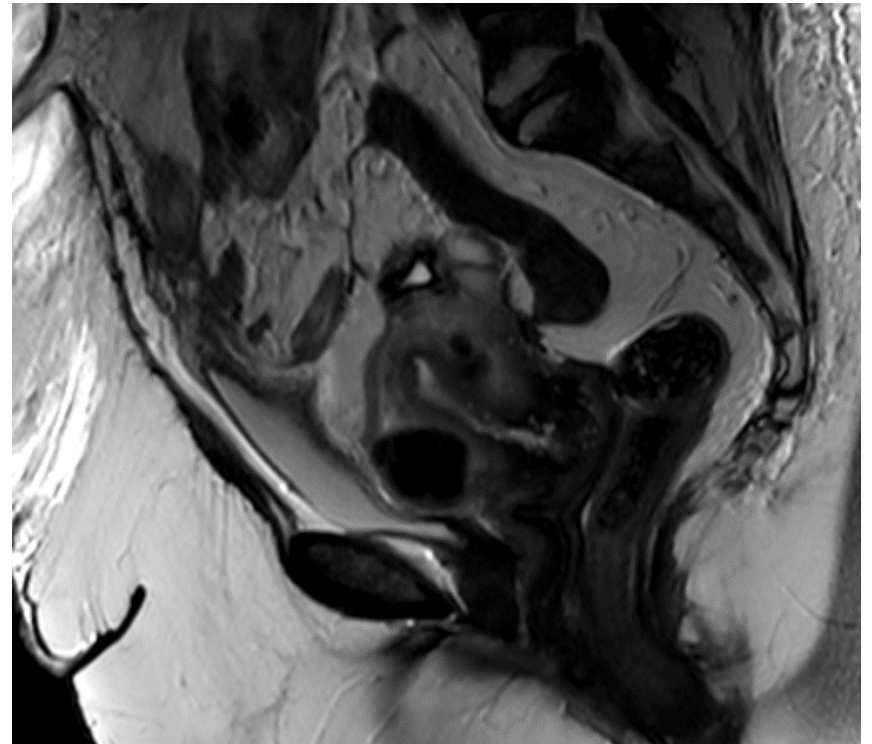

Aspect IRM secventa T2 de leiomiomatoza uterina difuza



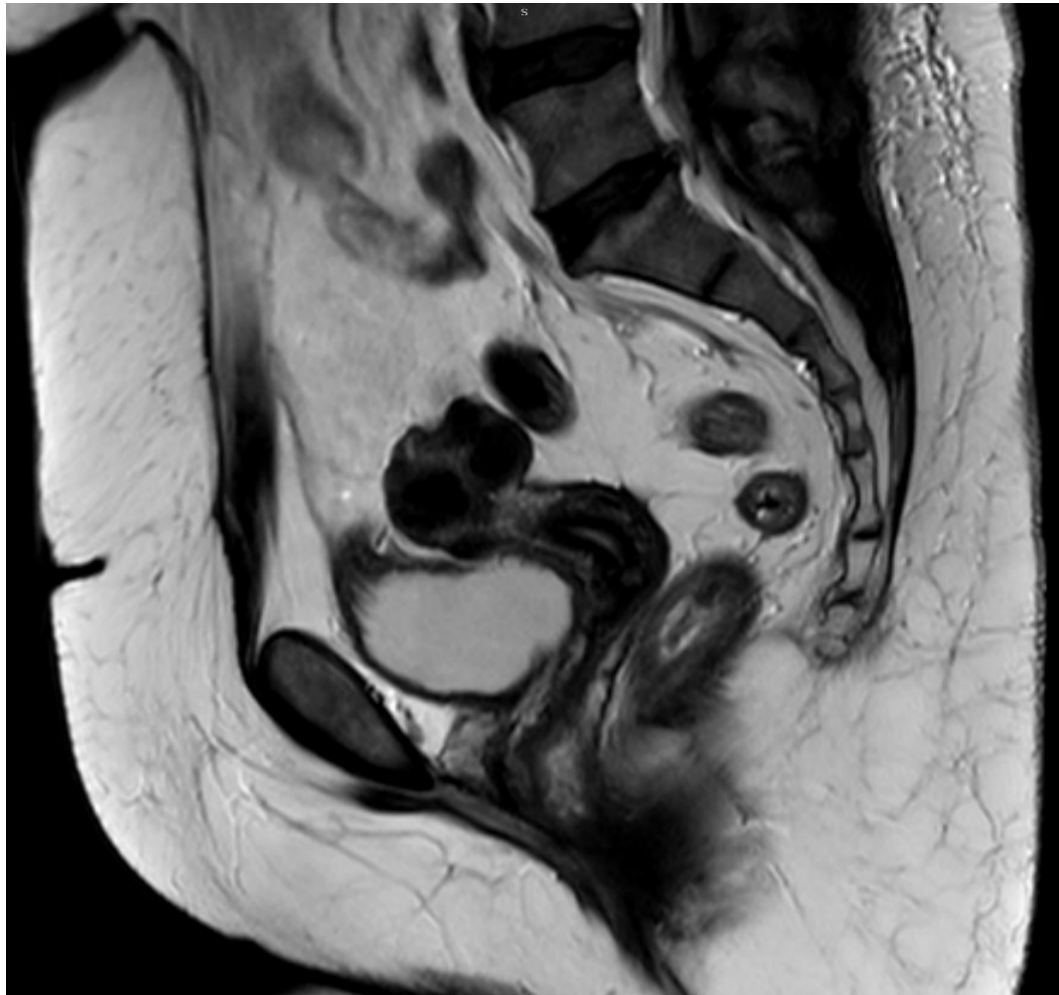

Polip endometrial, aspect IRM, secventa T2



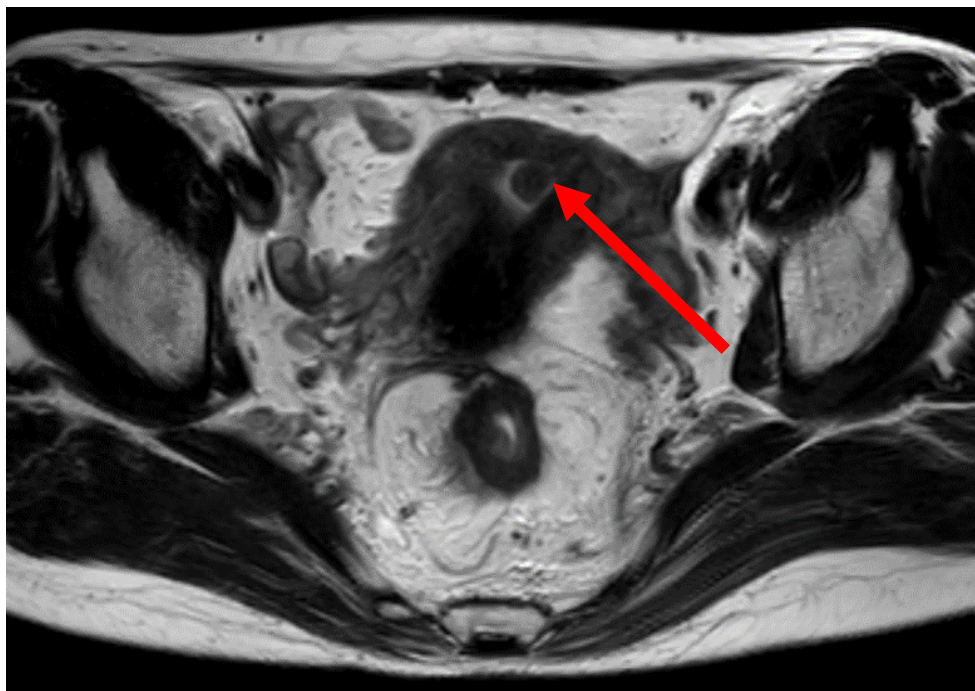

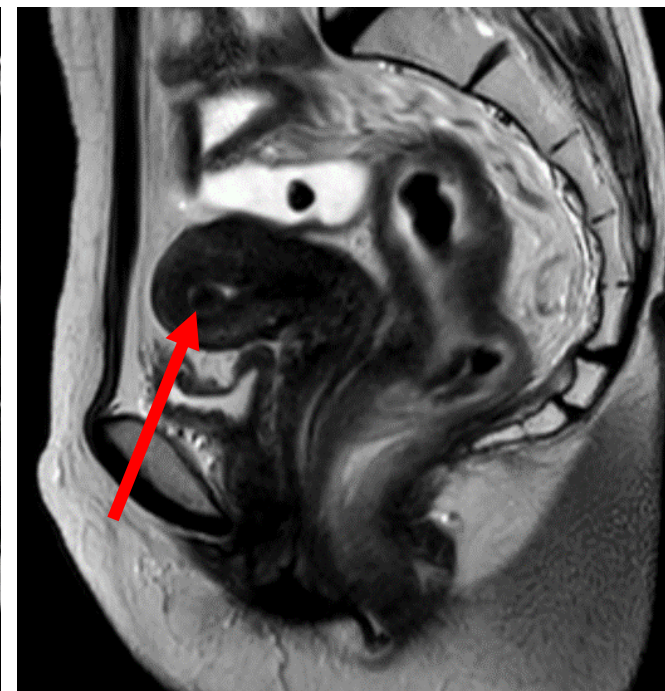

Aspect IRM de hiperplazie endometrială, secvența T2



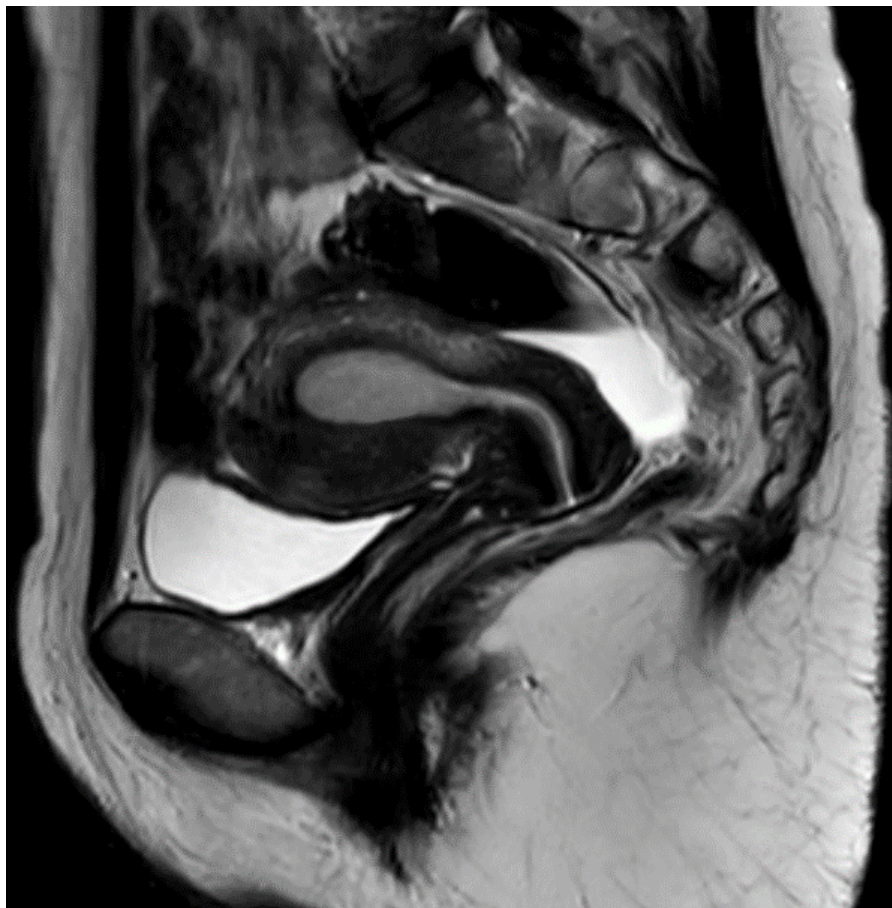

Aspect IRM de carcinom endometrial T2 + postcontrast



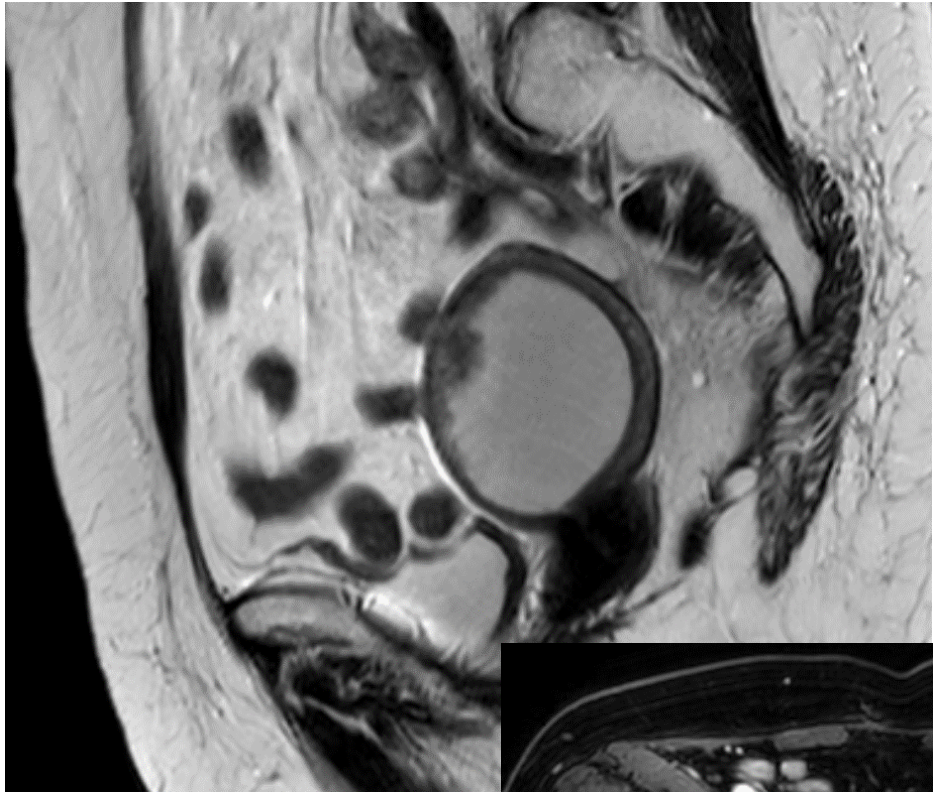

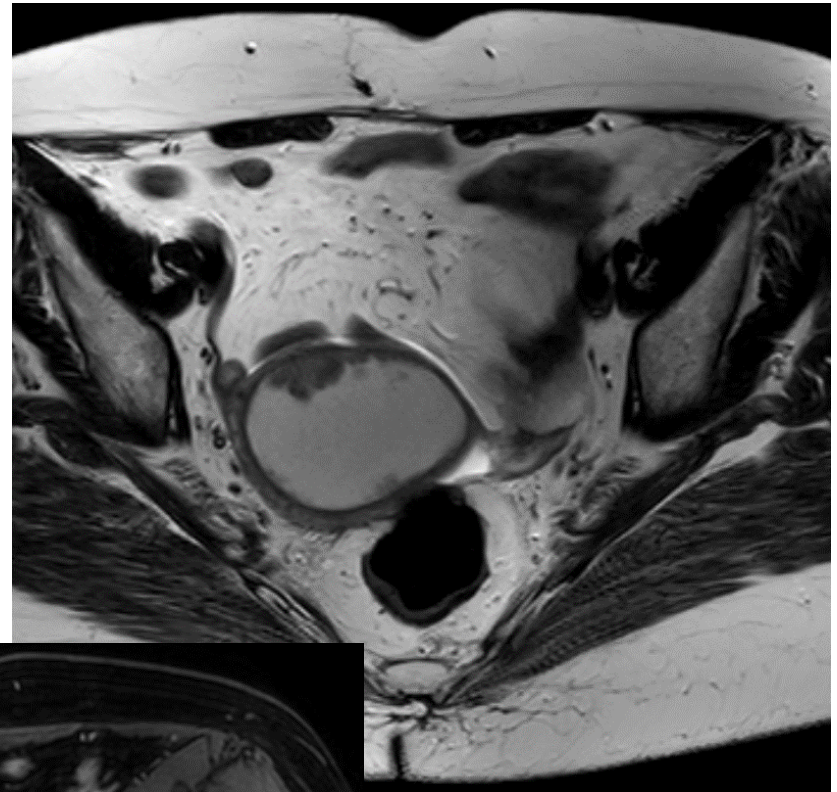

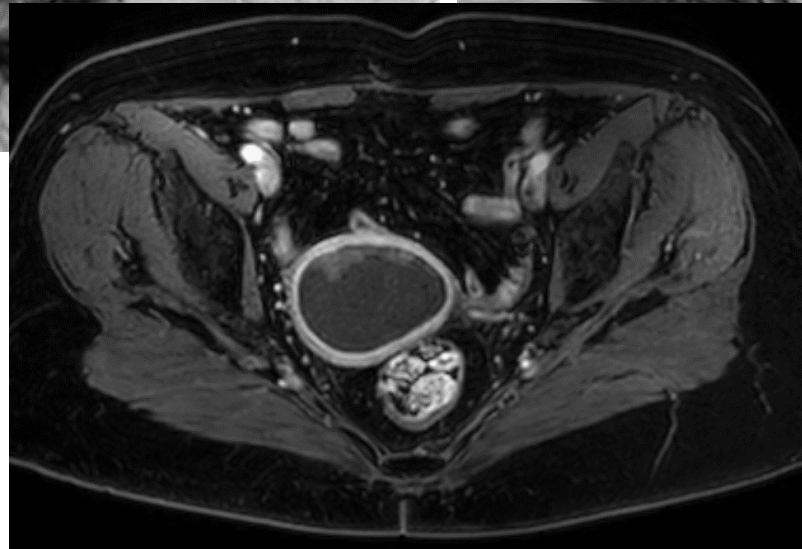

Cancer de col uterin, aspect IRM, secventa T2 + postcontrast



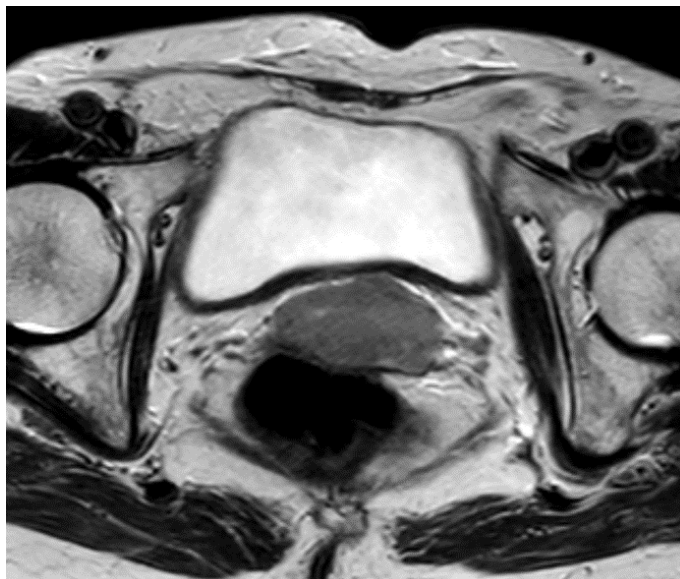

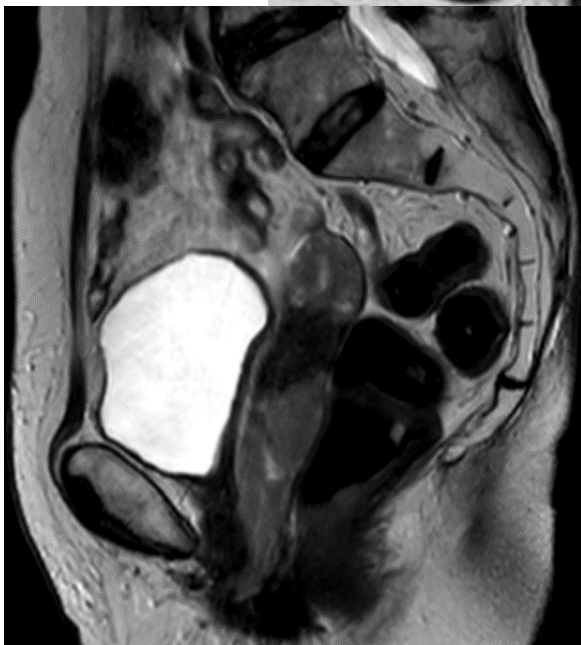

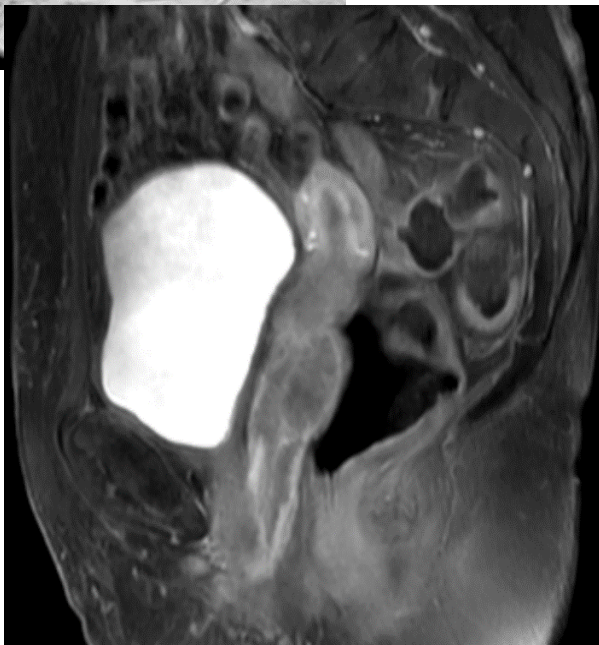

Chisturi ovariene foliculare, aspect T1 nativ, T2, T1 postcontrast



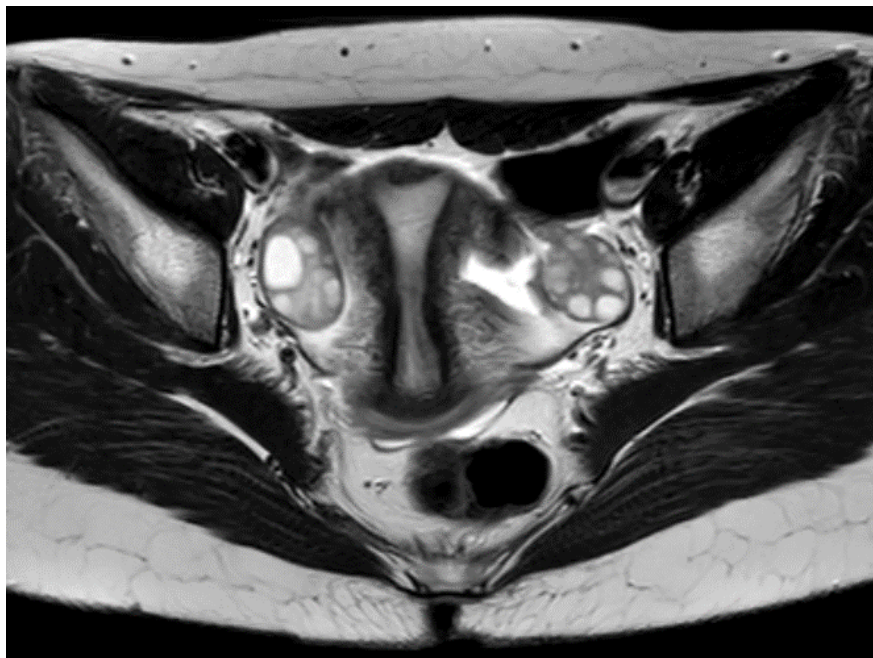

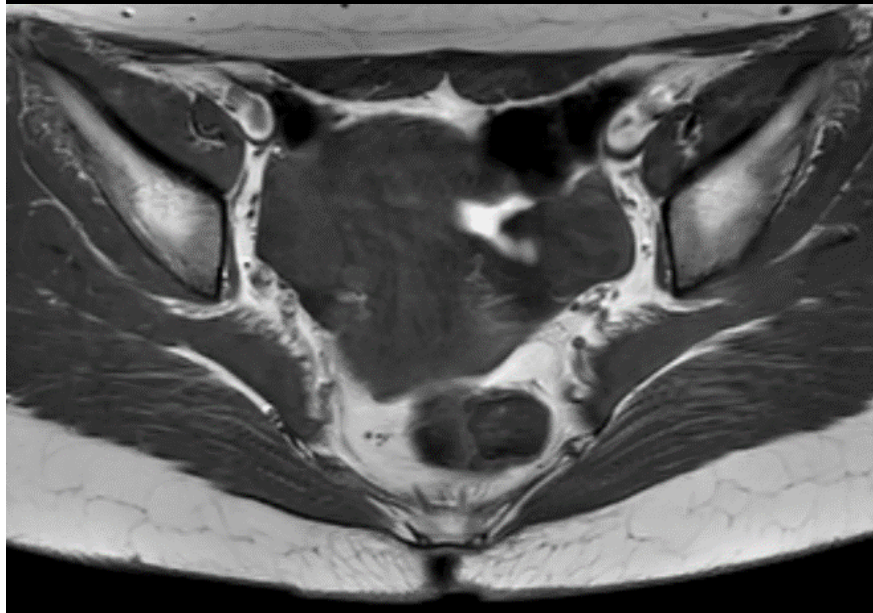

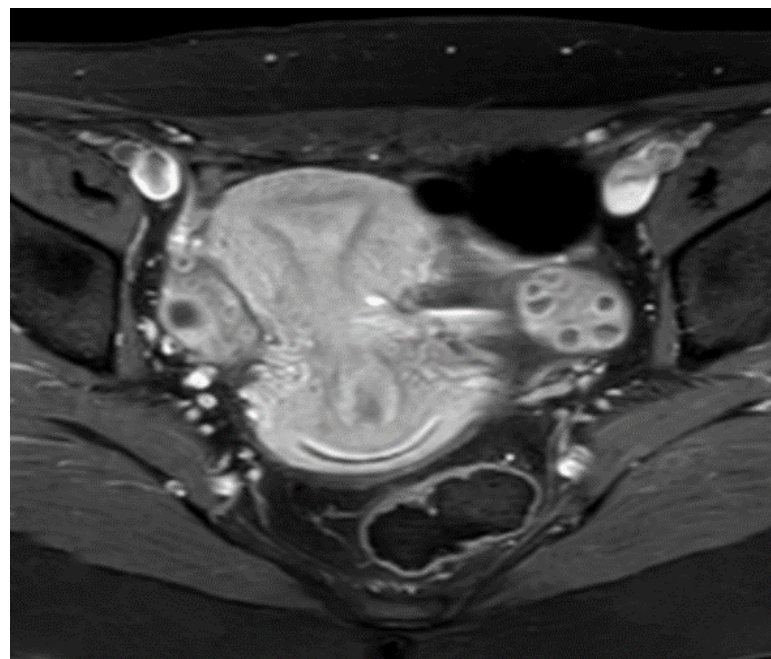

Aspect IRM de chist luteal, secventa T2 si T1 postcontrast



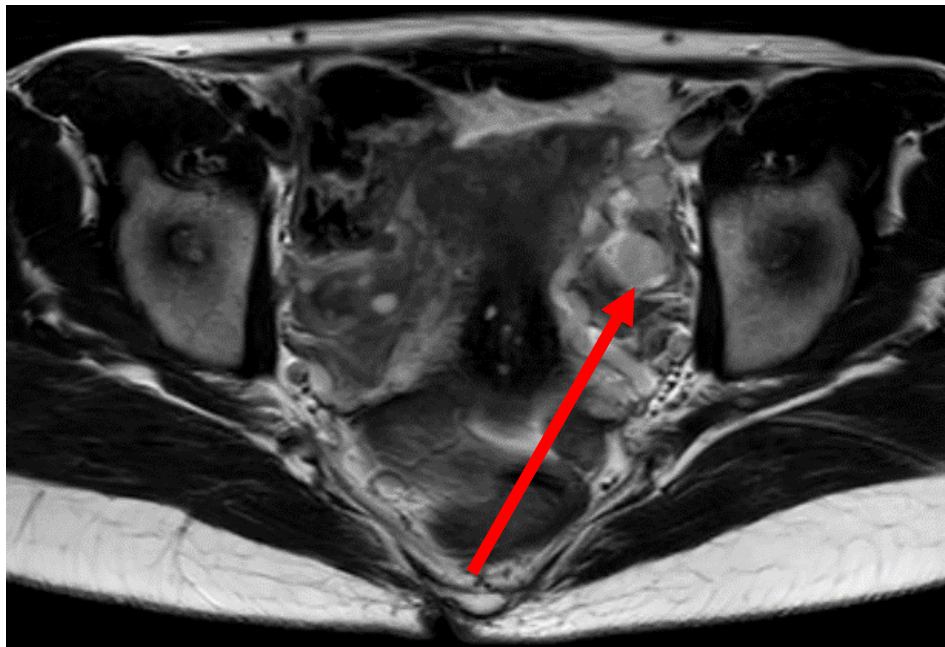

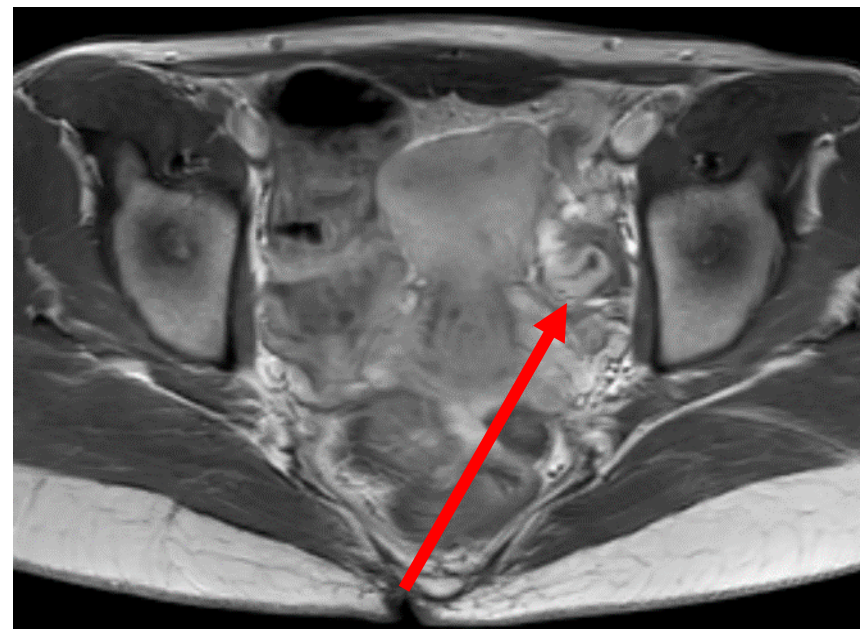

Chist ovarian endometriozic (T1 nativ, T2 si T1 postcontrast)



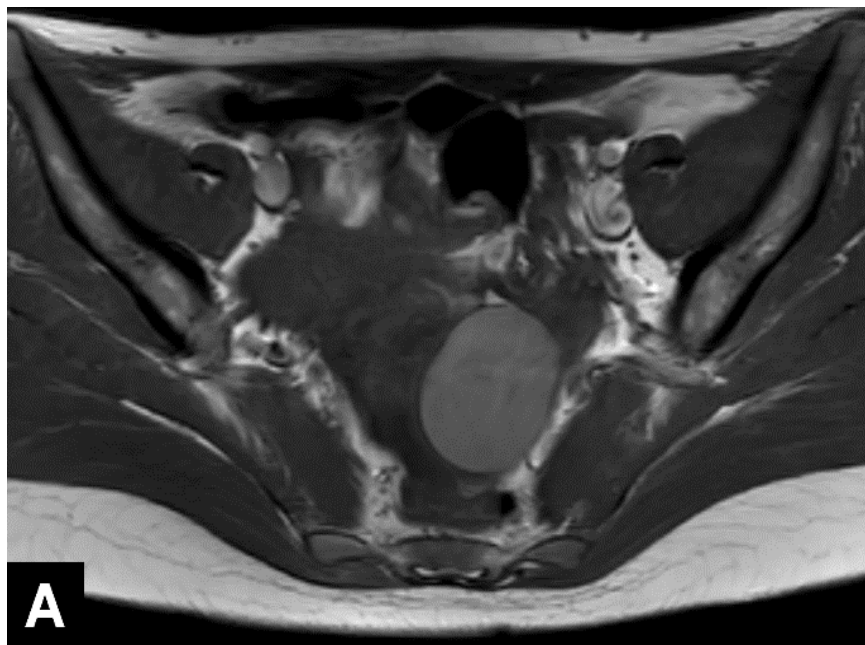

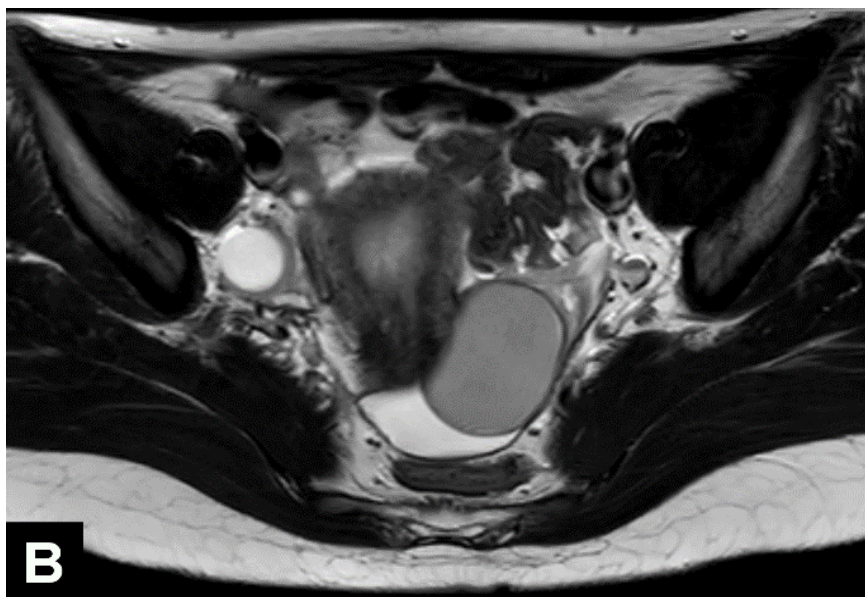

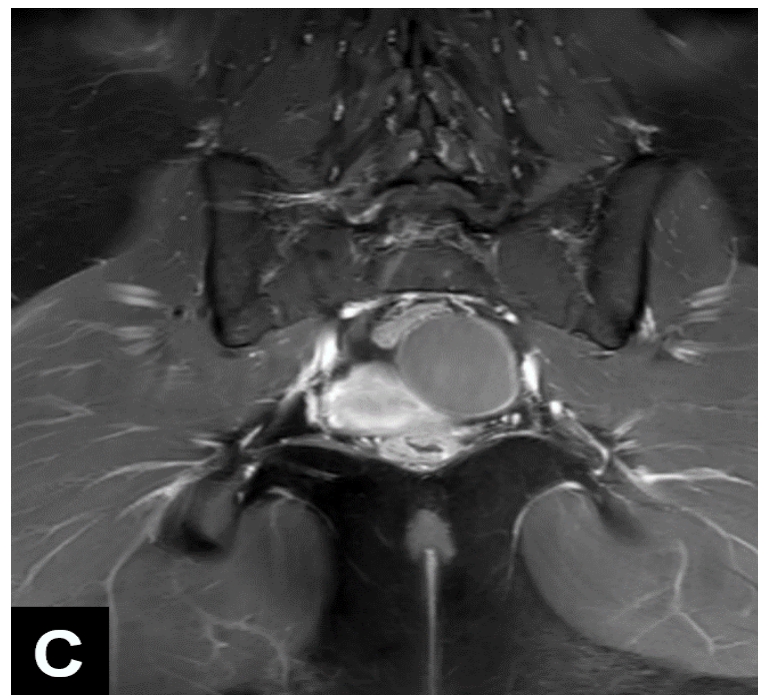

Chist dermoid drept – aspect CT (postcontrast) si RM (nativ T2, postcontrast T1)



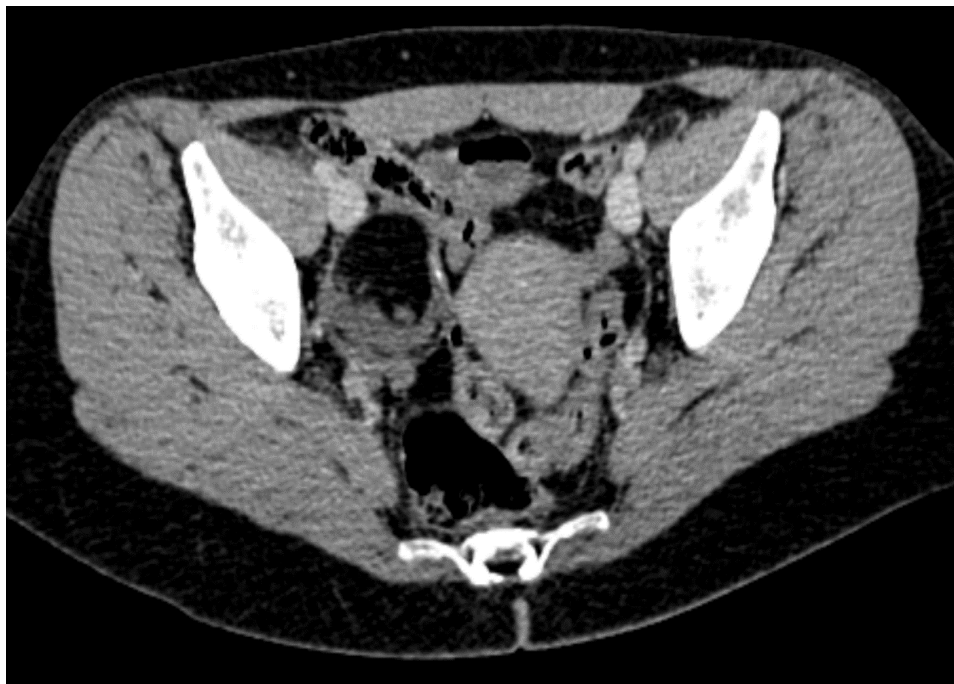

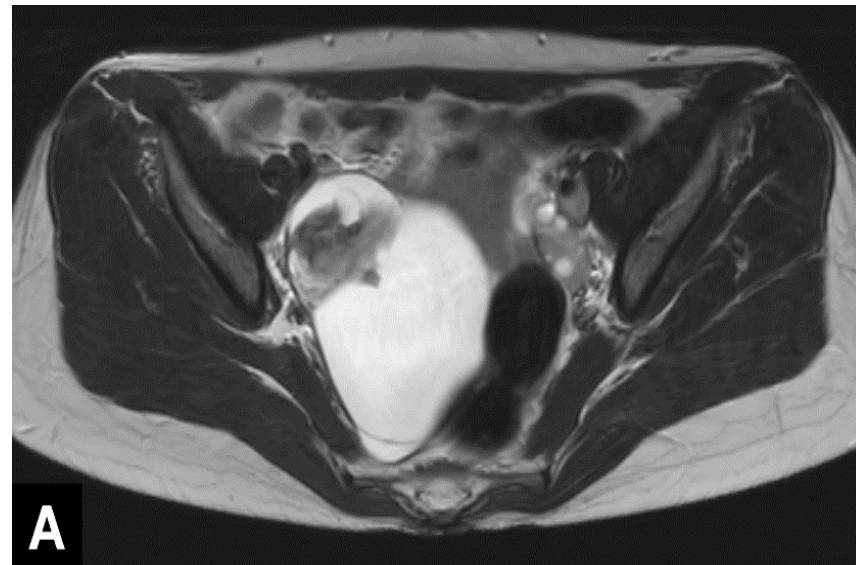

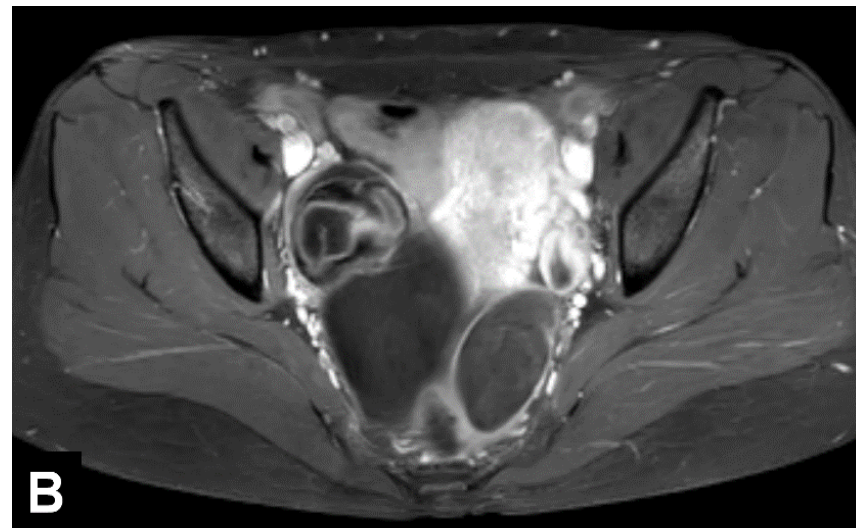

Aspect IRM de ovar polichistic, secventa T2



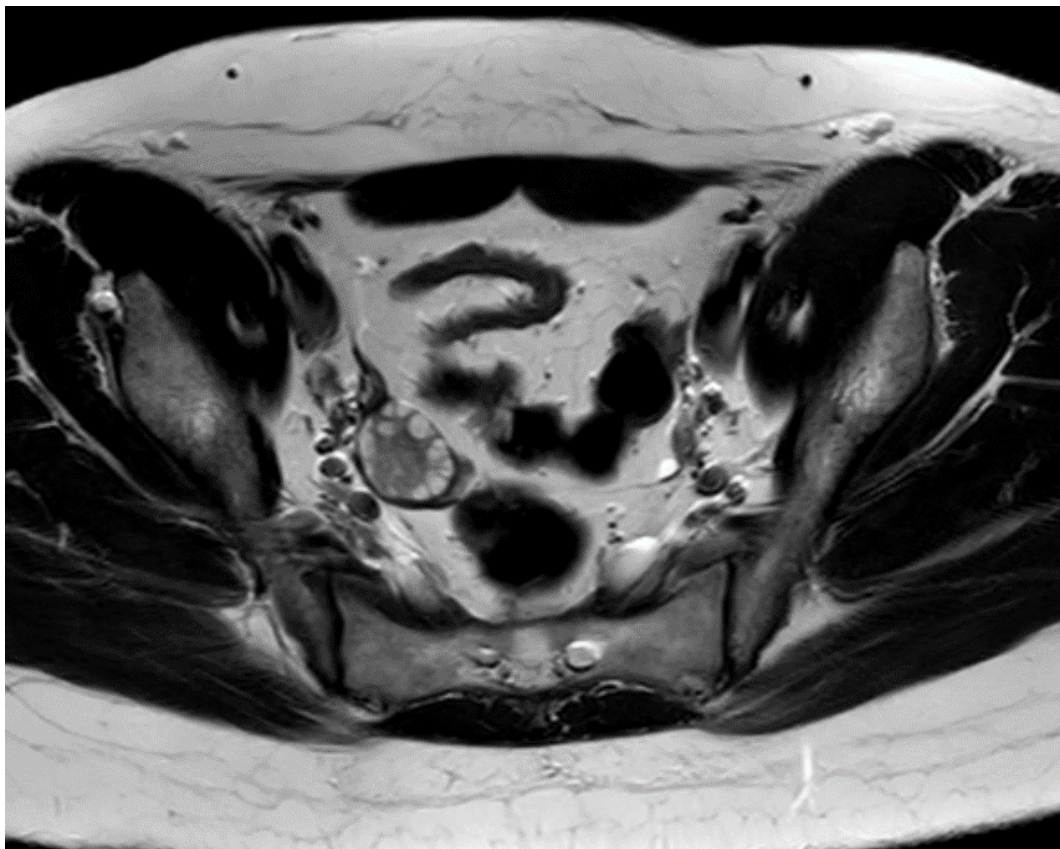

Aspect IRM T2 + postcontrast de chistadenom ovarian drept (tumora ovariana benigna)



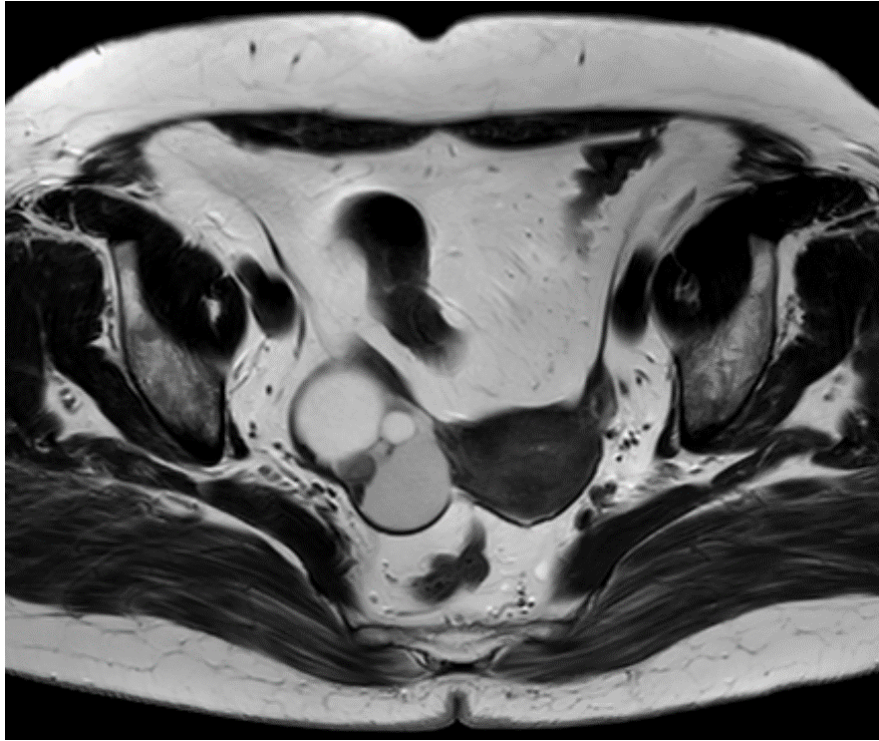

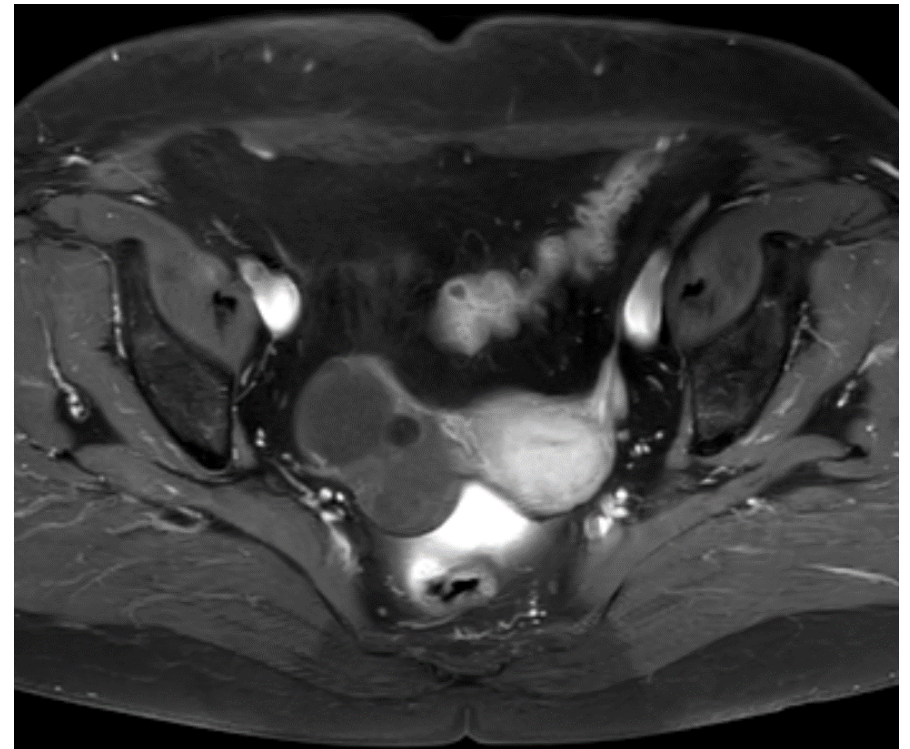

Aspect IRM T2 + postcontrast de neoplasm ovarian

