LP RADIOLOGIE INTERVENTIONALA

Stenoza critica de artera femurala



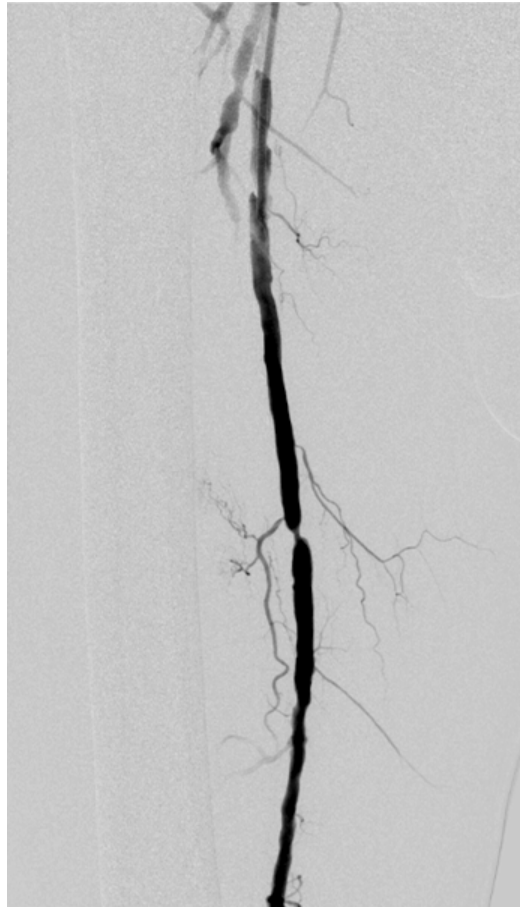

Ocluzia arterei femurale



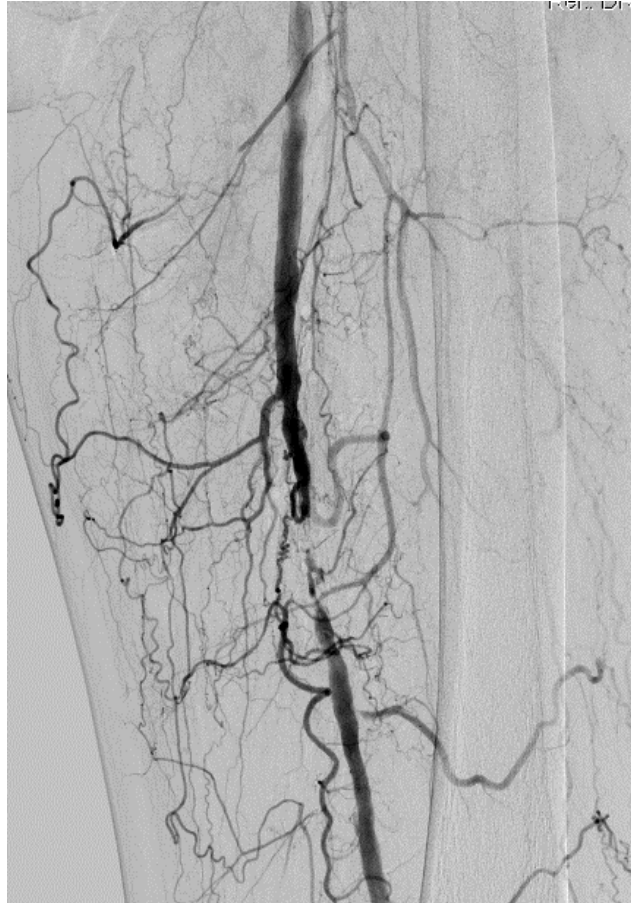

Stenoza la nivelul arterei subclavii si vertebrale



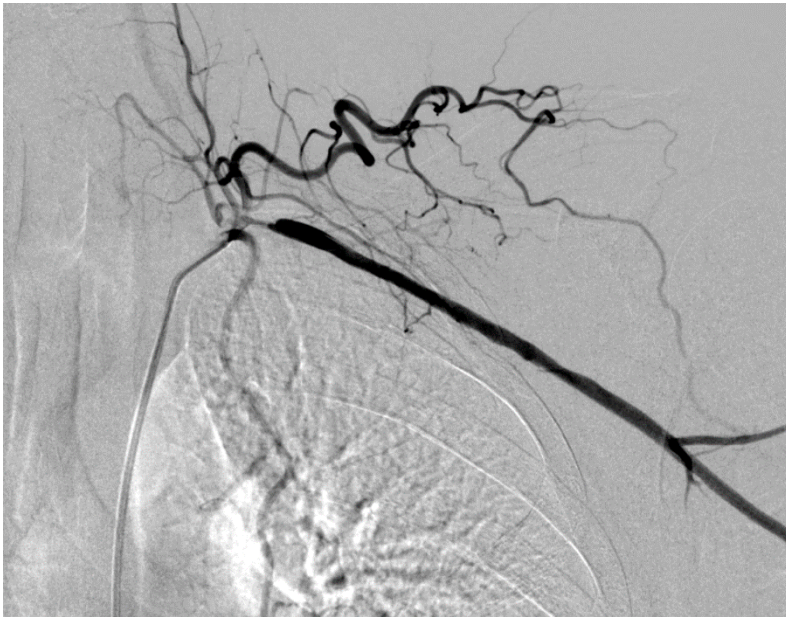

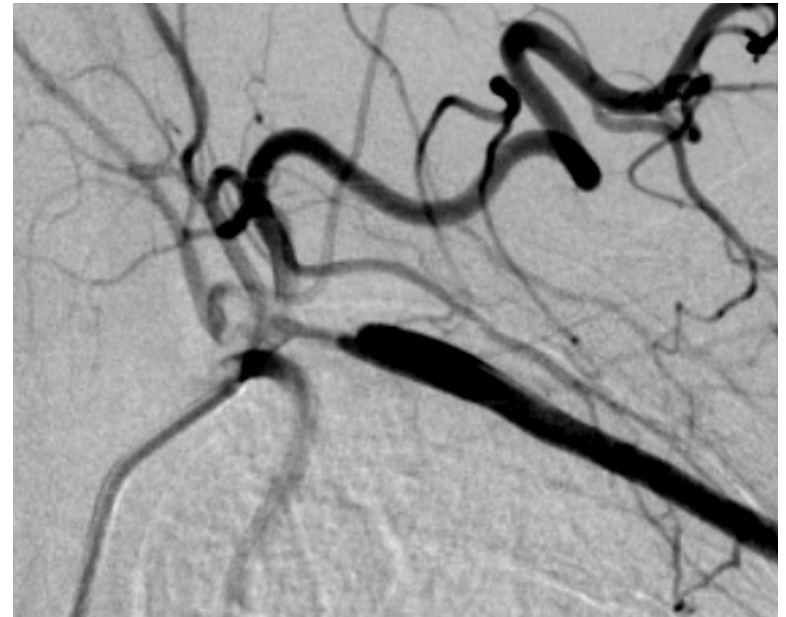

Ocluzia arterei femurale + angioplastie percutana transluminala



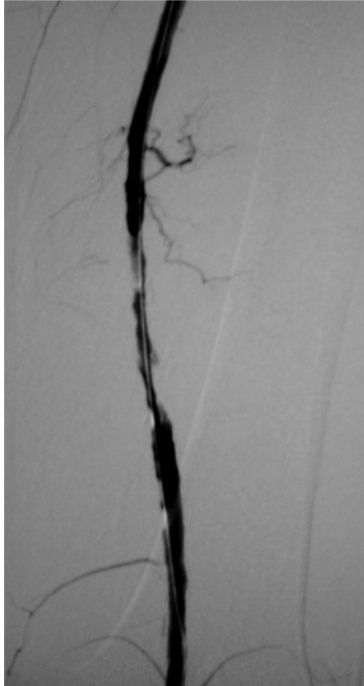

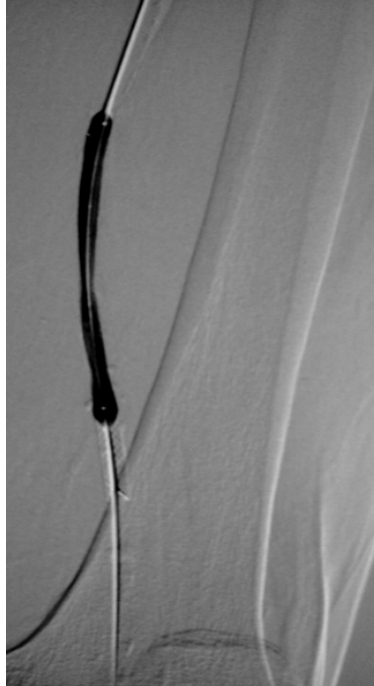

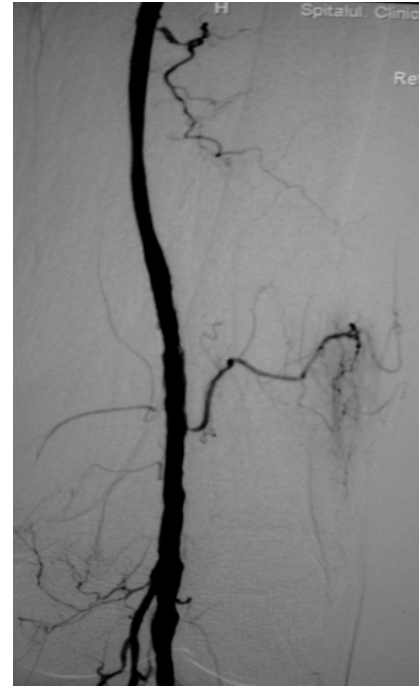

Ocluzia arteri iliace comune + angioplastie percutana transluminala



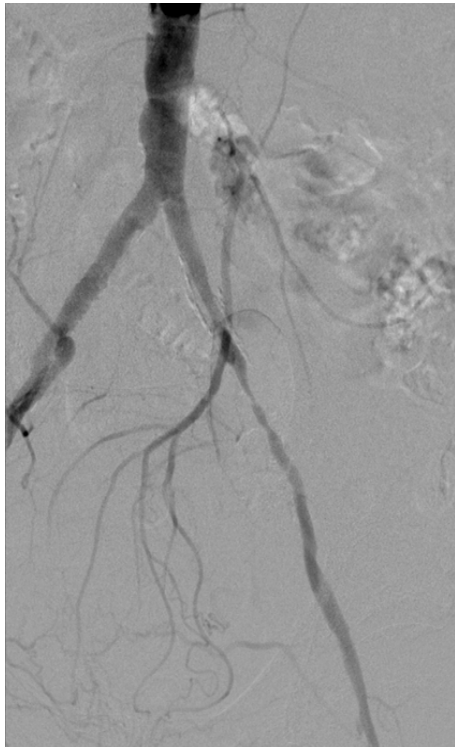

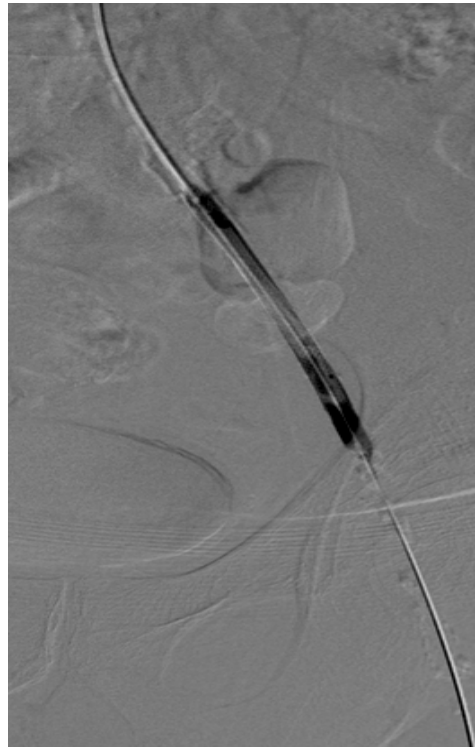

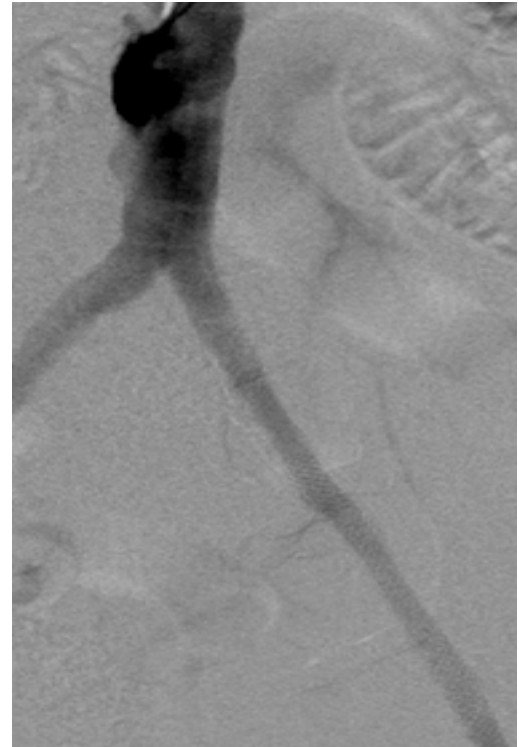

Embolizare selectiva a unei formatiuni tumorale de la nivelul coapsei



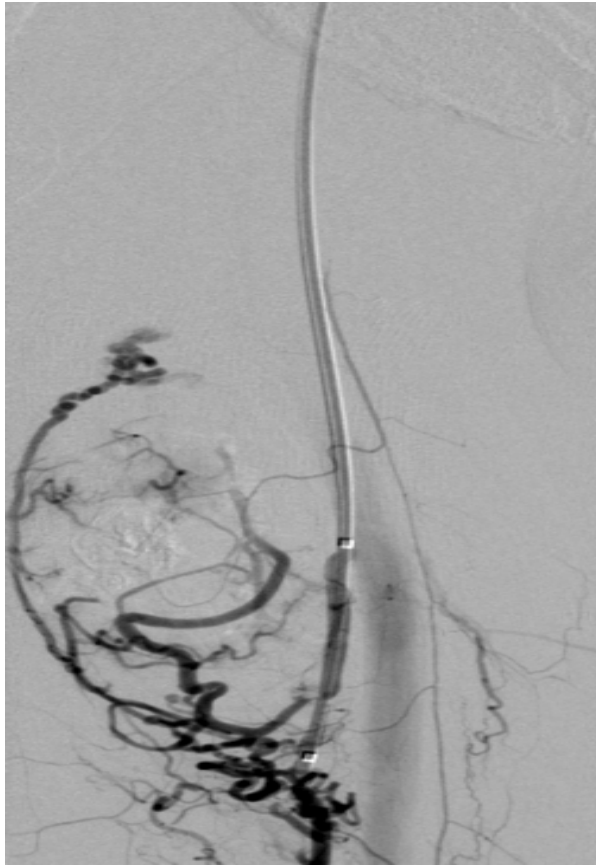

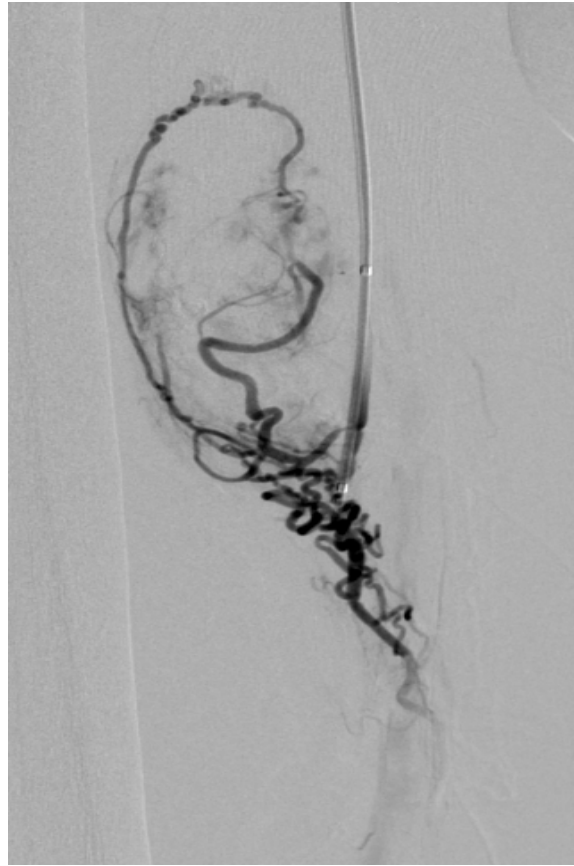

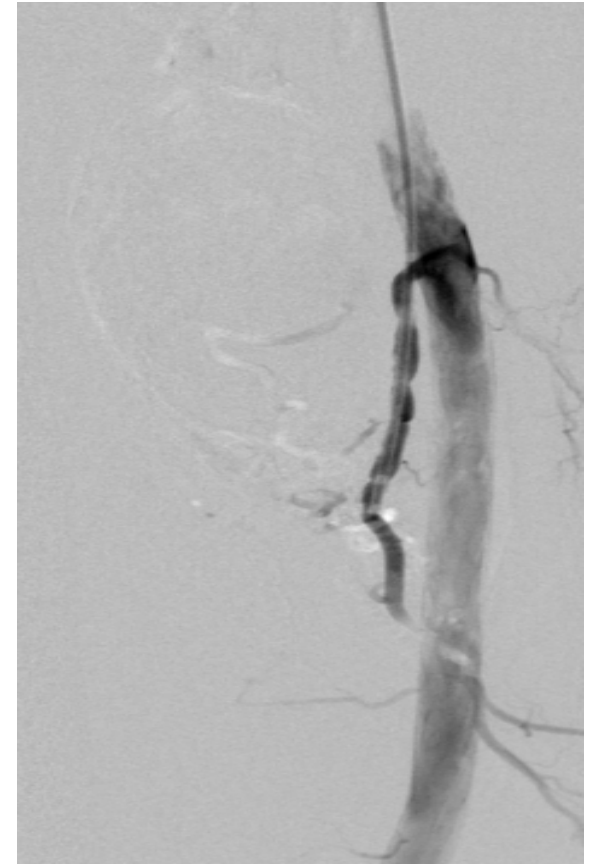

Chemoembolizarea unei formatiuni tumorale hepatice



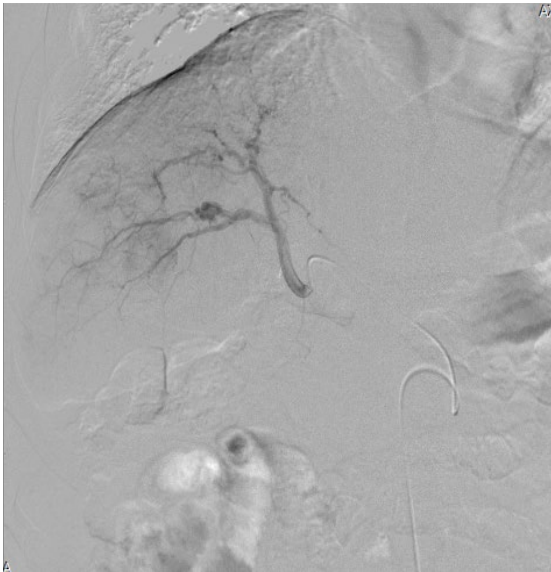

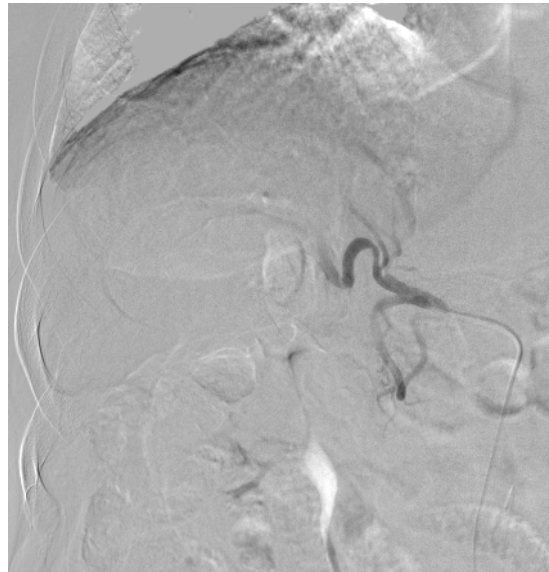

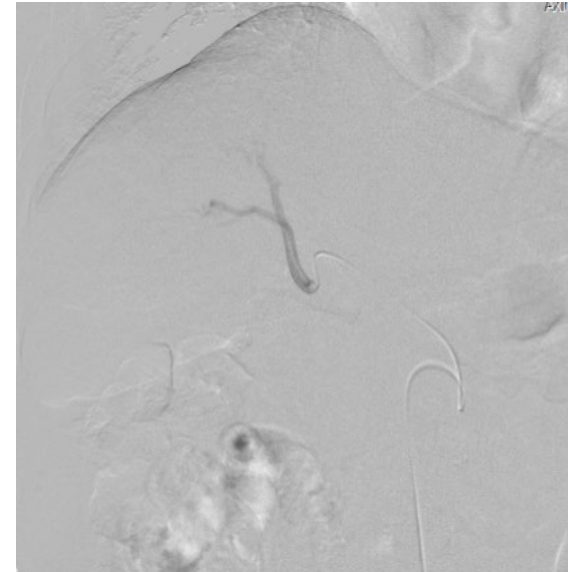

Embolizare selectiva a unei formatiuni tumorale paravertebrale lombare stangi

