LP CARDIOVASCULAR

Aspect normal pe RX cord

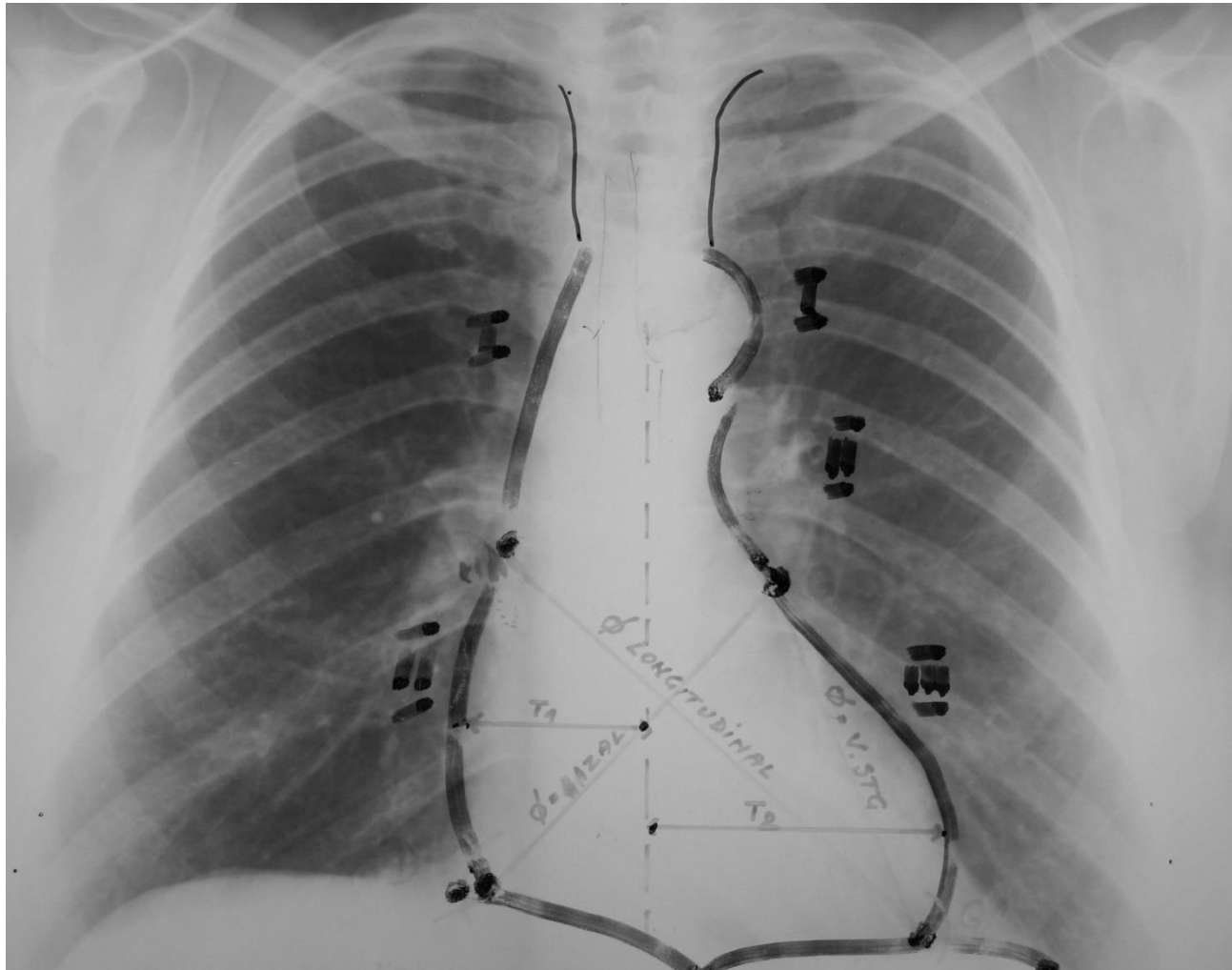

Aspect normal pe RX cord incidenta de fata



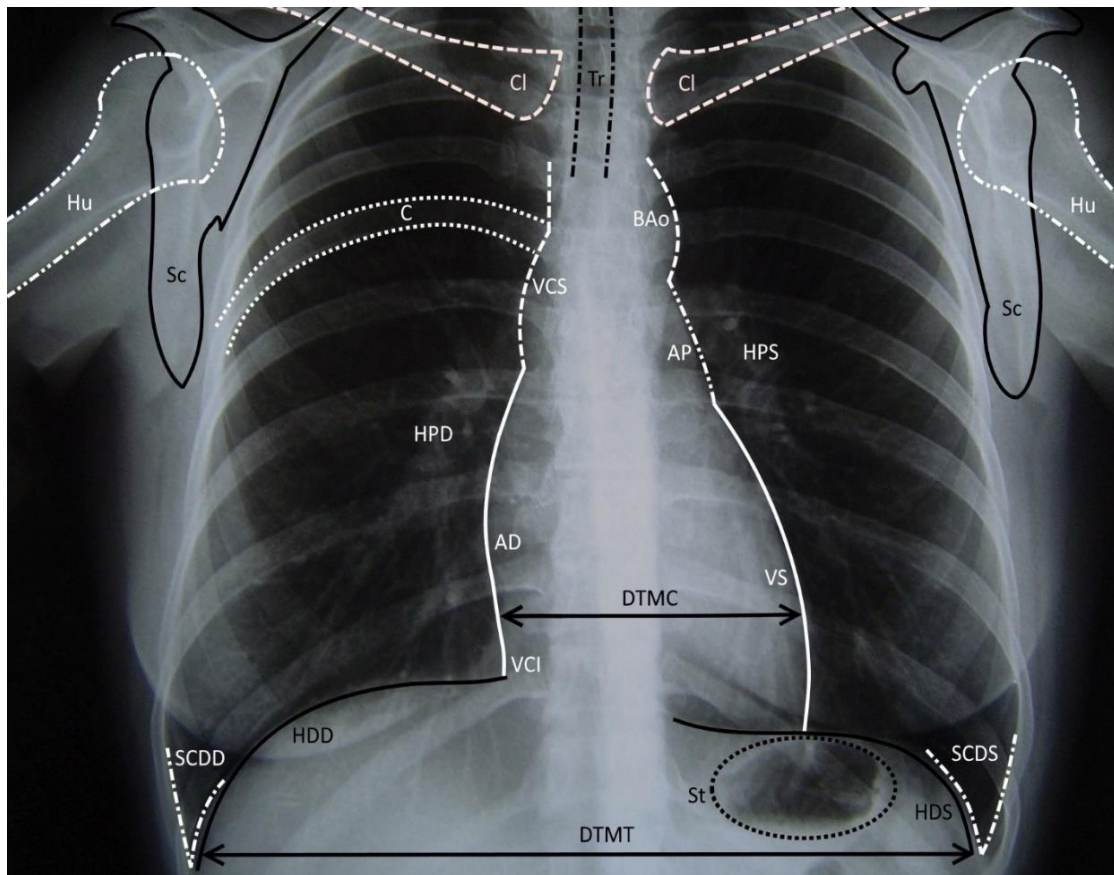

Radiografie pulmonară incidență postero-anterioară: AD – atriu drept, AP – arteră pulmonară, BAO – buton aortic, Cl – claviculă, C – coastă, DTMC – diametrul transversal maxim al cordului, DTMT – diametrul transversal maxim al toracelui, HDS/HDD – hemidiafragm stâng/drept, HPS/HPD – hil pulmonar stâng/drept, Hu – humerus, Sc – scapulă, SCDS/SCDD – sinus costodiafragmatic stâng/drept, St – stomac, Tr – trahee, VCS – venă cavă superioară, VCI – venă cavă inferioară, VS – ventricul stâng.

Aspect normal pe RX cord incidenta de profil



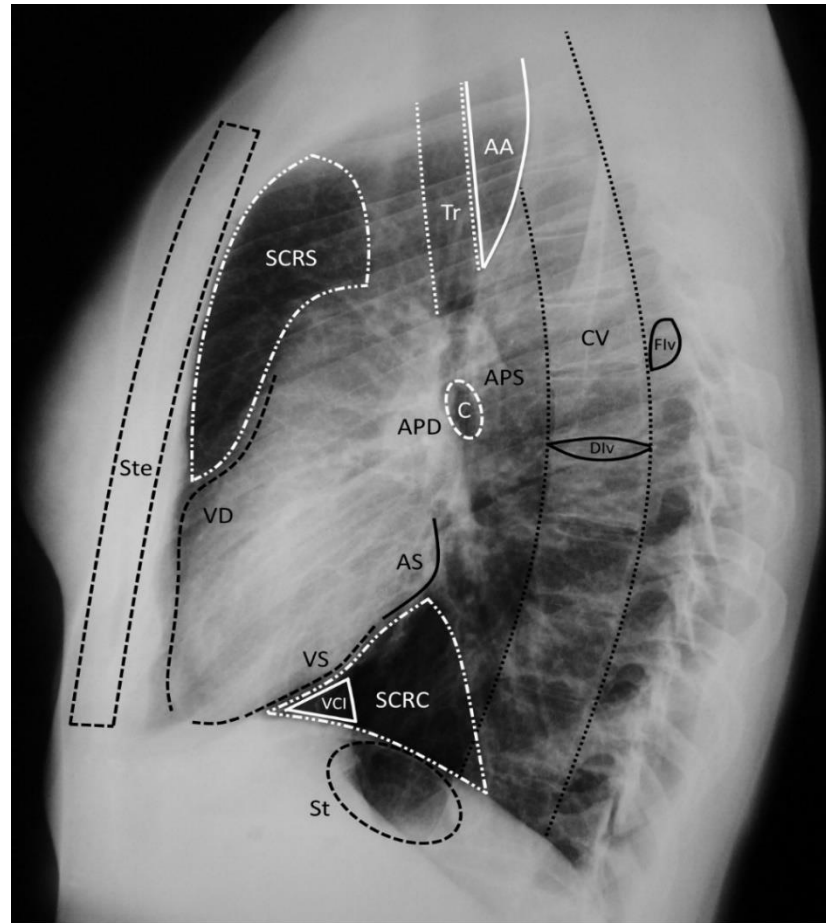

Radiografie pulmonară profil stâng: AA – arcul aortic, AS – atriu stâng, APS/APD – arteră pulmonară stângă/dreaptă, C – carină, CV – coloană vertebrală, Div – disc intervertebral, Flv – foramen intervertebral, St – stomac, Ste – stern, SCRS – spatiu clar retrosternal, SCRC – spatiu clar retrocardiac, Tr – trahee, VCI – triunghiul venei cave inferioare, VD – ventricul drept, VS – ventricul stâng.

Aspect RX, hipertensiune arteriala pulmonara



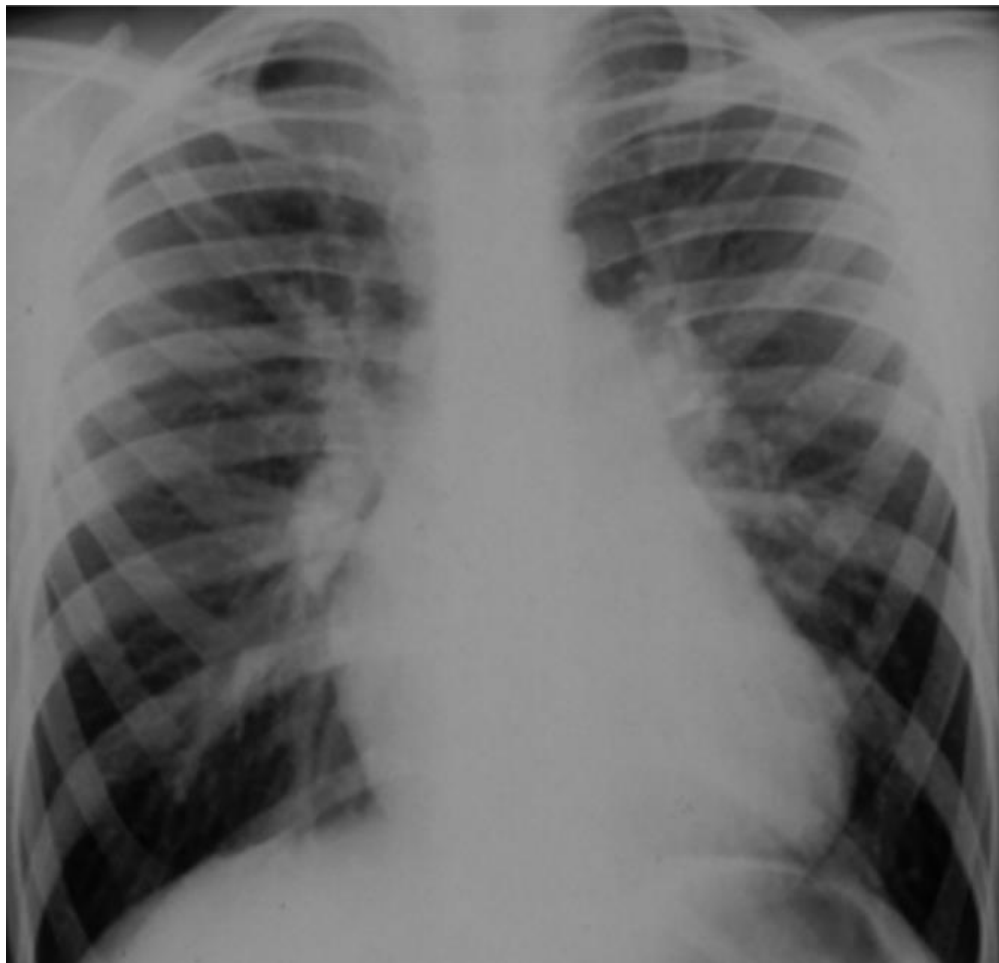

Aspect RX, cord global marit, edem pulmonar cu opacitati micronodulare dispuse perihilar in aripi de fluture



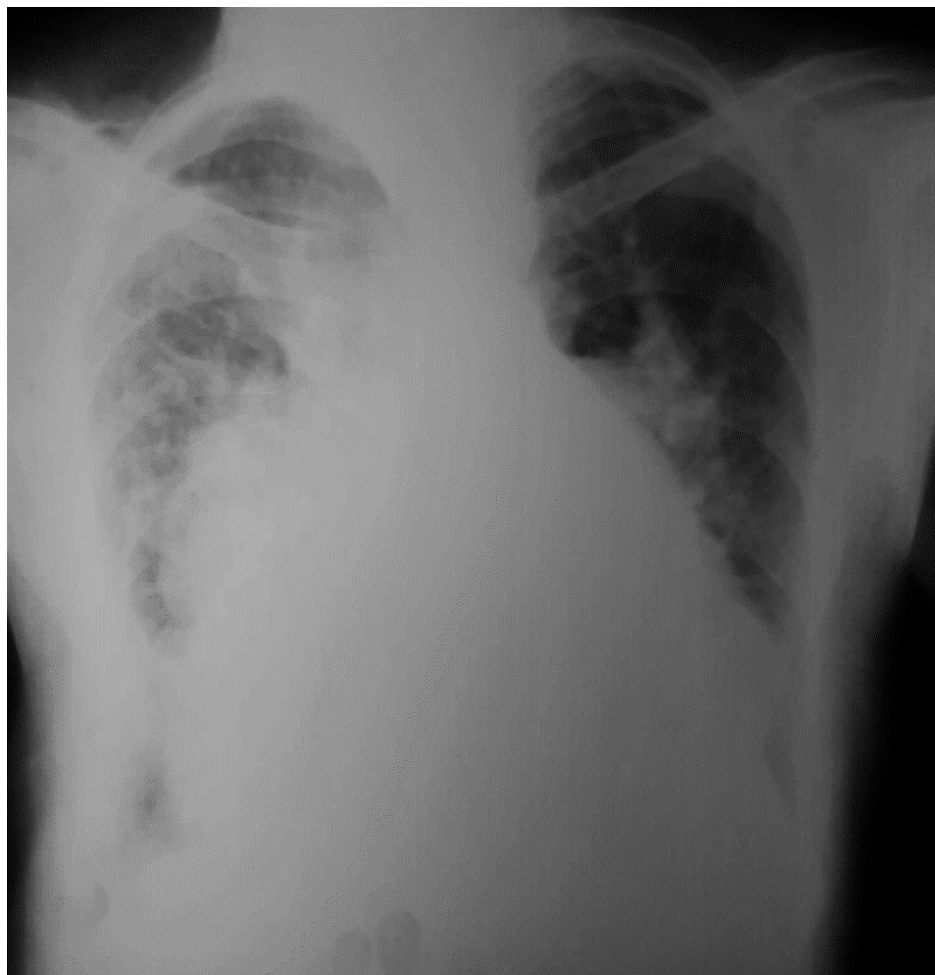

Aspect CT de edem pulmonar acut, fereastra pulmonara, cord global marit, fluid pleural stang, aspect de aripi de fluture pulmonar bilateral



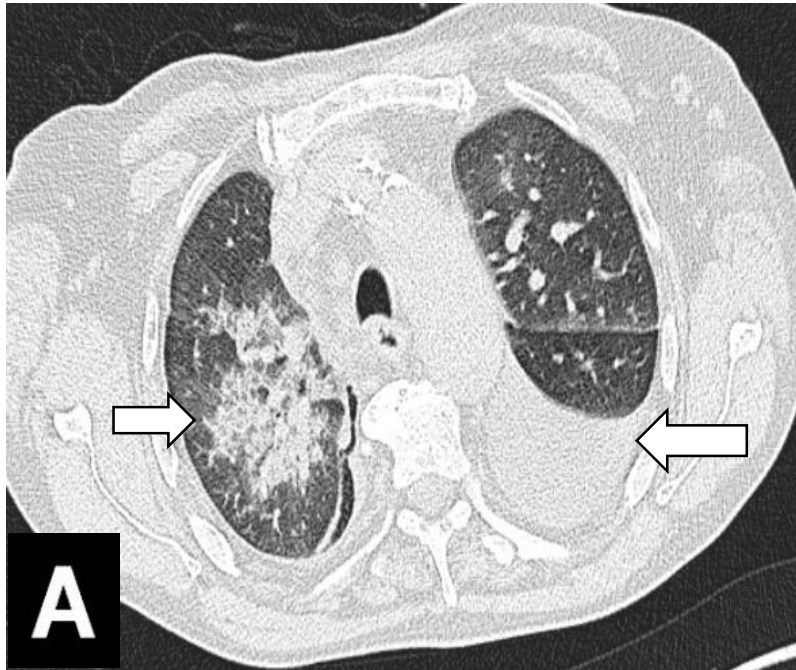

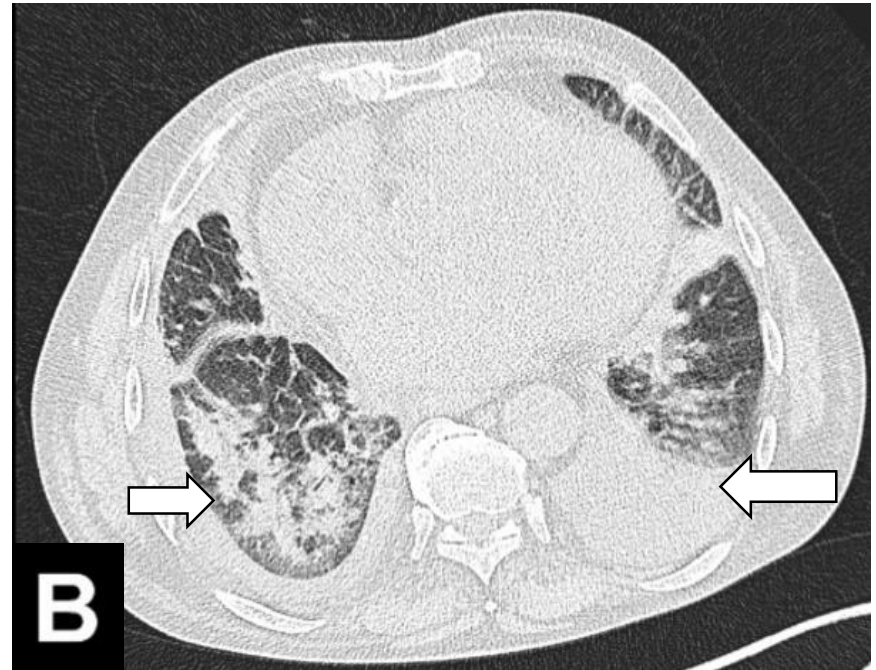

Aspect RX, anevrism de croşa aortica



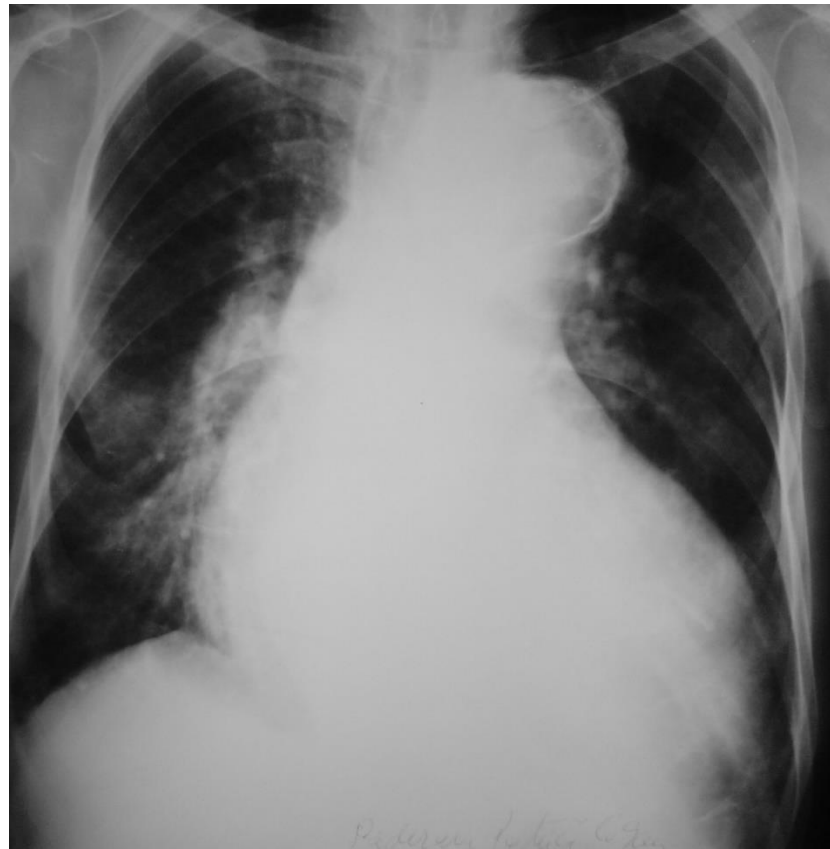

Aspect CT, anevrism de aorta descendenta, portiune intraabdominala



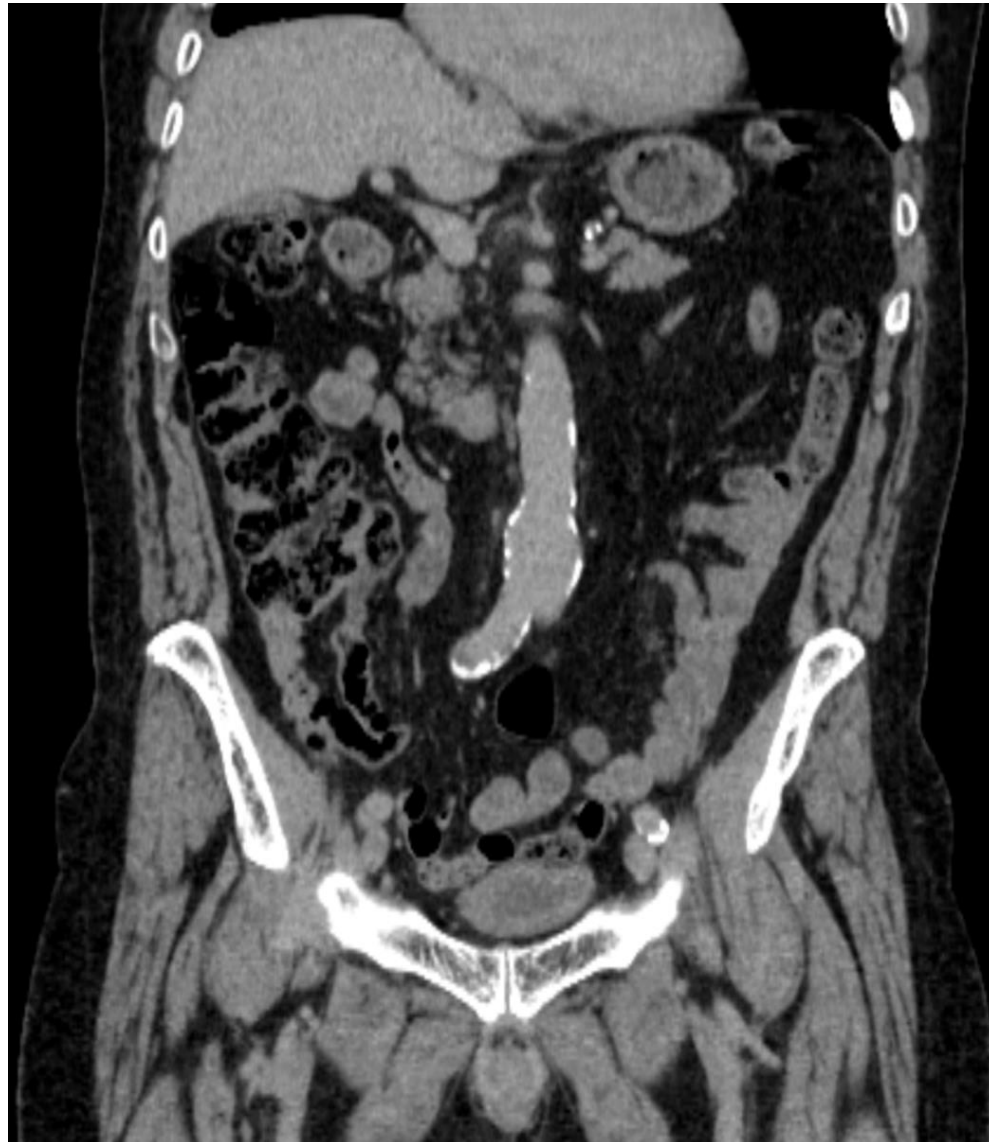

Aspect CT postcontrast, persistenta de canal arterial



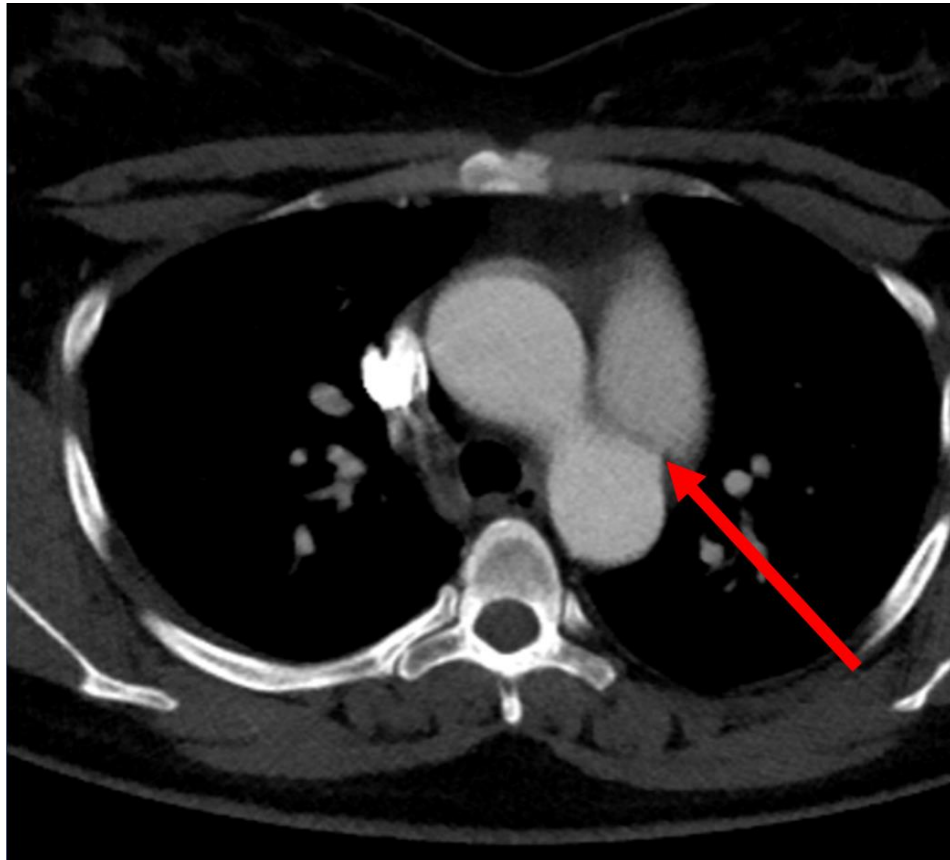

Aspect CT, disectie de aorta



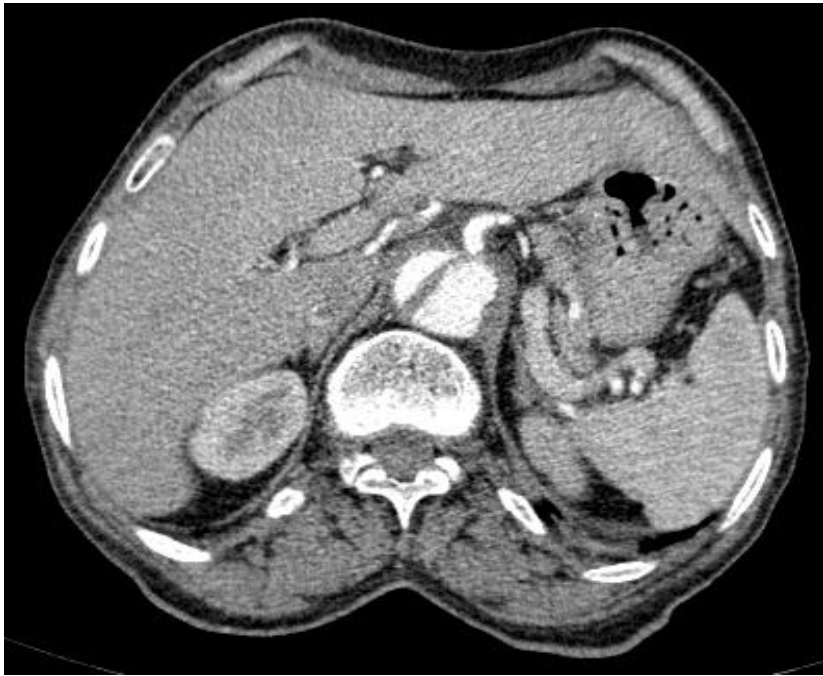

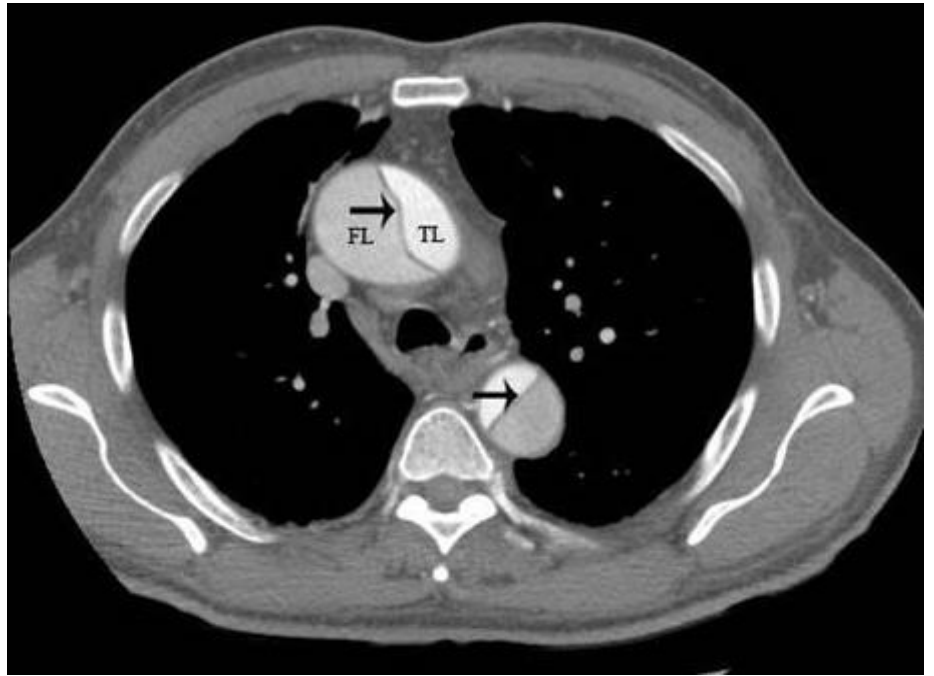

Aspect RX, stenoza aortica, VS marit, buton aortic mic



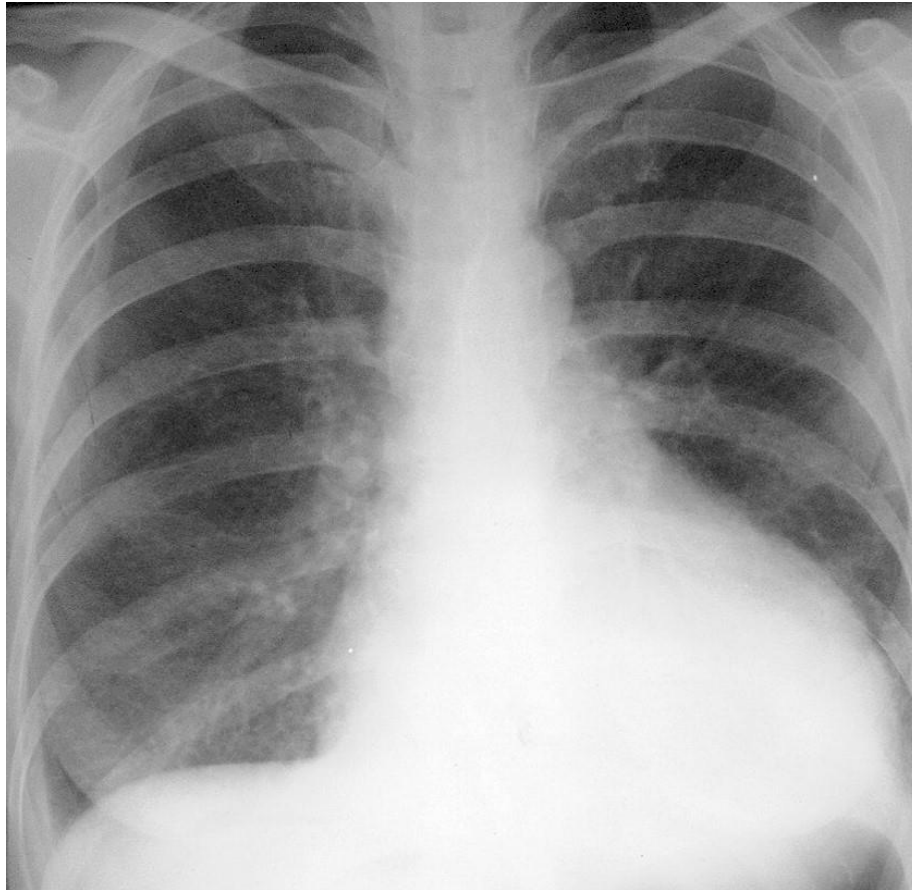

Aspect RX, insuficienta aortica, VS si buton aortic marite



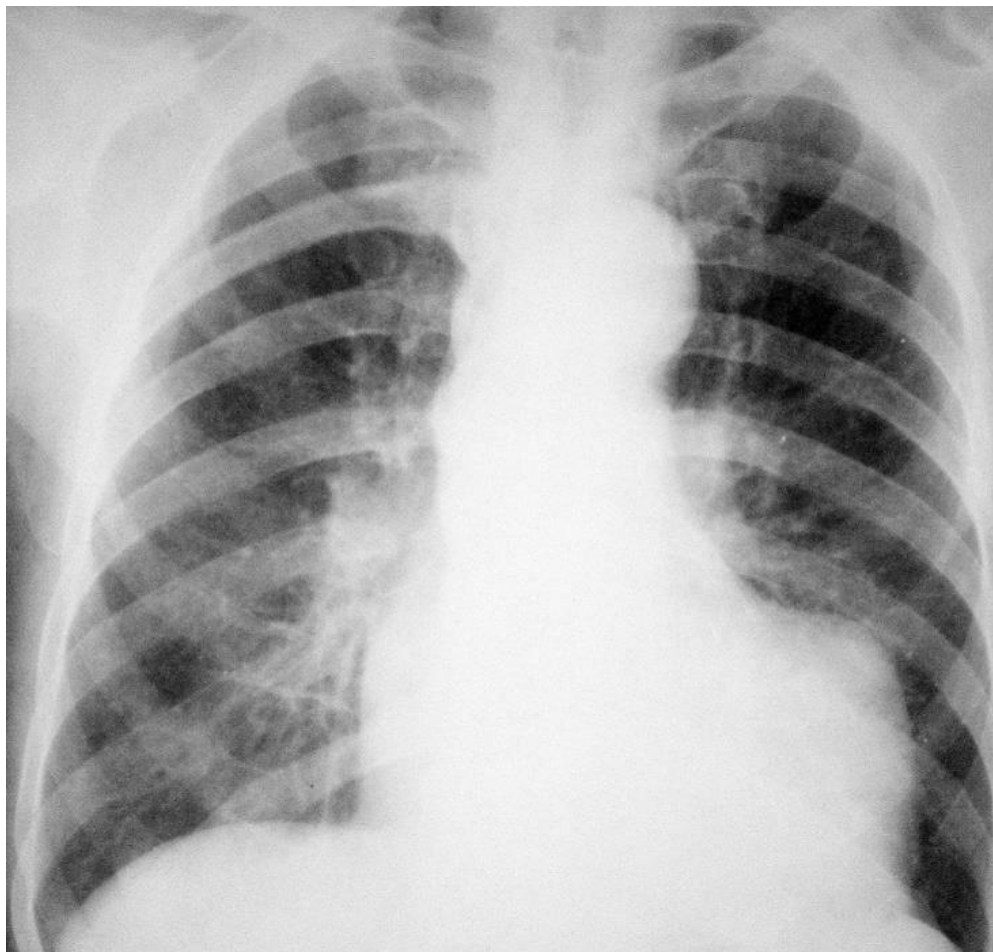

Aspect RX, stenoza mitrala, VS normal, AS marit, amprenta cu raza mica de curbura pe esofagul baritat (in profil), dublu contur inferior de partea dreapta (AS marit + AD)



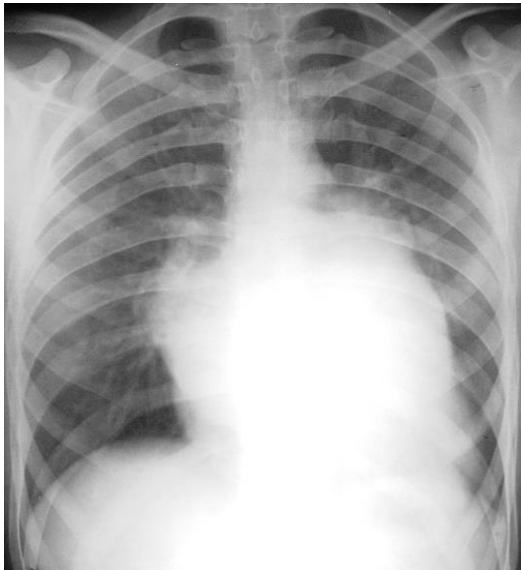

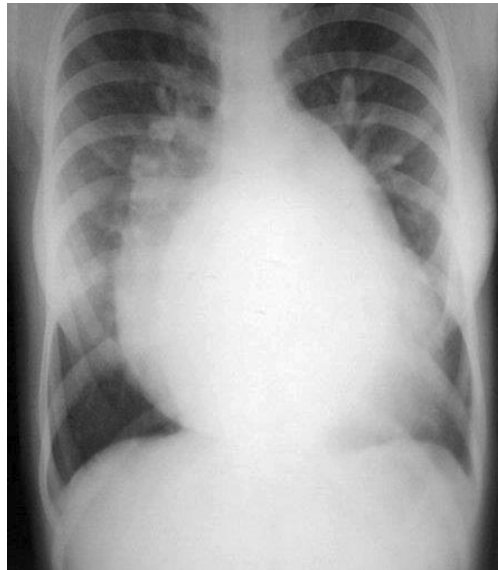

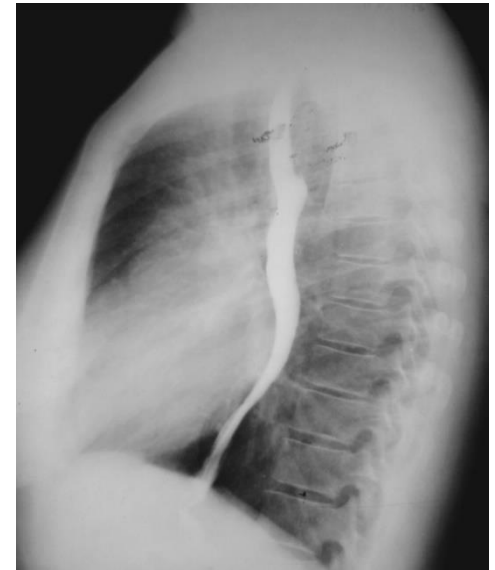

**Aspect RX, insuficienta mitrala, AS, VS marite, amprenta cu raza mare de curbura pe
esofagul baritat (in profil)**



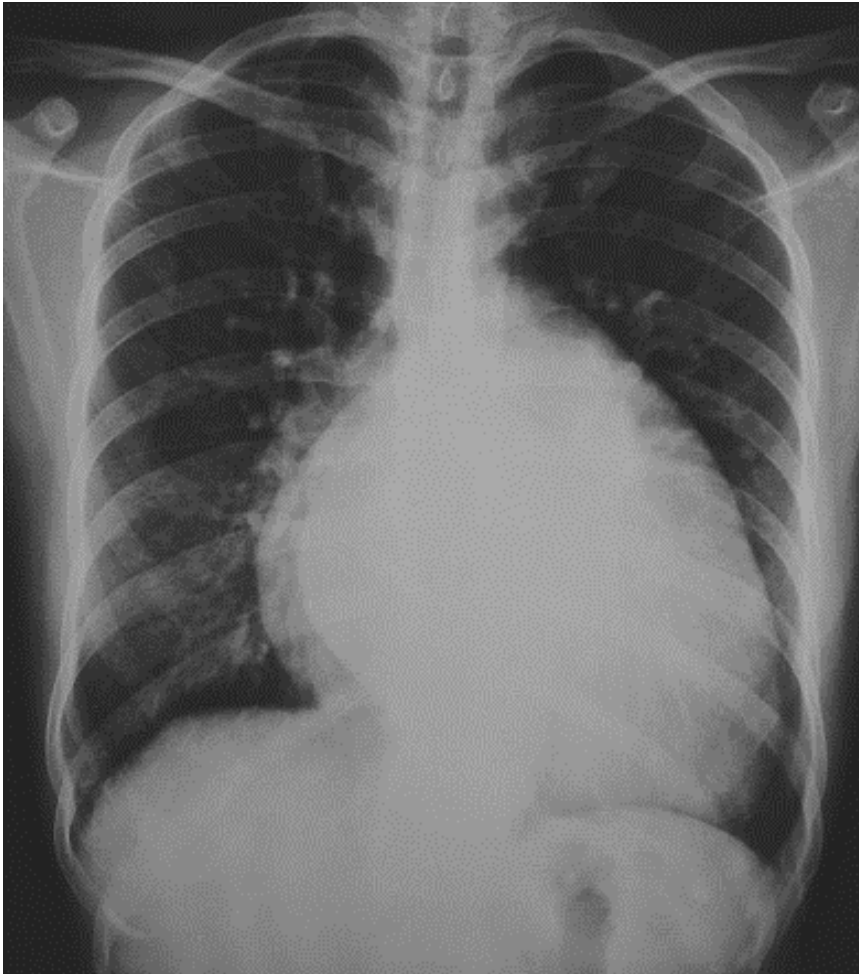

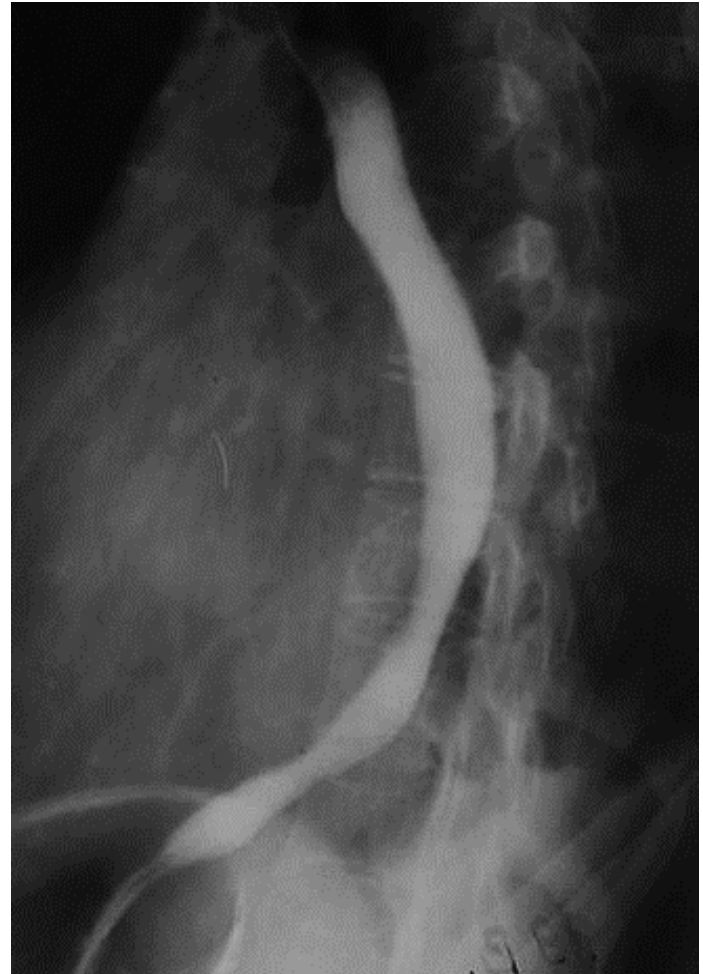

Aspect RX, miocardita



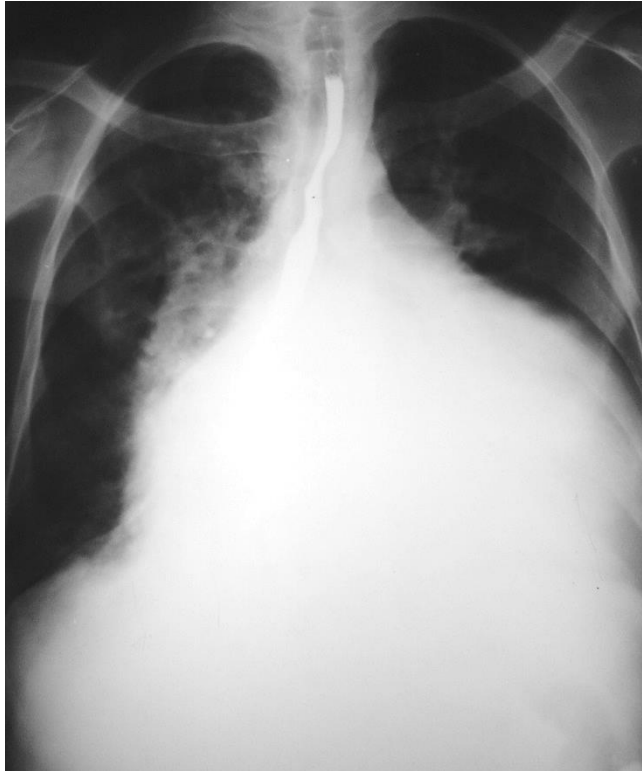

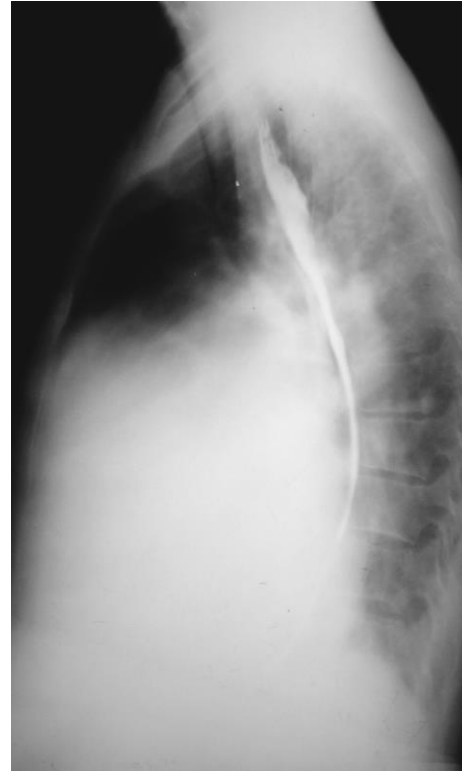

Aspect RX, pericardita



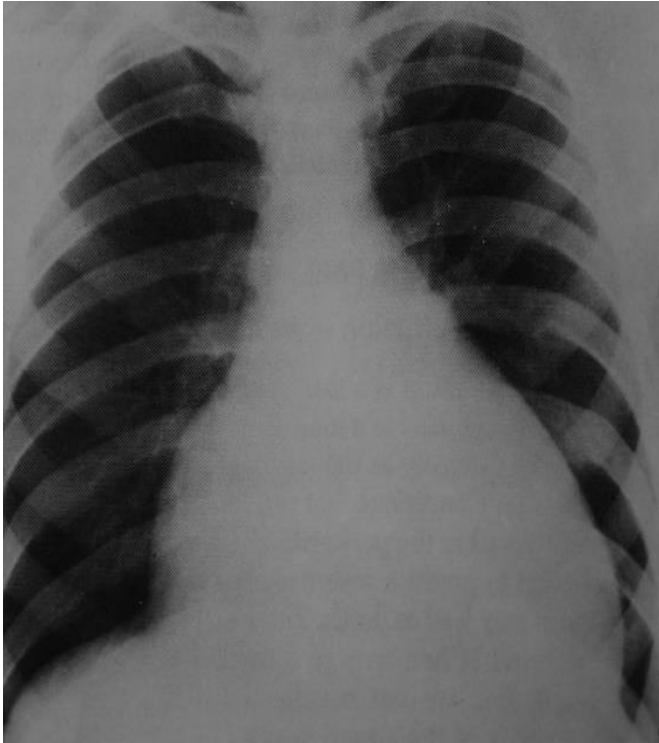

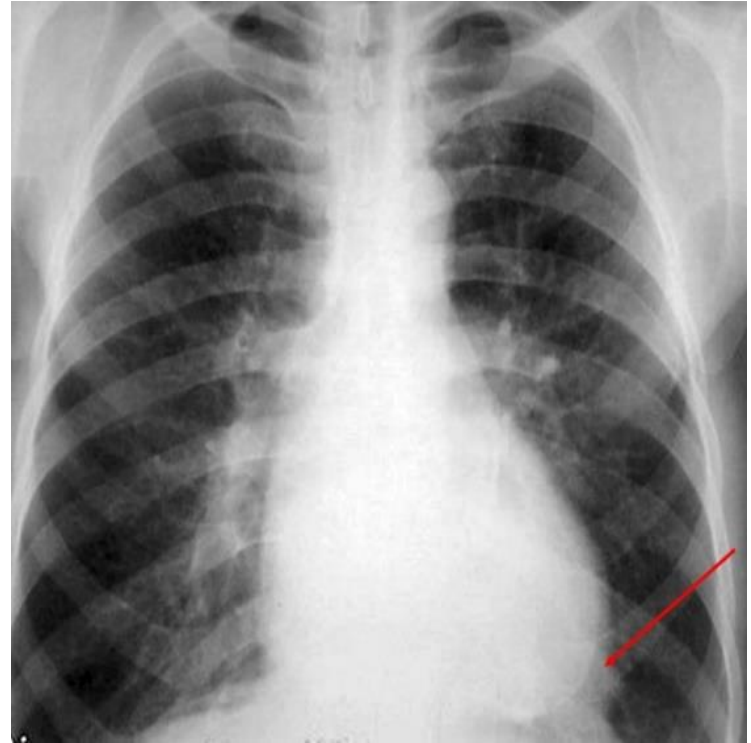

Aspect CT, RM, tumora cardiaca



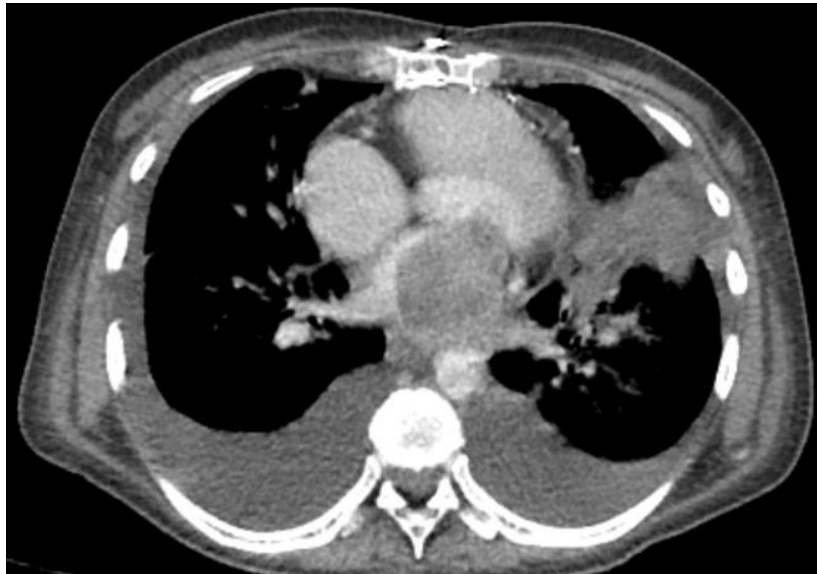

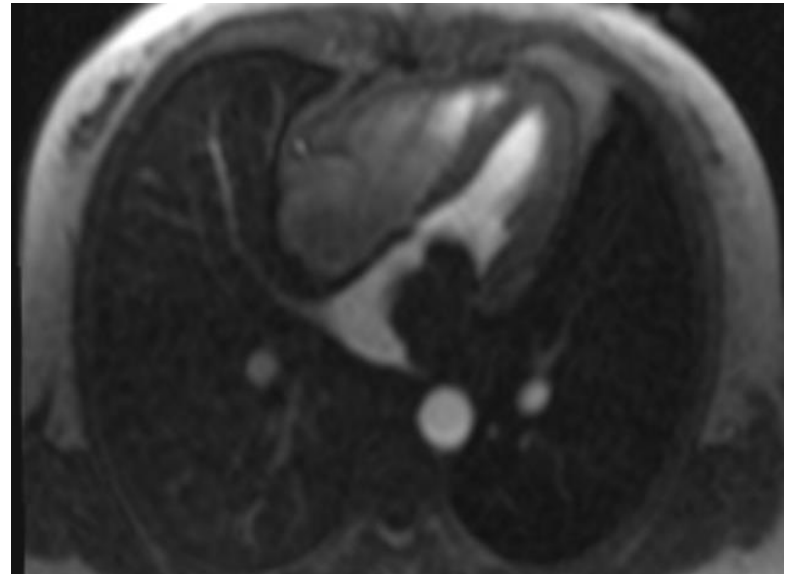

Aspect CT, fluid pleural bilateral si fluid pericardic

