LP IMAGISTICA GASTROINTESTINALA

Aspect normal la tranzitul baritat



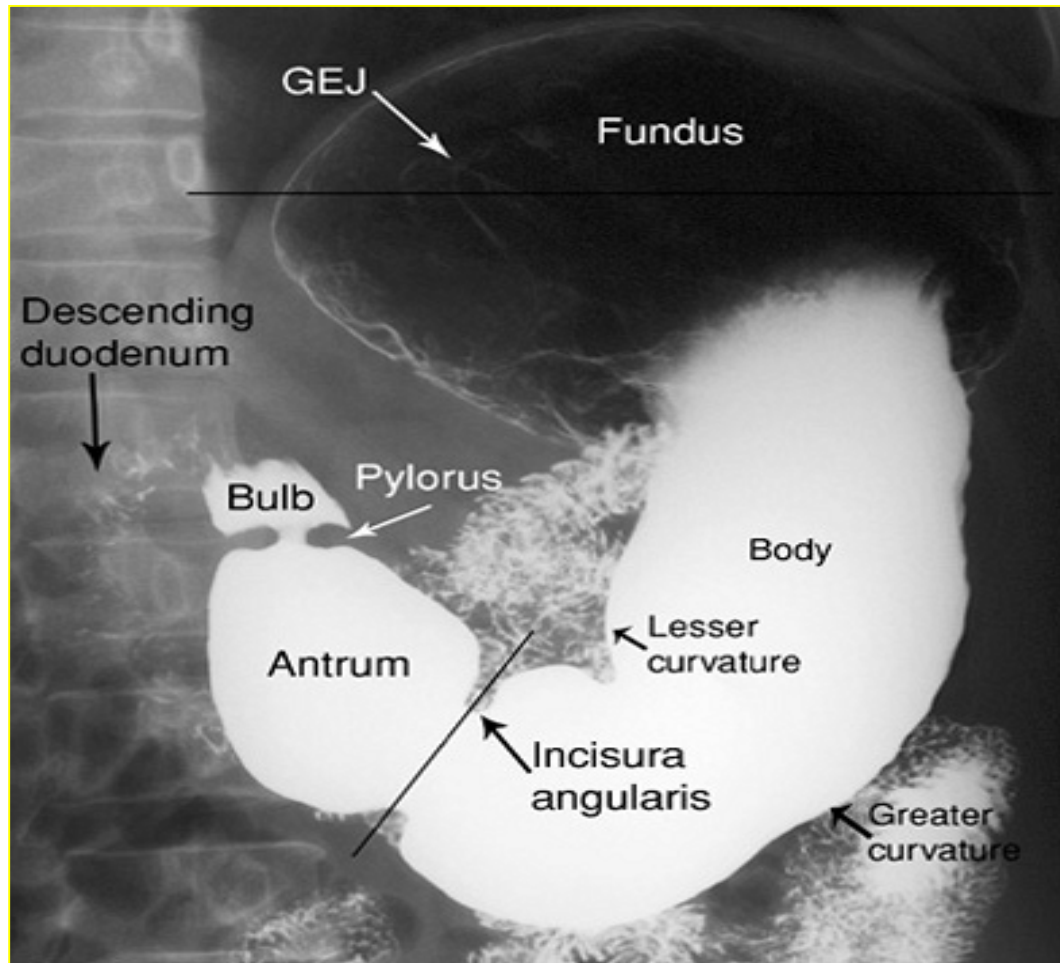

Aspect normal la irigografie



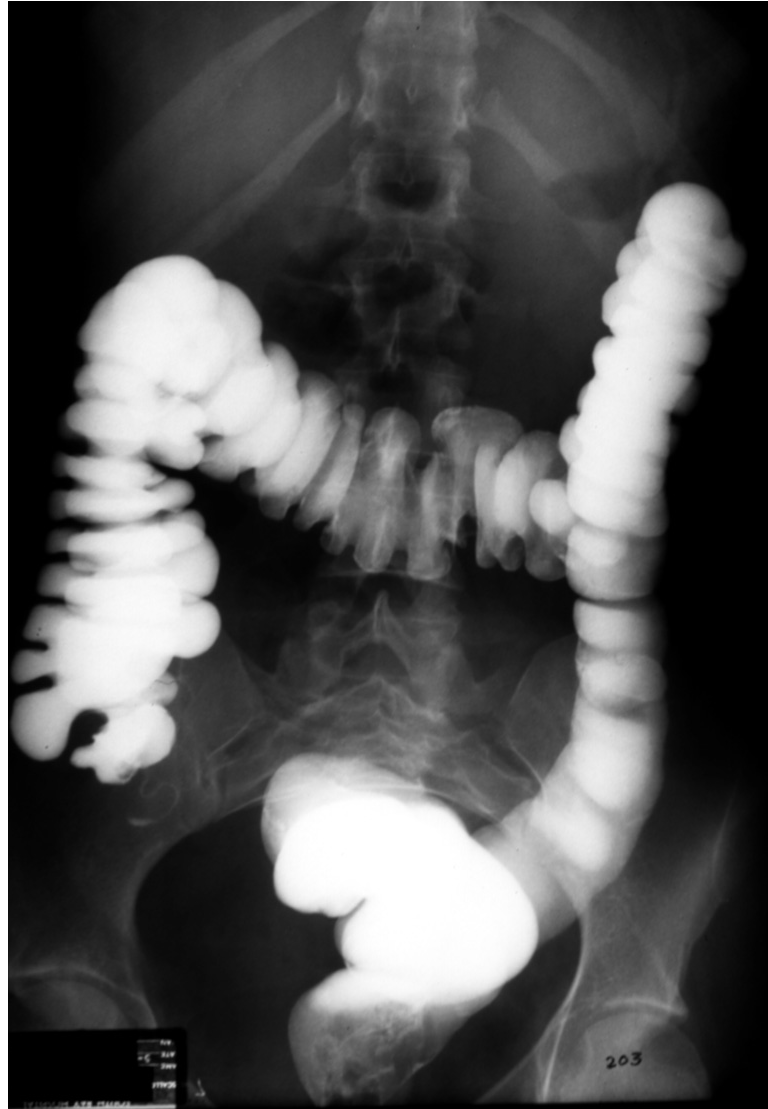

Pneumoperitoneu, aspect RX si CT



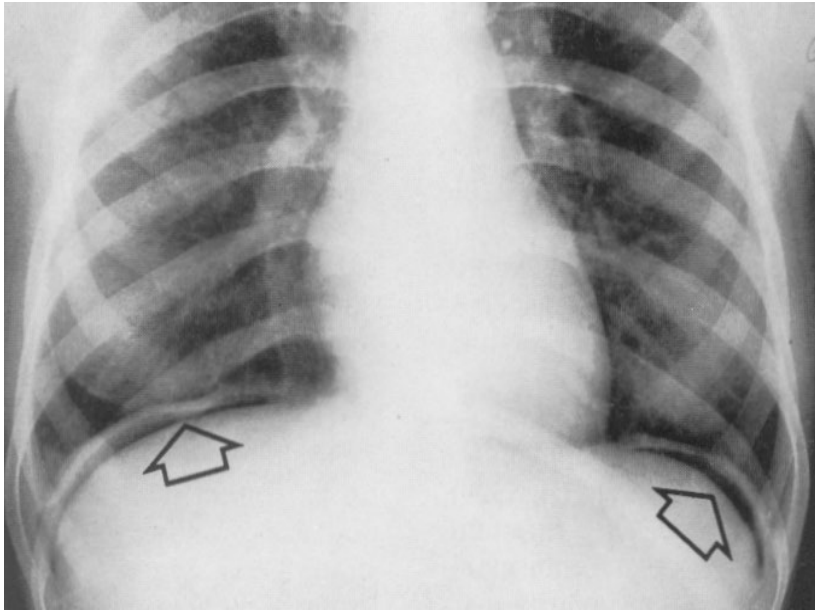

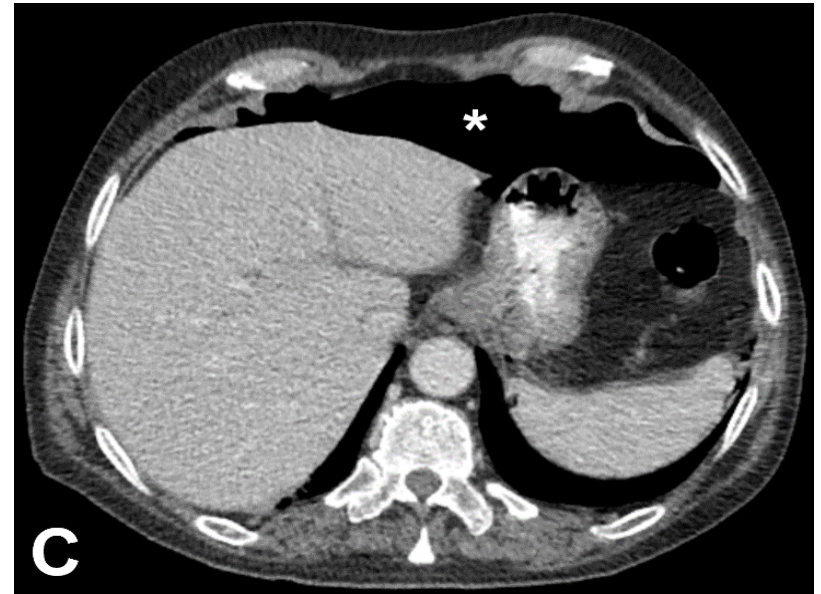

Corp strain radioopac (ac), aspect RX



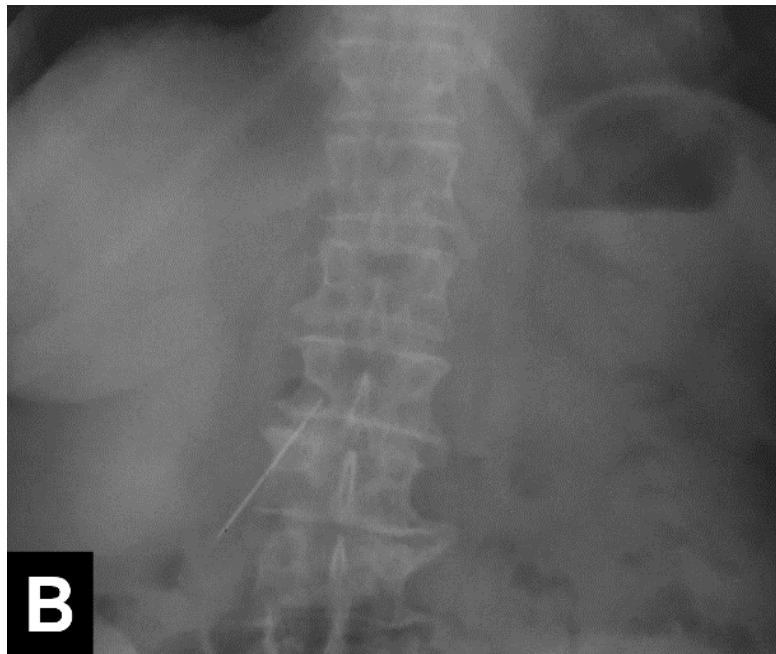

Calcificari pe aria de proiectie a ficatului si a splinei, aspect RX – chisturi hidatice calcificate

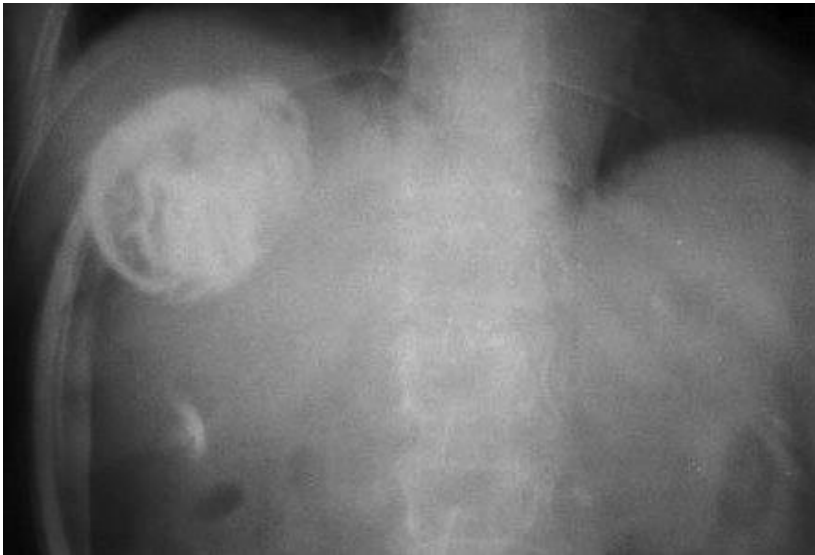

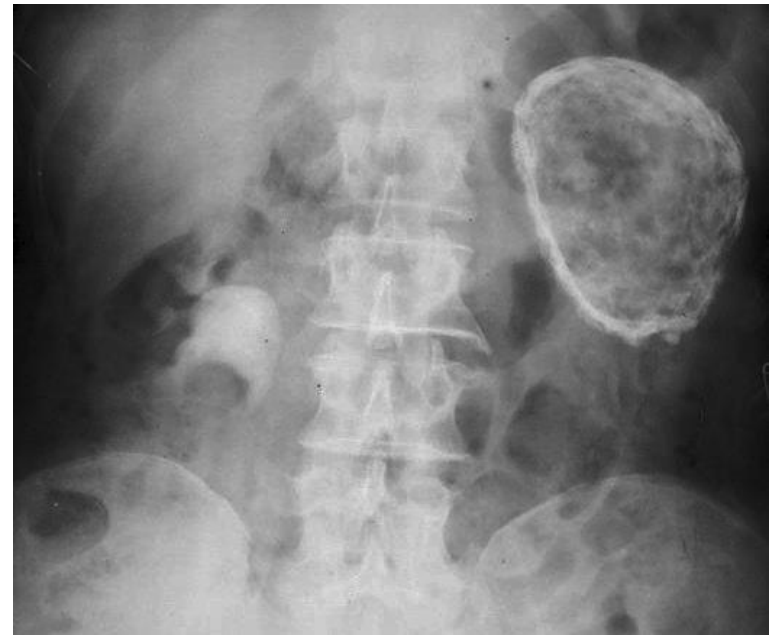

**Acalazie, aspect la tranzitul baritat, contractii tertiare in stadiul II, esofag dilatat in
soseta in stadiul III**

I



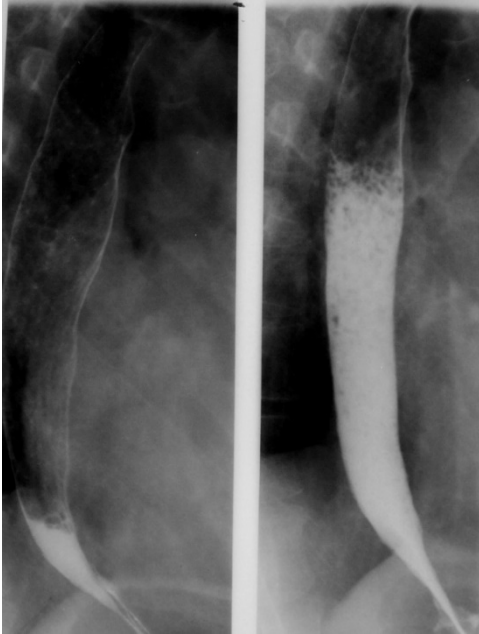

II



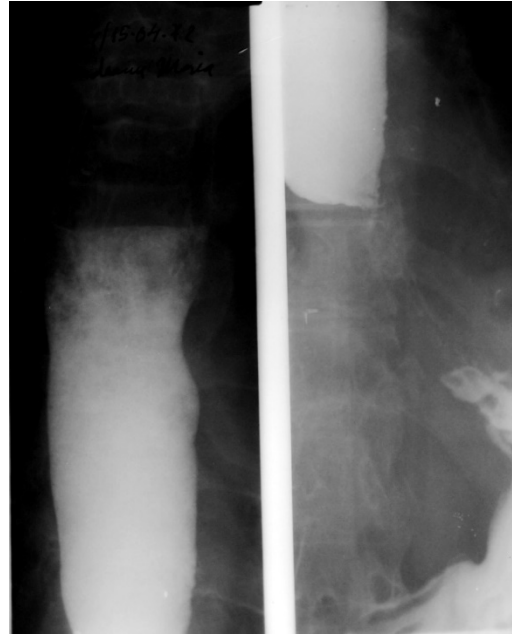

III



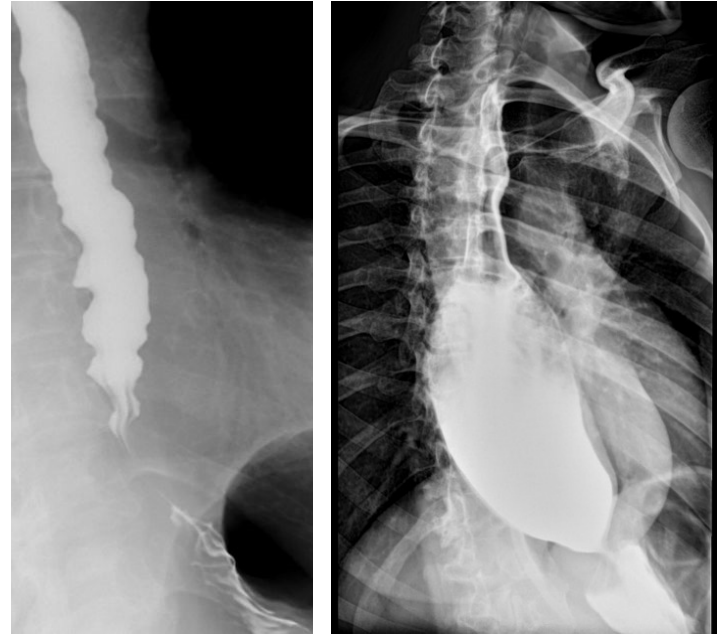

Tranzit baritat, diverticul esofagian



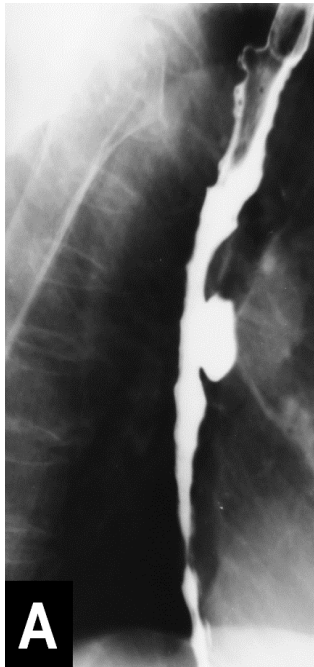

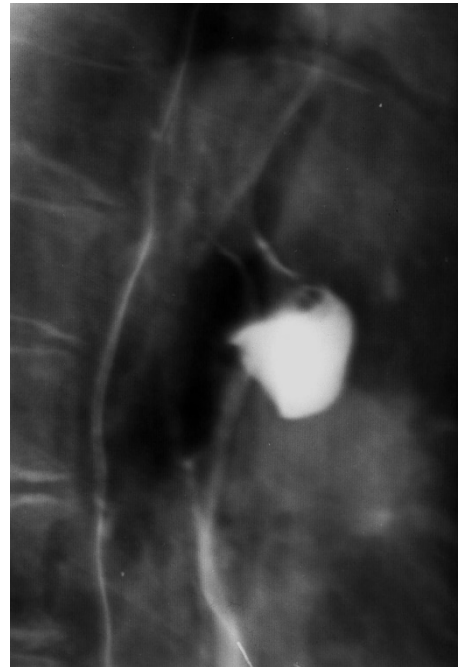

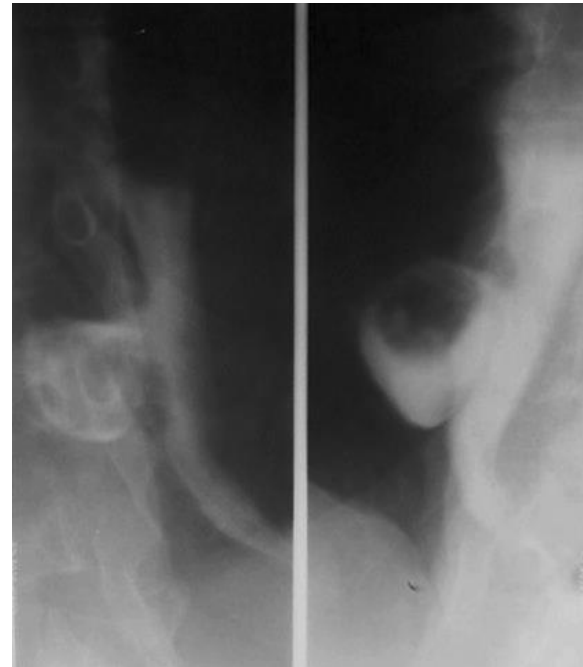

Tranzit baritat, diverticul epifrenic (dezvoltat la nivelul portiunii inferioare a esofagului)



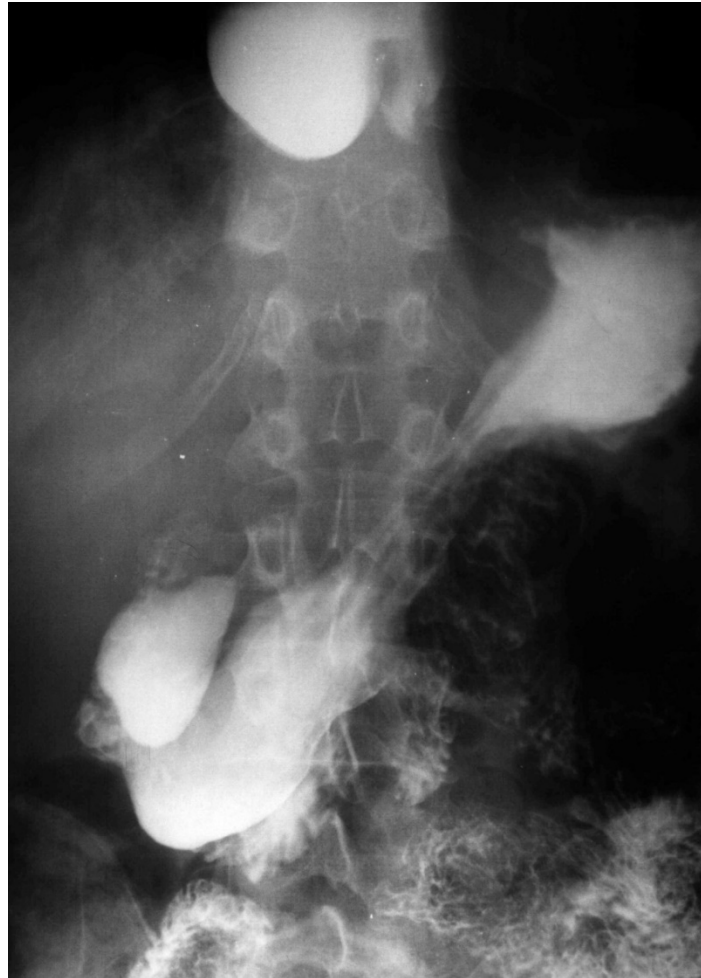

Tranzit baritat, varice esofagiene



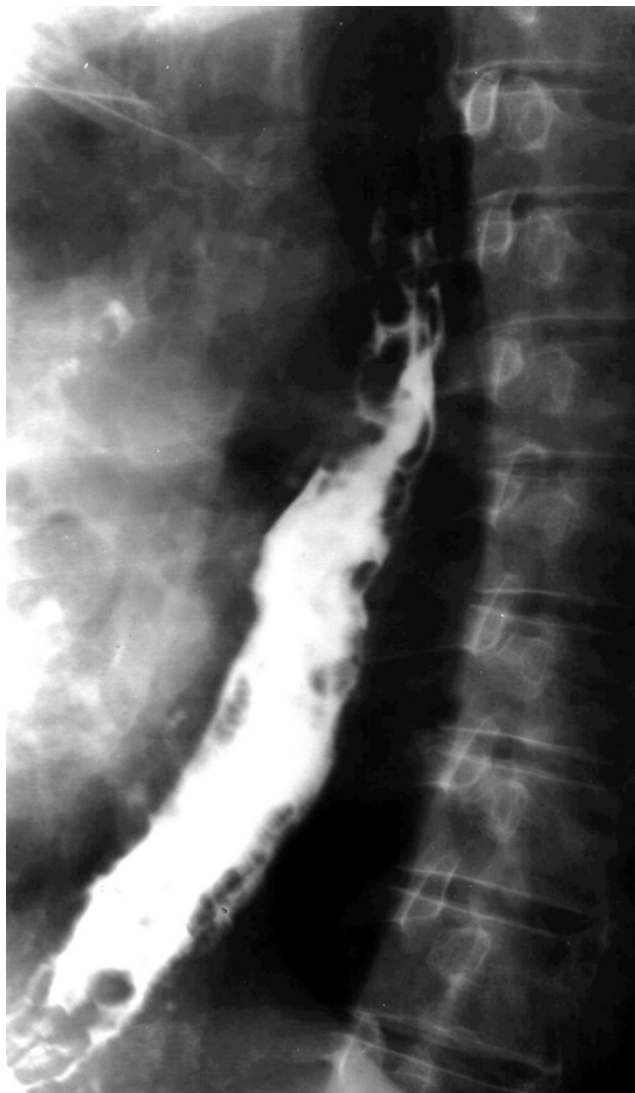

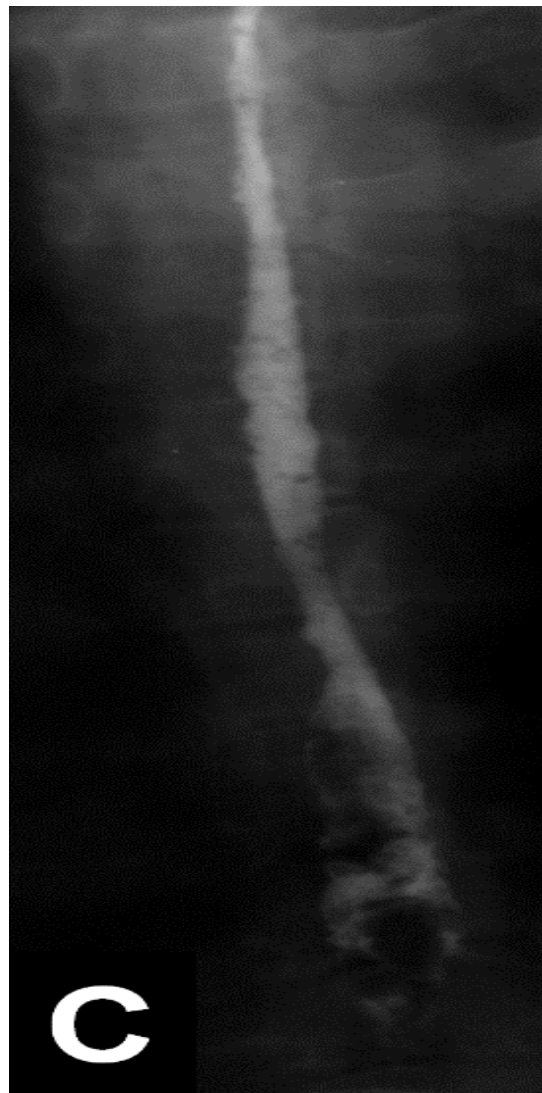

Tranzit baritat, stenoza esofagiana benigna (stanga) si maligna (dreapta)



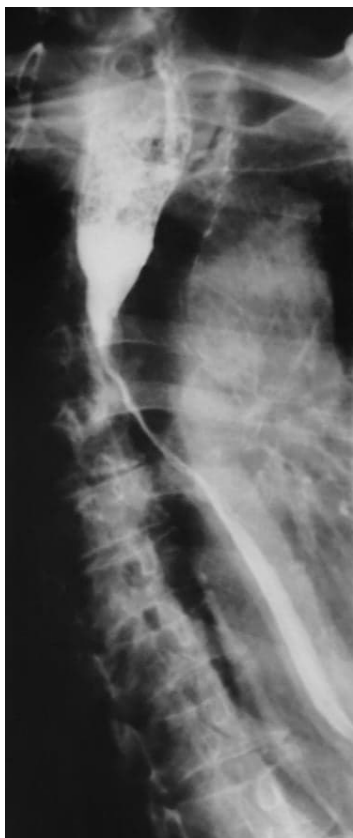

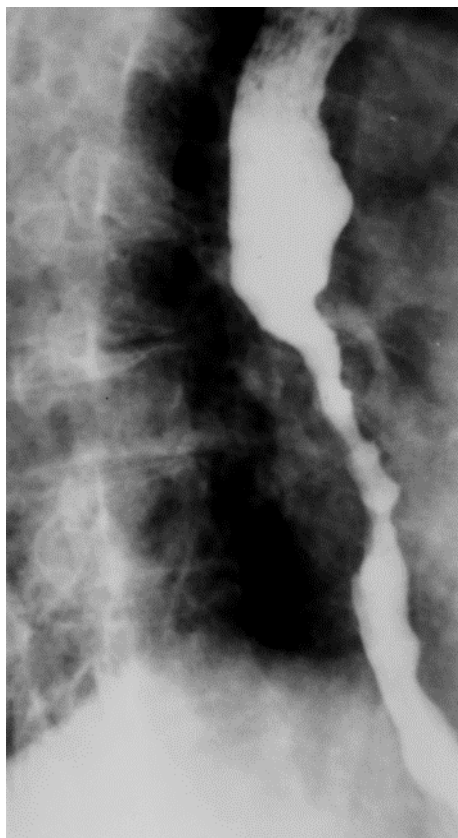

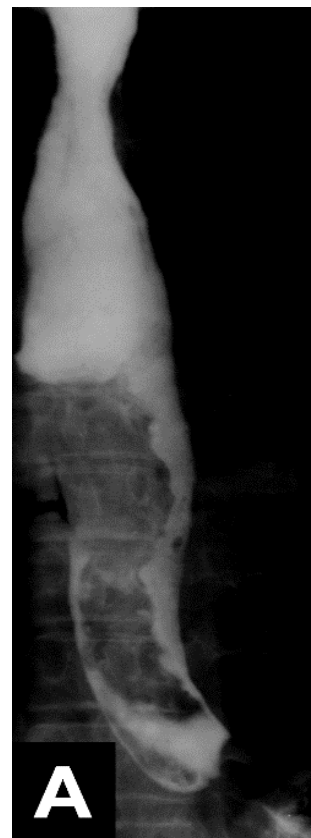

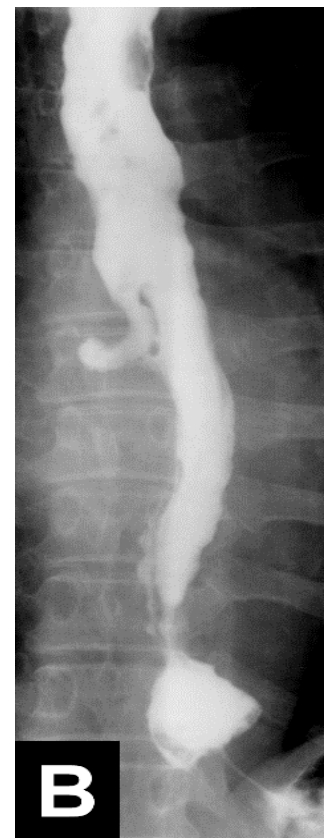

Hernie hiatala, aspect RX + CT



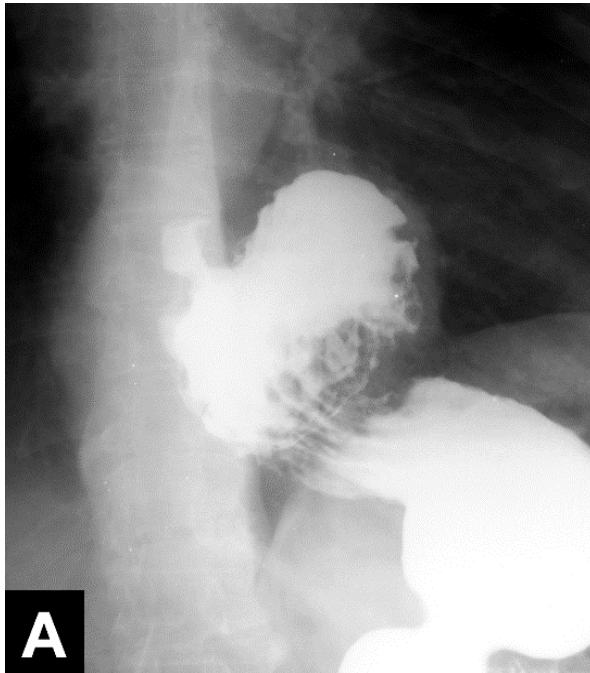

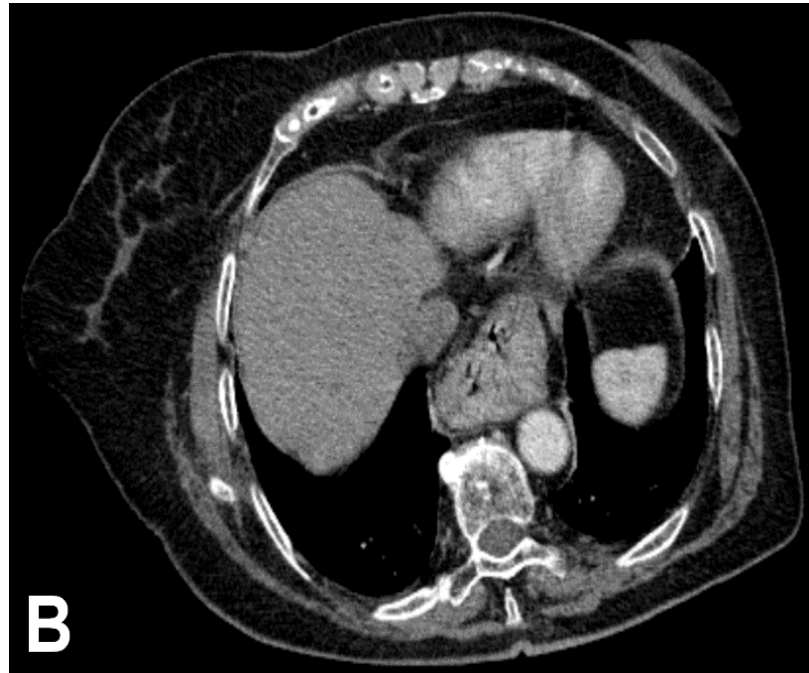

Tranzit baritat, ulcer gastric benign, nisa benigna pe mica curbura, linia Hampton (C)



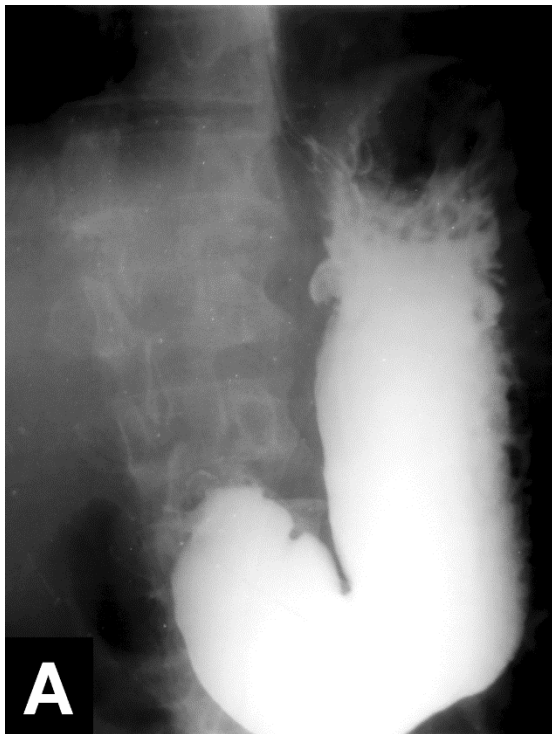

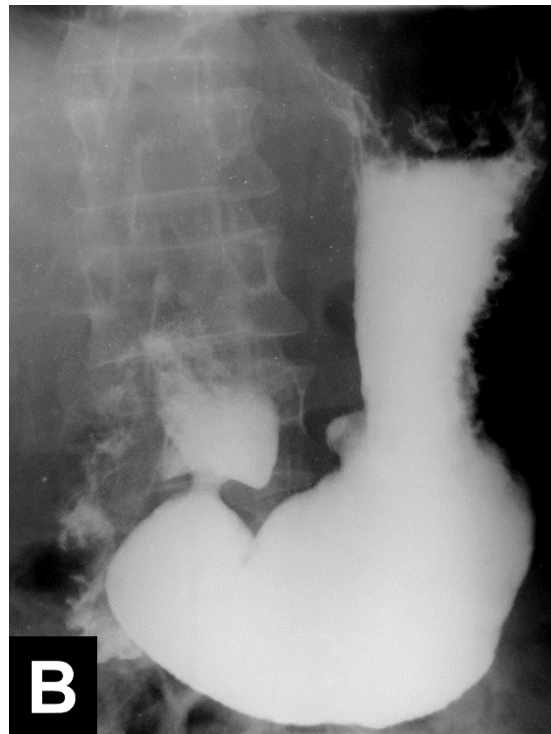

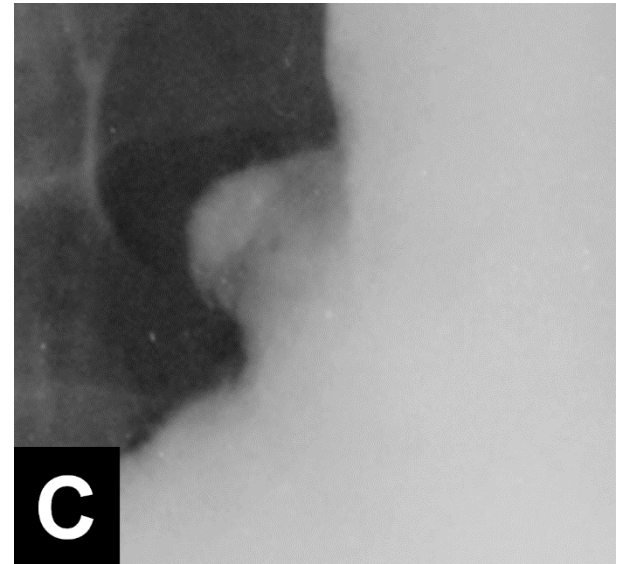

Tranzit baritat, ulcer gastric benign, nisa benigna pe mica curbura



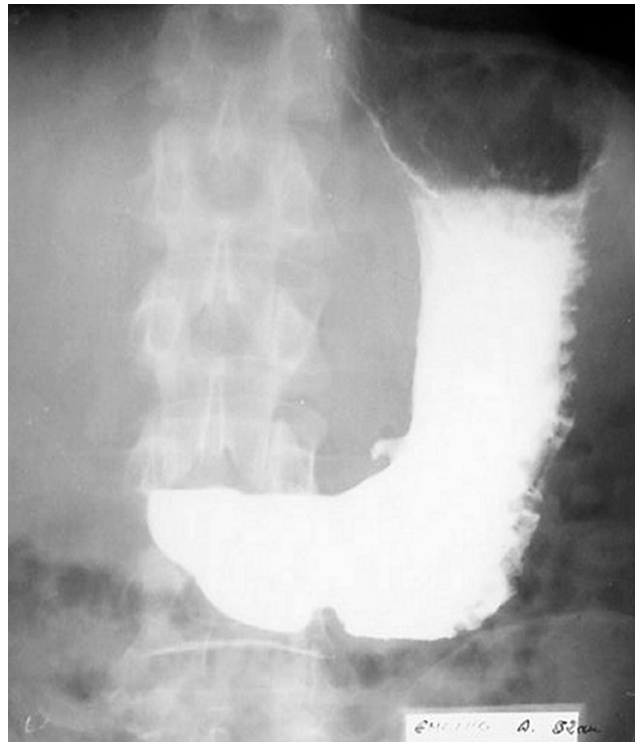

Tranzit baritat, lacuna benigna, tumora gastrica benigna (polip)



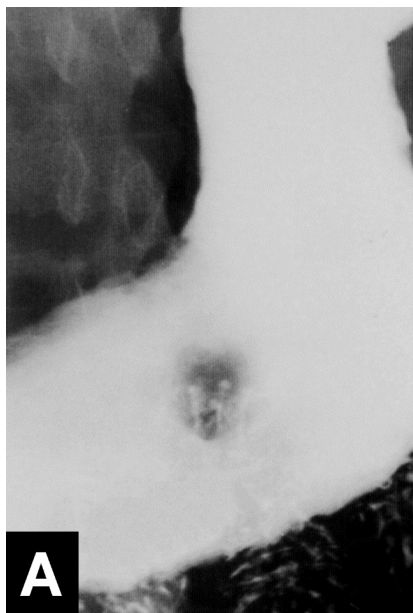

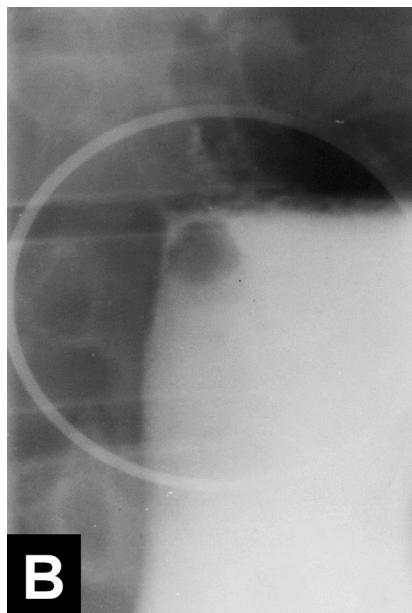

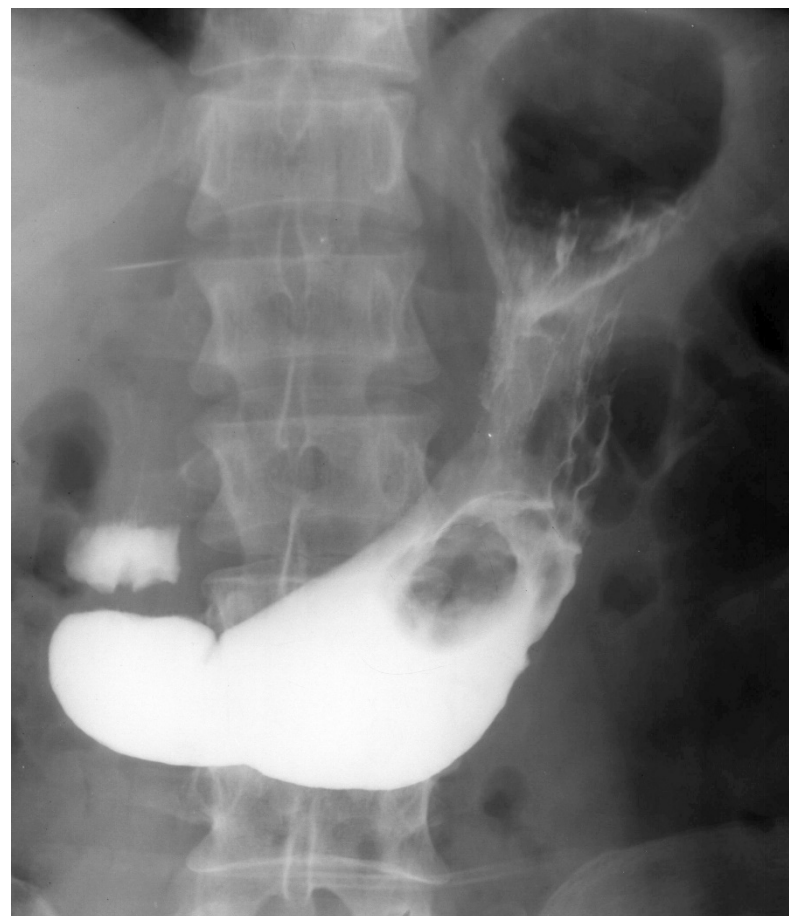

Tranzit baritat, nisa maligna pe marea curbura, tumora ulcerativa maligna



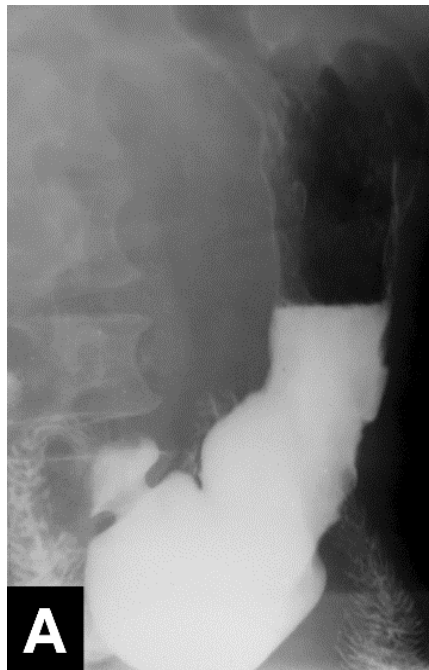

Tranzit baritat, nisa maligna pe mica curbura, tumora ulcerativa maligna



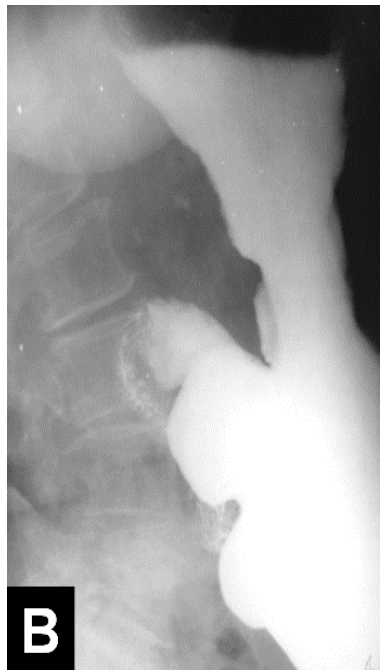

Tranzit baritat, lacuna maligna, tumora vegetanta maligna antro-pilorica



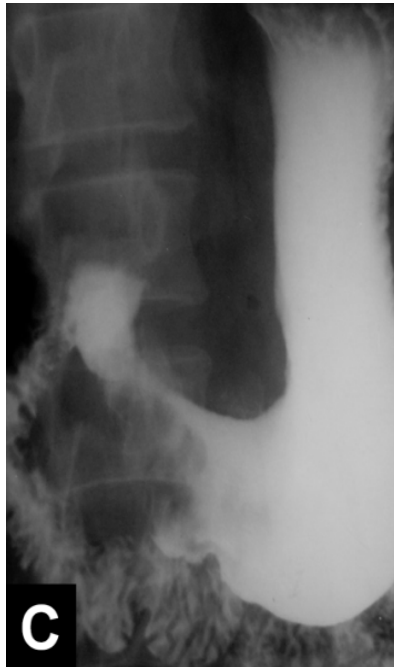

Tranzit baritat, aspect de nisa in lacuna, tumora vegetanta ulcerata



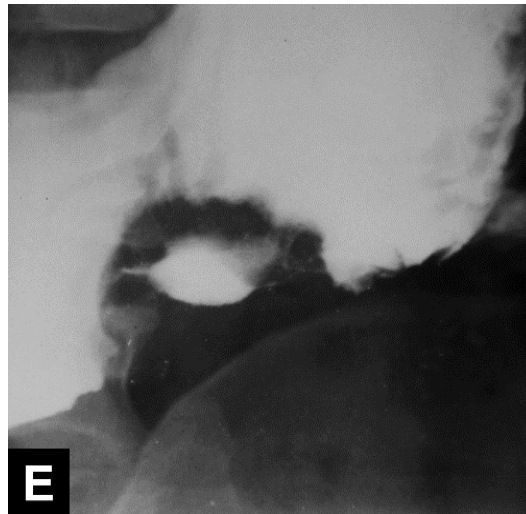

Tranzit baritat, tumora gastrica infiltrativa, rigiditate crescuta



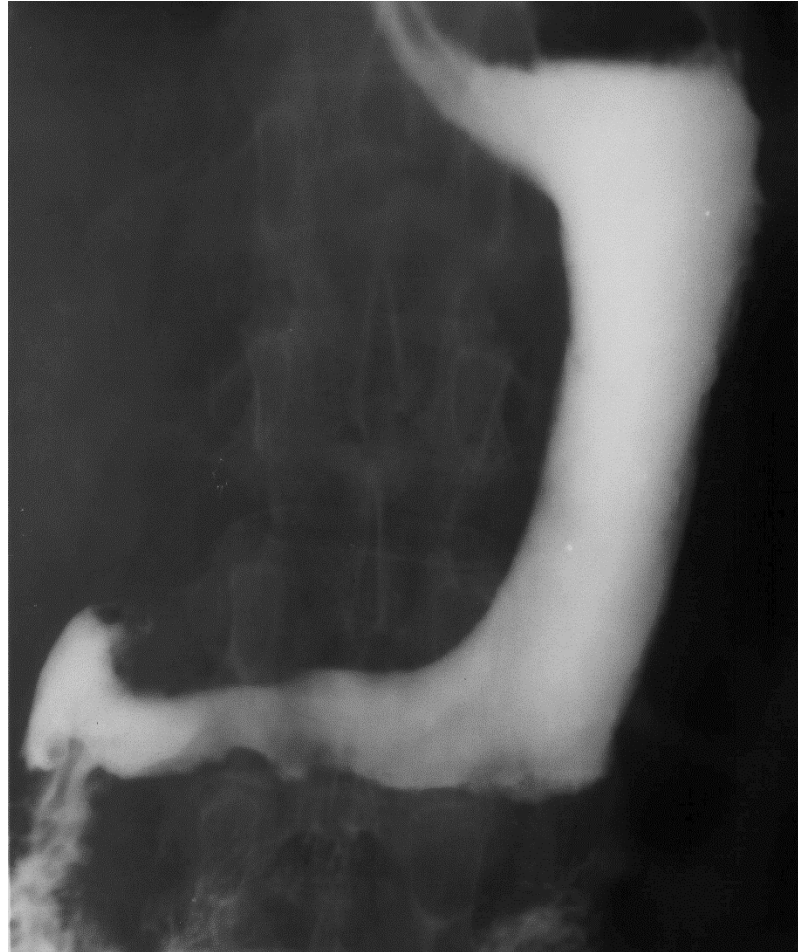

Tranzit baritat, polip duodenal, lacuna benigna



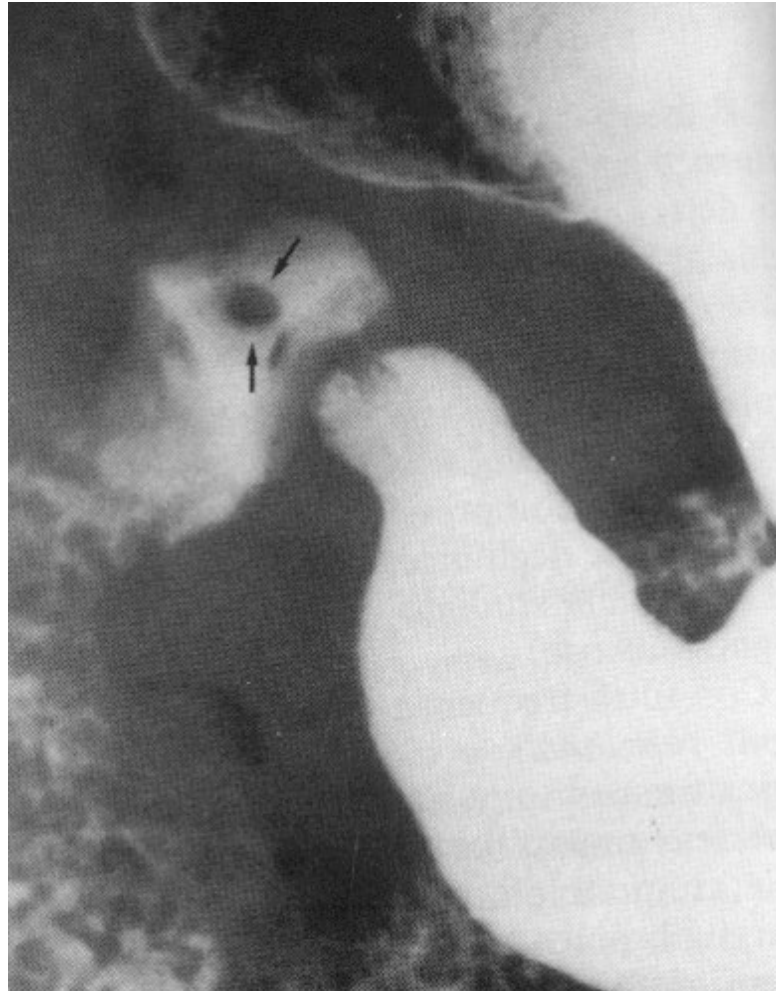

Rx abdominala simpla, nivele hidro-aerice, ocluzie intestinala



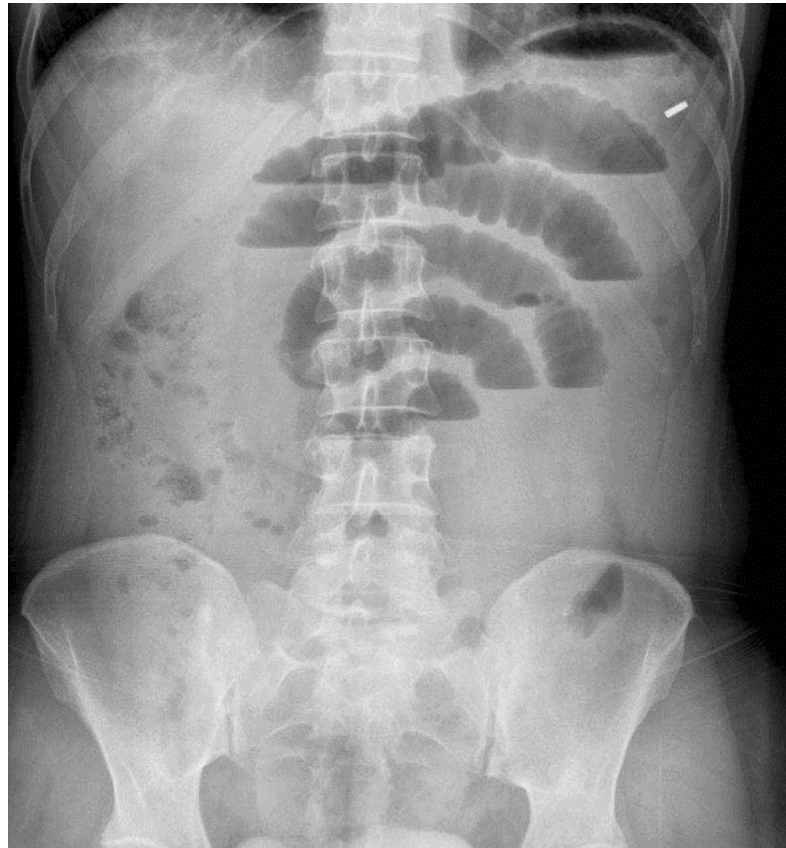

Irigografie, colita ulcerativa, stergerea haustriilor, afectare continua colo-rectala



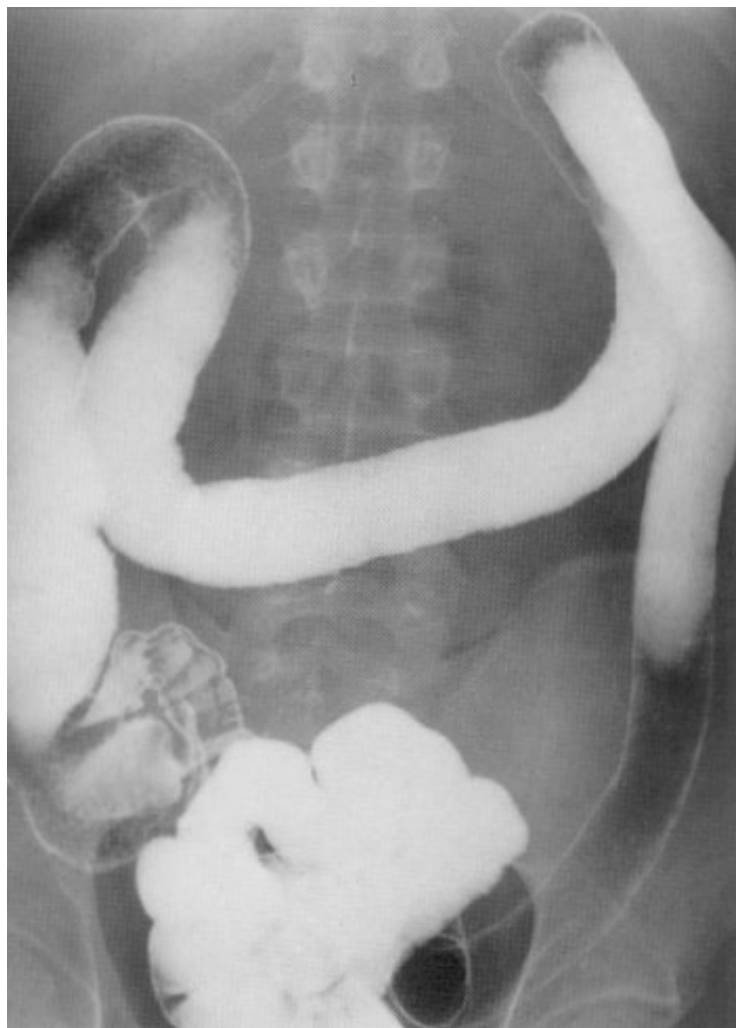

Irigografie, diverticuli colo-rectali



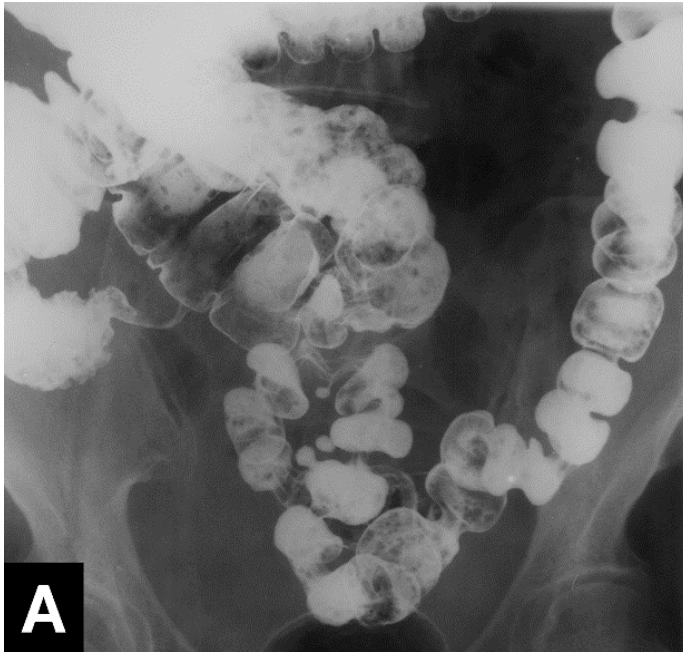

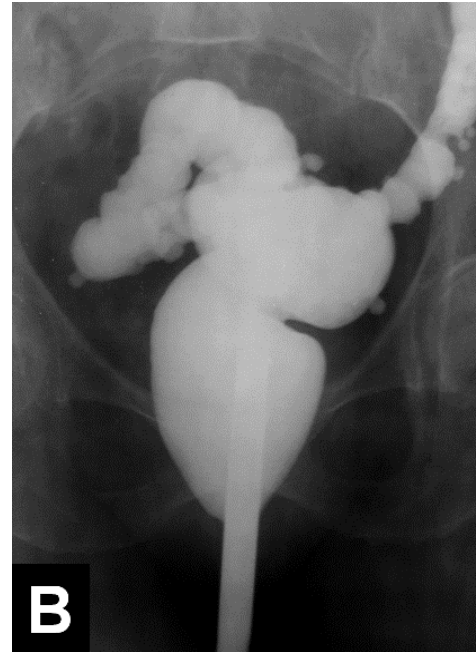

Irigrafie, polipi colo-rectali



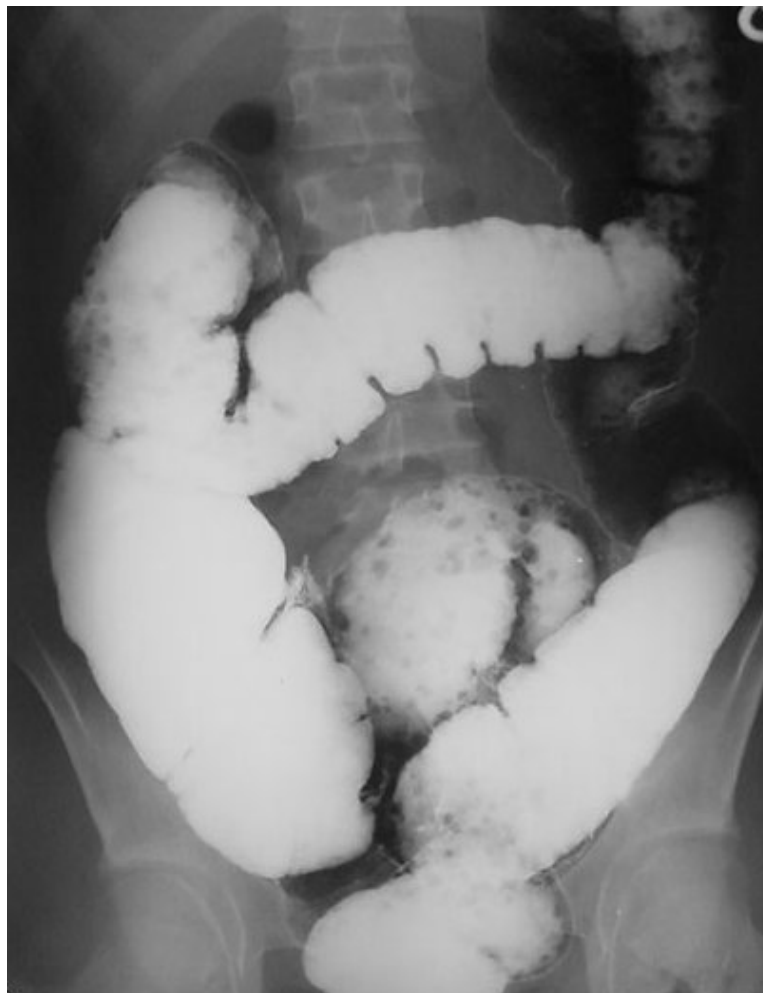

Irigrafie, tumora maligna stenozanta colon ascendent, aspect de cotor de mar



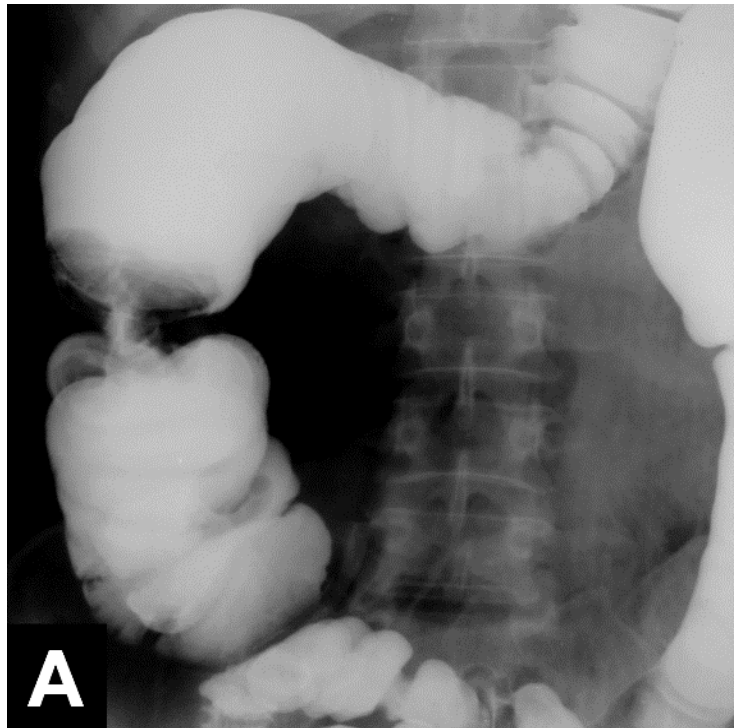

Irigrafie, cancer colon transvers



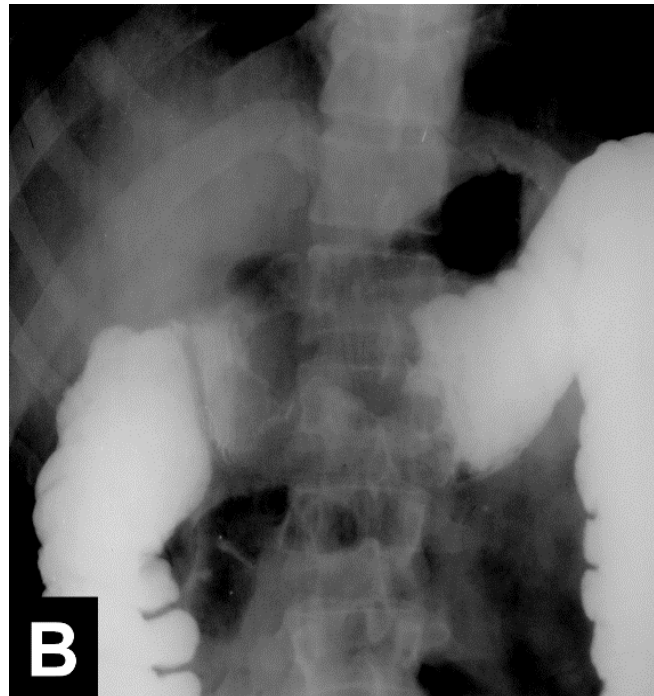

Steatoza hepatica difuza, aspect CT (A) si RM T1 IP (B) si T1 OP (C)



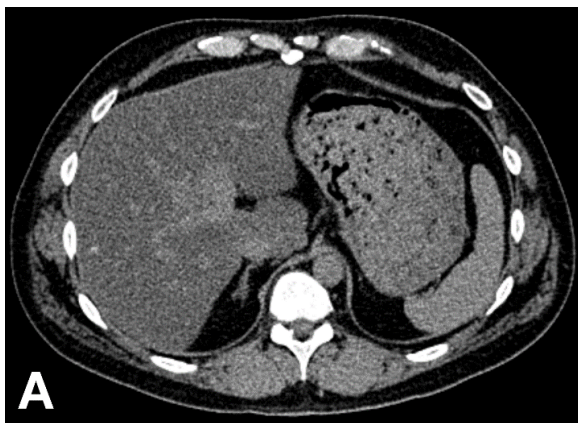

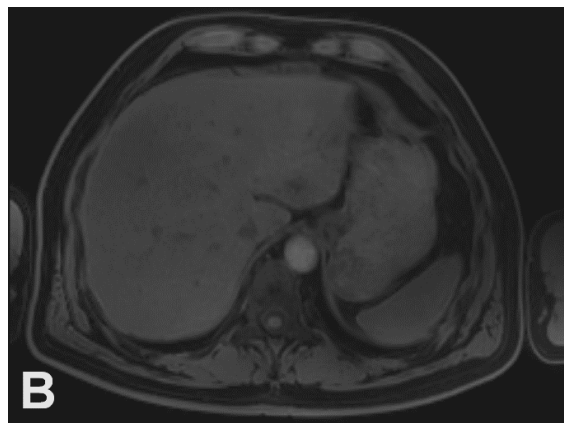

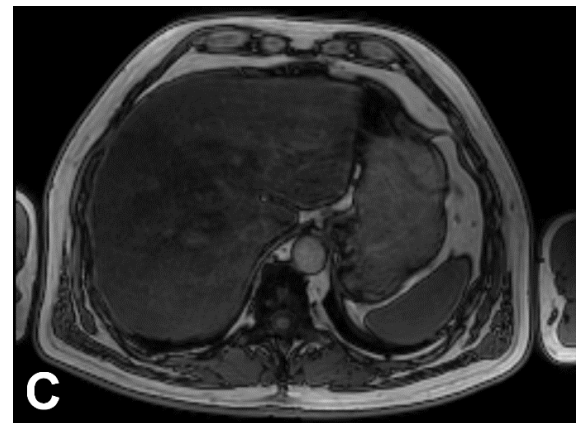

Hemocromatоза, aspect CT



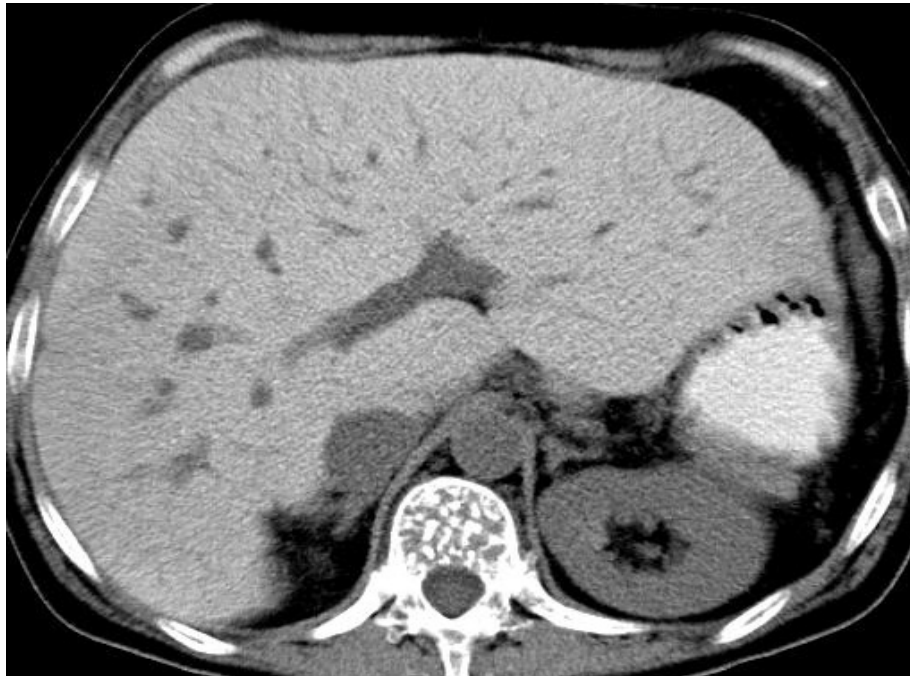

Ciroza hepatica, aspect CT: A. ascita in cantitate mare, B. splenomegalie, C. circulatie colaterala abdominala, D. varice periesofagiene



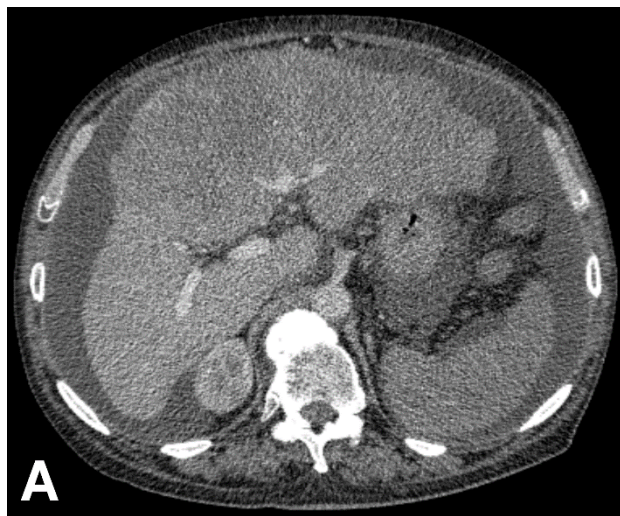

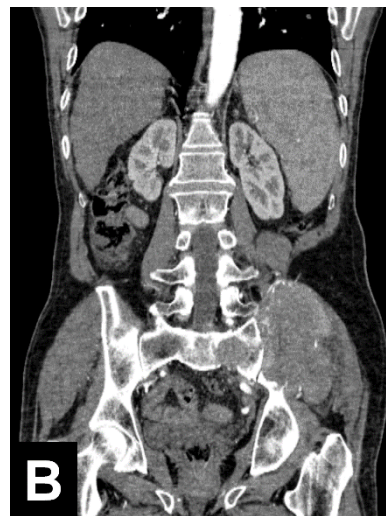

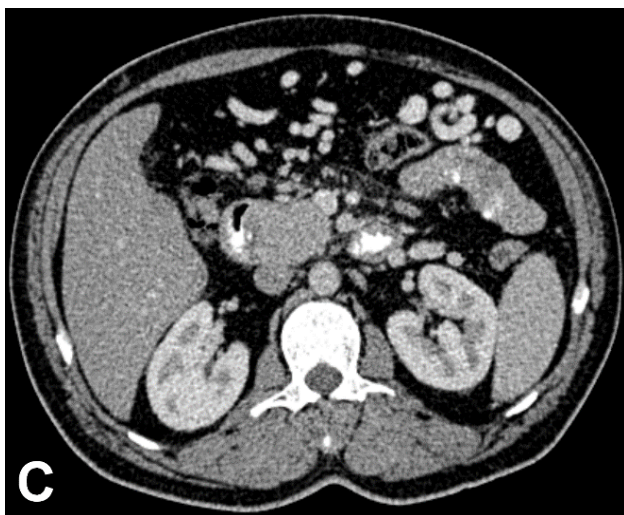

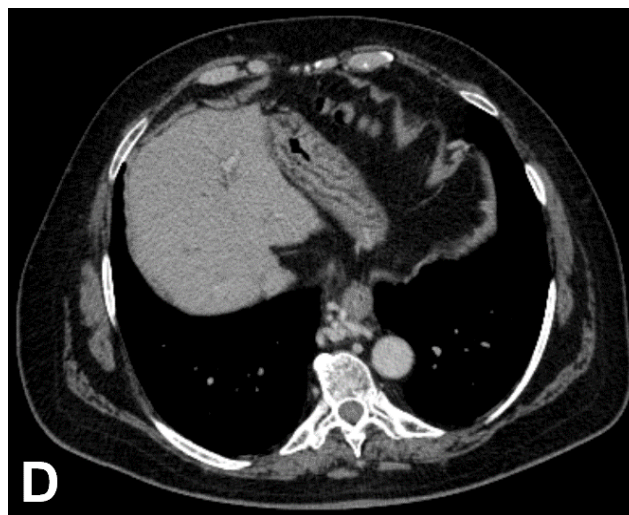

Chist hepatic simplu: A. aspect CT postcontrast, B. aspect RM secventa T2.



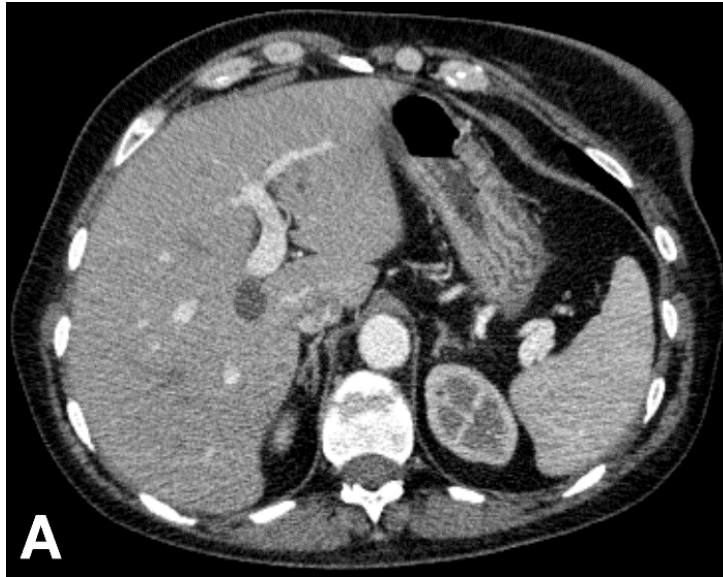

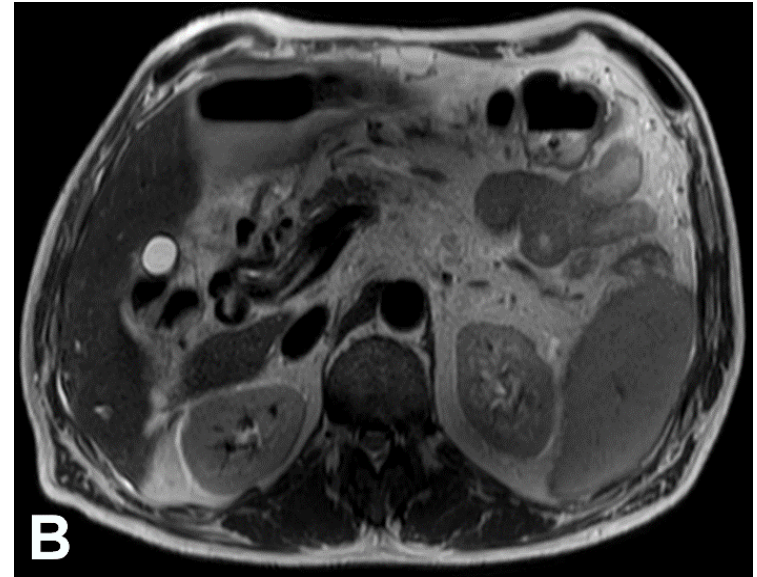

Chist hidatic hepatic, aspect CT



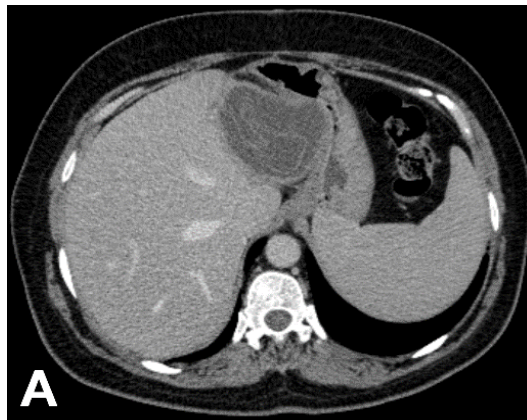

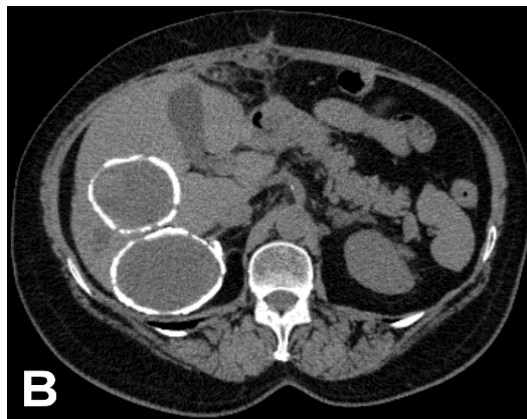

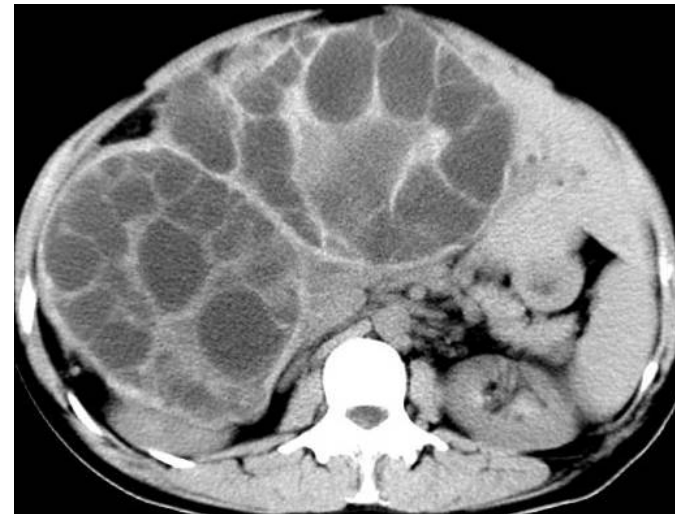

Hemangiom hepatic, aspect CT (nativ, arterial, venos, tardiv)



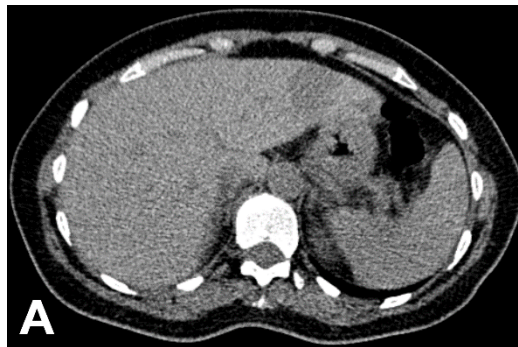

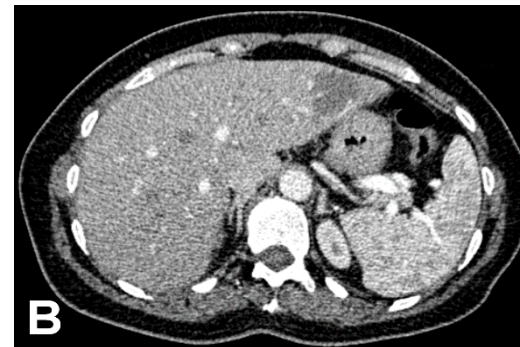

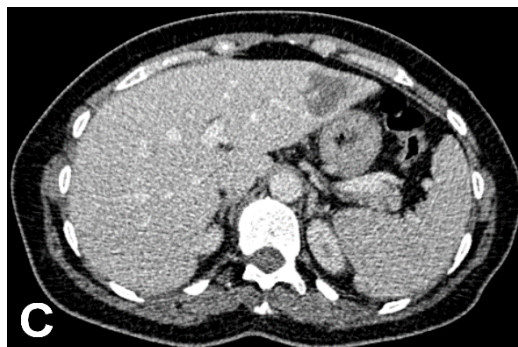

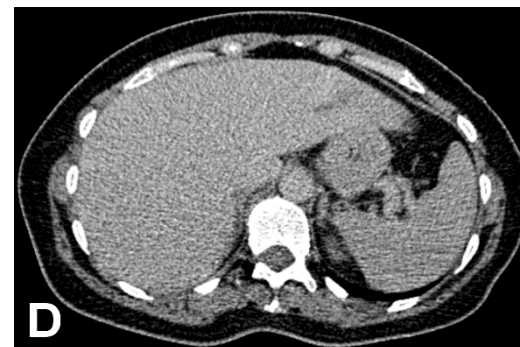

Hemangiom hepatic, aspect RM (nativ, arterial, venos, tardiv)



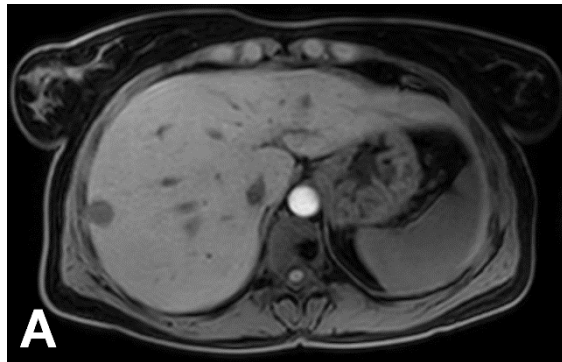

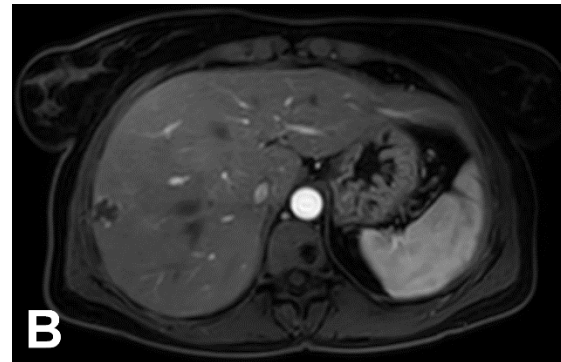

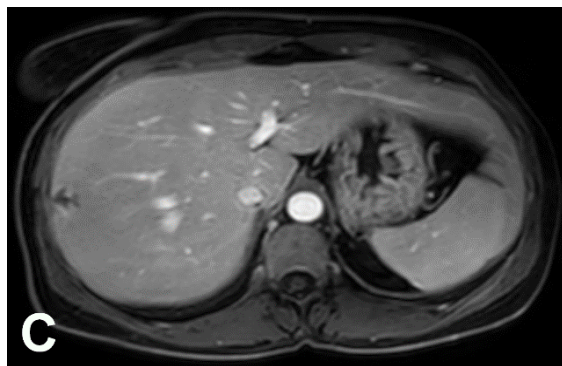

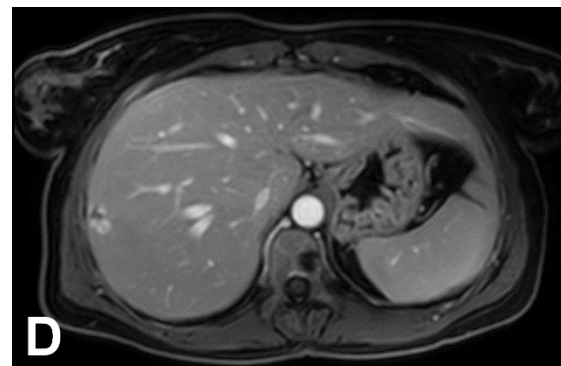

Carcinom hepatocelular, aspect RM (nativ, arterial, venos, tardiv)



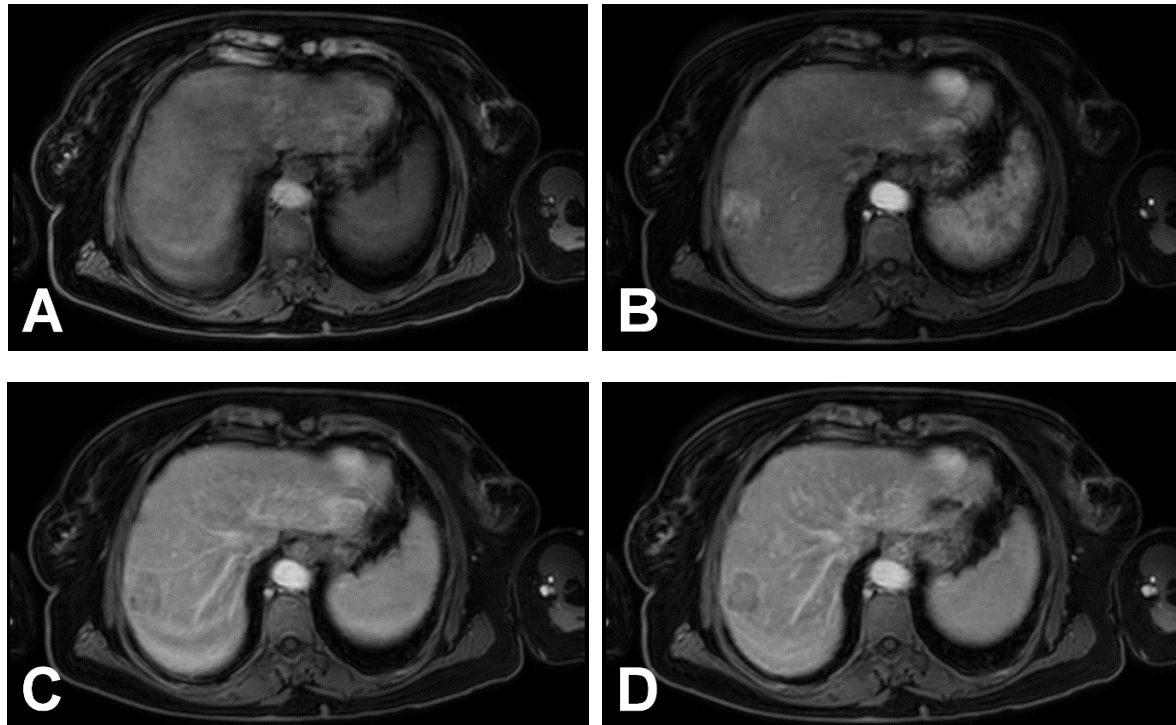

Carcinom hepatocelular, aspect CT (arterial, venos, tardiv)



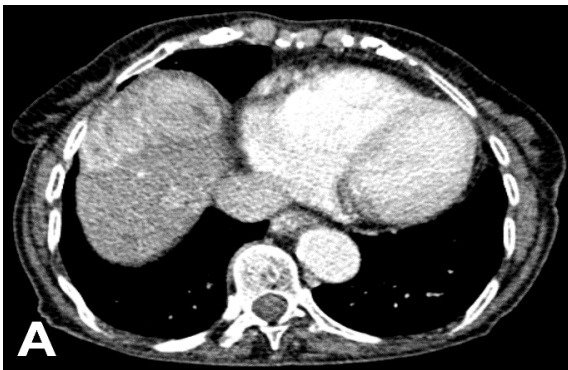

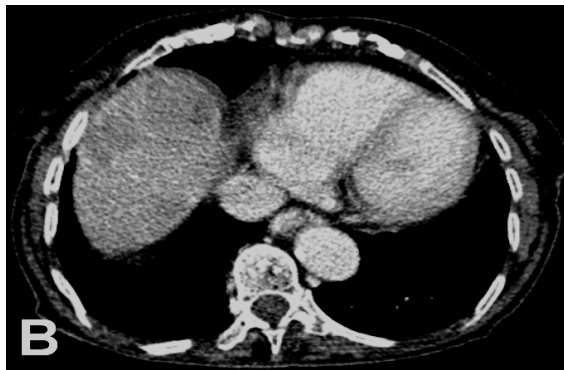

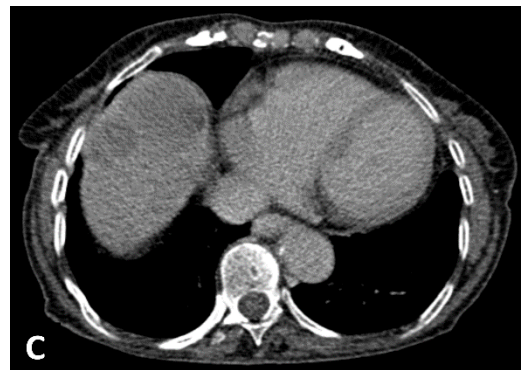

Metastaze hepaticke, aspect CT nativ + postcontrast intravenos



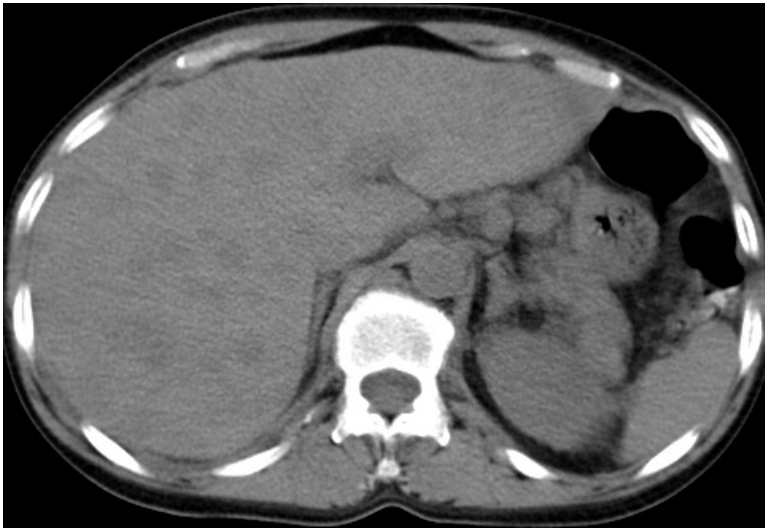

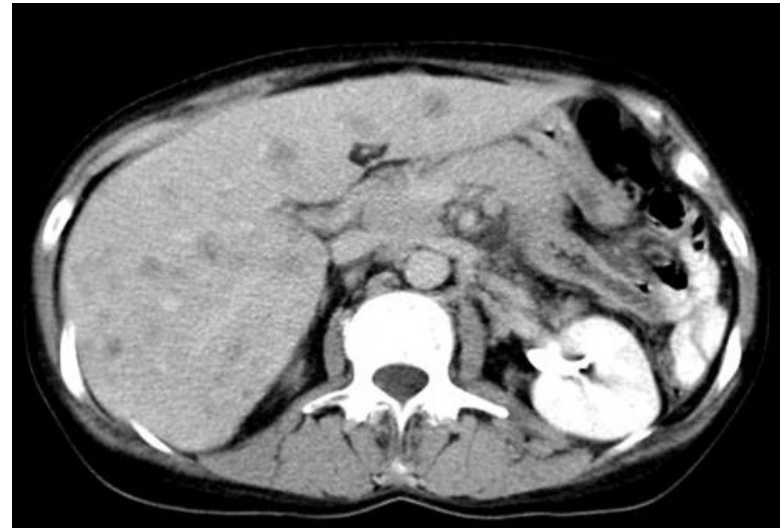

Aspect CT postcontrast intravenos de hematom subcapsular hepatic



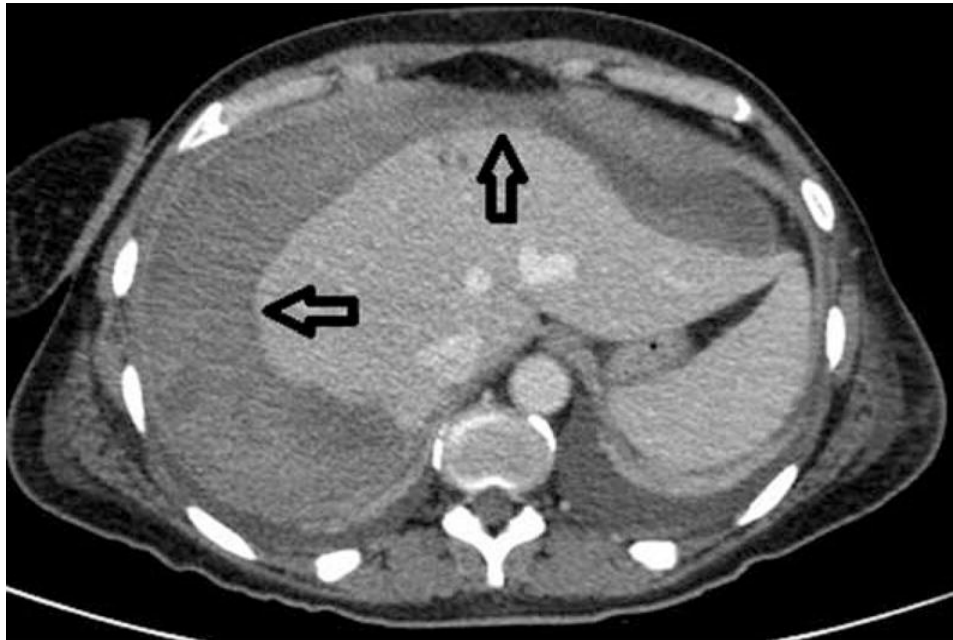

Aspect CT de dilacerare hepatica + hematom subcapsular subacut+cronic



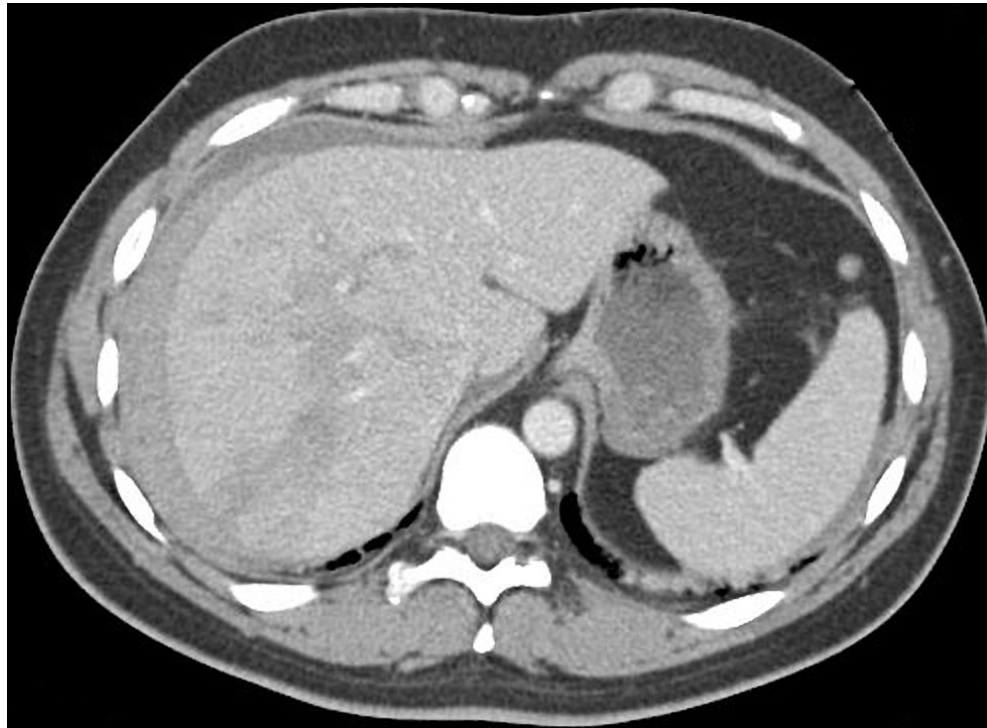

Calculi biliari (CT, MRCP si RM – secventa T2)



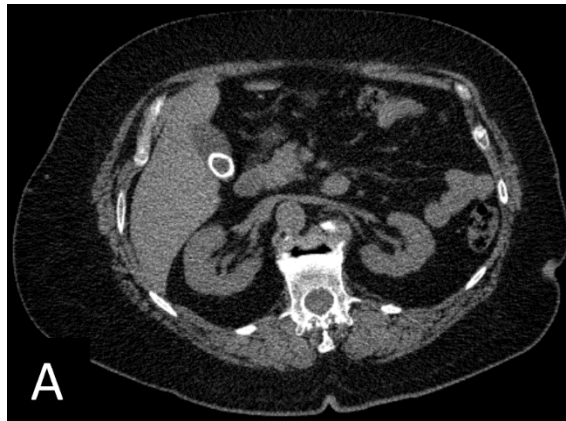

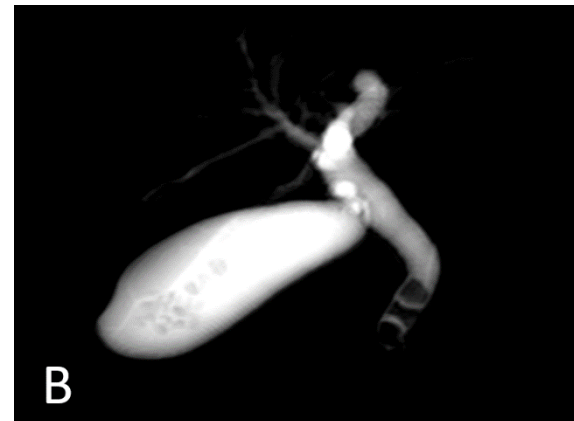

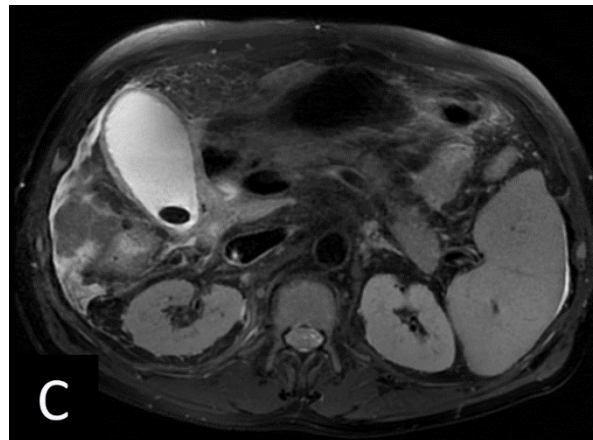

Aspect CT de colecistita acuta – fluid pericolecistic, calculi in colecist, colecist cu pereti iodofili



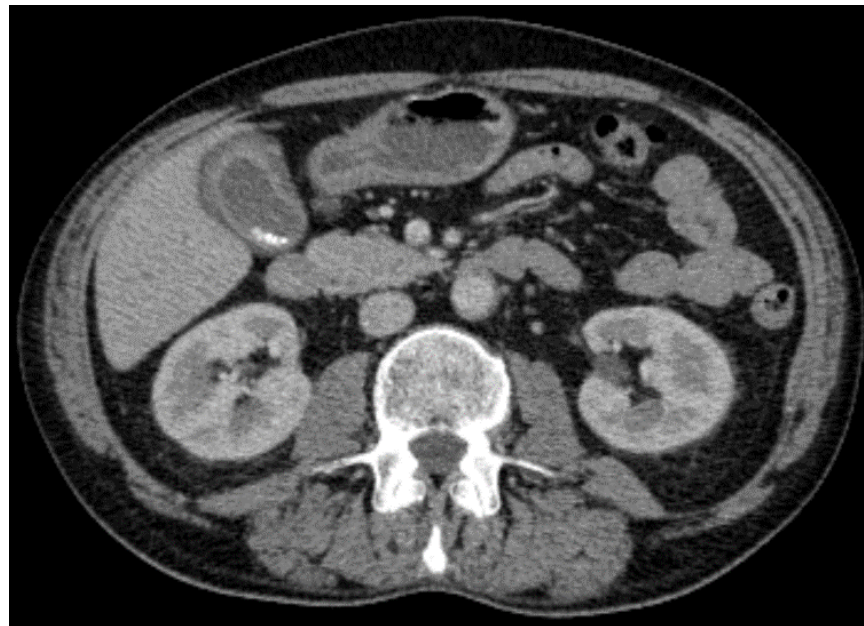

Aspect CT de colangiocarcinom dezvoltat la nivelul CBP cu dilatatie supraiacentă de cai biliare



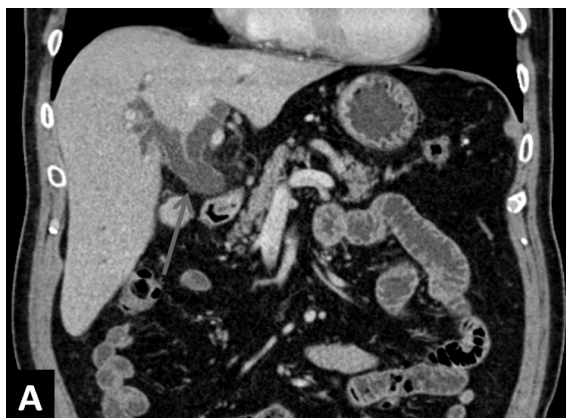

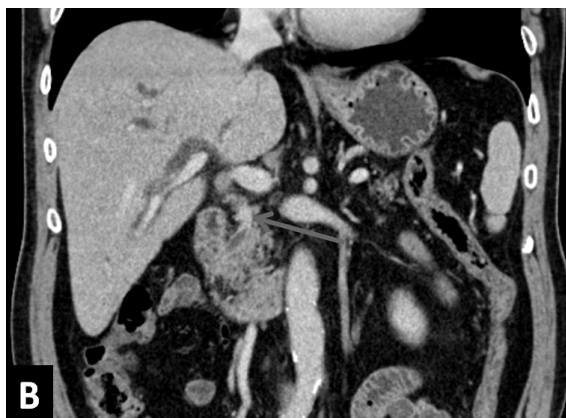

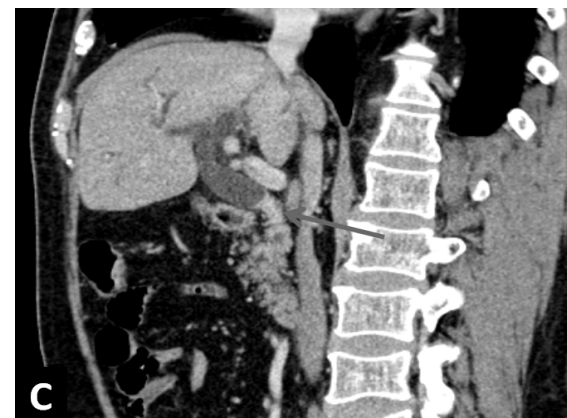

Pancreatita acuta, aspect CT nativ si postcontrast intravenos



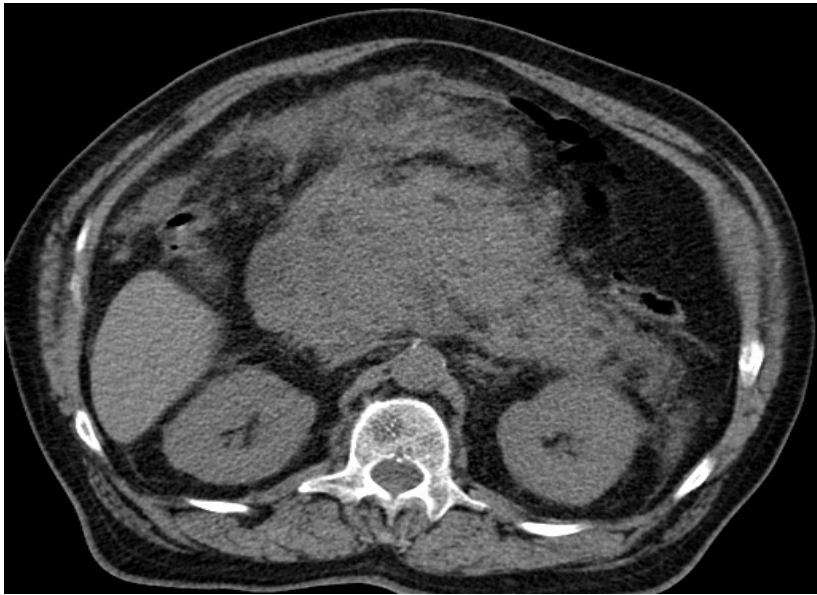

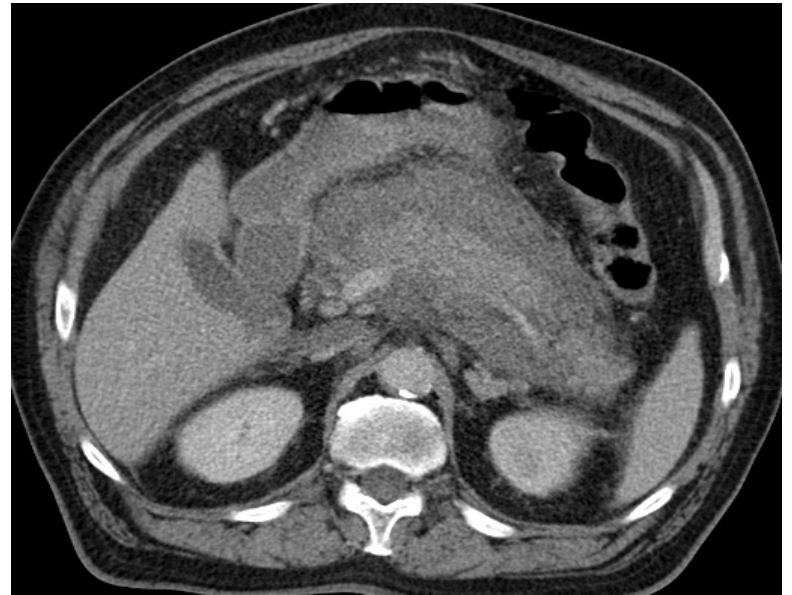

Aspect CT de pancreatita cronica, calcificari + pseudochist



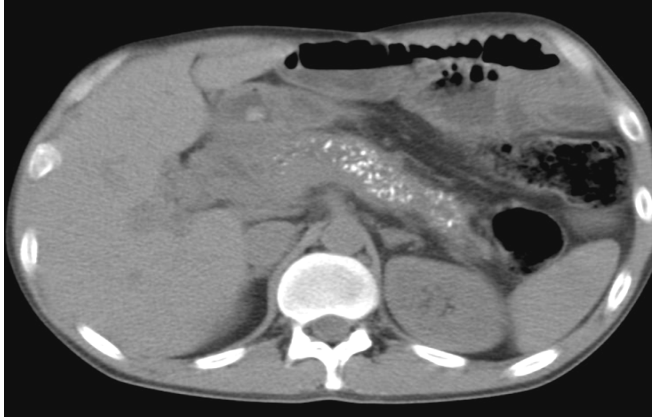

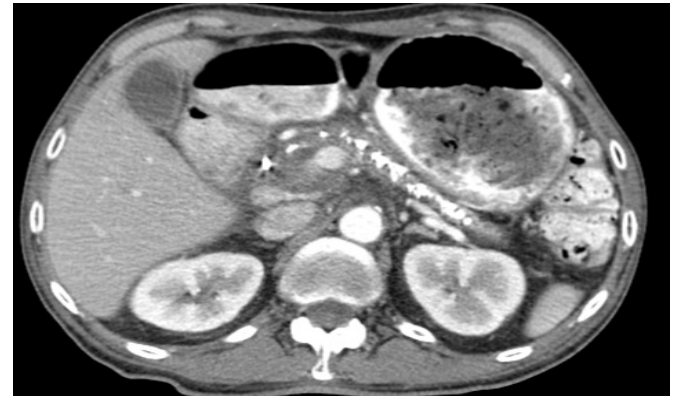

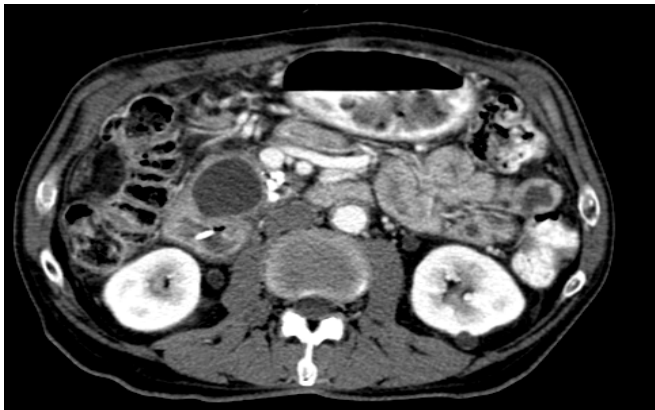

**Carcinom de coada de pancreas cu invazie in hilul splenic + metastaze hepatice,
aspect CT**



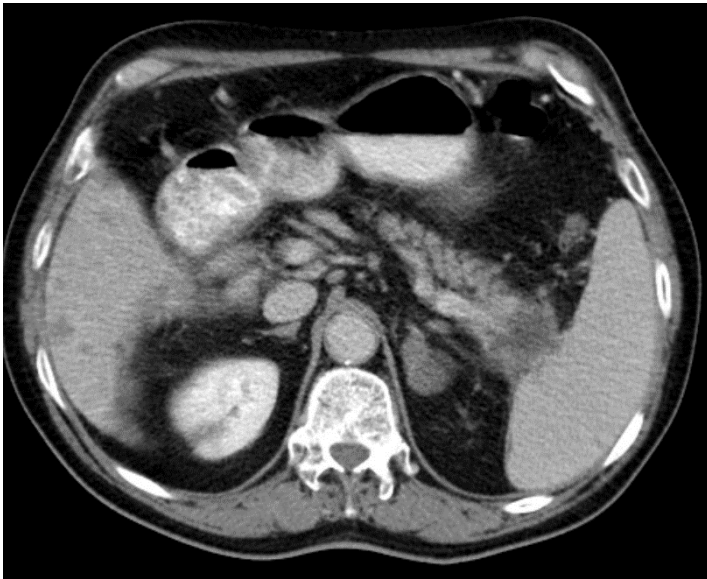

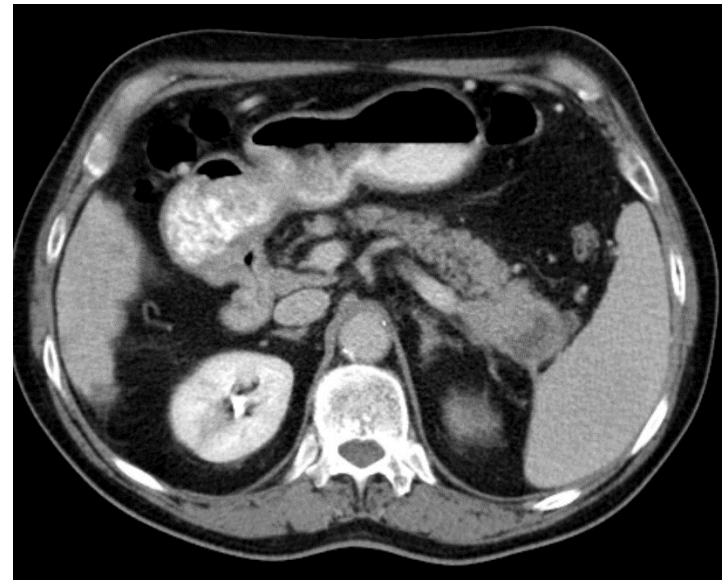

Carcinom cefalo-corporeal pancreatic cu dilatare de Wirsung, aspect CT (sus) si RM (jos)



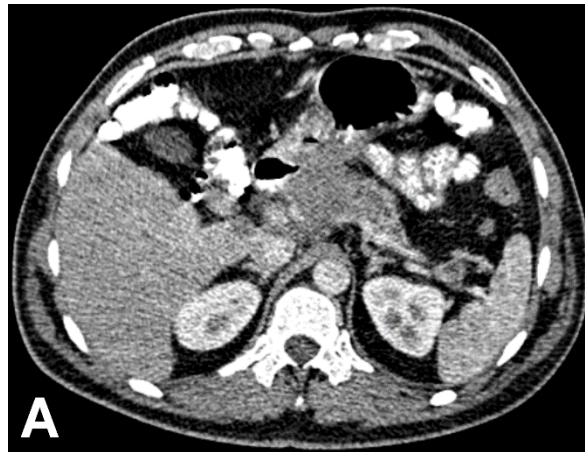

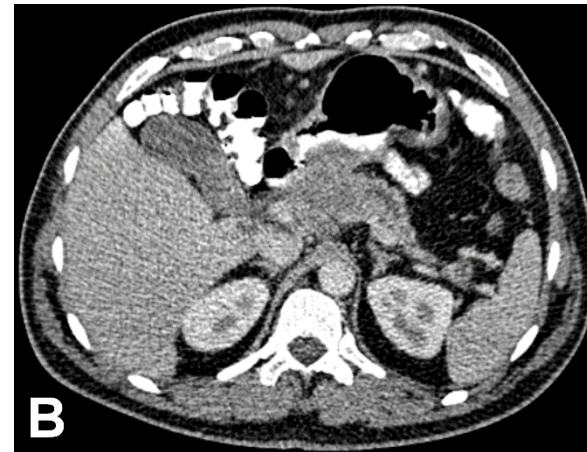

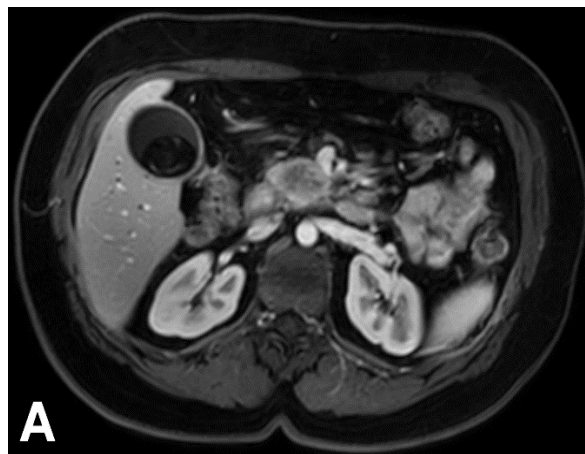

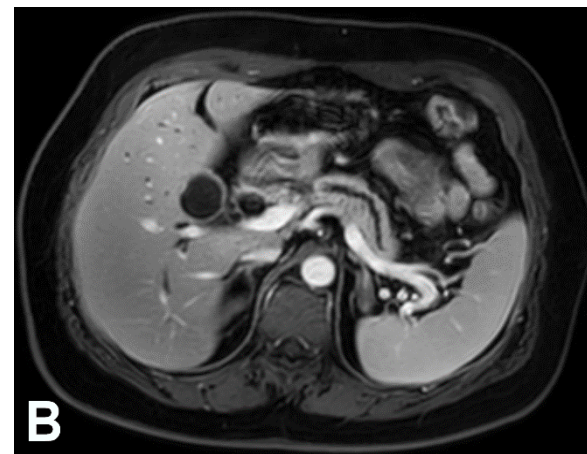

Spline accesorii, aspect CT



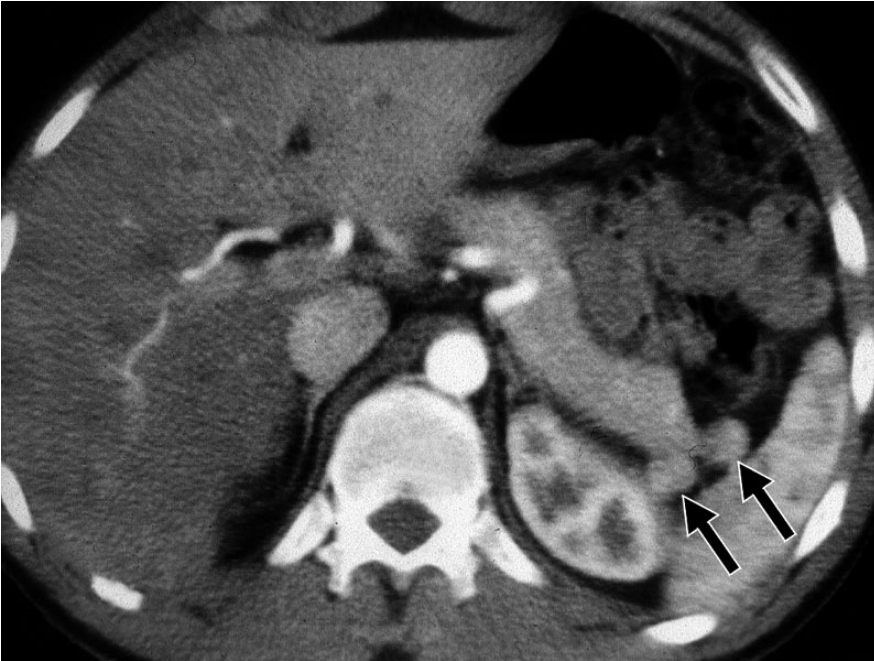

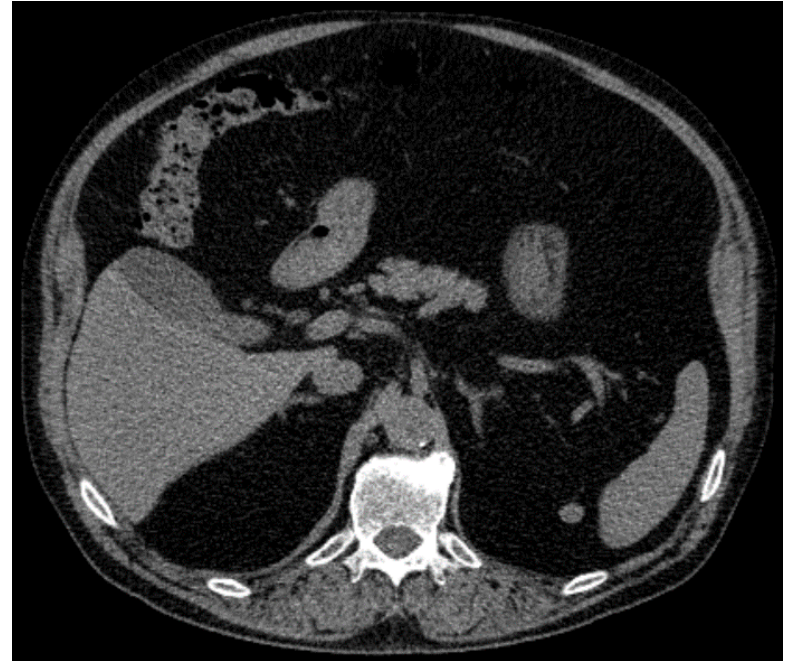

Aspect CT de chisturi hidatice splenice



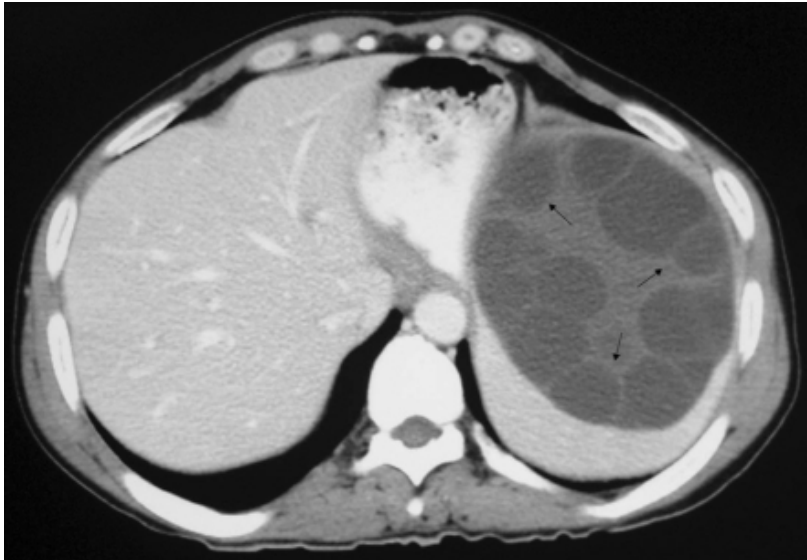

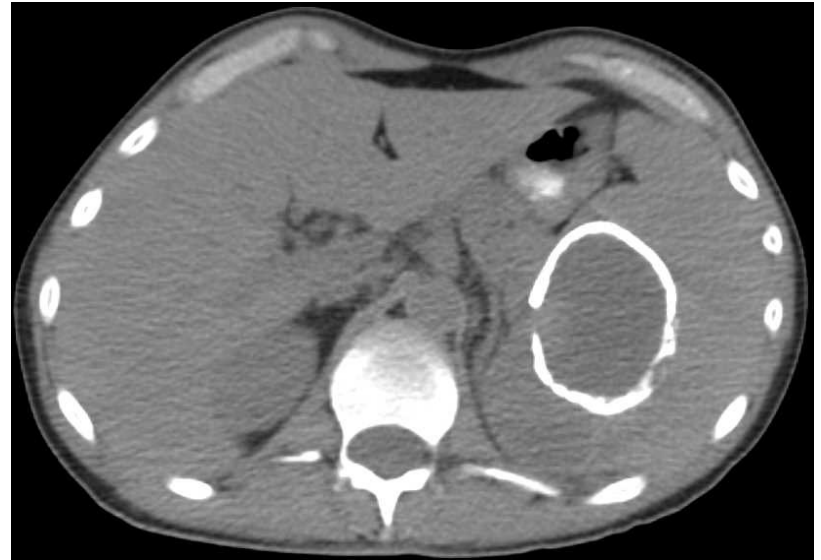

Aspect CT de hematom subcapsular splenic in stadiul cronic



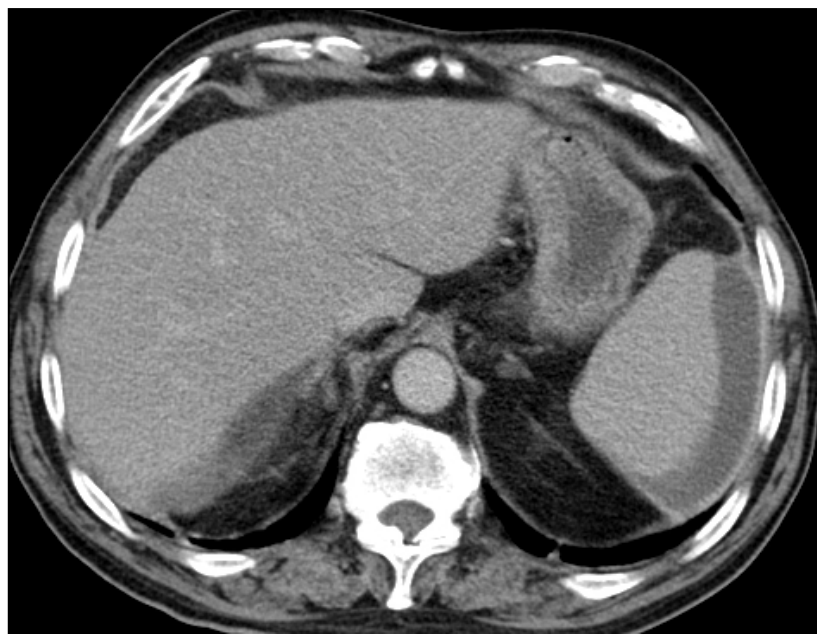

Aspect CT de dilacerare splenică



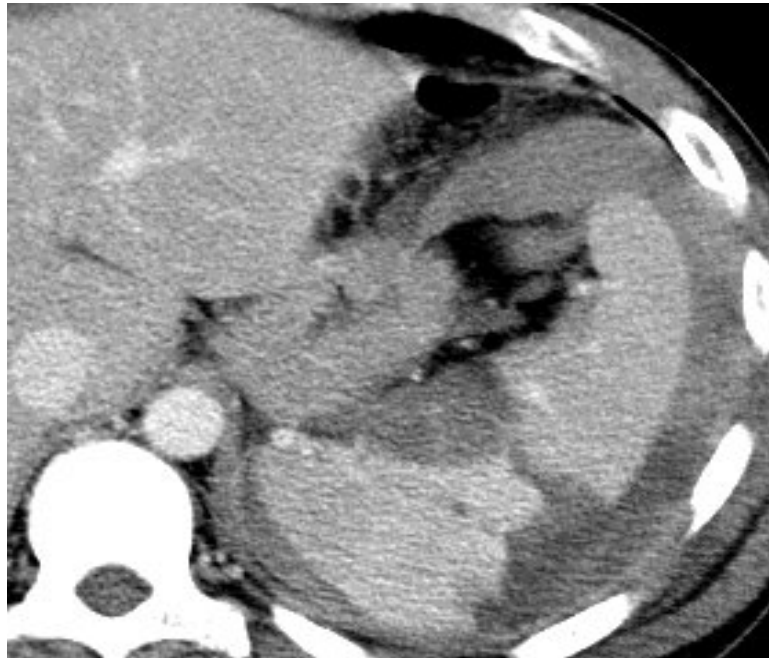

Aspect CT de dilacerare splenică + hematom subcapsular splenic



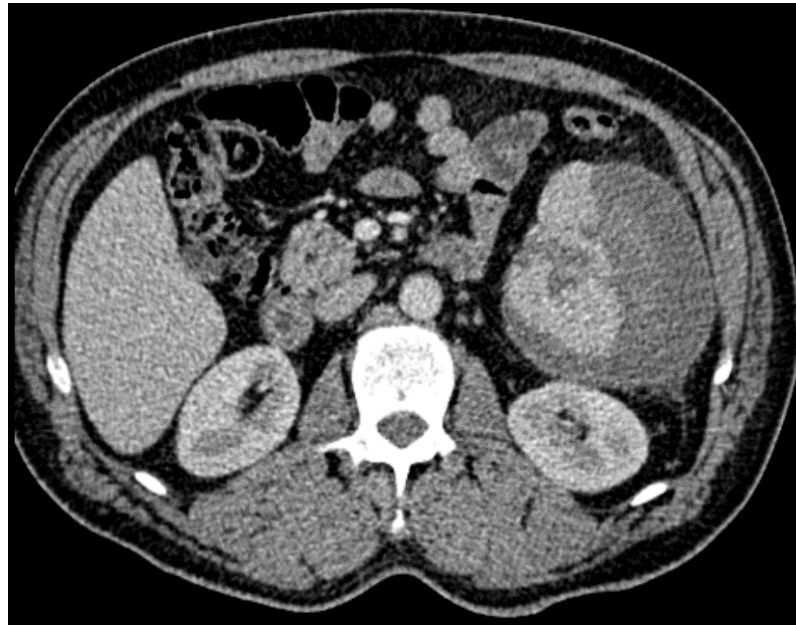

Aspect CT de infarct splenic, zona triunghiulara cu varful in hil si baza in periferie

